

*The University Library
Leeds*



*Medical and Dental
Library*

STORE

Stack
W0 500
Buk 31



30106

004248646

Hiet. Stone

OXFORD MEDICAL PUBLICATIONS

A SYSTEM OF
OPERATIVE SURGERY

PUBLISHED BY THE JOINT COMMITTEE OF
HENRY FROWDE AND HODDER & STOUGHTON
AT THE OXFORD PRESS WAREHOUSE
FALCON SQUARE, LONDON, E.C.

OXFORD MEDICAL PUBLICATIONS

A
SYSTEM
OF
OPERATIVE SURGERY

BY VARIOUS AUTHORS

EDITED BY

F. F. BURGHARD, M.S. (LOND.), F.R.C.S. (ENG.)

LECTURER ON SURGERY AND SURGEON TO KING'S COLLEGE HOSPITAL
CONSULTING SURGEON TO THE CHILDREN'S HOSPITAL, PADDINGTON GREEN

IN FIVE VOLUMES

VOL. IV

OPHTHALMIC OPERATIONS
OPERATIONS UPON THE EAR
OPERATIONS UPON THE LARYNX AND TRACHEA
OPERATIONS UPON THE NOSE AND ITS ACCESSORY CAVITIES

LONDON

HENRY FROWDE
OXFORD UNIVERSITY PRESS

HODDER & STOUGHTON
WARWICK SQUARE, E.C.

1914

OXFORD: HORACE HART
PRINTER TO THE UNIVERSITY



603986

EDITOR'S PREFACE

GREAT as have been the advances made in Surgery during the last fifteen years, there is no direction in which they have been more noticeable than in the elaboration of those comparatively small but important details of operative technique which do so much to ensure a low mortality and a successful result.

These improvements have been developed simultaneously throughout the whole of the vast field covered by modern Surgery, and it has become increasingly difficult for any single writer to deal with such an important subject as Operative Surgery in an authoritative and efficient manner. The scope of the subject is so wide that it is difficult to ensure that the work when published shall be thoroughly up to date, while a second and even greater difficulty is for any one, however great his ability and experience, to deal equally exhaustively and authoritatively with all of the many branches of which he would have to treat.

To avoid both of these difficulties and thus to make sure that the work shall reflect faithfully the present position of British Operative Surgery, the plan has been adopted of securing the co-operation of a number of prominent British Surgeons. Each writer deals with a branch of the subject in which he has had special experience, and upon which, therefore, he is entitled to speak with authority.

Besides the two important points just referred to, a third equally important one has been kept in view throughout. Particular care has been taken to make the work of as much practical utility to the reader as possible. Not only are the various operations described in the fullest detail and with special

reference to the difficulties and dangers and the best methods of overcoming and avoiding them, but the indications for the individual operations are described at length, and the after-treatment and results receive adequate notice.

It is therefore hoped that the work will be useful alike to those who are about to operate for the first time, and to those surgeons of experience who desire to keep themselves informed as to the progress that has been made in the various branches of Operative Surgery.

The division of the work into a number of sections each written by a different author, necessarily involves some overlapping of subjects and some diversity of opinion upon points of technique. Efforts have been made to prevent overlapping of subjects as far as possible by care in their distribution and by conference between the authors concerned, but no attempt has been made to harmonize conflicting views. Each author supports his individual opinions by the weight of his authority, and any discrepancies may be taken to represent the absence of unanimity on various minor points that is well known to exist among surgeons of all countries.

The task of editing a work contributed to by so many writers might well appear to be an onerous one, but, owing to the promptitude, courtesy, and forbearance of all concerned, it has been a source of great pleasure, and the Editor's most cordial thanks are tendered to all those who have devoted so much time and trouble to the work.

PREFACE TO VOLUME IV

EVERY effort has been made to keep this volume strictly within the definition of a work upon Operative Surgery—a somewhat difficult task in the case of certain of the special subjects with which it deals. In some cases methods of examination or manipulation have been described that are not strictly operative in nature, but their inclusion has been justified upon the ground that many of them are essential in operations upon the regions concerned, and all require special manipulative skill and dexterity.

The Operations upon the Female Genital Organs have been transferred to a separate Volume partly to give due space for such an important subject and partly to group together in this Volume only those special subjects which are likely to appeal to one type of reader.

The Index to this volume has been arranged in four parts, one part for each Section comprised in it. In this way it has been possible to economize space and, it is hoped, to render the task of reference easier.

In the Section on Ophthalmic Operations, Messrs. Weiss have kindly supplied the instrument blocks. The remainder of the illustrations are original.

In the Section on Operations upon the Ear, all the illustrations, with the exception of the instrument blocks kindly supplied by Messrs. Mayer and Meltzer and a few illustrations from Tod's *Manual of Diseases of the Ear*, are original.

In the Section on Operations upon the Nose, the instrument blocks have been supplied by Messrs. Mayer and Meltzer, who have also furnished them in the Section on Operations upon the Throat.

CONTRIBUTORS TO THIS VOLUME

M. S. MAYOU, F.R.C.S. (Eng.)

*Surgeon to the Central London Ophthalmic Hospital
Ophthalmic Surgeon to the Bolingbroke Hospital*

Ophthalmic Operations

HUNTER F. TOD, M.A., M.D. (Cantab.), F.R.C.S. (Eng.)

Aural Surgeon to the London Hospital

Operations upon the Ear

W. DOUGLAS HARMER, M.C. (Cantab.), F.R.C.S. (Eng.)

*Surgeon to the Throat and Nose Department,
St. Bartholomew's Hospital*

Operations upon the Larynx and Trachea

Sir StCLAIR THOMSON, M.D., F.R.C.P. (Lond.), F.R.C.S. (Eng.)

*Professor of Laryngology and Physician for Diseases of
the Throat, King's College Hospital, London*

Operations upon the Nose and its Accessory Cavities

CONTENTS

SECTION I

OPHTHALMIC OPERATIONS

By M. S. MAYOU, F.R.C.S. (Eng.)

Surgeon to the Central London Ophthalmic Hospital; Ophthalmic Surgeon to the Bolingbroke Hospital.

CHAPTER I

GENERAL CONSIDERATIONS APPLICABLE TO OPERATIONS UPON THE EYE

	PAGES
General Preliminaries to an Operation, 3. Local Preparation of the Patient, 7. Making and Healing of Wounds in the Globe, 9— <i>Purification of Hands</i> , 9; <i>of Instruments</i> , 9; <i>Direction of Incision</i> , 10; <i>Position of Incision</i> , 10; <i>Dressings</i> , 12; <i>Bandaging</i> , 12	3-13

CHAPTER II

OPERATIONS UPON THE LENS

Surgical Anatomy, 14. Discission or Needling, 16—for <i>Cataract</i> , 16; for <i>High Myopia</i> , 17. Capsulotomy, 19. Evacuation, 21. Evulsion of the Capsule, 22. Extraction of the Lens, 22. Modifications, 28; <i>Delivery of the Lens by Irrigation</i> , 31; <i>Extraction of the Lens in its Capsule</i> , 31; <i>Subconjunctival Extraction</i> , 33. Couching, 38	14-39
--	-------

CHAPTER III

OPERATIONS UPON THE IRIS

Iridotomy, 40. Alternative Methods— <i>Kuhnt's Operation</i> , 41; <i>Ziegler's</i> , 42. Iridectomy—Optical Iridectomy, 43; Glaucoma Iridectomy, 46—for small Growths of the Iris, 54; for Prolapse of the Iris, 55. Transfixion of the Iris, 55. Division of Anterior Synechiæ, 56	40-56
--	-------

CHAPTER IV

OPERATIONS UPON THE SCLEROTIC

PAGES

Anterior Sclerotomy, 57. Sclerectomy, 58. Posterior Sclerotomy, 62. Formation of new Lymph Paths by Silk Thread Drains, 63. Paracentesis of the Anterior Chamber, 65. For Penetrating Wounds of the Globe, 66. Electro-magnet Operations—with *Small Magnet*, 69 ; with *Giant Magnet*, 71 57-71

CHAPTER V

OPERATIONS UPON THE CORNEA AND CONJUNCTIVA

Removal of a Foreign Body from the Cornea, 72. Cauterization of the Cornea, 72. Operations for Conical Cornea, 73. Removal of Tumours involving the Cornea, 75. Tattooing the Cornea, 75. Scraping Calcareous Films, 75. Operations upon the Conjunctiva—*Removal of Foreign Bodies*, 76 ; for *Pterygium*, 76 ; *Expression*, 77 ; *Conjunctivoplasty*, 77 ; *Removal of Tarsal Cysts*, 78 72-78

CHAPTER VI

OPERATIONS UPON THE EXTRA-OCULAR MUSCLES

Squint Operations, 79. Tenotomy, 80. Advancement, 83 79-86

CHAPTER VII

ENUCLEATION OF THE GLOBE AND ALLIED OPERATIONS

Enucleation, 87. Evisceration, 89. Mules's Operation, 91. Frost's Operation, 91. Operations upon the Socket after Removal of the Eye—*Paraffin Injection*, 92. Operations for Restoration of a Contracted Socket—*Skin-grafting*, 93 ; *Inclusion of Flaps (Maxwell's Operation)*, 93 87-94

CHAPTER VIII

OPERATIONS UPON THE EYELIDS

Surgical Anatomy, 95. Suture of Wounds of the Eyelids, 96. Operations for Ankyloblepharon, 96 ; for Symblepharon, 96. Upon the Palpebral Aperture, 97—*Canthoplasty*, 97 ; *Canthotomy*, 97 ; *Canthorrhaphy*, 97 ; *Tarsorrhaphy*, 98. Ptosis Operations, 99 ; *Shortening the Eyelid by Excision of a portion of the Tarsal Plate*, 99. *Attachment of the Lid to the Occipito-frontalis Muscle*, 100. Advancement of the Levator Palpebræ Muscle, 104. Grafting a portion of the Superior Rectus into the Lid, 105 95-106

CHAPTER IX

OPERATIONS FOR ENTROPION, REPAIR OF THE EYELIDS,
TRICHIASIS, AND ECTROPION

	PAGES
Electrolysis, 107. Skin and Muscle Operation, 107. Rectification of a Faulty Curvature of the Tarsus— <i>Burow's Operation</i> , 108; <i>Streetfeild's Operation</i> , 108. Transplantation of the Lash-bearing Area— <i>Arlt's Operation</i> , 110. Ectropion Operations, 111—for Passive Ectropion, 112; <i>Snellen's Suture Method</i> , 112; <i>Fergus's Operation</i> , 112; <i>Kuhnt's Operation</i> , 113; <i>Argyll Robertson's Operation</i> , 114. For the Active or Cicatricial Form, 115; <i>V-Y Operation</i> , 116; <i>Denonvilliers' Operation</i> , 116; <i>Fricke's Operation</i> , 117; <i>Thiersch's Skin-grafting</i> , 118. Repair of large Losses of Substance from the Eyelids, 119; <i>De Vincentiis' Operation</i> , 119; <i>Dieffenbach's Operation</i> , 119 107-121	

CHAPTER X

OPERATIONS UPON THE LACRIMAL APPARATUS

For the Relief of Lacrimal Obstruction, 122— <i>Dilatation of the Canaliculus</i> , 122; <i>Slitting the Canaliculus</i> , 123; <i>Syringing the Lacrimal Duct</i> , 124; <i>Probing the Lacrimal Duct</i> , 124; <i>the Insertion of Styles</i> , 125. For Obliteration of the Canals, 126; <i>Obliteration of the Canaliculi</i> , 126; <i>Excision of the Lacrimal Sac</i> , 126. Opening a Lacrimal Abscess, 129. Operations upon the Lacrimal Gland— <i>Removal of the Palpebral Portion</i> , 130; <i>Removal of the Orbital Portion</i> , 131. Operations upon the Orbit— <i>Exploration of the Orbit (Krönlein's Method)</i> , 131; <i>Evisceration of the Orbit</i> , 133; <i>Opening an Orbital Abscess</i> , 133 122-133	
---	--

SECTION II

OPERATIONS UPON THE EAR

By HUNTER F. TOD, M.A., M.D. (Cantab.), F.R.C.S. (Eng.)

Aural Surgeon to the London Hospital.

CHAPTER I

EXAMINATION OF THE EAR: GENERAL CONSIDERATIONS WITH
REGARD TO OPERATIONS

Examination of the Ear, 137— <i>Sources of Illumination</i> , 137; <i>Technique of Examination</i> , 138; <i>Method of cleansing the Ear</i> , 139. General Considerations with regard to Operations— <i>Preliminary Surgical Toilet</i> , 141; <i>Anæsthesia</i> , 142. Position of Patient and Surgeon, 145 137-145	
---	--

CHAPTER II

OPERATIONS UPON THE EXTERNAL AUDITORY CANAL

PAGES

Operations for Furunculosis, 146. Removal of Exostoses from the External Meatus, 148. Removal of Foreign Bodies—*by Syringing*, 154; *by Instruments*, 155; *by Post-aural Incision*, 158; *by Operation upon the Mastoid*, 159. Operations for Stenosis of the External Meatus, 160. Operations for Atresia, 162; for Aural Polypus, 163. 146-166

CHAPTER III

OPERATIONS UPON THE TYMPANIC MEMBRANE AND WITHIN THE TYMPANIC CAVITY

Surgical Anatomy of the Tympanum, 167. Paracentesis, 168. Artificial Perforation of the Tympanic Membrane, 172. Division of the Anterior Ligament, 173. Division of the Posterior Fold, 173. Intratympanic Operations, 174; *Division of Adhesions*, 174; *Tenotomy of the Tensor Tympani*, 178; *Tenotomy of the Stapedius*, 179. Removal of Granulations from the Tympanic Cavity, 180. Operations upon the Ossicles—*Direct Mobilization*, 181; *Removal of the Ossicles*, 183. Removal of the Stapes, 193 167-195

CHAPTER IV

OPERATIONS UPON THE EUSTACHIAN TUBE

Catheterization, 196. Passing of the Eustachian Bougie, 202. Washing out the Tympanic Cavity through the Eustachian Tube, 204 . . . 196-205

CHAPTER V

OPERATIONS UPON THE MASTOID PROCESS: WILDE'S INCISION AND SCHWARTZE'S OPERATION

Surgical Anatomy, 206. History of the Mastoid Operation, 208. Wilde's Incision, 210. Schwartz's Operation, 211. Treatment of Special Conditions—in an Infant, 222; *Sub-periosteal Abscess*, 222; *Bezold's Mastoid Abscess*, 222; *Necrosis*, 223; *Osteomyelitis*, 223 . . . 206-223

CHAPTER VI

THE COMPLETE MASTOID OPERATION

Methods of Operation, 225; *Krüster-Bergmann (Schwartz-Stacke) Operation*, 226; *Wolf's Operation*, 230; *Stacke's Operation*, 231; *Preservation of the Ossicles and Tympanic Membrane*, 232. The Formation of Post-meatal Skin Flaps, 234. Closure of the Wound, 237. Skin-grafting after the Mastoid Operation, 238. After-treatment of the Case, 244. Difficulties and Dangers of the Operation, 246. Results, 248 . . . 224-250

CHAPTER VII

OPERATIONS UPON THE LABYRINTH

	PAGES
General Considerations, 251. Indications, 255. Surgical Anatomy, 257. Methods of Operating, 257 ; <i>Curetting a Localized Lesion of Wall</i> , 258 ; <i>Opening the Vestibule</i> , 259 ; <i>Inferior Vestibulotomy</i> , 260 ; <i>Extirpation</i> <i>of the Labyrinth</i> , 261. Intracranial Division of the Acoustic Nerve, 266	251-267

CHAPTER VIII

OPERATIONS FOR EXTRA-DURAL ABSCESS AND MENINGITIS OF OTITIC ORIGIN

On Intracranial Complications in General, 268. Operations for Extra-dural Abscess, 269. Operations for Meningitis of Otitic Origin, 272. Technique of Haynes's Operation, 279	268-281
--	---------

CHAPTER IX

OPERATIONS FOR TRANSVERSE SINUS THROMBOSIS OF OTITIC ORIGIN

General Considerations, 282. Exposure of the Transverse Sinus, 285. Opening of the Transverse Sinus, 286. Ligature of the Jugular Vein, 290. Exposure of the Jugular Bulb, 298	282-304
--	---------

CHAPTER X

OPERATIONS FOR INTRACRANIAL ABSCESS OF OTITIC ORIGIN

Indications, 305. Operation, 307. After-treatment, 315. Complica- tions, 316. Prognosis and Subsequent Progress, 316. Recurrence of Symptoms, 317	305-318
---	---------

SECTION III

OPERATIONS UPON THE LARYNX AND TRACHEA

By W. DOUGLAS HARMER, M.C. (Cantab.), F.R.C.S. (Eng.)

Surgeon to the Throat and Nose Department, St. Bartholomew's Hospital.

CHAPTER I

ENDOLARYNGEAL OPERATIONS

Indications, 321. Operation by Indirect Laryngoscopy, 323. Operation by Direct Laryngoscopy, 325	321-332
---	---------

CHAPTER II

EXTRA-LARYNGEAL OPERATIONS

PAGES

Thyrotomy, 333. Hemi-laryngectomy, 341. Anatomy of the Laryngeal Lymphatics, 342. Total Laryngectomy, 344. Comparative Results of Extra-laryngeal Operations, 348. Thyrotomy, 350. Hemi-laryngectomy, 352. Total laryngectomy, 352. Infrathyreoid Laryngotomy, 356	333-363
--	---------

CHAPTER III

OPERATIONS UPON THE TRACHEA

Tracheotomy, 364 ; <i>in Diphtheria</i> , 373 ; <i>in Conditions other than Diphtheria</i> , 391. Tracheo-fissure and Resection of the Trachea, 393	364-395
---	---------

CHAPTER IV

INTUBATION OF THE LARYNX

Intubation <i>v.</i> Tracheotomy in Diphtheria, 396. Indications, 399. Operation, 400. Difficulties, 402. After-treatment, 403. Complications, 405	396-405
--	---------

CHAPTER V

TRACHEOSCOPY AND BRONCHOSCOPY

Indications, 406. Tracheoscopy, 408. Upper Bronchoscopy, 410. Lower Bronchoscopy, 411. Complications, 411. Results, 414	406-414
---	---------

SECTION IV

OPERATIONS UPON THE NOSE AND ITS ACCESSORY CAVITIES

By SIR STCLAIR THOMSON, M.D., F.R.C.P. (Lond.), F.R.C.S. (Eng.)

Professor of Laryngology and Physician for Diseases of the Throat,
King's College Hospital, London.

CHAPTER I

GENERAL CONSIDERATIONS IN REGARD TO OPERATIONS UPON THE NOSE AND NASO-PHARYNX

Sources of Illumination, 417. Local Anæsthesia, 420. Local Ischæmia, 421. Bleeding and its Control, 422. The Protection of the Lower Air-passages from the Descent of Blood, 424. Shock, 425. Sepsis and other Complications, 426. Asepsis, 426. After-treatment, 427. Cleansing the Nose, 427. After-results, 428	417-428
--	---------

CHAPTER II

OPERATIONS FOR INJURIES, DEFORMITIES, FOREIGN BODIES, AND
RHINOLITHS: OPERATIONS UPON THE CONCHÆ (TURBINALS):
OPERATIONS IN SYPHILIS AND LUPUS

	PAGES
Operations for Injuries to the Nose—Fractures of the Nasal Bones and Septum, 429. For Congenital Occlusion of the Nostrils, 430. Removal of Foreign Bodies, 432; of Rhinoliths, 434. Operations upon the Conchæ, 434; <i>upon the Inferior Concha</i> , 435; <i>upon the Middle Concha</i> , 440. For the Results of Syphilis— <i>Sequestrotomy</i> , 442; <i>Post-syphilitic Adhesions of the Velum</i> , 443. For Tuberculosis, 444 .	429-444

CHAPTER III

OPERATIONS UPON THE NASAL SEPTUM

For Deformities— <i>Removal of Spurs</i> , 445; <i>Perforating the Septum</i> , 446. For Simple Deviation, 446; <i>Gleason-Watson Operation</i> , 447; <i>Asch's Operation</i> , 447; <i>Moure's Operation</i> , 447. For Combined Bony and Cartilaginous Deformity— <i>Submucous Resection</i> , 449. <i>Complementary Operations</i> , 458. For Perforation of the Nasal Septum, 459. For Abscess, 461. For Hæmatoma, 461	445-461
---	---------

CHAPTER IV

OPERATIONS FOR REMOVAL OF NASAL GROWTHS THROUGH THE
NOSTRILS: OPERATIONS FOR OBTAINING DIRECT ACCESS
TO THE NASAL CAVITIES AND NASO-PHARYNX

Removal by the Snare, 462. Removal by Forceps and Curettes, 464. Lateral Rhinotomy (<i>Moure's Operation</i>), 467. <i>Rouge's Operation</i> , 471. Combination of <i>Moure's</i> and <i>Rouge's</i> Operations, 474. Extension of <i>Rouge's</i> Operation to allow of Access to the Maxillary Antrum, 474. Other Methods, 474	462-474
---	---------

CHAPTER V

OPERATIONS UPON THE ACCESSORY NASAL SINUSES

Operations upon the Maxillary Sinus— <i>Catheterizing the Maxillary Sinus</i> , 475. <i>Puncturing from the Nose</i> , 475; <i>from the Alveolar Margin</i> , 477. <i>Operation through the Canine Fossa only</i> , 480; <i>the Caldwell-Luc Radical Operation</i> , 480; <i>Drainage through the Nasal Wall only</i> , 486. Operations upon the Frontal Sinus— <i>Catheterizing and Washing out the Frontal Sinus</i> , 487; <i>Opening the Frontal Sinus in Acute Suppuration</i> , 491; <i>Killian's Operation</i> , 491; <i>the Ogston-Luc Operation</i> , 500; <i>Kuhnt's Operation</i> , 502. Operations upon the Sphenoidal Sinus, 502; <i>Sounding and Washing out</i> , 502; <i>Opening the Sphenoidal Sinus</i> , 505. Operation in Multiple Sinus Suppuration, 508	475-509
---	---------

CHAPTER VI

OPERATIONS INVOLVING THE NASAL PART OF THE PHARYNX :
OPERATIONS FOR RETROPHARYNGEAL ABSCESS :
OPERATIONS FOR ADENOIDS

	PAGES
Methods of obtaining Access to the Nasal Part of the Pharynx through the Nose, 510 ; through the Mouth, 511. Retropharyngeal Abscess, 513.	
Removal of Adenoids, 514	510-521

LIST OF ILLUSTRATIONS

FIG.	PAGE
1. Window of the Operating Theatre, King's College Hospital	4
2. A Nernst Projection Lamp	5
3. Lang's Eye Speculum	8
4. Undine for washing out the Conjunctival Sac	9
5. Cataract Extraction	10
6. Sympathetic Ophthalmia	11
7. Cystoid Scar after Iridectomy for Glaucoma	11
8. An Eye Bandage	12
9. A Pressure Bandage	12
10. A Lens three weeks after Needling	14
11. Anatomy of the Anterior Segment of the Eye	15
12. Eye Speculum	17
13. Fixation Forceps	17
14. Secondary Cataract	19
15. Capsulotomy. <i>The method of incising the capsule</i>	20
16. Capsulotomy. <i>The method of dividing a dense band</i>	20
17. Iris Forceps	23
18. Iris Scissors	23
19. A Vectis	23
20. Pagenstecher's Spoon	23
21. Lens Extraction	24
22. The Knife entering the Anterior Chamber in Cataract Extraction	25
23. Making the Counter-puncture in Cataract Extraction	25
24. Incision and Iridectomy in Cataract Extraction	26
25. Opening the Capsule with Forceps in Cataract Extraction	27
26. Cataract Extraction. <i>Replacing the Iris</i>	28
27. Cataract Extraction. <i>The method of button-holing the Iris</i>	29
28. McKeown's Irrigation Apparatus for washing out the Anterior Chamber	30
29. Subconjunctival Extraction	33
30. Iridotomy	41
31. Iridotomy	41
32. Iridotomy by Ziegler's Method	42
33. Iridotomy by Ziegler's Method	43
34. Iridotomy by Ziegler's Method	43
35. Optical Iridectomy	44
36. Optical Iridectomy	45
37. Optical Iridectomy	46
38. The Normal Angle of the Anterior Chamber	47
39. The Angle of the Anterior Chamber from a Case of Recent Glaucoma	48

FIG.	PAGE
40. The Angle of the Chamber in a Case of Chronic Glaucoma	49
41. Iridectomy for Glaucoma	50
42. Iridectomy for Glaucoma	51
43. Iridectomy for Glaucoma	51
44. Iridectomy for Glaucoma	52
45. Iridectomy for Glaucoma	53
46. Prolapse of the Iris through a Punctured Wound of the Cornea	55
47. Elliott's Trephine	58
48. Trephining the Sclera. <i>Showing the position of the trephine opening</i>	59
49. Trephining the Sclera. <i>Showing the tissue removed</i>	59
50. Lagrange's Operation for the Production of a Cystoid Scar in Chronic Glaucoma	61
51. Lagrange's Operation for Chronic Glaucoma	61
52. Insertion of a Silk Drain into the Subretinal Space	65
53. Hollow Needle used for Paracentesis of the Anterior Chamber	66
54. Author's Chair for the Localisation of Foreign Bodies in the Eye by the X-rays	68
55. Small Electro-magnet for extracting Pieces of Steel from the Eye	70
56. Giant Electro-magnet	71
57. Electro-cautery	73
58. Tattooing Needles	75
59. Graddy's Forceps	77
60. Tenotomy	81
61. Tenotomy by the Open Method	82
62. Prince's Forceps for Advancement	84
63. Advancement by the Three-stitch Method	85
64. Enucleation	88
65. Mules's Operation. <i>First step</i>	90
66. Mules's Operation	90
67. Maxwell's Operation for Contracted Socket. <i>First step</i>	94
68. Maxwell's Operation. <i>Final step</i>	94
69. Canthorrhaphy	98
70. Harman's Operation for Ptosis	102
71. Panas' Operation for Ptosis	103
72. Ptosis Operation. Advancement of the Levator Palpebræ	104
73. Ptosis Operation. Advancement of the Levator Palpebræ	105
74. Treacher Collins's Entropion Forceps	108
75. Lid Clamp	109
76. Streatfeild's Entropion Operation	109
77. Arlt's Operation for Trichiasis	110
78. Snellen's Sutures	112
79. Fergus's Operation for Slight Ectropion of the Lower Lid	113
80. Modified Kuhnt's Operation for Severe Ectropion. <i>Second step</i>	114
81. Modified Kuhnt's Operation. <i>Fourth step</i>	114
82. Argyll Robertson's Operation for Ectropion. <i>Second step</i>	115
83. Argyll Robertson's Operation for Ectropion. <i>Final step</i>	115
84. V-Y Operation for Ectropion of the Lower Lid due to a Scar. <i>First step</i>	116
85. V-Y Operation for Ectropion. <i>Final step</i>	116
86. Denonvilliers' Operation for Ectropion of the Lower Lid. <i>First step</i>	117

FIG.	PAGE
87. Denonvilliers' Operation for Ectropion	117
88. Fricke's Operation	118
89. De Vincentiis' Operation to replace the Loss of the Medial Portion of the Lower Lid	120
90. De Vincentiis' Operation completed	120
91. Modified Dieffenbach's Operation to replace the Loss of the whole Lower Lid. <i>First step</i>	121
92. Modified Dieffenbach's Operation. <i>Third step</i>	121
93. Canaliculus Dilator	123
94. Canaliculus Knife	123
95. Lacrimal Syringe	124
96. Muller's Retractor for Excision of the Lacrimal Sac	127
97. Axenfeld's Retractor for Excision of the Lacrimal Sac	127
98. Excision of the Lacrimal Sac	128
99. Excision of the Lacrimal Sac	128
100. Excision of the Palpebral Portion of the Lacrimal Gland	130
101. Clar's Lamp	137
102. Gruber's Aural Speculum	138
103. Angular Spring Forceps	138
104. Examination of the Ear	139
105. Aural Forceps holding Cotton-wool	139
106. Milligan's Intratympanic Syringe	140
107. Neumann's Syringe for Subcutaneous Injection	143
108. Burkhardt-Merian's Aural Instrument	147
109. Crocodile Forceps	156
110. Imray's Scoop for extracting a Foreign Body	157
111. Aural Probe	164
112. Wilde's Aural Snare	164
113. Wilde's Snare being passed round an Aural Polypus	165
114. Wilde's Snare gripping the Neck of a Polypus	166
115. Polypus arising from the Attic Region	166
116. Anatomical Preparation of the Middle Ear	168
117. Paracentesis Knife held in position in the Hand	170
118. Tympanic Membrane showing Incision in Acute Suppuration of the Middle Ear	171
119. Line of Incision in Acute Suppuration of the Attic	171
120. Lines of Incisions in Intratympanic Operations	173
121. Cutting through Intratympanic Adhesions	175
122. Free Edge of Tympanic Membrane cut through	176
123. Sexton's Instrument	177
124. Method of using Siegle's Speculum	177
125. Division of Intratympanic Adhesion with Excision of Handle of Malleus	178
126. Schwartze's Tenotomy Knife	179
127. Lucae's Probe	182
128. To show Sites of Perforation in Attic Suppuration and Caries of the Ossicles	183
129. Removal of the Malleus by Wilde's Snare. <i>First position</i>	186
130. Removal of the Malleus by Wilde's Snare. <i>Second position</i>	186
131. Delstanche's Ring-knife	186

FIG.	PAGE
132. Removal of Malleus by Delstanche's Ring-knife	187
133. Ludewig's Incus Hook	188
134. Zeroni's Incus Hook	188
135. Removal of Incus by Zeroni's Hook	188
136. Pfau's Attic Punch-forceps	189
137. Removal of Lateral Attic-wall with Forceps	190
138. Diagrammatic Section to show Correct and Wrong Positions of Incus Hook	192
139. Eustachian Catheter	197
140. Passing the Eustachian Catheter	198
141. Passing the Eustachian Catheter	198
142. Passing the Eustachian Catheter	199
143. Passing the Eustachian Catheter	199
144. Author's Graduated Eustachian Bougie	202
145. Left Temporal Bone, showing Anatomy of the Middle Ear and Mastoid Process	207
146. Diagram showing Position of Skin Incisions in Post-aural Operations	213
147. Schwartz's Operation	214
148. Schwartz's Operation	216
149. Schwartz's Seeker	217
150. Schwartz's Operation completed	218
151. The 'Radical' Mastoid Operation	226
152. Stacke's Protector	227
153. The 'Radical' Mastoid Operation	228
154. Pfau's Curette for the Auditory Tube	229
155. The 'Radical' Mastoid Operation completed	229
156. Wolf's Operation	230
157. Stacke's Operation	231
158. Post-meatal Skin Flaps (<i>Author's method</i>)	233
159. Post-meatal Skin Flaps	234
160. Closure of Wound after 'Radical' Mastoid Operation	235
161. Körner's Post-meatal Flap	236
162. Panse's Post-meatal Flap	236
163. Stacke's Post-meatal Flap	236
164. Skin-grafting of Mastoid Wound Cavity after Operation	240
165. Ballance's 'Stopper' for pushing in the Graft	240
166. Pipette for sucking Air and Fluid from beneath the Graft	241
167. Skin-grafting of Mastoid Wound Cavity after Operation	241
168. Skin-grafting of Mastoid Wound Cavity after Operation	242
169. Posterior Portion of Skin Graft covering Outer Surface of Wound Cavity	242
170. Operation upon the Labyrinth	259
171. Extirpation of the Labyrinth	260
172. Diagrams to illustrate the Areas concerned in A, Double Vestibulotomy ; and B, Inferior Vestibulotomy with partial removal of the Cochlea	261
173. Intracranial Division of the Acoustic Nerve. <i>First stage</i>	266
174. Intracranial Division of the Acoustic Nerve. <i>Second and third stages</i>	267
175. Method of Removal of Bone by the Forceps	275
176. Haynes's Operation. The Position of the Skin Incision	279
177. Haynes's Operation. The Trephine Opening and the Grooves cut into the Foramen Magnum	280

FIG.	PAGE
178. Haynes's Operation. The Incision through the Dura Mater with exposure of the Arachnoid	280
179. Haynes's Operation. Completion of Operation; the Arachnoid has been divided and the Cisterna Magna opened	280
180. Diagram to show the usual Points at which the Transverse Sinus is primarily infected	287
181. The Transverse Sinus exposed and opened	289
182. Incision for Exposure of the Jugular Vein	293
183. Exposure of the Jugular Vein high up	294
184. Ligature of the Jugular Vein low down in the Neck	295
185. Free Exposure of the Transverse Sinus, which has been incised, with Ligature of the Jugular Vein	296
186. Topography of the Auditory Region of the Skull	308
187. Exploration for a Temporo-sphenoidal Abscess	309
188. Exploration for a Cerebellar Abscess	314
189. Skiagram showing a Tumour of the Larynx	322
190. Horsford's Instrument for transfixing the Epiglottis	324
191. Multiple Papillomata of the Larynx	326
192. Tube-spatulæ used for Laryngoscopy	327
193. Direct Examination of the Larynx by Bruenings' Counter-pressure Method	329
194. Intrinsic Tumour of the Larynx	334
195. Extrinsic Tumour of the Larynx	334
196. Thyrotomy	337
197. Total Laryngectomy	345
198. Total Laryngectomy. Gluck's Method	347
199. Modified von Bruns's Phonation Tube	355
200. Infrathyreoid Laryngotomy	357
201. Instruments for Laryngotomy	358
202. Laryngotomy Canula fitted with Inner Tube	359
203. Kuhn's Peroral Intubation Apparatus	362
204. Intratracheal Apparatus of Boyle and Gask	363
205. Skiagram showing an Angular Tracheotomy Tube in the Trachea	365
206. Anatomy of the Larynx and Trachea and the Position of Incisions for the Operations in this Region	371
207. Tubes for Tracheotomy	374
208. Trachea showing Ulceration caused by a Badly Fitting Tube	384
209. Stenosis following Tracheotomy	386
210. Tubes used in the Treatment of Stenosis of the Larynx	387
211. Trachea showing Ulceration into the Innominate Artery after Tracheotomy	388
212. Aneurysm of the Aorta perforating the Trachea	389
213. Sarcoma of the Trachea	394
214. Instruments for Intubation of the Larynx	400
215. Skiagram of Normal Bronchial Tree	407
216. Instruments for Bronchoscopy	409
217. Instruments for Bronchoscopy	410
218. Upper Bronchoscopy with the Patient in the Dorsal Position	412
219. Lower Bronchoscopy with the Patient in the Dorsal Position	413

FIG.	PAGE
220. Laryngoscope Lamp	418
221. Clar's Electric Light	419
222. Frontal Search-light	419
223. Meyer's hollow Vulcanite Nasal Splint	430
224. Krause's Trocar and Canula	431
225. Nasal Punch-forceps	431
226. Post-nasal Forceps	432
227. Nasal Dressing Forceps	433
228. First Step in removing the Anterior End of the Inferior Concha, which is seen to have undergone Polypoid Degeneration	435
229. Nasal Scissors	436
230. Amputation of the Posterior End of the Inferior Concha	438
231. Nasal Spokeshave	439
232. First Step in the Removal of the Anterior End of the Middle Concha	441
233. Second Step in the Removal of the Anterior End of the Middle Concha	441
234. Cresswell Baber's Nasal Saw	445
235. The Gleason-Watson Operation for Deformity of the Septum	447
236. Asch's Cutting Scissors	448
237. Lake's Rubber Splint	448
238. Bayonet Knife	452
239. Incision for Submucous Resection of the Septum	452
240. Making the Incision from the Convex Side in Submucous Resection of the Septum	453
241. Dull-edged Detacher	453
242. Denudation of the Septum in Submucous Resection	454
243. Complete Denudation of the Deviated Septum	454
244. Ballenger's Swivel Septum Knife	455
245. The Method of employing Ballenger's Swivel Septum Knife	455
246. Submucous Resection of the Septum	456
247. Submucous Resection of the Septum	457
248. Submucous Resection of the Septum	457
249. Semi-diagrammatic Transverse Section of the Nose	459
250. Operation for Perforation of the Septum	460
251. Nasal Snare	462
252. Luc's Nasal Forceps	465
253. Tongue Clip	466
254. Incisions for Lateral Rhinotomy (Moure's Operation)	468
255. The Area of Bone removed in Lateral Rhinotomy	469
256. Lateral Rhinotomy	470
257. Rouge's Operation. <i>First stage</i>	472
258. Rouge's Operation. <i>Second stage</i>	473
259. Catheterizing the Maxillary Sinus	475
260. Lichtwitz's and Moritz Schmidt's Antrum Needles	476
261. Puncturing the Maxillary Sinus	476
262. Maxillary Sinus Drills	477
263. Solid Rubber Obturators	477
264. Maxillary Sinus Nozzle	477
265. Washing out the Maxillary Sinus from an Alveolar Opening	478
266. The Incision in the Caldwell-Luc Operation upon the Maxillary Sinus	480

LIST OF ILLUSTRATIONS

xxiii

FIG.	PAGE
267. The Caldwell-Luc Operation upon the Maxillary Sinus	481
268. Opening the Maxillary Sinus from the Nose	482
269. Ostrone's Punch-forceps	483
270. The Opening into the Maxillary Sinus from the Inferior Meatus of the Nose	484
271. Denker's Operation	485
272. Catheterizing the Frontal Sinus	488
273. Radiograph to show the Value of the Röntgen Rays	489
274. Radiograph showing Canula in the Frontal Sinus	490
275. Killian's Operation upon the Frontal Sinus	492
276. Killian's Operation upon the Frontal Sinus	493
277. Periosteal Elevators	494
278. Killian's Triangular Curved Chisel	494
279. Citelli's Bone-forceps	495
280. Hajek's Bone-forceps	495
281. Killian's Operation upon the Frontal Sinus	496
282. Radiograph of the Sphenoidal Sinus	503
283. Radiograph of the Sphenoidal Sinus	504
284. Catheterizing the Sphenoidal Sinus	505
285. Killian's Long Nasal Speculum	506
286. Radiograph showing a Probe in the Sphenoidal Sinus	507
287. Sphenoidal Punch-forceps	508
288. Adenoid Curette	517
289. The Removal of Naso-pharyngeal Adenoids	517
290. Removal of Naso-pharyngeal Adenoids	518

SECTION I
OPHTHALMIC OPERATIONS

BY

M. S. MAYOU, F.R.C.S. (Eng.)

Surgeon, Central London Ophthalmic Hospital;
Ophthalmic Surgeon, Bolingbroke Hospital

CHAPTER I

GENERAL CONSIDERATIONS APPLICABLE TO OPERATIONS UPON THE EYE

OPERATIONS upon the eye differ so widely from general surgical operations that it is necessary to say something of the preparations for them before passing on to their actual performance. Although not formidable in themselves, they require great accuracy and presence of mind ; slight mistakes, such as too small an incision, may cost the patient his sight, which sometimes may be almost more important than life itself.

Most intra-ocular operations are performed without general anæsthesia ; it is therefore important that the patient should be given confidence by talking to him during the operation, so that he may follow the instructions of the surgeon during its performance ; loss of self-control on the part of the patient, movement of the head, screwing up of the eyes, &c., may lead to disastrous results, however well performed the operation itself may be.

GENERAL PRELIMINARIES TO AN OPERATION

It is of the utmost importance for the success of intra-ocular operations, especially in old people, that they should be thoroughly examined beforehand. One of the chief dangers of cataract extraction is irido-cyclitis, which is frequently brought on by auto-infection as the result of intestinal toxæmia. As a routine the teeth should always be removed if pyorrhœa alveolaris is present. Examination of the urine for indican should also be undertaken. Examination of the urine is also important in cases of cataract, as not infrequently this disease is associated with diabetes, and it is often advisable to treat the general condition before operation.

The bowels should be opened by an aperient the night before the operation, as it is desirable to keep them confined for the first two days afterwards, so as to avoid straining. During the first week after a major operation, when the patient is confined to bed, they should be evacuated in the supine position.

The best time for operating, if possible, is the morning, as the patient has had a night's rest and is less likely to lose self-control. Usually there is some pain after the cocaine has gone off, and the patient is better able to stand it during the daytime. In old people the spring or autumn is

the best time for operating, as they are then less liable to suffer from chest mischief as the result of confinement to bed.

Anæsthetics. General anæsthesia should be induced in all patients with congested eyes, in small children, patients who are deaf, and those who show a want of self-control. Chloroform should be used for all

FIG. 1. WINDOW OF THE OPERATING THEATRE, KING'S COLLEGE HOSPITAL. The windows are fitted with outside blinds so that either can be used separately, or the surgeon may stand in the angle and operate with his back to the light. A recess beneath the window allows the patient's face to be brought close to the light on dark days. The ceiling should be blackened so as to avoid corneal reflection.

intra-ocular operations, and should be given to the full surgical degree. It should be given on a towel or an inverted mask specially made for the purpose, a Junker's inhaler being used during the time the actual operation is being performed. As the surgeon usually stands at the head of the patient, the anæsthetist should stand on the side away from the eye being operated on. The local use of cocaine in addition to general

anæsthesia is indicated when operating on patients to whom it is advisable to give as little anæsthetic as possible.

Local anæsthesia is obtained by the use of a 4% solution of cocaine instilled four or five times before the operation at intervals of three minutes ; a drop of the solution should also be instilled into the eye

FIG. 2. A NERNST PROJECTION LAMP.

which is not being operated on, to prevent an accidental reflex stimulation of the conjunctiva and screwing up of the eyes. Adrenalin (1-1,000) may be used in conjunction with the cocaine ; it is especially useful in squint operations, as it lessens the hæmorrhage. For hypodermic injections novocaine and adrenalin are the most satisfactory. Under ordinary circumstances the only pain felt during an intra-ocular operation is during removal of the iris ; this is obviated to a great extent by

instilling the cocaine at least 15 minutes before the operation is performed, so as to allow time for its diffusion into the anterior chamber. The patient should be warned when to expect the pain, so that he may not move; his self-control may be tested beforehand by pricking the nose with a pin.

The theatre. The theatre should possess, as far as possible, all the modern improvements found in an up-to-date general surgical operating room. The light should proceed from a single large window, which, if possible, should face the north. *The window* should consist of a single pane of glass or of two panes forming the angle of the theatre; it should begin about 5 feet from the floor and should extend to the ceiling (Fig. 1). The advantage of an angular window is that it allows the operator to stand with his back to the light in the angle, and so enables onlookers to see. No top light should be allowed, as it produces a corneal reflection which may prevent the operator from seeing the position of his knife in the anterior chamber. Beneath the window there should be a recess for the end of the operating table, so that the patient's face can be brought close to the window if necessary (Fig. 1). This recess is formed by building the main wall of the theatre further out than the window, which has to be supported by a transverse girder.

The window should be fitted with outside blinds so that the theatre can be easily darkened for the operations, such as capsulotomy, which require the use of artificial light. The best artificial light is a Nernst projection lamp fitted to a standard, which is fixed to a solid movable base which stands on the floor of the operating theatre. Failing this, a single powerful lamp with a ground-glass globe, placed in front of the patient, will serve, the rays of light being brought to a focus on the eye by means of a large convex lens of about +10 D.

For *squint operations* it is desirable to have a light fixed to the ceiling, directly over the head of the operating table, for testing the position of the eyes either by the reflection of the light from the surface of the cornea or by the Maddox rod test.

The operating table should be provided with a means of adjusting its height and the position of the head-piece, so that the patient's head can be brought to about the level of the operator's elbows when the latter is standing upright with his arms at his side.

After operation the patient should be warned to lie still and not to strain in any way; he should be carried to bed and should lie on his back if possible. If a patient cannot sleep on his back it is better that he should lie on the sound side than be without rest. A length of bandage should be fastened round the wrists of each hand which is passed behind the back, so as to prevent the hand being put up to the eye during sleep. After major operations, such as those for cataract, the patient

is confined to bed for one week, during the first four days of which the head should not be raised from the pillow ; but old patients with a tendency to bronchitis or hypostatic pneumonia must be propped up in bed and allowed to get up earlier : in these patients it is better to perform the operation in the summer if possible. In old people and patients with a tendency to melancholia the mental condition must be carefully watched, as frequently they cannot stand the confinement to bed and darkness. In squint operations both eyes should be tied up for at least a week and should be simultaneously liberated.

LOCAL PREPARATION OF THE PATIENT

When operating upon the eye, a surgeon has to face the great difficulty that he is operating in an area which is not always aseptic, since it is practically impossible to render the conjunctival sac sterile. At the same time, the conjunctiva has been shown to be sterile in health in 25% of cases, pyogenic organisms (principally the staphylococcus albus) being found only in 15% ; but, although these are usually not of a very virulent character, they are by far the most frequent cause of sepsis ; ten cases of suppuration after operation which the author has examined were all due to this organism. After the methods of purification given below, this percentage is considerably reduced, so that, if due precautions are taken, the risk of sepsis is comparatively small. On the other hand, if conjunctivitis or lacrimal obstruction be present, the risks are enormously increased, especially in the latter condition owing to the frequent presence of the pneumococcus in the discharge, unless special precautions are taken. It is, therefore, of the utmost importance that every case should be examined for lacrimal obstruction before operation. Care should be taken also to see that there is no purulent discharge from the nose or any septic sores about the face, or pyorrhœa alveolaris present.

Sepsis after intra-ocular operations manifests itself in one of two forms : either by suppuration, which usually ends in a rapid and complete destruction of the eye (panophthalmitis), or more rarely in less virulent cases by recurrent attacks of hypopyon associated with acute irido-cyclitis ; or by a plastic irido-cyclitis, which may lead to slow disorganization of the eye, with always the possibility of destruction of the other eye by sympathetic cyclitis (sympathetic ophthalmia). Although these conditions are comparatively rare, owing to the improvement in modern aseptic and antiseptic methods, every surgeon of experience will meet with these disastrous complications. Immunization with vaccine should be carried out before major intra-ocular operations are performed

in cases where it is doubtful whether the conjunctiva can be rendered moderately aseptic. In all cases of cataract extraction a careful bacteriological examination by smear preparations and cultures should be made.

The methods of purifying the eye before operation. Four nights before the operation the eye should be bandaged, and examined in the morning for conjunctival discharge. If this be absent, cultivations should be made from the conjunctival sac, and if any organism more virulent than a staphylococcus albus be found the operation should be postponed until the conjunctival condition has improved. The conjunctiva for three days prior to the operation should be washed out six times in the twenty-four hours with boric lotion or 1-6,000 perchloride of mercury. It will then be found practically sterile. In needling operations, the point of

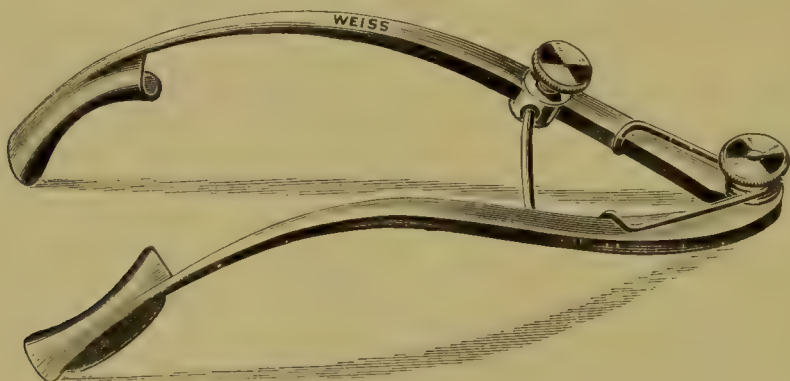

FIG. 3. LANG'S EYE SPECULUM. Designed to hold the lashes away from the field of operation.

entry of the needle through the conjunctiva should be touched with a probe which has been dipped in 'pure carbolic', so as to ensure that no organisms are carried in with the needle. In the event of the case being extremely urgent, the conjunctiva should be swabbed over with nitrate of silver (10 gr. to the oz.) immediately before the operation; some surgeons prefer 1-2,000 perchloride of mercury. If lacrimal obstruction be present, the sac should be thoroughly washed out with boric lotion and protargol (10%) injected. The canaliculi may be temporarily occluded by ligature. If the lashes be very long they should be cut short. Epilation is performed by some Continental surgeons, but is not practised in this country. Various forms of specula are made to keep the lashes out of the field of operation; of these, a modification of Lang's is perhaps the best (Fig. 3).

An hour previous to the operation the lids should be thoroughly cleansed with soap and water, followed by 1-2,000 solution of perchloride

of mercury, special attention being paid to the lid margins and lashes. The conjunctival sac should be washed out with boric lotion and a pad of cyanide gauze applied over the closed lid.

GENERAL CONSIDERATIONS AS TO MAKING AND HEALING OF WOUNDS IN THE GLOBE

It has already been pointed out that the great danger in intra-ocular operations is sepsis. It is the aim and object of every ophthalmic surgeon to make such wounds into the globe as will become rapidly shut off from the conjunctival sac. Delay in the healing tends to the formation of a fistulous opening into the globe. This aperture in the continuity of the globe may lead either directly on to the surface or beneath the conjunctiva, subsequent inflammation in which may spread to the interior of the eye.

Cocaine and other solutions used at the time and subsequently to operation should be sterilized. To ensure this, the solutions should either be boiled immediately before use, or put up in drop-bottles made in one piece with a long tapering neck, which is sealed off, and can be broken immediately before use. These bottles can be kept in an aseptic solution so as not to soil the hands of the surgeon.

The hands of the surgeon are purified. Thin rubber gloves should be worn where sutures are to be tied, as in an advancement. Sterilized overalls and a mouth mask should be worn. The latter is important, as the surgeon should talk to the patient to give him confidence during the operation. After the dressings have been removed, the patient's head and the area surrounding the operation are covered with sterilized towels. In operations such as advancement, where sutures are used, it is desirable that the face should be covered with sterile muslin, with a hole cut in it for the eye, so as to prevent the sutures being contaminated from the skin of the face. The eyelids are again washed in 1-2,000 perchloride of mercury lotion, and the conjunctival sac is washed out with a strong stream of boric lotion or normal saline by means of a sterilized irrigator or an undine (Fig. 4), which has been kept in a bowl of lotion.

Instruments. Non-cutting instruments are boiled for 15 minutes in distilled water, placed in a tray without lotion or on sterile lint, as this excludes infection from the surgeon's hands due to the lotion running off them on to the instrument. Failing distilled water, a small quantity

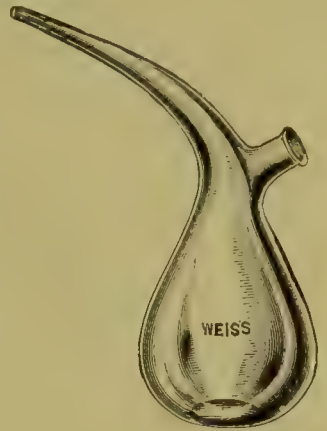

FIG. 4. UNDINE FOR WASHING OUT THE CONJUNCTIVAL SAC.

of soda may be added to the water used for boiling, but this has the disadvantage that a deposit is liable to form on the instruments. This may be obviated to a certain extent by not placing them in the solution until it is boiling. Cutting instruments should be sterilized by dipping them in liquefied carbolic acid (crystals dissolved by heating with 10% of water) for half a minute immediately prior to use and then into absolute alcohol to remove the acid; they are then placed in the tray. The greatest care should be taken to see that cutting instruments and needles do not touch the side of the dish. The edges and points should always be carefully tested immediately before sterilization on a drum

covered with fine kid specially made for the purpose. The points should pass through the drum by the weight of the instrument held flat on the open palm; the cutting edge should also be tested. Scissors are best tested by cutting wet cigarette paper, special care being taken to see that the edges are good near the points. Immediately after operation the instruments should be boiled, and dried whilst hot in order to prevent rust.

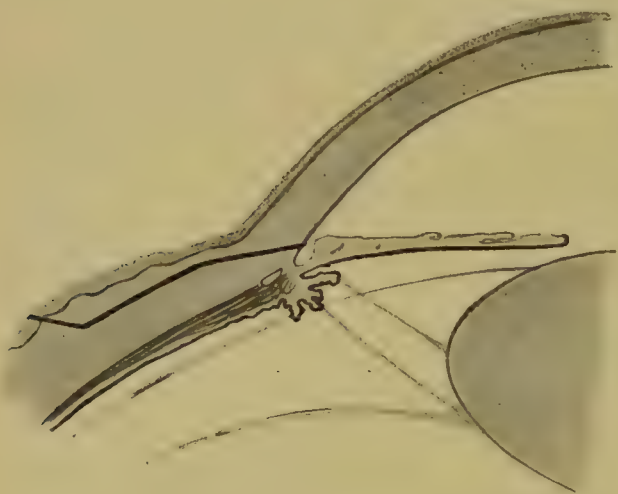

FIG. 5. CATARACT EXTRACTION. The drawing shows the line of incision. Note the conjunctival flap.

The direction of an incision into the globe should be as oblique as is consistent with the object of the operation, so as to allow larger healing surfaces to come into apposition. With this object in view it is desirable that a conjunctival flap should be formed to all wounds wherever possible (Fig. 5). Further, owing to the extreme vascularity of the conjunctiva, as has been shown elsewhere,¹ wounds in it become firmly united after 48 hours. As a rule sutures are best avoided and are seldom required.

Position of the incisions. Corneal incisions are to be avoided, if possible, for the following reasons: firstly, the cornea being free from blood-vessels heals comparatively slowly; secondly, the wound is liable to become fistulous owing to the rapidity with which the epithelium grows down the side of the wound. On the other hand, incisions situated from 3 to 6 millimetres behind the limbus are liable to injure the ciliary

¹ Mayou, *Hunterian Lectures*, 1905.

body, and, in addition to irido-cyclitis being set up by the trauma, the iris or ciliary body will prolapse into the wound and prevent the union of its edges, with the result that sepsis may spread into the globe along the prolapsed portion of the uveal tract and set up an irido-cyclitis which may not only ruin the eye affected, but may also cause a sympathetic irido-cyclitis in the other eye (Fig. 6).

The site of election of an incision into the anterior part of the globe is therefore about 1 millimetre behind the limbus; that is to say, as near the cornea as is consistent with obtaining a good conjunctival flap to cover the wound in the globe (Fig. 5). When possible it is advisable to make all incisions in an upward direction for the following reasons: They are more easily performed; any deformities, such as an iridectomy, are hidden by the upper lid; more perfect rest is obtained, as the wound is not exposed in the palpebral aperture, the eye being turned upwards when the lids are closed. Further, the upper portion of the conjunctival sac is more aseptic than the lower.

The immediate danger of the passage of a knife into the anterior chamber of the eye is the wounding of the lens. To avoid this the point of the knife should be always kept superficial to the iris if a clear

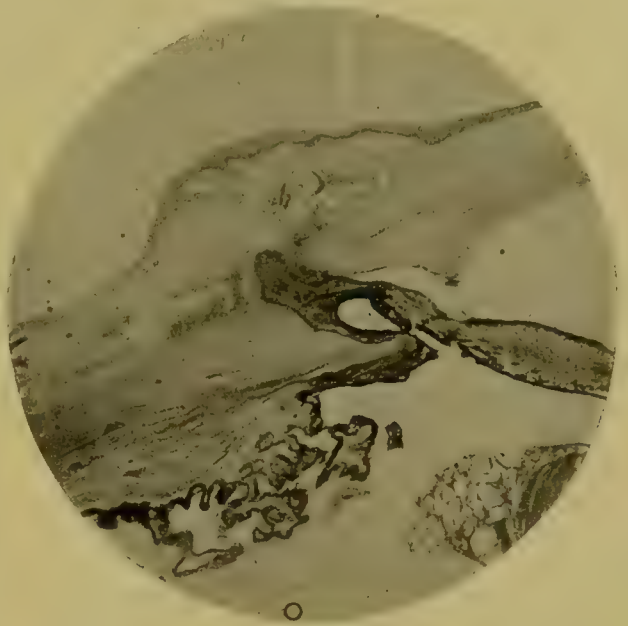

FIG. 6. SYMPATHETIC OPHTHALMIA. The exciting eye of a case following cataract extraction. The section shows the incarceration of the iris in the wound.



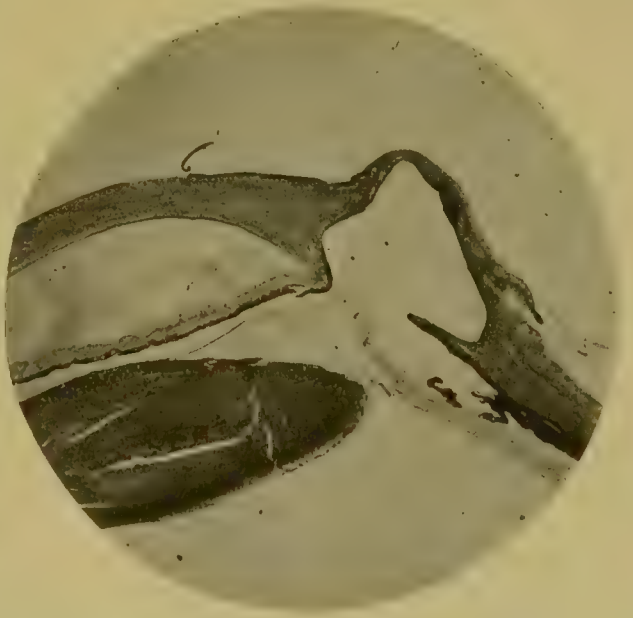

FIG. 7. CYSTOID SCAR AFTER IRIDECTOMY FOR GLAUCOMA.

lens be present in the eye. After operation the chief danger is prolapse of the iris into the wound. This is best avoided at the time of operation by carefully replacing the iris with the spatula at the end of the operation, but unfortunately prolapse not infrequently occurs during the first few days owing to the re-accumulation of the aqueous in the anterior chamber and its sudden escape through the imperfectly healed wound, as the result of straining or of some movement on the part of the patient; the iris may be carried into the wound with the escaping aqueous, and a fistulous opening or a scar may form subsequently (Fig. 7).

The less manipulation used consistent with the object of the operation the less likelihood is there of cyclitis following it. All instruments



FIG. 8. AN EYE BANDAGE. The first turn, A, encircles the head and is fixed with a pin. This portion of the bandage can be put on before the operation and obviates movement of the head. The turn B is then brought up below the ear and fixed with pins.



FIG. 9. A PRESSURE BANDAGE. The first turn of a $1\frac{1}{2}$ -inch bandage encircles the head. It is then carried beneath the ear and over the head in a figure-of-eight. The final turn goes round the head and is fixed by a pin at the point of crossing of the previous turns.

should be held lightly in the fingers, which should be as far as possible responsible for the fine manipulation required. The part of the hand not actually holding the instrument should be steadied on the face before the instrument is brought in contact with the eye.

When more than one operation has to be performed on the same eye it is desirable that all ciliary injection after the first operation should have disappeared before the second is undertaken.

Dressings. A pad of sterilized wool or gamgee next the closed eyelid, held in position by a bandage, is all that is necessary.

Bandaging. The bandage is started on the forehead over the affected eye and is carried in a direction away from the eye to be covered. A

complete turn is made to encircle the head and is fixed with a pin. The bandage is then brought up beneath the ear and over the eye and fixed with pins on the forehead (Fig. 8). When absolute rest is desired, it is necessary to bandage both eyes. After intra-ocular operations this is desirable for the first three days. When pressure is desired, a figure-of-eight bandage should be used (Fig. 9). A useful bandage (Moorfields bandage) for occlusion of both eyes is made from stockinette, which fits closely over the eyes and nose and is fastened with tapes.

The dressings should not be disturbed for at least 24 hours. The lids are then cleansed with 1-6,000 perchloride of mercury lotion, and the lower one is pulled down so as to allow the escape of tears and to see if any discharge be present. The upper lid should not be touched. If no discharge be present the eye is re-dressed. If discharge be present the conjunctival sac should be washed out carefully with boric lotion. Most wounds with conjunctival flaps are shut off in 48 hours, after which time it is advisable to wash out the conjunctival sac twice a day with boric lotion. Great care should be taken to see that no undue pressure is made on the globe. The patient should be warned not to screw up the eyes or strain whilst the dressing is being performed.

CHAPTER II

OPERATIONS UPON THE LENS

Surgical anatomy. The lens consists of fibres which are developed from cells originating in an inclusion of the foetal ectoderm. A normal lens is surrounded by a capsule, the anterior half of which is lined with a single layer of epithelial cells on its inner surface. In foetal life the cells which line the posterior half of the capsule go to form the lens fibres, so that after birth the lens capsule is lined by cells only on its anterior surface. The lens capsule, which is deposited from the epithelial cells lining it, consists of a highly elastic membrane; small wounds in its continuity, therefore, gape widely. Throughout life the cells lining

the capsule continue to become new lens fibres, but at the same time the bulk of the lens does not increase markedly. This is due to the fact that the lens fibres become more closely packed together and lose some of their watery constituents (sclerosis). The older central part of the lens is the first to undergo this process, with the result that a

FIG. 10. A LENS THREE WEEKS AFTER NEEDLING. The section shows the swelling and breaking up of the lens in the anterior chamber. The iris has become adherent to the needle puncture.

definite hard nucleus is found in the lenses of people about the age of thirty to thirty-five and upwards.

Chemically the lens fibres are composed of crystallin, which is closely allied to a serum globulin and is therefore soluble in salt solution. When the lens capsule has been opened, by operation or accident, the saline aqueous is admitted to the lens, which becomes opaque, swells up, and is gradually absorbed (Fig. 10). In those under the age of thirty, therefore, a simple incision into the capsule is all that is required to cause it to be absorbed. But, as has already been pointed out, the lens develops a hard nucleus after that age and will not then be absorbed

satisfactorily by simply opening its capsule ; to remove it, as is done in senile cataract, the hard nucleus must be extracted from the eye.

The lens is held in position by the suspensory ligament, which consists of interlacing fibres attached on the one hand to the ciliary process

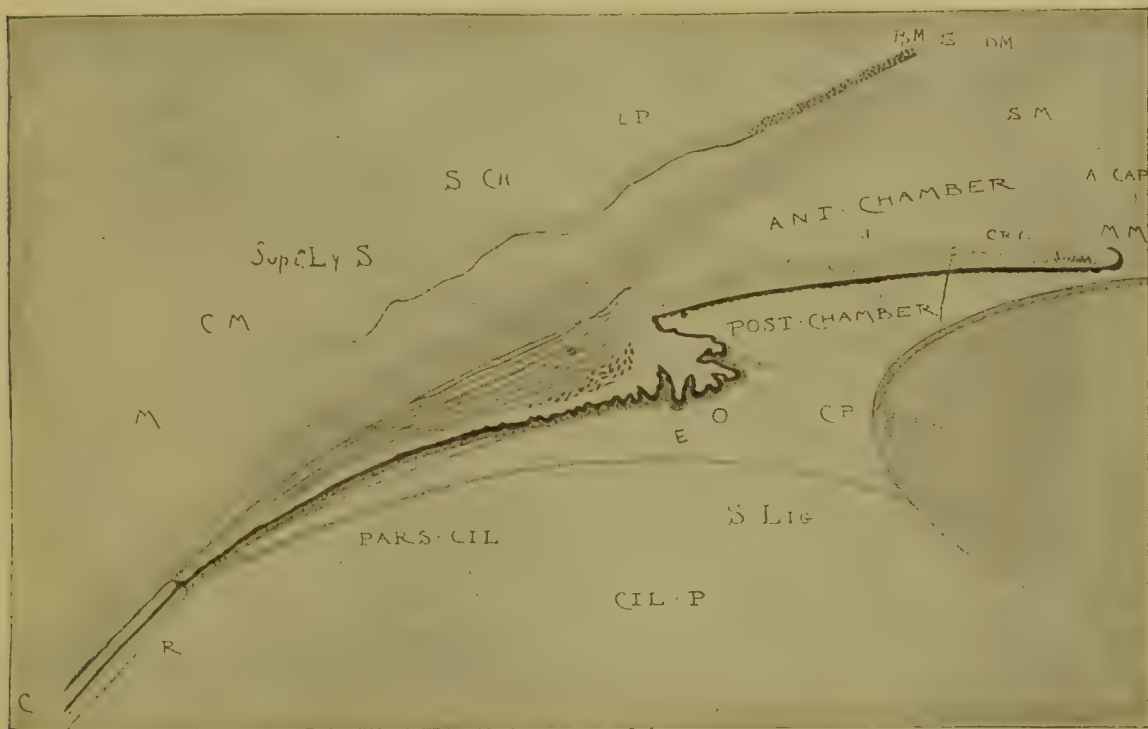

FIG. II. ANATOMY OF THE ANTERIOR SEGMENT OF THE EYE.

CIL. P. Ciliary process.

S. Ch. Venous sinus of the sclera.

L. P. Lig. pectinatum, between the fibres of which are the spaces of the angle of the iris.

SUP. C. LY. S. Suprachorioid lymph-space which extends backwards between the chorioid and sclera.

M. Meridional portion } of the ciliary muscle.
C. M. Circular portion }

O. Circulus arteriosus.

S. Lig. Suspensory ligament of the lens.

E. Epithelium covering the ciliary process.

PARS CIL. Pars ciliaris retinae. Pars plana of the ciliary body.

R. The retina. } The junction of these with the pars plana is known as the
C. The chorioid. } ora serrata.

J. Iris.

S. M. Sphincter muscle.

CRY. Crypt.

M. M. Pigment epithelium.

S. Cornea. Substantia propria.

B. M. Anterior elastic lamina of the cornea.

D. M. Posterior elastic lamina.

A. CAP. Anterior capsule of the lens.

C. P. Spatia zonularia (Canal of Petit).

and on the other to the capsule at the lenticular margins (Fig. II). Pro-lapse of the vitreous after cataract extraction is prevented by the in-tegrity of this ligament and the posterior capsule of the lens, together

with the hyaloid membrane of the vitreous. The tension on the fibres of the suspensory ligament, in addition to keeping the lens in its place, also exercises traction on the lens capsule. In dislocated lenses there is a gap in the suspensory ligament either as the result of injury or of congenital malformation; when such cases require operation there is some difficulty in producing a sufficient gap in the capsule to promote their absorption, owing to the mobility of the lens and the want of traction on the incision in the capsule.

DISCISSION OR NEEDLING

Discission of the lens has for its object the tearing open of the anterior capsule, so that the lens substance may be broken up and absorbed.

Indications. This operation will be required :

(i) **For cataract in patients under the age of about thirty.** The forms of cataract for which these operations are usually performed are (i) *complete congenital cataract*, in which the whole lens is opaque and consists of little more than a shrunken capsule which may have to be extracted if discission is unsuccessful; (ii) *lamellar cataract*, of sufficient density to interfere seriously with vision; (iii) *posterior polar cataract* in rare instances; (iv) *traumatic cataract*, to complete the absorption of the lens by breaking up its fibres.

Before operating on any form of cataract the following facts must be ascertained as far as possible :

(a) *Vision.* It must be remembered that in children a defective eye, retaining the power of accommodation, is often more useful than an eye which sees better but has to wear different glasses for different distances. Vision must be reduced to less than $\frac{6}{18}$ in both eyes after correction with glasses before the operation should be undertaken. In rare cases, in children, and in traumatic cataract where the cataract is very dense and confined to one eye, it may be removed partly to improve the personal appearance and partly to enable the patient to see large objects.

An eye without a lens (aphakia) will not work with an eye with a lens even if the former be corrected with glasses.

If the patient be unable to see letters, he should have a ready and quick perception of light, no cataract, however dense, being sufficient to prevent this.

(b) A patient should have a good *projection of light*; that is to say, he should be able to locate the light when thrown into the eye with a mirror whatever direction it comes from. Children generally turn the

head towards the light, provided that they can see it and that the eye is not defective from other causes.

(c) Note whether *the pupils* are equal and active. In children most useful information can often be obtained as to the condition of the fundus by means of the pupil, which often will not react when the patient is unable to appreciate light.

(d) *The condition of the fundus of the other eye*, if observable, should be taken into account, as many diseases of the fundus, such as chorioiditis and myopia, are bilateral, and would influence the prognosis considerably.

(e) *The lacrimal sac* and conjunctiva should be free from all signs of inflammation.

FIG. 12. EYE SPECULUM.



FIG. 13. FIXATION FORCEPS.

(ii) **For the removal of a lens for high myopia.** In selected cases, operation gives very satisfactory results with great improvement of vision ; indeed, full normal distance vision has been obtained without glasses. The operation, however, is only justifiable under certain circumstances, the chief of which are :

- (a) The amount of myopia should exceed 18 D.
- (b) Distance vision should be defective—less than $\frac{6}{18}$ with glasses.
- (c) Ophthalmoscopically the macular region should be sound.
- (d) Binocular vision should be absent.
- (e) The patients should be children or young adults.
- (f) If there is some serious reason why the patient is unable to wear glasses.

In emmetropia, if the lens be removed, a glass of + 11 D. has to be placed

before the eye for distance vision and + 14 D. for near vision. It is impossible to predict the exact amount of correction of myopia which will be produced by the removal of the lens, owing to the surgeon's inability to estimate the refractive power of the lens associated with the distortion of the posterior pole of the globe. Usually a patient with about 22 D. of myopia is rendered emmetropic by the operation.

There are two main objections which have been raised to the operation: first, that there is a slight risk of septic infection, sympathetic ophthalmia even having been known to occur; secondly, that retinal detachment seems rather more common after operation than in ordinary myopia of the same degree. As a rule it is only advisable to perform the operation on one eye, the patient using the other for reading purposes, but under certain circumstances, as when the operation has been successful for a considerable period of time, it would be justifiable to perform it on the other eye. The operation should never be performed on patients having only one eye.

Instruments. Speculum (Fig. 12), fixation forceps (Fig. 13), dissection needle.

Operation. *First step.* The operation is best performed by artificial light. The pupil having been dilated with atropine and the eye anæsthetized with cocaine (a general anæsthetic being necessary, however, for young children), the speculum is inserted by first drawing up the upper lid, making the patient look down, and inserting the top blade, and then drawing down the lower lid, making the patient look up, and inserting the lower blade. The speculum is opened to its full width without undue strain on the canthus and is kept in position by tightening the screw. The eye is steadied by fixation forceps held in the left hand, which grasp the conjunctiva as close to the cornea as possible directly opposite to the spot at which the puncture is to be made; the puncture is made directly behind the limbus and the needle is passed into the anterior chamber.

Second step. Using the shaft of the needle lying in the cornea as a fulcrum on which to rotate the needle, an incision is made in the anterior capsule of the lens, and the lens fibres are broken up by a stirring movement. The needle is then rapidly withdrawn in the same plane in which it was inserted so as to avoid making a cruciform incision in the cornea with the spear-like end and thereby losing the aqueous. The best way to make sure of this is to mark one side of the handle so that it may be inserted and withdrawn in the same position. A pad and bandage are then applied.

After-treatment. The pupil should be kept dilated subsequently by the use of atropine twice a day until the lens has become absorbed.

The bandage may be removed about the fourth day and dark glasses worn.

The effect of the operation on the lens varies considerably. It may swell up so rapidly that the tension of the eye becomes increased, in which case an evacuation may have to be performed; in other cases, especially in the case of a patient with high myopia, several needlings may be required before absorption is complete.

CAPSULOTOMY

Capsulotomy is the division of the opaque capsular membrane left after a cataract has been removed.

Indications. After a cataract has been removed, either by discission or extraction, an opaque membrane is usually left. This is due to the proliferation of the cells in the anterior capsule of the lens while attempting to lay down new lens fibres.

Although the posterior capsule is clear and free from cells, those from the anterior capsule may spread to it and so render it opaque. A fibrinous exudate may also organize and help to thicken the membrane



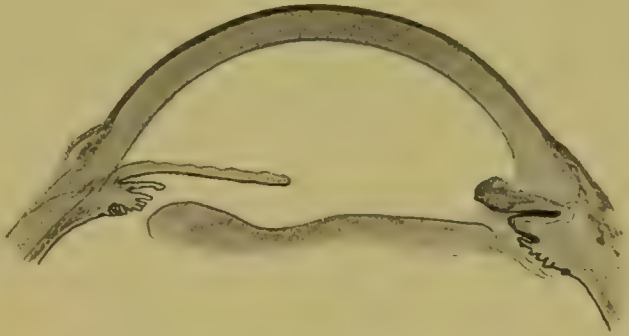

FIG. 14. SECONDARY CATARACT. Opaque capsule after cataract extraction.

(Fig. 14). For these reasons and also because the soft matter may not have absorbed entirely, it is not advisable to operate too soon after a cataract has been removed. There should be at least six weeks' interval after an extraction has been performed. A few surgeons operate earlier than this, the idea being that the membrane is then softer and more easily divided.

Although the operation of discission for after-cataract (capsulotomy) is simple, it is not to be undertaken lightly. The patient's vision should be less than $\frac{6}{18}$. In former days the operation was looked upon as attended with as much risk as the extraction, owing to the frequency with which it was followed by inflammation. The reasons for this seem to have been want of proper antiseptic precautions, the passage of the needle through the non-vascular corneal tissue instead of through the conjunctiva, and also the use of a badly made needle, often resulting in prolapse of the vitreous into the wound. A proper discission needle should have sufficient width in its spear-like point to cut a hole large

enough to admit the shaft freely; hence needles which have been sharpened several times should be discarded. It need hardly be said that there should be no signs of cyclitis (keratitis punctata) present when the operation is undertaken.

Instruments. These are the same as for discission, with the addition of a needle with a long cutting edge.



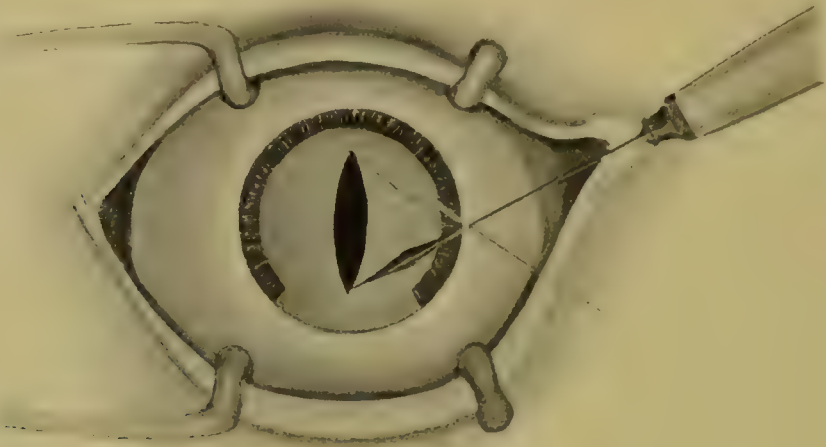

FIG. 15. CAPSULOTOMY. *The method of incising the capsule.* The fulcrum of movement of the needle is where the shaft lies in the sclera.

FIG. 16. CAPSULOTOMY. *The method of dividing a dense band.* This is done with two needles.

Operation. Capsulotomy is best performed by artificial light under cocaine. The cutting needle is inserted into the anterior chamber as in the previous operation. The point is then thrust through the membrane below (but it should not penetrate deeply, otherwise the vitreous will be torn) and an incision is made in an upward direction. This incision usually gapes sufficiently to give a clear pupil (Fig. 15).

Those surgeons who operate early try to cut out a triangular portion of the membrane. When a dense band is present which gives before the needle and cannot be divided, a second or ordinary discission needle should be passed into the anterior chamber from the limbus opposite to the cutting needle. The discission needle is made to pass behind the band whilst the cutting needle lies in front of it. By a rotary movement of the discission needle around the cutting needle, the band is carried against the edge of the latter and so divided. The needles are then withdrawn (Fig. 16).

Results. These are good as a rule, but the operation may have to be performed again owing to an insufficient or non-central opening being obtained in the membrane, or to a fresh membrane forming; this is liable to take place if any irido-cyclitis follow the operation.

After-treatment. This should be carried out as described for needling.

EVACUATION

Indications. (i) In cases of increased tension associated with soft lens substance in the anterior chamber.

(ii) To accelerate the absorption of soft lens matter from the anterior chamber. As a rule it is only undertaken for the former condition.

Instruments. Speculum, fixation forceps, bent broad needle, curette.

Operation. Under cocaine.

First step. An incision is made behind the limbus, usually in an upper segment of the cornea by means of a bent broad needle. The point of the instrument is passed into the anterior chamber immediately behind the limbus with the handle at right angles to the cornea; directly the anterior chamber has been entered the handle is depressed so that the point of the instrument shall turn forwards and avoid injuring the iris. The blade is passed on into the anterior chamber until the point reaches about the centre of the pupil. It is then either withdrawn directly, or, if a larger incision be desired, lateral pressure is made so that in withdrawing the blade the wound is enlarged.

Second step. Evacuation. With the rush of aqueous which follows the incision some soft matter is usually evacuated; then a curette may be introduced, if necessary, and the lens fragments removed by gentle manipulation. Occasionally the iris may prolapse into the wound; if this happens it should be replaced, but if it occur more than once the prolapsed portion should be removed. Suction apparatus has been used for removing the soft lens matter, but it is not to be recommended in most cases, owing to the difficulty of sterilization and the trauma which it may cause. After-treatment as for needling should be carried out.

EVULSION OF THE CAPSULE

Indications. (i) In congenital cataract when the lens consists of little more than a dense capsular mass.

(ii) In dense capsular membranes following removal of a lens by discission in which a cutting needle cannot make a hole.

Instruments. Speculum, fixation forceps, keratome, capsule forceps, discission needle.

Operation. A general anæsthetic is usually desirable.

First step. The pupil is previously dilated with atropine. In the case of congenital cataract a discission needle is first passed into the mass to estimate its consistency. If it consists of little more than capsule, an incision is made at the limbus with the keratome as described for evacuation.

Second step. The blades of the capsule forceps are then inserted closed, opened, and the opaque capsule grasped and withdrawn from the eye. The speculum is then removed and a pad and bandage applied. The pupil should be kept dilated with atropine subsequently, as a certain amount of irido-cyclitis following the operation is not infrequent. Occasionally the iris may become entangled in the wound, and it should then be removed.

EXTRACTION OF THE LENS

Indications. (i) For all forms of cataract in patients over thirty years of age.

(ii) For cases of high myopia over the same age.

(iii) For lenses containing foreign bodies.

(iv) For displacement of the lens causing irritation.

Probably no operation in surgery has so many modifications, many of which possess advantages and disadvantages which counterbalance each other so nearly that the individual surgeon must decide for himself which is the most satisfactory to carry out. The opinion of many surgeons, including the author, is that the ideal operation is one which can obtain sight for the patient at one sitting. The operation described below is carried out with this object in view, the various modifications and the indications for their use being subsequently discussed.

Instruments. Speculum, two pairs of fixation forceps, a Graefe's knife, iris forceps (Fig. 17), iris scissors (Fig. 18), capsule forceps, cystotome, curette or spoon, iris spatula, vectis (Fig. 19), or lens spoon (Fig. 20).

Operation. The operation is performed under cocaine and is divided into five steps :

- | | |
|------------------------------|--------------------------|
| 1. Incision. | 4. Delivery of the lens. |
| 2. Iridectomy. | 5. Toilet of the wound. |
| 3. Opening the lens capsule. | |



FIG. 17. IRIS FORCEPS. Care should be taken to see that the teeth dovetail properly.

FIG. 18. IRIS SCISSORS. Their cutting power should be tested on wet cigarette paper before use.



FIG. 19. A VECTIS. It should be made of stiff steel.

FIG. 20. PAGENSTECHER'S SPOON. It is an advantage to bend the shaft near the spoon to a right angle.

First step. The incision. The surgeon, standing behind the patient's head and holding the knife with the edge directed upwards, in the right hand for the right eye, and in the left hand for the left, fixes the eye with a pair of forceps held in the other hand, by grasping the conjunctiva below and to the inner side as close to the limbus as possible (Fig. 21). Most continental surgeons stand in front of the patient and cut upwards. The point of the knife is then passed on the flat into the anterior chamber from the outer side, 1.5 millimetres behind the corneo-scleral junction.

It is first directed downwards and inwards until the chamber is penetrated (Fig. 22). The knife-point is then directed horizontally and passed across the anterior chamber in a line parallel with an imaginary tangential line across the top of the cornea. The counter-puncture is then made, the knife emerging 1 millimetre behind the corneo-scleral junction (Fig. 23). In making the counter-puncture, the beginner is apt to go too far back in the sclera owing to the angle of the chamber being

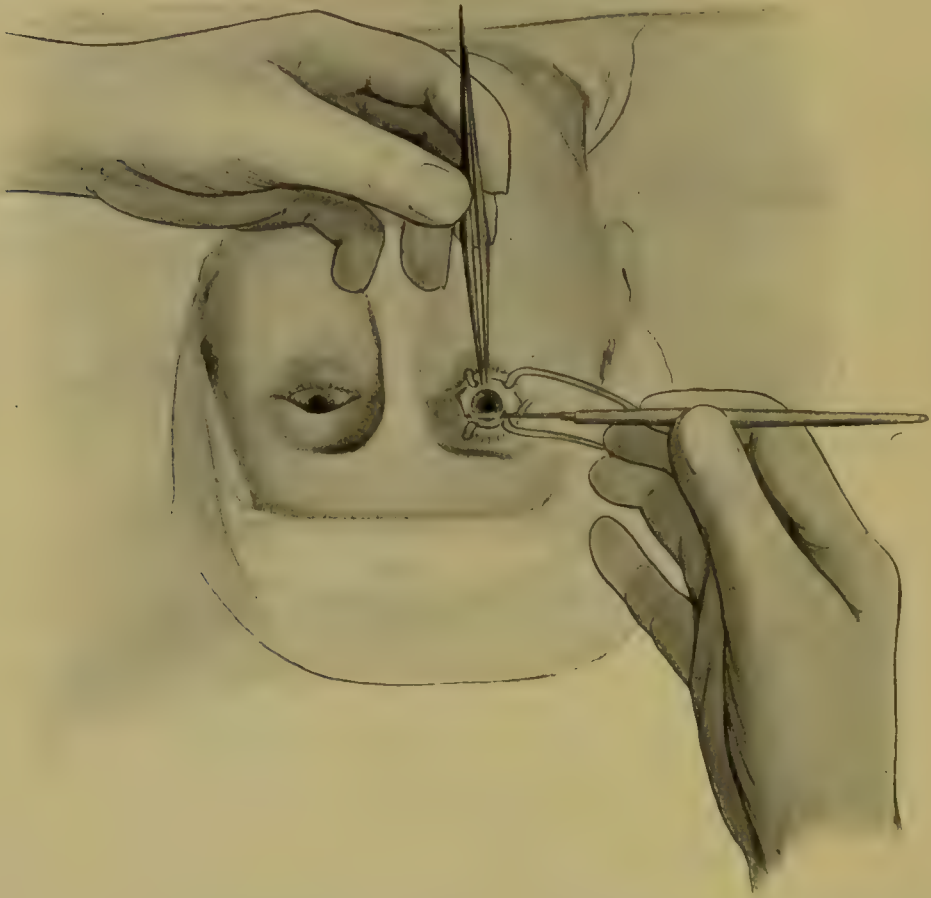

FIG. 21. LENS EXTRACTION. Showing the position of the hands when making a section upwards with a Graefe's knife.

placed behind the limbus; he should therefore aim for a point about 1 millimetre inwards from the limbus. The knife is next made to cut upwards by a sawing movement so that a flap is formed of corneal tissue about 3 millimetres in breadth (a breadth and a half of a new Graefe's knife), the upper margin being at the corneo-scleral junction. When the corneal flap has been made, the knife should lie beneath the conjunctiva, from which a flap about 3 or 4 millimetres in length should be formed. The knife-edge is then turned forward and made to cut its way out. In

making the section, care must be taken not to prick the patient's nose or eyelid with the point of the knife, as it may cause him to move his head with disastrous results. This is more likely to happen with patients who have sunken eyes.

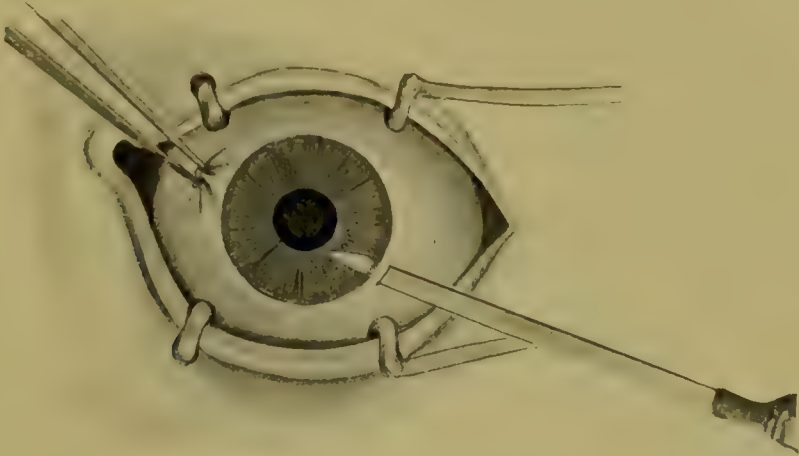

FIG. 22. THE KNIFE ENTERING THE ANTERIOR CHAMBER IN CATARACT EXTRACTION. The point of the knife is directed downwards and inwards.

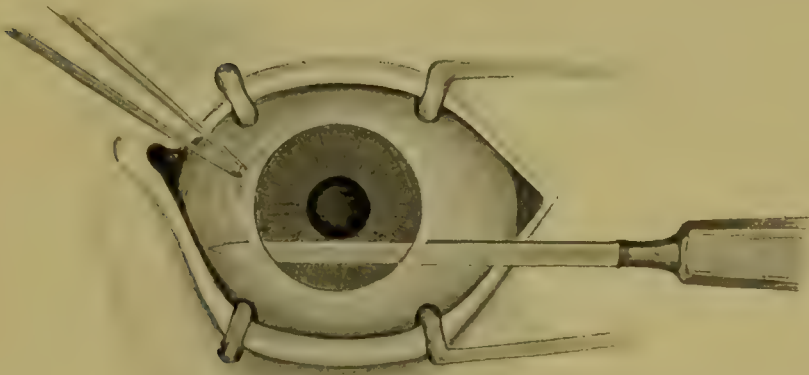

FIG. 23. MAKING THE COUNTER-PUNCTURE IN CATARACT EXTRACTION. The counter-puncture is shown completed.

Second step. Iridectomy. The patient is made to look downwards. A pair of iris forceps are inserted, closed, into the anterior chamber, opened, and the iris grasped near its root, and withdrawn. The piece of iris is then removed with the iris scissors, dividing it parallel with the incision as close to the eye as possible (Fig. 24). If the conjunctival

flap hinders the insertion of the iris forceps into the anterior chamber, it may be turned forward over the cornea with the point of the closed forceps.

Third step. *The capsule of the lens is opened.* This is done in order to allow the lens nucleus and soft matter to escape. Since the anterior capsule becomes opaque after the removal of the lens, owing to the multiplication of the cells in their attempt to lay down new lens fibres, it is desirable to remove a portion of the anterior capsule from the pupillary area. This may be performed (a) by means of capsule forceps which are inserted closed, and when in position in front of capsule are opened as widely as possible without entangling the iris, then pressed down and closed; in this manner the portion of the capsule thus included is removed by a slight lateral movement. Care should be taken that the capsule is removed by the points of the forceps rather than the base, as by this

FIG. 24. INCISION
AND IRIDECTOMY IN
CATARACT EXTRACTION.

means the central portion of the capsule occupying the pupillary area is thereby removed (Fig. 25); (b) by means of a cystotome, the lens capsule being opened by a triangular or T-shaped incision over the pupillary area; (c) by the point of the knife as it passes across the anterior chamber; (d) by a discission needle before the section is made. When the capsule of the lens has been opened properly, the lens nucleus is usually seen to come forward. The advantage of the capsule forceps over the other methods is that they remove a larger portion of the capsule and leave no tags

which may become incarcerated in the wound. On the other hand, they are somewhat more difficult to use; more pressure on the lens is required, and therefore dislocation of the lens in its capsule may result. It is, therefore, not advisable to use them in cases in which a fluid vitreous is suspected. If the teeth of the forceps are not well made they will not grasp the capsule; it is therefore always advisable to have the cystotome in readiness. The cystotome also should be used when the anterior chamber becomes filled with blood so that the margin of the iris cannot be seen and there is a risk of the iris being grasped by the forceps.

The method of opening the capsule with the point of the knife or needle is useful in cases of extraction without iridectomy; the pupil should be dilated before the operation.

Fourth step. *Delivery of the lens* is performed by a gentle pressure, combined with massage, on the extreme lower margin of the cornea with a curette or spoon, until the upper margin of the lens presents in the wound, when the pressure is gradually made upwards over

the cornea until the lens is delivered. Delivery of the lens may be prevented by—

(a) Imperfect opening of the capsule, which is usually the result of using a blunt cystotome ; if capsule forceps are used this difficulty hardly ever arises.

(b) Too small an incision. The margin of the nucleus may present and not be able to pass the wound. The wound must then be enlarged with the iris scissors and the lens delivered in the ordinary way. Only



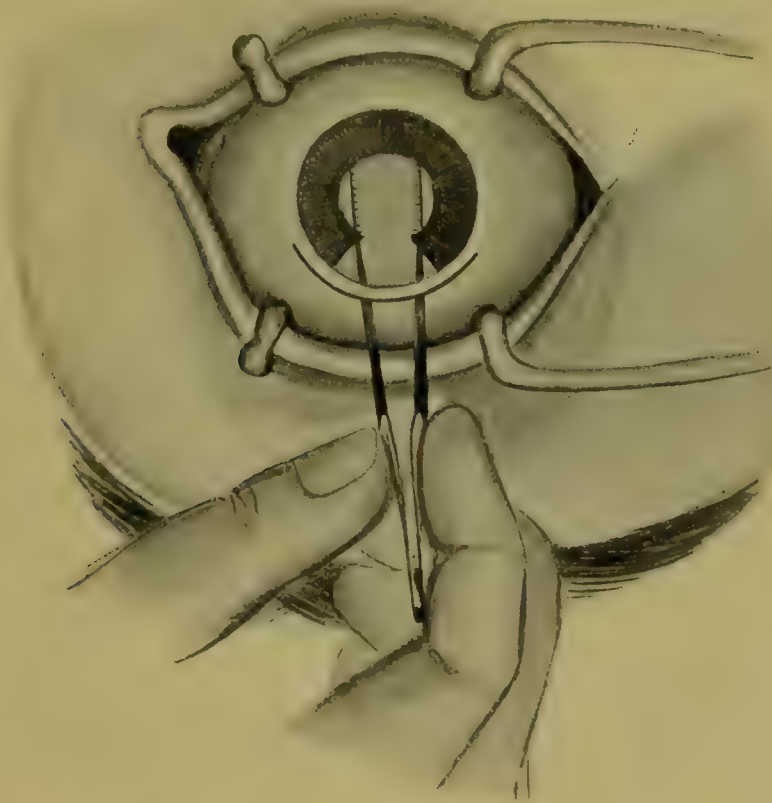

FIG. 25. OPENING THE CAPSULE WITH FORCEPS IN CATARACT EXTRACTION. The forceps are inserted closed, brought in contact with the lens, opened, and the capsule grasped between the blades and withdrawn by a gentle side-to-side movement.

by experience can the amount of pressure required for the delivery of the lens be gauged.

(c) A sticky consistency of the cortex is not infrequently found in cases of immature cataract. When the lens presents and cannot be delivered readily it may be helped out by means of the cystotome plunged into its substance, pressure being used on the cornea at the same time.

If from these or any other causes the suspensory ligament rupture and the vitreous present in the wound, the lens should be removed with

the vectis. The vectis, which should be made of stiff steel, is passed vertically into the incision and behind the lens nucleus by depressing the handle; with a steady gentle pressure forwards it is then withdrawn together with the nucleus. The forward pressure should be such as to prevent the instrument slipping on the nucleus, for if it does so, the accident is nearly always followed by a rush of vitreous. A Pagenstecher's spoon may be used instead of the vectis, and is to be preferred in cases where a small nucleus is suspected, since the latter may slip through the loop of the vectis and fail to be delivered.

Fifth step. *Toilet of the wound.* After the nucleus has been extracted, all the soft matter should be removed as far as possible by gentle ex-

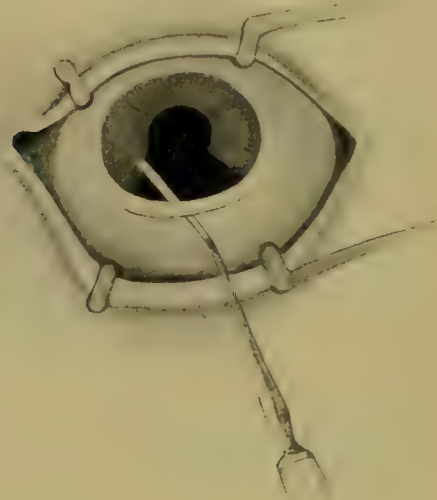

FIG. 26. CATARACT EXTRACTION. Replacing the iris, and any tags of capsule which may be in the wound, with an iris spatula.

pression with the spoon. The angles of the coloboma in the iris should be replaced by stroking it inwards on its anterior surface with the iris spatula, paying particular attention to the angles of the wound (Fig. 26). The spatula should also be passed throughout the extent of the wound so as to free it from any capsule which may have prolapsed into it. The conjunctival flap is then placed in position by stroking it upwards with the iris spatula.

After-treatment. Atropine is instilled either at the time of operation or at the first dressing, and continued until all signs of redness of the eye have disap-

peared. The patient should remain in bed for one week, both eyes being bandaged during the first four days. The eye that has been operated on should be covered for at least two weeks; subsequently a shade or dark glasses should be worn.

Modifications. The operation may be modified in various ways.

The incision. *The position* of the incision has undergone many modifications. The one described above is now in general use.

The size of the incision should be increased when (a) a large nucleus is expected, as in old people; (b) an immature cataract is to be extracted; or (c) a fluid vitreous is suspected, so that the lens may be delivered with as little pressure as possible.

The iridectomy may be omitted. *Extraction without iridectomy* is

undoubtedly the ideal operation; it leaves the pupil unbroken and the eye looking normal to external appearance. Further, the pupil reacts more strongly to light than if an iridectomy has been performed. The presence of the iris further prevents the prolapse of any capsule into the wound. At the same time it is attended with considerable risk of prolapse, which, as has been pointed out, is a very great danger to the eye. With proper care this probably only occurs in about 5% of the patients operated upon, but is so serious that the opinion of most surgeons is in favour of the combined method (iridectomy and extraction); but at the same time it is the practice of many surgeons to omit the iridectomy under the following circumstances: first, if the patient be young and the

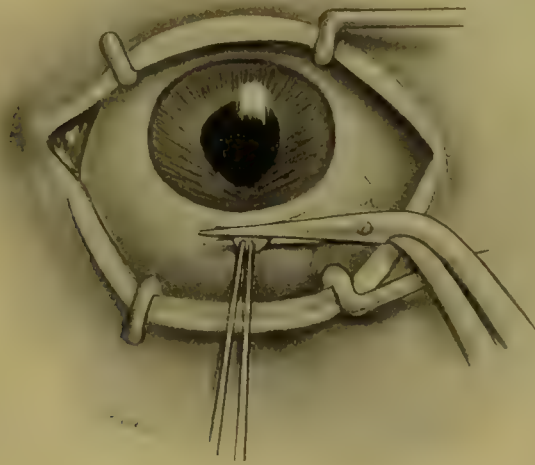

FIG. 27. CATARACT EXTRACTION. Showing the method of button-holing the iris.

deformity will interfere with his getting employment; secondly, if extraction of the lens in its capsule be performed the unbroken circle of the iris will help to prevent the prolapse of the vitreous which is otherwise so liable to take place. A useful modification of simple extraction has been recently introduced. After removal of the lens, the iris is replaced in position, and is then seized by a pair of iris forceps which takes a small hold of it in its periphery and withdraws it slightly through the wound so that it can be cut off with scissors (Fig. 27). This produces a small button-hole in the iris, and leaves the sphincter intact. Button-holing of the iris minimizes the risk of subsequent prolapse of the iris, while at the same time all the benefits of a simple extraction are obtained.

Eserine (gr. ii ad $\bar{5}$ i) should be used to prevent prolapse of the iris after the extraction has been performed, and should be continued once a day until a good anterior chamber is present, which is usually in about twelve to twenty-four hours, when atropine should be substituted. If much soft matter be left, or the iris betray any liability to prolapse after the operation, as shown by the drawing upwards of the pupil, an iridectomy should be performed before the patient leaves the table. In any case the eye should be examined on the evening of the operation, and, if

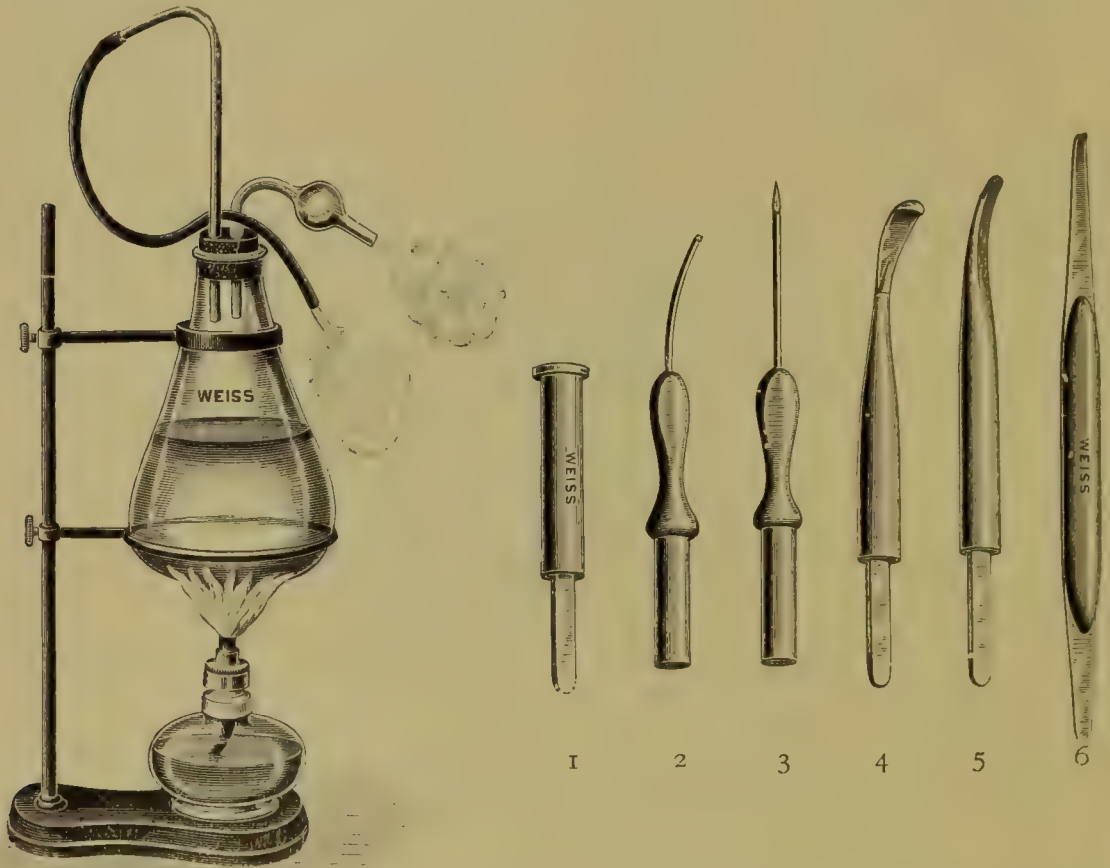

FIG. 28. MCKEOWN'S IRRIGATION APPARATUS FOR WASHING OUT THE ANTERIOR CHAMBER. The second and third terminals are the most useful.

prolapse has occurred, that portion of the iris should be removed. If a prolapse of the iris occurs, and is not discovered until the wound has healed, the conjunctiva should be dissected off the surface in the form of a flap and the iris tissue drawn out of the wound and removed, the angles caught in the scar being freed if possible. The opening in the globe is subsequently closed by replacing the conjunctival flap in position, or, if it has not been possible to preserve the conjunctiva over the cicatrix, by raising a flap from the ocular conjunctiva in the neighbourhood and

stitching it down over the opening in the globe. Not infrequently this operation is followed by an attack of acute iritis, which usually subsides under treatment.

Preliminary iridectomy. The iridectomy may be performed at a previous operation. It has the advantages that the surgeon learns how the patient will behave under operation, and how the eye will react to such an operation. There is an absence of bleeding at the second operation, which makes it easier, and there is less liability for the iris to become adherent to the capsule. The disadvantages, which seem to outweigh the advantages, are that there is a double chance of sepsis, and that the patient has to submit to two operations when one is sufficient. It is only performed by the author in cases in which there is a tendency to increased tension in the eye due to swelling of the lens in the early stages of the cataract. When a preliminary iridectomy is performed a keratome may be substituted for the Graefe's knife in making the incision for the iridectomy, a much smaller one being necessary.

Delivery of the lens by irrigation. McKeown removes the soft lens matter by a process of irrigation into the anterior chamber, a practice not yet much adopted, but of considerable service in removing the soft matter after the extraction of the nucleus, especially in immature cataract. It is also probable that the thorough removal of the soft lens matter by this method reduces the number of cases of cyclitis following the operation, since the soft matter forms a suitable medium for the growth of organisms. The apparatus used is shown in Fig. 28, nozzle No. 2 being the most useful; it is inserted into one angle of the wound and a stream of sterilized normal saline solution at 39° C. (in the flask) is allowed to flow into the anterior chamber; this stream is obtained by raising the flask until sufficient pressure is obtained. An undine may be substituted for the flask. Care should be taken that there is a free return of fluid from the anterior chamber; irrigation should be continued until as much as possible of the soft matter has been removed.

Extraction of the lens in its capsule. This operation is frequently performed in India, where patients will often not return for needling of secondary cataract (capsulotomy). Although the method undoubtedly yields good results, the percentage of eyes damaged by loss of the vitreous must be higher than when the posterior capsule of the lens is left intact. The following operation is the one usually performed, and is known as Smith's operation.

SMITH'S OPERATION FOR THE EXTRACTION OF A CATARACT IN ITS CAPSULE

Instruments. Speculum without a stop, Graefe's knife with a thin blade, fixation forceps, two strabismus hooks, iris forceps and scissors, lens scoop, iris spatula.

Operation under adrenalin and cocaine.

First step. The speculum is inserted and the eye washed out. The conjunctiva is grasped below with the fixation forceps and a purely corneal section is made by means of the Graefe's knife; one, or at the most two, strokes are enough to complete the section.

Second step. The eye is now rotated downwards by the assistant and the iridectomy is performed.

Third step. The speculum is removed and the lids held apart by the assistant, the upper lid being retracted by means of the strabismus hook, thus relieving all pressure on the globe. With the knob of the strabismus hook pressure is made at the junction of the middle and lower thirds of the cornea directly backwards, the pressure being continued until the wound in the cornea bulges, and the lens presents therein.

The pressure is still continued backwards and more upwards as the lens in its capsule presents until it is completely delivered through the incision. As a rule the upper border presents in the wound, but occasionally the lower does so instead, this latter form being known as a 'tumbler'; the edge which presents depends on which portion of the suspensory ligament gives way first.

If the lens will not present, or presents together with the vitreous, it is delivered by means of a spoon which is passed behind the upper rim of the lens which is held tightly against it by means of the strabismus hook pressed on the cornea.

If the capsule of the lens is ruptured in the process of its delivery after the nucleus has been extracted the capsule may be pulled out by means of iris forceps.

Fourth step. The iris is then replaced in its position and the bandage applied.

Extraction of the lens in its capsule is also performed when the lens is dislocated and causing irritation. If the lens be in the anterior chamber immediate extraction is called for, as glaucoma is a usual complication. Eserine is first instilled in order to contract the pupil and prevent the lens passing back into the posterior chamber; an incision is then made as for a cataract extraction and the lens removed by means of the vectis. Complete dislocation of the lens into the vitreous rarely requires operation, as the patient is able to see. Partial dislocation (luxation)

occasionally calls for extraction, the vectis usually being employed for delivering the lens, but before undertaking the operation an attempt should be made to get the lens into the anterior chamber by dilating the pupil and making the patient lie face downwards; if this is successful eserine should be instilled to contract the pupil behind the lens and so retain it in the anterior chamber, from whence it can more easily be extracted. Some surgeons prefer to fix the lens with a needle passed through the sclera behind the ciliary body before making the incision.

Subconjunctival extraction. In order to diminish the risks of sepsis, more especially in cases in which the conjunctiva is affected with trachoma,

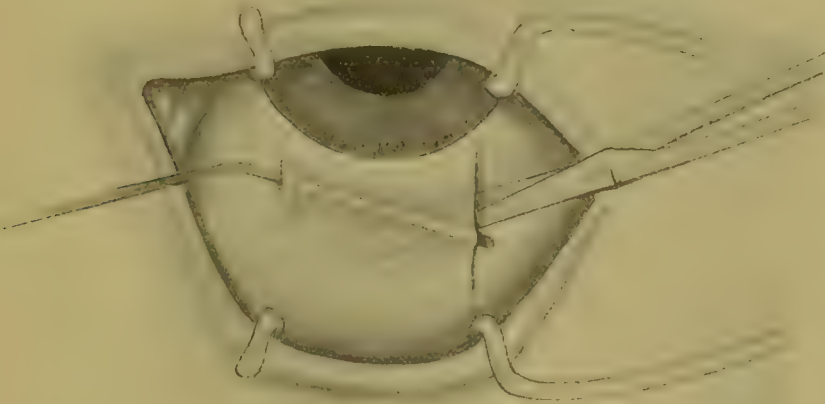

FIG. 29. SUBCONJUNCTIVAL EXTRACTION. The section in the sclera being completed with a Graefe's knife, the figure shows the method of undermining the conjunctiva to form a pocket into which the lens is delivered and from which it is subsequently removed.

some continental surgeons deliver the lens into a pocket beneath the conjunctiva, whence it is subsequently removed. The operation has the additional advantage of a better blood-supply to the corneal flap, which is also held in better position after the operation.

Operation. A section upwards is made with a Graefe's knife as in the ordinary method of extraction previously described, the lens capsule being opened with the point of the knife as it is passed across the anterior chamber. When the section through the sclera has been completed and the knife lies entirely beneath the conjunctiva it is withdrawn.

The wound in the conjunctiva on the outer side is then enlarged upwards with scissors, and an iris spatula is passed beneath the conjunctiva from the small wound on the inner side and the point made to appear in the wound on the outer side ; by this means the conjunctiva is raised on the spatula, and by means of sharp-pointed scissors, a pocket is made in an upward direction by undermining the conjunctiva (Fig. 29). Delivery of the lens is then performed into this pocket, from which it is subsequently removed, the conjunctival wound on the outer side being closed with a stitch. The advantage of this form of subconjunctival extraction over other forms which have been devised is that if difficulty is met with in delivering the lens, &c., the operation can be readily converted into an ordinary extraction by completing the division of the conjunctival flap.

Complications. These may be immediate or remote.

Immediate. 1. If the knife-point become entangled in the iris as it is passed across the anterior chamber it should be slightly withdrawn, if this can be done without loss of aqueous, the iris being thereby disengaged.¹

2. *Loss of the aqueous before the section is complete* may result in the entanglement of the iris as before described, or the iris, owing to the presence of the aqueous in the posterior chamber, may bulge forward in front of the knife-blade. The latter complication is more likely to occur if the section be made too rapidly. The iris may sometimes be disengaged by depressing the handle of the knife towards the patient's chin and raising the blade towards the cornea so as to allow the aqueous in the posterior chamber to escape. If this cannot be accomplished, the section should be completed and the iris, which may be divided by the knife, removed subsequently when doing the iridectomy.

3. *Avulsion of the iris* due to movement of the patient's head. This is more liable to take place if the eye has not been properly cocainized some time before the operation. The grasping of the iris by the forceps is always felt by the patient to a certain extent, and he should be warned not to move. Avulsion is usually not complete and only results in a larger iridectomy than was intended.

4. *Dislocation of the lens.* (a) When opening the capsule, either from too great pressure of the capsule forceps, or from the patient moving his head. The lens must then be delivered by the vectis. (b) If, in delivering the nucleus, the upper edge is not made to present by pressure on the lower part of the cornea, the nucleus, especially if it be small, is liable to be dislocated upwards beyond the incision. It must then be removed with the vectis. In cases where a small nucleus is suspected, pressure

¹ For the other complications which may arise in passing a Graefe's knife across the anterior chamber, see *Glaucoma Iridectomy*, p. 50.

should be made on the sclera above the incision with a curette, as well as on the lower part of the cornea, so as to make the nucleus present in the wound.

The lens may be dislocated backwards into the vitreous; if this should happen and the lens cannot be delivered, the flap must be replaced in position and the eye bandaged. Unfortunately this complication is usually followed by irido-cyclitis and loss of the eye.

5. *Loss of the vitreous.* There are two chief phenomena which may indicate that loss of vitreous is about to take place after the extraction of the lens.

(a) The wound gapes unnaturally after the expulsion of the lens, and the clear vitreous may be seen presenting in the wound in the still unruptured hyaloid membrane.

(b) There may be an apparent deepening of the anterior chamber owing to the fluid vitreous making its way forward through the ruptured hyaloid into that cavity.

If the vitreous presents in the wound before the lens has been removed, the latter should be delivered as rapidly as possible by the vectis, as has previously been described.

If the vitreous be lost or one of the phenomena, previously mentioned, occurs after the delivery of the lens, the speculum should be removed from the eye and the conjunctival flap replaced in position as quickly as possible. The eyelid is then carefully raised from the surface of the eyeball by means of the lashes held in the finger and thumb and carried downwards over the globe until it is in the closed position, and a bandage is then applied.

As little manipulation as possible should be carried out when once the vitreous has shown itself about to present, and unless the iris be obviously in the wound no attempt should be made to replace it.

Loss of vitreous may be the result of subchorioidal hæmorrhage, which may only make itself manifest after the patient has been put back to bed.

Loss of vitreous is frequently accompanied by hæmorrhage into the vitreous, as is seen subsequently by the floating opacities therein. As a rule these clear, and useful vision is obtained.

Detachment of the retina may follow loss of vitreous even months after operation. This complication seems more liable to occur if the vitreous which is lost in the first instance be normal and not of the fluid type.

6. *Intra-ocular hæmorrhage* (see Glaucoma Iridectomy, p. 53).

Remote. 1. *Panophthalmitis* is a result of infection of the wound. It usually makes its appearance about the third day and must be treated by evisceration. Occasionally the purulent material is limited to the

line of the incision or even to the anterior chamber ; in the latter instance, the wound should be opened up and the anterior chamber washed out with peroxide of hydrogen solution (10 vols. %). Microscopic examination of the pus should be made and a vaccine prepared and administered ; in two cases so treated by the author a good recovery resulted.

2. *Escape of the aqueous beneath the conjunctiva* usually occurs about the third day, owing to the conjunctival wound having healed without the opening into the globe being properly shut off. This is accompanied by considerable pain, with chemosis and some œdema of the upper lid. It is usually distinguishable from acute iritis by the pupil being evenly dilated and discoloration of the iris being absent. The condition usually subsides in three or four days, when the wound in the globe has become shut off.

3. *Acute iritis* not infrequently occurs after extraction. It usually comes on about the third day and may be accompanied by hypopyon. It may settle down under atropine, leeching, and dry heat, but may also pass on into the more chronic form ; adhesion of the iris to the capsule, however, frequently results. More rarely the disease may not make its appearance till two or three weeks after the operation (latent sepsis), the patient suffering from recurring attacks of hypopyon. In those cases in which the hypopyon persists, washing out the anterior chamber with peroxide of hydrogen (10 vols. %) and the administration of a vaccine is of service.

4. *Chronic irido-cyclitis* is usually primary, but may occasionally follow an acute attack of iritis. Of all the disastrous complications, this is by far the worst. It may not only destroy the sight of the eye on which the operation has been performed, but may set up sympathetic ophthalmia in the other eye. The eye does not settle down well after the operation, there being usually some prolapse of the iris or capsule into the wound. It remains injected or flushes up on exposure to light. After a time (usually about the end of the third week) keratitis punctata makes its appearance, and the tension of the eye may become decreased or occasionally increased. The disease may resolve or go on to shrinking of the globe. Energetic treatment with atropine and hot fomentations locally, with the internal administration of iron, is indicated. The administration of staphylococcus vaccine causes only temporary improvement in most instances. In six cases so treated by the author the improvement was only temporary, in spite of the fact that there was a definite local reaction to the vaccine and in two cases the staphylococcus albus was isolated from the fluid in the anterior chamber. If at the end of two months the eye be red and well-marked keratitis punctata be present, and if the pupil be beginning to be drawn up and the eye

shows no tendency to improve, enucleation should be seriously considered ; this is especially advisable if the projection of light has become defective, showing that the retina is probably detached. If any signs of sympathetic irritation, such as mistiness of vision, ciliary flush, or photophobia, appear in the eye which has not been operated on, the exciting eye should be enucleated. On the other hand, if well-marked inflammation has developed in the sympathizing eye, which may also be cataractous, and the other eye has a fair amount of vision, it becomes extremely questionable whether it is advisable to enucleate the exciting eye. Every case must be judged on its own merits according to the extent and severity of the disease. In a few cases in which the incarceration of the capsule in the wound leads to a very chronic cyclitis, its division with a cutting needle will sometimes lead to subsidence of the inflammation. It is most important that every eye that has been operated on should be examined for the presence of keratitis punctata, especially before allowing the patient to use the eye or before another operation is performed on it.

5. *Glaucoma* following extraction occurs as a result of (a) soft lens matter blocking the angle of the anterior chamber. As a rule the tension will usually subside under eserine, but evacuation of the anterior chamber (see p. 65) may have to be performed ; on the whole the results are satisfactory. (b) The incarceration of the capsule in the wound, pulling forward the iris and blocking the angle of the anterior chamber. Division of the lens capsule is usually sufficient to make the tension subside. Failing this, trephining of the sclera should be performed ; the prognosis is not nearly so good when the increased tension is due to this cause.

6. *Striate keratitis* usually makes its appearance on the second or third day after operation. The cornea near the line of incision presents a grey striped appearance with the striæ arranged at right angles to the wound. Pathologically the condition is due to an infiltration of the deeper layers of the cornea, the striped appearance being caused by wrinkling of the posterior elastic lamina of the cornea ; the condition probably arises from septic infection. The affection may subside without giving rise to further trouble, but is frequently followed by irido-cyclitis and occasionally local suppuration and even panophthalmitis may follow.

A grey horizontal line about the centre of the cornea is sometimes seen after an eye has been too tightly bandaged ; this always disappears when the bandage is removed.

7. *Erythropsia* (red vision) occasionally follows the extraction of the lens, and is probably due to bleaching of the visual purple following the admission to the eye of an unusual amount of light ; it usually disappears in a few weeks.

8. *Defective vision.* Glasses have to be worn after removal of the lens. Usually patients who were previously emmetropic require about + 11 to see clearly for distance and + 15 for near vision.

The section produces some flattening of the corneal curvature at right angles to the line of the incision; this usually amounts to about two diopters.

COUCHING

Couching is the removal of the lens from the pupillary area by depressing it backwards into the vitreous. It is rather a relic of the past than a present-day operation, although it is extensively practised by quacks in India. Under certain circumstances the operation still seems justifiable; it is very simple, and is followed by immediate restoration of vision, but the subsequent risks of irido-cyclitis, retinal detachment, and glaucoma are so great, that, according to some authorities, couching should only be undertaken in preference to extraction when the latter operation has only a chance of one in three of giving satisfactory vision.

Indications. The chief indications for its performance are :

(i) The presence of a fluid vitreous, the patient having had the lens of the other eye extracted with bad results.

(ii) In the insane, where it would be impossible to carry out the after-treatment of extraction satisfactorily.

Operation. The operation is usually done under cocaine; in the case of the insane a general anæsthetic is usually necessary. It has been performed by simple depression of the lens backwards into the vitreous with a needle passed through the cornea (anterior route). This operation yields unsatisfactory results owing to the lens being liable to return into the pupil; this can be partly overcome by sweeping the needle round the periphery of the lens so as to divide the suspensory ligament, but the operation is not so satisfactory as when the needle is passed in from behind the ciliary body and the lens pressed down from behind (posterior route), to which the following description applies. The capsule of the lens should be torn freely, so that some absorption may subsequently take place and diminish the risk of complications.

Instruments. Speculum, fixation forceps, needle.

First step. The pupil should be dilated with atropine. The patient's head should be well raised on the table. The needle is passed through the sclerotic about 5 millimetres behind the limbus to the outer side. The posterior capsule of the lens is then freely divided by a sweeping movement.

Second step. The needle is next made to appear in the lower part

of the pupil by carrying it round the lower and outer border of the lens. The anterior capsule is then freely divided.

Third step. The shaft of the needle is laid flat on the surface of the lens towards its upper part, and by raising the handle of the needle the lens is displaced backwards into the vitreous. The tearing of the suspensory ligament on the inner side may be assisted by the cutting edge of the needle during depression.

Complications. *Immediate.* Difficulty may be experienced in making the lens lie at the bottom of the vitreous, and it is only by frequent depression of the lens backwards and downwards, with a sweeping movement of the needle to divide the suspensory ligament, that the desired effect can be obtained.

Remote. The lens nucleus may prolapse through the pupil into the anterior chamber. If this should happen, the patient should be placed on his back and the pupil dilated with atropine; if the nucleus does not go back into the vitreous chamber it should be depressed by means of a needle passed through the cornea.

Glaucoma may result from the dislocation of the nucleus into the anterior chamber and should be treated as described above. It may also be present with a lens which is dislocated backwards. This condition is very liable to end in loss of sight. Probably the only hope of relieving the tension is by the use of eserine or trephining the sclera.

Cyclitis and retinal detachment may also follow, and usually end in blindness.

CHAPTER III

OPERATIONS UPON THE IRIS

IRIDOTOMY

Indications. Iridotomy is an operation which is performed when the iris has become drawn up after a cataract extraction, so that there is no pupil, or the pupillary area is covered by the upper lid. A long interval should elapse between the extraction and the iridotomy, since these cases have usually suffered from cyclitis following the operation. Iridotomy should not be performed for at least six months after all signs of cyclitis have disappeared, for the frequent failure of the operation is due to the fact that the opening made in the iris and underlying capsule becomes filled with fibrous exudation as the result of cyclitis, which is frequently set up again by the operation if undertaken before a sufficient time has elapsed for the eye to settle down after the inflammation. The ideal operation, therefore, is to make an artificial pupil with the least amount of trauma to the ciliary body.

Instruments. Speculum, fixation forceps, a long, narrow, bent 'broad needle', Tyrrell's hook, iris scissors, iris forceps, and spatula.

Operation. Many operations have been devised for this most troublesome condition, but the following is the one that the author has found to be successful.

The operation is usually performed under a general anæsthetic, but this is not essential.

First step. The surgeon stands facing the patient on the same side as the eye to be operated on. The long, bent, broad cutting needle is passed into the anterior chamber from the limbus downwards and inwards, and is driven directly through the iris and underlying capsule. The needle is then made to pass in an upward and outward direction behind the iris into the pupillary area above, or if no pupil be present, again through the iris (Fig. 30). The bent broad needle is made to cut laterally by slightly deflecting the handle so as to produce a band of iris and capsule; the cutting needle is then withdrawn.

Second step. A Tyrrell's hook, bent to the correct angle, is passed beneath the band (Fig. 31), which is drawn into the wound and removed with iris scissors. A large opening is thus obtained with a minimum

amount of trauma. If the hook should slip, the band may be seized with iris forceps, withdrawn from the wound, and removed.

Alternative methods. The following methods have been practised :

Simple incision across the fibres of the iris by means of Graefe's or Knapp's knife.

Division with scissors through a wound of the limbus.

By these two methods the opening produced is small, and is very liable to be closed by the subsequent cyclitis. The following operation yields more satisfactory results.



FIG. 30. IRIDOTOMY. Showing the incision with a long, bent, broad needle.



FIG. 31. IRIDOTOMY. Showing the method of withdrawing the band of iris and capsule with a Tyrrell's hook.

Kuhnt's operation.

Instruments. Speculum, fixation forceps, Graefe's knife, iris forceps, and scissors.

First step. The surgeon, standing facing the patient, enters the anterior chamber about 2 millimetres inwards from the limbus at the junction of the middle and lower third of the cornea with a Graefe's knife, the cutting edge directed downwards. The knife is then made to penetrate the iris and underlying capsule, and to travel beneath this to a similar point on the other side, where it is made to come back again into the anterior chamber by again penetrating the iris, and finally out again through the cornea. The knife is then made to cut out in a downward direction.

Second step. Iris forceps are inserted and the flap of iris and capsule is withdrawn and as much of it removed as possible. A more or less triangular opening usually results.

Ziegler's operation.

Instruments. Ziegler's knife needle, speculum, fixation forceps.

The object of the operation is to cut a V-shaped flap in the iris and underlying capsule, folding the flap backwards on its base so as to form a triangular opening in the iris membrane to serve as a pupil.

First step. The knife-needle is entered at the corneo-scleral junction with the blade turned on the flat and is passed completely across the

anterior chamber to within 3 mm. of the apparent iris periphery. The knife is then turned edge downwards, and carried 3 mm. to the left of the vertical plane (Fig. 32).

Second step. The point is now allowed to rest on the iris membrane, and with a dart-like thrust the membrane is pierced. Then the knife is drawn gently up and down with a saw-like motion, without making much pressure on the tissue to be cut, until the incision has been carried through the iris tissue from the puncture in the membrane to just beneath the corneal puncture. This movement is made wholly

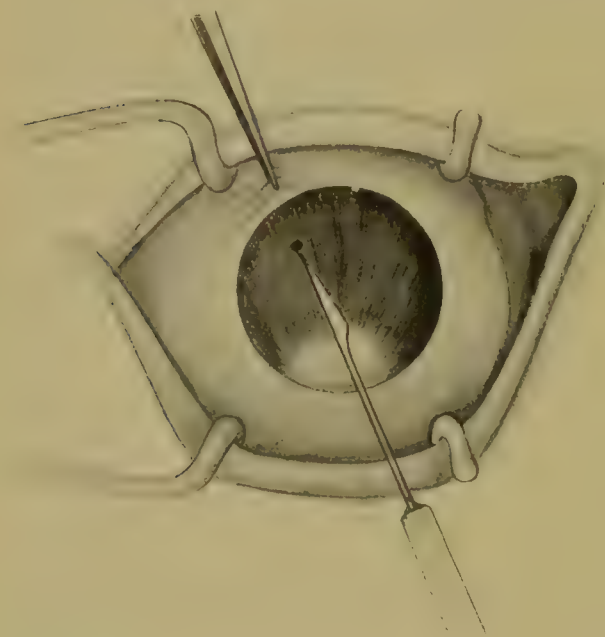

FIG. 32. IRIDOTOMY BY ZIEGLER'S METHOD. Showing the shape of the knife and the position of the first puncture in the iris; the cutting is performed by a sawing movement.

in a line with the long axis of the knife, the shank passing to and fro through the corneal puncture, loss of the aqueous being avoided in the manipulation (Fig. 33).

Third step. The pressure of the vitreous will now cause the edges of the incision to bulge open immediately into a long oval. The knife-blade is raised until it is above the iris membrane, and is then swung across the anterior chamber to a corresponding point on the right of the vertical plane. Owing to the disturbance in the relation of the parts made by the first cut, this point is somewhat displaced and the second puncture must be made 1 mm. further over.

Fourth step. With the knife-point again resting on the membrane,

a second puncture is made and the incision is carried rapidly forward by the sawing movement to meet the extremity of the first incision at the apex of the triangle, thus making a V-shaped cut. Care must be taken that the pressure of the knife-edge on the tissue shall be most gentle, and that the second incision shall terminate a trifle inside the extremity of the first, in order that the last fibres may be severed, and thus allow the apex of the flap to fall down behind the lower part of the iris membrane (Fig. 34). When the operation has been completed the knife is turned on the flat and withdrawn.

IRIDECTOMY

The operation of iridectomy differs widely in its performance, according to the different conditions for which it is used. Hence it is better to

FIG. 33. IRIDOTOMY BY ZIEGLER'S METHOD. Showing the first incision and the position of the second.

FIG. 34. IRIDOTOMY BY ZIEGLER'S METHOD. Final step; the triangular flap of iris attached at its base is turned downwards.

prefix the condition for which it is employed, thus: preliminary iridectomy, optical iridectomy, glaucoma iridectomy.

Apart from being one of the stages of removal of a cataract, already described, it is performed as an independent operation in the following conditions:

1. For optical purposes (optical iridectomy).
2. For the relief of glaucoma, primary and secondary (glaucoma iridectomy).
3. For small growths at the free margin of the iris.
4. For prolapse of the iris through a wound.

OPTICAL IRIDECTOMY

Indications. Iridectomy for optical purposes is performed for a centrally situated nebula of the cornea and in some very rare cases of small central opacities in the lens. In the latter condition it is rarely of much value, as nearly all the rays which enter the eye pass through the central portion of the lens. Further, in this condition

the lens may be removed and better sight obtained with glasses. Optical iridectomy should always be performed opposite a clear portion of the cornea, the lower segment of the eye being chosen, otherwise the coloboma may be subsequently covered by the upper lid. The site of election for the operation is downwards and inwards, but in all cases the patient should be carefully examined in the following ways: (1) the vision is tested, any refraction being corrected without a

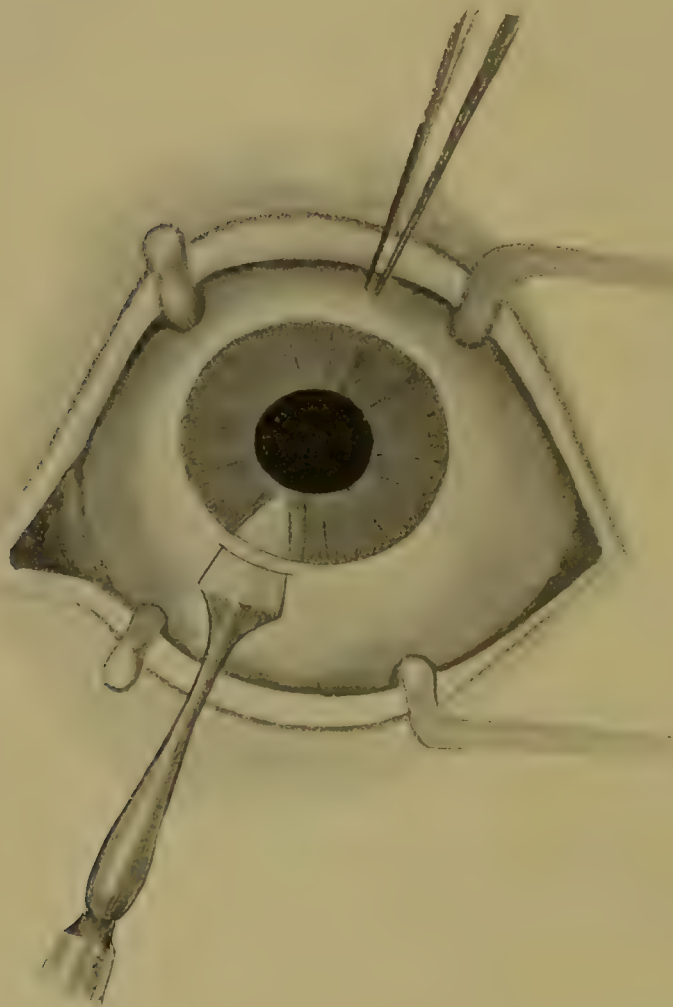

FIG. 35. OPTICAL IRIDECTOMY. The incision being made with a keratome.

mydriatic; (2) the pupil is then dilated, and the best situation for the iridectomy determined by means of a stenopæic slit. The vision must be definitely improved by the use of these before operation can be advised. The disadvantage of an iridectomy is that it allows more light to enter the eye, and, if the periphery of the lens be uncovered, spherical aberration may result. For both these reasons, therefore, it is advisable to make the iridectomy as small as possible. Tattooing of the central scar in the

cornea will often diminish the amount of light entering the eye, but before undertaking the latter operation the eye should be cocainized, and the area covered with a piece of black paper to see if the vision is improved thereby.

Instruments. Speculum, fixation forceps, bent broad needle or small keratome, Tyrrell's hook, iris forceps, scissors, and spatula.

Operation. The operation is usually performed under cocaine.

First step. The eye is fixed by grasping the conjunctiva directly opposite the spot at which the incision is to be made. The incision is then made by means of a keratome or bent broad needle directly behind the limbus, and enlarged laterally if desired (Fig. 35).

Second step. A Tyrrell's hook, bent at the correct angle, is passed on the flat into the anterior chamber. When the margin of the iris is

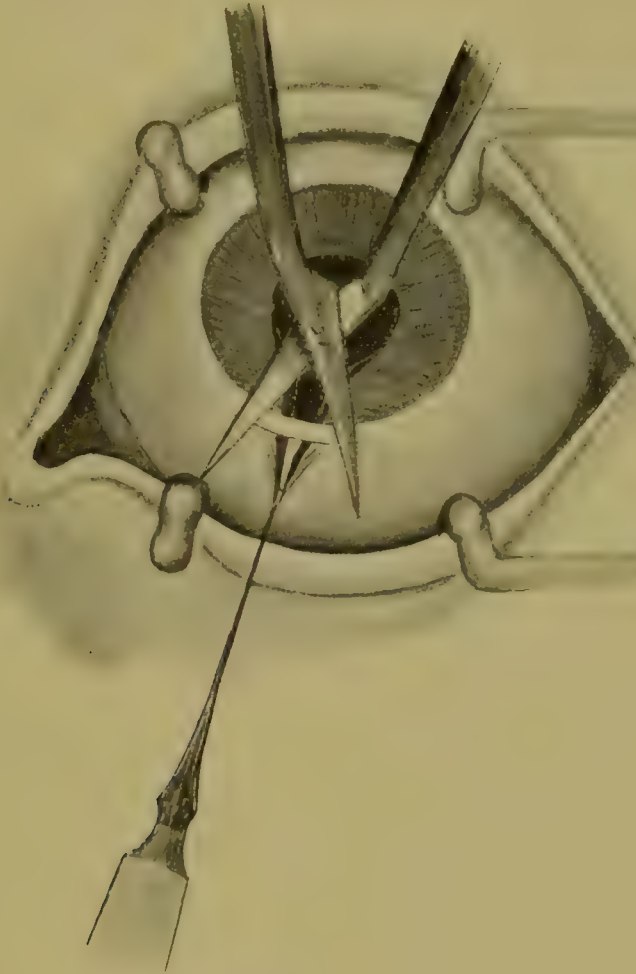

FIG. 36. OPTICAL IRIDECTOMY. Method of removing the iris to produce a small coloboma.

reached the handle is rotated and the hook is made to engage the free border of the iris, which is then withdrawn from the wound; a small portion is removed with scissors, which should be held at right angles to the wound when dividing the iris (Fig. 36).

Third step. The iris should be carefully replaced and the pupil kept under the influence of eserine until the anterior chamber has re-formed, when atropine should be substituted.

Care must be taken to see that the Tyrrell's hook presents no sharp angle, and great care is required in its manipulation, otherwise the lens capsule may be damaged, and traumatic cataract will result. If the iris slips from the grasp of the Tyrrell's hook, iris forceps should be used, the iris being grasped near its free margin and as small a portion as possible withdrawn.

Brudenell Carter's method. The ordinary optical iridectomy divides the sphincter iridis and so inhibits the activity of the pupil. With the idea of obviating this, Brudenell Carter removed a small portion of the iris (button-hole), leaving the pupillary margin intact.

On the whole the results of the latter operation are no more satisfactory, and the operation is more dangerous to perform owing to the likelihood of wounding the lens, and to the fact that monocular diplopia occasionally results.

The pupil should be under the influence of eserine. The incision is made as in the previous operation. De Wecker's iris scissors are inserted open into the anterior chamber, closed, and the piece of iris which bulges up between the blades cut off; this can usually be withdrawn with the scissors; or if not, it should be removed subsequently by forceps.

FIG. 37. OPTICAL IRI-
DECTOMY. Showing the
coloboma.

GLAUCOMA IRIDECTOMY

Surgical and pathological anatomy. The fluid in the anterior and posterior chambers of the eye is secreted from the ciliary body by a process of modified filtration. The fluid passes partly direct into the posterior chamber and partly behind the suspensory ligament of the lens, making its way forward into the posterior chamber through the fibres of the suspensory ligament. From the posterior chamber it passes into the anterior through the pupil; from the anterior it filters at the angle of the anterior chamber through the spaces of the angle of the iris into the venous sinus of the sclera (canal of Schlemm); thence it is carried into the blood-stream by the venous anastomosis in that region (Fig. 38).

The essential change found in all cases of primary glaucoma is the blocking of the angle of the anterior chamber owing to the root of the iris being applied to the back of the cornea, and thus preventing the filtration of the fluid into the venous sinus of the sclera, as a result of which the tension of the eye is raised, either acutely (acute glaucoma) or slowly from time to time (chronic glaucoma) (Fig. 39). The aim of every operation for the permanent relief of glaucoma is the opening up of

the venous sinus of the sclera at the angle of the anterior chamber or the creation of a new lymph channel between the anterior chamber and the subconjunctival tissue (filtrating cicatrix). Although this latter condition is not unattended by the risk of the spread of inflammation from the conjunctiva to the interior of the globe, it is not an inadvisable condition to obtain if the scar be small and free from iris tissue.

Indications. Until the last few years, iridectomy has held the first place in the treatment of glaucoma, but now in the practice of most ophthalmic surgeons it is superseded by one or other forms of sclerectomy, of which the best, in the opinion of the author, is by trephining; both for acute and chronic cases. The indications given below are applicable to this operation as well as iridectomy, under which heading they are here placed.

(i) **In primary glaucoma.** Iridectomy should be undertaken as early as possible in the disease. *In acute cases*, unless the tension is relieved, the disease ends in rapid destruction of the sight. Operation should always be undertaken as quickly as possible, provided the patient has not lost his perception of light for longer than about ten days.

Whilst waiting for the operation, the pupil should be put under the influence of eserine (2 to 4 grains to the oz.) with the idea of reducing the tension by contraction of the pupil. Some surgeons, in addition to using eserine, perform a posterior scleral puncture with the idea of temporarily reducing the tension and allowing the acute symptoms to subside, and do the iridectomy some twenty-four to forty-eight hours later. This method is extremely useful (*a*) in cases where a general anæsthetic is inadvisable, since the reduction of tension allows cocaine to diffuse into the eye; (*b*) in cases liable to subsequent intra-ocular hæmorrhage, a more gradual reduction of tension being obtained, rupture of a chorioidal vessel is less likely to occur; (*c*) a deeper anterior chamber is often obtained, and hence there is less risk of wounding the lens, during the operation; (*d*) in cases where the operation has been

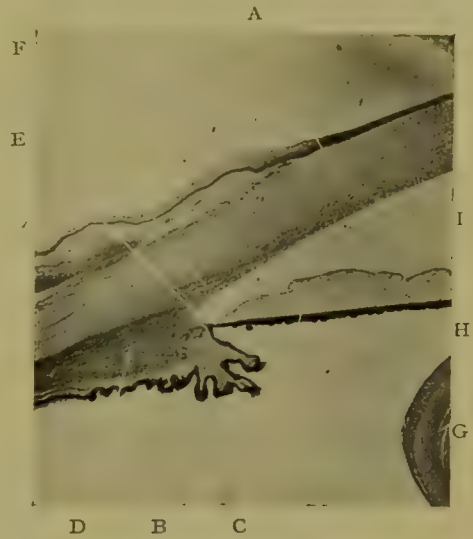

FIG. 38. THE NORMAL ANGLE OF THE ANTERIOR CHAMBER.

- A. Cornea.
- B. Ciliary processes.
- C. Iris.
- D. Ciliary muscle.
- E. Pectinate ligament, to the right of which is the angle of the chamber.
- F. Sinus venosus scleræ (Canal of Schlemm).
- G. Lens.
- H. Posterior chamber.
- I. Anterior chamber.

performed in one eye and the lens has been subsequently extruded on the dressings.

In chronic cases early iridectomy is desirable, since the root of the iris applied to the posterior surface of the cornea becomes atrophic, so that when an iridectomy is performed the iris tears off at the anterior part of the atrophic portion, leaving the angle of the chamber still occluded by its root (Figs. 40 and 41).

Operation is only contra-indicated in a few very rare cases in which the tension is controlled by the use of eserine.



FIG. 39. THE ANGLE OF THE ANTERIOR CHAMBER FROM A CASE OF RECENT GLAUCOMA. Showing its occlusion by the base of the iris, A, being adherent to the posterior surface of the cornea, so preventing filtration of the aqueous into the venous sinus of the sclera, B.

(ii) **In congenital glaucoma (buphthalmos).** In this affection the results of iridectomy vary. Without doubt, the tension has been relieved by iridectomy in some cases, and either this operation or trephining of the sclera should be tried if the disease be not too far advanced.

(iii) **In secondary glaucoma.** For obvious reasons the predisposing causes should always be taken into consideration. Thus it would be of no use to perform an iridectomy in the case of a growth in the chorioid. On the other hand, an iri-

dectomy would be unjustifiable for soft lens matter in the anterior chamber, which merely requires evacuation. An early iridectomy in cyclitis is not likely to influence the course of the disease favourably; at the most a paracentesis is required. As the early stages of cyclitis may give rise to tension, it is essential that every case of glaucoma should be examined for keratitis punctata before operation.

In iris bombé and total posterior synechiæ an iridectomy is indicated more to re-establish the communication between the anterior and posterior chambers than to clear the angle, and therefore it need not be so

extensive. In cases of iris bombé where iritis is still present, and in cases of cysts of the iris, transfixion is all that is necessary.

It is very doubtful if iridectomy in glaucoma following thrombosis of the central vein is justifiable, for as a rule the tension is not permanently relieved thereby and intra-ocular hæmorrhage is liable to take place. In secondary glaucoma following cataract extraction or anterior synechiæ, division of the capsule or the anterior synechiæ will often relieve the tension.

Instruments. Speculum, fixation forceps, Graefe's knife (with a short, stiff, narrow blade), iris forceps, scissors, and spatula.

Operation. With the idea of opening up the angle of the anterior chamber by removing the iris as near its root as possible, the incision should be made somewhat further back behind the corneo-scleral junction than in cataract extraction. At the same time, if the incision be placed too far back the ciliary body is liable to prolapse into the wound. The old idea of opening up the venous sinus of the sclera by dividing it has been abandoned, as to do so would certainly result in prolapse of the ciliary body; and even if this did not happen, no good would result, since the sinus would become closed subsequently by cicatricial tissue.

Although von Graefe used a keratome for making the incision, most British surgeons of the present day use a Graefe's knife, as it gives an incision that is less shelving and more irregular, thus predisposing to the formation of a filtering scar; a good conjunctival flap is obtained with it and there is less risk of wounding the lens.

When performing the iridectomy it is practically impossible to cut the iris with scissors at its attachment to the ciliary body, and it is better to rely on tearing it off from the ciliary body, as it is in this situation that the iris is thinnest and most likely to give way,

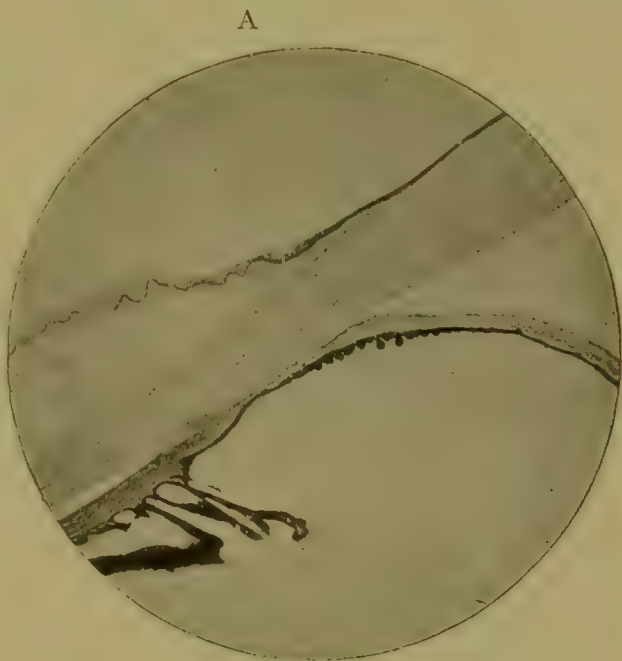

FIG. 40. THE ANGLE OF THE CHAMBER IN A CASE OF CHRONIC GLAUCOMA. The iris, A, has become atrophic at its root. An iridectomy in this case would not free the angle of the chamber, as the iris would separate at the point A.

provided it has not become atrophic by prolonged contact with the cornea.

In acute cases, and in cases of secondary glaucoma where there are many adhesions, a general anæsthetic is desirable.

First step. The incision. The position of the surgeon is as for cataract extraction. The eye is fixed by grasping the conjunctiva close to the limbus downwards and inwards. If the patient be under an anæsthetic, two pairs of fixation forceps should be used, one being held by an assistant. Occasionally in glaucoma the conjunctiva tears very easily, and in these cases scleral forceps are of use, or, if the knife be already in the eye, grasping the insertion of the superior or inferior rectus. The Graefe's

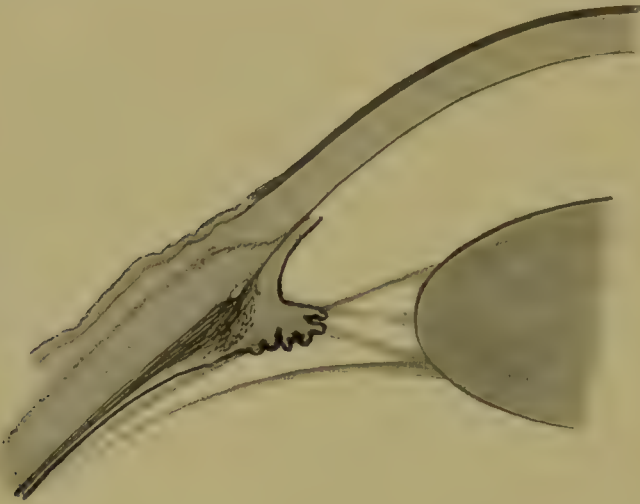

FIG. 41. IRIDECTOMY FOR GLAUCOMA. Failure to relieve the tension owing to the iris not tearing off at its junction with the ciliary body, due to atrophy from prolonged contact with the cornea.

knife should be directed downwards and inwards towards the point of fixation, the point being passed through the sclera 1.5 mm. behind the limbus to the outer side. Directly the anterior chamber is entered, the handle is depressed towards the patient's chin. The knife-point is kept superficial to the iris and is passed very slowly across the anterior chamber, close to its periphery until the position of the counter-puncture is

reached. The counter-puncture should be situated about 1 mm. behind the limbus in a direct line with the original puncture. Care must be taken in making the counter-puncture that the knife-point does not slip back on the sclera and so emerge further back in the eye than is desired. The knife is then made to cut out upwards and a good conjunctival flap is obtained. The incision should be carried out slowly, so that the aqueous escapes gradually, as sudden reduction in the intra-ocular tension is liable to lead to intra-ocular hæmorrhage.

Second step. The iridectomy. The iris forceps are inserted closed into the anterior chamber, opened, and made to grasp the iris near the periphery (Fig. 42) towards the side of the wound on which the iris is first to be divided; then with a slight side-to-side movement of the forceps the iris is withdrawn from the wound until its peripheral attach-

ment to the ciliary body, near where it is held by the forceps, is felt or seen to give way (irido-dialysis) (Fig. 43). The iris is then drawn a little further out from the wound, and one side of the dialysis is divided with the scissors as near the scleral wound as possible. The iris held in the forceps is then pulled over to the other angle of the wound, and as much of it as possible is pulled out and divided close to the scleral incision (Fig. 44). The angles of the incision are freed from iris by means of the spatula and the conjunctival flap is replaced in position. Both eyes are then bandaged.

After-treatment. The patient should be kept in bed for a week, and during the first four days should not be allowed to raise the head



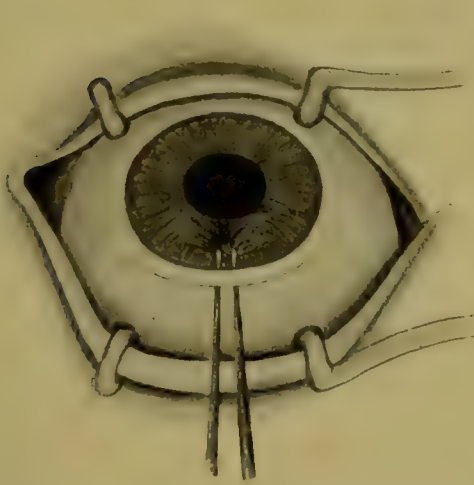

FIG. 42. IRIDECTOMY FOR GLAUCOMA. Showing the position in which the iris should be grasped with forceps.

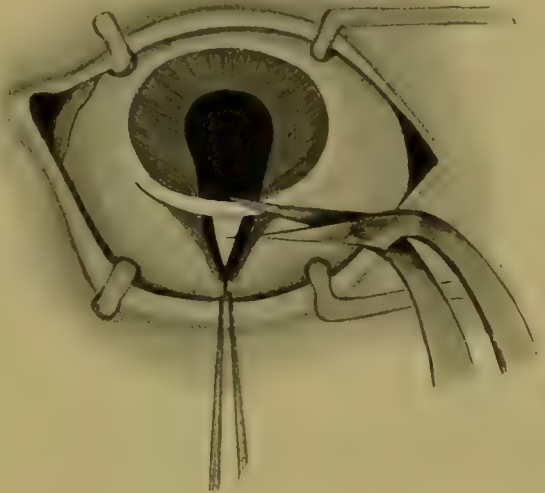

FIG. 43. IRIDECTOMY FOR GLAUCOMA. Showing the irido-dialysis produced before division.

from the pillow. After that time the eye not operated upon may be uncovered; eserine should have been instilled into it before the operation and at subsequent dressings to prevent the possible onset of glaucoma owing to the dilatation of the pupil which follows the application of the bandage to the eye. It is not necessary to use any mydriatic or myotic for the eye which has been operated upon.

Complications. These may be immediate or remote.

Immediate. 1. In passing a Graefe's knife into the anterior chamber to make the section, care must be taken that the cutting edge is directed upwards. If by accident it should be inserted with the cutting edge directed downwards the knife should be withdrawn and the operation postponed for a day or two until the anterior chamber has re-formed.

Care must be taken that the cutting edge is kept on the same plane

as the upper edge of the back of the knife, otherwise the incision is liable to pass further back than is intended.

2. *Splitting the cornea.* The anterior chamber often being little more than a potential space, the knife may be passed between the lamellæ of the cornea and may not enter the anterior chamber at all. The indication that the knife-point is not in the anterior chamber is that there is no diminished resistance, such as is usually felt when the knife enters the chamber; if its point be slightly depressed, the cornea will be seen to dimple in over the position of it, showing that the point is not free in the anterior chamber.

3. *Locking of the knife.* This is due to the fact that the puncture and

counter-puncture are not made in the same plane, the knife being twisted. It is much more liable to occur if a knife be chosen with a blade which is not sufficiently stiff. As a rule the blade can be made to cut out, but failing this, the knife should be withdrawn sufficiently to allow a fresh counter-puncture to be made, or else withdrawn altogether and the operation postponed.

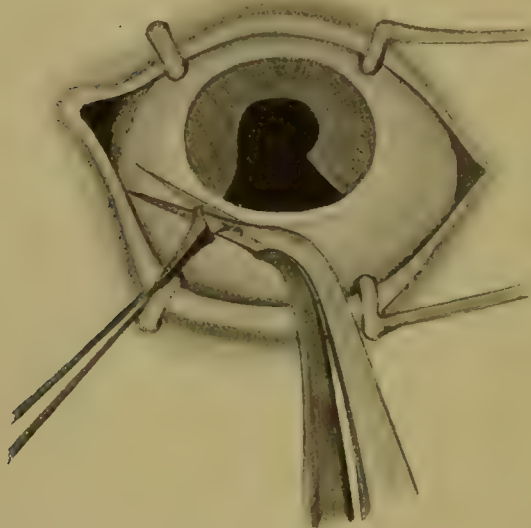

FIG. 44. IRIDECTOMY FOR GLAUCOMA. Division of the iris to form the inner angle of the coloboma. The iris is pulled out as far as possible before removal.

4. *Wound of the lens.* The great safeguard against wounding the lens is to keep the point of the knife always superficial to the iris and in the periphery of the anterior chamber. If the

lens be definitely wounded at the time of the operation it should be extracted immediately after the iridectomy. If the wound be only subsequently discovered (usually about the third or fourth day), provided the lens be not presenting in the wound, the eye should be allowed to settle down and the traumatic cataract extracted some time after the tenth day.

5. *Presentation of the lens in its capsule.* The lens may present in its capsule at the time of the operation or be found subsequently on the dressings. In the latter instance it is very liable to carry iris into the wound, and a cystoid cicatrix results. This accident is usually due to increased tension in the vitreous chamber; a large incision, especially if placed rather far back in the sclera, will also favour its occurrence. If

the accident should happen to one eye, and acute glaucoma be present in the other, it is advisable to do a posterior scleral puncture before the iridectomy is performed. Partial dislocation of the lens forward may occur after the wound has healed, leaving the tension of the eye not reduced. This is a condition extremely difficult to recognize, and it is usually only discovered pathologically; if recognized clinically, extraction of the lens should be performed (Fig. 45).

6. *Intra-ocular hæmorrhage.* *Hæmorrhage into the anterior chamber* occurs at the time of the operation and is readily absorbed; occasionally it may persist for a considerable time in cases of glaucoma of long standing.

After the operation hæmorrhage may also occur from the cut margin of the iris, which never heals, viz. never becomes covered with endothelium. The hæmorrhage may occur as late as two weeks after the operation and may recur from time to time; it is especially liable to occur in old people with arterio-sclerosis. It is usually absorbed without giving rise to any trouble beyond delay in the convalescence.

Retinal hæmorrhages are frequent and usually small, but a considerable hæmorrhage may take place into the vitreous. As a rule these clear up satisfactorily unless the macular region be involved.

Subchorioidal hæmorrhage. Of all the immediate complications which follow an intra-ocular operation this is by far the worst. The hæmorrhage is due to the giving way of a large chorioidal vessel following the sudden reduction of tension, with the result that the chorioid and retina are stripped up from the sclera, and, with the lens, may be partially extruded from the wound in the globe, from which the hæmorrhage then proceeds. It may occur whilst the patient is still on the operating table, or it may be discovered only after he has been put back to bed, the blood being seen coming through the dressings. Patients who have this condition complain of pain in the 'corner of the eye' at the time of the operation. The treatment consists in evisceration or enucleation. It is probable that limited extravasation of blood may also occur, which need not end in disintegration of the eye, but may cause vitreous opacity and defective vision for some weeks after the operation.

Remote. 1. *The tension is not reduced by the iridectomy.* In acute cases the prognosis with regard to the reduction of the tension and

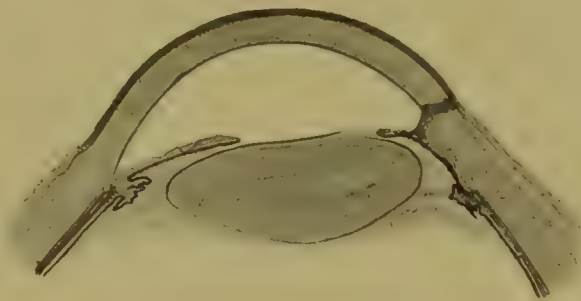

FIG. 45. IRIDECTOMY FOR GLAUCOMA. Failure to relieve the tension owing to displacement of the lens.

the improvement of vision is very satisfactory. The same cannot be said of chronic cases, especially those which have been operated on rather late in the disease. If iridectomy, which may be repeated downwards or extended from the previous coloboma, fail to reduce the tension, one or more of the following measures should be adopted :

(a) The use of eserine.

(b) Trephining the sclera.

It is probably in this order that they should be tried.

2. *Failure of formation of the anterior chamber.*

After iridectomy or sclerectomy in some cases the vitreous pushes forward the lens and iris against the back of the cornea, and the anterior chamber never re-forms, although the aqueous may leak out underneath the conjunctiva and the tension be relieved; but in some cases the swelling of the vitreous is so great that the tension is not relieved and the eye becomes hard and painful. These cases are known as malignant glaucoma. In the cases in which the tension is relieved, the patient may obtain good vision for the time, but subsequently the lens becomes opaque.

3. *Prolapse of the iris and irido-cyclitis* should be treated as already indicated under cataract extraction (see p. 34).

4. *The onset of glaucoma in the other eye* may be induced by the dilatation of the pupil caused by bandaging, and is best avoided by the use of eserine. If it should occur, an iridectomy should be performed.

5. *Astigmatism* produced by the incision is corrected with glasses. This astigmatism is very marked, often amounting to six or eight diopters or more.

IRIDECTOMY FOR SMALL GROWTHS OF THE IRIS

Indications. This is performed—

(i) As a diagnostic measure.

(ii) As a curative measure.

In the latter instance it is obvious that the growth must be very small and situated at the free margin of the iris to yield a satisfactory result, especially if it be of a malignant character.

Operation. The operation is performed under cocaine, eserine having been previously instilled in order to contract the pupil.

First step. An incision should be made with a narrow Graefe's knife in the limbus in a position most suitable for removing the growth. The incision should be as large as possible so as to avoid wiping off any portions of the growth into the anterior chamber.

Second step. The iris should be seized well in the periphery so as to avoid breaking up the growth; it is then withdrawn with the growth, and the latter removed.

IRIDECTOMY FOR PROLAPSE OF THE IRIS

This operation is usually performed for prolapse of the iris following a wound of the cornea or limbus, and may be attempted up to about the third day after the original injury.

Operation. A general anæsthetic is usually desirable. The prolapsed iris should be seized with the forceps and withdrawn from the wound. A second pair of forceps is used to take a fresh hold on the iris, which can usually be drawn out further (Fig. 46). It is then divided as close to the corneal wound as possible. The iris usually flies back into

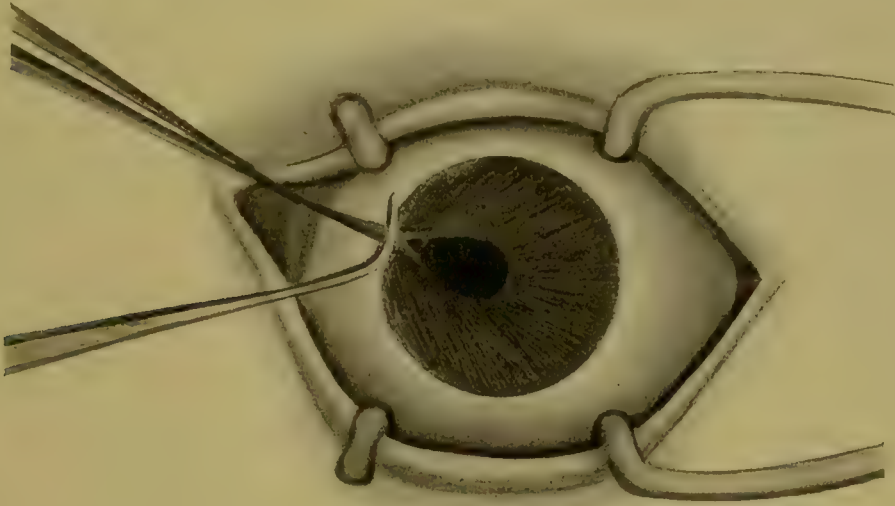

FIG. 46. PROLAPSE OF THE IRIS THROUGH A PUNCTURED WOUND OF THE CORNEA. Method of withdrawing the iris by two pairs of iris forceps before removal.

the anterior chamber clear of the corneal wound by its own elasticity, but if it does not do so, it should be freed with a spatula. The pupil should be kept subsequently under atropine.

TRANSFIXION OF THE IRIS

Indications. This operation is undertaken in cases of iris bombé when iritis is still present and when an iridectomy would subsequently lead to a drawn-up pupil. It is also of service to evacuate the contents of cysts of the iris (local iris bombé).

Instruments. Speculum, fixation forceps, Graefe's knife (narrow).

Operation. The knife is entered at the limbus from the outer side directly opposite the occluded pupil. The apex of the iris bombé is transfixed and the point of the knife made to appear above the pupillary area; the iris bombé on the other side of the pupil is then transfixed and the knife is withdrawn.

THE DIVISION OF ANTERIOR SYNECHIÆ

Indications. Anterior synechiæ rarely require division unless they are likely to cause tension, or the adherent iris is considered a source of danger to the eye on account of its liability to septic infection. If the synechiæ are causing tension, the method of division described under sclerotomy is probably the most satisfactory; otherwise the following method devised by Lang can be used.

Instruments. Speculum, fixation forceps, Lang's knives—one with a sharp point, and one blunt.

Operation. Under cocaine. The incision is made at the limbus in a favourable situation for the division of the synechia. The sharp-pointed knife is introduced into the anterior chamber and then rapidly withdrawn so as not to lose the aqueous. The blunt knife is then inserted through the incision and, partly by cutting and partly by tearing, the synechia is divided in a direction from the periphery towards the pupil.

The operation is not at all easy to perform, since the iris gives before the knife. Great care should be taken to avoid evacuating the aqueous, as the operation is thereby rendered much more difficult or even impossible.

CHAPTER IV

OPERATIONS UPON THE SCLERA

ANTERIOR SCLEROTOMY

Indications. Sclerotomy is an operation undertaken for the relief of increased intra-ocular tension. It is performed—

- (i) Usually as a secondary operation when iridectomy has failed.
- (ii) As a primary operation for the division of anterior synechiæ causing tension.

A few surgeons prefer the operation to iridectomy, especially in cases of buphthalmos. When practised after an iridectomy which has been done upwards, the sclerotomy is sometimes performed in a downward direction; otherwise the section is usually made upwards. The intra-ocular tension is probably relieved by the formation of a filtration cicatrix, and it is therefore probable that it will be largely superseded by the operation of trephining the sclera.

When performed for the division of anterior synechiæ the position of the incision should be planned according to the situation of the synechia to be divided.

Instruments. Speculum, fixation forceps, Graefe's knife with a narrow blade.

Operation. The operation is done under cocaine. Eserine should have been previously instilled in order to contract the pupil and prevent prolapse of the iris.

Graefe's knife should be passed across the anterior chamber in the same manner and position as for a glaucoma iridectomy (see p. 50). In the *complete* method the knife is made to cut out through the sclera, leaving a band of conjunctiva to hold the flap in position. In the *incomplete* method a band of sclera is left in the periphery. If the operation is done in a downward direction, it is better for the surgeon to stand on the opposite side of the patient to the eye on which the operation is to be performed, operating across the patient.

Complications. Any of the complications which follow an iridectomy for glaucoma may occur (see p. 34). Prolapse of the iris is probably the most frequent.

SCLERECTOMY

The object of the operation is the production of a filtration cicatrix free from iris tissue for the relief of intra-ocular tension in glaucoma by removal of a portion of the sclera in the neighbourhood of the limbus.

ELLIOTT-FERGUS OPERATION, TREPHINING THE SCLERA

The operation has not yet been introduced sufficiently long to have stood the test of time, but, in the author's opinion and that of many other ophthalmic surgeons, it is the operation which should be given the first place in the treatment of primary glaucoma both acute and chronic, and also in that of many forms of secondary glaucoma. It has many advantages over the old operation of iridectomy in that (1) it is attended by far less risk to the eye; (2) it is easier to perform; (3) it can be done without an anæsthetic, even in acute cases; (4) it gives rise to very little or no astigmatism; (5) it is much more certain of relieving the tension, especially in chronic cases. It should always be accompanied by a peripheral buttonhole of the iris which should be placed immediately under the opening of the sclera.

FIG. 47. ELLIOTT'S TREPHINE.

Instruments. Speculum, sharp pointed scissors, Graefe's knife, straight iris forceps, trephine (a tre-

phine with a serrated edge cuts better than a smooth one), iris spatula, iris scissors, stitch and needle holder.

Operation. Under adrenalin and cocaine.

First step. A large conjunctival flap is dissected up over the upper segment of the sclera with a pair of sharp pointed scissors, and straight iris forceps. This is turned forward over the cornea (see Fig. 48). By means of a Graefe's knife the flap is dissected forwards until the limbus has been exposed. Great care should be taken not to buttonhole the flap.

Second step. After all the bleeding has been arrested by adrenalin and cocaine, a 2 mm. trephine is applied to the sclera as near to the cornea as possible (Figs. 48 and 49). With a rotatory movement the trephine is made to penetrate the sclera, the depth of the incision being gauged from time to time with the point of an iris spatula. As a rule when the sclera is penetrated there is a sense of loss of resistance to the operator, and the patient usually complains of some pain owing to the trephine coming down on the iris or ciliary body; the disc of sclera is then held in forceps and removed. If it is still adherent, it can be divided by scissors.

Third step. An iris spatula is inserted into the trephine opening, passed forward into the anterior chamber, and swept round so as to free the peripheral adhesion between the iris and the posterior surface of the cornea. The iris will then bulge into the wound. This manœuvre

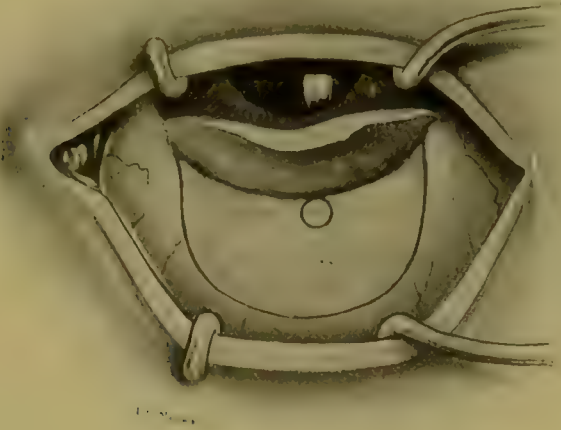

FIG. 48. TREPHINING THE SCLERA. Showing the position of the trephine opening.

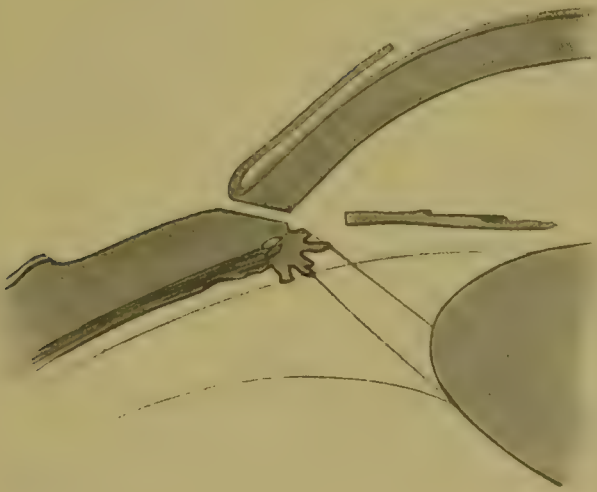

FIG. 49. TREPHINING THE SCLERA. Showing the tissue removed.

renders it unnecessary to place the trephine hole so far forward in the cornea as to produce prolapse of the iris, as would be the case if this method were not adopted.

Fourth step. The protruding iris is seized with a pair of straight iris forceps and a small piece is removed with iris scissors. The remainder

of the iris is then returned into the anterior chamber by means of an iris spatula.

Fifth step. The conjunctival flap is replaced in position and fixed by means of a stitch which should be removed about the fourth day. A drop of eserine (1 gr. to 3 i) is put into both eyes and dressings are applied.

For the first ten days or so after the operation the conjunctiva in the neighbourhood of the wound is swollen and œdematous from the aqueous humour leaking beneath it. After a time the œdema becomes more localised, giving the appearance of a clear vesicle over the situation of the hole in the sclera. This operation is one practised by many surgeons, including the author, but there are many modifications also employed; thus Bardsley and Holt have devised a punch.

There are also numbers of other various forms of trephine. Fig. 47 shows one devised by Elliott.

Complications

Immediate. *Button-holing of the conjunctival flap* in turning it forward over the cornea should be avoided by not carrying the incision too far forward into the cornea, as it is not necessary if the iris is freed by the spatula as described in the third step in the operation. Some surgeons prefer to use a secondary cataract knife rather than Graefe's to deepen the incision at the limbus. If a button-hole is made, the trephine opening should so be placed as not to lie directly under it.

Loss of vitreous is not an uncommon occurrence in cases of very acute glaucoma and in cases of secondary glaucoma due to dislocation of the lens; a small loss does not seem to affect the prognosis.

Injury to the lens by the iris spatula in replacing the iris can be avoided with ordinary care.

The piece of sclera removed by the trephine may drop into the anterior chamber. It should be left alone. The complication is best avoided by not placing the trephine hole too far forward in the cornea.

Subchorioida hæmorrhage (see p. 53) is far less frequent than after iridectomy.

Remote complications. *Inflammatory complications* are rare and are similar to those following any wound into the eye. The risk of the spread of sepsis from the conjunctiva into the wound after the latter has healed is very slight, if it be entirely free from the tissues of the uveal tract. Small iritic adhesions to the anterior capsule of the lens are not infrequent.

Failure to relieve the tension of the eye by the operation is usually

due to the opening in the sclera not corresponding to the iridectomy, so that the opening in the sclera again becomes blocked by the iris.

The formation of a very large œdematous mass of conjunctiva over the opening in the sclera, due to the scar tissues blocking the lymph vessels and the aqueous accumulating beneath, can be improved by placing a subconjunctival silk drain between it and the healthy conjunctiva beyond. This is done by passing a silk stitch beneath the healthy conjunctiva on one side of the bleb, across it, and out through the healthy conjunctiva on the other side; both ends of the silk thread are cut off close to the conjunctiva and with a little manipulation are made to disappear from the holes made by the needle.

Instruments. As for glaucoma iridectomy, with the addition of a small curved pair of scissors.

LAGRANGE'S OPERATION FOR GLAUCOMA



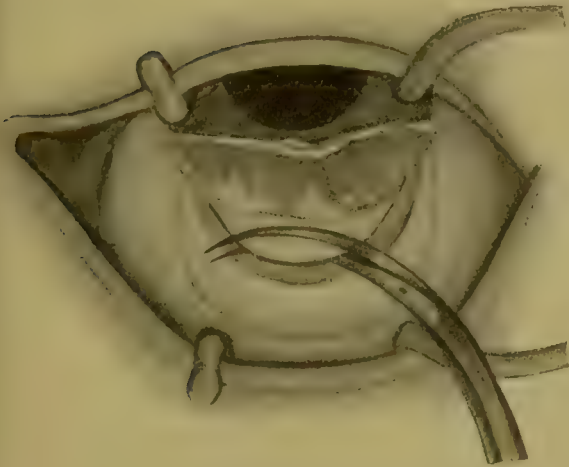

FIG. 50. LAGRANGE'S OPERATION FOR THE PRODUCTION OF A CYSTOID SCAR IN CHRONIC GLAUCOMA. Showing the method of removing a piece of the sclera.

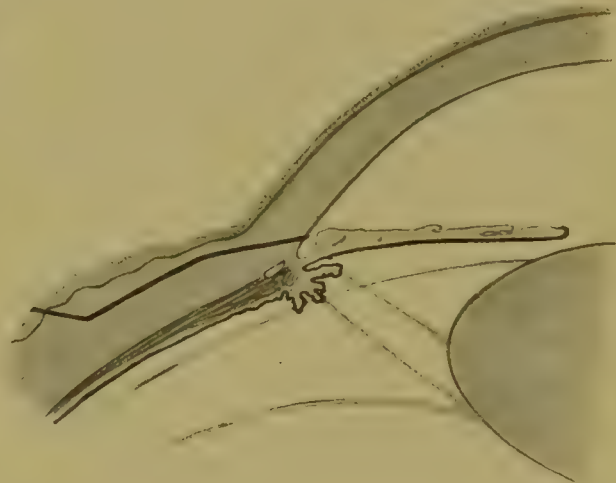

FIG. 51. LAGRANGE'S OPERATION FOR CHRONIC GLAUCOMA. Showing the piece of sclera removed by the scissors (black lines).

First step. (Under cocaine.) The incision is performed as for iridectomy (see p. 50), except that the incision should be rather smaller and should be carried more obliquely through the sclera, so that a long scleral flap is obtained. A large conjunctival flap is very essential to cover the wound.

Second step. An iridectomy is usually performed as for glaucoma; this may be omitted.

Third step. After all the bleeding has ceased, the conjunctival flap

is turned forwards on to the cornea so as to expose the scleral flap ; with small curved scissors made for the purpose, an elliptical portion is removed from the sclera by a single snip (Figs. 50 and 51), and the conjunctival flap is replaced in position. As a result, a hole is made into the anterior chamber, which thus communicates with the subconjunctival tissue, which is bulged forwards in the form of a clear vesicle by the escaping aqueous when the wound has healed.

The immediate results of this operation are satisfactory provided that enough sclera be removed to produce a filtration cicatrix. The operation is satisfactory but more difficult and dangerous to perform than trephining.

POSTERIOR SCLEROTOMY

Indications. Posterior scleral puncture is performed—

(i) For the relief of tension, the indications for which have already been described under the indications for iridectomy in glaucoma (see p. 47).

(ii) For the evacuation of fluid behind a detached retina.

The operation in the latter instance, although not yielding very satisfactory results with regard to the reattachment of the retina, may be carried out with some hope of success in certain cases. Before performing the operation the pathological cause of the detachment should be carefully investigated, for it is obvious that it would be useless to perform the operation in a case of detachment due to a chorioidal tumour or if definite bands of fibrous tissue could be seen in the vitreous pulling off the retina. Undoubtedly it should be undertaken as soon as possible after the detachment has occurred and the puncture should enter the space filled with subretinal fluid. Whether the puncture should penetrate the overlying retina is still a disputed point.

After the operation a pressure bandage should be applied and the patient should be kept on his back and not allowed to raise his head from the pillow for at least three weeks. This latter part of the treatment is most essential ; indeed as good results may be obtained with complete rest as by performing scleral puncture. Unfortunately, recurrence is very liable to take place whichever method be used, even if reattachment of the retina be obtained. For a modification of the operation see p. 65.

Instruments. Speculum, fixation forceps, Graefe's knife.

Operation. Under cocaine. If no special position be indicated the puncture is best made upwards and inwards. The patient is made to look outwards and downwards. The conjunctiva over the sclera, well behind the ciliary body, is drawn down so that when released it shall form a valvular opening to the scleral wound. The Graefe's knife

is driven through the conjunctiva and sclera, the incision being made antero-posteriorly in the direction of the fibres of the sclera to avoid wounding the chorioidal vessels. It is probably better to enlarge the wound when withdrawing the knife than to turn the latter at right angles before it is withdrawn, as has been recommended by some surgeons. A bead of vitreous usually escapes under the conjunctiva. If the tension be not lowered, gentle massage of the globe through the lid should be employed.

THE ESTABLISHMENT OF NEW LYMPH PATHS BY MEANS OF SUBCUTICULAR SILK THREAD DRAINS

This method was first introduced in surgery by Sampson Handley in cases of lymph obstruction. It has been applied by the author and other surgeons for the purpose of opening up new lymph channels both from the interior of the eye and surrounding tissues. The following operations have been performed mostly with success, but the cases are as yet not sufficiently numerous to give any definite results except perhaps in the case of glaucoma.

For œdema of the eyelids. The condition for which this method is most frequently used is persistent œdema of the eyelid following erysipelas of the face. It generally affects principally the lower lid, but the upper may also be involved. The extent of the œdema on the face should be carefully observed, as sometimes it passes right down into the cheek.

Operation. A long surgical needle is armed with silk of medium thickness and is inserted beneath the skin well beyond the area of œdema, starting preferably well out over the eminence of the zygomal bone. The needle is passed into the subcutaneous tissue of the lower eyelid and is made to appear through the skin about the centre, 3 mm. below the margin. The needle is again entered through the same hole and passed downwards and inwards towards the nose and made to appear beyond the area of œdema close to the inner side of the nose; the ends are then pulled downwards, which draws down the lower lid, and are cut off close to the skin and the lid pushed back into position, which makes the ends of the thread disappear beneath the skin. In bad cases additional threads may be put in both on the lateral and medial side of the main one. In some cases it may be necessary to unite the eyelids for the first week after the operation. The upper lid may be drained in a similar way, the silk thread being carried outwards over the temple region. Persistent chronic œdema of the conjunctiva from lymph obstruction rarely gives rise to sufficient trouble to warrant this form of treatment.

For Glaucoma. Mr. Zorab and the author independently have applied the operation for the relief of tension in glaucoma, the idea being to establish a silk drain between the anterior chamber and the subconjunctival tissue.

The method of procedure is as follows :

Incision. After the instillation of adrenalin, cocaine, and eserine, a very large and thick conjunctival flap is turned forwards over the cornea and dissected up to the limbus. Great care must be taken not to button-hole the flap in the neighbourhood of the limbus. For this reason the flap should be dissected off the sclera as cleanly as possible, and the limbus should not be approached too closely, as the conjunctiva is thinner in that position. With a short Graefe's knife, an incision, about 3 mm. long, is made from the outside into the anterior chamber, by gradually cutting through the fibres of the sclera with the knife-point. The incision should start about 2 mm. behind the limbus, and be sloped forward, so that the anterior chamber is opened at its periphery. It is easy to tell when the chamber has been opened, by the loss of resistance to the knife-point or by inserting an iris spatula, which will allow a drop of aqueous to present.

Insertion of the silk drain. A piece of thick silk thread 5 mm. long, having a knot at one end, is carefully sterilized, and with a pair of forceps is laid across the incision in the sclera. With a narrow iris spatula, having a rounded notch in the end, the silk is tucked into the incision. As the silk is pushed forward into the anterior chamber, the knot sticks in the lips of the wound, whilst the free end passes forward into the angle of the anterior chamber. The conjunctival flap is then replaced in position, a stitch being inserted if necessary. The whole operation can be carried on without emptying the anterior chamber, and is quite easy to perform. The wound in the conjunctiva after forty-eight hours is usually firmly healed, and the subconjunctival tissue is filled with fluid. At first, this usually extends beyond the area of the conjunctival flap, but after a time it becomes more localised. The tension of the eye is usually subnormal for from four days to a week, after which time it regains its normal tension. In none of the cases has there been any iritis or undue reaction; the only contretemps was a small prolapse of the iris at the time of operation in one case; this was probably due to the fact that eserine had not been previously instilled and that the incision was made rather larger than usual.

The obvious danger in the operation is sepsis. The utmost care must be used to avoid it. The conjunctival sac should be bacteriologically examined, and cleansed four or five times a day with boric lotion for three days before operation. After turning back the conjunctival flap,

the same instruments should not be used to touch the thread, and the latter should not touch the conjunctiva. A thick and extensive covering of conjunctiva should be made, so that the knot is well buried.

Complications. In none of the cases which have been performed by the author has sepsis occurred, nor has the stitch been removed in any case except one in which it worked out from the eye and lay free underneath the conjunctiva. In this case it was thought best to remove it, the tension of the eye still remaining normal after this had been done. In two of the author's cases the tension subsequently increased and trephine operations had to be performed. On the whole the author thinks that the latter operation is preferable as a routine measure.

For detachment of the

Retina. This method has been used by the author with promising results for draining the subretinal space in cases of detachment of the retina (Fig. 52). In one case the detachment went back into position, but so few cases have been operated on that it is at present impossible to say whether a permanent result will accrue. The method of operating is somewhat similar to that for glaucoma. The area of detachment is localised, and over the most dependent part of the detachment a large conjunctival flap is dissected up, and an oblique incision is made



FIG. 52. INSERTION OF A SILK DRAIN INTO THE SUBRETINAL SPACE.

through the sclera and chorioid. The thread is then inserted in a manner similar to that described under the operation for glaucoma.

PARACENTESIS OF THE ANTERIOR CHAMBER

Indications. Evacuation of the contents of the anterior chamber is performed for several conditions :

(i) To reduce the tension of the eye when due to an altered consistency of the aqueous, as for instance in cyclitis.

(ii) To evacuate pus from the anterior chamber following metastatic infection.

(iii) To evacuate the anterior chamber in bad corneal ulceration, especially when associated with hypopyon and tension, or to promote the healing of a chronic ulcer such as a Mooren's ulcer.

(iv) To examine the aqueous for organisms in cases of cyclitis following operation or of metastatic origin.

(v) To evacuate soft lens matter (see p. 21).

The operation is usually performed through an incision directly behind the limbus. In the case of corneal ulceration it is sometimes performed



FIG. 53. HOLLOW NEEDLE USED FOR PARACENTESIS OF THE ANTERIOR CHAMBER. This is used when it is desired to examine the aqueous humour bacteriologically. Care should be taken to see that the cutting blade is sufficiently wide to take the shaft of the needle.

broad needle is passed into the anterior chamber through an incision directly behind the limbus. The needle is then withdrawn and is usually followed by a rush of aqueous. The remainder of the aqueous is then evacuated by pressing the lower margin of the wound with an iris spatula. In some cases where a very tenacious hypopyon is present it may be withdrawn with the iris forceps. The only complication liable to occur is prolapse of the iris into the wound, which should be replaced with the spatula, or failing that, removed.

by dividing the base of the ulcer with a Graefe's knife (Sämisch's section). When collecting the aqueous for bacteriological examination, a sterile hollow needle with a point similar to a discission needle, attached to a hypodermic syringe, should be passed into the anterior chamber at the limbus and the fluid withdrawn into the syringe by an assistant (Fig. 53). The spot through which the needle is passed is first touched with the electro-cautery to ensure asepsis.

Instruments. Speculum, fixation forceps, bent broad needle, iris spatula.

Operation. Under cocaine. The puncture is usually made upwards and outwards unless there be some other special indication for its position, such as a mass of pus in the lower angle of the anterior chamber. The eye is fixed opposite the spot at which the puncture is to be made, and the bent

OPERATIONS FOR PENETRATING WOUNDS OF THE GLOBE

Indications. Of all the conditions which a surgeon is called upon to see, penetrating wounds of the globe may present the most difficult

problems as to treatment. The most important factors in their treatment and prognosis are—

1. *The time at which the patient presents himself for treatment* and the condition of the wound are all-important in the prognosis. Thus in the case of a wound which is obviously septic and going to terminate in panophthalmitis the eye should be eviscerated.

2. *The position and extent of the wound.* Formerly it was taught that if the ciliary body were wounded the eye should be excised. The reason for this was that these injuries were so frequently followed by sympathetic ophthalmia, owing to prolapse of the iris and ciliary body. It is now generally recognized that sympathetic ophthalmia only follows if the wound becomes septic, irido-cyclitis with keratitis punctata being present, and it is only after the latter symptom manifests itself that the eye should be excised, provided that the wound be not so extensive as to preclude all chance of recovery from the outset.

In wounds of the sclera all portions of the uveal tract and vitreous which prolapse should be removed, and the wound closed with sutures passed through the superficial episcleral tissue. Unless the wound be small the prognosis is not good, as it is liable to be followed by irido-cyclitis, or, if this does not occur, detachment of the retina may ensue, following on organization of the exudates in the vitreous.

Wounds of the cornea usually result in prolapse of the iris, which should be removed in the manner described under iridectomy (see p. 55).

3. *If the lens be injured.* Unless the wound amounts to little more than a punctured wound of the globe involving the lens, the prognosis is bad. The wound in the lens capsule and the breaking up of the lens mean the presence of soft matter in the anterior chamber—a condition which favours sepsis and is liable to produce increased tension from blocking the angle of the chamber. In patients under thirty the pupil should be dilated with atropine and the lens allowed to absorb—assisted at a later date by needling, when the eye has entirely settled down after the original injury. If the patient be over thirty it is often extremely difficult to decide whether extraction of the lens should be undertaken at the time of the injury or at a later date. The results of both procedures are very unsatisfactory, and the surgeon should be guided partly by the position and extent of the wound. Given these in a fairly favourable position, it is probable that immediate extraction will give the best result.

4. *If the eye contain a foreign body.* Usually these are pieces of metal or glass. The following points should be investigated to determine whether the foreign body be in the eye :

(i) The history of these accidents is usually the same. The patient

is chipping with a hammer and chisel, and a piece flies off and strikes the globe. In the case of glass it is usually a mineral-water bottle which bursts.

- (ii) The position and nature of the wound in the cornea and sclera.
- (iii) The condition of the anterior chamber—whether evacuated or not.
- (iv) The tension of the eye, which may be lowered.

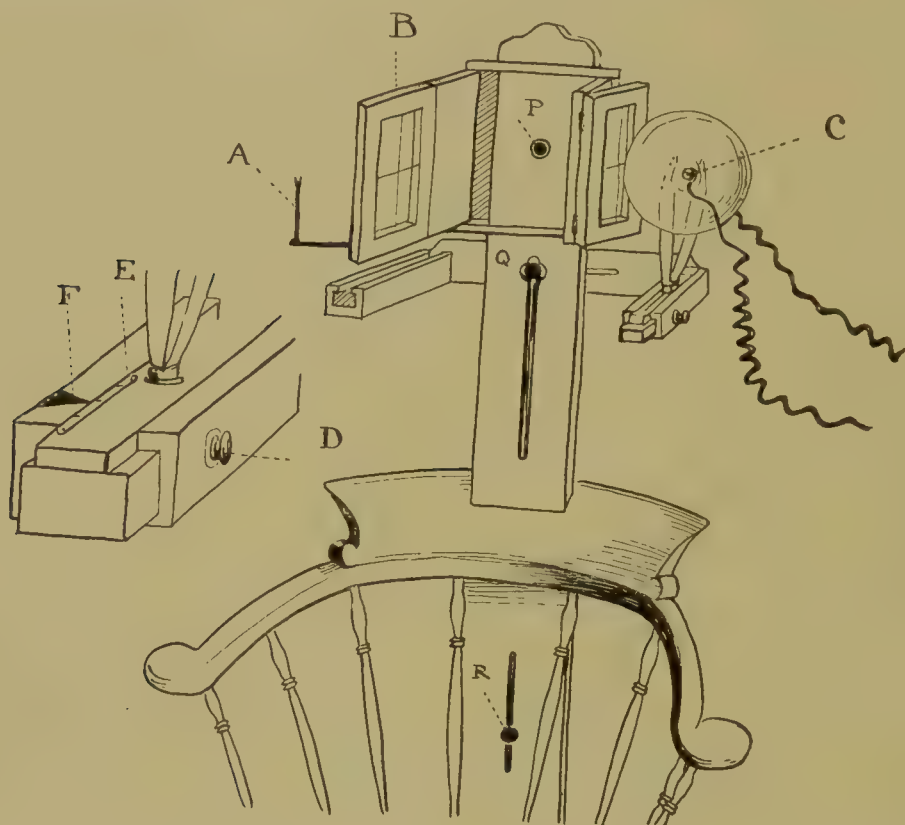

FIG. 54. AUTHOR'S CHAIR FOR THE LOCALISATION OF FOREIGN BODIES IN THE EYE BY THE X-RAYS. A is a rifle-sight for centring the anode, C, on the cross wire, B, behind which the photographic plate is subsequently placed. P is the screw clamping the head-piece on to the patient's head. Q is the screw for regulating the height of the tube and the distance from the patient. R is the screw for regulating the height of the head-piece. The inset shows the arm carrying the tube more highly magnified. E is the sliding arm carrying the tube for lateral displacement marked for stereoscopic photographs. F is the pointer for marking the position of the anode. D is the screw for clamping when in position.

- (v) The presence of a hole in the iris.
- (vi) The presence of traumatic cataract.
- (vii) Whether the foreign body is visible with the ophthalmoscope or by focal illumination.
- (viii) The localisation of the foreign body by the X-rays. The latter is the most important factor of all, since the foreign body may pass right through the globe and be embedded in the orbit.

Operative treatment. If the injury be a recent one and the foreign body a metal of magnetizable properties, it is best removed by an electro-magnet after localisation by the X-rays (Fig. 54). Sideroscopes have been used, but are not so satisfactory. If the foreign body be non-magnetizable, such as a piece of copper cap or manganese steel, an attempt may be made to remove it with forceps after localisation. If the foreign body be embedded in the lens it is often advisable to extract the lens together with it. If the foreign body be of glass, and it be only small, it is usually best left alone, unless capable of easy removal, e. g. if it be situated in the anterior chamber; the eye will often tolerate the presence of glass provided it be aseptic.

The eye should be removed—

- (i) If the wound be obviously septic.
- (ii) If the wound be very large, more especially if the lens be injured.
- (iii) If the foreign body be a large piece of metal and cannot be extracted.
- (iv) If the eye does not settle down after one of the operations described below, especially if irido-cyclitis with keratitis punctata should have supervened.

If the injury be of long standing. It is of little use as a rule attempting to extract a foreign body from the eye after three days, unless it be loose in the vitreous or embedded in the lens, as it becomes surrounded by lymph. Under these circumstances it is better to leave it alone, or, if it be causing signs of irritation, to enucleate the eye.

ELECTRO-MAGNET OPERATIONS

Magnets for the removal of magnetizable foreign bodies from the eye are of two types—(1) a small magnet, which is inserted into the globe, (2) a giant magnet, which is used to attract the foreign body in the eye from the outside.

Surgeons differ as to which is the best method to employ. The statistical results of both are about the same. Many surgeons in this country, and with them the author, prefer the small magnet, especially of the recent more powerful type (Hirschberg), which runs off the main electric current, for the following reasons: it is more accurate (after localisation by the X-rays), there is less trauma to the globe involved, it is more portable, and, when the foreign body is in the anterior or the posterior chamber, it is much easier to extract it with a small magnet than with a large one.

With the small magnet. **Instruments.** Beer's knife, fixation forceps, magnet (Fig. 55), and suture. The points of the magnet, which are detachable, are sterilized by boiling.

Operation. The foreign body is first localised accurately by means of the X-rays. If it lies near the wound of entrance the magnet-point is inserted, the electric circuit completed, and the foreign body withdrawn, the wound of entrance being enlarged if necessary. If the foreign body lies at some distance from the wound, as for instance in the vitreous, an antero-posterior incision is made in the sclera, as near to it as possible, by plunging the knife through the conjunctiva and the sclera, the former having previously been drawn to one side so as to form a valvular opening. The size of the incision should be such that it will admit the point of the magnet and allow the foreign body to come out, the size of the foreign body being judged by the X-ray photograph. After the knife has

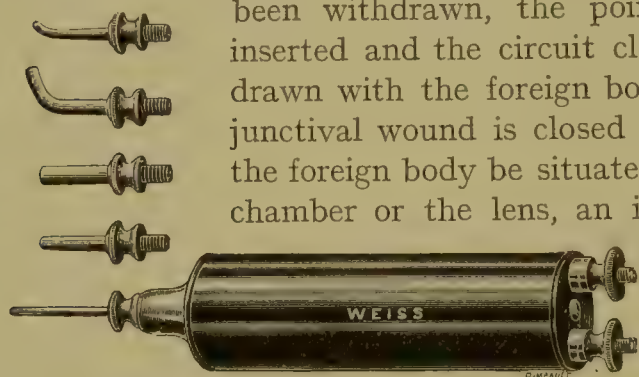

FIG. 55. SMALL ELECTRO-MAGNET FOR EXTRACTING PIECES OF STEEL FROM THE EYE. It is made to work direct off the electric main.

been withdrawn, the point of the electro-magnet is inserted and the circuit closed, the magnet being withdrawn with the foreign body attached to it. The conjunctival wound is closed by a suture if necessary. If the foreign body be situated in the anterior or posterior chamber or the lens, an incision should be made into

the anterior chamber with a keratome, the point of the magnet inserted, and the foreign body withdrawn. In cases in which the foreign body is deeply embedded in the lens, more especially in

patients over thirty years of age, extraction of the lens together with the foreign body should be performed:

Complications. *Immediate.* Failure to extract the foreign body may arise from—

1. The foreign body being embedded in lymph. It is therefore of the utmost importance that the operation should be performed as soon as possible after the injury.
2. The foreign body being deeply embedded in the sclerotic so that the magnet will not exert sufficient traction to withdraw it.
3. The foreign body being non-magnetic (all steel is not magnetic).
4. Too small a wound being made for its extraction, the metal being wiped off on the edges of the wound as the magnet is withdrawn.
5. Insufficient power in the magnet.

Remote. 1. Panophthalmitis, which must be treated by evisceration.

2. Irido-cyclitis; if this be prolonged, and keratitis punctata appear, enucleation should be performed.

3. Traumatic cataract; this may subsequently require needling.

4. Detached retina as the result of organization in the vitreous ; this may occur months after the original injury.

With the giant magnet. The foreign body should have been previously localised by the X-rays, and its position and size determined, so that it may be removed by the shortest possible route and with the least amount of injury to the eye.

Instruments. Giant magnet (Fig. 56), steel spatula. (Watches and magnetizable metal should be removed from both the patient and the surgeon.)

Operation. Under atropine and cocaine. The patient is at first seated in a chair some three feet in front of the magnet, the eyelids being held apart by the surgeon ; the electric circuit is closed. The patient's head is next gradually advanced towards the magnet. If a foreign body be present in the eye and be magnetizable, the patient will usually withdraw his head or cry out with pain, and the foreign body may be seen bulging forward the iris from the posterior chamber. From this position it may be removed by manipulating the head and eye in relation to the magnet so as to withdraw it into the anterior chamber, from whence it is removed through the entrance wound or an incision at the limbus either by the giant magnet directly applied to the wound or by magnetizing a steel spatula which is inserted into the anterior chamber and connected with the magnet by a flexible steel cable. The small magnet previously described may be used, or the foreign body removed by means of iris forceps.

A piece of steel in the vitreous always travels round the posterior surface of the lens and through the suspensory ligament, and does not injure the lens capsule.

Complications. These are similar to those described under the small magnet operation.



FIG. 56. GIANT ELECTRO-MAGNET. The current is turned on by means of the foot pedal.

CHAPTER V

OPERATIONS UPON THE CORNEA AND CONJUNCTIVA

OPERATIONS UPON THE CORNEA

REMOVAL OF A FOREIGN BODY FROM THE CORNEA

REMOVAL of a foreign body from the cornea requires a good light (focal illumination). The use of a binocular lens is also of service. Foreign bodies lodged on the surface of the cornea can be removed easily under cocaine with a spud. If the foreign body be deeply embedded in the cornea, a fine sterile discission needle should be used. When a foreign body, such as a chip of iron, is deeply embedded, the needle should be inserted slightly to one side of the entrance wound and passed beneath the foreign body so as to lift it from its bed. When the foreign body has partially penetrated the anterior chamber but still lies in the cornea, an incision should be made with a keratome at the limbus and the foreign body pushed back through the entrance wound with the aid of an iris spatula. If the foreign body be iron, the electro-magnet may be of use, and in this case should be tried before resorting to an incision in the anterior chamber. A stain is left frequently after the removal of foreign bodies; this should be removed as far as possible. Subsequently the eye should be bandaged for a few days and bathed with boric lotion. Atropine should be instilled if there be any signs of infiltration around the wound.

CAUTERIZATION OF THE CORNEA

Either a chemical or the actual cautery may be used.

Indications. *Corneal ulceration.* The cornea being extremely dense, organisms do not penetrate very deeply into its substance, so that destruction of the bacteria is effected by cauterization of the spreading portion of an ulcer; the albumin is also coagulated and so a barrier is presented to their advance.

Operation. The eye is thoroughly cocainized, and the spreading portion of the ulcer is first defined by staining with fluorescine, washing away the excess of stain with boric lotion.

By a chemical caustic. Liquefied carbolic (carbolic acid crystals liquefied in 10 % of water) is applied upon a sharpened match. Any

excess should be removed so as to prevent its running on to the cornea. A speculum is inserted and the cornea is dried by blotting with cigarette paper; the stained area is lightly touched with the point of the stick, particular attention being paid to the spreading margin. A dense white plaque is the result; this usually clears up in a few days. Atropine ointment is applied daily to the conjunctival sac.

FIG. 57. ELECTRO-CAUTERY.

By the actual cautery. The electro-cautery (Fig. 57) point should be extremely fine and only raised to a dull red heat. The stained area should be touched lightly with the point.

The actual cautery is best for serpiginous corneal ulcers, carbolic acid being more satisfactory for those of the vesicular type.

OPERATIONS FOR CONICAL CORNEA

Indications. Since the operation for conical cornea is not without serious risks, it should only be undertaken when the vision cannot be improved with glasses to $\frac{6}{18}$; high + or — cylinders will often yield satisfactory results. The object of all forms of operation is the flattening of the cone.

Operation. This may be carried out either by excision of the apex of the cone or by cauterization.

Excision of the apex of the cone is probably the more satisfactory method, although it is somewhat more difficult to perform. The object of the operation is to remove an elliptical portion of the whole thickness of the cornea from the apex of the cone, the long axis of the ellipse being placed horizontally. It leaves the eye with only a minute scar as compared with the nebula produced by the cautery, which is often so great as to require an optical iridectomy to restore vision.

Instruments. Speculum, fixation forceps, a narrow Graefe's knife, straight iris forceps, and scissors.

The operation is done under cocaine, atropine having been previously instilled.

First step. The apex of the cone is transfixed by the Graefe's knife with the blade directed slightly upwards and forwards, the knife being made to cut out. The cornea in this situation is extremely thin, being

often not more than 1 mm. in thickness. The length of the incision should not exceed 2 mm.

Second step. The flap of corneal tissue thus made is seized with the straight iris forceps and removed with iris scissors, producing a small elliptical opening. The chief difficulty of the operation is the seizing of the corneal flap, which is most difficult to hold; care must be taken not to injure the lens capsule with the iris forceps or scissors when the cornea has collapsed as the result of the evacuation of the anterior chamber. The eye should be firmly bandaged subsequently, and the patient kept in bed until the anterior chamber has re-formed.

Complications. *Slow re-formation of the anterior chamber.* The anterior chamber will often take two or three weeks to re-form, owing to the hole in the cornea not closing. During this time the eye is open to septic infection and therefore the greatest care should be taken to keep it aseptic when dressing it. For this reason and also because the following complications are due to the same cause, it is desirable to remove as little corneal tissue as possible in performing the operation. It is probable that conjunctivoplasty (see p. 77) would considerably facilitate the rapid closure of the wound.

Anterior polar cataract may result from prolonged contact of the lens with the wound in the cornea. As a rule this seldom interferes much with vision.

Anterior synechiæ from incarceration of the iris in the wound occasionally result and may require subsequent division.

Acute glaucoma is by no means an infrequent complication—indeed, the author has seen four successive cases of conical cornea, operated on both by excision and by the cautery, followed by this complication. It is probably due to adhesion of the root of the iris to the back of the cornea during the time the anterior chamber is empty. It can usually be relieved by an iridectomy, or trephining the sclera.

The electro-cautery operation. The operation generally adopted is known as the target operation. It consists in surrounding the apex of the cone with two rings of cautery marks, the outer made at a dull-red heat, the inner with the point slightly brighter, whilst the apex is cauterized at a red heat, so that rings of different depth are obtained. Cauterization of the apex should stop just short of perforation, the inner ring being deeper than the outer. With this method secondary glaucoma and anterior synechiæ are not so liable to occur. On the other hand, an optical iridectomy has to be performed more frequently. A few surgeons still cauterize the apex of the cone until a perforation is produced. This latter operation seems to have the disadvantages of both methods and the advantages of neither.

REMOVAL OF TUMOURS INVOLVING THE CORNEA

Tumours which involve the cornea are usually secondary to tumours occurring at the limbus. The chief of these are : *simple*—dermoid patches, moles of the limbus ; *malignant*—sarcoma, endothelioma, epithelioma. Dermoid patches should be shaved off as close to the cornea as possible ; the white area left after their removal can be improved by tattooing.

Malignant tumours in very early stages may be removed locally with scissors and forceps, the cautery being applied to their base, since they do not tend to invade the sclera deeply.

TATTOOING THE CORNEA

Indications. (i) To do away with the blinding effects of light through a scar after iridectomy has been performed (see p. 44).

(ii) To simulate a pupil on a white scarred cornea.



FIG. 58. TATTOOING NEEDLES.

The operation is not without risks, as it may light up old inflammation in a previously quiet eye. Panophthalmitis and sympathetic ophthalmia have both been known to follow it. The pricking of the needle may carry in epithelium and implantation dermoids may arise.

Instruments. A fine single needle is generally used, occasionally a bundle of needles (Fig. 58).

Operation. Under cocaine. Chinese ink, sterilized and prepared by rubbing up with 1-6,000 perchloride of mercury, is smeared over the area to be tattooed. Multiple punctures in an oblique direction are then made into the cornea over the area desired. More paste is then rubbed in over this area. The cornea should be intensely black after the operation, as a certain amount of the ink is carried away by phagocytosis and shedding of the epithelium. Subsequent reaction may be reduced by means of an iced compress. Atropine should be instilled.

SCRAPING CALCAREOUS FILMS

Calcareous films, when not associated with active irido-cyclitis, may be removed with advantage to the vision. Care should be taken to see that no keratitis punctata is present before the operation is undertaken.

Instruments. Speculum, fixation forceps, a spoon which should have rather a blunt edge.

Operation. Under cocaine. The area is very lightly scraped with the spoon. The calcareous changes are in the deeper layers of the epithelium and the anterior elastic lamina, and hence are easily removed. The scraping should be carried well beyond the apparent margin of the film. The epithelium often takes some time to regenerate. As a rule the results are satisfactory, although the film is apt to recur in the course of years, but it may be removed again if necessary.

OPERATIONS UPON THE CONJUNCTIVA

THE REMOVAL OF FOREIGN BODIES

Foreign bodies lodged in the conjunctival sac, unless embedded in the conjunctiva, are usually found by the surgeon under the upper lid, the subtarsal sulcus being a favourite situation. They are easily removed with a spud or needle, after the instillation of a drop of 4% cocaine solution. Subsequently the eye should be bandaged for a few hours until the effect of the cocaine has passed off, as in wiping the eye the patient may wipe off the epithelium of the cornea whilst it is insensitive from the cocaine.

In order to evert the upper lid the patient is made to look strongly down, the eyelashes are seized between the thumb and forefinger of the left hand, the skin of the upper lid is pushed down above the tarsal cartilage with the thumb of the right hand, and the lid is everted by pulling it upwards against the point of the thumb.

OPERATION FOR PTERYGIUM

Indications. A pterygium should be removed when advancing across the cornea, especially when the pupillary area is becoming involved. The operation of ablation is the one now generally in use.

Instruments. Speculum, straight iris forceps, small sharp-pointed scissors.

Operation. Under adrenalin and cocaine the neck of the pterygium is seized with the forceps and the body and neck are carefully dissected from the conjunctiva. The body and neck should be very carefully separated right up to the corneal margin by means of forceps and scissors. The head is then stripped off the cornea with a sharp pull. The wound in the conjunctiva should be subsequently closed with fine sutures, otherwise the disease will certainly recur. In stripping the head from the cornea some of the epithelium may be torn off with it. This usually regenerates without impairing the vision.

EXPRESSION

This is an operation for the removal of follicular formations in the conjunctiva, and is used more especially in trachoma.

Instruments. Graddy's forceps (Fig. 59), fixation forceps.

Operation. The operation may be performed under cocaine and adrenalin, a little solid cocaine being rubbed into the area to be expressed. In severe cases in which both eyes are affected, and in small children, a general anæsthetic may be necessary.

Although a number of instruments are in use, perhaps the best, and certainly the least painful, is Graddy's forceps. In the case of the upper lid it is everted, one blade of the forceps being passed into the fornix, the other being placed over the upper surface of the everted lid. A gentle

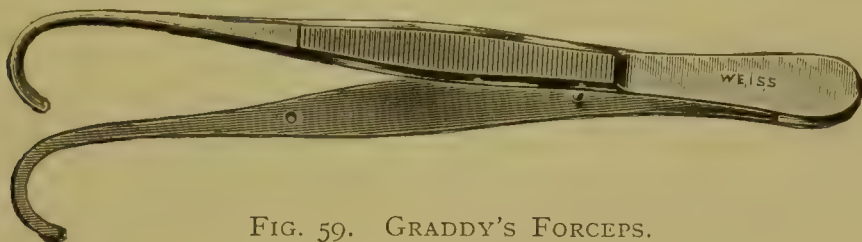

FIG. 59. GRADDY'S FORCEPS.

steady pressure is applied, and the lid is drawn out between the blades. In this way as much of the conjunctiva is gone over as is necessary. The lower fornix is best expressed by picking up the loose fold of the fornix with ordinary forceps and then expressing with Graddy's.

If only one or two follicles be present, they can be picked up with the ordinary fine dissecting forceps and expressed, but when situated on the tarsus the follicles are best enucleated with a spud; a solution of 1 in 50 perchloride of mercury in glycerine is then rubbed into the conjunctiva. The operation may have to be repeated several times as new follicles form.

CONJUNCTIVOPLASTY

Conjunctivoplasty is an operation for the transplantation of a flap of conjunctiva to cover some loss of substance or defect in the continuity of the globe.

Indications. The operation may be necessary—

- (i) To close large recent wounds of the cornea.
- (ii) To close the wound made by the excision of a cystoid scar.
- (iii) To facilitate the healing of a clean ulcer such as Mooren's ulcer, or to cover the aperture made by an ulcer that has perforated.

(iv) In the treatment of conical cornea by excision of the apex of the cone, it might facilitate the rapid closure of the wound and assist in flattening of the cornea.

Operation. *First method.* Under cocaine. A flap of conjunctiva is raised from around the limbus, having its base as near the area to be covered as possible; its breadth should be one and a half times the width of the area to be covered. This flap is drawn across the defect in the cornea and stitched to the conjunctiva on the other side; the wound made in raising the flap should be allowed to heal by granulation.

The stitches holding the flap in position cut through in two or three days, but by that time their purpose will have been served. If the flap be still adherent to the wound its base may be divided and any superfluous tissue removed; the remainder will disappear rapidly.

Second method. The conjunctiva is dissected up all round the cornea as close to the limbus as possible, and backwards as far as the insertion of the recti. A purse-string suture is then inserted around its margins and drawn tight so that the whole cornea is covered by conjunctiva. The operation is suitable for cases in which large areas have to be covered.

REMOVAL OF TARSAL CYSTS

The tarsal glands being embedded in the tarsal plate, cysts in them present both on the conjunctival surface and towards the skin, but the contents are always evacuated from the former.

Instruments. Walton's iris knife, sharp spoon.

Operation. Under adrenalin and cocaine. The eyelid is everted and a drop of the solution is injected into the cyst with a hypodermic syringe. A vertical stab is made into the cyst with the knife and the contents are then evacuated with a sharp spoon.

Difficulty may arise in fixing the cyst whilst making the incision; this is best obviated by holding the everted lid between the finger and thumb.

In some cases, when the cyst has persisted for a considerable time, the sac-wall becomes so thickened that it has to be dissected out before the mass in the lid will disappear.

CHAPTER VI

OPERATIONS UPON THE EXTRA-OCULAR MUSCLES

SQUINT OPERATIONS

Indications. Operations upon eyes with concomitant squint are undertaken for two purposes :

(i) For cosmetic reasons, to remedy a deformity due to a squinting eye which is amblyopic.

(ii) To rectify the muscular equilibrium in alternating or latent squints, so that binocular vision may be regained.

When the operation is performed for the latter reason the adjustment will naturally have to be much more accurate than for the former, so as to bring about the superimposition of the images falling on each macula. The muscular balance is interfered with by the administration of a general anæsthetic, and therefore the results cannot be gauged accurately. Thus it is desirable that operations upon the ocular muscles should be performed under local anæsthesia. This is usually possible, except in the case of very small children.

During and after the operation muscular equilibrium is tested by means of an electric light fixed to the ceiling immediately over the head of the patient (see Fig. 1). The room is darkened and the patient is made to look at the light. In a case with an amblyopic eye the reflection of the light should appear in the middle of each cornea if the eye be properly adjusted. In cases where good vision is present in both eyes the Maddox rod test should be used, the rod being placed before the eye not being operated on ; the bar of light produced by the rod should pass through or within a few inches of the light if the adjustment has been performed accurately.

The tendons of the recti muscles are inserted into the globe at the following distances from the corneo-scleral junction : medial, 5 mm. ; inferior, 6 mm. ; lateral, 7 mm. ; superior, 8 mm. Each muscle is held in place by expansions on either side of the tendon as well as by the tendinous insertions. Division of these expansions allows a greater retraction of the muscle and is, therefore, to be undertaken when a considerable degree of squint has to be overcome. On the other hand, there will be a danger that the muscle may not regain a proper attach-

ment to the globe if division be too freely performed, and a squint in the opposite direction may result ; proptosis also may be caused thereby. It is, therefore, better to combine tenotomy with advancement in high degrees of squint over twenty degrees convergent and in all cases of constant divergence. This is usually better than performing a tenotomy in the other eye, as there still remains the muscle of the other eye in reserve to tenotomize if necessary, if the advancement be insufficient to correct the squint. Further, it is much easier to rectify a muscular error by accurate tenotomy than by advancement. Division of the tendon of the medial rectus only, without its expansion, will usually rectify cases of latent convergent strabismus with a deviation of about 12° prism (Maddox test). Cases of latent divergent strabismus of about 8° prism (Maddox test) require complete division of the tendon of the lateral rectus, and, in some cases, of the expansion as well. Tenotomy of the superior rectus for hyperphoria should only be undertaken in bad cases ; that is to say, of over 12° prism, any lateral deviation being first corrected, as occasionally the correction of the lateral deviation, especially when this is due to the faulty insertion of a muscle, will sometimes correct the hyperphoria present.

Partial tenotomies are performed by some surgeons for the correction of latent muscular errors, but the experience of most in this country is that little benefit is gained unless the tendon be completely divided. Tendon-lengthening by various methods has been performed, but has not come into general use.

After all operations upon the ocular muscles both eyes should be occluded to keep the eyes at rest whilst the muscle is gaining its fresh attachment to the globe ; this usually takes about seven days, after which time both eyes should be uncovered, and if there is a tendency to convergence atropine should be used. Glasses correcting any error of refraction should be worn.

TENOTOMY

Tenotomy may be performed by (1) the open, or (2) the subconjunctival method.

Instruments. Speculum, straight blunt-pointed scissors, strabismus hook, needle and silk, needle-holder.

Operation. The operation is performed under adrenalin and cocaine.

1. *By the open method.* The surgeon stands on the right side facing the patient when dividing the right lateral or the left medial rectus, but at the head of the table when dividing the right medial or the left lateral rectus.

First step. The speculum is inserted and the patient is made to look away from the muscle to be divided. The conjunctiva is freely divided vertically with scissors directly over the insertion of the tendon into the globe (see Fig. 60) and dissected backwards.

Second step. The tendon of the muscle is then seized with fixation forceps and button-holed about its centre as close to the globe as possible (Fig. 61). The lower blade of the scissors is then passed through the

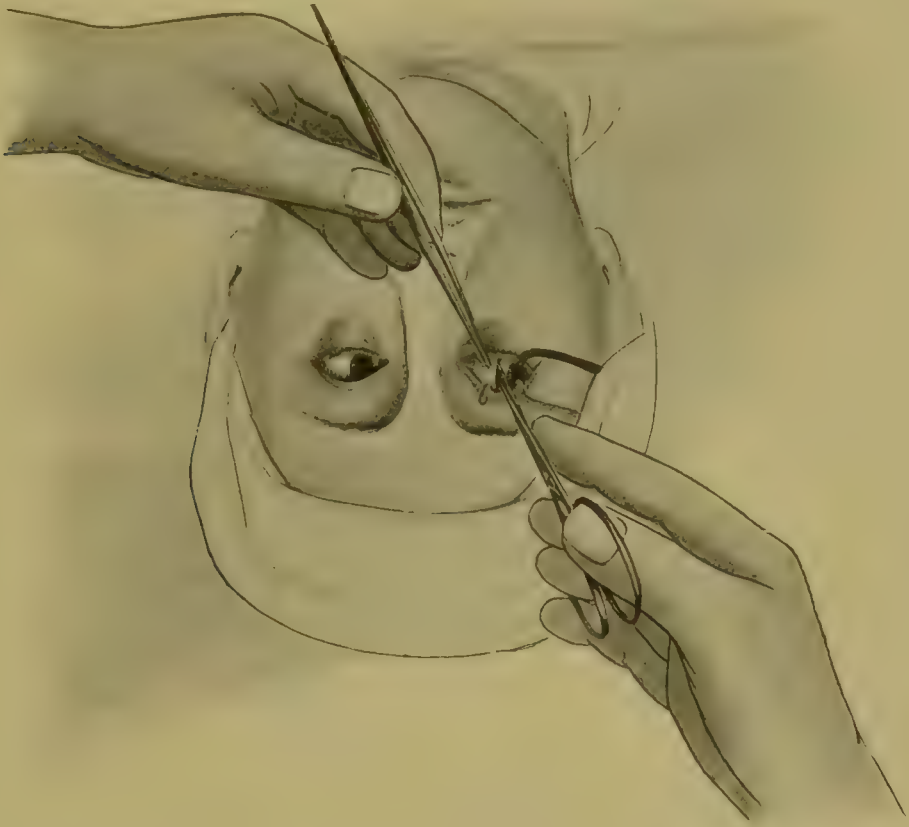

FIG. 60. TENOTOMY. Showing the method of holding the scissors and the position of the hands.

hole in the tendon, and the rest of the tendon and its expansions are divided upwards and downwards to the extent required to bring the eye straight as tested by its appearance or by the Maddox rod test. The strabismus hook may be inserted, both upwards and downwards, to see that the tendon is properly divided, but all pulling on the muscle with a hook should be avoided, as it is painful and disturbs the muscular equilibrium. The conjunctiva is then brought together with a fine silk suture. If the squint be over-corrected by the tenotomy, a deep hold should be taken with the stitch so as to draw the eye back into position.

2. *By the subconjunctival method.* This is unsatisfactory in that accurate adjustment by division of the expansion of the bulbar fascia is not possible. It is painful, and is sometimes followed by a troublesome hæmorrhage into the bulbar fascia. Occasionally it may be of use in some cases of amblyopic eyes where a small wound is desirable. The conjunctiva is button-holed below the tendon, and separated from the surface of the muscle. The bulbar fascia is then opened below the tendon, a strabismus hook is passed through the opening with its concavity against

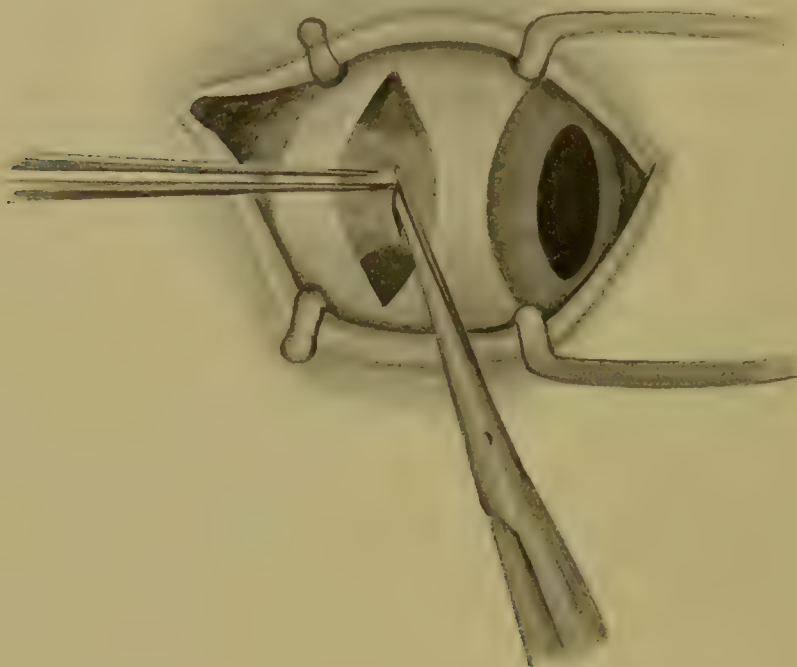

FIG. 61. TENOTOMY BY THE OPEN METHOD. The tendon is first button-holed about its centre and the expansions are then divided upwards and downwards to the required extent.

the globe, and is then rotated upwards beneath the tendon, which is subsequently divided between the hook and the globe.

Complications. These may be immediate or remote.

Immediate. 1. *Hæmorrhage into the bulbar fascia*, leading to intense proptosis, only occurs when the subconjunctival method is adopted. As a rule, the hæmorrhage ceases on the application of pressure, but occasionally it may be necessary to open up the wound and turn out the blood-clot.

2. *Perforation of the globe* has been known to occur during the division of a tendon in an obstreperous patient. It should be treated as a wound of the sclera (see p. 67).

3. *Inflammation of the bulbar fascia* very rarely occurs, but may lead to matting down of all the extra-ocular muscles and defective movements of the globe. Panophthalmitis has been known to follow this condition.

Remote. 1. *Failure to correct the muscular error.* If the error be large it must be rectified by tenotomy of the corresponding muscle of the other eye or by the advancement of the opposing muscle of the same eye. This should not be undertaken until five or six weeks have elapsed since the previous operation.

2. *Over-correction of the muscular error at the time of the operation* may be remedied by stitching the tenotomized muscle forward to the extent required to bring the eye straight. Advancement of the tenotomized muscle should be performed if the over-correction be only discovered after the operation. In cases with binocular vision lesser degrees of deviation may be corrected with prisms if they are causing symptoms, while small errors of over-correction, of about 3° prism, often disappear after the first few weeks.

3. *Defective movement in the tenotomized muscle* is usually present for the first week or two after the operation, but recovery usually takes place after the muscle has regained its attachment to the globe; it may persist, however, to a slight extent; this is most liable to occur after free division of the tendon and its expansion (more especially in the case of the lateral rectus), or because the tendon has not been divided close enough to the globe. In patients with previous binocular vision diplopia is present after the operation on turning the eyes towards the same side as the tenotomized muscle, but this usually disappears.

4. *A granulation* may form at the site of the tenotomy wound. It may be due to a tag hanging from the wound or to a portion of a stitch that has been imperfectly removed. It should be snipped off with scissors and the conjunctiva drawn together over its base.

5. *Proptosis* may result from too free a division of a tendon.

6. *Retraction of the caruncle* is best avoided by closing the conjunctival wound with a stitch, and thus pulling the caruncle forward.

ADVANCEMENT

Advancement is an operation undertaken to rectify a squint by forming a fresh attachment for one of the ocular muscles nearer the cornea, and at the same time shortening it. There are three main types of operation performed:

1. The capsulo-muscular, in which the tendon, together with the attachment of the bulbar fascia to it, is advanced.

2. The tendon only is isolated, shortened, and advanced.

3. The tendon is shortened by folding it upon itself.

The first operation is by far the most satisfactory of these, owing to the fact that a broader new insertion of the muscle is obtained, which is less likely to yield subsequently ; it is the operation usually performed in this country.

The chief cause of unsatisfactory results after advancement operations is the cutting through of the sutures holding the tendon in position. The various operations, which are some fourteen in number and have mostly their respective surgeon's name attached, differ principally in the method of insertion of these sutures. Whichever method of inserting sutures be used, the main factors which aim at preventing the stitches from cutting out are (1) that the stitches should take a good hold in the scleral tissue and stump of the divided tendon on the corneal side of the wound, for the passing of which it is most essential that the needles should be sharp ; (2) that complete rest of the muscles should be ensured by bandaging both eyes for the first seven days after the operation ; (3) that

FIG. 62. PRINCE'S FORCEPS FOR ADVANCEMENT. Care should be taken to see that the spring catch holds satisfactorily.

the opposing muscle should be tenotomized so as to prevent traction on the sutures.

Of the many operations that have been devised the capsulo-muscular advancement or some modification of it is most frequently used.

Instruments. Speculum, straight scissors, fixation forceps, Prince's advancement forceps (Fig. 62), four sharp needles and strong silk, needle-holder.

Operation. Under adrenalin and cocaine. *First step.* The patient is made to look away from the side on which is the muscle to be advanced, and the conjunctiva over the muscle is freely divided with scissors, by a curved incision with the convexity towards the cornea, and dissected back.

Second step. The bulbar fascia is button-holed by a small incision well above or below the tendon. A tenotomy hook is passed beneath the tendon and its expansion and brought out through a small hole in the bulbar fascia on the opposite side of the tendon. The smooth blade of Prince's forceps is then inserted in place of the hook, and the tendon with its expansion is grasped between the blades. The forceps are given

to an assistant, who should avoid all traction on the muscle. The eye is then rotated in the direction of the muscle to be advanced, and tenotomy of the opposing muscle is performed by the open method.

Third step. The muscle to be advanced and its expansion, which are clamped between the blades of Prince's forceps, are separated from the globe with the scissors and given again to the assistant to hold. Three strong silk sutures are passed in the following order, middle, upper, and lower, first through the conjunctival and episcleral tissue and stump of the tendon on the corneal side of the wound and then as far back as possible through the muscle and out through the conjunctiva near the cut margin on the other side of the wound (Fig. 63). Care should be

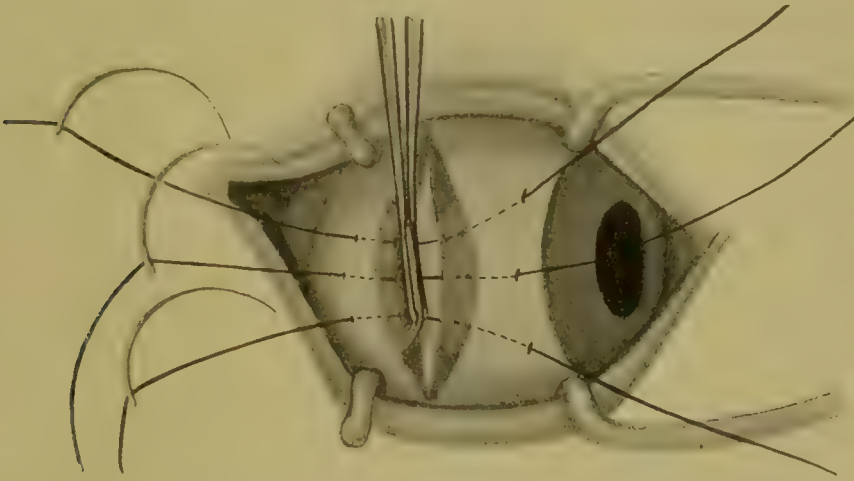

FIG. 63. ADVANCEMENT BY THE THREE-STITCH METHOD. Showing the sutures in position. A firm hold on the sclera to the corneal side of the wound is essential to the success of the operation.

taken that the middle stitch is passed through the episcleral tissue exactly opposite the horizontal plane of the cornea and the central portion of the tendon. The portion of the tendon and capsule within the grasp of the forceps is then removed with scissors by cutting close to the blades of the Prince's forceps, taking care not to cut the sutures.

Fourth step. The middle suture should be first tightened to the extent required to bring the eye straight. The upper and lower sutures are then tied.

If, on testing with the Maddox rod, the error be found to be slightly over-corrected by the advancement, the eye can be drawn back by taking a firm hold with the conjunctival stitch over the tenotomy wound. The conjunctival stitch may be removed on the fourth day, but the stitches holding the advanced muscle in position should not be removed till after the tenth day. Atropine in both eyes is desirable, especially when

there is any tendency to convergence. Glasses should be worn on uncovering the eyes.

Complications. 1. *The eyes may not be straight after the operation.* No further operation for rectification should be undertaken for at least two or three months. If there be a tendency to convergence, glasses should be worn and atropine used. Small latent errors may be corrected by prisms. *If the muscular error be insufficiently corrected* tenotomy may be performed on the other eye. *If the muscular error be over-corrected* it may also require tenotomy on the other eye, the adjustment by tenotomy being more accurate than that by advancement.

2. *Thickening over the site of the advanced muscle* usually disappears in a few months.

Other complications as described under tenotomy may occur (see p. 82).

CHAPTER VII

ENUCLEATION OF THE GLOBE AND ALLIED OPERATIONS

THE principal substitutes for simple enucleation are evisceration, Mules's and Frost's operations.

ENUCLEATION

Enucleation is the removal of the globe from the bulbar fascia.

Indications. Enucleation should be performed in preference to Mules's operation in—

- (i) Malignant tumours.
- (ii) Injuries followed by cyclitis.
- (iii) Painful blind eyes.

In *malignant tumours* enucleation should only be performed when there are no signs of extra-ocular extension. If extra-ocular extension be present, evisceration of the orbit should be performed, provided there be no evidence of general metastasis. In cases of glioma of the retina it is especially desirable that the optic nerve should be cut as far back as possible and the cross-section carefully examined for gliomatous tissue, since the disease spreads to the brain along this structure.

In *injuries followed by non-suppurative cyclitis* enucleation or Frost's operation is preferable to Mules's operation, since cases have been recorded of sympathetic ophthalmia following the latter operation, and it is these cases of non-suppurative cyclitis which are especially prone to give rise to that disease.

Blind painful eyes, especially when affected with glaucoma, are best removed, as occasionally the underlying cause, when not known, may prove to be an intra-ocular growth.

Instruments. Speculum, fixation forceps (two pairs), straight scissors, strabismus hook, strong curved scissors.

Operation. Before the anæsthetic is administered the forehead should be marked over the eye to be enucleated, so as to guard against the accident of removing the wrong eye. It is usual, at any rate in the case of hospital patients, to get their written consent for the operation.

First step. The speculum is inserted. In the case of the right eye the conjunctiva is seized with the fixation forceps downwards and

laterally, or, in the case of the left eye, downwards and medially. The straight scissors being held with the right thumb and ring finger, the conjunctiva is divided freely all the way round, as close as possible to the cornea, and dissected back.

Second step. The bulbar fascia is opened below the lateral rectus by grasping it with forceps and button-holing it with the scissors. The strabismus hook is passed through the opening made in the bulbar fascia capsule with its concavity against the globe, turned upwards beneath the tendon, and the latter is pulled well forward and freely divided from above downwards between the hook and the globe. The superior and inferior recti are treated in a similar manner. In dividing the medial rectus, a small portion should be left attached to the globe, so that

subsequently it can be grasped with forceps to rotate the globe laterally when dividing the optic nerve.

Third step. The globe is dislocated between the lids by opening the speculum widely and pressing it backwards. If the globe will not dislocate, it is either because the tendons are imperfectly divided, or



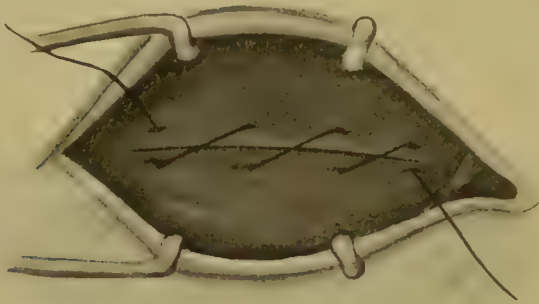

FIG. 64. ENUCLEATION. Method of suturing the conjunctiva; the suture requires no knot.

the palpebral aperture is too small to allow of its delivery; the latter is liable to be the case in small children or in those with a staphylo-matous globe. In such cases the palpebral fissure should be enlarged by dividing the lateral canthus.

The *fourth step* is the division of the optic nerve. The globe is rotated strongly laterally, either by pulling on the tendon of the medial rectus or by pulling the globe outwards with the finger; the optic nerve is felt for by passing the strong curved scissors behind the globe. When the nerve is defined the blades are opened widely, pressed backwards, and the nerve divided. The globe is then pulled forward with the finger, and the oblique muscles and remaining attachments divided. Hæmorrhage is easily controlled by pressure and the use of adrenalin.

Fifth step. When the bleeding has ceased, the conjunctival wound is united in a horizontal direction by means of a thick silk suture running over and over; no knot is required and the ends are left long, so that it may subsequently be removed easily (Fig. 64). The usual dressings are applied with a firm pressure bandage for the first six hours. The

suture should be removed at the end of the seventh day. No artificial eye should be worn for at least six weeks after the operation, and then only for a few hours at a time until the conjunctiva becomes accustomed to it. It should always be taken out at night.

Complications. These may be immediate or remote.

Immediate. *Cutting into the globe.* This may occur during the division of the optic nerve, and is usually due to imperfect dislocation of the globe. Although of little consequence as a rule, it may be extremely serious, as for instance in the case of an intra-ocular growth, when it is conceivable that a portion of it might be left behind. If this accident should happen, the portion of the sclera and chorioid left behind should be carefully sought for and removed.

Adhesion of the bulbar fascia. Eyes that have been the subject of acute inflammation are much more difficult to enucleate, owing to adhesion of the surfaces of the bulbar fascia. In these cases the globe has practically to be dissected out of that structure.

Remote. *Hæmorrhage* into the stump may occur, leading to proptosis of the conjunctiva and extravasation into the eyelids and beneath the skin of the face. The use of a firm pressure bandage and the omission of the suture is usually sufficient to prevent this occurring, but the blood-clot may have to be turned out and the bleeding-point sought for and ligatured.

Granulations and polypi in the socket are usually the result of leaving some tag of tissue between the margins of the wound, and are therefore more likely to occur when no suture is used to close the wound. They should be removed with forceps and scissors.

Polypoid masses sometimes form in a socket as the result of an imperfect artificial eye causing an œdematous condition of the conjunctiva. They should not be removed, owing to the contraction caused thereby, but the artificial eye should be left out, when they will often disappear.

Contracted socket is usually the result of an imperfectly performed enucleation or loss of large portions of the conjunctiva; for the operations for its relief, see p. 93.

EVISCERATION

Evisceration is the removal of the intra-ocular contents.

Indications. It is the ideal operation for a suppurating globe; in these cases enucleation is contra-indicated because the lymph-space round the optic nerve is opened up by the division of the latter and the inflammation may spread directly to the meninges.

Instruments. Speculum, fixation forceps, Beer's knife, scissors, scoop, and stitches.

Operation. A general anæsthetic is necessary.

First step. The eye is transfixed about 4 mm. behind the corneo-scleral junction with a Beer's knife, which is made to cut out upwards (Fig. 65). The flap of corneal and scleral tissue is then seized with forceps and the cornea removed entirely by completing the incision in the sclera round it with scissors (Fig. 66).

Second step. The contents of the globe are then eviscerated by means of a spoon, and the cavity flushed out with 1 in 4,000 perchloride of

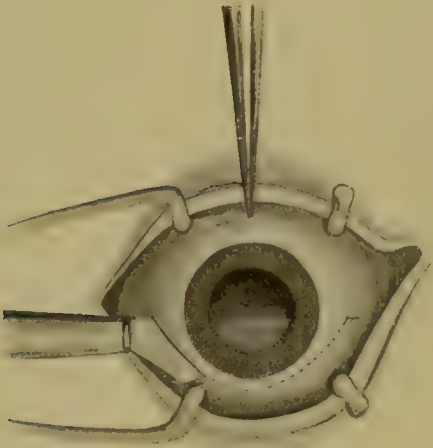

FIG. 65. MULES'S OPERATION.
First step. Excision of the cornea.



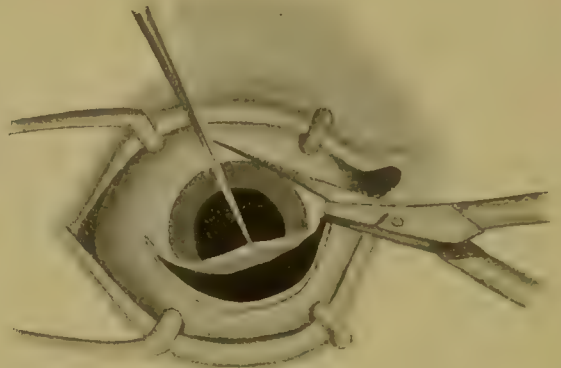

FIG. 66. MULES'S OPERATION. The completion of the excision of the cornea with scissors.

mercury lotion. Great care should be taken to remove all portions of the uveal tract; this is best ensured by visual inspection after the hæmorrhage has ceased. The interior of the sclera should appear perfectly white.

Third step. Although not absolutely necessary, and inadvisable in the case of a septic globe, a single suture may be passed through the centre of the wound in the conjunctiva and sclera.

Complications. As the operation is not infrequently performed for panophthalmitis, much swelling of the lids and discharge from the socket may take place after the operation; these symptoms usually subside in the course of a few weeks without further trouble. The interval which must elapse before an artificial eye can be worn is considerably longer than after enucleation.

MULES'S OPERATION

Mules's operation is the insertion of a celluloid globe into the sclera after evisceration, followed by closure of the scleral wound over it. In both this and Frost's operation a better stump is formed, so that more movement may be obtained in the artificial eye which is subsequently worn over the inserted globe.

Indications. (i) The operation is especially suitable for anterior staphyloma following ophthalmia neonatorum. In young children the presence of the ball in the orbit assists the development of that structure.

(ii) It is also suitable for large, recently made, fairly aseptic wounds in the globe.

Operation. The *first two steps* are the same as for evisceration.

Third step. A glass or, better, a celluloid or gold-plated ball is inserted into the sclera, which is closed over it by two rows of interrupted sutures, one of catgut passing through the sclera, the other of silk closing over the conjunctival wound. To facilitate the closure of the conjunctival wound it is advisable to dissect the conjunctiva back from the limbus before excising the cornea. The ball inserted in the sclera should fit the cavity loosely.

Complications. In about 17 per cent. of the cases the ball is not retained; this is not infrequently due to too large a size being used, or to the wound being imperfectly closed by the sutures. If two rows be used, as described above, extrusion of the ball is far less frequent than if one only be inserted. If the globe be extruded the patient is in the same position as if he had had evisceration performed.

FROST'S OPERATION

In this operation the eye is enucleated, a celluloid globe is inserted into the bulbar fascia, and the conjunctiva is closed over it by means of sutures passing through the bulbar fascia and the conjunctiva.

Operation. The *first four steps* in the operation are similar to those described under enucleation.

Fifth step. A small, loosely-fitting glass globe is inserted into the bulbar fascia. A purse-string suture of strong catgut is then inserted into the cut margin of the bulbar fascia, taking care to include in the sutures the cut ends of the tendons of the recti muscles. The suture is drawn tight and tied so that the bulbar fascia and the muscles are thereby drawn over the globe. The conjunctival wound is closed over this by a separate suture of silk.

The advantage of this operation over the other substitutes for simple enucleation is that it can be used after any enucleation. The chief disadvantages are that the globe is sometimes extruded unless the wound be carefully closed by sutures, and occasionally it may become dislocated from the bulbar fascia beneath the conjunctiva, thus preventing an artificial eye from being worn, and requiring removal. These disadvantages are largely done away with if the method of suture described above be used.

OPERATIONS UPON THE SOCKET AFTER THE REMOVAL OF THE EYE

PARAFFIN INJECTION

Indications. Occasionally after an eye has been removed the movements in the socket are not communicated sufficiently to the artificial eye which is placed over it, so that the glass eye has a fixed, staring appearance. As a rule, this can be remedied by the use of a Snellen's improved eye, which has a rounded posterior surface and fits well on to the stump. If this be not satisfactory, the injection of paraffin into the stump will often improve the movements considerably. The injection should be made by what is known as the 'cold method'.

The 'cold method' of paraffin injection is by far the most satisfactory, for the following reasons :

(a) The temperature need not be so high, and no damage is therefore done to the tissues.

(b) It is more easily regulated (see Vol. I, p. 682).

(c) Embolism is less likely to occur.

Instruments. Fixation forceps, tenotomy knife, speculum, a large paraffin syringe, and a short needle having a big bore.

Operation. This may be performed under adrenalin and cocaine.

First step. The stump is drawn forwards with forceps. A tenotomy knife, inserted well to the lateral side of the stump, is then swept freely round and a pocket is formed in the centre of the orbit into which the injection can be made. The tenotomy knife is then withdrawn.

Second step. The sterile melted paraffin (melting-point 115° F.) should be poured into the syringe, which should have been previously kept in a hot-water bath. The paraffin is then allowed to cool slowly until it just becomes opalescent. The injection should be made through the hole made by the tenotomy knife, sufficient paraffin being inserted to obtain the desired result. The operation is usually followed by considerable swelling of the tissues, which will subside in three or four weeks.

OPERATIONS FOR THE RESTORATION OF A CONTRACTED SOCKET

As the result of wearing badly-formed artificial eyes or of subsequent inflammation in the conjunctival sac, the socket not infrequently becomes so contracted that the prosthesis cannot be retained. Enlargement of the sac may be obtained by two methods :

(a) Skin-grafting (Thiersch's method).

(b) Transplantation of skin from the surrounding structures (Maxwell's operation).

SKIN-GRAFTING

Indications. This procedure is especially suitable for cases in which the base of the socket opposite the palpebral aperture has to be enlarged, and it is usually performed prior to Maxwell's operation for the restoration of the fornices in severe cases.

Instruments. Scalpel, speculum, skin-grafting razor, probes, and a piece of thick style wire.

Operation. *First step.* The base of the socket is freely divided in a horizontal direction opposite the palpebral aperture so as to produce a gaping wound.

Second step. This gaping wound is put on the stretch in the following way : A thick piece of style wire is bent round to fit into the fornices of the socket, the ends being brought out over the lid at the inner canthus. The circle of wire is opened out as far as possible so as to put the wound at the bottom of the socket on the stretch to its fullest extent.

Third step. Skin grafts are then cut from the medial surface of the arm (see Vol. I, p. 670), applied by means of probes, and pressed down on to the raw surface. No dressings should be applied directly to the grafts, but a watch-glass may be placed over the palpebral aperture and dressings applied over it. The style wire should be removed on the fourth day.

INCLUSION OF FLAPS. MAXWELL'S OPERATION

Indications. It is especially useful for the enlargement of the socket by the formation of new fornices. As a rule it is performed for the reproduction of the lower fornix, as it is frequently due to the obliteration of this cul-de-sac that the artificial eye cannot be retained. The operation, however, may be modified and applied to the formation of both the upper and outer culs-de-sac.

Instruments. Scalpel, forceps, scissors, and sutures.

Operation. A general anæsthetic is required.

First step. An incision is made in the lower fornix throughout its

whole length and carried downwards for a distance of about half an inch (Fig. 67).

Second step. A crescentic piece of skin is marked out on the lower lid by two incisions which have their concavity directed upwards. The upper one is parallel with the margin of the lower lid and about 5 millimetres below it. This crescentic flap is then dissected up from the deeper tissues all round, except for a small pedicle at its centre (Fig. 67, B).

Third step. The incision forming the upper margin of the crescentic piece of skin is deepened until it meets the incision made in the fornix,

FIG. 67. MAXWELL'S OPERATION FOR CONTRACTED SOCKET. *First step.* A is the incision through the conjunctiva. The flap of skin from the outer surface of the lower lid is entirely raised from the subcutaneous tissue, except for the pedicle B which holds the new fornix in position.



FIG. 68. MAXWELL'S OPERATION. *Final step.* Showing the flap of skin from the outer surface of the lower lid turned in to form the new lower fornix. The surface wound has been closed by sutures.

so that the lower lid is converted into a band of tissue attached only at each end.

Fourth step. The upper margin of the incision in the fornix is stitched to the upper margin or concavity of the crescentic piece of skin after the latter has been displaced upwards beneath the band of tissue carrying the lashes, and the lower margin of the crescentic piece of skin is stitched to the conjunctival edge of the band, so that the crescentic piece of skin is folded on itself and forms the new lower fornix, being held down in its position by the pedicle (Fig. 68). The sutures should be of catgut, as their subsequent removal is somewhat difficult.

Fifth step. The surface wound is closed by silkworm-gut sutures. The socket should be packed with gauze, or else a piece of style wire should be inserted, as in the previous operation, so as to maintain the groove in the new lower fornix.

CHAPTER VIII

OPERATIONS UPON THE EYELIDS

SURGICAL ANATOMY

THE eyelids consist of well-marked planes of tissue, which are, from without inwards—

1. Skin with very little subcutaneous fat.
2. Orbicularis oculi muscle.
3. The tarsi, which are attached to the orbital margins by the tarsal ligaments and which thereby form a barrier to the passage of infection backwards into the orbit.
4. Subconjunctival tissue and conjunctiva.

It is most important for successful results that flaps and incisions should be made accurately down to and in the correct layer of the lid.

Along the lid margin, between the eyelashes and the posterior border of the eyelid, is a white line (intermarginal line) formed by the edge of the tarsus. In the many operations in which the lid is split the incision is carried along this line.

The blood-supply to the eyelids is derived from arterial arches—two in the top lid, and one in the lower—which run parallel to the margins. As far as possible, therefore, flaps should be planned with their bases at right angles to the course of the vessels. The extreme vascularity of the lid, together with the small amount of subcutaneous fat, allows of almost complete detachment of flaps of skin without fear of necrosis, but at the same time every care should be taken to avoid injuring these flaps when manipulating them. Hæmorrhage is controlled during the operation by means of clamps or by direct pressure of the lid between the finger and thumb. As a rule a general anæsthetic is required for most of the operations.

SUTURE OF WOUNDS OF THE EYELIDS

Wounds which involve the skin only are brought together in the ordinary way with a few fine sutures. In wounds of the upper lid care should be taken to suture the levator palpebræ, if divided, as otherwise traumatic ptosis may result.

Suture of wounds involving the lid margin.

(a) In *simple division* the margins of the lids are brought together by means of a fine suture ; the conjunctival surface is first approximated, and then the skin by a deep suture which includes the tarsus. Accurate apposition of the lid border is very essential. Unfortunately a certain amount of ectropion frequently follows, which may require for its relief one of the operations given below (see p. 116).

(b) *Occasionally the lid margin carrying the lashes may be torn off.* As a rule, the strip remains attached to the lid. It should then be accurately sutured in position, taking care that the lashes take their correct turn outwards. In cases where the strip is torn off entirely, the skin and conjunctiva should be sutured together. When large portions of the lid are lost, some form of plastic operation, such as is performed for making a new lid, is required (see p. 119).

(c) *When the canaliculus has been divided* the end attached to the lacrimal sac should be sought for and divided for a short distance inwards from the wound (see p. 123), the entrance being kept open daily by a probe to prevent traumatic stricture.

OPERATIONS FOR ANKYLOBLEPHARON

Fusion of the eyelids together is either a congenital condition or the result of injury, and may take the form of bands or firm fibrous union. It is rarely complete and is often associated with symblepharon. The union should be divided on a director, or by careful dissection, taking care not to wound the underlying globe. The raw surfaces are kept apart by daily dressing until they are covered by epithelium. No external dressing should be applied.

OPERATIONS FOR SYMBLEPHARON

Partial adhesion of the lid to the globe in which a few bands pass from the lid to the globe are best treated by division followed by union of the ocular conjunctiva over the raw surface ; no external dressing should be applied. Any tendency to fresh adhesion may be prevented by daily inspection.

In extensive adhesion of the lid to the globe, where the lids are entirely adherent to the globe and the cornea is destroyed, interference is inadvisable. In less extensive adhesion, the lid is first separated from the globe, reunion being prevented by covering the denuded area on the globe with a flap of bulbar conjunctiva transplanted from an area that does not come in contact with the raw surface on the eyelid (Teale's operation), or by Thiersch's grafts from a situation where there are no hairs ; or by grafting mucous membrane from the mouth of the patient or a frog.

Teale's operation, or some modification, is by far the most satisfactory, but unfortunately it cannot always be carried out when the loss of conjunctiva is large.

OPERATIONS UPON THE PALPEBRAL APERTURE

CANTHOPLASTY

Indications. In contraction of the palpebral aperture, either due to a congenital condition, or the result of a wound, trachoma, or other cicatricial contraction.

Instruments. Speculum, forceps, scissors, and three sutures.

Operation. The speculum is inserted and opened as widely as possible. One blade of the scissors is passed into the cul-de-sac at the lateral angle of the lid and the palpebral aperture enlarged by dividing the outer canthus horizontally. The lateral tarsal ligament which is split longitudinally is then cut across with scissors passed into the upper and lower wound. The conjunctiva is drawn up into the wound and stitched to the skin at the margin to prevent reunion. The stitches should be removed about the sixth day.

CANTHOTOMY

Canthotomy is simple division of the lateral canthus without stitching the conjunctiva into the wound. It is useful in some cases of blepharospasm associated with fissure at the lateral canthus.

CANTHORRHAPHY

Union of the eyelids, usually at the lateral canthus.

Indications. (i) When the eyelids do not cover the globe as the result of—

(a) Cicatricial contraction of wounds, burns, &c., about the lid.

(b) Long-standing facial paralysis.

(c) Exophthalmic goitre.

(ii) To help maintain the lid in position after ectropion operations.

Instruments. Beer's knife, fixation forceps, spatula, and sutures.

Operation. *First step.* The position for the new lateral canthus is determined by holding the lids together at the lateral canthus, and is marked on the upper and lower lids. From these points incisions are carried outwards to the lateral canthus along the intermarginal line in the top and bottom lids. These incisions are deepened to about 5 millimetres.

Second step. From the medial end of the incision in the lower lid a vertical one is made downwards for about 5 millimetres, and is then

carried out to the lateral canthus. The tissue thus marked out, bearing the lashes, is then removed.

Third step. A corresponding, slightly larger, area is similarly removed from the under or conjunctival surface of the upper lid (Fig. 69).

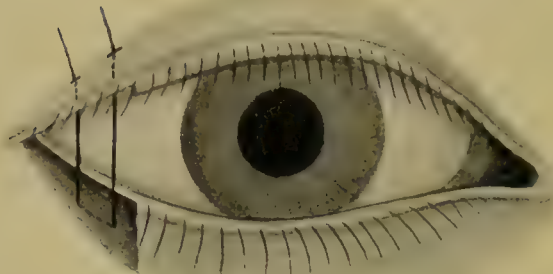

FIG. 69. CANTHORRHAPHY.

Fourth step. These two areas are brought into apposition by means of a strong suture passed through their centre. The suture should have a needle at either end, and these should be passed from the conjunctival surface and brought out through the middle of the raw area in the

lower lid, about 2 millimetres apart, and then through the middle of the raw area in the upper lid and out through the skin. The suture is tied so that the two raw areas are brought into accurate apposition. The margins of the wounds may then be brought together by sutures if necessary. The main suture should be left in for at least ten days.

TARSORRHAPHY

Indications. (i) Complete union of the eyelids may be required when an eye has been removed and for some reason an artificial one cannot be worn.

(ii) Partial union is effected in cases of paralysis of the first division of the fifth nerve when corneal ulceration threatens. A similar union is also useful in keeping the lower lid in position during the process of cicatrization in many of the operations for ectropion described below. The adhesions produced can be subsequently divided when contraction has ceased.

Instruments. Knife, forceps, scissors, spatula.

Operation. *Complete.* As narrow a strip of tissue as possible is removed from the lid borders behind the eyelashes. This is best performed by everting the upper lid and shaving off the posterior margin with a sharp knife; the lower lid is then treated similarly. The raw areas are brought into apposition with fine sutures.

Partial. When only a temporary adhesion is required, as after ectropion operations, it is sufficient to make raw corresponding areas of about 2 millimetres on the posterior margins of the top and bottom lids on either side of the central position of the cornea and unite them with sutures, which may be removed about the end of the first week.

PTOSIS OPERATIONS

The following operations are usually only undertaken for congenital ptosis, but they are occasionally required for the paralytic and traumatic varieties. All the operations are far from satisfactory, and should only be undertaken when the lid covers the pupil completely or so nearly that the head has to be thrown back to see objects directly in a line with the eyes. The relative value of the various operations apart from their indications is a matter of opinion amongst ophthalmic surgeons; therefore the various types of operations which are performed are given below.

There are four types of operation, which respectively aim at—

1. Shortening the eyelid by excision of a portion of the tarsus.
2. Attachment of the lid to the epicranium muscle.
3. Advancement of the levator palpebræ muscle.
4. Grafting of part of the superior rectus muscle into the lid to take the place of the levator palpebræ superioris.

SHORTENING THE EYELID BY EXCISION OF A PORTION OF THE TARSUS

Fergus's operation (modified). The object of this operation is to shorten the eyelid by removing the superior portion of the tarsus, the cut margin of which is subsequently sutured to the tendon of the levator palpebræ and the septum orbitale.

The results of the operation are satisfactory, especially in cases in which there is some movement in the eyelid. The author, who has performed most of the ptosis operations on several occasions, has had most uniform results by this method, the modification of which was first suggested to him by Mr. Treacher Collins.

It has the advantage that the amount of retraction required may be more easily estimated, the corneal complications are of much rarer occurrence, and the resulting scar forms a natural fold in the lid. It is obviously not applicable to cases in which the eyelid is already short, as in the cases of 'Chinese eye' in which little can be done beyond enlarging the palpebral aperture.

Instruments. Spatula, scalpel, artery and dissecting forceps, scissors, and sutures.

Operation. *First step.* The spatula is inserted into the superior fornix. A curved incision is made directly below the orbital margin throughout its whole length. The skin and orbicularis muscle are divided and dissected downwards so as to expose the upper surface of the tarsus. A suture is then passed through this flap so that it may be drawn down by an assistant.

Second step. A narrow strip about 3 millimetres broad is excised from the whole length of the tarsus ; in doing this, care must be taken not to button-hole the conjunctiva or flap of skin.

Third step. The cut margin of the tarsal plate is sutured to the levator palpebræ and palpebral ligament by two sutures passed in the following manner : A thick catgut suture armed with a curved needle is passed through the upper cut margin of the orbicularis oculi, palpebral ligament, and levator palpebræ (if the latter be present) at about the junction of the middle and inner thirds of the wound, a firm hold being taken on these structures. The needle is then passed through the tarsus parallel to the lid border for a distance of about 3 millimetres and out again on to its anterior surface. The needle is then again carried through the levator palpebræ, palpebral ligament, and orbicularis in the upper part of the wound. A similar suture is passed about the junction of the middle and outer thirds of the wound. When both sutures are in position they are tied sufficiently tightly to produce the retraction of the lid desired, slight over-correction being necessary. The skin wound is then closed with sutures.

ATTACHMENT OF THE LID TO THE EPICRANIUS MUSCLE

There are three chief methods of affecting this attachment :

- (a) By cicatricial bands (e. g. Hess's operation).
- (b) By a suture left permanently in position (e. g. Harman's operation).
- (c) By the attachment of the skin of the lid to the muscle (e. g. Panas' operation).

Indications. In the majority of the cases of congenital ptosis the levator palpebræ is completely absent, as shown by the want of upward movement in the lid, and it is for this condition that one of the operations of this type is performed. In rare cases the epicranium muscle is also absent or imperfectly developed, and in these cases these operations should not be undertaken.

Hess's operation. The object of this operation is to insert silk stitches between the eyelid and the epicranium muscle, and to leave them in long enough for a fibrous band of union to form along the stitch tracks.

Instruments. Scalpel, dissecting forceps, needle and holder, spatula, artery forceps.

Operation. *First step.* The eyebrow having been shaved, an incision 2 inches long is made about in the line of the brow, and the skin is dissected down almost to the lid margin.

Second step. Three sutures are passed, one in the middle, and one at each end of the lid ; each suture carries two needles. The needles

are inserted in the intermarginal line of the lid about 3 millimetres apart and brought out into the wound above, so that the lid margin is held by the loops. These threads are then carried deeply beneath the upper edge of the wound into the substance of the epicranium muscle, brought out through the skin well above the eyebrow, and tied over a piece of drainage tube. The sutures should be drawn tight enough to produce an undue amount of retraction of the lid, as this tends to drop again after removal of the sutures. The skin wound is then closed and a small dressing is applied to cover the drainage tube on the forehead. The eye itself should be covered with a celluloid shield, as it is usually impossible for the patient to close the palpebral aperture, and the cornea is liable to be injured by exposure. The deep sutures should be left in for at least three or four weeks, so that they may bring about a fibrous band between the muscle and the eyelid by their irritation. The immediate result of the operation is usually excellent, but the lid is very apt to drop again in the course of six months or a year after removal of the stitches.

Harman's operation. The aim of this operation is to insert a fine metal chain between the epicranium and the lid, the chain being left permanently in position. The operation has not yet been performed sufficiently often to allow any definite statement about the final results to be made.

The results have not been very satisfactory in three cases in which the author has performed this operation.

Instruments. A 4-inch straight surgical needle, to which is attached the fine wire chain such as is used by spectacle-makers to attach glasses to the dress. It measures about 0.75 millimetre in diameter. It is attached to the needle by a soldered ring or by means of a piece of silk doubly looped through the needle without a knot.

Operation. Under a general anæsthetic. 'The method of implanting the chain will be followed readily by reference to Fig. 70. The chain-needle is inserted above the lateral angular process at A, is passed inwards, and with a slightly upward inclination deeply beneath the tissues of the forehead, to be withdrawn at B; as much of the chain is drawn through as desired. The needle is reinserted at B, passed beneath the brow close to the orbital margin and through the tissues of the lid to C, where it is withdrawn and the chain after it. In like manner it is passed from C to D through the substance of the tarsus and withdrawn. It is now returned from D to E above the brow and withdrawn, and a final length embedded above the brow from E to F, which is just above the medial angular process. The chain should be buried completely and stretched evenly between the points A, B, C, D, E and F; and by traction the loop BCDE should be adjusted at B and E; when the lid is

at the desired height the slack at B and E is taken up by traction on A and F.

'The position of the points E and B is of importance; they must be situated in the region of the most effective elevation of the brow by contraction of the frontalis muscle, as determined by experiment before the commencement of the operation (and they should be placed well above the eyebrow).

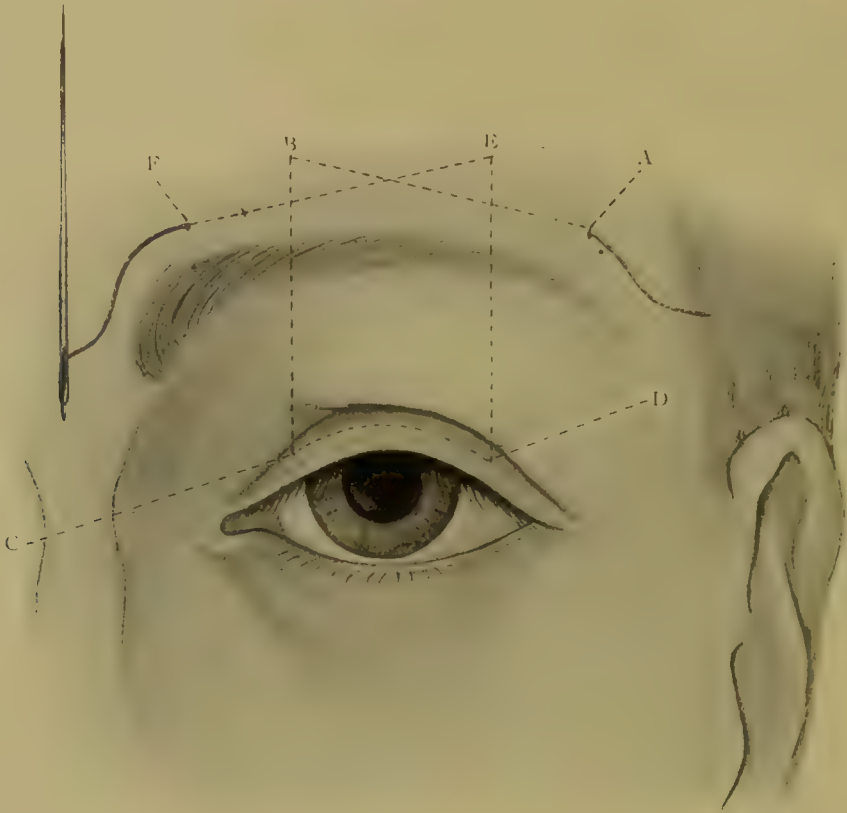

FIG. 70. HARMAN'S OPERATION FOR PTOSIS.

'The lengths of chain lying buried above the brows from A to B and E to F, and the angles A B C and D E F, are arranged so that there is sufficient holding power to prevent the subsequent drop of the lid, but will not prevent adjustment to forcible traction on the lid until the links of the chain have become interwoven and surrounded by the growth of connective tissue. This growth should be sufficiently vigorous by the end of a week to securely fix the chain against all the force of traction of the orbicularis muscle. (In one case in which the author removed the chain after two weeks there was no connective tissue in the links and it was easily withdrawn.) Until this time the free ends of the chain should be turned towards each other over the skin of the brow and cemented in

position by a cotton-wool and collodion dressing, after which time the free ends, A and F, are cut off and the free extremities pushed beneath the skin.'

Panas' operation. In this operation a direct adhesion of the skin of the lid to the epicranius muscle is aimed at.

Instruments. Lid spatula, scalpel, dissecting forceps, scissors, sutures.

Operation. Under a general anæsthetic.

First step. An incision, 2 inches long, is made in the line of the brow, and an incision of a similar length is made into the skin of the lid about half an inch below it. The tissue between these two incisions is undermined so as to produce a band of skin and subcutaneous tissue. From the ends of the lower wound vertical incisions are made into the lid, running slightly laterally and medially respectively towards the lateral and medial canthus (Fig. 71).

Second step. The flap, C (Fig. 71), thus produced is raised, and doubly armed sutures, D D, are passed through its upper margin and are carried beneath the band of skin and subcutaneous tissue. The

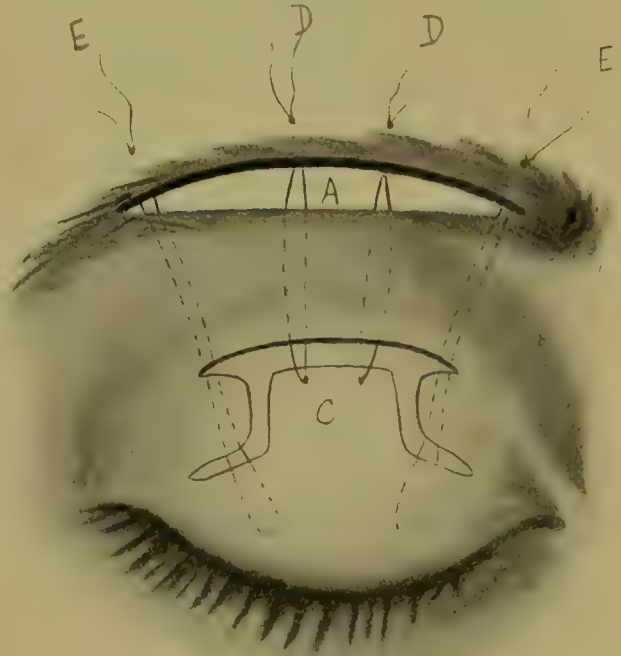

FIG. 71. PANAS' OPERATION FOR PTOSIS.

needles are then carried deeply beneath the upper margin of the wound A into the substance of the epicranius muscle and brought out on to the forehead. Outer and inner sutures, E E, are passed deeply into the substance of the tarsus ; both ends are then passed beneath the band and brought through into the upper wound, whence they are passed beneath the upper margin of the wound into the epicranius muscle and are tied over a piece of drainage tube. They hold the lid in position during the process of cicatrization. Considerable over-correction should be employed as the lid tends to drop subsequently. No dressings should be applied over the open palpebral aperture. The stitches are removed on the tenth day. A small depression is usually seen where the skin of the lid passes beneath the band.

ADVANCEMENT OF THE LEVATOR PALPEBRÆ MUSCLE

This is especially suitable for cases in which the levator palpebræ has some power, that is to say, when there is some movement of the lid present. It is also suitable for cases of traumatic and paralytic origin. The movement of the lid by the levator palpebræ is best estimated by eliminating the action of the epicranii by holding down the brow and asking the patient to raise the lid.

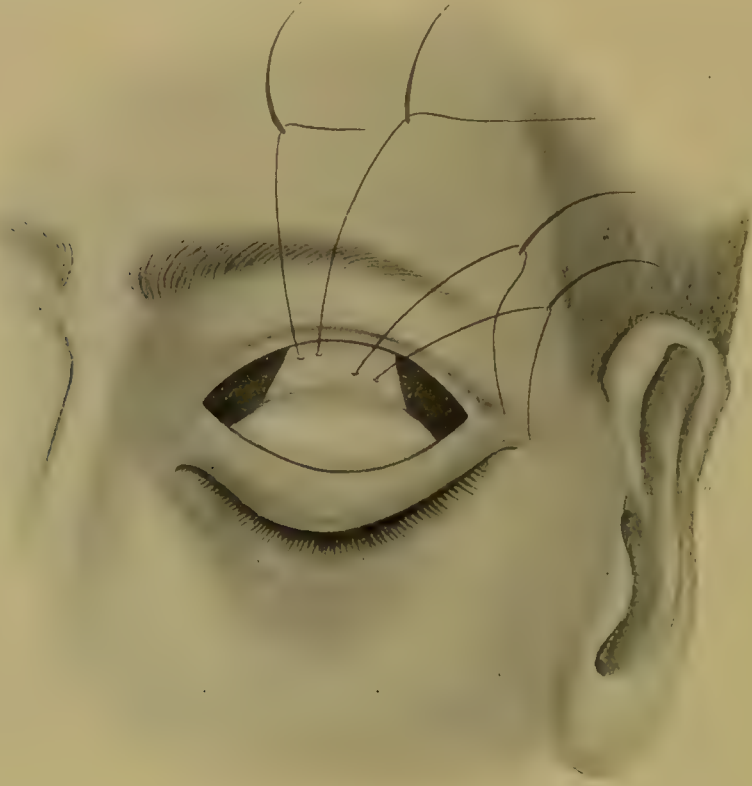

FIG. 72. PTOSIS OPERATION. ADVANCEMENT OF THE LEVATOR PALPEBRÆ. Showing the suture passed through the tendon ; the difficulty of the operation is to find it. (*Diagrammatic.*)

Instruments. Lid spatula, knife, forceps, scissors, sutures.

Operation. Under a general anæsthetic.

First step. A spatula is inserted into the upper conjunctival fornix. An incision is made just below the eyebrow over the upper margin of the tarsus throughout its length. The skin, especially of the lower margin of the wound, is dissected up and the orbicularis muscle divided, the tarsus with the superior palpebral ligament attached to it, and the orbital margin being exposed. The superior palpebral ligament is then divided carefully high up near the orbital margin, and directly below, in a small quantity of fat, will be found the tendon of the levator palpebræ

superioris. The tendon can usually be distinguished from the palpebral ligament by the fact that it is elastic when pulled on.

Second step. The advancement of the muscle is then performed in one of the three following ways: (a) by excising a portion of the tendon and suturing the divided ends together; (b) detaching the tendon from the tarsus and bringing it from behind forward through a hole made in the upper margin of that structure and suturing it on its anterior surface towards the lower margin; (c) by folding the tendon on itself. The last method is the one most usually performed. Two sutures with a needle at each end are passed through the substance of the muscle and tied (Fig. 72). The ends of these sutures are then carried downwards between the tarsus and the orbicularis oculi and out in the intermarginal line of the eyelid. The sutures are then tied tightly so as to secure rather more than the amount of retraction required (Fig. 73). The palpebral ligament and orbicularis oculi are then united and the wound in the skin is closed.



FIG. 73. PTOSIS OPERATION. ADVANCEMENT OF THE LEVATOR PALPEBRÆ. *Showing the sutures in position.* The tendon is shortened by folding it on itself.

GRAFTING A PORTION OF THE SUPERIOR RECTUS INTO THE LID

Motais' operation. *Indications.* This operation is performed for cases of ptosis in which there is partial or complete loss of upward movement of the lid. In cases of congenital ptosis the superior rectus is not infrequently absent or imperfectly developed, as is shown by the defective upward movement of the eye. It need hardly be said that it is most important to see that the superior rectus is well developed before under-

taking the operation. Vertical diplopia always follows the operation, and therefore it is advisable only to undertake it when the ptosis is bilateral, a similar operation being performed on both sides. Another somewhat hypothetical objection is that during sleep the eyelids are rolled upwards by the superior recti so that the lids are slightly open, but this occurs in almost all successful ptosis operations. Occasionally there is some defective upward movement of the eye after the operation.

Instruments. Speculum, straight strabismus scissors, lid retractor, needle-holders, and stitches.

Operation. A general anæsthetic is desirable in all cases.

First step. The superior rectus is exposed through a horizontal incision in the conjunctiva, as in the first stage for advancement. The tendon is defined in the wound and a strabismus hook passed beneath it; its middle portion is isolated and two silk sutures, with a needle at each end, are passed through it and tied.

Second step. The speculum is removed and the eyelid everted and pulled upward by means of a retractor or two silk stitches passed through the substance of the lid. Starting from the middle of the wound the conjunctiva of the fornix is divided backwards and the under surface of the tarsus is exposed.

Third step. An incision is carried above the tarsus parallel to and near its upper border well into the substance of the orbicularis muscle on the other side. The needles on each end of the doubly armed sutures holding the isolated portion of the superior rectus muscle are passed through the hole and are carried downwards between the orbicularis muscle and the tarsus to near the lid margin, where they are brought out through the skin and tied over a piece of drainage tube. The conjunctival wound is closed by sutures.

Complications. *Ulceration of the cornea* is more likely to occur after those operations in which the lid is much over-retracted, such as Hess's, Panas' operation, and the advancement of the levator palpebræ. It usually affects the lower corneal margin and may be merely roughening and opacity of the epithelium or deep septic ulceration. If the ulceration be severe, the sutures holding the lid in position should be taken out and the eye treated as for corneal ulceration; on the other hand, slight abrasion of the epithelium will often heal without taking out the sutures. As a prophylactic measure a stitch may be passed through the lower lid and fastened to the brow, pulling the lower lid upwards over the cornea and so affording it a protection.

Sepsis. The difficulty of keeping the wound aseptic after these operations is considerable, and not infrequently inflammation may take place; provided it does not go on to suppuration, the final result is improved thereby; should suppuration take place the sutures must be removed.

CHAPTER IX

OPERATIONS FOR ENTROPION, REPAIR OF THE EYELIDS, TRICHIASIS, AND ECTROPION

THE operations commonly performed for entropion and trichiasis are of three types :

1. Operations for the destruction of the individual hair follicles.
2. Rectification of a faulty curvature of the tarsus.
3. Transplantation of the lash-bearing area.

ELECTROLYSIS

Indications. In cases of trichiasis where a few eyelashes turn in on the conjunctiva or cornea they may be removed by this method.

Operation. A platinum electrolysis needle (negative pole) is passed alongside each lash into the follicle, and a constant current of about 5 milliamperes allowed to pass for a half to one minute. There is usually some bubbling seen around the hair, which will fall out when touched if the operation has been properly performed. It is a comparatively painless operation and free from scarring if the hair follicle be not penetrated by the needle. This is best ensured by using a rather blunt point and not turning on the current until the needle is in position.

SKIN AND MUSCLE OPERATION

Indications. This operation is especially suitable for the senile or spastic forms of entropion of the lower lid, not infrequently seen after much bandaging in old people, which has failed to yield to treatment by pulling the lid outwards with strapping.

Instruments. Straight scissors, fixation and entropion forceps.

Operation. Adrenalin and novocaine solution is injected beneath the skin of the lower lid. A horizontal strip of skin as near the lid margin as possible is seized with the entropion forceps (Fig. 74) and removed by one snip of the scissors. The underlying orbicularis muscle is then removed over the same area and the wound closed with sutures. If a more pronounced result is required, a vertical piece of skin is removed at the outer end of the previous wound and allowed to granulate.

RECTIFICATION OF A FAULTY CURVATURE OF THE TARSUS

DIVISION OF THE TARSUS FROM THE CONJUNCTIVAL SURFACE OF THE LID

Burow's operation. The object of this operation is to restore the inverted tarsal edge of the lid by dividing the tarsus from the conjunctival surface, and it is especially suitable for those cases in which the whole of the upper lid border is buckled inwards to a slight extent owing to cicatricial contraction such as is often seen in the late stage of trachoma and occasionally as a congenital deformity in the lower lid.

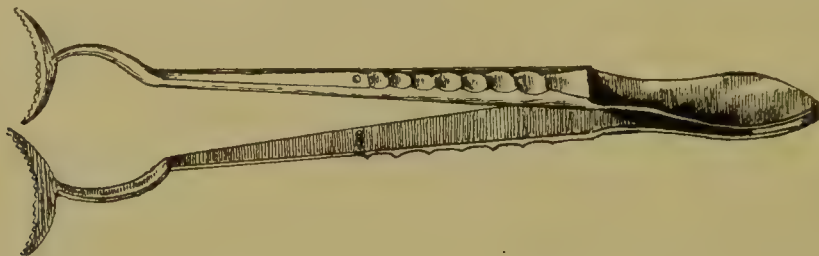

FIG. 74. TREACHER COLLINS'S ENTROPION FORCEPS.

Instruments. Lid spatula and Beer's knife.

Operation. The operation is performed under a general anæsthetic.

First step. The lid is everted over the lid spatula. An incision is then made along the white line, the result of cicatricial contraction, seen in the sulcus subtarsalis about 3 millimetres behind the upper lid margin; the incision should extend throughout the whole length of the lid and completely divide the tarsus. Care should be taken that the cut is made at right angles to, and not obliquely through the tarsus. When the eyelid is replaced the lid margin will be found to lie in its proper position.

Second step. If the skin of the upper lid be very lax or a more marked result be desired, an elliptical piece of skin may be removed from the upper lid above the site of the underlying incision and the wound stitched together so as to exaggerate the outward curve of the lashes; this is usually desirable in most cases, since there is a strong tendency for the lid to become inverted again owing to the contraction of the wound, which is allowed to heal by granulation.

DIVISION OF THE TARSUS FROM THE ANTERIOR SURFACE OF THE LID

Streatfeild's operation. The object of this operation is the removal of a wedge-shaped piece of the tarsus directly behind the lashes throughout the length of the upper lid. The division is made

from the outside, and the wound is subsequently sutured so that the margin of the lid is everted. It has the advantage over the previous operation that no granulating area is left to cicatrize; it is especially suitable for cases in which there is much buckling inwards of the upper



FIG. 75. LID CLAMP.

tarsus, and yields most satisfactory results even when the deformity is great.

Instruments. Beer's knife, fixation forceps, lid clamp (Fig. 75), spatula, and sutures with a glass bead threaded on each.

FIG. 76. STREATFEILD'S ENTROPION OPERATION.

Operation. The operation is performed under a general anæsthetic.

First step. The lid is fixed in a clamp. The surgeon makes an incision in the skin directly above the lash-bearing area throughout the whole length of the lid and parallel to its margin. A second incision is made about 3 millimetres above this, and its extremities are curved

downwards to join the first. The piece of skin and orbicularis muscle between them is removed and the tarsus is exposed.

Second step. A wedge-shaped strip is removed from the tarsus throughout the whole length of the lid, the apex of the wedge reaching just through the tarsus, but not the conjunctiva on its under surface.



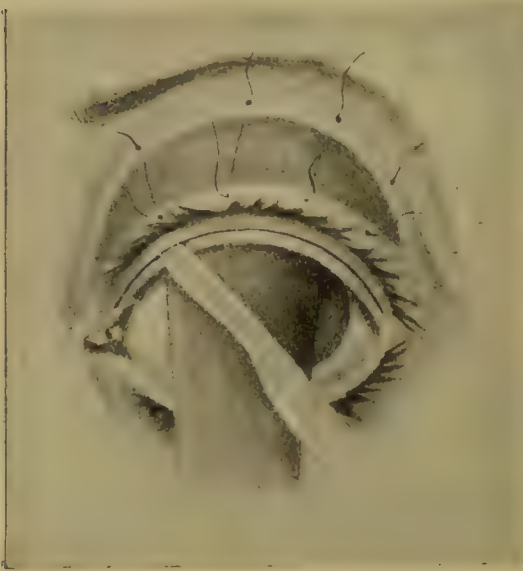

FIG. 77. ARLT'S OPERATION FOR TRICHIASIS.

Third step. Mattress sutures are then inserted. Each suture should have a needle at either end. A bead may be threaded on the stitch to prevent it cutting into the lid margin. The needles are passed from the margin of the lid directly above the eyelashes, about 3 millimetres apart, and brought out through the lower margin of the wound. They are then passed from within outwards through the tarsus plate and the upper margin of the wound, being brought out through

the skin about half an inch above it and tied (Fig. 76). A few points of suture in the skin may be added if necessary.

THE TRANSPLANTATION OF THE LASH-BEARING AREA

Arlt's operation. *Indications.* The operation is suitable for cases of trichiasis in which part or the whole of the lashes of the upper lid turn inwards and rub on the surface of the cornea.

Instruments. Beer's knife, forceps, scissors, sutures, lid clamp.

Operation. *First step.* A lid clamp is applied to the upper lid. An incision is made in the intermarginal line and the tarsus is split behind the lash-bearing area for a depth of about 5 millimetres throughout the whole extent of the lid (Fig. 77).

Second step. An incision through the outer surface of the lid above the lashes is made to meet the other at right angles, so that the lashes are carried on a band of tissue attached at each end.

Third step. A semilunar piece of skin is then removed by a curved incision above the last, joining it at the outer and inner ends, and the band carrying the lashes is stitched to the upper margin of this incision; the line of the incision along the intermarginal zone behind the lashes is allowed to heal by granulation. The subsequent contraction caused

thereby pulls down the band carrying the lashes to a certain extent. It is, therefore, desirable to pull the band of lashes upwards at the time of operation to a greater extent than is required for the final result in order to overcome this tendency for the condition to re-form as a result of cicatricial contraction of the granulating area. In order to obviate the cicatricial contraction some surgeons cover the area with a graft of mucous membrane.

ECTROPION OPERATIONS

Ectropion may affect the upper lid, but it occurs far more frequently in the lower. Operations undertaken for its relief vary very considerably for the following reasons :

1. *The cause of the ectropion.* The active or cicatricial form requires different and more extensive operations than the passive form, such as occurs after facial paralysis, senile ectropion, or that occurring after blepharitis.

2. *The degree of ectropion,* whether it is partial, affecting merely the lid margin ; or complete, affecting the whole lid.

Ectropion of the lower lid is always accompanied by epiphora, owing to the want of application of the canaliculus to the lacus lacrimalis. The canaliculus is also apt to become obliterated as the result of marginal blepharitis. Before undertaking any of the operations described below, this condition must be remedied, either by dilating the canaliculus or by slitting it inwards for a short distance (see p. 123), otherwise, even if the operation be successful in restoring the deformity, the overflow of tears causes the patient to pull down the lower lid constantly in wiping them away, and this tends to reproduce the condition.

After many of the operations a temporary tarsorrhaphy is required to keep the lid in position during the process of cicatrization. The temporary bands produced by this operation are so placed on either side of the cornea as not to interfere with vision altogether. Canthorrhaphy is also desirable in some cases, especially when the ectropion affects the lateral end of the lid.

The deformity to be overcome in ectropion is not only the turning outwards of the lid ; in cases which have existed for any length of time the lid border becomes permanently elongated and requires to be shortened before it will keep in position. The exposed conjunctiva, especially in cases secondary to blepharitis, becomes thickened near the lid margin, and, though it may regain a more or less normal appearance after the lid has been replaced in position, the thickened margin frequently prevents the proper apposition of the canaliculus, and in these cases it is often desirable to remove this tissue (see Fergus's operation).

OPERATIONS FOR PASSIVE ECTROPION

Snellen's suture method. The object of this operation is to pass sutures through the lower lid from rather above the apex of the eversion out on to the cheek, so that when tightened they draw the lid up into position. The inflammation which occurs around the sutures leaves a permanent band of cicatricial tissue which continues the action of the sutures after they have been removed.

Indications. Snellen's sutures are useful in moderate degrees of the senile form of ectropion in which there is not much thickening of the lid margins. Although the results are satisfactory in carefully selected cases, the operation is attended with considerable pain and is very liable to be followed by a marked inflammation along the stitch tracks; indeed, the final results are not very satisfactory unless some inflammation does occur.

Instruments. Two, and occasionally three, sutures of thick silk, armed at either end with 3-inch straight needles.

Operation. A general anæsthetic is desirable, although not absolutely necessary. The needles belonging to each stitch are inserted about 3 millimetres apart, from the conjunctival surface above the apex of

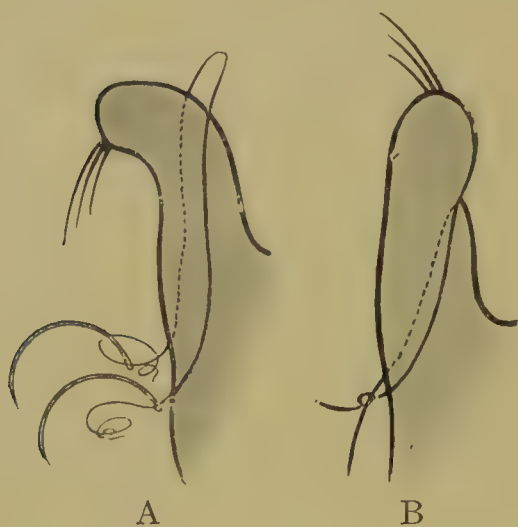

FIG. 78. SNELLEN'S SUTURES.

A. A suture in position.

B. The suture tightened.

the everted lid, and after passing deeply near the lower cul-de-sac on the posterior surface of the tarsus, they are brought out on the cheek low down and tied over a piece of drainage-tube. The loops, when drawn tight, draw the lid margin inwards (Fig. 78). Two of these sutures are usually required at such a distance apart as to divide the lower lid into thirds. They should be left in place some two or three weeks.

Fergus's operation. This operation consists in excision of the apex of the everted lid.

Indications. It is a most satisfactory operation for cases in which the lid margin has undergone thickening from blepharitis and for cases of slight senile ectropion.

Instruments. Beer's knife, fixation forceps, and sharp pointed scissors.

Operation. Under adrenalin and cocaine, a little solid cocaine being

rubbed into the conjunctiva. A strip of thickened conjunctiva and subconjunctival tissue corresponding to the apex of the eversion is removed along the whole length of the lid (Fig. 79). The wound produced is united with sutures. The pull of the conjunctiva, which is stitched to the lid margin, is sufficient to draw that structure inwards into position.

Kuhnt's operation (modified). The object of this operation is the removal of a triangular piece of conjunctiva and tarsus from the centre of the lower lid, the base of the triangle being placed towards the free margin of the lid so as to produce sufficient shortening of the elongated lid border to hold it in position. The skin of the lid is also shortened by removal of a triangular portion at the lateral canthus.

Indications. It is especially suitable for cases of paralytic ectropion (lagophthalmos) and severe degrees of senile ectropion of the lower lid.

Instruments. Lid spatula, Beer's knife, scissors, forceps, and sutures.

Operation. A general anæsthetic is required.

First step. The lower lid being held between the finger and thumb is split in the intermarginal line along the lateral two-thirds of its length, and the incision deepened till the lower border of the tarsus is reached. For this purpose some surgeons use a broad keratome instead of a Beer's knife.

Second step. A triangular piece of conjunctiva and the whole thickness of the tarsus are removed from the centre of the lower lid, the base of the triangle being towards the free margin of the lid and being of sufficient length to produce the shortening desired to bring the lid up into position (Fig. 80); this is best estimated by making the incision forming the medial limb of the V and overlapping the lateral flap until the lid is pulled upwards into position.

Third step. A triangular piece of skin with its base upwards is excised from the lateral canthus in the following manner (Fig. 80). An incision is made outwards and slightly upwards from the canthus. A vertical incision, twice the length of the preceding one, is made directly downwards from its lateral end to the lateral canthus, and the lower end of this is then joined by an incision completing the triangle. The skin marked out by this triangle is then dissected up and removed. The undermining of the flap formed by the skin and subcutaneous tissue of the outer part of the lid is continued inwards until the flap, when pulled up into place, restores the lid to its proper position.



FIG. 79. FERGUS'S OPERATION FOR SLIGHT ECTROPION OF THE LOWER LID. Showing the lines of the incision.

Fourth step. The lid is sutured into position. The V-shaped wound in the conjunctiva and tarsus is sutured, the knots being placed on the conjunctival surface with the exception of the suture at the lid border, which is turned the other way, the ends being brought out through the skin of the outside flap, after the latter has been sutured in position, and the two ends tied over a bead. The outside flap of skin is brought up into position by a suture at its upper angle. As the result of this a few eyelashes project beyond the lateral canthus; these should be excised. Additional sutures to hold the flap in position are then inserted. Both eyes should be bandaged after the operation, otherwise the knots in the conjunctiva may rub on the cornea.



FIG. 80. MODIFIED KUHN'T'S OPERATION FOR SEVERE ECTROPION. *Second step.* The lateral half of the lid is split and a V-shaped portion of the tarsus removed. The triangular piece of skin at the lateral canthus is entirely removed.

FIG. 81. MODIFIED KUHN'T'S OPERATION. *Fourth step.* Showing the sutures in position. The lateral part of the lid has been undermined and dissected up. The V-shaped gap in the tissues is sutured first.

Argyll Robertson's operation. The operation aims at shortening the border of the lower lid and at the same time pulling it upwards into position by means of a strap of skin and subcutaneous tissue cut from the outer side, the attached end of the strap being formed by the outer portion of the skin of the lower lid.

Indications. It is especially useful for paralytic cases, and as a subsequent measure to the V-Y operation described below for cicatricial ectropion. The operation is likely to be successful if a marked reduction in the deformity is effected by pulling the skin at the side of the outer canthus upwards.

Instruments. Scalpel, dissecting forceps, artery forceps, scissors, sutures.

Operation. *First step.* An incision, 2 millimetres below the lid margin and opposite its lateral third, is carried through the skin parallel to the border of the lower lid laterally to the canthus; having reached this point the direction of the incision is changed and it is carried more upwards and outwards till the upper end is on a level with the upper orbital margin. The incision is then carried outwards for about 6 millimetres and again downwards, slightly diverging from the former incision, until it is opposite the lower orbital margin. This flap of skin and subcutaneous tissue is dissected up from above downwards (Fig. 82).

Second step. A V-shaped portion is removed from the margin of the lower lid near the lateral canthus, the base of the V being of sufficient



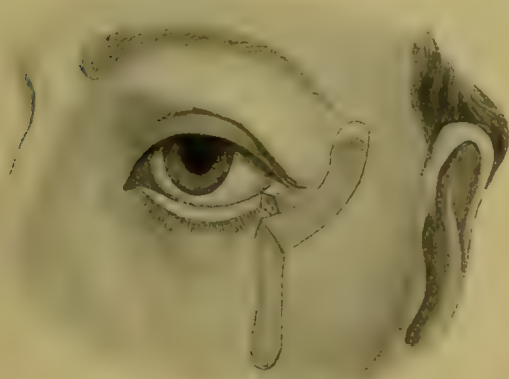

FIG. 82. ARGYLL ROBERTSON'S OPERATION FOR ECTROPION. *Second step.* Showing the method of shortening the lid and the strap of skin reflected. The upper convex line shows the piece of skin to be removed so that the lid may be pulled upwards into position.



FIG. 83. ARGYLL ROBERTSON'S OPERATION FOR ECTROPION. *Final step.* The strap of skin has been sutured in position after pulling it upwards sufficiently to reduce the deformity and enlarging the raw area upwards to allow this to be done.

length to produce the shortening of the lid required when the edges of the incision are brought together.

Third step. The strap of skin is pulled upwards to the extent required to replace the lid in position, and sutured there. The raw area must be enlarged upwards so as to accommodate the upper end of the strap. It is better to do this than to shorten the strap, since a firm hold is thus obtained (Fig. 83).

OPERATIONS FOR THE ACTIVE OR CICATRICAL FORM OF ECTROPION

The numerous operations which have been devised for this condition are divided into two groups: (1) the transplantation of flaps in the neighbourhood of the lesion, and (2) the grafting of skin flaps from other parts

of the body. The latter method is usually only undertaken when the employment of flaps from the neighbourhood of the deformity is impossible, as the cicatricial contraction which follows the grafting of flaps from other parts of the body is usually attended by considerable shrinkage and therefore does not yield such satisfactory results.

BY THE TRANSPLANTATION OF FLAPS

V-Y operation (Wharton Jones). **Indications.** This operation is useful for cases of ectropion affecting the middle parts of the lower lid, generally due to a scar such as would result from a healed sinus after tuberculous periostitis of the lower orbital margin.



FIG. 84. V-Y OPERATION FOR ECTROPION OF THE LOWER LID DUE TO A SCAR. *First step.* Showing incision.



FIG. 85. V-Y OPERATION FOR ECTROPION. *Final step.* Showing the lid in position.

Instruments. Dissecting forceps, scalpel, artery forceps, sutures.

Operation. The operation is performed under a general anæsthetic. A V-shaped incision, with the apex downwards, is made to embrace the whole margin of the lower lid. The upper ends of the V should skirt the lateral and medial canthus and roughly lie over the lower orbital margin, enclosing the scar, the apex of the V falling rather below the orbit. The incision should include the skin and subcutaneous tissue. The V-shaped flap is dissected up and the lid liberated from the underlying scar tissue. The incision is then sewn up in the form of a Y (Fig. 85). Temporary tarsorrhaphy (see p. 98) is always desirable. Subsequent shortening of the lid margin by the Argyll Robertson method is sometimes necessary.

Denonvilliers' operation. This procedure is useful to remedy an ectropion of the lateral portion of the lower lid by the transposition of flaps at the lateral canthus.

Instruments. Scalpel, dissecting and artery forceps, scissors, sutures.

Operation. The operation is performed under a general anæsthetic.

First step. An oblique incision (Fig. 86), starting from below the medial end of the deformity, A, is carried outwards and slightly upwards for 12 mm. to the point B. From the point B a curved incision, B C, is carried upwards to and along the orbital margin. This marks out a triangular flap. From C the incision is carried outwards and downwards in a curved direction to D, which is situated about 2 cm. from the external canthus, thus marking out another triangular flap, B C D.

Second step. Both flaps are dissected up, and, when all bleeding has ceased, the apices of the triangles are transposed and sutured in position, the incision thus forming a Z-like figure (Fig. 87). A canthorrhaphy is generally required.

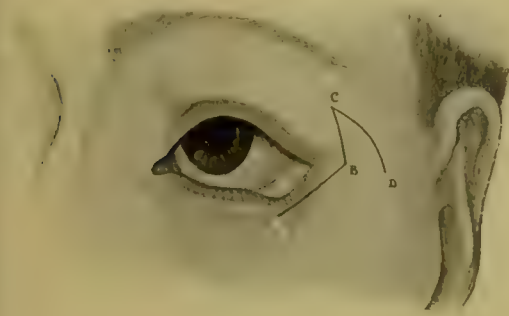

FIG. 86. DENONVILLIERS' OPERATION FOR ECTROPION OF THE LOWER LID. By reversed flaps at the lateral angle. *First step.* The flap B C D is brought down to form the lateral part of the lower lid.

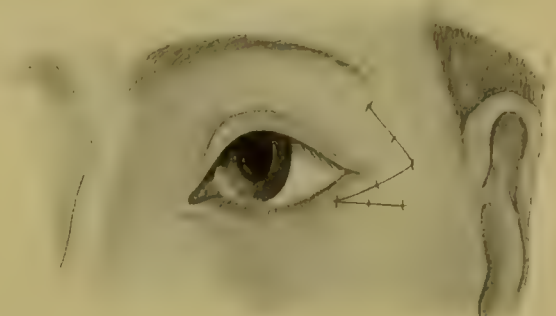

FIG. 87. DENONVILLIERS' OPERATION FOR ECTROPION. Showing the operation completed after transposition of the flaps.

Fricke's operation. This has for its object the transplantation of flaps from the side of the forehead or face into the lid to remedy a loss of tissue resulting from operation or cicatricial contraction.

Indications. The operation is usually performed for cicatrices about the upper lid, the flap being turned down from the side of the forehead. A flap may be turned in from the inner side in addition if necessary. The operation may also be applied to ectropion of the lower lid.

Operation. When planning the flaps the following points must be taken into account :

- (i) The flap must be cut so that its base contains the main blood-supply of the part made use of.
- (ii) It should be at least one-third larger than the area to be covered. This is estimated by cutting a piece of protective the size of the area to be covered and laying it on the skin before the flap is cut.
- (iii) The base of the flap should consist of a considerable amount of

subcutaneous tissue as well as skin, but the apex may be little more than the skin itself.

(iv) The direction of the subsequent contraction should be taken into account so as to assist the final result.

First step. The lid is first freed by dividing all the cicatricial bands, or, if only a small cicatrix be present, by excising that. The lid is then pulled down into position and put fully on the stretch. This is best performed by stitching the margin of the lid to the cheek.

Second step. The flap is marked out at least one-third larger than the size required to cover the raw area. The base of the flap should

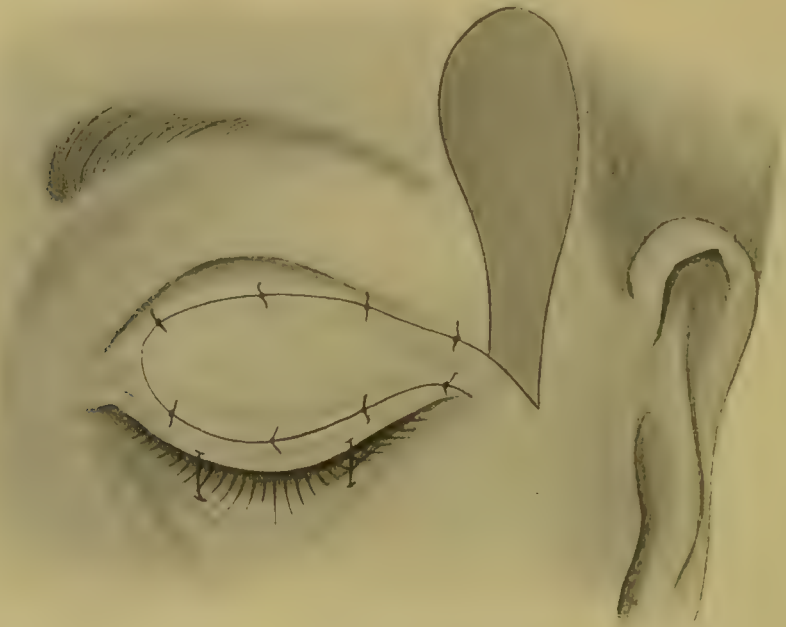

FIG. 88. FRICKE'S OPERATION. To replace the loss of portions of the skin of the upper lid.

be placed a little below the raw area to be covered, so that the rotation of the flap into position is easily performed without danger of constriction to the base (Fig. 88).

Third step. The flap having been raised and all bleeding stopped, it is rotated and sutured in its new position, the wound made by the removal of the flap being brought together by sutures or, if it be too large for this, covered by skin grafts (see Vol. I, p. 670).

BY THIERSCH'S SKIN-GRAFTING METHOD

Indications. As has already been pointed out, this method is not so satisfactory as the method by flaps described above, but it is frequently the only one available when the surrounding skin has been destroyed, as after extensive lupus of the face.

Instruments. Scalpel, forceps, skin-grafting razor, probes.

Operations. *First step.* As for the previous operation.

Second step. Grafts are cut from a situation free from hairs, such as the medial side of the arm (see Vol. I, p. 671).

Third step. After all bleeding has been stopped, the grafts are applied, straightened with probes, and pressed firmly down on to the raw surface. The edges of each graft should slightly overlap the one next to it. Great care should be taken in applying the dressings not to disturb the grafts (see Vol. I, p. 673).

If the whole thickness of the skin be used (Wolff's method), care should be taken to see that the under surface is free from fat.

THE REPAIR OF LARGE LOSSES OF SUBSTANCE FROM THE EYELIDS

Losses of portions of the lid margins usually result from operations for malignant growths. When the loss is in the *upper lid*, some modified form of Fricke's operation is the best method of remedying the deformity. When a large area is to be covered, transplantation of a flap from the arm by the Tagliacotian method has to be performed (see Vol. I, p. 679).

Fricke's operation is also applicable to the lateral portion of the lower lid. When the medial end of the *lower lid* is affected, De Vincentiis' operation yields satisfactory results. When the whole lower lid has been lost, a modified Dieffenbach's method with the use of the ear cartilage is indicated.

De Vincentiis' operation. The operation aims at shifting the remains of the lid bodily inwards to cover the gap left by the removal of the growth.

Instruments. Scalpel, dissecting forceps, artery forceps, scissors, sutures.

Operation. *First step.* The portion of the whole thickness of the lid together with the growth is excised by a V-shaped incision (Fig. 89).

Second step. The lateral canthus and orbito-tarsal ligament are divided with the scissors. The incision is then carried outwards and upwards with a scalpel, in a line with the lower margin of the lid, the incision being long enough to free the lower lid sufficiently to slide it inwards and to enable the edges of the V-shaped wound to be united (Fig. 90).

Dieffenbach's operation (modified with the use of ear cartilage). This operation consists in shifting inwards a flap of skin and subcutaneous tissue derived from the outer side of the face to take the place of the eyelid which has been removed, the conjunctiva and tarsal plate being represented by a piece of skin and cartilage taken

from the posterior surface of the ear and stitched to the inner surface of the flap.

Operation. *First step.* The growth, together with the eyelid, is first removed by a V-shaped incision, the base of the V being formed by the margin of the lower lid.

Second step. An incision is carried directly laterally from the lateral canthus. The length of this incision should be $1\frac{1}{4}$ times the length of the lid margin. An incision is then carried downwards from its outer end parallel to the outer limb of the V by which the lower lid has been excised. This flap is then raised freely (Fig. 91).

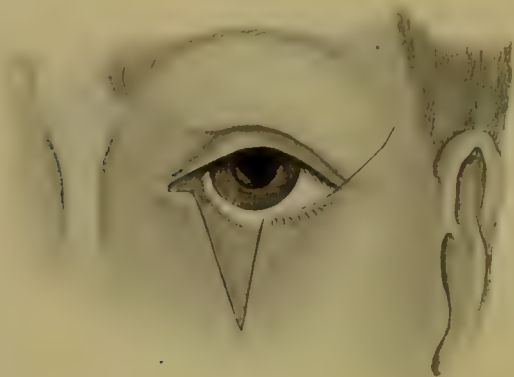

FIG. 89. DE VINCENTIIS' OPERATION TO REPLACE THE LOSS OF THE MEDIAL PORTION OF THE LOWER LID. Showing the medial portion of the lid removed by a V-shaped incision and the relief incision made outwards from the lateral canthus.



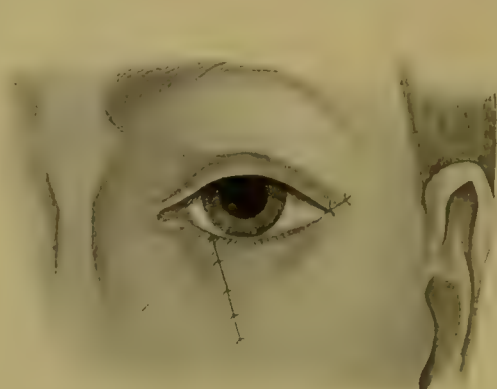

FIG. 90. DE VINCENTIIS' OPERATION COMPLETED. The lower lid has been pulled medially and united to the opposite side of the gap left by the V-shaped incision. The incision laterally from the lateral canthus, now much diminished in length, is also sutured.

Third step. The ear is turned forward and a semilunar portion of the skin is marked out and deepened down to the cartilage. The base of this semilunar portion should be equal in length to the upper margin of the flap that is to form the new lid (Fig. 92). The skin is then dissected up for about 3 millimetres from the crescentic part of the incision back towards the straight one forming the base of the semilune. When this part of the skin has been raised the cartilage is divided, first by a curved incision, 3 millimetres behind that through the skin, and then along the straight incision joining the ends of the curved one. It is separated from the skin on the anterior surface of the ear, and the semilunar piece of skin and cartilage is thus removed. The portion of cartilage removed with the skin is smaller than the latter; the two portions coincide in length along their straight margins, but the depth of the

crescent of cartilage is considerably less than that of the skin (Fig. 92). The cartilage is usually too thick to form the new tarsus and must be pared down until the right thickness is obtained. It is then applied to the inner surface of the flap to form the new lid, the skin surface being directed inwards to help to form the lower conjunctival sac. It is fixed

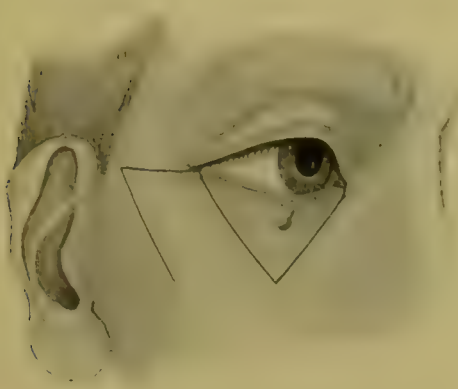

FIG. 91. MODIFIED DIEFFENBACH'S OPERATION TO REPLACE THE LOSS OF THE WHOLE LOWER LID. *First step.* The whole lower lid, together with the growth, is removed by the V-shaped incision and the flap to form the new lid is dissected up from the lateral canthus. The diagram shows the incision marking out the flap.

FIG. 92. MODIFIED DIEFFENBACH'S OPERATION. *Third step.* Showing the flap turned down, to the free border of which is attached the flap of skin and ear cartilage. The inset shows the proportion of skin and cartilage (light area) to be removed from the back of the ear.

firmly by sutures at its margin, which are passed through the whole substance of both flaps, and tied on the lateral surface of the new lid.

Fourth step. The flap forming the new lower lid is sutured in position. The surface from which the flap is taken is closed as far as possible with sutures after undermining the edges, any raw area being covered by skin grafts taken from the arm.

CHAPTER X

OPERATIONS UPON THE LACRIMAL APPARATUS

OPERATIONS upon the lacrimal apparatus are divided into—

- I. Operations upon the lacrimal canals.
- II. Operations upon the lacrimal gland.

The majority of operations are undertaken for the relief of obstruction to some portion of the canal which leads from the conjunctival sac to the nose, obstruction to which causes an overflow of tears (epiphora)—a condition which must be distinguished from hypersecretion (lacrimation).

The obstruction may occur in any part of the canal, that is to say, in the puncta, canaliculi, lacrimal sac or duct ; and it is most important to determine the cause and position of the obstruction in every case before undertaking an operation for its relief. Hence it need hardly be said that the nose should be carefully examined in every case unless the cause is obvious. The operations are divided into two classes :

1. Those which are undertaken for the relief of the obstruction.
2. Those which are undertaken for the obliteration of the canals.

Except under exceptional circumstances, the latter operations are only undertaken when a cure cannot be brought about by the former.

The presence of a septic focus, such as a distended lacrimal sac, apart from the irritation and increased lacrimal secretion caused thereby, is a source of grave danger to the eye if not relieved, as it is a frequent cause of serpiginous corneal ulceration.

OPERATIONS FOR THE RELIEF OF LACRIMAL OBSTRUCTION

DILATATION OF THE CANALICULUS

Indications. (i) Contraction of the puncta following marginal blepharitis, especially when associated with ectropion.

(ii) Preparatory to syringing or probing.

(iii) To dilate a stricture of the canaliculus.

Instruments. Nettleship's canaliculus dilator (Fig. 93).

Operation. The operation is performed under adrenalin and cocaine, a little solid cocaine being rubbed in over the canaliculus.

The lid is slightly everted and put on the stretch by pulling it downwards and outwards with the thumb. The depression caused by the punctum is seen on the top of a small elevation. The point of the dilator is entered vertically into the punctum and then turned parallel with the lid margin and passed onwards with a steady pressure. At the same



FIG. 93. CANALICULUS DILATOR.

time it should be rotated between the finger and thumb, until the medial bony wall of the lacrimal sac is felt. The only difficulty which may be experienced is in entering the dilator into the punctum, owing to the small size of the latter. For this reason the fine point of Nettleship's dilator is more suitable than the form modified by Lang. Even Nettleship's dilator is too large in a few cases, and here a large sharp-pointed pin is sometimes of use in defining the punctum before using Nettleship's dilator.

SLITTING THE CANALICULUS

Indications. To enlarge the punctum and direct the entrance to the canaliculus inwards. This is especially desirable before ectropion operations and for the removal of concretions (leptothrix) from the duct. In former days the canaliculus used to be slit with the idea of passing very large probes down the lacrimal duct; this has now been abandoned,



FIG. 94. CANALICULUS KNIFE.

since slitting the canaliculus throughout its whole length, as is required for this treatment, does away with the capillary attraction.

Instruments. Dilator, canaliculus knife (Fig. 94), straight iris forceps, sharp-pointed scissors.

Operation. It is usually performed on the lower canaliculus. The eye is cocainized as in the previous operation and the patient is made to look up.

First step. The canaliculus is first dilated. The knife is inserted for a short distance with the handle parallel to the lid margin. The lower lid being held on the stretch by the thumb, the handle of the knife is

raised towards the brow, thus dividing the canaliculus. The blade of the knife should be directed upwards and slightly backwards.

Second step. As the lips of the wound are liable to reunite, it is better to remove the posterior lip of the groove. This is performed by seizing the latter with forceps and dividing it with scissors. The entrance to the canaliculus should be kept open by means of the dilator passed twice a week for a month.

SYRINGING THE LACRIMAL DUCT

Indications. (i) To test whether the lacrimal canals are patent.

(ii) By constantly cleansing the sac and washing away all purulent discharge the mucous membrane may regain a more healthy condition, and so an obstruction due to an alteration in the mucous lining may be relieved. In cases with a purulent discharge a small quantity of protargol (10% solution) may be left in the sac after syringing.



FIG. 95. LACRIMAL SYRINGE.

(iii) The injection of adrenalin and cocaine into the sac before its excision.

Operation. The eye is cocainized and the patient made to look up. The punctum is everted by pulling down the lower lid. The canaliculus is then dilated. The nozzle of the lacrimal syringe (Fig. 95) should be passed until it is felt to impinge on the bony outer wall of the sac. Withdraw the syringe slightly and apply gentle pressure to the piston. The fluid will either regurgitate through the upper canaliculus or, if the duct be patent, pass down into the nose and so into the throat.

Complications. If too forcible syringing be used extravasation of the fluid may take place. This is accompanied by pain and swelling in the lacrimal region. It usually subsides under hot fomentations, but supuration and even cellulitis of the orbit have been known to occur.

PROBING THE LACRIMAL DUCT

Indications. (i) In cases of congenital lacrimal obstruction due to debris blocking the duct.

(ii) When syringing has failed to bring about a cure, a probe may be passed once or twice to see if dilatation causes any improvement. It is especially useful in children.

(iii) As a preliminary to the insertion of styles.

Various forms of probes are employed, those of Bowman being in general use. Too fine a probe should not be used, otherwise a false passage is liable to be made.

Operation. This is performed under adrenalin and cocaine, which should be injected into the lacrimal sac.

The lower punctum is dilated and the probe passed parallel to the lid margin until it is felt to impinge upon the lacrimal bone. Keeping the point applied to the bone, the handle of the probe is rotated upwards through rather more than a quarter of a circle and passed by a gentle pressure downwards and slightly outwards into the duct, keeping the point of the probe close to the bone the whole way. The direction of the probe after entering the duct should be downwards, outwards, and backwards in the direction of the first molar tooth on the same side. The backward direction of the duct is much more marked in young children than in adults.

Complications. A false passage may be made into the maxillary antrum. If such an accident should occur, no further attempt should be made to pass a probe for a few days until the wound has healed.

THE INSERTION OF STYLES

A few surgeons still insert styles into the lacrimal duct with the idea of continuous dilatation. The hollow styles used by Bickerton are the ones most frequently employed.

Instruments for dilating, slitting the canaliculus, probing, and styles. Also Stilling's knife.

Operation. A general anæsthetic is desirable.

First step. The canaliculus is dilated and slit up, the posterior lip being removed (see p. 123).

Second step. The duct is dilated by probing (*vide supra*) or enlarged by passing Stilling's knife down it.

Third step. A style is passed down the dilated duct. The lower end of the style should rest upon the floor of the nose, otherwise there is a tendency for the style to slip into the duct and disappear. Care should be taken that the upper end does not rub on the globe. Styles should generally be left in position from three to six months. A style should at first be made of lead wire, and moulded until a suitable pattern is obtained, from which a hollow gold style can be made subsequently.

Indications. 1. *Dacryo-cystitis* may follow the insertion of a style, which should then be removed until the inflammation has subsided.

2. *The style may slip down the duct.* If this should occur an attempt

should be made to grasp it through the slit canaliculus. The lower end may present in the nose and the style can then be withdrawn with forceps. Occasionally styles lodge in the maxillary antrum, in which case they must be removed after localisation by the X-rays through an opening from the mouth above the canine tooth.

OPERATIONS FOR THE OBLITERATION OF THE CANALS

When syringing and probing have failed to relieve the lacrimal obstruction, one of the following operations for the obliteration of the lacrimal passages may be employed.

OBLITERATION OF THE CANALICULI

Indications. In cases of lacrimal obstruction in which an immediate operation upon the globe is required.

Operation. Under cocaine. Fine sutures armed with a small curved needle are passed beneath both the upper and lower canaliculus and tied so as to include them in the ligature. Permanent obliteration may be caused by the destruction of the lining membrane with the actual cautery.

EXCISION OF THE LACRIMAL SAC

Indications. (i) For mucocele in cases of lacrimal obstruction which have failed to yield to other treatment.

(ii) In all cases of tuberculous disease of the sac.

(iii) For a recurrent lacrimal abscess after subsidence of the acute inflammation.

(iv) For hypopyon ulcer associated with lacrimal obstruction.

(v) Before operation on the globe in cases of lacrimal obstruction.

(vi) For lacrimal fistula.

Instruments. Small scalpel, forceps, Muller's speculum (Fig. 96), Axenfeld's retractor (Fig. 97), straight scissors, horsehair sutures.

Operation. Hæmorrhage is the most troublesome part of this operation; it is best controlled by injecting adrenalin (made from the dried gland, $\frac{3}{4}$ j, and $\frac{3}{4}$ j of water) and cocaine, 10%, into the sac a quarter of an hour before operating. Swabs on the end of a glass rod dipped in adrenalin and cocaine may also be used during the operation. A general anæsthetic is desirable, but many surgeons perform the operation under local anæsthesia, produced by injecting novocaine with 1 in 1,000 adrenalin into the tissue surrounding the sac.

First step. The medial tarsal ligament is first defined by putting the lids on the stretch. An incision should be made, 15 millimetres in

length (5 millimetres of which should fall above the tarsal ligament), backwards and inwards directly over the lacrimal sac. Muller's retractor is then inserted to retract the wound laterally, the hooks being made to engage the margins of the incision by means of forceps. The superficial fascia and the fibres of the orbicularis muscle are then divided. The medial tarsal ligament in the upper part of the wound, together with the glistening deep fascia, is exposed and divided carefully so as not to injure the lacrimal sac, which is found directly beneath it (Fig. 98).

Second step. With scissors the sac-wall is then separated from the deep fascia which encloses it, first laterally and then medially, the canaliculi being divided. Axenfeld's retractor is then inserted in the longitudinal axis of the wound (Fig. 99). The middle of the sac is grasped with forceps and pulled forward, and the top of the sac is defined and detached. This is frequently difficult owing to the troublesome hæmorrhage which often occurs. The sac is

pulled well forward, and the posterior wall is separated, the neck of the sac being divided as far down the duct as possible by means of scissors. A large probe is passed down the duct into the nose. Some surgeons remove the periosteum of the lacrimal bone as well as the sac, which is unnecessary. The wound is closed by three sutures, the middle one including the divided ends of the medial tarsal ligament. A firm dressing should be applied so as to keep the walls of the cavity in contact. In tuberculous cases it is desirable to curette the lower end of the

FIG. 96. MULLER'S RETRACTOR FOR EXCISION OF THE LACRIMAL SAC.

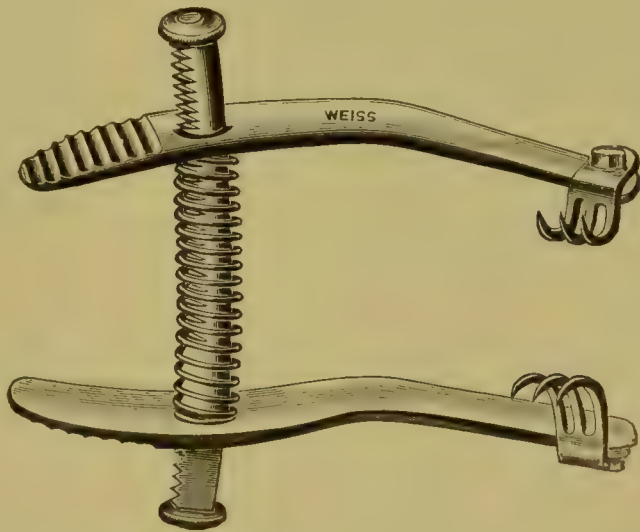

FIG. 97. AXENFELD'S RETRACTOR FOR EXCISION OF THE LACRIMAL SAC.

duct after removal of the sac. The stitches are removed on the seventh day.

Complications. These may be immediate or remote.

Immediate. 1. *Inability to find the sac.* This may happen to a beginner, and is generally due to the fact that the dissection is carried too much medially towards the nose. It should not occur if the guides to the sac are carefully borne in mind, namely, the medial tarsal ligament and, on the medial side, the crista lacrimalis posterior, which can easily be felt with the finger or forceps in the wound.



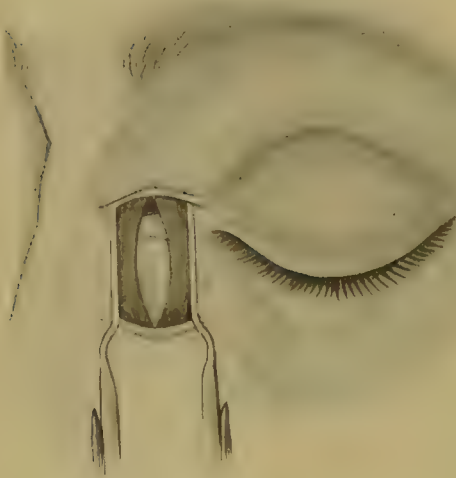

FIG. 98. EXCISION OF THE LACRIMAL SAC. Showing the medial tarsal ligament in the upper part of the wound with the sac lying beneath.

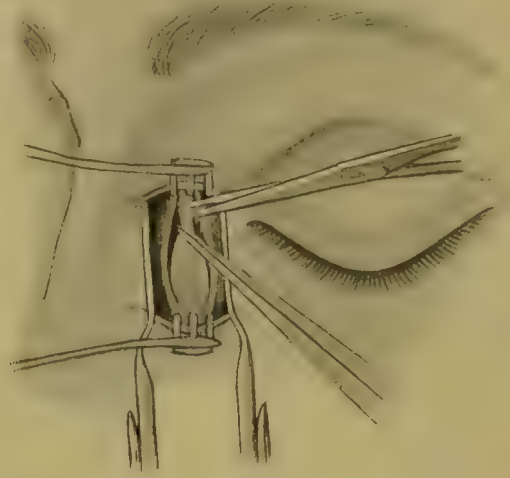

FIG. 99. EXCISION OF THE LACRIMAL SAC. Showing the method of defining the upper end of the sac. The medial tarsal ligament has been divided and the sac is well pulled forward with forceps.

2. *Opening the conjunctival sac.* This may take place when dividing the canaliculi. It is more likely to occur if the deep fascia has been imperfectly divided before carrying out the dissection to the inner side. As a rule the opening heals readily.

3. *Opening of the orbit,* due to the division of the fascia attached to the posterior lip of the lacrimal groove. It is recognized by the fact that orbital fat presents in the wound, and for this reason it makes the operation more difficult. It is most likely to happen when the lower end of the sac is being divided. It lays the orbit open to the possibility of septic infection. The medial rectus has been divided, no doubt due to the fact that the fascia, which passes from the lateral surface of this muscle, is attached to the posterior lip of the lacrimal groove, and the

muscle has been thereby pulled up into the wound ; with ordinary caution such an accident is impossible.

4. *Injuries to the cornea.* Corneal abrasions by the clumsy insertion of retractors may lead to severe corneal ulceration.

Remote. 1. *Epiphora.* Normally the lacrimal secretion is largely removed from the conjunctival sac by a process of evaporation. It is only when the hypersecretion of tears takes place that the lacrimal apparatus is called much into use. As a rule, patients who have had the lacrimal sac excised do not complain of epiphora, except in a cold wind. Occasionally this epiphora may be so troublesome that removal of the palpebral portion of the lacrimal gland is desirable for its relief. There is no fear of the conjunctival sac becoming dry after this operation, since there are numerous accessory lacrimal glands (glands of Waldeyer and Krause) opening on to the superior fornix.

2. *A sinus.* The wound may break down and a sinus may form at the site of the incision. These cases are nearly always of tuberculous origin and not infrequently have underlying bone trouble. They can usually be made to heal by the use of iodoform and scraping.

3. *Recurrence of the mucocele or lacrimal abscess.* Occasionally the mucocele may re-form, or an abscess result after removal of the sac. This is due either to a piece of sac-wall being left behind, or to the re-lining of the cavity with epithelium from the cut end of the duct. It is particularly liable to occur in cases of a tuberculous nature. Firm pressure with the dressings after the operation is the best method of preventing the cavity re-lining with epithelium. If the condition has arisen, the pseudo-sac should be excised.

OPENING A LACRIMAL ABSCESS

Indications. Lacrimal abscess is due to an inflammation around the sac-wall through which infection of the cellular tissue has taken place. The abscess should not be opened until pus is present, as even considerable swelling and œdema will often subside without suppuration ; this is usually about the end of the third day. Further, if the opening be made too soon, the inflammation takes considerably longer to subside.

Instruments. Beer's knife, forceps, and probe.

Operation. Usually performed under gas. An incision is made over the lacrimal sac and is carried downwards and inwards to the bone by a single puncture of the knife. The pus is evacuated, and the cavity stuffed with gauze, which should be changed daily for the first three days. Hot fomentations should be applied. As soon as the swelling has subsided, the lacrimal obstruction should be treated by one of the methods previously described.

OPERATIONS UPON THE LACRIMAL GLAND

REMOVAL OF THE PALPEBRAL PORTION

Indications. For obstinate epiphora after removal of the lacrimal sac.

Instruments. Fixation forceps (two pairs), two sharp hooks, strabismus scissors, suture.



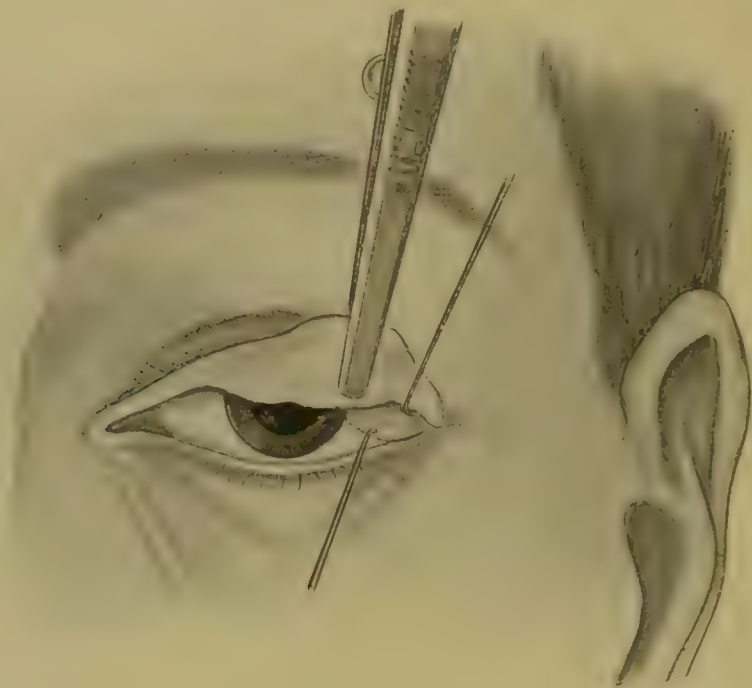

FIG. 100. EXCISION OF THE PALPEBRAL PORTION OF THE LACRIMAL GLAND. The lid is doubly everted and the gland is dissected out from within outwards.

Operation. Usually performed under adrenalin and cocaine.

First step. The upper lid is doubly everted. The eversion is best carried out by holding the singly everted lid between forceps and then re-everting it; the forceps are then given to an assistant to hold. With a syringe a few drops of novocaine and adrenalin are injected through the conjunctiva into the area to be operated upon.

Second step. The gland is seen beneath the conjunctiva at the lateral part of the upper fornix, seized with forceps, and drawn forwards. A horizontal incision is made with scissors through the conjunctiva, which is dissected backwards. The edges of the wound are then held apart by means of sharp hooks (Fig. 100).

Third step. The gland, which is seen as a nodule, is drawn forward with forceps. By means of the scissors the gland is separated from its

attachments along its whole length, starting on the medial side, the wound being subsequently closed with a few points of cutgut suture.

REMOVAL OF THE ORBITAL PORTION

Indications. It is usually undertaken for tumours (endotheliomata, &c.) and retention cysts.

Instruments. Knife, artery and dissecting forceps, retractors, ligatures.

Operation. Performed under a general anæsthetic.

First step. An incision, three inches long, is made through the skin immediately below the lateral third of the orbital margin. The underlying orbicularis oculi is divided, and the orbital fascia covering the gland is defined and incised.

Second step. The gland is first separated from the periosteum of the depression in the bone in which it lies, and is drawn forward and carefully dissected out from the lid. The wound is then closed with sutures.

An abscess in the lacrimal gland should be opened by an incision similar to, but not so long as that in the above operation.

OPERATIONS UPON THE ORBIT

EXPLORATION OF THE ORBIT (KRÖNLEIN'S METHOD)

In this operation the bony lateral wall of the orbit is divided above and below, and turned outwards so as to expose the orbital contents without interfering with the globe; the bony wall, being kept attached to the overlying tissue, can be replaced subsequently without fear of necrosis.

Indications. The operation is performed in cases of a suspected tumour of the orbit, which, if small and non-malignant, can be removed, the eye being left *in situ*. If doubt exists as to the nature of the tumour a piece can be removed and examined microscopically, either at the time of the operation or later. It is especially suitable for tumours of the optic nerve and for orbital cysts behind the globe.

Instruments. Scalpel, dissecting forceps, artery forceps, scissors, periosteal elevator, chisel and hammer, or preferably, a motor rotary saw, and retractors.

Operation. Performed under a general anæsthetic.

First step. A slightly curved incision with the convexity forwards is made so as to expose the lateral margin of the orbit and carried down to the bone. The periosteum is separated from the medial surface of the

lateral wall of the orbit by means of a periosteal elevator and divided horizontally, the finger is inserted, and the orbit explored. If a small tumour or cyst be found it can sometimes be shelled out through the incision without enlarging the wound further.

Second step. The eye and orbital contents are carefully protected with a large flat retractor. The bone is first divided above, by means of either a chisel or a saw. The upper incision should pass through the base of the lateral angular process of the frontal bone, and run backwards and slightly downwards to the posterior end of the pterygo-maxillary fissure. The lower incision should run directly backwards from the lower orbital margin into the pterygo-maxillary fissure. The triangular wedge of bone attached by its outer surface to the soft tissues in the temporal fossa is then forced outwards. In doing this care must be taken not to fracture the orbital wall anteriorly, otherwise the space to work in will be much reduced.

Third step. Consists in the removal of the tumour. Care must be taken to displace the lateral rectus to one side so as to avoid injury to it as much as possible. If the case should be one of an optic nerve tumour, for which the operation is most frequently performed, the optic nerve is divided close behind the globe. The tumour is freed from the surrounding ciliary nerves and the ophthalmic artery and brought up into the wound as much as possible. The optic nerve is then divided at the apex of the orbit and the tumour removed. The wound in the periosteum of the outer wall of the orbit is closed with a catgut suture, the bone, together with the soft parts, replaced in position, and the skin wound closed by sutures. A drainage-tube should be inserted for at least twenty-four hours.

Complications. 1. *Proptosis.* The operation is liable to be followed by great proptosis as the result of hæmorrhage into the orbit. If the optic nerve has been removed, the globe may be dislocated forwards between the lids and come in contact with the dressings.

2. *Corneal ulceration.* As the cornea is frequently anæsthetic from division of the ciliary nerves, ulceration is very liable to follow. It is, therefore, desirable in many cases to stitch the lids together after closing the skin wound.

3. *Defective lateral movement in the globe* is of frequent occurrence, owing either to injury of the lateral rectus or the abducens nerve, or to involvement of them in the scar tissue. Stitching the periosteum together obviates the latter to a certain extent.

4. As the wound cicatrizes a certain amount of *enophthalmos* is very liable to result.

EVISCERATION OF THE ORBIT

Indications. This operation is usually performed for some form of new growth originating either in the eye or the orbit.

Operation. This may be modified (1) according to the *position* of the growth. In severe cases of rodent ulcer and sarcomatous growths, which involve the lids, it is desirable that the lids should be removed with the tumour ; but in cases of tumour of the optic nerve, or disease situated far back in the orbit, and not involving the lids or conjunctiva, these structures may be retained, since a much better socket is thus obtained. (2) The *nature* of the growth. In simple tumours, such as nævi and some cases of arterio-venous aneurism which have failed to yield to other treatment, the incomplete method, in which the lids are retained, is all that is necessary, but in malignant cases they should be removed.

The Complete Method. An incision down to the bone is first made, completely encircling the orbital margin and including any growth that may be involving the skin. The periosteum is then separated completely, as near to the optic foramen as possible. Care must be taken in dealing with the periosteum over the lacrimal bone, as the bone is liable to be fractured and an opening made into the nose if undue force be used. The apex of the cone formed by the periosteum is divided, as far back as possible, with curved scissors, and the whole orbital contents are removed. The wound is packed with gauze, and skin-grafting is subsequently performed when the bone has become covered with granulations ; this usually occurs about the end of the second week.

The Incomplete Method. The globe is first enucleated and the lateral canthus divided. The lids are well retracted and an incision is carried down to the bone along the orbital margins. The periosteum is then stripped up from the walls of the orbit and the apex of the cone divided as far back as possible, as in the previous operation. The conjunctiva and lateral canthus are then united with sutures. As a rule, skin-grafting is not necessary after this operation.

OPENING AN ORBITAL ABSCESS

Orbital abscesses should be incised where they point. In the upper lid care should be taken not to divide the levator palpebræ muscle ; the incision should be placed well to one side. In making an incision over the medial side of the orbit care should be taken not to detach the pulley of the superior oblique. The cause of the abscess should be ascertained if possible. Suppuration in the ethmoidal sinuses coming through from the nose is the commonest cause, and should be treated appropriately (see Section IV).

SECTION II
OPERATIONS UPON THE EAR

BY

HUNTER F. TOD, M.A., M.D. (Cantab.), F.R.C.S. (Eng.)

Aural Surgeon to the London Hospital

CHAPTER I

EXAMINATION OF THE EAR: GENERAL CONSIDERATIONS WITH REGARD TO OPERATIONS

IN order to perform successfully the various operations upon the ear, it is essential that the surgeon should be familiar with the technique of its examination, which, for the sake of convenience, will first be briefly described.

EXAMINATION OF THE EAR

For this purpose it is necessary to make use of certain instruments in order to obtain a clear view of the deeper parts of the acoustic canal and tympanic membrane. Most important amongst these are the following:

Mirror. A head-mirror, such as the ordinary laryngological mirror with a focus of eight inches, is to be preferred to the hand-mirror, as it leaves both hands free for manipulation.

Sources of illumination. Although the light reflected from the sky on a bright cloudless day is excellent, it can seldom be made use of, and so for practical purposes the source of light is usually artificial. It is wiser always to use the same kind of light—for instance, electric—as in this way a more accurate comparison can be made of the various pathological conditions seen on examination. In the consulting room, the lamp recommended by Dr. Greville Macdonald, furnished either with a thirty-two candle-power frosted burner or with a Nernst light, is most suitable. As a portable lamp, it is useful to have an electric bull's-eye lamp, run off from a dry-celled battery: it can be held in the position of the ordinary

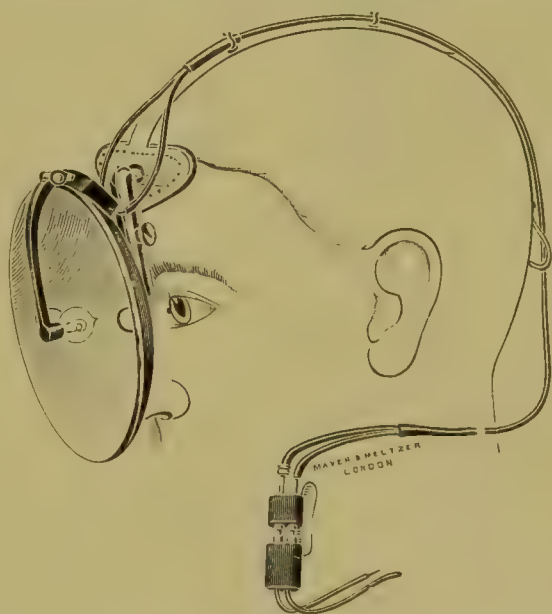

FIG. 101. CLAR'S LAMP.

lamp, the light being reflected into the ear by means of the head-mirror. The ordinary surgical head-lamp, although not well adapted for inspection of the deeper parts of the acoustic canal, is eminently suited for obtaining good illumination during the performance of the mastoid operations; or in its stead a head-mirror with lamp attached may be used, as recommended by Clar (Fig. 101).

Aural specula. Of the various aural specula employed, Gruber's is very good (Fig. 102). A special speculum from which a portion has been removed from the narrow end is sometimes useful in order to facilitate operative procedures within the external acoustic meatus.

Forceps. The best are angular spring forceps with bulbous points (Fig. 103).

Position of the patient. The patient should sit upright in a chair with the side to be examined turned towards the surgeon. To prevent



FIG. 102. GRUBER'S AURAL SPECULUM.



FIG. 103. ANGULAR SPRING FORCEPS.

movement, the head should be supported by an assistant or by a head-rest fixed to the back of the chair. The lamp is placed a little behind and to the left of the patient's head, on a level with the head of the examiner.

Technique of examination. To convert the external meatus into a straight canal, the auricle has to be pulled backwards and downwards in an infant, backwards in a child, and backwards and upwards in an adult. The speculum should be warmed and inserted gently into the meatus by the thumb and index-finger of the left hand, whilst the pinna is held between, and pulled back by, the second and third fingers (Fig. 104). This leaves the right hand free for manipulation. The largest possible speculum should be used, in order to give the maximum amount of room and illumination. It should only be introduced into the meatus as far as the adaptable cartilaginous portion permits—about half an inch in the adult—and not forced into the bony portion. The utmost gentle-

ness is essential in order to obtain the confidence of the patient ; this is absolutely necessary for the performance of the various small operations upon the acoustic canal and tympanic cavity under local anæsthesia.



FIG. 104. EXAMINATION OF THE EAR.

Method of cleansing the ear. Except when the acoustic canal is completely blocked by inspissated pus, cerumen, or epithelial débris, it is sufficient to mop out the ear with small pledgets of cotton-wool.



FIG. 105. AURAL FORCEPS HOLDING COTTON-WOOL.

To prevent injury to the walls of the meatus and to the tympanic membrane, the pledget is held between the blades of the forceps in such a fashion that it partially projects beyond its points (Fig. 105). The forceps are passed through the lumen of the speculum along the acoustic canal

and then quickly withdrawn. This is repeated with fresh pledgets until the meatus is cleansed. If there is much purulent discharge, only a brief moment may be given (after the withdrawal of the forceps) in which to inspect the deeper parts. Such a view, however, should always be obtained in order to form an accurate diagnosis. If this method fails to cleanse the ear, syringing becomes necessary.

Technique of syringing. The patient should be sitting down, as syringing may cause giddiness. The fluid should be aseptic, and at a temperature of 100° F. The patient's head is inclined to the affected side, and the auricle is pulled upwards and backwards. The syringe is inserted a short distance within the meatus, and applied to the



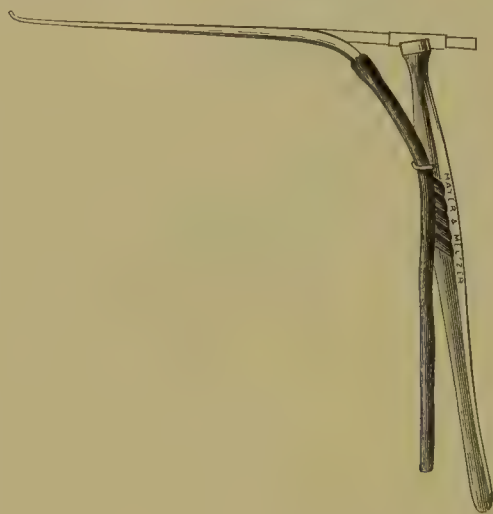

FIG. 106. MILLIGAN'S INTRATYMPANIC SYRINGE.

upper posterior wall so that the stream of lotion flows along the roof of the canal to the drum, and returns along the floor, thus washing out the contents. The best syringe is one with a metal plunger, as it can be easily sterilized. After syringing, the auditory canal should be dried and again inspected. If the inspissated pus or epithelial debris cannot be removed by simple syringing, an ear-bath of warm hydrogen peroxide (10 vols. %) should be given, and the ear again syringed after five minutes.

Syringing out of the attic. In certain cases of chronic attic suppuration, it is advisable to syringe out the attic. For this a special syringe is necessary. It consists of a fine canula whose point is turned up almost at right angles to its shaft (known as Hartmann's canula), to which is fitted a piece of india-rubber tubing and a ball syringe. Milligan's modification of this instrument is now generally used, as it permits of the canula being held in the hand, and, instead of having a ball syringe, is connected by rubber-tubing to a small irrigator (Fig. 106).

The patient sits upright in a chair in the ordinary position for examination of the ear; a speculum is inserted into the meatus, and held in position with the left hand; the canula, together with the ball syringe (if Hartmann's is used), is held in the right hand. Under good illumination the canula is passed inwards along the acoustic canal, and its point inserted through the perforation. By gently pressing on the syringe, the fluid is forced into the attic, which is thus washed out.

With Milligan's instrument, the irrigator is fixed about two feet above the level of the ear. While the canula is being inserted, the escape of lotion is prevented by compressing the tube against the shaft of the instrument by means of the thumb. After the canula has been inserted into the opening, relaxation of this pressure permits of flow of the lotion. Milligan's method is better than Hartmann's, as the surgeon has more control over the instrument. Pain due to the introduction of the canula may be greatly minimized by previously inserting within the margins of the perforation either a pledget of cotton-wool soaked in a saturated solution of cocaine, or a crystal of cocaine.

After the cavity has been thoroughly washed out, the acoustic canal is carefully dried; as a final step, gentle inflation by Politzer's method may be performed in order to expel any fluid still remaining within the attic.

GENERAL CONSIDERATIONS WITH REGARD TO OPERATIONS

In this connexion two points must be borne in mind: (1) The surgeon must have a good view of the part operated upon. For this reason when operating upon the acoustic canal, the tympanic membrane or the tympanum, he will usually require to work by reflected light.

(2) There must be no movement of the patient's head during the operation. If the operation is performed under a local anæsthetic, it is therefore very important that the patient's head should be kept fixed by means of an assistant.

Preliminary surgical toilet. If there be no existing suppuration, the ear should be cleansed, some twelve hours before the operation, by first giving an ear-bath of hydrogen peroxide lotion. This is done by making the patient incline the head to the opposite side so that the affected ear is uppermost. The warm solution is then poured into the meatus. After ten minutes the ear is syringed out with a 1 in 5,000 aqueous solution of biniodide of mercury, and a strip of sterilized gauze is then inserted into the auditory canal. The auricle and surrounding parts should also be surgically cleansed, and afterwards protected by a simple aseptic compress. If, as in furunculosis of the external meatus, syringing or cleansing of the ear is very painful, drops of a 10% solution of carbolic acid in glycerine may be instilled frequently into the meatus instead. If there is otorrhœa the acoustic canal should not be plugged with gauze, but before the actual operation takes place, if necessary after the anæsthetic has been given, the ear and surrounding parts should be carefully cleansed, and the acoustic canal syringed out with biniodide of

mercury solution, dried, and painted over with a 2 % alcoholic solution of iodine. Failure of such precautions may lead to disaster ; for example, perichondritis of the auricle as a sequel of the mastoid operation.

In intrameatal operations the head should be wrapped in a sterilized towel, and a square of sterilized lint, having an aperture in the centre so as to expose only the auricle and meatus, should be placed over the side of the head and face. In operations on the mastoid process, and in those involving a post-auricular incision, the head should also be shaved for at least two or three inches beyond the region of the ear.

Anæsthesia. Both local and general anæsthesia are used. Unless contra-indicated for some special reason, and unless the operation is a very trivial one, it is wiser to give a *general anæsthetic*. Of these, chloroform is the most suitable in adults and infants, and the A. C. E. mixture in children. Ether, although it may be safer, is frequently a source of annoyance to the operator, as it tends to increase the hæmorrhage.

In order to produce *local anæsthesia* two methods may be employed : (1) The instillation of fluids into the meatus ; (2) subcutaneous injection of fluids beneath the lining membrane of the meatus and into the surrounding parts of the auricle.

The solution usually employed is a sterilized aqueous solution of cocaine hydrochloride in varying strengths up to 20%, to which may be added equal parts of 1 in 1,000 adrenalin chloride solution ; the latter not only increases its analgesic properties, but also acts as a powerful hæmostatic.

Instillation. As the auditory canal and the tympanic membrane are lined with epithelium which is very resistant to the absorption of fluids, complete anæsthesia is almost impossible to obtain. This method, therefore, is practically limited to such trivial operations as the curetting away or snaring off of granulations or polypi from the external or middle ear. To render anæsthesia more complete, the affected part may be finally rubbed over with a crystal of solid cocaine hydrochloride just before the operation is begun. On the other hand, if the raw surface is large—for example, the wound left after a recently performed complete mastoid operation—the cocaine employed should not be stronger than a 5% solution in order to minimize the risk of poisoning. Gray of Glasgow has suggested, as a more penetrating anodyne solution, a mixture consisting of a 10% solution of cocaine hydrochloride in equal parts of aniline oil and absolute alcohol, a solution which he especially advocates in order to produce anæsthesia of the tympanic membrane before doing paracentesis.

Subcutaneous injection. This is a modification of Schleich's method,

and was first introduced by Neumann of Vienna. It consists in injecting a very weak solution of cocaine and adrenalin chloride subcutaneously beneath the periosteum lining the acoustic canal. By this method even the complete mastoid operation has been performed, and in certain clinics it is used continually in the minor operations of paracentesis of the tympanic membrane, division of intratympanic adhesions, extraction of polypi, and ossiculectomy. A solution of beta-eucaine or novocaine may be used in preference to cocaine, as being less dangerous. According to Neumann, three solutions are necessary: (a) a 1 in 2,000 solution of adrenalin chloride containing a 1% solution of beta-eucaine; (b) a 1 in 3,000 solution of adrenalin chloride containing a 1% solution of cocaine; (c) a 20% solution of cocaine.

The syringe for injecting the solution has a capacity of 1 cubic centimetre, and for convenience its needle is fixed at an obtuse angle to the body of the syringe (Fig. 107). The technique of the injection depends on whether the operation is to be limited to the acoustic canal and tympanic cavity, or is to involve the mastoid process.

If the complete mastoid operation is to be performed, the needle of the syringe, now filled with the eucaine solution, is thrust through the skin about the middle point of the mastoid process, and a few drops of the solution are injected. The needle is then forced upwards towards the temporal ridge, at the same time being thrust in deeply until it touches the bone, so that a syringe-ful of the solution is injected beneath the periosteum. The needle is then withdrawn and reinserted at the same point, but in a backward direction, the solution being injected along the posterior portion of the mastoid process; in a similar manner the solution is injected downwards towards the tip of the mastoid. The ear being now pulled well forward, the needle is made to pierce the fold between the auricle and the mastoid process, just above the posterior ligament, and is pushed inwards between the anterior border of the mastoid process and the cartilage of the meatus, and a further syringe-ful of the solution is injected. A large speculum is now inserted into the ear, so that by pressing it against the wall of the meatus the skin, at the termination of the cartilaginous portion, is made to project in folds. The needle of the syringe, filled with cocaine solution,

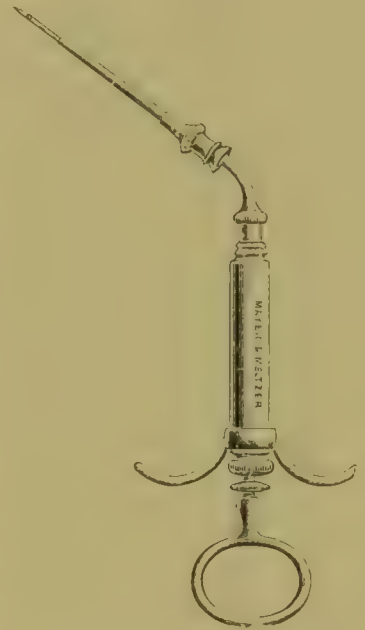

FIG. 107. NEUMANN'S SYRINGE FOR SUBCUTANEOUS INJECTION.

is pushed into this fold, and a few drops of the solution injected. By degrees the needle is still further pushed inwards, keeping it in close contact with the bony wall so that the fluid is injected beneath the periosteum. If the injection has been successful, a white bulging of the superior wall of the auditory canal will be noticed. To render anæsthesia complete, further injections may be made into the inferior and anterior walls of the auditory canal. Finally, a pledget of cotton-wool soaked in a 20% solution of cocaine is pushed into the tympanum.

In the case of simple opening of the mastoid, subcutaneous injections into the acoustic canal are not necessary. On the other hand, if the operation is limited to the acoustic canal and tympanum, the injections into the mastoid process are not required, but a primary injection of a small quantity of eucaine solution into the auriculo-mastoid fold considerably diminishes the pain produced during the act of injection into the auditory canal. Fifteen minutes should be allowed to elapse before the operation is begun. The anæsthesia lasts about half an hour.

Recently quinine and urea hydrochloride solution have been used in the same manner as cocaine for subcutaneous injection. The advantage in their use is that anæsthesia may persist for a few days; the chief disadvantages are that it takes half an hour to anæsthetise the parts, and, as a result of the injection, œdema of the tissues may occur.

Difficulties. It is by no means easy to inject fluid beneath the periosteum of the acoustic canal, owing to its close adherence to the bone. The needle by mistake may pierce the skin at a point farther in, so that the fluid, instead of being injected beneath the periosteum, is injected into the auditory canal itself. In these cases anæsthesia will not be obtained, and the operator may possibly blame the principle of subcutaneous injection, rather than his own faulty technique.

In favour of subcutaneous injection it is urged that most of the minor operations within the tympanum, including ossiculectomy, may be performed with the patient sitting up in the chair in the consulting room, and further, that the patient can afterwards go home; that the operation is rendered more easy owing to there being practically no bleeding; and that in the case of the more severe operations, such as opening of the tympanic antrum, the surgeon, in a case of emergency, may make use of this method if he cannot possibly obtain the services of an anæsthetist.

Against subcutaneous injection is the pain of the injection, which may be so great that the patient will not submit to it, and in consequence the proposed operation may have to be postponed.

In the case of the mastoid operation, it is difficult to believe that local anæsthesia, however efficient, will be looked upon with favour either by the surgeon or by the patient, except when a general anæsthetic is absolutely

contra-indicated. The discomfort produced by retraction of the parts, the jarring caused by chiselling, and the consciousness of what is taking place, is far more unpleasant and more of a shock to the patient than a general anæsthetic carefully given. Further, it is not always possible to foretell the extent of the operation, and if repeated injections become necessary, there is danger of eucaïne or cocaine poisoning being produced.

Position of the Patient and Surgeon

1. In the minor operations the patient may be operated on whilst in the sitting posture, whether a local anæsthetic or a general one of gas and oxygen is employed. The relative positions of the patient and the surgeon are then the same as for the ordinary routine examination of the ear. Special care, however, should be taken that the patient's head is supported by the anæsthetist or assistant in order to prevent involuntary movements.

2. If the patient is operated on in the recumbent position, the head may rest comfortably on an ordinary pillow, but if chiselling is going to take place, the best support is a loosely-filled sand-bag. The head should be turned towards the opposite side so that the affected ear is uppermost, and the surgeon stands at the side to be operated on. The lamp, the source of reflected light, should be held about six inches above the patient's shoulder on the opposite side.

CHAPTER II

OPERATIONS UPON THE EXTERNAL ACOUSTIC CANAL

OPERATIONS FOR FURUNCULOSIS

THE operative treatment consists in incising the furuncles and, if necessary, curetting out their contents.

Indications. (1) If, in spite of palliative treatment the pain be so intense as to prevent sleep, and be accompanied by pyrexia.

(2) If there be accompanying œdema of the auricle and surrounding parts.

(3) If the furuncles occur during the course of a middle-ear suppuration, and occlusion of the external meatus prevents free drainage of the purulent secretion.

When possible, it is preferable to operate under a general anæsthetic, such as gas and oxygen. If, however, the patient objects to a general anæsthetic, it should be explained that, in spite of the application of anodynes, the operation, although of momentary duration, will be excessively painful.

Operation. After the ear has been thoroughly cleansed, a large aural speculum is inserted within the meatus and the auditory canal dried with pledgets of cotton-wool.

The instrument usually used for this operation is a small and narrow sharp-pointed knife known as Hartmann's furunculotome (Fig. 108, c). Equally suitable, however, is a fine bistoury; or, if necessary, a small tenotome or the ordinary paracentesis knife.

The surgeon holds the speculum in position within the meatus with the left hand, and with the right inserts the knife through the lumen of the speculum along the meatus until its point passes the innermost limit of the furuncle. It is then quickly withdrawn, at the same time *incising the furuncle* freely down to its base. Another method is to *transfix the furuncle* by passing the knife through its base and making it cut outwards through the skin. In a similar manner any other furuncles that may be present are incised or transfixed.

If the inflammatory process, instead of being localised as a furuncle, extends to the subcutaneous tissues, and especially if it is accompanied

by much pain, pyrexia, and occlusion of the external meatus, *linear scarification* may become necessary:

After incision, the contents of the furuncle are rapidly scooped out with the curette (Fig. 108, A). Slight hæmorrhage may occur, but can be arrested at once by plugging the meatus for a minute with a strip of sterilized gauze. The auditory canal is finally syringed out with a warm aqueous 1 in 5,000 solution of biniodide of mercury, and firmly plugged with gauze soaked in a 10% solution of carbolic acid in glycerine; a hot fomentation being afterwards applied to the side of the head.

If the operation has been performed under a local anæsthetic (and this should only be done if a solitary furuncle is present), the pain is usually too great to permit of firm packing of the auditory canal. This after-packing, however, should be carried out, if possible, for the following

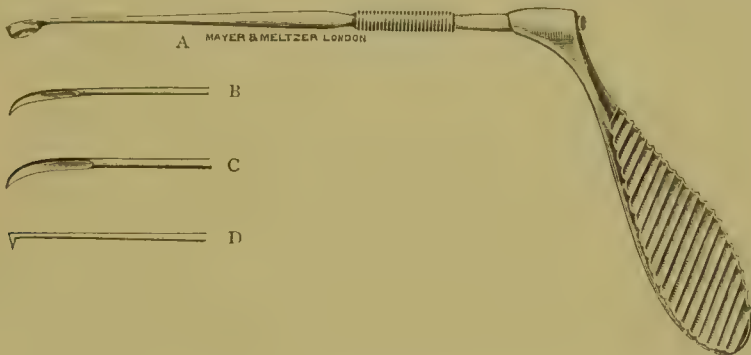

FIG. 108. BURKHARDT-MERIAN'S AURAL INSTRUMENT.

- A. Curette. B. Myringotome. C. Furunculotome.
D. Hook for removal of foreign body.

reasons: firstly, it presses out the contents of the furuncle; secondly, it prevents auto-infection from one hair follicle to another; and thirdly, it tends to dilate the auditory canal.

After-treatment. If the furuncles have occurred during the course of a middle-ear suppuration, the gauze plugging must be removed within a few hours after the operation. The ear is then syringed out once or twice daily with a warm solution of lysol or carbolic acid, a small wick of gauze soaked in a 10% solution of carbolic acid in glycerine being afterwards inserted along the meatus.

If there be no accompanying middle-ear suppuration, the packing should not be removed for at least twenty-four hours. The pain produced by the first dressing may be severe, but usually can be avoided by first soaking the gauze with a 5% solution of cocaine in equal parts of a 10 vol. solution of hydrogen peroxide for a few minutes before removal, and then gently withdrawing it whilst the ear is being syringed with a warm

aseptic lotion. For the next two or three days it is sufficient to insert a drain of gauze soaked in a 1 in 3,000 alcoholic solution of perchloride of mercury.

Results. Although cure may be expected, it is not uncommon for further furuncles to occur in crops at repeated intervals. This is due to auto-infection of the hair follicles, which to a large extent may be prevented by painting the surface of the acoustic canal daily, for at least two or three weeks, with an oil containing a drachm of nitrate of mercury to the ounce.

In addition a bacteriological examination should be made of the secretion; usually staphylococci are found. An autogenous vaccine may give good results, but the treatment at present may be considered speculative.

In diffuse inflammation, although relapses are uncommon, superficial necrosis of a portion of the bony meatus may afterwards occur as a result of involvement of its periosteal lining, and ultimately lead to stenosis of the acoustic canal from subsequent cicatrization.

Dangers. With ordinary precautions no accident should occur, but the following may be mentioned: (1) if the furuncles are deeply placed, the tympanic membrane may be incised inadvertently, and a middle-ear suppuration may result; (2) a too violent incision may cut through the meatal cartilage posteriorly, and, as a result of septic infection, may give rise to perichondritis of the auricle. This, fortunately, is rare.

REMOVAL OF EXOSTOSES FROM THE EXTERNAL MEATUS

Indications. The indications vary, depending on whether there is a coexisting middle-ear suppuration or not.

If there be no middle-ear suppuration operation is not urgent, but is justifiable under the following conditions:

(i) *When one ear only is affected.* (a) If there be complete deafness due to obstruction of the acoustic canal. The question of operation, however, should be decided by the patient, because it may be postponed indefinitely so long as no symptoms occur.

(b) If there be recurring attacks of discomfort or of pain in the ear as a result of eczema, of otitis externa, or of actual pressure of the growth itself. The patient may desire operation to obtain permanent relief.

(c) If there be deafness of the opposite side from other causes, and the presence of the exostoses is causing deafness in the functionally good ear.

(ii) *When both ears are affected.* In addition to the indications already given, operation is advisable on the worse side if there be almost complete

obstruction on both sides, accompanied by recurrent attacks of deafness, owing to the narrowed passage of the acoustic canal becoming repeatedly blocked from accumulation of cerumen or epithelial débris.

Operation is contra-indicated if previous examination indicates that the deafness is due to a chronic middle-ear catarrh or internal-ear disease, as in these cases restoration of hearing, which is the primary object of the operation, will be impossible.

If middle-ear suppuration be present operation is generally advisable.

(i) *In acute middle-ear suppuration* operation is urgent if there are signs of retention of pus, *provided* it is impossible to dilate the lumen of the auditory canal. Before resorting to operation an attempt should always first be made to obtain free drainage, as the obstruction may be due to inflammatory swelling of the tissues lining the acoustic canal. With cessation of the acute inflammation, this swelling may subside and the lumen of the acoustic canal again become patent; and if recovery with healing of the tympanic membrane takes place the hearing may again become normal, rendering the operation no longer necessary.

(ii) *In chronic middle-ear suppuration* operation is always indicated if there are symptoms of retention of pus. It is also advisable as a prophylactic measure, even when no acute symptoms are present.

Operation. When there is no middle-ear suppuration.

The operation may be performed either (a) through the external meatus or (b) by reflecting the auricle forward by a post-auricular incision.

Through the external meatus. This method is only indicated if the exostosis is situated at the entrance of the meatus and is pedunculated.

A general anæsthetic is given, the patient being in the recumbent position. The surgeon works by reflected light. After the ear has been thoroughly cleansed a large-sized aural speculum is inserted into the meatus and the outlines of the exostosis are defined with a probe. A small gouge or chisel is used. It is inserted into the meatus in such a fashion that its point presses between the pedicle of the exostosis and the wall of the bony meatus. With successive sharp taps of the mallet, the gouge is made to cut through the pedicle, care being taken that the instrument is not driven in too deeply, on to the tympanic membrane.

The growth, which can now be felt to be movable within the meatus, can usually be removed by grasping it between the blades of forceps, or can be expelled by syringing the ear. After its removal the acoustic canal should be plugged for a few minutes with a strip of gauze soaked in a solution of cocaine and adrenalin chloride. This checks all hæmorrhage,

and at the same time enables the surgeon to get a good view of the deeper parts to see if further growths are situated more deeply within the meatus. Such growths, provided they are pedunculated and do not abut on the tympanic membrane, can sometimes also be removed by the same method; much depends on their shape and situation. If sessile or too deeply placed, the operation may have to be completed by reflecting forward the auricle. Before terminating the operation a clear view of the tympanic membrane should always be obtained.

The meatus is finally syringed out with a 1 in 5,000 aqueous solution of biniodide of mercury and dried, a strip of sterilized gauze being inserted into the acoustic canal. A simple dressing is then applied to the side of the head.

Other methods of operation through the external meatus.

(a) Perforation of the exostosis, or enlargement of the small passage existing between multiple exostoses, by means of the burr.

Although successful results have been recorded, this method is not advised, as cicatricial tissue almost invariably causes closure of the opening made. To keep the opening patent it is necessary to insert a small lead or silver canula, frequently a source of great discomfort.

(b) If the exostosis has a very fine pedicle, it may be possible to nip through its base with a pair of forceps, but it is not so sure a method as the employment of a gouge and mallet.

(c) Such methods as attempts to destroy the growth by means of the galvano-cautery or by the pressure of laminaria tents should be avoided; they are useless and unsurgical.

By reflecting the auricle forward. This is indicated if the exostoses are multiple, have a broad base, and are deeply situated.

The position of the patient, and the anæsthetic, are the same as in the previous operation. Reflected light may not be necessary.

The ear and the surrounding parts are carefully cleansed and the head is shaved for a short distance over and beyond the mastoid process. A curved incision is made *close behind* the auricle (Fig. 146), beginning at the upper level of its attachment and extending downwards along the retro-auricular fold. The incision goes down to the bone. The auricle is reflected forward and the soft tissues are separated from the bone until Henle's spine and the posterior upper margin of the acoustic canal are brought into view. Any bleeding, chiefly from branches of the posterior auricular artery, is at once arrested by pressure forceps, ligatures being afterwards applied. The assistant's duty is to hold the auricle well forward and at the same time to keep the wound dry by swabbing.

The fibrous portion of the canal is carefully separated from the bony

portion with the periosteal elevator, the growth, if possible, being exposed without tearing through the thin layer of skin which covers it.

The method of procedure now depends on the character and number of the exostoses present.

(a) If situated superficially, they are removed by chiselling through their base with a gouge. They should be thoroughly removed, if necessary cutting through the normal bone well behind their base.

(b) If deeply placed, they are more easily removed by first chiselling away a part of the upper posterior wall of the external meatus. This is done in the same manner as in the early stage of the complete mastoid operation (see p. 231). If possible the antrum should not be exposed, and care should be taken not to cut too deeply for fear of injuring the tympanic membrane.

(c) If the exostoses spring from the anterior wall, it is necessary to make a T-shaped incision through the posterior membranous portion of the acoustic canal in order to bring them into view clearly. This is done with a tenotomy knife, the flaps being held apart by means of forceps. The growths can now be removed by means of the gouge and mallet.

(d) If the obstruction is due to multiple small exostoses forming an annular stricture within the bony canal, it is better to separate the membranous portion completely from the bony meatus. In doing so the skin over the exostoses tears through, so that the membranous portion can be reflected outwards as a finger-like process. To give greater room for the operation, the auricle and fibrous portion are pulled well forward by means of a loop of gauze passed through the lumen of the cartilaginous meatus.

If necessary, reflected light should now be used. To reach the exostoses it may be necessary, as in the previous case, to remove part of the posterior bony wall. With the gouge and mallet the exostoses are carefully chiselled away. They frequently abut on the tympanic membrane, so that their removal without injuring it may be well-nigh impossible. It is of the utmost importance that the field of operation should be kept dry, if necessary by repeatedly mopping out the canal with pledgets of cotton-wool soaked in adrenalin solution. The chief difficulty is to determine the situation of the tympanic membrane. A fine probe is used to discover any existing chink between the growths; this will be a guide to show the direction in which to work. As soon as a small passage has been made, sufficient to allow of a view of the deeper lying parts, the ear should be syringed out and dried, and a thorough inspection made. The tympanic membrane can usually be seen as a greyish-blue membrane; at other times it can be recognized by touching

it with a probe. After making certain of the position of the membrane, the rest of the operation is easy. A small seeker (Fig. 149), such as is used in the mastoid operation, is passed through the opening already made, and with it the deeper limits of the exostoses can be felt. The opening is gradually enlarged by removing the growths piecemeal with the chisel or gouge.

Although the burr is contra-indicated when operating through the external meatus, it is frequently of great service in these cases in rendering the walls of the canal smooth. The disadvantages of using a burr are, that it is less easy to control (unless the surgeon has had considerable experience in using it), and that it destroys all the epithelial lining of the acoustic canal with which it comes in contact. It should, therefore, only be used in those cases in which there is a complete ring of exostoses, but should be avoided if the exostoses are limited and if it is still possible to leave untouched a portion of the epithelial lining of the acoustic canal.

When the surgeon considers he has successfully removed the obstruction, he should verify this fact by syringing out and drying the ear, and again obtaining a clear view of the tympanic membrane.

The fibrous portion is now replaced by inserting a finger into the cartilaginous meatus and pressing it back into the bony canal, the auricle being meanwhile pulled back into its normal position. The edges of the posterior wound are sutured together and the auditory canal is gently packed with gauze which should be inserted right down to the tympanic membrane.

As a rule it is not necessary to make special meatal skin flaps, as careful packing of the acoustic canal should be sufficient to keep the parts in apposition.

With increasing experience I consider it wiser in cases of multiple exostoses to perform the Schwartz-Kuster operation; that is, to open the antrum and remove the posterior wall of the acoustic canal with the exception of its innermost part, the 'bridge'. This gives more room for removal of the growth from the anterior wall of the external meatus, and a better view of the tympanic membrane. After the operation the posterior fibrous portion of the meatus should be cut into a flap (see p. 234), the posterior wound being then closed and the auditory canal lightly packed with gauze.

In acute middle-ear suppuration, the tympanic antrum should be opened; exostoses, if superficial and pedunculated, being removed at the same time. If the exostoses are multiple and deeply placed, the operation above described should be undertaken.

In chronic middle-ear suppuration, the complete mastoid operation should always be performed.

After-treatment. The after-treatment is practically the same whatever operation has been performed. The first dressing need not be done until the third day. The gauze plugging is then withdrawn and the acoustic canal is syringed out and dried. If only a single exostosis has been removed the wound surface is small, and it is usually sufficient to puff in some boracic powder and again insert a piece of gauze. This may be repeated every second day, healing usually taking place within two or three weeks. In the case of deeply situated multiple exostoses, especially if removed from the anterior wall, considerable swelling of the soft parts lining the acoustic canal may occur as a result of the manipulations. In such cases, after syringing out any existing blood-clots, some cocaine and adrenalin solution should be instilled into the meatus. An aural speculum is then gradually worked into the auditory canal, which is gently mopped out with small pledgets of cotton-wool, and the deeper parts are carefully inspected. Sometimes the torn ends of the fibrous portion, instead of covering the bony walls, are found to project into the acoustic canal and to cause considerable narrowing of its lumen. By careful manipulations with the probe or by stroking the edges with tiny pledgets of cotton-wool, these rough surfaces may be smoothed down. It is very important, in the early days of the after-treatment, to prevent any narrowing at the site of the operation. This is one of the chief causes of subsequent failure. The gauze should always be reinserted right down to the tympanic membrane, and if there is not much secretion it should be packed firmly against the posterior and outer portion of the canal in order to prevent subsequent stenosis from the tendency of the cartilage to prolapse forward owing to the soft parts having been separated from the bony canal at the time of the operation.

The wound behind the ear heals very quickly and the stitches can generally be removed on the third or fourth day. Subsequent treatment consists in preventing the formation of granulations over the wound area. This is best accomplished by keeping the acoustic canal aseptic and dry. If granulations occur they should be touched from time to time with a saturated solution of trichloroacetic acid. If healing has not taken place within two weeks, it will frequently be advantageous to discontinue the gauze packing and, in its stead, to instil drops of pure rectified spirit.

If a middle-ear catarrh with secretion of fluid occurs, as a result of the tympanic membrane having been injured, it may be impossible to continue the gauze packing. In these cases only a fine drain of gauze should be inserted into the meatus, the dressing being changed as frequently as may be necessary.

Provided asepsis is maintained, the middle-ear inflammation usually subsides rapidly with healing of the membrane. After healing has taken

place, inflation of the middle ear is recommended twice a week, for two or three weeks, in order to aid recovery and to prevent adhesions forming within the tympanic cavity.

Dangers. 1. If the exostoses be deeply situated, the tympanic membrane may be injured.

2. If much of the anterior wall of the acoustic canal be removed, the mandibular joint may be opened.

3. It is possible that the tympanic membrane may not be recognized, and, by working too deeply, the labyrinth or the facial nerve may be injured.

Prognosis. Provided no accident has occurred during the operation, a successful result should be obtained. Stenosis, however, may occur from cicatricial contraction if the operation has been incompletely performed.

REMOVAL OF FOREIGN BODIES

Before considering the question of removal of foreign bodies, the following points cannot be emphasized too forcibly: (1) No attempt should be made to remove a foreign body until it is certain that one really exists. (2) Provided there is no middle-ear suppuration, a foreign body left in the ear will very rarely cause any immediate harm. (3) Almost invariably the most serious complications are due to ill-advised haphazard attempts to remove the foreign body; as a rule from working blindly in the dark without making use of reflected light.

If a foreign body be suspected, the surgeon should first carefully examine the auditory canal in order to determine its character and position. On this will depend the treatment to be employed.

If the object be a living insect it should be killed at once by the instillation of warm oil, rectified spirit, or chloroform. This will cause immediate relief of the intense pain and tinnitus which may have been set up by its movements against the sensitive tympanic membrane.

The methods employed for the removal of a foreign body are syringing, extraction by instruments through the external meatus, and by operation.

By syringing. In the vast majority of cases syringing is successful, and therefore should always be tried except under the following conditions: (a) If the foreign body be of such a nature that it may be driven inwards; for example, a percussion cap for a toy pistol, lying with its concavity outwards.

(b) If there be much inflammation and swelling of the walls of the external meatus, unfortunately frequently due to previous unsuccessful attempts at extraction by instruments. In such cases forcible syringing

may cause considerable pain, and, in addition, immediate removal of the foreign body may be impossible owing to the temporary occlusion of the meatus.

Unless there are urgent symptoms of retention of pus behind the foreign body, it is wiser to wait for a few days until the inflammation has subsided, in order that the canal may become more patent and permit of a more favourable opportunity for removal of the foreign body. The auditory canal, in the meanwhile, may be mopped out two or three times a day with pledgets of cotton-wool, and a 1 in 5,000 alcoholic solution of biniodide of mercury afterwards instilled into the ear.

The method of syringing has already been described (see p. 140). The syringe should be a large one, with its tip protected by some india-rubber tubing. The point is inserted within the meatus up against the foreign body and the stream of lotion is directed towards any chink which may exist between it and the auditory canal. It may be necessary to use many syringefuls with considerable force before the foreign body can be expelled, but the syringing should be stopped if pain or giddiness is caused.

If the foreign body cannot be removed at the first attempt, drops of rectified spirit may be instilled into the ear several times a day, provided there are no urgent symptoms. This will tend to diminish any swelling of the soft tissues of the external meatus and of the foreign body if it is a vegetable substance. The ear should again be syringed after two or three days. In many cases this will now be successful; if not, the foreign body may be moved gently with a probe (using a speculum and reflected light), great care being taken not to push it farther into the auditory canal, and another attempt may be made to remove it by prolonged syringing. If this fails it may be left *in situ* for a still longer period, provided there are still no symptoms requiring its immediate removal. In some cases, instead of the instillation of alcohol, a 5 % solution of carbolic acid in glycerine or olive oil proves more effectual.

In the case of a hard substance, repeated attempts may be made to dislodge it before resorting to further measures; but in the case of a soft vegetable substance like a pea, it must not be forgotten that as a result of syringing swelling may occur which may eventually necessitate extraction by instruments.

Extraction by instruments.

Indications. (i) If inspection shows that the foreign body can be removed by a suitable instrument: for example a percussion cap, the edge of which may be grasped by a pair of forceps (Figs. 109 and 123); or a small boot-button whose shank, if it faces outwards, may be caught by a small hook.

(ii) If repeated attempts have failed to remove the foreign body by syringing.

(iii) If previous attempts by others have failed, and the foreign body has been pushed in beyond the isthmus, and cannot be removed after prolonged syringing.

(iv) If syringing produces violent giddiness, showing the probable presence of a perforation of the tympanic membrane.

(v) If there be symptoms of acute inflammation of the middle ear or of pus being pent up behind the foreign body.

Operation. An anæsthetic may not be necessary in adults if the foreign body is not too deeply placed within the ear, if its removal appears to be a simple matter, and if the patient is of a placid temperament.

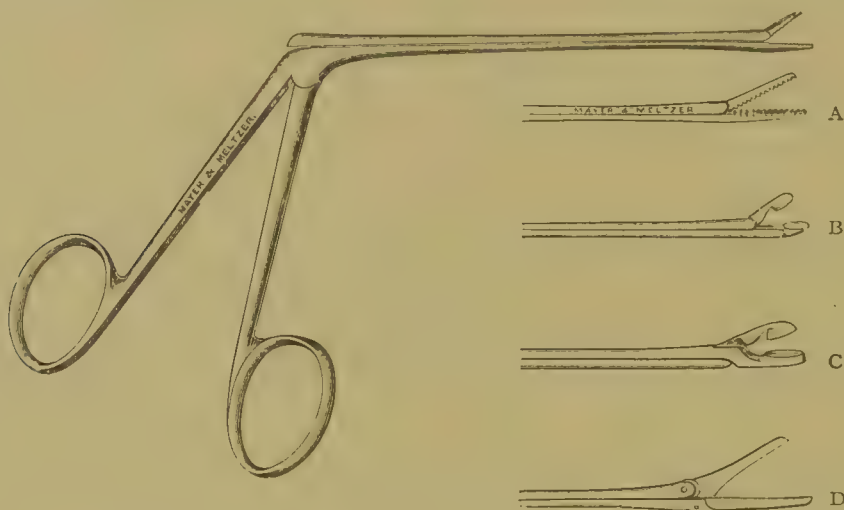

FIG. 109. CROCODILE FORCEPS. Two-thirds size.

A, Points of crocodile forceps, full size. B and C, Aural punch forceps.
D, Aural scissors.

Otherwise, unless contra-indicated for some special reason, a general anæsthetic should always be given in children, and it is also preferable in adults for the following reasons: (1) Inability to remove the foreign body after repeated attempts by syringing usually means that its extraction by instruments will be a somewhat difficult matter. (2) The risk of injury to the meatal walls or tympanic membrane from involuntary movements of the patient during the operation is far greater than the risk of the anæsthetic. (3) If the foreign body cannot be removed through the meatus by means of instruments, the post-meatal operation is indicated. This, if necessary, can be done at once if the patient is under a general anæsthetic.

If no anæsthetic is given the patient may sit up in a chair; otherwise, the recumbent position is advised.

It is usually necessary to use an aural speculum, but if the foreign body be situated near the entrance of the meatus a sufficient view may be obtained by pulling the tragus forward and the auricle backward. Good illumination is essential.

(i) *If the body be a soft substance*, such as a pea, the core of an onion, or a fragment of wood, it is best removed by fixing into it some form of sharp hook (Fig. 108). These hooks vary in shape. They may be curved, or shaped like a crochet-hook, or have the sharp point placed at right angles to the shaft of the instrument.

In the case of a round substance like a pea, especially if it is tightly impacted within the meatus, its removal is sometimes facilitated by first slicing it into pieces by means of a small bistoury.

As a rule, the foreign body is impacted at the junction of the cartilaginous and bony portion of the acoustic canal; sometimes, however,



FIG. 110. IMRAY'S SCOOP FOR EXTRACTING A FOREIGN BODY.

it is more deeply situated within the osseous meatus, usually the result of previous attempts to extract it.

In the former case, the instrument is passed along the upper posterior wall of the canal between it and the foreign body, the point of the hook being kept upwards or downwards so as not to project into the acoustic canal. The instrument is first passed well beyond the foreign body, and then the shaft is twisted round so that the hook projects into the acoustic canal. With a quick movement it is drawn outwards a short distance so that the point of the hook pierces the impacted substance. Gentle traction is now used and in the majority of cases the foreign body can be extracted.

If this fails, an attempt should be made to pass a slightly curved fenestrated scoop (Fig. 110) or curette between the foreign body and the anterior wall of the acoustic canal. The hook already fixed into the foreign body prevents it from being driven farther within the meatus, whilst the scoop, if it can be got beyond the foreign body, can usually lever it out.

If the foreign body has been pushed in beyond the isthmus and lies deeply within the osseous canal, it is better to pass the hook along the anterior inferior wall of the meatus, because owing to the inclination of the tympanic membrane its anterior inferior margin is much more deeply placed than its upper posterior part.

(ii) *In the case of a hard substance*, such as a piece of stone, coal, or

a bead, blunt hooks may be used instead of sharp ones. They should be passed into the meatus *beyond* the foreign body in the manner already described.

(iii) *In other cases*, depending on its shape and position, the foreign body is better removed by means of a snare, the loop of which is manipulated round it and then drawn tight in the same manner as in the extraction of a polypus.

The chief points to observe in these manipulations are (a) not to push the foreign body farther in and (b) not to injure the walls of the meatus or the tympanic membrane.

Other methods of extraction are—(1) *Drilling through the foreign body*, if it is a hard substance, and then inserting a fine hook into the opening so made. (2) *The agglutinative method*, which consists in dipping a small paint-brush into a concentrated solution of seccotine or glue and then inserting it into the meatus until it comes in contact with the foreign body. The brush is left in this position for several hours in the hope that it may become adherent to the foreign body; if so, on withdrawing the brush from the ear, the foreign body should be extracted with it. This method can only be used provided the ear is kept dry.

These procedures, although said to be successful in a few cases, are not recommended.

After-treatment. If the tympanic membrane and acoustic canal have not been injured, it is sufficient to dry the meatus and puff in a little boracic powder. If there be abrasions of the canal, a small strip of gauze should be inserted and changed as frequently as it becomes moist with secretion, the meatus, if necessary, being also syringed out with an aseptic lotion. If there be acute inflammation of the walls of the canal, accompanied by much swelling and purulent discharge, drops of glycerine of carbolic acid (1 in 10) may be instilled frequently. After the inflammation has subsided, an alcoholic solution of 1 in 3,000 biniodide of mercury may be employed. If the tympanic membrane has been injured, either from the presence of the foreign body itself or from the attempts at extracting it, the treatment is similar to that for an ordinary middle-ear suppuration.

Removal by operation. This may be done in the following ways:

By means of a post-aural incision.

Indications. (i) If prolonged attempts to remove the foreign body by instruments have failed. This operation becomes imperative if there are signs of retention of pus within the middle ear.

(ii) If the foreign body has been pushed into the tympanic cavity and cannot be removed otherwise. In such cases, if the perforation is large

and the foreign body is small, an attempt may first be made to dislodge the substance by injecting fluid into the middle ear through the auditory tube by means of the catheter and syringe (see p. 204). This method, however, is rarely successful.

Operation. The procedure is the same as for the removal of exostoses (see p. 149). After separating the fibrous from the bony portion of the canal, an incision is made through it and the cut edges are held aside with forceps. Usually the foreign body can now be seen lying within the canal. It is best removed by passing a small fenestrated curette beyond it and levering it out. In some cases one of the hooks already mentioned will be found to be more suitable. Forceps should not be used, as they may inadvertently push the foreign body farther in. If the foreign body be very deeply placed, removal of the outer posterior portion of the bony meatus may be necessary. The subsequent steps of the operation and its after-treatment are similar to those already described in the case of an exostosis.

By means of an operation upon the mastoid.

Indications. (i) If the above measures fail to remove the foreign body.

(ii) If there be symptoms of inflammation of the mastoid process, or of internal ear or of intracranial suppuration.

(iii) If there be facial nerve paralysis, the result of pressure from the foreign body.

Operation. The operation performed depends on the condition found. Simple opening of the tympanic antrum may be sufficient in a case of recent middle-ear suppuration, although it may be necessary also to remove a considerable portion of the posterior wall of the acoustic canal before the foreign body can be extracted. If these measures fail, an attempt may be made to dislodge the foreign body by forcibly syringing through the aditus, or by the insertion of a probe through it, into the tympanic cavity. If this likewise ends in failure, it will then be necessary to perform the complete operation. These cases fortunately are rare.

If it be certain that chronic middle-ear suppuration already exists, the complete mastoid operation is indicated.

Generally speaking, if it becomes necessary to operate on the mastoid process, it is wiser to perform the complete operation at once, because, under these circumstances, irreparable destruction within the tympanum has almost certainly already occurred.

The technique of these operations and their after-treatment are described in the chapter on operations upon the mastoid process (see p. 206).

OPERATIONS FOR STENOSIS OF THE EXTERNAL MEATUS

Stenosis, or stricture of the auditory canal, is practically always the result of traumatism or inflammatory conditions; it is only very rarely congenital.

Indications. (i) If there be deafness of the other ear, and the functionally good ear periodically becomes deaf from obstruction of the narrow passage by cerumen or epithelial debris, and the patient is weary of conservative treatment.

(ii) If there be recurrent attacks of otitis externa.

(iii) If there be retention of pus, the result of inflammation of the external or middle ear, which is not relieved by conservative treatment.

The operation is contra-indicated if there is accompanying deafness, due to chronic middle-ear or to internal-ear disease, provided there is no suppuration within the external or middle ear.

Operation. The method of operation depends on whether the stricture is membranous, fibrous, or bony in consistence, or whether it is limited or is causing a general narrowing of the acoustic canal. It may take one of the following forms:

Dilatation. This method is not very satisfactory, and is limited to recent cases of membranous or fibrous stricture of the annular variety. After cleansing the meatus, a small laminaria tent is inserted through the stricture, and if the pain is not too severe it is left *in situ* for at least twenty-four hours and then withdrawn. The ear is again carefully cleansed, and if possible a larger laminaria tent is substituted. This procedure is repeated until the maximum amount of dilatation has been obtained.

Incision of the stricture. This also is limited to membranous or to fibrous strictures of the annular variety.

The operation, if necessary, may be performed under a local anæsthetic, produced by subcutaneous injections, although usually a general anæsthetic is preferable.

The ear and surrounding parts are surgically cleansed by the ordinary methods. The surgeon works by reflected light. The patient may be in either the sitting or the recumbent position, depending on whether a local or general anæsthetic is given. In the latter case the auditory canal should be filled with cocaine and adrenalin solution before the anæsthetic is administered in order to diminish bleeding as far as possible.

The ear having been dried, a conveniently large aural speculum is inserted, and with a tenotome or a furunculotome radiating incisions

are made through the stricture. One of the small flaps thus made is grasped with a fine pair of tenaculum forceps, and the surgeon cuts through its base, keeping the knife as close as possible to the wall of the acoustic canal. Each flap is treated in a similar fashion. Instead of making radiating incisions, the tissue forming the obstruction may be transfixed through its base, the knife being made to cut in a circular fashion right round the acoustic canal, keeping as close as possible to its wall.

On completion of the operation, a piece of india-rubber tubing, of as large a size as possible, is inserted into the dilated canal. It should only be removed for the purpose of cleansing and should be at once reinserted. A silver canula, if necessary, can afterwards replace the india-rubber tubing. This canula may have to be worn for months.

This operation is often most unsatisfactory, as the stricture, instead of being annular as first supposed, may be found, on operation, to extend a considerable distance along the acoustic canal and, partially, to be due to a general thickening of the underlying bone.

Excision of the stricture. The auricle is reflected forward and the preliminary steps of the operation are performed as already described for removal of a deep-seated exostosis (see p. 149). The surgeon makes a transverse incision with a knife through the fibrous portion of the acoustic canal, just external to the stricture, and carries it right round the meatus, thus separating the outer portion of the membranous from the bony canal. The fibrous portion is now pulled outwards by means of a retractor, and the thickened tissue, forming the stricture, is peeled off from the surrounding bony meatus with a small periosteal elevator and so removed. If the stenosis is partially due to thickening of the walls of the canal itself, it may also be necessary to chisel away a considerable portion of its upper posterior part. After completion of the operation a clear view of the tympanic membrane should be obtained.

In this operation a considerable portion of the bony canal is denuded of its epithelial lining membrane, so that there is a special tendency to the re-formation of cicatricial tissue. To prevent this taking place, two methods may be employed: (1) If much of the upper posterior wall of the bony meatus be removed, a post-meatal flap should be made and kept in position by means of a catgut suture carried through the skin behind the auricle. The formation of such a flap is described as a step in the complete mastoid operation (see p. 225).

(2) If no bone be removed, the membranous portion is replaced *in situ*, the posterior auricular wound closed, and as large an india-rubber tube as possible is inserted into the meatus. A week or ten days later, as

soon as granulations begin to form, skin-grafting may be undertaken (see p. 238).

If grafting be not successful, the india-rubber tube or silver canula must be kept constantly within the meatus (only being removed for cleansing purposes) until healing takes place.

The complete mastoid operation is indicated in the case of stenosis occurring in chronic middle-ear suppuration if symptoms of retention of pus occur.

In acute middle-ear suppuration, operation should be avoided if possible, as the lumen of the acoustic canal may again become patent after the acute inflammation has subsided.

OPERATIONS FOR ATRESIA

Atresia of the external meatus may be either congenital or acquired.

Indications. (i) *In congenital cases* operation is only justifiable if the atresia is due to a *membranous web* situated in the outer part of the auditory canal, and if, as a result of tuning-fork tests and of inflation through the auditory tube, it is fairly certain that the middle ear is normal.

Operation is contra-indicated in cases of bony atresia. Although attempts have been made to make an artificial canal in order to restore the hearing power, a successful result has not yet been obtained. Apart from the difficulty of retaining the patency of any canal so made, the accompanying malformation of the middle ear renders a successful result impossible.¹ Although the tympanic membrane is said to have been exposed by operation in a few cases, experience has shown that the supposed tympanic membrane was really the capsule of the mandibular joint.

(ii) *In acquired cases* operation is indicated (if the other ear is deaf) if the occlusion of the acoustic canal is in its outer part and is due to membranous or fibrous tissue, and if there is no previous history of middle-ear disease, and if the labyrinth is still intact.

Operation is not advised if the other ear is normal, unless the patient particularly desires it.

Operation is contra-indicated if there is internal-ear deafness on the affected side and if the other ear is normal; or if the closure of the auditory canal is the result of a previous middle-ear suppuration now healed. In the latter case the destructive changes within the tympanic cavity will negative the chances of improving the hearing in spite of the most successful operation.

¹ Hunter Tod, *Journal of Laryngology and Otology*, March 1901.

Operation. If the destruction be due to a fibrous band, an attempt may be made to remove it by excising it by the intrameatal method. In other cases the post-auricular method is necessary.

The chief point to remember is to make a large opening. For this reason the post-auricular method is to be preferred, as a considerable portion of the upper posterior wall can be removed and a large meatal flap fashioned (see p. 234).

Results. If the stricture or point of occlusion of the auditory canal is limited and composed of membranous and fibrous tissues, a good result usually can be obtained, and there is no reason why complete recovery of hearing should not take place if the labyrinth and tympanum are normal.

Unfortunately, as in all cases of stricture, there is a tendency for recurrence to take place.

OPERATIONS FOR AURAL POLYPUS

In this section only the aural polypi which project from the tympanic cavity into the external acoustic meatus will be considered; whereas the treatment of granulations, and with them the minute polypi which are still limited to the tympanum, will be discussed in the chapter on operations within the middle ear.

Indications. An aural polypus should *always* be removed because, apart from the fact that it is a symptom of underlying disease, it may obstruct free drainage of the purulent discharge, and therefore become a source of danger.

Operation. The simplest and the best method is *removal by the snare*.

In the case of small and soft polypi, the polypus is removed by traction—formerly called **avulsion**—after the snare has been tightened round its pedicle; with a large, tough, fibrous polypus considerable force may be required to tear through its pedicle. This procedure in the case of polypi arising from the region of the tegmen tympani has been known to give rise to fatal meningitis. In such cases the pedicle of the polypus should be cleanly cut through by the snare—so-called **excision**.

As aural polypi are always associated with suppuration, it is especially necessary that the ear should be thoroughly cleansed before operation.

A local anæsthetic (see p. 142) is sufficient in the case of smaller polypi, but if the polypus be large and tough, it is wiser to give a general anæsthetic, such as gas and oxygen, or a 3% solution of cocaine may be injected into the growth, which, according to Frey of Vienna, renders

removal absolutely painless ; this, however, has not always been my experience.

The size of the polypus and the origin of its pedicle should be determined before operating, if necessary by using a probe (Fig. 111) ; also it must be diagnosed from a bulging congested tympanic membrane, or from the labyrinthine surface of the tympanum, which may be exposed to view owing to complete destruction of the membrane having already occurred.

A Wilde's snare is generally used. It is a fine angular snare fitted with soft copper wire. The loop of the snare should be bent downwards and forwards and should be of such a size as just to surround the growth. The snare is held between the thumb and the first and second finger of the



FIG. 111. AURAL PROBE.

right hand (Fig. 112). Under good illumination, and using the speculum and reflected light if necessary, the shaft of the snare is passed along the upper portion of the acoustic canal until the edge of the polypus is reached. The loop is made to encircle the polypus (Fig. 113), the snare being



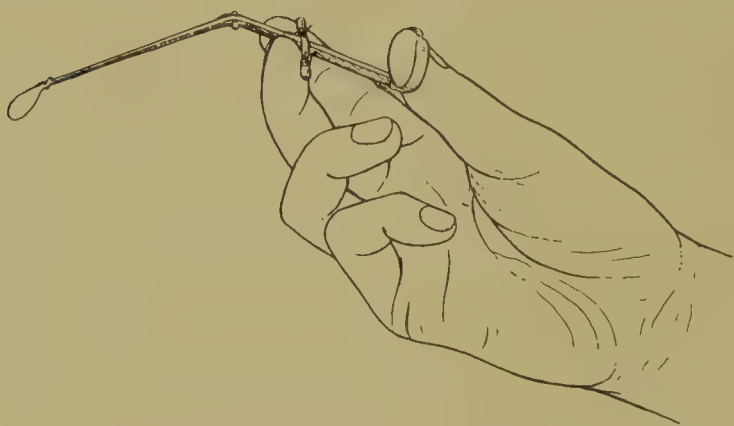

FIG. 112. WILDE'S AURAL SNARE. The snare is held in the usual position for extraction of a polypus.

gradually pushed inwards with a gentle sinuous movement until it reaches the point of attachment of the growth. The loop is then tightened until it firmly grasps the neck of the polypus (Fig. 114). The friable tissue is torn through by gentle traction and the polypus is with-

drawn in the snare. Care must be taken not to injure the tympanic membrane through which the polypus may be projecting ; it is for this reason that the loop is bent at an angle to the shaft of the snare so that it may lie parallel to the tympanic membrane whilst in the act of grasping the polypus. If the polypus be very small, its pedicle may be clearly defined before operation, and the snare passed round it directly (Fig. 115).

If the polypus be very large and tough, the snare is made to cut clean through its pedicle as near to its attachment as possible, instead of employing traction. The snare is then withdrawn, the polypus being

afterwards grasped and removed by means of forceps. In this latter case it may be necessary to use a stronger snare fitted with piano steel wire instead of the ordinary copper wire. On removal of the polypus there may be considerable hæmorrhage. After it has ceased, the ear is syringed out and dried. The acoustic canal is then inspected, and if it is found that the growth has not been removed completely, this can now be done by reapplication of the snare.

After final cleansing of the meatus, a strip of gauze is inserted, and the ear protected with a pad of cotton-wool and a bandage.

After-treatment. The dressing should be removed within twenty-four hours, and the ear cleansed by syringing. After mopping it dry, drops of rectified spirit should be instilled.

On removal of the first dressing, any polypoid tissue which remains may be cauterized under cocaine anæsthesia by the actual cautery, or by a bead of chromic or trichlor-acetic acid (see p. 180).

Further treatment consists in keeping the ear clean and dry. For the first few days it should be syringed daily, dried, and spirit drops instilled. As the secretion becomes less, the syringing should be diminished. If the perforation be large, instead of instilling drops, some finely powdered boric acid may be puffed in.

Other methods of removal. These are not recommended, but are merely mentioned for the sake of completeness.

By forceps. The rough-and-ready method of extracting a polypus forcibly from the ear by means of forceps, although formerly practised, has now been discarded as being unsurgical and dangerous.

Ligature. This operation consisted in passing a snare over the polypus and grasping it tightly as near to its base as possible. The snare was then twisted round its axis in order to tighten the loop further and so obliterate the blood-supply of the growth, the wire of the snare being afterwards cut through with pliers and the snare withdrawn. After a few days the polypus became gangrenous from want of blood-supply, and separated from its deep attachments.

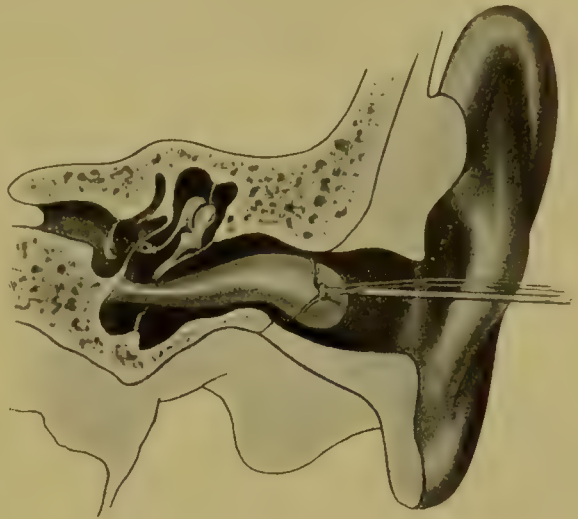

FIG. 113. WILDE'S SNARE BEING PASSED ROUND AN AURAL POLYPUS. (*Semi-diagrammatic.*)

Curetting. This method, which should only be made use of in the case of small multiple polypi within the tympanum, will be considered when discussing the treatment of granulations within the middle ear (see p. 229).

Dangers. Hæmorrhage is seldom profuse, but if so, it can always be arrested by packing the meatus with gauze soaked in cocaine and adrenalin solution.

The chief dangers are injury to the contents of the tympanum, such as dislocation or removal of the ossicles; or subsequent meningitis.

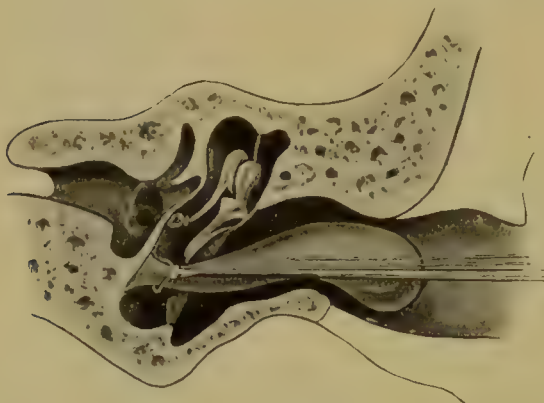

FIG. 114. WILDE'S SNARE GRIPPING THE NECK OF A POLYPUS. (*Semi-diagrammatic.*)

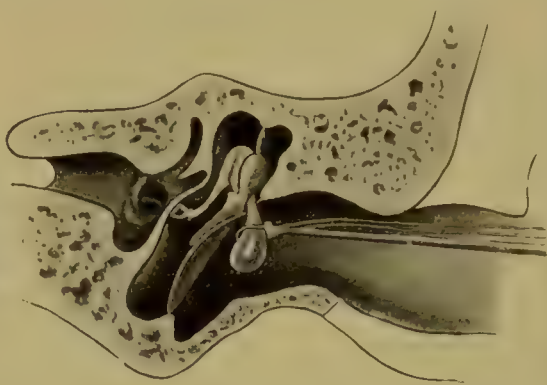

FIG. 115. POLYPUS ARISING FROM THE ATTIC REGION. The snare is in position for the extraction of the polypus. (*Semi-diagrammatic.*)

These mishaps are usually the result of forcible extraction, or of blindly curetting the ear after this has been done. Meningitis, however, has been known to occur, in spite of every precaution being taken, if, owing to caries of the tegmen tympani, the polypus has its origin from the dura mater of the middle fossa.

Prognosis. If the polypus be single and of recent origin, the result probably of acute inflammation of the middle ear, its removal may cause complete recovery and cessation of the middle-ear suppuration.

In the case of multiple polypi associated with chronic middle-ear suppuration and usually signifying underlying bone disease, recurrences may be frequent and further operations may become necessary.

It may here be emphasized that a polypus in itself is not a disease, but merely a symptom of disease.

After removal of a large polypus, the patient should always be kept under observation for a day or two in case of symptoms of acute inflammation of the mastoid process arising and necessitating further operation.

CHAPTER III

OPERATIONS UPON THE TYMPANIC MEMBRANE AND WITHIN THE TYMPANUM

SURGICAL ANATOMY OF THE TYMPANUM

The tympanic membrane. The chief points to notice when operating on the tympanic membrane are its inclination and its relation to the labyrinthine wall of the tympanum.

The normal membrane is inclined obliquely downwards and forwards so that it forms an obtuse angle of 140 degrees with the roof and an acute angle of 27 degrees with the floor of the external acoustic meatus. In infants the inclination is even greater.

Its relation to the tympanum varies in its different parts. It lies nearest to the labyrinthine wall in the region of the umbo, being only 2 millimetres distant from the promontory, and is farthest from it in the posterior quadrant.

Running backwards, just below the posterior fold, is the chorda tympani nerve, which may be cut through in the act of paracentesis and in division of the posterior fold.

The tympanum. For the purpose of description, the portion of the tympanum above the level of the tympanic membrane is known as the *attic* or *epitympanic cavity*; whilst the part below its level is called the *cellar* or *hypotympanic cavity* (Fig. 116).

The **attic** contains the head of the malleus and the body and short process of the incus, and communicates posteriorly with the tympanic antrum by a variable sized opening—the aditus. Its roof, the tegmen tympani, a plate of bone frequently of extreme thinness, separates the cavity of the middle ear from the middle fossa of the cranium. The facial canal extends backwards along the medial and upper border of the tympanum, passing superficial to the vestibule and above the fenestra ovalis to curve downwards posteriorly beneath the lateral semicircular canal, which at this point forms the medial and inferior boundary of the aditus.

The **ossicles** form a movable chain fixed at three points: namely, the attachment of the handle of the malleus to the tympanic membrane; the posterior ligament of the incus, a feeble structure, binding its short

process to the entrance of the tympanic antrum; and the strong annular ligament connecting the foot-plate of the stapes to the margins of the fenestra ovalis.

In addition, the anterior, lateral, and superior ligaments of the malleus also tend to keep it in position and limit its movements.

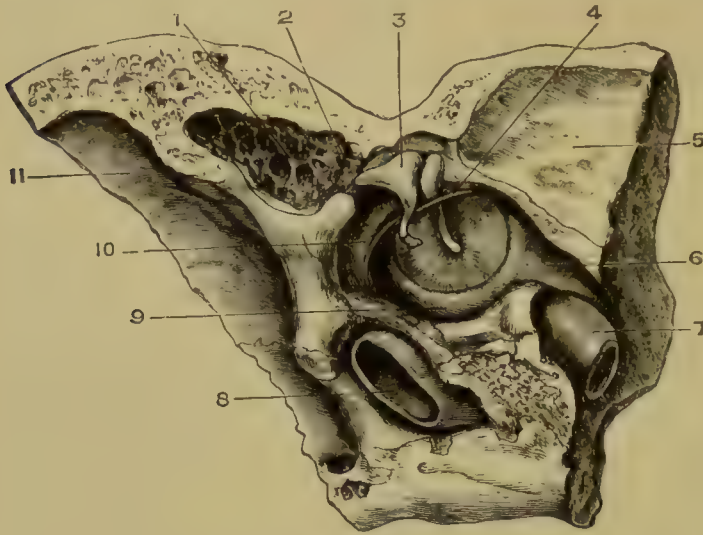

FIG. 116. ANATOMICAL PREPARATION OF THE MIDDLE EAR. $1\frac{1}{2}$ nat. size. 1, Tympanic antrum; 2, Aditus; 3, Attic, containing head of malleus and body of incus; 4, Chorda tympani nerve; 5, Middle fossa of intracranial cavity; 6, Auditory tube; 7, Carotid canal; 8, Jugular vein in jugular fossa; 9, 'Cellar' or jugular surface of tympanum; 10, Canal of facial nerve; 11, Sigmoid groove for transverse sinus. (From the Author's *Diseases of the Ear*.)

The tensor tympani muscle, extending from the processus cochleariformis, crosses the tympanum to be inserted into the medial margin of the neck of the malleus; and the stapedius muscle emerging from the apex of the eminentia pyramidalis is inserted into the head of the stapes.

These ligaments and muscles partially divide the cavity into smaller compartments, such as the outer attic and Prussak's space, so that in some cases inflammation may be limited to only a part of the tym-

panum; a fact to be remembered in considering the question of operative procedures.

OPERATIONS UPON THE TYMPANIC MEMBRANE

PARACENTESIS

Indications. The chief object of paracentesis (myringotomy or simple incision) is to permit of escape of fluid from the tympanum.

(i) *In acute inflammation of the middle ear*, if the acute symptoms continue in spite of palliative treatment, and the following conditions are present: (a) An increasing congestion and bulging of the tympanic membrane, especially if accompanied by earache and pyrexia. (b) The obvious presence of pus within the tympanum, shown by a circumscribed, angry red or yellow protuberance on the tympanic membrane. (c) Accompanying cerebral symptoms, such as drowsiness, vomiting, vertigo, and

convulsions. (d) Tenderness over the mastoid process. (e) Paroxysms of pain acute enough to prevent sleep.

Paracentesis should be done early in infants and in specific fevers. In the former case even a slight middle-ear inflammation may give rise to all the cardinal symptoms of meningitis, which frequently subside rapidly as the result of simple paracentesis; in the latter, there may be rapid destruction of the drum, which a timely incision may possibly prevent.

(ii) *In middle-ear catarrh with exudation.* Paracentesis is justifiable in order to remove the secretion, if the hearing does not improve after a month's treatment, owing to the existence of exudation within the tympanum.

(iii) *As a preliminary to intratympanic operations.*

Operation. The auricle and surrounding parts are surgically cleansed (see p. 141), the preliminary toilet, if possible, being carried out at least half an hour before the operation is performed.

Although apparently a trivial matter, it is of the utmost importance to render the acoustic canal as aseptic as possible in order to prevent secondary infection of the tympanum from without.

It is wiser to give a general anæsthetic, such as gas and oxygen, as the pain of the operation may be intense. If this is refused, local anæsthesia by Gray's solution (see p. 142) or by a subcutaneous injection of cocaine and adrenalin may be employed. In infants an anæsthetic is not necessary.

The patient may be sitting up or lying down. If a general anæsthetic has not been given, the patient's head must be held firmly by an assistant in order to prevent sudden movement. The surgeon works by reflected light in order to obtain a clear view of the tympanic membrane.

The point of election for the incision is through the posterior part of the membrane, excepting when it is obvious from the bulging and appearance of the membrane that the incision must be made in the anterior inferior quadrant.

The incision is made by means of a paracentesis knife, which is shaped like a tiny bistoury set at an angle to its handle (Fig. 117). The double-edged spear-shaped knife is now seldom used, as with it there is a tendency to puncture rather than to incise the membrane.

The tympanic membrane is pierced by the paracentesis knife at its inferior posterior margin. With a quick movement the drum is incised freely, the incision being carried in an upward direction midway between the malleus and the circumference of the membrane posteriorly, until it reaches the pars flaccida (Fig. 118). In making this incision the inclination of the membrane must not be forgotten. Owing to its lower

margin being more deeply placed than the upper, there is a tendency for those who have not had much practice in doing a paracentesis to begin their incision too high up, as they fail to realize the greater depth of the canal at this point. The soft tissues of the upper posterior wall of the external meatus close to the membrane, if much congested, may also be incised in the act of withdrawing the knife. In doing this, the chorda tympani nerve may perhaps also be cut, resulting in loss of taste on the affected side for a time; this is a matter of no importance. As a result of this free incision, drainage is given to the contents of the tympanum, attic, and tympanic antrum.

In order to prevent rapid closure of the perforation and to give better drainage, some authorities advise making a flap-shaped incision.

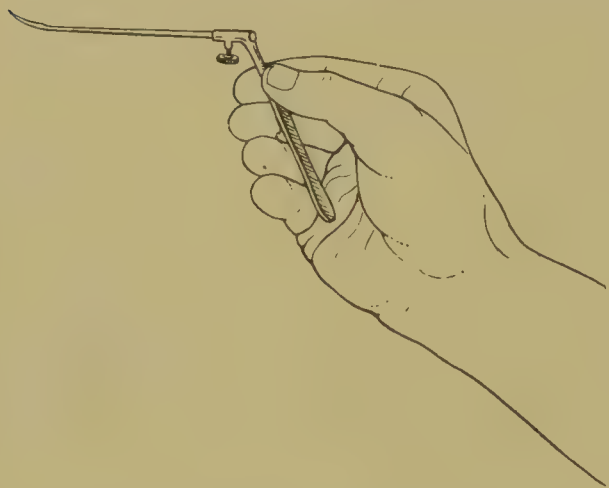

FIG. 117. PARACENTESIS KNIFE HELD IN POSITION IN THE HAND.

To do this, the membrane is incised upwards, nearly to its upper border; the knife is then carried backwards and downwards before it is withdrawn from the wound.

Occasionally the acute inflammation is limited to the attic, the pars flaccida appearing deeply congested and bulging outwards so as to cover the processus brevis, whilst the rest of the membrane may be only slightly injected. In such cases it is sufficient to incise the bulging

area, beginning the incision just above the region of the processus brevis and carrying it horizontally backwards to its posterior extremity (Fig. 119).

After-treatment. In acute middle-ear inflammation, after the first rush of blood and discharge has been mopped away, a small drain of sterilized gauze should be inserted into the auditory canal and the ear protected with a pad of sterilized gauze. The dressing and gauze drain should be changed as often as may be necessary, depending on the amount of discharge. The ear should not be syringed out unless the discharge becomes very profuse and thick.

In acute middle-ear catarrh with exudation, a Siegle's speculum (Fig. 124) should be inserted into the meatus after free incision of the membrane, and as much fluid as possible extracted by suction. In addition, gentle inflation by means of Politzer's method will help to expel the fluid from

the middle ear, which should then be mopped out of the external acoustic meatus. This should be repeated daily.

Difficulties and dangers. The usual fault is to mistake the congested posterior wall of the external meatus for the membrane.

If the patient is not under an anæsthetic, the incision may be made too timidly, the membrane being only scratched. The pain thus inflicted will cause the patient to jerk away the head and probably prevent the membrane from being incised freely. The incision, therefore, must be made in a bold and rapid manner. It is better to make the incision too free than too small.

Care must be taken not to plunge in the knife too deeply for fear

FIG. 118. TYMPANIC MEMBRANE SHOWING INCISION IN ACUTE SUPPURATION OF THE MIDDLE EAR. Usual line of incision; dotted line shows continuation of incision to make a flap opening for drainage.



FIG. 119. LINE OF INCISION IN ACUTE SUPPURATION OF THE ATTIC.

of wounding the mucous membrane of the labyrinthine wall of the tympanum. This may result in adhesions between it and the membrane.

Further, cases have been recorded in which a too violent incision has injured or dislodged the ossicles, or in which severe hæmorrhage has occurred, presumably from puncturing the bulb of the jugular vein, which was projecting abnormally through the floor of the tympanum.

The two chief causes of failure are insufficient drainage from too small an incision, which may necessitate a further operation, and secondary infection from without.

Results. In the majority of cases, provided free drainage is established, the discharge ceases and healing of the membrane takes place from within a day or two to four weeks, depending on the character of the case. If the symptoms continue it may become necessary to perform the mastoid operation (see p. 206).

ARTIFICIAL PERFORATION OF THE TYMPANIC MEMBRANE

The object of the operation is to equalize the pressure within the tympanic cavity and external meatus so as to enable vibrations of sound to be transmitted more readily by the membrane and chain of ossicles to the inner ear.

Indications. (i) In the case of an extremely calcified membrane which apparently cannot vibrate.

(ii) To relieve tinnitus or vertigo which appears to be due to an alteration of tension within the tympanum, the result of an impermeable stricture of the auditory tube.

(iii) As a means of diagnosis. If the hearing be improved or the subjective symptoms relieved as a result of the artificial opening, then, if the perforation closes (as it probably will do), the surgeon is in a position to suggest some more radical measure, such as ossicectomy (see p. 183).

Operation. Two methods are employed: (i) The knife; (ii) the galvano-cautery. The perforation should be made in the postero-inferior quadrant.

In favour of the galvano-cautery is the fact that the perforation does not tend to close so rapidly. On the other hand, considerable damage may be done unless it is applied with extreme care. For this reason it is wiser to operate under a general anæsthetic, such as gas and oxygen.

If the *paracentesis knife* be used, it is not sufficient to make a simple incision; a small triangular flap must be excised. The operation should be performed under good illumination. The paracentesis knife is inserted boldly through the membrane a little behind and above the umbo. The membrane is incised in an upward and slightly backward direction towards its margin; then downwards parallel to its posterior border; then horizontally forward, meeting the original point of the incision. The excised portion of the membrane is removed by seizing it with a fine pair of crocodile forceps, or by means of a fine snare, if it has not been completely detached.

The *galvano-cautery* is applied cold; when it is in contact with the drum, the circuit is closed so that the point of the cautery becomes red-hot. After the membrane has been burnt through it is withdrawn rapidly so as not to scorch the surrounding tissues. In using the cautery care must be taken to push it only just through the membrane for fear of injuring the inner wall of the tympanic cavity.

After-treatment. The after-treatment consists in protecting the ear by a strip of gauze, which is changed as often as may be necessary.

DIVISION OF THE ANTERIOR LIGAMENT

Indication. It is advised by Politzer in those cases of marked retraction of the drum in which inflation causes an immediate improvement in hearing, which, however, only lasts a short time. In several cases Politzer found the cause of this to be due to tension of the anterior ligament causing retraction of the malleus.

Operation. The anterior malleolar fold is divided with the paracentesis knife just in front of the processus brevis of the malleus. The knife is then introduced 2 millimetres inwards through the incision and made to cut in an upward direction as far as the pars flaccida (Fig. 120, c). This should divide the ligament.

If the operation be successful, improvement in hearing and also diminution of the subjective noises should take place.

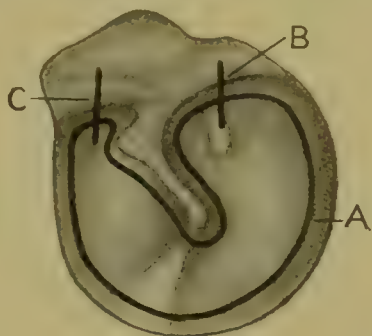

FIG. 120. LINES OF INCISIONS IN INTRATYMPANIC OPERATIONS. A, Removal of membrane in ossicectomy; B, Division of posterior malleolar fold; C, Division of anterior ligament.

DIVISION OF THE POSTERIOR FOLD

Indication. The same as for the anterior ligament. Owing to the increased tension of the upper posterior quadrant of the tympanic membrane, it is assumed that the movements of the malleus are diminished, and with this the hearing power. Seeing, however, that the prominence of the posterior malleolar fold is due to the projection outwards of the processus brevis as a result of the handle of the malleus having become indrawn with the membrane, it is difficult to understand how its division can possibly be a means of restoring the retracted membrane to its normal condition.

On the few occasions on which I have performed this operation, no improvement has followed. Others, however, maintain that it may do good in certain cases. This, perhaps, may be possible if it is combined with other intratympanic operations, such as division of the anterior ligament or of the tensor tympani muscle.

Operation. The paracentesis knife is inserted through the most prominent part of the fold and is made to cut through it from above downwards (Fig. 120, B). If this is successful, gaping of the cut edges takes place and the membrane assumes a less retracted position, and increased hearing with diminution of the subjective symptoms should occur on inflation of the middle ear.

INTRATYMPANIC OPERATIONS

General considerations with regard to intratympanic operations and their results. The chief difficulty, from a clinical point of view, is to determine beforehand the exact pathological changes which already exist within the tympanum. For this reason the indications given with regard to operation are somewhat empirical. For example, retraction of the tympanic membrane may be due to closure of the auditory tube; to adhesions between it and the promontory; to contraction of the tensor tympani, of the anterior ligament, or of the posterior fold. An operation to remove only *one* of these causes may, therefore, be insufficient; the difficulty is to know what to do. Even if further operations are performed, the result may be negative owing to adhesions having already taken place between the ossicles themselves, or from binding down of the incudo-stapedial joint or of the stapes to the labyrinthine wall of the tympanum. And apart from this, even if temporary benefit is obtained, the final result may be worse than that which existed before the operation owing to the natural tendency for adhesions to re-form.

The prognosis is better in the case of post-suppurative than in the non-suppurative conditions.

Improvement by operation may be hoped for if a temporary increase in the hearing power, with diminution of the subjective symptoms, is obtained as a result of inflation; especially in those cases in which the malleus is only locally adherent to the promontory.

Generally speaking, these operations are not recommended, owing to the impossibility of being able to give a good prognosis, and therefore they can only be considered as experimental.

These operations are contra-indicated—(1) If there be internal-ear deafness.

(2) If the stapes (as shown by tuning-fork tests and Gellé's test) be ankylosed within the fenestra vestibuli, especially in the case of otosclerosis.

(3) If the membrane be completely adherent to the labyrinthine wall at its upper posterior quadrant, especially if this is of long standing, as the stapes will almost certainly also be fixed by adhesions.

DIVISION OF INTRATYMPANIC ADHESIONS

The position and extent of the intratympanic adhesions vary exceedingly, and may be the result either of middle-ear catarrh or suppuration. The following conditions may be found:

(i) Adhesion of the handle of the malleus to the promontory, the rest of the tympanic membrane being movable.

(ii) Adhesions between other parts of the tympanic membrane and the labyrinthine wall of the tympanum, either by bridles or bands of fibrous tissue, or by the membrane itself being adherent over a large area.

(iii) Adhesion of the edge of a perforation to the labyrinthine wall.

(iv) Adhesions surrounding the articulation between the incus and stapes, and the stapes itself.

Indications. Operation is justifiable in the case of adhesion of the malleus to the promontory if the rest of the membrane is freely movable; if the membrane bulges outwards and there is temporary improvement

FIG. 121. CUTTING THROUGH INTRATYMPANIC ADHESIONS. The malleus is adherent to the promontory. A, Surface view; B, Vertical section. *a*, Handle of the malleus; *b*, Membrane adherent to the promontory; *c*, Line of incision to cut through the membrane.

in hearing on inflation; and if examination shows that the labyrinth is intact. This operation is all the more indicated if there is marked deafness on both sides: it should then be attempted on the worse side. If, however, the intratympanic adhesions are extensive, it is very doubtful whether an attempt to separate the free part of the membrane from the part adherent to the labyrinthine wall is worthy of consideration.

It must also be remembered that adhesions in the region of the stapes cannot be seen, unless a large perforation of the membrane already exists. Operation is then only justifiable as a last resource if there is extreme deafness accompanied by distressing subjective symptoms.

Operation. Unless the patient is very sensitive or nervous, local anæsthesia is sufficient. It is more convenient for the patient to be sitting up in a chair than to be in the recumbent position. The surgeon works by reflected light. Before the operation is begun, the ear must be surgically cleansed and carefully dried.

(i) *Adhesion of the handle of the malleus to the promontory.* With a paracentesis knife the membrane is incised round the handle of the malleus (Fig. 121). A small sickle-shaped knife, fixed at right angles to its shaft, is then inserted through the incision (in front of or behind the malleus as may be most convenient to the operator) and is made to cut through the adhesions between the malleus and the promontory (Fig. 122). In order to make sure that this has been accomplished, a small ring-knife, such as is used in the operation of ossiculectomy, is passed round the tip of the malleus, between it and the labyrinthine wall of the promontory, and slight traction is then exerted in order to pull the handle of the malleus outwards from the labyrinthine wall.

FIG. 122. FREE EDGE OF TYMPANIC MEMBRANE CUT THROUGH. A, Surface view; B, Vertical section. *a*, Malleus adherent; *b*, Membrane adherent; *c*, Free edge of membrane; *d*, Spatula freeing membrane.

Provided asepsis has been maintained, this small operation seldom gives rise to any inflammatory reaction. The after-treatment consists in inserting a strip of gauze into the acoustic canal; if it becomes moist with secretion, it should be changed.

Many methods have been devised to prevent recurrence of adhesions, but few are successful. Amongst these are daily inflation of the ear by means of Politzer's method or the catheter; the injection of oil into the middle ear; and the insertion of small pieces of celluloid between the malleus and labyrinthine wall of the promontory according to the method of Gomperz. Another method is to *resect the handle of the malleus* (Fig. 125). After being freed from the promontory as above described, the manubrium is cut through with a pair of fine scissors (Fig. 109) just below the processus brevis, and the lower fragment is removed by means of Sexton's forceps (Fig. 123).

(ii) *Adhesion between the membrane and the labyrinthine wall of the tympanic cavity.* Siegle's speculum should be used to determine the position and extent of the adhesions (Fig. 124).

There are two methods of operation :

(a) In the case of bands forming a bridle between the tympanic membrane and labyrinthine wall, an attempt may be made to cut through them. This is done by incising the membrane with a paracentesis knife in front of or behind the adherent portion, and then inserting through this incision the sickle-shaped knife.

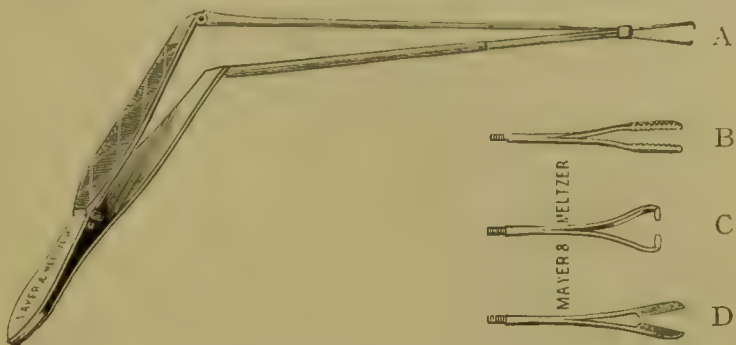

FIG. 123. SEXTON'S INSTRUMENT. A, For removal of a foreign body ; B and C, For removal of the malleus ; D, Scissors.

By rotating it upwards or downwards, as the case may be, the bands forming the adhesions are cut through. If this has been successfully performed, and if the retraction of the membrane was solely due to these bands, the tympanic membrane will be found to be freely movable on diminishing the pressure of air within the external meatus by means of Siegle's speculum.

(b) If the adhesions be extensive, the only method affording a chance of success is to separate the free portion of the tympanic membrane from the part adherent to the labyrinthine wall, leaving the latter *in situ*. To do this the membrane is incised with a paracentesis knife just beyond the margin of the adherent portion, the incision being carried right round the affected part. A tiny spatula, bent at right angles to its shaft, is then inserted through the incision and passed round beneath the movable portion of the membrane so as to free it completely (Fig. 122).

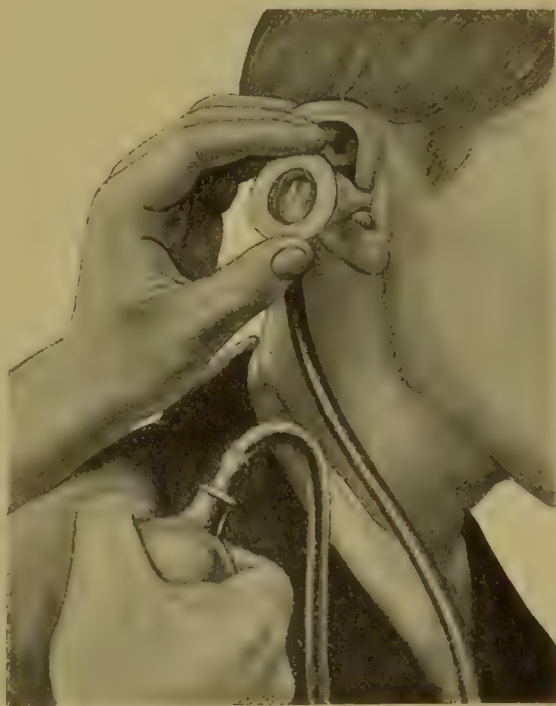

FIG. 124. METHOD OF USING SIEGLE'S SPECULUM.

(iii) *Adhesion of the edge of a perforation to the labyrinthine wall.* If the

middle-ear suppuration has only recently ceased, it may be sufficient to divide the adhesion with a small knife curved on the flat and afterwards force the tympanic membrane outwards by means of inflation through the auditory tube, and by rarefaction of the air within the external meatus. In the majority of cases, however, it is necessary to excise the adhesion, especially in the more chronic conditions. This is done by cutting through the movable part of the membrane just beyond the adherent portion (*vide supra*).

(iv) *Adhesions surrounding the articulation between the incus and stapes, and the stapes itself.* These adhesions can only be observed if a large perforation involves the upper posterior quadrant. Even then

FIG. 125. DIVISION OF INTRATYMPANIC ADHESION WITH EXCISION OF HANDLE OF MALLEUS. A, Surface view ; B, Vertical section. *a*, Remains of malleus (handle already excised) ; *c*, Free edge of membrane ; *d*, Scar tissue on promontory, at which point malleus and membrane were previously adherent.

it may be anatomically impossible to see the stapes. The operation should only be performed if definite bands of adhesions can be seen. Sometimes, although rarely, it happens that such adhesions are present. If the incudo-stapedial joint be fixed to the labyrinthine wall of the tympanum, the adhesions are separated from it by passing the knife between the joint and the labyrinthine wall. In order to cut through adhesions surrounding the base of the stapes, a small horizontal incision should be made along its upper margin, and also along the lower if this is in view. This operation is seldom of any value.

TENOTOMY OF THE TENSOR TYMPANI

Indication. The chief indication for this operation is marked retraction of the tympanic membrane, in a case of middle-ear deafness, in which there are no adhesions between the membrane and the labyrinthine wall of the tympanum, and in which it is assumed that the retraction is due to shortening of the tensor tympani muscle.

Operation. The first step of the operation is to incise the tympanic membrane with a paracentesis knife in a vertical direction just behind the margin of the malleus. At the same time the posterior fold can be cut through, if required, by continuing the incision upwards. Through the incision thus made, Schwartz's tenotomy knife (a very fine blunt-pointed instrument curved on the flat (Fig. 126)) is inserted, its point being directed upwards. The knife is pushed upwards until its shaft is on a level with the processus brevis. The handle is then rotated in a forward direction so that the sharp edge of the knife, which is kept close to the posterior border of the neck of the malleus, makes a circular movement forwards and downwards and thus cuts through the tendon of the muscle. If the knife has been too deeply inserted, the attempt to rotate the shaft forwards will be resisted by the projecting processus cochleariformis. To overcome this difficulty the shaft of the instrument is rotated backwards so as to raise the point of the tenotomy knife and thus free it; the instrument is then withdrawn slightly and the shaft



FIG. 126. SCHWARTZ'S TENOTOMY KNIFE.

again rotated forwards. The division of the tendon can be felt distinctly, and may be accompanied by a slight crackling noise; after this has been effected, the knife is rotated backwards and withdrawn through the incision in the tympanic membrane.

After-treatment. There is usually a slight effusion of blood within the tympanum, but no special treatment is required beyond keeping the ear aseptic. Absorption takes place rapidly.

The *result* of the operation is disappointing. There is seldom any improvement with regard to hearing; a few cases, however, have been reported in which the attacks of vertigo have diminished in intensity.

TENOTOMY OF THE STAPEDIUS

Indications. They are limited.

(i) As the result of middle-ear suppuration the malleus and incus may become exfoliated. The theory has been advanced that the unopposed action of the stapedius muscle prevents free movement of the stapes in these cases, and for this reason tenotomy of its tendon is advocated.

This operation, however, should only be performed provided that the edge of the membrane is not adherent to the labyrinthine wall of the tympanum, and there is no internal-ear deafness.

(ii) The operation is also performed as a preliminary measure to removal of the stapes (see p. 193).

Operation. The operation is simple, as the head of the stapes and the tendon of the stapedius muscle are usually within view in consequence of the destruction of the tympanic membrane. The ear is cleansed and dried, and the part rendered insensitive by the previous application of a pledget of cotton-wool soaked in cocaine solution. The tiny tendon is severed with a snick of the paracentesis knife, cutting through it from above downwards under good illumination.

Results. These vary; usually there is no improvement, but sometimes marked increase of hearing occurs. As the operation can do no harm and can be done without any inconvenience to the patient, it may be attempted subject to the restrictions given above.

REMOVAL OF GRANULATIONS FROM THE TYMPANUM

Indications. Granulations should always be removed if conservative treatment fails.

Operations. (a) *Cauterizing*; (b) *Curetting*. The former method is employed when the granulations are very small and localised; the latter when they are multiple and larger.

Cauterization. The tympanum is cleansed and rendered anæsthetic (see p. 141). The acoustic canal and tympanum are then carefully dried. This is of importance in order to prevent scalding of the surrounding tissues during the act of cauterization. The ordinary electric cautery is used; only a weak current is necessary as the point of the cautery, of necessity, is very small. Under good illumination, the cautery is inserted cold along the auditory canal until it just touches the granulation. The circuit is then closed, and on the point of the cautery becoming white-hot, it is pressed against the granulation and then rapidly withdrawn from the ear. The current should not be shut off until the cautery is withdrawn, otherwise it will adhere, on cooling, to the tissues with which it is in contact, and on withdrawal will cause bleeding.

Instead of the electric cautery, the granulation may be touched with a bead of chromic acid fused on to a probe, or with a saturated solution of trichloroacetic acid. The galvano-cautery has the greatest effect. Chromic acid has the disadvantage that unless it is very accurately applied it tends to affect a larger area than was possibly intended. Trichloroacetic acid, although more localised in effect, is not so potent.

After-treatment consists in blowing in a slight amount of boric acid powder and keeping the ear dry.

Curetting. This is performed by means of small ring-knives (Fig. 108) or sharp spoons. They vary in size, and are either straight

or bent in different directions to the shaft of the instrument. The instrument selected depends on the position and size of the granulation.

To minimize the hemorrhage, adrenalin may be added to the cocaine solution. The curette is made to encircle the granulation and cuts through its attachment with a firm movement, limited to the area of the granulation. Curetting should not be done in a haphazard fashion, but deliberately under good illumination. If bleeding occurs it must be arrested before further curetting takes place.

After-treatment. The ear is syringed out to remove any fragments of granulation tissue or blood-clot. It is then dried and a strip of sterilized gauze inserted. After twenty-four hours this is removed and drops of rectified spirit, if necessary containing ten grains of boric acid or a drachm of perchloride of mercury lotion to the ounce, may be instilled into the ear three or four times a day.

Dangers. With due care none should occur. The following mishaps, however, have occurred from too violent curetting: (1) Injury or displacement of the ossicles; (2) internal-ear suppuration from dislodging of the stapes or injury to the promontory; (3) facial paralysis; (4) meningitis from injury to the tegmen tympani; (5) acute inflammation of the mastoid process.

Results. Provided that the granulations are localised and due to inflammation of the mucous membrane, a good result may be anticipated. If, however, there be underlying bone disease of the tympanic walls, or if the mastoid process be already affected, recurrences are usual, and further operative treatment may become necessary.

OPERATIONS UPON THE OSSICLES

DIRECT MOBILIZATION OF THE OSSICLES

The object of the operation is to improve the hearing by breaking down the fibrous adhesions with the tympanum, which diminish the mobility of the ossicles.

Direct massage of the malleus. Indications. (i) As a therapeutic measure. If the malleus be adherent to the promontory and there is no improvement on inflation, but only as a result of pneumatic massage.

(ii) As a means of diagnosis. If temporary improvement takes place it may be assumed that the stapes is not absolutely fixed, and that the deafness is partly due to adhesions preventing movements of the ossicles, a condition which may point to the advisability of performing ossiculectomy in suitable cases.

Operation. The ear is rendered insensitive by means of cocaine or Gray's solution (see p. 142).

The manipulation is carried out with a Lucae's probe (Fig. 127). Within its handle is a spring to render its movements resilient; and at its tip is a cup-like depression to embrace the point of the processus brevis of the malleus. The tip of the probe may be covered by a fine layer of cotton-wool or india-rubber.

The probe is inserted, under good illumination, into the auditory meatus and is applied to the processus brevis of the malleus. The vibrations are given by the rapid movements of the hand from the wrist, the arm being kept fixed. This procedure, which may be painful, should not last longer than one minute. Frequently there is considerable reaction, shown by congestion about the processus brevis and Shrapnell's membrane. It is therefore wiser not to repeat the procedure at shorter intervals than one week.



FIG. 127. LUCAE'S PROBE.

Results. It is difficult to foretell what the result will be, as it is chiefly dependent on the extent of the adhesions already existing within the tympanum and on the mobility of the stapes within the fenestra vestibuli. If the latter is already fixed, then improvement is impossible. If, however, the adhesions are limited, a better result may be obtained by this method than by pneumo-massage and inflation. The surgeon must be guided by the extent and duration of the improvement as to how long to continue the treatment. Unfortunately, relapses are not uncommon, though temporary benefit may be obtained.

Massage of the stapes. This is only done as a last resource in the hope of obtaining some improvement in hearing.

Indications. (i) In cases in which mobilization of the malleus has caused no improvement, and it is hoped, from the history of the case, that this is due to fibrous adhesions fixing the stapes within the fenestra vestibuli. This condition must be carefully distinguished from otosclerosis or bony ankylosis of the stapes, in which latter conditions any such procedure is absolutely contra-indicated.

(ii) Direct mobilization may be undertaken as a preliminary step previous to removal of the stapes itself. If the stapes is movable and slight improvement occurs, then its removal may be justifiable under certain conditions. If, however, the stapes is fixed and no improvement occurs, then its removal will be attended with such difficulty as almost to negative this being attempted.

Operation. If a perforation of the upper posterior quadrant be present, a small pledget of cotton-wool soaked in a 20 % solution of cocaine is brought into contact with the labyrinthine wall of the tympanum. After a few minutes Lucæ's probe is placed in position against the head of the stapes and the vibratory movements are carried out. If no perforation of the drum exists, then it is first necessary to excise a flap in the upper posterior quadrant of the membrane.

Difficulties. The chief difficulty is anatomical. Projection forward of the upper posterior part of the tympanic ring or a deeply placed niche of the fenestra vestibuli may prevent a view of the stapes.

If the membrane has to be incised, the slight amount of bleeding may also prevent a good view being obtained.

There is no actual danger in the operation, but if the stapes is fixed or if much force is used, it is by no means difficult to fracture the crura of the stapes.

REMOVAL OF THE OSSICLES

Except under the most rare conditions only the malleus and incus are removed ; the stapes, if possible, being left undisturbed.

These operations will therefore be considered separately.

Removal of the malleus and incus.

This operation was first proposed by Schwartze in 1873, and later by Kessel, Ludewig, Sexton, and Zeroni.

Indications. The indications for operation may be considered with regard to (1) chronic middle-ear suppuration and (2) non-suppurative middle-ear disease, whether the result of a previous middle-ear suppuration or of a chronic middle-ear catarrh.

In chronic middle-ear suppuration, the chief object of the operation is to ensure drainage and if possible to remove the cause of the suppuration ; in non-suppurative conditions, to improve the hearing.

It may here be mentioned that the position of the perforation in the attic region is frequently of importance when considering the question of treatment. If situated in front of the malleus, the disease is probably limited to the outer attic region and malleus ; if just behind the malleus, then probably both the malleus and incus are affected ; but if the perforation extends farther back, involving the upper posterior quadrant



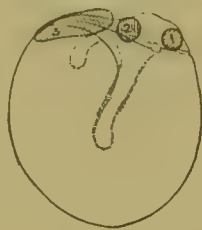

FIG. 128. TO SHOW SITES OF PERFORATION IN ATTIC SUPPURATION AND CARIES OF THE OSSICLES. 1. Perforation in front of malleus. 2. Perforation behind malleus. 3. Perforation involving posterior attic region and upper posterior part of membrane. (From the Author's *Diseases of the Ear*.)

of the drum, especially its bony margin, it suggests disease not only of the ossicles together with the walls of the aditus and tympanic antrum, but perhaps also of the mastoid process (Fig. 128).

(i) *In chronic middle-ear suppuration.* Before operation is considered, it is presumed that conservative measures, such as syringing, instillation of astringent and antiseptic drops, and washing out of the attic by means of Hartmann's canula with various solutions, have been given a thorough trial and failed.

(a) If the suppuration be limited to the attic region (although the main portion of the tympanic membrane is intact), provided there is marked deafness and symptoms of inefficient drainage indicated by recurrent attacks of headache, a feeling of heaviness or giddiness, or pain radiating up the head on the affected side.

(b) If there be caries of the malleus and incus, and the outer attic wall, with recurrence of granulations after repeated removal, especially if accompanied by cholesteatomatous formation, provided there is no evidence of disease of the mastoid process itself.

(c) Although the general symptoms and the condition found on examination justify the complete mastoid operation, yet if the patient refuses to have this operation performed, the simpler operation of ossiculectomy may be undertaken if desired. This will permit of free drainage and diminish the risk of future intracranial complications. It should, however, be clearly explained to the patient that no guarantee can be given with regard to effecting a permanent cure as a result of this operation.

(ii) *In non-suppurative conditions.*

(a) If there be marked middle-ear deafness, the result of adhesions, and the malleus is fixed to the promontory. Operation is justifiable if transient improvement of hearing is obtained after each inflation of the middle ear.

(b) If, as the result of artificial perforation, made under the conditions already laid down, temporary improvement takes place, but again relapses owing to closure of the perforation (see p. 172).

(c) If tinnitus and attacks of vertigo, due to marked retraction of the membrane, are temporarily relieved by inflation. In such cases operation should only be carried out as a last resource after all other measures have failed to cure, and only if the symptoms are very severe and distressing.

(d) If there be marked middle-ear deafness with extensive adhesions on both sides and the evidence points to the stapes being freely movable. The operation is justifiable, as an experiment, on the worse side.

Operation. The only operation to be considered is the intrameatal

one. Stacke originally suggested reflecting the auricle forward, and removing the ossicles, together with the lateral attic-wall. This method, however, has now been given up as being too radical, but will be mentioned later on in connexion with the mastoid operation (see p. 231).

Unless contra-indicated, a general anæsthetic should be given, as it is not always possible to foretell whether the operation will be difficult or easy. In addition it may be necessary to curette out granulations and also to remove the lateral wall of the attic. Unless the patient is very insensitive, this is almost impossible under local anæsthesia (see p. 142).

Before the anæsthetic is given, the ear should be filled with a 5 % solution of cocaine containing a 1 in 2,000 solution of adrenalin chloride in order to diminish the bleeding during the operation.

The field of operation is isolated from the surrounding parts by covering the head with a sterilized towel having an opening cut in it just sufficient to expose the auricle and meatus.

The following are the steps of the operation: (1) freeing the malleus from its attachments to the tympanic membrane, and from the labyrinthine wall of the tympanum, if adherent to it; (2) cutting through the tendon of the tensor tympani muscle; (3) removal of the malleus; (4) removal of the incus; (5) removal of the lateral wall of the attic; (6) curetting out of granulations, if present. The method of operation varies according to the condition found.

Removal of the malleus. In post-suppurative and non-suppurative conditions the chief cause of failure is the recurrence of adhesions, so for this reason it is wisest to remove the membrane as completely as possible.

With a paracentesis knife the membrane is incised below and behind the malleus. The incision is then carried upwards along its posterior border to the posterior malleolar fold, then round the complete margin of the tympanic membrane and along the anterior fold and border of the malleus, so as to meet the original point of the incision. The knife is then re-inserted just in front of the processus brevis and cuts through the anterior ligament in an upward direction; in a similar fashion the posterior malleolar fold is also cut through (Fig. 120).

The next step is tenotomy of the tensor tympani muscle (see p. 179).

The malleus thus freed can easily be removed by seizing its handle with a pair of Sexton's (Fig. 123) or crocodile forceps (Fig. 109). In removing the malleus it is necessary to remember that its head is situated within the attic and that it cannot be pulled out directly, but must first be drawn downwards until it is seen within the tympanum. If this precaution be not taken, the neck of the malleus may be broken,

leaving the head behind. If this takes place its extraction may be a matter of difficulty.

Instead of using Sexton's forceps, the malleus may be removed by means of Wilde's snare. This is the method advocated by Schwartz.

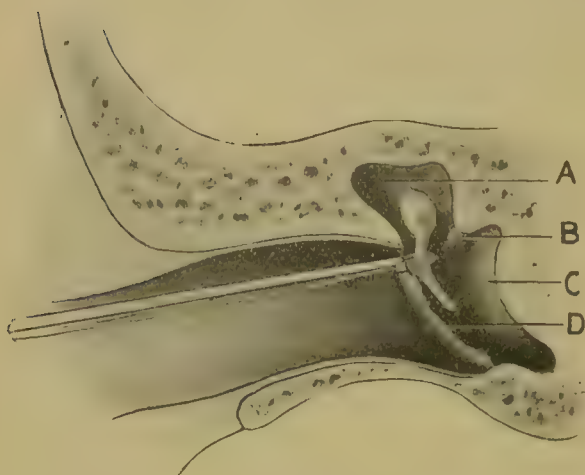

FIG. 129. REMOVAL OF THE MALLEUS BY WILDE'S SNARE. *First position.* After cutting through the tensor tympani muscle by Schwartz's method.

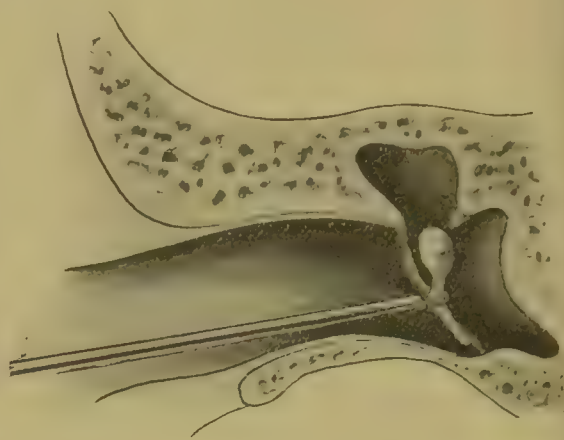

FIG. 130. REMOVAL OF THE MALLEUS BY WILDE'S SNARE. *Second position.* Malleus pulled down from attic—about to be withdrawn from acoustic canal.

After cutting through the tensor tympani muscle, the loop of the snare is threaded over the head of the malleus and guided upwards until it embraces its neck. The loop is then drawn tight so as to hold the malleus firmly in its grasp. The ossicle is extracted by first pulling it down-



FIG. 131. DELSTANCHE'S RING-KNIFE.

wards (Fig. 129), so as to dislodge it from the attic, and then laterally (Fig. 130).

Another method of extracting the malleus, and in my opinion the one to be preferred, is by Delstanche's ring-knife (Fig. 131). This instrument differs from the ordinary ring-knife in that the upper border of its anterior part is especially sharpened so as to form a fine cutting surface. After the malleus has been freed from the membrane by means of the paracentesis knife, Delstanche's ring-knife is made to encircle its handle.

It is then pushed gradually upwards, keeping as close to the posterior border of the malleus as possible, until it cuts through the attachment of the tensor tympani. In doing this the instrument will embrace the neck of the malleus (Fig. 132). This permits of sufficient leverage to extract the malleus by gentle traction in a downward and outward direction without danger of fracturing its shaft. If much resistance be felt, probably the tensor tympani muscle has not been cut through, and another attempt should be made to do this before trying further extraction. The advantage of this instrument is, that once the knife has encircled the malleus it should be possible not only to cut through the tensor tympani, but to extract the ossicle itself without the use of any other instrument. If Schwartz's tenotomy knife be used, two tenotomy knives are required, one for the right and one for the left ear. Delstanche's ring-knife is equally good for either ear.

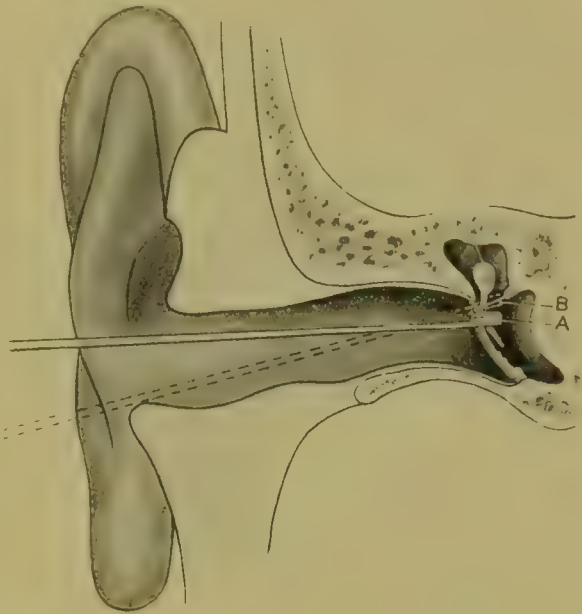

FIG. 132. REMOVAL OF MALLEUS BY DELSTANCHE'S RING-KNIFE. A, Curette inserted round handle of malleus; B, Curette pushed upwards, in act of cutting through tendon of tensor tympani muscle.

Extraction of the incus. Although it is frequently stated that extraction of the incus is more difficult than that of the malleus, in reality it is the easier part of the operation as, unlike the malleus, it has no firm attachments.

After removal of the malleus all hæmorrhage must be arrested and a view obtained of the labyrinthine wall of the tympanum. If it be possible to see the long process of the incus and its articulation with the head of the stapes, this articulation should be cut through with a small sickle-shaped knife. The knife is inserted just in front of the long process of the incus and, keeping close to it posteriorly, is made to cut downwards and backwards, thus separating its connexion with the stapes. Frequently the long process cannot be seen, or it may indeed have already disappeared as a result of caries. Theoretically this delicate manœuvre is performed in order to prevent injury or dislodgement of the stapes during the act of removal of the incus. From a practical point of view,

however, it does not appear to make any difference whether the incudo-stapedial articulation is cut through or not.



FIG. 133. LUDEWIG'S INCUS HOOK.

FIG. 134. ZERONI'S INCUS HOOK.

A variety of instruments have been described for the purpose of removal of the incus. Ludewig's incus hook (named after Ludewig, who was one of the first to draw attention to this operation) is still recommended by many as being the best. It consists of a solid curved hook,

having a length of 5 millimetres and a width of 2 millimetres, bent at right angles to its shaft (Fig. 133). A pair of these are necessary, one for each ear; also several sets of different sizes may be required owing to the variation in depth, height, and roof of the attic region. I, however, prefer Zeroni's (Fig. 134). This hook, instead of being solid, consists of a steel eye-let having a backward curve similar to that of Ludewig's.

The technique is the same whichever pattern is employed.

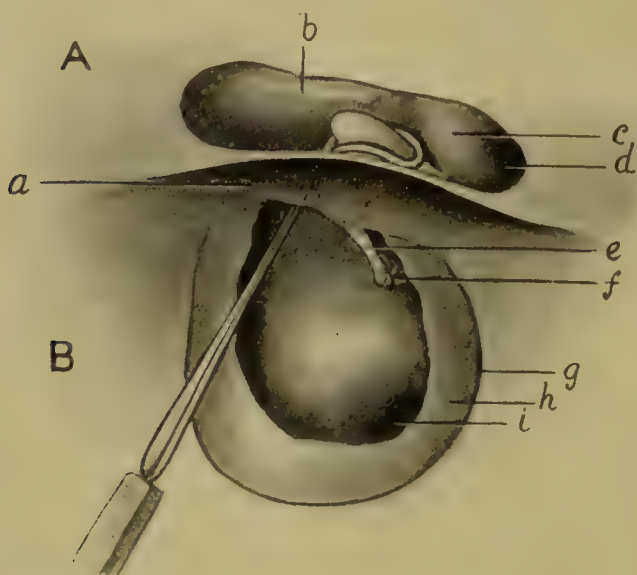

FIG. 135. REMOVAL OF INCUS BY ZERONI'S HOOK.

A, Diagrammatic section showing opening in tegmen tympani: *b*, processus cochleariformis; *c*, lateral semicircular canal; *d*, aditus and tympanic antrum. B, Diagrammatic section, through the acoustic canal, just beyond the tympanic membrane: *e*, long process of incus; *f*, incudo-stapedial joint; *g*, tympanic ring; *h*, remains of the tympanic membrane; *i*, fenestra cochleæ; above it is the promontory.

The instrument is inserted in such a fashion that the hook is directed upwards, having its concavity backwards. It is passed into the attic at the point previously occupied by the head of the malleus. The shaft of the instrument is then rotated backwards so that the hook passes over the body of the incus (Fig. 135). As the rotatory action is continued downwards and finally forwards, the incus is dislodged from its position and forced into the tympanum. It can now be seized by a pair of

Sexton's or crocodile forceps and removed. If it falls into the floor of the tympanum, it can usually be dislodged by syringing, or else by means of a small hook passed in circular fashion along the floor of the cavity.

Removal of the lateral wall of the attic. In the majority of cases of chronic middle-ear suppuration, it is advisable to remove the lateral wall of the attic in addition to performing the simple operation of ossiculotomy. If granulations be present they should first be removed, in order to give a clear view of the labyrinthine wall of the tympanum, which can usually be obtained, owing to the fact that a large perforation of the membrane is probably present. The malleus and incus are then removed.

To remove the lateral wall of the attic a small but strong pair of punch forceps is required (Fig. 136). The instrument is directed along the roof of the acoustic canal, its cutting edge held upwards and the blades kept slightly open, until the lateral blade is felt to pass over the lateral wall of the attic. The handle is then depressed so that the end of the forceps is forced upwards and embraces the lateral wall between its points (Fig. 137).

This is confirmed by attempting to withdraw the forceps, which

the lateral bony wall of the attic will now prevent. The position of the forceps being assured, its blades are brought together by pressure on the handle, and in this manner a small portion of the bone is punched out. In this way the lateral wall of the attic is gradually cut away in small fragments. Sometimes this is easy, owing to the acoustic canal being large and the outer wall of the attic being thin and easily cut through. In other cases, owing to the thickness of the bony walls or to the narrowness of the canal, it is extremely difficult. If the lateral wall of the attic has been completely removed, a fine probe, whose point is bent upwards, can be inserted into the attic and then withdrawn without encountering any obstruction, owing to the roof of the attic and lateral wall of the acoustic canal being now continuous. In some cases this part of the

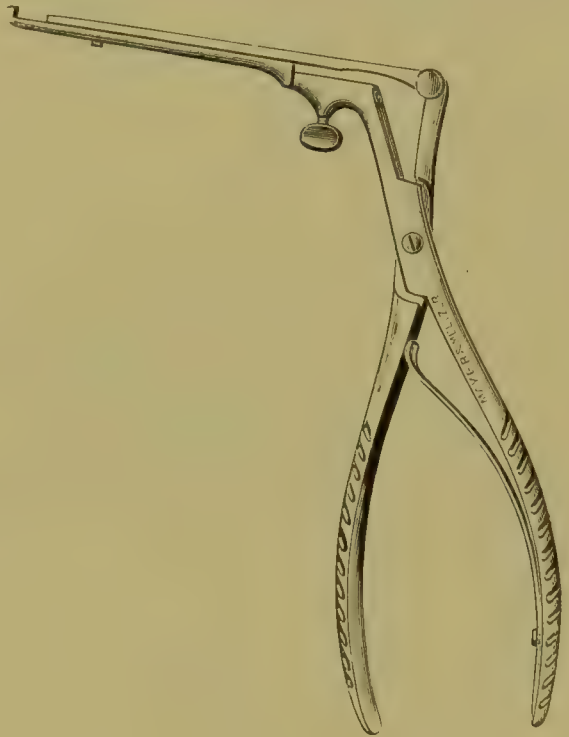

FIG. 136. PFAU'S ATTIC PUNCH FORCEPS.

operation may not be necessary, as the lateral wall of the attic may have already disappeared as the result of caries.

Into the larger opening thus made, small curettes are passed upwards and backwards and any granulations in the region of the aditus and entrance to the tympanic antrum are curetted away. Finally the cavity is thoroughly swabbed out with pledgets of cotton-wool soaked in a 1 in 2,000 alcoholic solution of biniodide of mercury. The cavity is then dried and a small drain of sterilized gauze inserted within the acoustic canal, the ear being afterwards covered with a pad of gauze kept in position by a bandage.

After-treatment. In cases of non-suppurative there is rarely any pain, and if asepsis has been maintained, there is seldom much discharge

beyond slight sanious oozing. Unless there is considerable discomfort the dressing need not be changed for two or three days. If possible the ear should not be syringed, but merely mopped out with pledgets of cotton-wool moistened with boric lotion and then dried, the gauze drain being afterwards inserted. This process may be repeated daily until healing is complete.

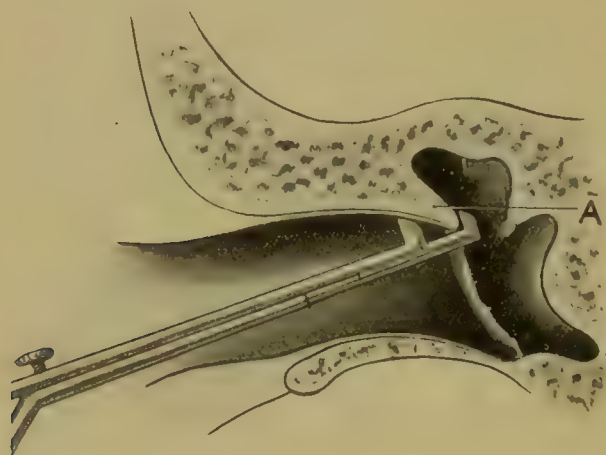

FIG. 137. REMOVAL OF LATERAL ATTIC WALL WITH FORCEPS. A, Lateral attic wall.

In middle-ear suppuration there may be considerable pain, owing to forcible bruising

of the tissues of the inner part of the acoustic canal during the act of removal of the lateral wall of the attic. Sometimes, indeed, there is much swelling of the lining membrane of the canal, with the occurrence of furuncles as the result of septic infection.

If there be no pain, the after-treatment is the same as above described, excepting that it may be necessary to syringe out the ear at each dressing owing to the discharge. If there be much pain, with swelling of the canal, the gauze drain should be removed and a 10 % solution of carbolic acid in glycerine frequently instilled into the meatus. Subsequently drops of rectified spirit may be substituted.

Difficulties. 1. If the acoustic canal be very small there may not be sufficient room to insert the instruments through the speculum. In such cases, if there be no middle-ear suppuration, it is wiser to leave the condition alone. If, however, suppuration exists, either the conservative

treatment must be continued or the complete mastoid operation recommended.

2. Hæmorrhage, especially on curetting away the granulations, may be sufficient to prevent a view of the deeper parts. It can, however, be quickly arrested by plugging the acoustic canal with gauze soaked in adrenalin and cocaine solution. Even if the surgeon has to wait a few moments, this must be done, as it is very necessary to obtain a clear view of the field of operation.

3. Extensive adhesions between the membrane and labyrinthine wall may render it difficult to separate the shaft of the malleus without fracturing its neck.

4. In old-standing cases in which there is a large perforation of the membrane, the malleus may be so retracted as not only to be difficult to see but difficult to seize. In this particular case, division of the tensor tympani with Schwartze's tenotome and then extraction of the malleus by means of Sexton's forceps is a better procedure than trying to encircle its shaft with Delstanche's ring-knife.

5. Removal of the incus by the ordinary instruments may be rendered impossible owing to the narrowness of the attic posteriorly from chronic thickening of its walls. In these cases a seeker, such as Schwartze uses in the mastoid operation (Fig. 149), may be employed with advantage. It is passed over the incus in the same manner as an incus hook.

Accidents. 1. *Fracture of the handle of the malleus.* This is the result of too forcible extraction. If a Delstanche's ring-knife has been used, this may be due to the tensor tympani not having been cut through; this should now be done. The head of the malleus is then removed either by means of a small hook or some form of curette bent at right angles to its shaft, depending on what is most suitable for the case in question.

2. *Failure to extract the incus.* In the course of a chronic middle-car suppuration, the incus may become exfoliated or gradually disappear as the result of caries. It does not therefore always follow that inability to extract the incus means that the surgeon has failed in his manipulations, although frequently this is the case, the instruments failing to extract the incus, or perhaps dislodging it into the tympanic antrum, a fact which is difficult to determine and may only be discovered if the subsequent performance of the complete mastoid operation becomes necessary.

3. *Facial paralysis.* This accident is usually due to the incus hook not being inserted high enough up, so that, instead of entering the attic, it presses on the labyrinthine and superior border of the tympanum, and on being rotated in a backward and downward direction, it follows the line of the facial canal (Fig. 138). If much force be employed the frail wall of the facial canal will be fractured or pressed in on the underlying

facial nerve. It is very rarely, however, that the nerve is completely crushed or torn through, and therefore recovery almost invariably takes place.

The facial nerve may also be injured whilst curetting away granulations in the upper posterior part of the tympanic cavity.

4. *Injury to or removal of the stapes.* This very rarely occurs during the act of removal of the incus, but is generally the result of too violent curetting. If only the crura be broken off, it does not matter; but

if the stapes itself be dislodged from the fenestra vestibuli, the subsequent symptoms may be attacks of vertigo, nausea, and vomiting. As a rule these symptoms subside. If, however, the internal ear becomes infected, complete deafness or even meningitis may occur as the result of labyrinthine inflammation or suppuration.

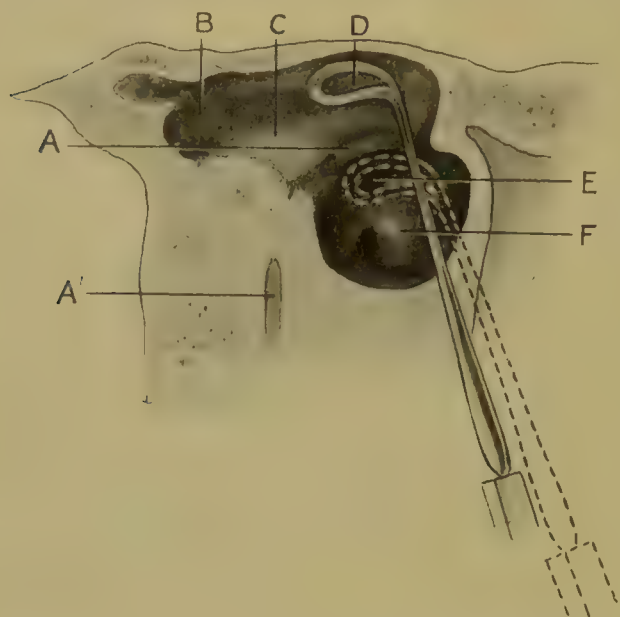

FIG. 138. DIAGRAMMATIC SECTION TO SHOW CORRECT AND WRONG POSITIONS OF INCUS HOOK. A, Facial nerve canal; A', Facial nerve, in section; B, Tympanic antrum; C, Lateral semicircular canal; D, Incus hook in its correct position in the attic, *above* facial canal; E, Incus hook in wrong position, about to press on facial canal; F, Promontory.

Results. (a) *With regard to arrest of the disease.* If the disease be limited to the ossicles themselves and to the anterior and outer part of the attic, a favourable prognosis may be given. Complete cessation of the discharge and scarring over of the affected part may

take place within a month, or after a much longer period.

If, however, the disease be more extensive and involves the walls of the attic posteriorly and the region of the aditus, as shown by the presence of a fistula or granulations, the prognosis is uncertain and continuance of the discharge and recurrence of the granulations may eventually necessitate the complete mastoid operation.

(b) *With regard to hearing.* In the case of chronic attic suppuration the hearing power may be increased to a distance of 12 feet off for conversation, provided the internal ear is not affected and the stapes is not fixed within the fenestra vestibuli; occasionally the result is much better. On the other hand, the hearing power may be made worse.

In post-suppurative conditions, the prognosis is not so favourable, as frequently the stapes is already bound down by adhesions ; this is even more probable in the case of chronic middle-ear catarrh. In both these conditions the operation should never be performed without first explaining to the patient that it is practically experimental. The chief cause of failure is the recurrence of adhesions, which even the most complete and careful operation cannot always prevent.

In a series of fifty cases on which I had operated, the results of which I published in 1910,¹ I found that in 52% a cure was obtained ; in 30% there was a slight muco-purulent discharge, due to infection through the auditory tube ; in 10% the condition was practically unchanged, but free drainage had been secured ; in only three cases was the mastoid operation eventually necessary.

With regard to the hearing : in 46% the hearing power remained or was restored to a degree sufficient for most practical purposes.

Since that date, I have had the opportunity of again seeing many of these cases. Those in which complete cessation of the discharge had been obtained, have remained cured. In a certain proportion of the rest there has been recurrence of granulations and evidence of bone disease after one or two years ; this has been almost entirely confined to those cases in which further conservative treatment has been completely neglected.

Removal of the stapes. With increasing experience, the general opinion is that this operation is not to be recommended except as an early stage in the operation of inferior vestibulotomy (see p. 260).

For the sake of completion, the possible indications of this operation and its technique are described, but I do not personally advocate it.

The objects of the operation are : (1) to improve the hearing in cases of deafness presumably due to fixation of the stapes within the fenestra ovalis, and (2) to relieve symptoms of tinnitus and vertigo due to the same cause.

Before this operation is advised careful examination must be made in order to determine whether the labyrinth is intact, especially if the operation is undertaken with the view of improving the hearing.

Indications. (i) If there be ankylosis of the stapes on both sides, accompanied by marked deafness and distressing subjective symptoms, operation is justifiable on the worse side.

(ii) In a one-sided affection, provided the subjective symptoms of noises and giddiness are so oppressive as to render the patient's life unbearable. The operation, of course, must not be attempted unless every other form of treatment has failed.

¹ *Lancet*, September 3, 1910.

Operation. The operation may be performed either through the meatus, or by reflecting forward the auricle by means of the post-aural incision, and then chiselling away the upper posterior part of the bony meatus in the manner suggested by Stacke (see p. 231).

The choice of the operation depends principally on the existing anatomical and pathological conditions.

If the meatus be very narrow the intrameatal method may fail to bring the stapes into view. If, on the other hand, the meatus be wide and there be a large perforation, the result of previous middle-ear suppuration, the incudo-stapedial joint or the head of the stapes itself may actually lie within the field of operation.

The intrameatal method. The patient should be fully anæsthetized and the operation performed under good illumination. A portion of the tympanic membrane in its upper posterior quadrant is excised in order to bring into view the incudo-stapedial joint. The incision is begun just behind the handle of the malleus and is carried upwards and backwards in a circular fashion through the tympanic membrane along the posterior fold, and then downwards for a little distance along its margin. The flap so made either falls downwards, or can be pressed downwards so as to expose to view the labyrinthine wall of the tympanum. With a small knife, curved on the flat, the incudo-stapedial joint is cut through. With a fine hook the long leg of the incus is dislocated forwards or backwards from the stapes. The head of the stapes will now be seen, with the tendon of the stapedius muscle running horizontally backwards. With a paracentesis knife, the tendon is cut through close to its attachment to the stapes.

A fine, blunt-pointed hook is now inserted between the crura of the stapes. If the stapes be not firmly ankylosed it can usually be removed by slight traction. If, however, it be firmly fixed, its crura will probably be broken. To determine whether the stapes is ankylosed or not, direct pressure of the probe on the head of the stapes may be necessary. If the head of the stapes cannot be seen, it is advisable, as suggested by Dench of America, to punch out part of the upper posterior margin of the attic wall with the attic forceps (see p. 189).

The post-aural method. The preliminary steps of the operation are the same as have been already described for removal of an exostosis (see p. 150).

After separating and reflecting forward the membranous from the bony portion, the upper posterior part of the tympanic ring is chiselled away until a view of the stapes can be obtained. The incus is then disarticulated from the stapes.

If the stapes be ankylosed by fibrous adhesions to the margins of the fenestra vestibuli, an attempt may be made to free it by cutting through

the adhesions with a fine bistoury. If this be impossible, a sharp hook may be fixed into the margin of the plate of the stapes in the hope of forcibly extracting it. Some authorities advise chiselling away of the margins of the fenestra vestibuli. If an opening can be made into the vestibule by this means, it is hoped that the resulting scar tissue will form a membrane more resilient than the ankylosed stapes, and, in this way, permit vibrations of sound to enter the labyrinth. This operation, however, necessitates the complete mastoid operation in order to freely expose the region of the fenestra vestibuli.

After-treatment. It is sufficient to protect the ear with a small gauze drain. Occasionally there may be considerable vomiting and vertigo as an immediate result of the operation; this usually passes off within two or three days. Meanwhile the patient should be kept in a recumbent position and, if necessary, given small subcutaneous injections of morphine.

Difficulties. The chief difficulty is to obtain a good view; even if this be obtained it is difficult to extract the stapes without fracture of its crura.

Dangers. The chief danger is infection of the labyrinth, and this is now acknowledged to be so great as to have practically caused the operation to be given up in non-suppurative cases. On the other hand, Jack of Boston¹ considers that removal of the stapes does not necessarily destroy the hearing, but sometimes improves it, and that the danger of infection to the labyrinth in non-suppurative cases is slight.

Results. The question of removal of the stapes from the point of view of hearing is purely experimental. If there be bony ankylosis, it will be found impossible to remove the bone, and an attempt to do so will result in fracture of its crura. If, on the other hand, it be not ankylosed but movable, probably massage or, in cases of perforation of the tympanic membrane, direct mobilization of the bone will give results as good as those following stapedectomy.

The most favourable results are to be expected in those cases in which the operation is performed to relieve symptoms the result of previous middle-ear suppuration. In otosclerosis no benefit is ever obtained, and therefore the operation is absolutely contra-indicated.

On the other hand, there is ample evidence that the hearing power, in spite of removal of the stapes, may be retained. As an example may be quoted a case in which the stapes was removed accidentally in curetting out the ear after the removal of the malleus and incus, and in which I afterwards performed the complete mastoid operation owing to the continuance of the middle-ear suppuration. In spite of this, whispering could be heard at a distance of 20 feet.²

¹ *Archives of Otolaryngology*, vol. xxxi, p. 407.

² *Journal of Laryngology, &c.*, vol. xxii, p. 33.

CHAPTER IV

OPERATIONS UPON THE AUDITORY (EUSTACHIAN) TUBE

UNDER this heading may be considered manipulations requiring special technical knowledge and skill: (1) direct examination of the pharyngeal orifice of the auditory tube; (2) catheterization; (3) passing of bougies; and (4) washing out the tympanum through the auditory tube.

DIRECT EXAMINATION OF THE PHARYNGEAL ORIFICE OF THE AUDITORY TUBE

To examine the pharyngeal orifice of the auditory tube, Hayes has devised an electric speculum on the same principle as the cystoscope. It may either be passed into the pharynx through the mouth or into the post-nasal space through the nose, depending on which is most convenient. Through it, a direct view, relatively speaking, of the post-nasal space and the pharyngeal orifice of the auditory tube can be obtained.

Yankauer has also devised a speculum for viewing the naso-pharynx directly. It is on the same principle as the rectal or vaginal speculum. The soft palate is rendered anæsthetic by cocaine solution; the speculum is then passed into the mouth and presses up the soft palate, a direct view of the nasal portion of the pharynx being thus obtained. Yankauer uses this speculum as a means to apply astringents to the post-nasal space or pharyngeal orifice of the auditory tube itself.

CATHETERIZATION OF THE AUDITORY TUBE

Indications. (i) *As a means of diagnosis* in order to determine (a) the amount and character of the obstruction within the auditory tube; (b) the condition of the mucous membrane and whether any exudation is present within the middle ear.

(ii) *For the purpose of treatment.* (a) In order to instil medicated drops or vapours into the auditory tube and tympanum; (b) as a preliminary measure to the passage of bougies into the auditory tube or to washing out the tympanum through the auditory tube.

(iii) *Catheterization is preferable to Politzer's method* if only one ear is affected. Politzer's method, on the other hand, is preferable to catheteriza-

tion (a) in small children ; (b) in the case of slight middle-ear catarrh if both ears are affected ; (c) if the passing of the catheter is very difficult and causes pain owing to nasal obstruction ; (d) in nervous individuals who object to the catheter ; (e) if the sudden inflation by means of Politzer's method is more effectual than by catheterization.

Points to notice before inflation. 1. Care must be taken that the lumen of the catheter is not obstructed, and that the compressed-air bag and auscultation tube are also in working order.

2. The nose must be cleansed of all secretion ; if filled with crusts or if in a septic condition, inflation must be avoided.

3. The patient should be sitting. Sometimes on inflation of the ear, especially for the first time, an attack of giddiness or faintness may occur.

4. The nose should always be examined to see that the passage is free. If it be obstructed catheterization may be impossible, or some

FIG. 139. EUSTACHIAN CATHETER.

special manipulation may be required in order to pass the catheter through the nose.

5. In order to prevent muscular contraction of the palatine muscles, which may grip the end of the catheter and so prevent its entrance into the orifice of the auditory tube, the patient should be told to breathe quietly and keep the eyes open.

A short silver or plated catheter is usually used. It is 5 inches in length and curved at its extremity. To indicate the position of the point of the catheter in the post-nasal space, a ring is attached to its outer and wider extremity corresponding with the concavity of the curvature of its beak (Fig. 139). The size of the catheter varies in diameter from Nos. 1 to 4 English size, that is, the same scale as used for urethral catheters. The source of compressed air used for the inflation is usually a Politzer bag having an india-rubber tube attached. At its end is a vulcanite pointed nozzle which accurately fits into the wider extremity of the catheter.

Technique. The patient is seated facing the surgeon, the head being supported by a prop or by an assistant. If the patient be at all sensitive, it is wiser to spray a small quantity of a 2 to a 5% solution of cocaine or eucaine into the nose, or, better still, to pass gently a probe tipped with a small pledget of cotton-wool soaked in the cocaine

solution along the inferior meatus. This will effectively anæsthetize the region of the pharyngeal orifice of the auditory tube, which is the most sensitive part.

The surgeon stands in front of the patient. The larger extremity of the catheter is held lightly between the thumb and first finger of the right hand, its beak being turned downwards, whilst the tip of the nose is tilted up by the thumb of the left hand (Fig. 140). In introducing the catheter into the nostril, the right hand is kept low down so that the stem of the catheter is almost in a vertical position. In this way the tip



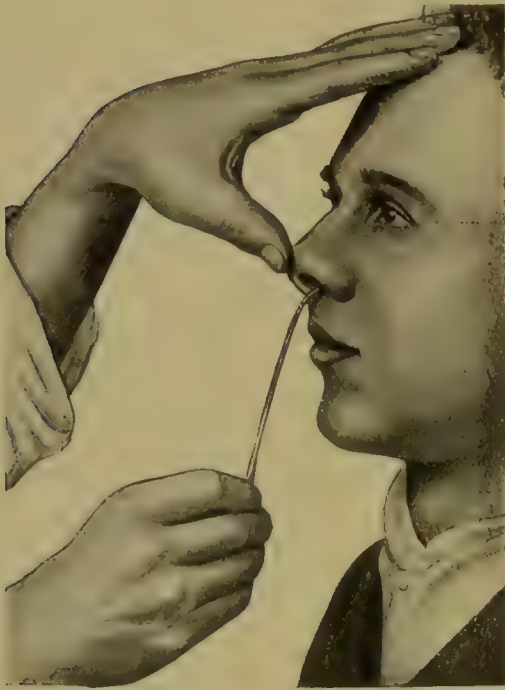

FIG. 140. PASSING THE EUSTACHIAN CATHETER. Introduction of the catheter within the nostril.



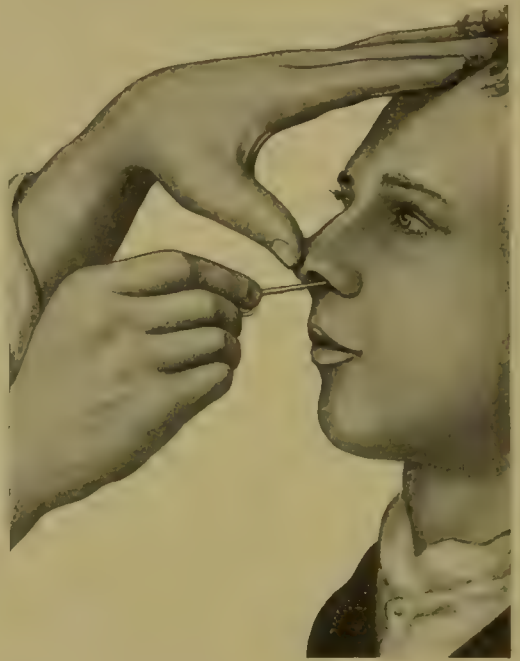

FIG. 141. PASSING THE EUSTACHIAN CATHETER. Passage of the catheter along the floor of the nose.

passes over the floor of the vestibule. As the catheter is gently pushed through the nose the right hand is raised so that the instrument assumes the horizontal position and passes backwards between the septum and the inferior concha, its beak being kept in close contact with the floor of the nose (Fig. 141). As the beak of the catheter enters the post-nasal space, it will be felt to glide over the soft palate.

With regard to the best method of introducing the beak of the catheter into the orifice of the auditory tube, opinions vary. Of the many methods advised only two will be given.

The first is more suitable to those who have not had much experience in using a catheter ; the second is the one naturally adopted by an expert.

The first method. The catheter is pushed backwards until it is felt to impinge against the posterior wall of the naso-pharynx. The beak, which at this stage is directed downwards, is next rotated a quarter of a circle inwards so that it points horizontally towards the opposite side; the position is shown by the ring at its outer extremity (Fig. 142). The catheter is now gently withdrawn until the beak is felt to catch against the posterior edge of the vomer. During these procedures the stem of the catheter should rest on the floor of the nasal cavity. The manipulations are carried out with the right hand whilst the outer



FIG. 142. PASSING THE EUSTACHIAN CATHETER. Beak of the catheter in the post-nasalspace. The catheter is turned to the opposite side so that its beak impinges against the posterior border of the septum.



FIG. 143. PASSING THE EUSTACHIAN CATHETER. Catheter in position; act of inflation.

extremity of the catheter is kept fixed in position by means of the thumb and finger of the left hand.

The catheter is next pushed a short distance backwards to free it from the soft palate and rotated downwards, and finally round in a lateral direction until the ring points to the lateral canthus of the eye on the side to be catheterized (Fig. 143).

The point of the instrument should now engage the auditory tube; if, however, inflation shows this not to be the case the probability is that the catheter has been pushed too far backwards and rests on its posterior lip. This can be remedied by drawing it a little further outwards.

The second method. The catheter, with its beak turned downwards, is passed gently and rapidly along the inferior meatus of the nasal cavity, and at the same time rotated slightly laterally against the inferior concha. Whilst the catheter is within the nose, this lateral rotation is prevented by the narrowness of the inferior meatus, but as soon as the beak of the catheter has passed behind the level of the inferior concha into the free post-nasal space, it will revolve laterally and upwards and in so doing will enter the auditory tube, which lies just behind and above the posterior end of the inferior concha.

Provided there be no abnormal obstruction within the nose, this method is an exceedingly simple one. With the practised hand the manipulation can be carried out so smoothly and quickly that the catheter will be in position before the patient has had time to realize the fact.

Difficulties. 1. *Irritability of the mucous membrane.* The passing of the catheter through the nose may set up a violent spasm of sneezing or coughing. When the beak has entered the post-nasal space, the irritation may cause such intense contraction of the palatine muscles that the point of the catheter may become fixed and its movement rendered impossible. If this takes place, the catheter should be withdrawn and the part anæsthetized by means of cocaine or eucaine solution, which is best applied locally on a pledget of wool at the end of a probe.

2. *Partial nasal obstruction.* On inspecting the nose the obstruction is usually found to be due to a deviated septum or spur, or to adhesions situated at its anterior part. Sometimes a passage can be effected by simply diminishing the curve of the catheter. At other times the obstruction can be overcome by introducing the catheter with its stem held upwards and outwards, so that on entering the nose the beak dips in beneath the anterior end of the inferior turbinate. As the catheter is pushed gently inwards its outer extremity is brought round with a circular movement so that it gradually assumes the horizontal position. No force must be used. As the catheter is pushed farther in, it may rotate to a varying degree according to the formation of the nasal cavity. Sometimes, indeed, the catheter may make a complete rotation during its passage through the nose. At other times, after the obstruction is passed, the catheter is best pushed through the nose with the beak pointing directly upwards. The great point is gentleness; the catheter should be allowed to take whatever position suits it best, but after the beak has entered the post-nasal space the stem should lie horizontally along the floor of the nose and its beak should point downwards.

3. *Complete nasal obstruction.* If the obstruction be one-sided, then the catheter must be introduced into the nasal space through the opposite side.

This is performed in the ordinary manner, except that the catheter must be longer and possess a larger curvature. On reaching the post-nasal space, its beak is turned round so as to point towards the lateral canthus of the eye on the affected side. It may be necessary to alter the curve more than once in order to get the point of the catheter to exactly engage into the orifice of the auditory tube.

If both sides be completely obstructed, the only method to adopt is catheterization from the mouth. The ordinary catheter is used. It is passed into the mouth, its beak being directed upwards, until it reaches the posterior wall of the pharynx. The catheter is then pushed directly upwards until its stem impinges against the soft palate. The beak is then turned outwards until it lies almost horizontally. In this position it should enter Rosenmüller's fossa. The catheter is now withdrawn a little and should be felt to pass over a slight obstruction—the posterior lip of the orifice of the auditory tube. By gently pressing the beak slightly outwards, it should engage within the entrance of the auditory canal.

4. *Obstruction within the post-nasal space.* A common error in introducing the catheter is to push it too far backwards, so that on rotation of the beak outwards it passes behind the auditory tube and lies in the pharyngeal recess. In this position the sounds referred to the examiner's ear through the auscultation tube during the act of inflation differ from the normal sounds in that they are soft and distant. In a case of doubt inflation should again be practised with the catheter in varying positions. If the catheter be in the correct position, the patient should be able to talk without discomfort, and there should be no tendency to retching or coughing. If, however, the beak lies in the pharyngeal recess, considerable irritation is caused, and on inflation the patient feels the air in the throat and not in the ear.

Catheterization may be rendered difficult by the presence of a large pad of adenoids or of a tumour; or inflation of air into the auditory tube may be quite impossible owing to the occlusion of its pharyngeal orifice, the result of scarring.

Mishaps. 1. *Rupture of the tympanic membrane.* With a normal membrane this is difficult to produce, in spite of even forcible inflation. Such an accident usually occurs at the site of some previous scar or atrophic patch in the membrane. If it occurs, there may be a temporary feeling of giddiness, noises, and pain in the ear. Inflation, of course, should be stopped at once and the ear protected for a day or two by plugging the meatus with a piece of cotton-wool.

2. *Severe epistaxis.* This is usually the result of trying to force the catheter through an obstructed nose, but it may also take place, though rarely, when manipulations have been carried out in a gentle fashion.

3. *Syncope*. This is fortunately of rare occurrence and usually only happens on the first occasion that the catheter is passed. For this reason the patient should always be in a sitting posture, and on the slightest appearance of pallor or faintness the catheter should be withdrawn. The attack invariably passes off, but for the moment it is very unpleasant.

4. *Surgical emphysema*. If the point of the catheter lacerates the mucous membrane, the air may be forced into the submucous tissue. This mishap, however, rarely occurs as the result of simple catheterization, but is more likely to follow forcible attempts to pass a bougie into the auditory tube.

PASSING OF THE EUSTACHIAN BOUGIE

Indications. This may be done for the following reasons:

(i) As a means of diagnosis, to demonstrate the existence and position of a stricture.

(ii) To dilate a stricture.

(iii) As a therapeutic measure, to treat the mucous membrane of the auditory tube by means of a medicated bougie.

FIG. 144. AUTHOR'S GRADUATED EUSTACHIAN BOUGIE.

Bougies are made of various materials, but for ordinary purposes the gum elastic is the best. They are about 7 inches in length with a slightly bulbous point.

In the adult the length of the auditory tube is approximately $1\frac{1}{2}$ inches, of which 1 inch forms the cartilaginous and $\frac{1}{2}$ inch the osseous portion. The narrowest part of its lumen is known as the isthmus, and is situated at the junction of its cartilaginous and bony portion. On passing the bougie through the catheter into the auditory tube, it is essential to know how far its point is projecting beyond the point of the catheter. For this purpose the bougie may be marked at its outer extremity. Five inches from the point of the bougie, that is, the same length as the catheter, is a black band a centimetre in length; a centimetre farther up is another black band; and again after an intervening space of a centimetre is a third black band (Fig. 144)

Technique. The catheter is introduced in the ordinary way, and its position within the entrance of the pharyngeal orifice of the auditory tube is verified by means of inflation. It is kept fixed with the left hand, and the bougie is pushed into the catheter until the beginning of the first mark on the former just reaches the outer extremity of the latter; the tip

of the bougie will now be flush with the point of the catheter. If there be no pain and no resistance, the bougie is pushed on very gently until the beginning of its second black band just enters the catheter. Its point will now project 2 centimetres within the auditory tube; that is, to about the region of the isthmus. If the bougie has been successfully introduced into the auditory tube, the patient generally states that the instrument is felt within the ear itself. No force should be used for fear of making a false passage, and with gentle manipulation it is very rare for actual pain to occur. On reaching the isthmus resistance may be met with, but by the exercise of slight pressure the bougie can usually be made to pass through it; if there be much resistance the bougie should be withdrawn and a finer one substituted. After passing through the isthmus, the bougie may be pushed in another centimetre, but no farther, in case it may actually enter and injure the contents of the tympanum.

After the tip of the bougie has passed through the isthmus the surgeon will hear its movements through the auscultation tube as a rub or crackling sound. It is left in position for five or ten minutes and then withdrawn. The ear should then be gently inflated, when the air entry into the tympanum will probably be found to be much more free.

As the passage of the bougie causes a certain amount of reaction, it should not be passed oftener than once a week. Although no force should ever be employed, the largest possible bougie should be passed at each successive sitting until complete dilatation has been obtained.

Difficulties. 1. If the catheter be not in position, the bougie may pass behind the tip of the pharyngeal orifice of the auditory tube and enter the pharyngeal recess. This can usually be felt by the patient as a pricking sensation in the throat, and may produce retching and coughing.

2. A stricture of the auditory tube may be so great as to prevent entrance of the bougie.

Dangers. (a) Surgical emphysema. If the mucous membrane be lacerated by the bougie, air may be forced into the subcutaneous tissues on inflation, after its withdrawal. In some cases the surgical emphysema is so considerable as to involve the side of the neck and face, and indeed has been known to necessitate the performance of laryngotomy.

The best treatment is to make the patient suck ice and to forbid all attempts at blowing the nose and coughing. Sometimes it is also necessary to scarify the pharynx and soft palate with a small bistoury. Recovery may be hastened by gentle massage of the neck and face. Inflation should not be attempted again for at least a week.

(b) The bougie may be pushed in too far and cause injury to the contents of the tympanum.

(c) The tip of the bougie may break off whilst in the auditory tube. With a gum-elastic bougie this is very rare, but it is more likely to occur if the brittle celluloid bougies are used. To prevent this unfortunate disaster the bougie should be carefully examined before passing it, to see that it is not cracked nor broken. If such an accident does happen it is wiser to do nothing, because as a rule the fragment is afterwards expelled spontaneously.

Results. If the obstruction be fairly recent and limited to the pharyngeal end of the auditory tube, excellent results may be obtained by using either the simple bougie or the catgut variety moistened with a 5% solution of silver nitrate.

Owing to the general thickening of the tube, there is a marked tendency for further stricture to take place in the more chronic cases, even if a temporary improvement is obtained, and for this reason the use of the bougie is seldom to be recommended.

WASHING OUT THE TYMPANUM THROUGH THE AUDITORY TUBE

Indications. (i) In chronic middle-ear suppuration in which the perforation is situated in the anterior inferior quadrant and the continuance of the otorrhœa is apparently due to the secretion not being able to drain from the tympanum. This method may be employed to effect drainage and in order to cleanse the tympanum thoroughly before the instillation of medicated drops. In these cases the floor of the tympanum is usually at a considerable depth beneath the lower limit of the membrane (Fig. 116).

(ii) In order to remove a small foreign body lying on the floor of the tympanum which cannot be expelled by syringing. The operation is only tentative and is seldom successful.

Contra-indications. (i) If there be acute middle-ear suppuration ; (ii) if the perforation be very small, as there will be a considerable risk of the fluid being driven into the tympanic antrum and further infecting it.

Technique. A catheter of wide calibre is passed in the ordinary manner. Inflation is practised to see if it is in the right position. The left hand fixes the outer extremity of the catheter at its entrance within the nose and keeps it in position. The patient inclines the head over to the affected side and holds a receiver beneath the ear. A small brass syringe whose nozzle accurately fits the outer extremity of the catheter is used. Slight force may be required during the act of syringing, but must not be sufficient to cause pain within the ear. A certain amount of fluid always escapes into the throat although the catheter is in its right

position, and this may set up an attack of retching and coughing. To avoid this the patient should incline his head slightly forward as well as to the affected side and breathe gently with the mouth open. If the manipulation be successful the fluid will trickle out of the external meatus.

A foreign body is rarely expelled by this method, as the force of fluid syringed into the auditory tube is seldom sufficient, and it is not wise to use too great pressure. In order to expel all the fluid from the tympanum, the ear is afterwards inflated by Politzer's method, and at the same time the fluid is mopped out of the ear by means of pledgets of cotton-wool.

Results. If the continuance of the middle-ear suppuration has been chiefly due to the retention of the purulent secretion in the lower part of the tympanum, this method of treatment is frequently most satisfactory. In other cases no benefit is obtained owing to the suppuration being due to other causes.

Dangers. The chief danger is the infection of the mastoid cells.

CHAPTER V

OPERATIONS UPON THE MASTOID PROCESS : WILDE'S INCISION AND SCHWARTZE'S OPERATION

WITH few exceptions the conditions requiring operative procedures on the mastoid process are the result of some suppurative lesion which has originated within the tympanum.

The object of such operations is to arrest or eradicate the disease which, by further extension through the bony walls of the temporal bone, might eventually cause death by giving rise to some suppurative intracranial complication.

For their successful performance a knowledge of the anatomical relationships of the mastoid process is essential. It is sufficient here to remind the reader of the main surgical points in this connexion (Fig. 145).

SURGICAL ANATOMY OF THE MASTOID AREA

The tympanic antrum. At birth the tympanic antrum is almost fully developed. In infancy it is situated superficially and at a much higher level in relation to the acoustic canal than in the adult. In the infant, also, the petro-squamous and the squamo-mastoid suture are still patent. As the mastoid cells develop, the antrum gradually becomes more deeply placed, so that in the adult it is from half to three-quarters of an inch from the surface.

Its roof, the tegmen tympani, is continuous with that of the attic. Anteriorly it is separated from the external auditory meatus by the posterior wall of the acoustic canal, whose medial margin forms the lateral wall of the aditus. On its medial wall lie the semicircular canals, whilst posteriorly the transverse sinus is separated from it by an intervening layer of mastoid cells or compact bone. Between the semicircular canals and the transverse sinus is a small area composed of a thin layer of bone, separating the antrum from the posterior fossa of the cranial cavity.

The mastoid process. In the infant this is undeveloped and is merely represented by a small bony protuberance. By the fourth year it has practically reached the adult type.

Anatomically the mastoid process can be subdivided into three chief types : (1) the pneumatic, in which the cells are few and large ; (2) the diploic, containing numerous small cells ; and (3) the compact, in which the bone is extremely dense. Mixed types are frequently found, the cortex, as a rule, being more dense than the deeper portion. Occasionally it is uniformly sclerosed, almost of the consistence of ivory, but in these cases the condition is usually pathological, the result of chronic inflammation of the mastoid process.

The mastoid cells converge towards the tympanic antrum and may be divided into two groups : (1) those extending vertically downwards to the tip of the mastoid process ; and (2) those lying between the tympanic antrum and the sigmoid process of the transverse sinus. In addition to these two groups, it must not be forgotten that cells may extend in other directions ; for instance, (a) anteriorly, along the root of the zygoma ; (b) posteriorly, communicating with the cells of the occipital bone ; (c) inferiorly, between the floor of the tympanum and the jugular fossa ; (d) internally, spreading inwards towards the apex of the petrous bone and surrounding the labyrinth ; or (e) enveloping the orifice of the auditory tube.

The *facial nerve*, after dipping beneath the lateral semicircular canal, passes vertically downwards through the mastoid process to emerge at the stylo-mastoid foramen. Entering this foramen and running along the canal are the stylo-mastoid branches of the posterior auricular artery. These vessels, if cut through by the chisel, may bleed in a marked manner,

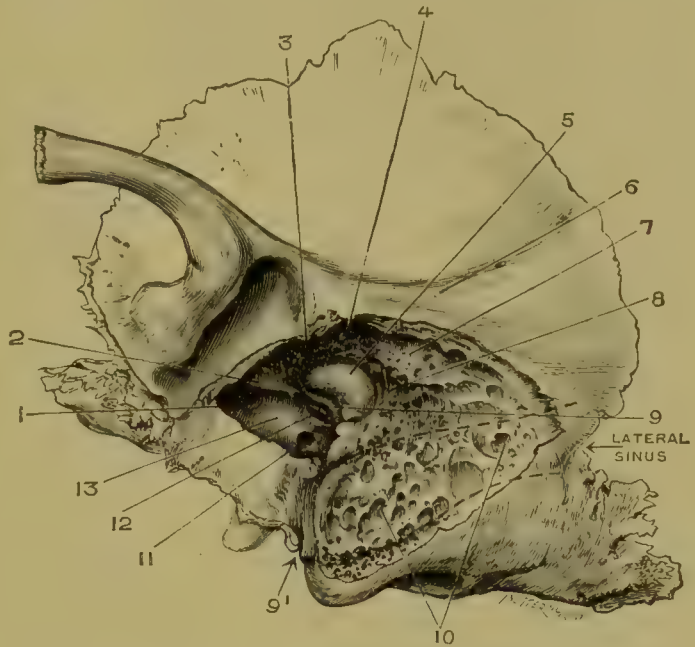

FIG. 145. LEFT TEMPORAL BONE, SHOWING ANATOMY OF THE MIDDLE EAR AND MASTOID PROCESS. 1, Anterior wall of external meatus, partly removed ; 2, Canal for tensor tympani muscle, ending in processus cochleariformis ; 3, Attic ; 4, Aditus ; 5, Lateral semicircular canal ; 6, Posterior root of zygoma ; 7, Tegmen tympani ; 8, Tympanic antrum ; 9, Facial canal for facial nerve ; 9¹, Stylo-mastoid foramen ; 10, Mastoid cells ; 11, Foramen cochleæ ; 12, Foramen vestibuli ; 13, Promontory. Dotted line shows outline of sigmoid groove for transverse sinus.

thus drawing the attention of the operator to the fact that he is in close proximity to the facial canal and nerve.

Surface anatomy. Although it is impossible to foretell with certainty before operation what the anatomical structure of the mastoid process may be, yet some information may be gathered from the formation of the skull.

In the dolichocephalic type, the mastoid process is broad and frequently contains large cells, especially at its tip and round the transverse sinus, which is usually deeply placed. In the brachycephalic type, on the other hand, there is a greater tendency for the mastoid process to be narrow and to consist of dense bone, for the middle fossa to extend low down and to overlap the lateral wall of the tympanic antrum, and for the transverse sinus to project forward and superficially, even to within 2 or 3 millimetres of the posterior border of the external acoustic meatus.

The posterior root of the zygoma may be considered, approximately, the line of demarcation between the roof of the tympanic antrum and mastoid process, and the floor of the middle fossa of the skull. This, however, is only a rough guide, as in some cases, especially of the brachycephalic type, the middle fossa may dip below this point. If this ridge is not well marked, then Reid's base-line must be taken as the guide.

Just behind the acoustic meatus, at its upper posterior margin, is the spine of Henle, which forms the anterior boundary of the suprameatal triangle. Macewen, who first described this triangle, gave it as a guide for the exposure of the tympanic antrum. Experience, however, has shown that no reliance can be placed on this as a landmark, as it is by no means uncommon to expose the dura mater of the middle fossa if the bone is chiselled through at this point. A point 10 millimetres (two-fifths of an inch) behind the spine of Henle corresponds to the anterior border of the sigmoid sinus. Behind the suprameatal triangle and beneath the zygomatic ridge is the body of the mastoid process which has a smooth surface and is perforated by small foramina through which pass tiny vessels.

The tympanic antrum, in the adult, is situated at a slightly higher level than the tympanic membrane, its floor roughly corresponding with a line drawn horizontally backwards through the middle of the posterior wall of the bony meatus.

HISTORY OF THE MASTOID OPERATION

Although opening of the mastoid process, as an operative measure, dates back to the eighteenth century, yet Schwartze, in 1873, was the first to establish the operation as a practical procedure.

Schwartz's operation consisted in the simple opening of the antrum and mastoid cells, leaving the middle ear untouched. This procedure was carried out no matter whether the disease was recent or long standing. It soon became recognized, however, that this operation did not effect a cure in all cases, more especially in those in which the disease involved the walls of the tympanum.

Küster, in 1889, suggested removal of the posterior wall of the external acoustic meatus, and about the same time von Bergmann advocated removal of the lateral attic-wall. The Küster-Bergmann operation, first practised by Zaufal, may therefore be considered to be the origin of the complete mastoid operation.

Stacke's name is frequently, though wrongly, mentioned in association with the complete operation, which is sometimes termed the Schwartz-Stacke operation. Stacke's operation was devised with a view to removal of the ossicles and lateral wall of the attic in those cases in which the bone disease was limited to these regions. This operation, however, is occasionally of service in the performance of the complete mastoid operation (see p. 231).

Thus the year 1889 may be considered as the starting-point of the complete mastoid operation. Since that date many modifications have been introduced, the majority of which are not worthy of reference.

After the technique of the operation had been developed and practised for some time, more careful attention was directed to the after-treatment. In the earlier days of the radical operation it was the rule to leave the wound open and to plug it with gauze, or to insert a drainage tube which was carried through the membranous portion of the external meatus.

The next step was the making of post-meatal skin flaps, with closure of the posterior incision and packing of the wound through the auditory canal; and the names most prominently associated with this are Panse, Körner, and Stacke.

Still more recently, in order to shorten the after-treatment, the wound cavity has been skin-grafted by the method first suggested by Siebenmann and afterwards amplified by Charles Ballance.

The operations which will be considered are:

1. Wilde's incision.
2. Opening of the mastoid process and tympanic antrum.
3. The complete or radical mastoid operation.

Although definite indications for the above operations will be given, it must be remembered that in many cases the extent of the operation will depend very largely on the pathological condition found during the course of the operation itself, as frequently the clinical symptoms are

not sufficient to determine beforehand which operation should be performed.

In comparing the simple opening of the mastoid cells and tympanic antrum with that of the complete or radical operation, the fundamental difference is that in the former the tympanum and its contents are not interfered with, whereas in the complete operation the middle ear, tympanic antrum, and mastoid cells are converted into one large cavity. In consequence, complete recovery of hearing may take place in the former case ; in the latter, however, this is not possible.

Although these operations, especially in the more acute conditions, are performed from the point of view of saving the life of the patient, due regard must also be given to the preservation or restoration of the hearing power, if this indeed is possible. If the hearing power be very poor, that is, if conversation cannot be heard more than 12 feet off, and especially if the deafness be partially due to changes having already taken place within the labyrinth, then the complete operation is to be preferred if it be doubtful whether Schwartze's operation will be sufficient to eradicate the disease. If, on the other hand, the hearing power of the affected ear be fairly good, and with this, there is deafness of the opposite side, then, unless it is absolutely essential that the complete operation should be performed, an attempt should be made to effect a cure by the simpler operation, provided it is first explained to the patient that it may perhaps be necessary to perform the complete operation afterwards.

WILDE'S INCISION

In cases of acute inflammation of the mastoid process or of a subperiosteal abscess lying over it, Wilde made a post-aural incision, incising the tissues down to the bone. The indications for doing this are now considered to be very few, but it must be remembered that in Wilde's day the mastoid operation had not been developed.

Indications. (i) In infants it is sometimes justifiable, as the pus may have escaped to the surface of the mastoid process either through the squamo-mastoid suture or along the posterior wall of the auditory canal, between the periosteum and bone, without there being any actual disease of the bone.

(ii) As a temporary measure, to permit of drainage of a subperiosteal abscess, if the operation on the mastoid process cannot be performed for twenty-four hours or more.

(iii) In acute middle-ear suppuration a free incision down to the bone may relieve the pain if there are symptoms of periostitis of the mastoid process ; it is, however, rarely necessary.

Contra-indications. In older children and adults (with the above exceptions) this operation is not sufficient, as the periostitis or subperiosteal abscess over the mastoid process is secondary to underlying bone disease, which can only be eradicated by an operation on the mastoid process itself. Although healing may apparently take place, fistulæ or other evidences of mastoid disease almost invariably occur afterwards.

Operation. In an infant a general anæsthetic is not necessary, but in an adult gas anæsthesia is advisable. The mastoid region is surgically cleansed ; the auricle is pulled forward and a free incision is carried down to the bone, in a curved direction downwards over the mastoid process. Originally Wilde made a vertical incision ; but it is better, if possible, that the incision should be the same as would be made in performing the mastoid operation, which indeed will probably have to be carried out afterwards. After the hæmorrhage has ceased and the purulent contents of the abscess, if present, have drained away, fomentations should be applied and changed frequently during the first twenty-four hours. After this a simple dry dressing is sufficient.

Results. Except in the case of tiny infants, this procedure is seldom successful in curing the condition, and must be considered as only a temporary measure.

SCHWARTZE'S OPERATION

(Opening of the mastoid process and tympanic antrum)

Indications. (a) *In acute middle-ear suppuration.* (i) As a general rule, if, in spite of free drainage, earache, pyrexia, and tenderness over the *body* of the mastoid do not abate within three days. This is all the more urgent if the condition is the result of scarlet fever or influenza, as in these cases the disease may spread with extreme rapidity.

(ii) If there be an obvious abscess over the mastoid process ; except in infants, in whom Wilde's incision may be attempted as a tentative measure, although it is not recommended.

(iii) If there be symptoms of meningeal irritation.

(iv) If a profuse otorrhœa has continued for over four weeks and is accompanied by sagging downwards of the upper posterior wall of the external meatus ; a definite sign that the antrum is involved.

(v) If a profuse otorrhœa has continued for over eight weeks, with no sign of abatement, even although the temperature may be normal and although there may be no symptoms of inflammation of the mastoid process. The continuance of the otorrhœa is presumably due to accumulation of pus in a large antral cavity. The object of the operation is to permit of free drainage and to prevent involvement of the mastoid process itself. The question of operation, however, must be considered very

carefully. There is no doubt that in many cases conservative measures may effect a cure even although the suppuration has already existed for many months.

(b) *In chronic middle-ear suppuration.* Although the complete mastoid operation is usually indicated, yet the simple opening of the tympanic antrum may be advised in certain cases, provided there are no symptoms of inflammation of the mastoid process nor signs of disease of the bony walls of the tympanum :

(i) If the perforation, however large, be surrounded by a rim of tympanic membrane (showing that there is no disease of its bony margins), and if the malleus be not adherent to the labyrinthine wall of the tympanum.

(ii) If the hearing be good, that is, if speech is heard farther off than 12 feet, especially if the other ear (from whatever cause) be quite deaf.

Politzer, among others, still maintains that there is frequently no communication between the affected mastoid cells and the tympanic antrum if the mastoid abscess is the result of acute middle-ear suppuration. For this reason he considers that the antral cavity should only be opened if there be definite evidence of bone disease between the abscess cavity and the antrum, or if symptoms of an extra-dural abscess or some intracranial complication be present. It is, however, difficult to believe that some communication, however microscopic, does not always exist between the tympanic antrum and the mastoid cells, seeing that the latter originally developed as outgrowths from the antrum itself, and must have become infected by direct extension from it. At the same time there is no doubt that complete recovery takes place in a certain number of cases in which the antrum has not been opened.

In my opinion, it is always wiser, in such cases, to open the antrum. Politzer considers that if this be done, healing does not take place so rapidly as in those cases in which the antrum has not been opened. On the other hand, if the antrum be not opened, the main object of the operation, that is, free drainage of the contents of the aural cavity, is not attained.

Operation. *Preparation of the patient.* The head should be shaved for a space of two inches around the mastoid region ; in women the hair in front of the ear, instead of being shaved off, should be combed forward and plastered down with carbolic soap. By doing this the hair can be arranged so as to cover the bald area during convalescence, a matter of great satisfaction to the patient.

The area of the operation and surrounding parts should then be painted with a 2 % alcoholic solution of iodine. The head is then covered with a sterilized towel drawn tightly over the ear and scalp,

a portion of the towel being afterwards cut away so as to expose only the field of operation. The patient should be in the recumbent position, the head resting on some hard substance, such as a partially-filled sand-bag, and turned over to the opposite side, so that the affected ear is uppermost.

In addition to the ordinary instruments, those specially required for this operation are a well-balanced mallet and several gouges and chisels of varying size, one or two sharp spoons, a seeker, and a malleable blunt-pointed silver probe. They should be sterilized in the ordinary manner.

The incision. The surgeon stands at the side to be operated upon, facing the patient's head. The auricle is pulled forward. An incision is made through the skin, beginning just above the pinna, and is carried downwards in a curved direction towards the tip of the mastoid process, lying about half an inch behind the insertion of the auricle (Fig. 146). Before making the incision, the tip of the mastoid process should be determined. Care must be taken not to let the knife slip at the end of the incision and so incise

the neck tissues. The line of incision should correspond to what will afterwards be the middle of the wound cavity in the bone. If the incision be made too far forwards or too far backwards, one of the edges of the skin incision may afterwards tend to overlap the opening in the bone and in this way hinder the dressing and perhaps lead to the formation of a sinus. If there be much thickening of the soft tissues and periosteum, it may be necessary to make the incision longer than usual in order to expose the field of operation sufficiently.

In the upper angle of the incision the temporal fascia and the under-

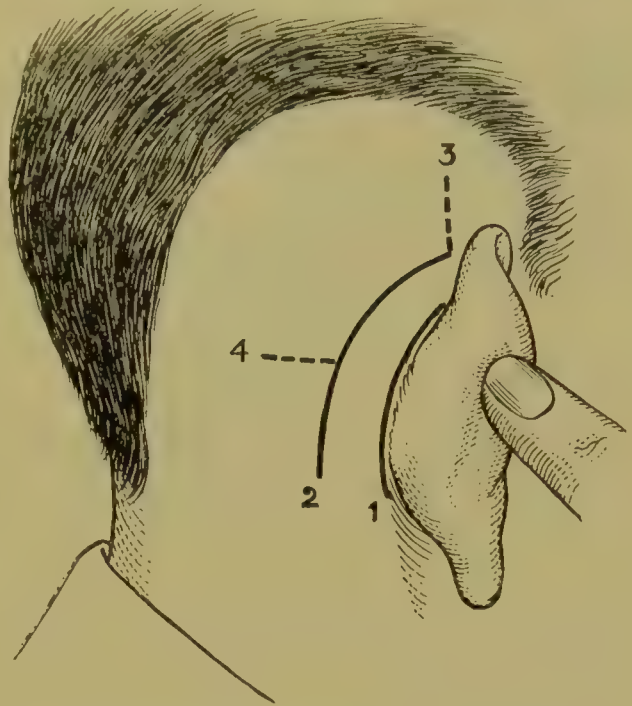

FIG. 146. DIAGRAM SHOWING POSITION OF SKIN INCISIONS IN POST-AURAL OPERATIONS. 1, For removal of foreign bodies or exostoses, or for excision of a stricture within the acoustic canal; 2, Usual incision for the mastoid operation; 3, Prolongation of incision upwards for exposure of temporo-sphenoidal lobe; 4, Extension of incision backwards, for exposure of transverse sinus or cerebellum.

lying temporal muscle will be exposed. Except in very muscular subjects, in whom the muscle comes low down into the wound and has to be cut through, it is better to push the lower border of the muscle upwards by means of a periosteal elevator. The incision is now carried right down to the bone throughout its length.

If there be an abscess over the mastoid process, its purulent contents

should be allowed to drain away, the abscess cavity being then irrigated with a weak solution of biniodide of mercury.

Exposure of the field of operation. The periosteum and overlying soft tissues are then reflected forwards and backwards with a rugine, until the following points are brought into view: namely, the upper posterior margin of the bony meatus (taking care not to separate the fibrous from the bony portion of the meatus) and Henle's spine in front, the zygomatic ridge above, and the fibres of the sterno-mastoid muscle below (Fig. 147). The tip of the mastoid process should just be seen. To do this it may be necessary to cut away

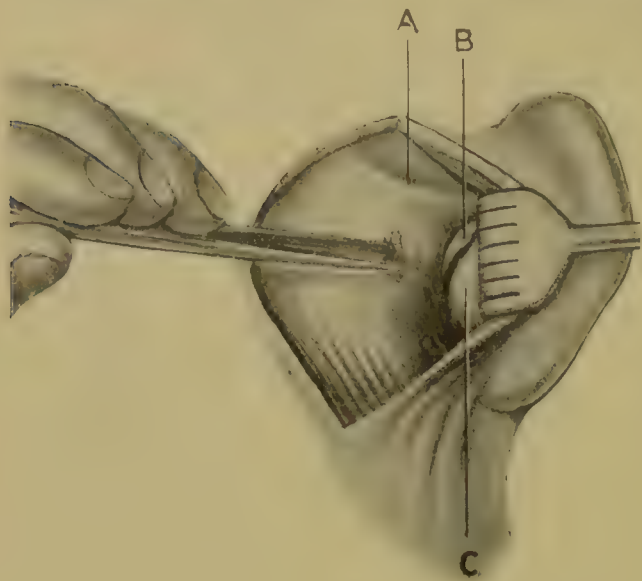

FIG. 147. SCHWARTZE'S OPERATION. Showing field of operation with anatomical landmarks and gouge in position for opening of antrum.

A, Zygomatic ridge; B, Spine of Henle: behind and above it is the suprameatal triangle; C, Fibrous portion of cartilaginous meatus, not separated from bony. (In this and the following diagrams the gouge or chisel is drawn small. In actual practice they may be much larger.)

some of the fibres of the sterno-mastoid muscle.

If the surgeon has two assistants, the duty of one of them is to hold apart the edges of the wound by means of retractors, whilst the other is employed in keeping the wound dry. If there be only one assistant, the edges of the wound may be held apart by metal retractors.

Careful examination of the field of operation should now be made. There may be no external signs of disease. As a rule, however, as a result of the inflammatory process having already extended to the surface, the periosteum is found to be much thickened, with extreme vascularity of the underlying bone, or there may be a subperiosteal mastoid abscess of varying size.

Excepting in infants, in whom pus may escape through the squamo-

mastoid suture, a subperiosteal abscess is always secondary to a fistula in the bone, which is usually situated over the body of the mastoid process just behind the suprameatal triangle. It may, however, occupy some other position.

In the case of Bezold's mastoid abscess (see p. 222), although no fistula may be seen on the surface of the bone, pus may be found to well up from beneath the mastoid process on cutting through the fibres of the sterno-mastoid muscle. In other cases there may be actual necrosis of the bone, as a rule involving the lower margin of the squamous portion of the temporal bone (see p. 223).

The method of opening the tympanic antrum in a straightforward case will first be described.

Opening the tympanic antrum. The approximate surface marking of the antrum is the suprameatal triangle and the region just behind it, which, however, as has been mentioned, is an uncertain guide. It is wiser, therefore, in all cases of operation on the mastoid process to assume that the case is one in which the transverse sinus extends far forward and is superficial, and that the middle intracranial fossa is low-lying.

The area of bone to be removed depends on the age of the patient; in the adult it is about half an inch square, having as its boundaries the zygomatic ridge above and Henle's spine in front.

The bone should be removed by short decided taps of the mallet on the gouge or chisel, held in contact with the bone in a sloping direction (Fig. 147). This precaution is specially indicated whilst in the act of removing the bone from above downwards and from behind forwards, in order to prevent injury to the middle fossa, which may be low-lying, or to the transverse sinus which may project abnormally far forward (Fig. 148).

To permit of better control over the instrument, the hand holding it may rest lightly against the patient's head which is now covered with a sterilized towel. This control should always be sufficient to prevent the chisel or gouge being driven unexpectedly too far inwards, an accident which may easily happen if, by chance, there is a sudden diminished resistance to the stroke owing to unexpected softening of the bone or the inadvertent exposure of the dura mater. It is this accidental slipping of the instrument which is often responsible for injury to the transverse sinus or the facial nerve. With regard to choice of instruments I prefer the gouge, as it is safer than the chisel owing to it having rounded edges.

On removal of the superficial part of the cortex, the mastoid process may be found to be sclerosed, or to consist of small or large cells filled with granulations or purulent secretion.

(a) *If the bone be sclerosed.* The operation may be extremely difficult, as the antrum is frequently of small size and very deeply placed. As the tympanum must not be interfered with, it is not permissible to insert the seeker along the acoustic canal into the attic in order to determine the position of the aditus. The only guides, therefore, are the anatomical landmarks.

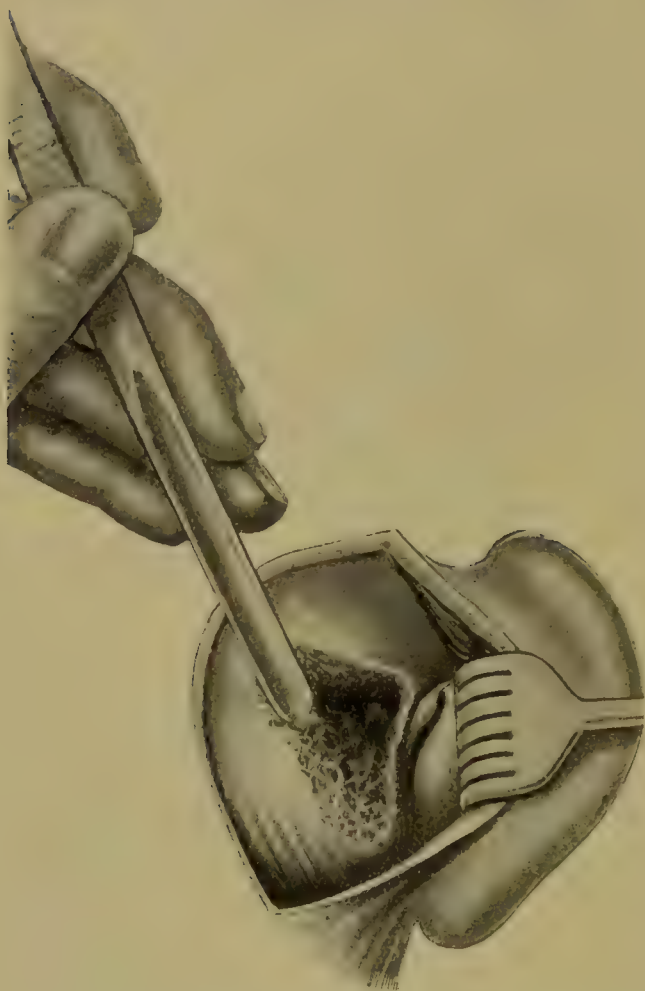

FIG. 148. SCHWARTZE'S OPERATION. Showing exposure of the tympanic antrum. Note sloping position of gouge in removal of bone in region of transverse sinus.

The best method is to chisel away the bone close to and parallel to the upper posterior margin of the external acoustic meatus. In chiselling along the upper wall of the opening, the gouge, instead of being directed downwards, as was the case in removal of the outer portion of the cortex, is now directed medially and at the same time slightly upwards and forwards. In enlarging the lower part of the opening, the bone is chiselled away obliquely medially and upwards. The strokes of the gouge are made alternately from above and below, so that gradually a funnel-shaped opening is formed, having its point directed towards the aditus.

Anteriorly, the bone is removed as close to the posterior wall of the acoustic canal as possible, including the suprameatal spine.

Above, the line of chiselling

must not extend beyond the zygomatic ridge, whilst below sufficient bone should be removed towards the tip of the mastoid process to permit of inspection of the deeper parts of the wound.

From time to time the operator makes use of the *seeker* (Fig. 149). This is a blunt-pointed probe whose tip is bent at right angles to its shaft. With it any opening should be probed carefully to see whether it is merely a mastoid cell, the dura mater covering the lateral wall of the transverse sinus, the middle cranial fossa, or the tympanic antrum itself.

The chief mistake is to work too low down. If the antrum be small it may be missed, and the bone may be chiselled away too deeply in endeavouring to discover it, and in consequence the facial nerve or the lateral semicircular canal may be injured. It is wiser, therefore, to work high even if the dura mater of the middle fossa is exposed by doing so. This should not lead to any harmful result provided the dura mater is not injured.

As soon as the tympanic antrum is reached, pus will be seen to ooze through the opening made, especially if it is under tension. The probe or seeker can now be passed into a cavity of varying size. The antrum is recognized by its smooth surface, which has quite a different appearance to that of the mastoid cells.

(b) *If the mastoid be not sclerosed.* The pathological condition found on removal of the superficial cortical layer depends on the anatomical structure and on the extent and virulence of the inflammatory process. Only a few cells may be involved, or, on the other hand, the whole mastoid



FIG. 149. SCHWARTZE'S SEEKER.

process, if it be of the pneumatic type, may be converted into a mere shell of bone, forming a large cavity filled with masses of septic granulation tissue, carious bone, and pus. Sometimes, indeed, owing to the tegmen tympani or bony wall of the sigmoid sinus being already destroyed, the dura mater above or the transverse sinus posteriorly may be found already exposed within the cavity. If this is the case the pus may pulsate if present in large quantity. Any patches of soft carious bone or granulation tissue should be removed with the curette.

If the disease be limited to a few superficial mastoid cells, it is sufficient, according to those who do not always explore the tympanic antrum, to expose and curette the cavity freely and to do nothing further. This, however, should only be done if the bone surrounding the abscess cavity is hard and apparently normal, and if there is no tract of granulations leading from it in any direction. If an opening be found leading directly into the antrum, it should be enlarged with the curette or gouge. The extent of the antrum is next defined with the seeker, any overlapping ledges of bone being removed by the gouge until the whole of its medial surface is exposed.

The region of the aditus is now inspected under good illumination, using a head-light if necessary. It is recognized as a small opening at the anterior medial part of the antrum, on the floor of which may be seen

the posterior border of the lateral semicircular duct, standing out as a whitish rounded eminence. Bone may be removed from its upper inner margins, but the lower portion should not be interfered with for fear of injuring or displacing the incus. To confirm the opening into the aditus, a blunt-pointed curved probe may be passed for a short distance through the aditus into the attic (Fig. 150).

With the curette all granulations should be removed.

Treatment of the mastoid process. The question now arises as to how much bone to remove. This depends on the condition found; the chief point is to make certain of removing all the infected cells.

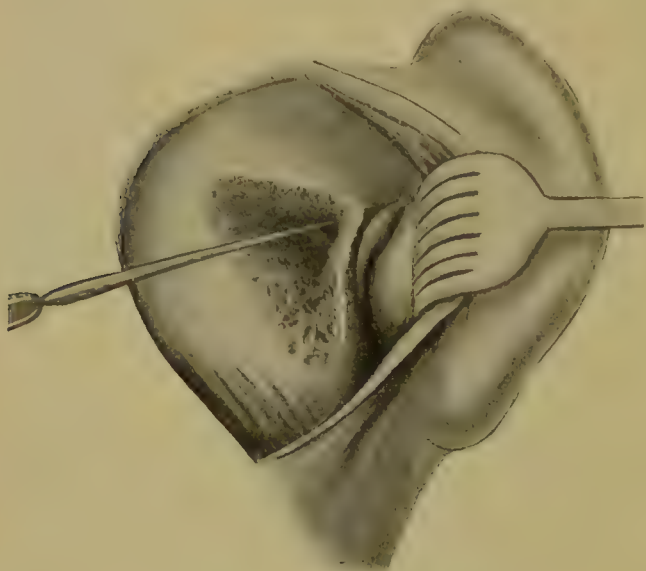

FIG. 150. SCHWARTZE'S OPERATION COMPLETED. The seeker is being passed through the aditus into the attic. Note the posterior border of the lateral semicircular duct which forms the medial and inferior margin of the aditus.

In the case of marked sclerosis, the opening need not be large because, if the bone between the cortex and the antrum be solid, it is hardly probable that infection can spread through it to any outlying cells in the tip of the mastoid or elsewhere.

In the diploic and pneumatic varieties, the seeker must be used constantly in order to discover any outlying cells, which are then opened freely. If this be done systematically, infected cells may be found some distance away from the tympanic antrum itself, although an area

of apparently healthy bone lies between them and the antrum. It must not be forgotten that cells may extend posteriorly as far as the occipital bone, or anteriorly along the zygomatic process, or even into the upper posterior part of the acoustic canal itself (see p. 207). If such infected cells be not discovered, healing will be prevented.

However small or large the opening may be, all rough corners must be removed, so that at the end of the operation a smooth funnel-shaped cavity exists. To obtain this a *burr* may be used, worked either by the electric motor or, if a portable one, by an assistant. The burrs are of various sizes and of the cross-cut variety recommended by Ballance. Some operators perform the operation by burring throughout. Personally,

I prefer to use the gouge and mallet. If the operator has not had much experience in the use of the burr there is always a slight risk, if it be not kept sufficiently under control and if too great pressure be used, of it being driven through the dura mater above or into the transverse sinus posteriorly, or of it injuring the contents of the tympanum.

Removal of part of the posterior wall of the acoustic canal. This may be necessary if the anterior wall of the tympanic antrum and mastoid process be affected. The fibrous portion of the acoustic canal is partially separated from the bony portion and held forward by means of a retractor. The outer posterior portion of the bony meatus can now be removed by the gouge or by the chisel, to what extent does not matter so long as its innermost portion, 'the bridge,' is not interfered with; that is, so long as the tympanum and aditus are not encroached upon.

Exposure of the dura mater and transverse sinus. This may have already occurred before the operation, as a result of extension of the bone disease, or it may be necessary to do so during the course of the operation. Owing to the fact that an extra-dural abscess is a frequent complication of acute inflammation of the mastoid process, Victor Horsley and Körner advocate the exposure of the dura mater and the transverse sinus in every case, especially if a tract of carious bone leads in their direction. No harm is done in exposing these structures providing they are not injured and this measure precludes missing an extra-dural abscess.

It is better to expose the dura mater than to leave it covered with infected bone and septic granulations.

Final step of the operation. In order to make certain that a free opening exists between the tympanic antrum and the tympanum, some warm boric lotion should be syringed through the opening of the aditus. A small syringe is used, having a fine piece of india-rubber tubing fixed on to its point. The end of the tubing is pushed into the entrance of the aditus. The fluid is then syringed through and should emerge from the external meatus. This is also beneficial in order to cleanse the tympanum of its purulent secretion. To expel all the fluid from the middle ear the syringe is emptied and the piston withdrawn to its full extent. Its point is again placed within the entrance of the aditus and the piston pressed home, so that air is forced through and so drives out any remaining fluid from the tympanum into the external meatus, which in its turn should be carefully dried. If no perforation exist, or if it be very small, the membrane should be freely incised before fluid is syringed through the aditus.

Immediate treatment of the wound cavity. The wound cavity is lightly packed with sterilized ribbon gauze, half an inch in width. Care

must be taken to introduce the gauze right down to the aditus and to pack the cavity evenly.

The wound should be left open for a few days until the acute inflammation of the soft tissues has subsided, after which the upper and lower angles of the wound can be partially closed by sutures. A strip of gauze is also inserted into the acoustic canal and a light dressing of plain sterilized gauze and a pad of cotton-wool covers the ear and surrounding parts. The bandage should be passed round the head and not beneath the chin, as the latter method is often a source of great discomfort to the patient during the stage of vomiting following the anæsthetic.

Blake of America has suggested that the wound should be allowed to fill with blood-clot, on the supposition that the subsequent organization of the clot will result in a rapid closure of the wound. This method cannot be considered seriously owing to the impossibility of keeping the wound sterile.

After-treatment. There is seldom any shock, but there may be considerable pain during the next twenty-four hours.

If there has been no subperiosteal abscess, the dressing need not be removed for forty-eight hours. If an abscess has been present the dry dressing should be removed after twenty-four hours, and if there is much œdema and inflammation of the surrounding region, a compress of wet boric lint, kept in position by a few turns of a bandage, should be substituted, and changed every four hours.

Drainage tubes should be shortened and removed as soon as possible. The gauze within the wound cavity should be changed every second day, or daily if there be much secretion. If there be much discharge and the condition be very septic, an ear-bath of hydrogen peroxide may be given at each dressing and the cavity syringed out with a weak solution of biniodide of mercury; otherwise it is sufficient to use boric acid lotion.

If the operation has been successful, the purulent discharge from the tympanum rapidly diminishes, frequently ceasing before the third day. The auditory canal is then firmly packed with gauze, especially in its outer part, in order to prevent stenosis of its lumen, which is liable to occur if the posterior fibrous portion of the canal has been separated from the bony meatus during the operation. Granulations very quickly block the aditus and so separate the tympanic antrum and mastoid cavity from the tympanum. The wound can now be treated as an ordinary deep surgical wound, care being taken that it is packed from the bottom at each dressing.

If all the diseased bone has been removed, smooth healthy granulations will cover the wound. The continuance of pus from any spot, or the

local growth of exuberant granulations, suggests the presence of an infected cell or a fragment of carious bone. Under cocaine anæsthesia, the part should be inspected carefully, and, if necessary, curetted freely. In other cases the local application of chromic or trichloracetic acid is sufficient.

After the second week the wound becomes shallower, actual healing of the wound depending on the size of the cavity.

Unless a very large amount of bone had to be removed, the resulting deformity is not great and usually only consists of slight sinking in of the skin. In some cases the final result is only a fine scar, which can generally be concealed by the hair.

The difficulties and dangers of the operation are considered in the next chapter (see p. 246).

Results. 1. If the operation has been successful (and this is usually the case), pyrexia and pain rapidly disappear, the patient experiencing remarkable relief from the head symptoms, so that within twenty-four hours he feels almost well. Healing of the wound is usually complete within six weeks, and before this date the hearing power will probably have been restored to normal.

2. The operation may not have been successful and the following unfavourable symptoms may occur:

(a) The pyrexia may continue irregularly for a few days. If there be no other symptoms, this is probably due to septic absorption from the wound and need not cause very great alarm. If accompanied by pain, it may either mean that all the infected mastoid cells have not been opened, or suggest the onset of osteomyelitis of the temporal bone. If, in addition, such symptoms as rigors, delirium, optic neuritis, headaches, or vomiting occur, they indicate some intracranial complication.

In cases of doubt it is wiser to explore the wound under a general anæsthetic and then to determine what further operation may be necessary.

(b) The general condition of the patient may be excellent, but otorrhœa or a fistula over the mastoid process may persist. Continuance of otorrhœa, in spite of healing of the wound posteriorly, means that although the disease involving the mastoid process has been eradicated, yet the walls of the tympanum are themselves involved. This will probably necessitate the subsequent performance of the complete mastoid operation.

On the other hand, the suppuration may cease from the middle ear with complete recovery of hearing, and yet a fistula of the mastoid may remain. This means that all the diseased bone has not been removed. This should now be done.

TREATMENT OF SPECIAL CONDITIONS

In an infant. In an infant under two years of age the incision should be somewhat higher than usual. In making it, too much pressure should not be used, as the bone is frequently thin at this age, and if carious it may be so soft that the knife may possibly enter the intracranial cavity. In exposing the area of operation, it must be remembered that the posterior root of the zygoma and the tympanic antrum lie at a much higher level than in the adult. The opening into the antrum, therefore, should be made above rather than behind the margin of the acoustic canal. In these cases a fistula usually is present, and the bone may be sufficiently soft to be removed by means of a sharp spoon or curette. At the same time, the aditus should be exposed and the opening made funnel-shaped in order to allow of proper dressing.

Sub-periosteal abscess. The treatment depends on the extent of the abscess. If it be small, the lining membrane may be dissected away, the wound being afterwards treated in the ordinary manner. If the abscess cavity extends upwards towards the parietal region, or forwards along the temporal fossa, then drainage tubes should be inserted, their ends being brought out into the mastoid wound. It is rarely necessary to make counter-incisions. The completion of the operation is seldom difficult, as the fistula actually leads into the tympanic antrum. If the fistula be a large one and the bone is carious a sharp spoon may be used ; otherwise a gouge is necessary.

Bezold's mastoid abscess. If the lower portion of the mastoid process be composed of large cells, the abscess within the mastoid may break through the bone at its inner surface in the region of the digastric fossa. In consequence of this the pus may infiltrate the neck tissues beneath the fascia of the sterno-mastoid muscle and form a large abscess recognized clinically as a hard and painful swelling situated below the mastoid process instead of over it. This condition was first described by Bezold.

After exposing the tympanic antrum in the ordinary way, the tip of the mastoid process is opened freely. It is usually found to contain large cells filled with pus. Any granulation tissue is curetted away and the cavity dried. The inner surface of the bone is then inspected carefully in order to find the opening, which usually leads into the digastric fossa. The margins of the fistula should be curetted freely and the opening enlarged, if necessary. If the deep-lying cervical abscess be large, the finger may be passed into the abscess cavity behind the mastoid process, between it and the cut fibres of the sterno-mastoid muscle. In this way the limits of the cavity can be made out, and any pockets within it

can be broken down. A counter-incision should be made through the tissues of the neck at the lower limit of the abscess. The opening should be sufficiently large to permit the insertion of a large drainage tube into the cavity. If the abscess be small it may not be necessary to make a counter-opening, but merely to insert a drainage tube into it, passing it from above downwards along the passage made by the finger.

Necrosis. In children necrosis of the temporal bone is not uncommon, especially if the middle-ear suppuration occurs in the course of a specific fever or is the result of tuberculous infection.

The part usually affected is the lower margin of the squamous portion of the temporal bone and the tympanic ring. Sometimes, however, the necrosis is very extensive, involving a large area of the petrous bone, including the labyrinth. These cases are always grave, and if a fatal result occurs it is usually in consequence of meningitis.

In adults necrosis is rare excepting as a localised patch usually situated superficially in the cortex of the mastoid process. Partial necrosis of the labyrinth, more especially of the vestibule and the portions of the semicircular ducts, is also met with occasionally. When the necrosed area is superficial, such as the squamous portion of the temporal bone or the cortex of the mastoid process, it should be removed. If, however, it be situated more deeply, forcible removal should not be attempted until the sequestrum becomes loose, the wound cavity being meanwhile kept as aseptic as possible.

Osteomyelitis. In children, as the result of acute inflammation of the mastoid process, the bone may be found riddled with small points of pus, sometimes termed osteomyelitis. As a result of free opening of the mastoid cavity, recovery, as a rule, takes place in the ordinary manner.

Distinct from this is another condition in which thrombosis of the diploic veins occurs. It is, fortunately, a rare complication of mastoid disease. It may occur before operation or be the result of infection of the bone as a result of operation. The infection tends to spread in every direction, more especially upwards along the parietal region and towards the occiput. With this, localised areas of necrosis or abscesses may occur, giving rise to painful swellings on the head, and usually are accompanied by cellulitis of the scalp, pyrexia, and intense headaches.

The only chance of recovery is to expose the affected area freely, and thoroughly remove all the diseased bone. To do this it may be necessary to lay bare the dura mater over a considerable area. If, however, the disease be not quickly eradicated, death will eventually occur as a result of extension of the septic infection to the larger veins, or from some other intracranial complication.

CHAPTER VI

THE COMPLETE MASTOID OPERATION

BEFORE considering the question of the radical operation, it is assumed that conservative treatment has been attempted and has failed, and that the middle-ear suppuration has existed for a considerable period.

Indications. (i) As a prophylactic measure. If there be merely a perforation of the tympanic membrane and no evidence of disease of the ossicles nor of the walls of the tympanum, the probability is that the continuance of the suppuration is due to an affection of the mucous membrane rather than of the underlying bone ; for example, to a chronic empyema of a large tympanic antrum which, owing to its anatomical structure, will not drain freely.

In such cases the complete mastoid operation is only indicated if the deafness is extreme, the bone conduction diminished, and the high tuning-forks not well heard, or if the ossicles are bound down by adhesions to the inner wall of the tympanum, as it is then obvious that the hearing power cannot be restored completely.

It must, however, be remembered that in many cases a slight discharge may exist for years without giving rise to any complications. If the patient be made aware of the slight danger which exists in every case of middle-ear suppuration, and be in a position to obtain medical attention if retention of pus occurs, then operative measures may be deferred indefinitely. If, on the other hand, the patient intends going to some remote country where medical attendance is impossible, then it is wiser to submit to the complete operation rather than risk future trouble.

(ii) If there be recurrent attacks of giddiness, nausea, or headaches radiating up the affected side which are not arrested by the ordinary methods of treatment. These symptoms of retention of pus within the tympanic antrum and mastoid process should be considered as danger signals. In this case also it is assumed that the hearing cannot be restored, and in consequence there is no object in performing Schwartz's operation.

(iii) If there be recurrence of polypi and granulations within the tympanum in spite of curetting, especially if the operation of ossiculectomy has already been performed.

(iv) If there be symptoms of retention of pus due to want of free drainage in the case of stenosis of the external meatus, whether due to fibrous contraction of its soft parts, or from the presence of exostoses.

(v) If cholesteatomatous formation be present. Even if there be no symptoms necessitating immediate interference, operation is usually indicated owing to the fact that cholesteatoma is the commonest predisposing cause of intracranial suppuration and septic thrombosis of the transverse sinus.

(vi) If there be a fistula of the bony wall of the mastoid process, whether it extends anteriorly into the auditory canal or externally through the skin over the region of the mastoid process. It must not be forgotten, however, that simple opening of the tympanic antrum and mastoid cells will be quite sufficient if the condition is the result of a recent and acute inflammation of the mastoid process.

(vii) If there be facial paralysis occurring in the course of a chronic middle-ear suppuration. This may mean either that there is bone disease involving the facial canal, or that the inflammatory process has spread through the facial canal towards the inner ear. In either case operation is indicated.

(viii) As a preliminary step in intracranial suppurative lesions of otitic origin.

(ix) In tuberculosis of the middle ear. If the patient's general condition permits of it, and if the pulmonary disease be slight or arrested, the complete operation should always be done. The difficulty is to remove all the diseased bone. If this can be done the wound will heal quite well.

(x) In acute inflammation of the mastoid process occurring in the course of chronic middle-ear suppuration, the complete mastoid operation should be performed, as in these cases the attic, aditus, and tympanic antrum are always involved.

(xi) Amongst the rarer conditions for which the complete operation may be necessary are removal of a foreign body which has been pushed inadvertently into the region of the attic and aditus and cannot otherwise be removed ; and actinomycosis of the temporal bone.

METHODS OF OPERATION

The actual method of carrying out this operation varies. For those who have not had great experience the best method is first to open the antrum, as in Schwartze's operation, and then to remove the 'bridge' of bone between it and the tympanum (Küster-Bergmann operation, sometimes called the Schwartze-Stacke operation). Instead of doing this, the upper posterior part of the acoustic canal may be chiselled away simultaneously during the act of exposing the tympanic antrum (Wolf's

operation). On the other hand, the mastoid and tympanic antrum may be exposed from within outwards by removing the outer attic wall and working backwards (Stacke's operation).

The Küster-Bergmann (or Schwartze-Stacke) operation. The preliminary preparation, the position of the patient, and the instruments required are the same as in opening the antrum.

The incision is begun just above the upper insertion of the pinna, and is carried downwards in a curved direction behind the auricle along the

margin of the skin and scalp. Some authorities prefer to make the incision close behind or even along the post-auricular fold. In favour of the incision being placed far back is the concealment of the scar by the hair. Also, as it is situated somewhat posterior to the actual wound cavity, it should heal by primary union and with no after-displacement of the auricle. In addition, if it be necessary to expose the transverse sinus, this can usually be done by simple retraction of the soft parts.

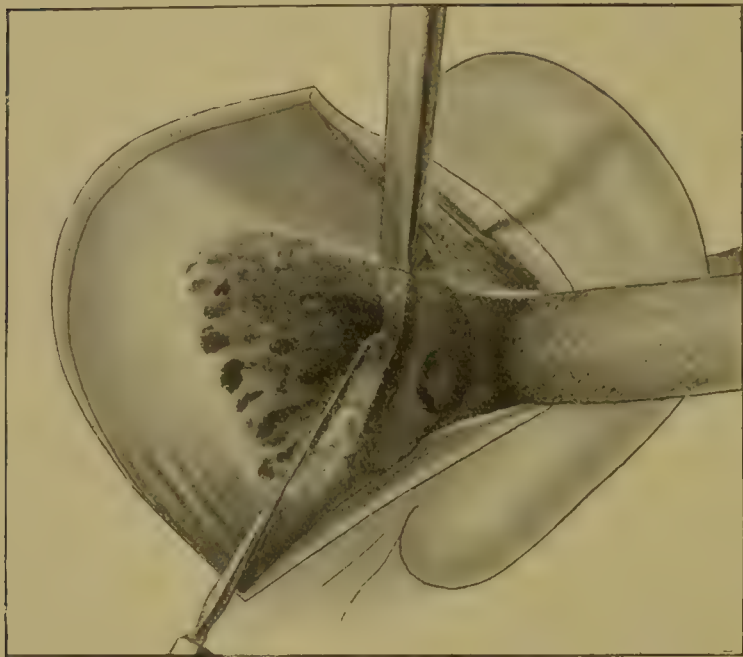

FIG. 151. THE 'RADICAL' MASTOID OPERATION. To show removal of the 'bridge' from above. The seeker, inserted into the aditus, acts as a protector to the underlying lateral semicircular duct and the facial nerve.

[The mastoid cells in this and the following illustrations are shown diagrammatically; in reality they are removed to render the surface of the bone smooth.]

The exposure of the field of operation is the same as in the simple opening of the tympanic antrum, excepting that the soft tissues should be separated a little further forwards and above the external bony meatus, as in this operation the upper posterior wall has to be removed.

The tympanic antrum is opened as already described (see p. 206).

The fibrous portion of the external meatus is separated carefully from the posterior wall of the bony meatus by means of a periosteal elevator, and is pulled forward by a retractor. The external portion of the posterior

wall is now removed in a wedge-shaped fashion by alternate strokes of the chisel from above downwards (Fig. 151) and from below upwards. The upper level of the bone to be removed corresponds with the zygomatic ridge. After a small portion has been removed, a pair of forceps is passed into the acoustic meatus and its point made to project into the wound posteriorly through the end of the now detached fibrous portion of the acoustic canal. With the forceps a piece of gauze is drawn through the acoustic meatus in the form of a loop. By its means the auricle and fibrous portion are pulled well forward, thus exposing to view the tympanum. Two openings are now seen: one, the acoustic canal and tympanum, in front, and the other, the tympanic antrum and mastoid cavity, behind. Between them is the 'bridge'; that is, the innermost portion of the posterior wall of the auditory canal.

Any granulations present are curetted away gently from the tympanum. The seeker is next passed into the tympanum, and its point directed upwards and backwards into the aditus, so that it rests on the floor of the latter, or its point may be inserted into the aditus through the mastoid wound. Beneath it lies the eminence of the lateral semicircular duct, and the facial nerve. This is a most important landmark. Provided the seeker is kept in this position, all the bone lying superficially to it can be removed without injury to the semicircular duct or facial nerve.



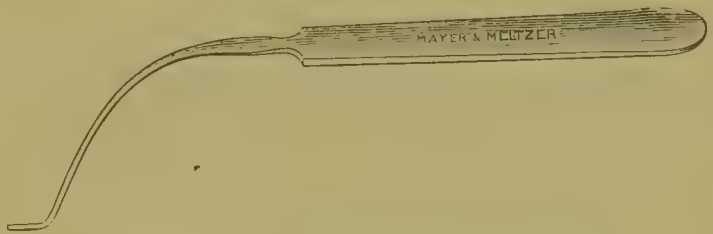

FIG. 152. STACKE'S PROTECTOR.

In this connexion may be mentioned Stacke's probe or 'protector' (Fig. 152). Although historically an instrument of importance, I do not make use of it. It is so large and of such sharp outline that, unless used with extreme care, it is itself very liable to injure the facial nerve. For this reason I prefer the seeker, a much finer and more delicate instrument, which will serve the purpose without the same risk (Fig. 149).

The 'bridge' is now carefully removed by the gouge or chisel, frequent use being made of the seeker. As the roof of the tympanic antrum, aditus, and attic is a continuous one, the bone to be removed is necessarily at a higher level than the roof of the bony meatus. This is a point which must not be forgotten, as the great fault of the beginner is to remove the bone too low down.

As the aditus is approached, the strokes of the chisel must be very gentle. If too much force be used, the chisel, on breaking through the

innermost portion of the 'bridge', may injure the deeper lying parts, more especially the facial nerve.

Some authorities advocate removal of the 'bridge' by means of bone forceps. This, however, is not so sure a method as by the chisel or gouge.

After removal of the bridge, the tympanum, tympanic antrum, and mastoid will form a continuous cavity. As a rule the outline of the lateral semicircular duct appears as a well-marked white eminence, and projecting beyond it are the remains of the posterior wall of the acoustic

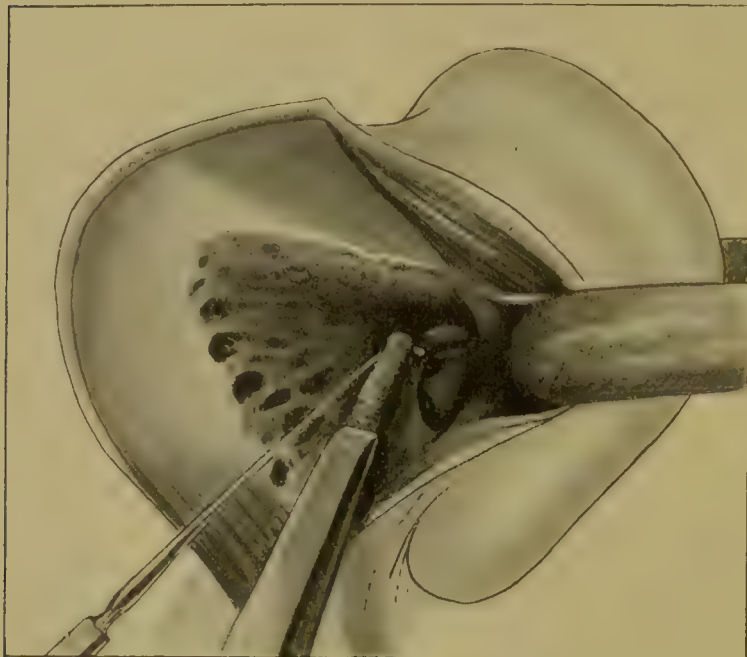

FIG. 153. THE 'RADICAL' MASTOID OPERATION. Showing removal of the remains of the posterior wall of the acoustic canal; the seeker acting as a protector.

canal. In removing this ridge good illumination is essential. The bone is removed in layers with the chisel, beginning at the tip of the mastoid process, and working parallel to the acoustic canal and the underlying facial canal. If necessary the seeker may be used as a guide, its point being allowed to rest on the floor of the aditus, superficial to the semicircular duct (Fig. 153).

The amount of bone removed should be such that at the end of the operation the acoustic canal is only separated from the main cavity of the tympanic antrum by a slight eminence, the remainder of the posterior wall, which is continuous with that of the lateral semicircular duct.

Occasionally the facial canal and the stylo-mastoid canal are abnormally superficial. Provided the bone be removed in the manner just described, the facial nerve should not be injured, even though it may be exposed inadvertently. A warning of this occurrence is given by bleeding from the vessels within the canal (see p. 207).

If the malleus and incus be still *in situ*, they can now be seen and can usually be removed by the curette. No force must be used. Removal of the incus is a matter of no difficulty. In the case of the malleus there

may be some resistance owing to the attachment of the tendon of the tensor tympani muscle. If so, the malleus should be grasped by a fine



FIG. 154. PFAU'S CURETTE FOR THE AUDITORY TUBE.

pair of forceps and the tendon severed by means of Schwartz's tenotomy knife.

The overhanging edge of the lateral wall of the attic can now be felt by means of the seeker. It is best removed by gentle taps of the chisel or small gouge. Especial care must be taken not to drive the gouge too far inwards. If this be done inadvertently, the transverse portion of the facial nerve passing along the labyrinthine wall of the tympanum may be injured. As a safeguard some surgeons use an attic punch-forceps or a burr, others a Stacke's protector which should be inserted into the attic before chiselling away its lateral wall.

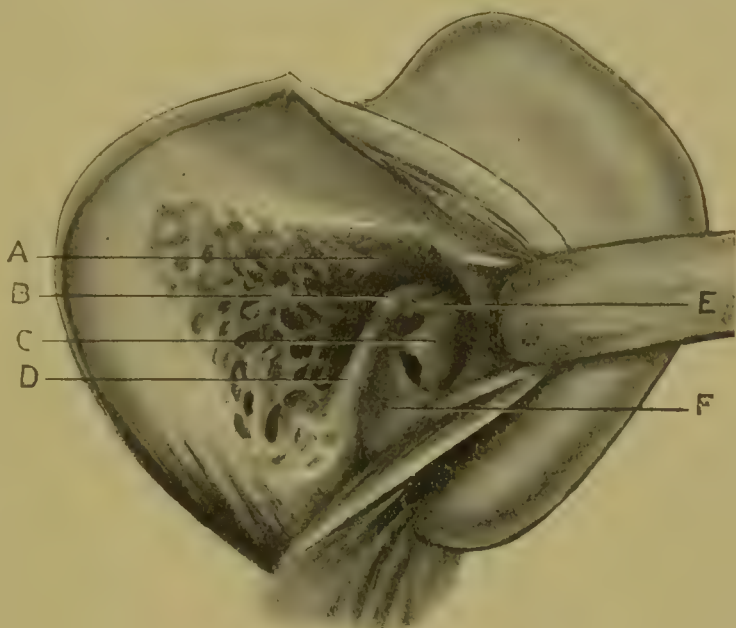

FIG. 155. THE 'RADICAL' MASTOID OPERATION COMPLETED. A, Attic and tympanic antrum; B, Lateral semicircular duct; C, Promontory and labyrinthine wall of tympanum; D, Remains of posterior wall of acoustic canal; E, Facial nerve canal; F, Floor of acoustic canal.

After the lateral attic wall has been removed, the roof of the acoustic canal and the attic should be continuous. This is verified by inserting the seeker, with its point turned upwards, within the attic, and then withdrawing it; no ridge of bone should now prevent its withdrawal.

Granulations or the epithelial lining of cholesteatomata should be removed from the recesses of the tympanum with a small curette. Care must be taken not to injure the surface of the promontory, or the region of the foramen vestibuli and foramen cochleæ. It is especially important to curette away the mucous membrane from the orifice of the auditory

tube in order that scar tissue may obliterate its lumen and so prevent reinfection of the middle ear from the naso-pharynx. For this purpose a narrow curette is necessary (Fig. 154).

Removal of the innermost portion of the floor of the acoustic canal is not always necessary. Sometimes, however, the 'hypotympanum' is well marked, and in order to ensure a good result it is wiser to remove this projecting piece of bone. If the ridge of bone be removed piecemeal, and if the gouge or chisel be kept parallel to the floor of the canal, there should be no danger of wounding the bulb of the jugular vein. Cases, however, have been recorded in which this has occurred.

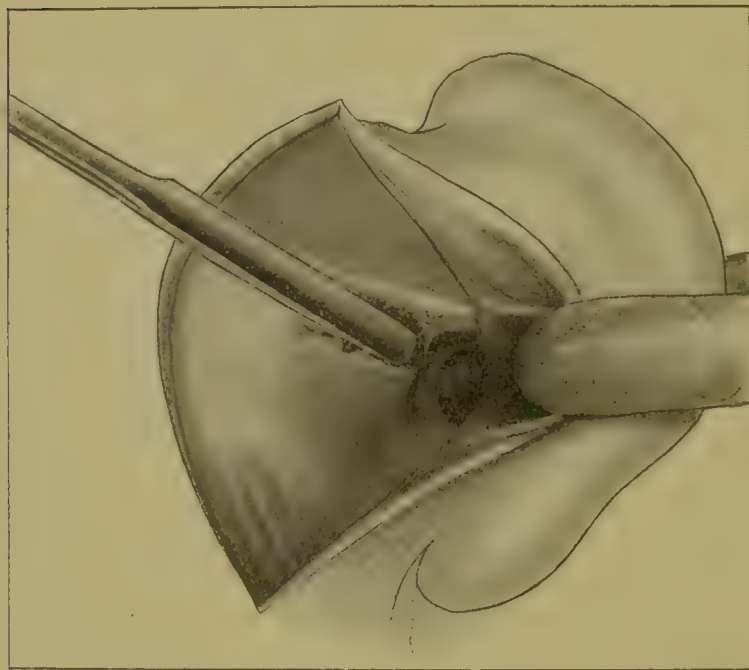

FIG. 156. WOLF'S OPERATION.

The final step is to see that no pockets nor overhanging ledges or ridges of bone remain, and that all the diseased area has been removed. The cavity, although irregular in outline, should be a continuous one with a smooth surface (Fig. 155).

Wolf's operation. This slight modification of the Küster - Bergmann operation requires merely a note of description. The position of the patient

and the preliminary steps of the operation are the same as in the former operation.

In this operation, instead of first exposing the tympanic antrum cavity and afterwards removing the posterior wall of the external meatus, this procedure is performed in one step.

The chisel or gouge is first brought into contact with the bone just behind the upper posterior margin of the acoustic canal. The bone is removed in layers by chiselling it away in a forward direction and in such a manner that each stroke of the chisel is carried directly into the acoustic canal (Fig. 156). With each successive stroke, begun a little more posterior and inferior to the one preceding it, more bone is removed until at length the tympanic antrum is exposed. There should

be no risk of injuring the lateral semicircular duct nor the facial nerve, owing to the fact that the lateral wall of the tympanic antrum lies superficial to the tympanum and aditus.

After the tympanic antrum has been exposed, the technique of the operation is the same as that already described in the Schwartz and Küster-Bergmann operation.

Advantages. 1. If the surgeon be experienced it saves much time, as the preliminary steps of the operation can be carried out very rapidly.

2. If the mastoid be sclerosed and there are no landmarks, the antrum, however small, is bound to be reached by making use of this method, by keeping high up, and, if necessary, exposing the dura mater. To verify the depth to which the bone may be removed and also the position of the antrum, the seeker should be inserted occasionally through the tympanum into the aditus.

Disadvantages. If the surgeon be not experienced, it is not so safe a method as that of first exposing the antrum.

Stacke's operation.

After exposure of the field of operation, as in the Küster-Bergmann operation, the fibrous portion of the auditory canal is separated posteriorly from the bony portion.

Any granulations, together with the malleus and incus, are removed from the tympanum (see p. 185). Under a good illumination, using a head-lamp if necessary, the surgeon passes a seeker along the acoustic canal, its point being made to project into the attic in order to define its limits and that of the aditus. The innermost portion of the upper posterior wall of the acoustic canal, that is, the lateral wall of the attic, is now removed piecemeal by means of a small gouge (Fig. 157). By working backwards the aditus is approached, the bone being removed carefully in small fragments. The seeker is inserted repeatedly into

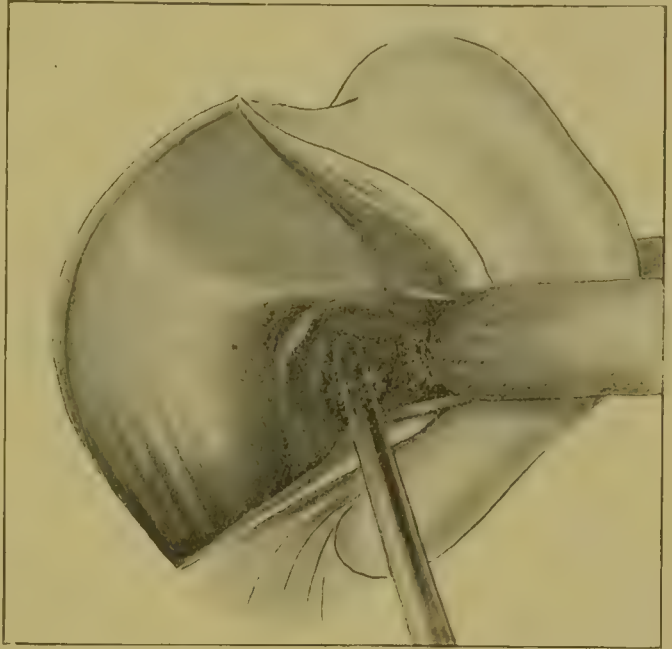

FIG. 157. STACKE'S OPERATION.

the entrance of the aditus so as to rest on the lateral semicircular duct, in order that the position of the latter and the underlying facial nerve may be kept constantly in mind. More bone above and lateral to this point is removed in small fragments, until at length the upper and most medial portion of the antral wall is removed and its cavity thus exposed. The cavity is gradually enlarged by removing still more bone in a backward and outward direction, until finally it resembles that left after the complete operation. Stacke originally devised this method in those cases in which he considered that the disease was limited to the ossicles, the walls of the attic, aditus, and most medial portion of the antrum. It was, indeed, merely a more radical method of performing ossiculectomy.

Advantages. Although this operation has practically been abandoned as a method of performing ossiculectomy, yet under the following conditions it may be adopted during the performance of the complete operation :

1. If the mastoid be very sclerosed and if the tympanic antrum cannot be exposed, although the bone has been removed to a depth corresponding to its usual position.

2. If there be difficulty in exposing the tympanic antrum in the performance of the radical operation owing to the transverse sinus projecting far forwards and the middle intracranial fossa overlapping it externally.

Disadvantages. The chief disadvantage is that it is more difficult and tedious to begin the operation within the depth of the wound, and if the meatus is very deep and narrow it may be almost impossible to carry out.

Preservation of the ossicles and tympanic membrane after performing the complete mastoid operation. This method of operation is well known and has been performed for some years, especially by Jansen of Berlin, and in America.

The only indication for this modification of the complete mastoid operation is disease involving the antrum and mastoid process so extensively as to require complete removal of the posterior wall of the acoustic canal, without there being any co-existing bone disease of the walls of the attic or of the ossicles.

As the complete mastoid operation is only performed for some condition due to chronic middle-ear suppuration, it is difficult to imagine that the ossicles and attic region could remain unaffected when the extent of the disease necessitates the complete operation.

I consider that, if it be necessary to remove the 'bridge' it is also necessary to remove the lateral wall of the attic and with this the malleus

and incus. If, on the other hand, there be no bone disease of the attic region or of the ossicles, Schwartz's operation, or some modification of it, should be sufficient. The majority of aurists agree that, excepting in those cases in which the continuance of the suppuration is due to an empyema of the antral cavity, the ossicles almost invariably are carious to a greater or lesser extent in chronic middle-ear suppuration. This view is supported by Grunert's researches,¹ who found that the ossicles were only normal in five out of a series of 113 cases in which the complete operation had been performed.

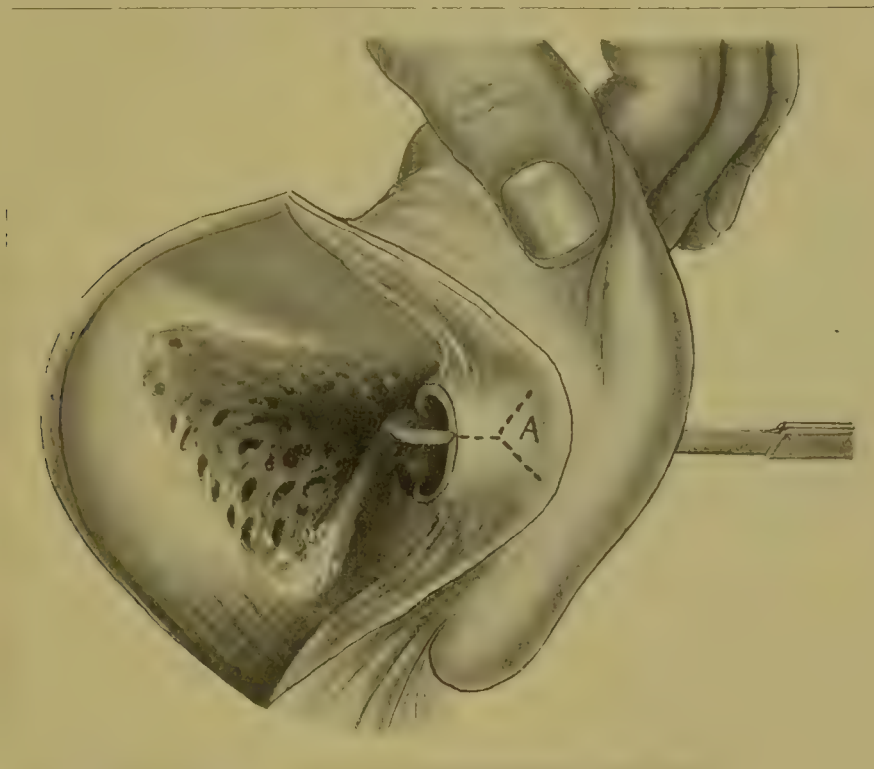

FIG. 158. POST-MEATAL SKIN FLAPS (*Author's method*). Bistoury incising the posterior fibrous portion of the acoustic canal. The dotted line shows the line of incision. A is the Y-shaped flap afterwards sutured to the skin behind the auricle.

Although removal of the 'bridge' may eradicate the disease within the mastoid process and antrum, yet, if the ossicles are left, post-suppurative adhesions will almost certainly afterwards bind them down and so cause a greater deafness than if they had been removed originally. Still, a few isolated cases have been reported in which hearing to the extent of 20 feet or more has been obtained as the result of this operation. The same results, however, frequently occur after the performance of the complete operation with removal of the malleus and incus. Until we have

¹ *Archiv für Ohrenheilkunde*, Band 40.

a large and consecutive series, recording the results of this particular operation in detail, together with information regarding the duration of the symptoms, the previous treatment, and the condition of the ear before operation, it is impossible to judge the value of this method.

In this connexion I may mention an operation advocated by Charles Heath. In my opinion it is merely a modification of the original Schwartz-Küster operation, in which the posterior wound was left open and packed.

Heath removes the posterior bony wall until only the 'bridge' is left, then fashions a flap from the fibrous portion of the posterior meatal

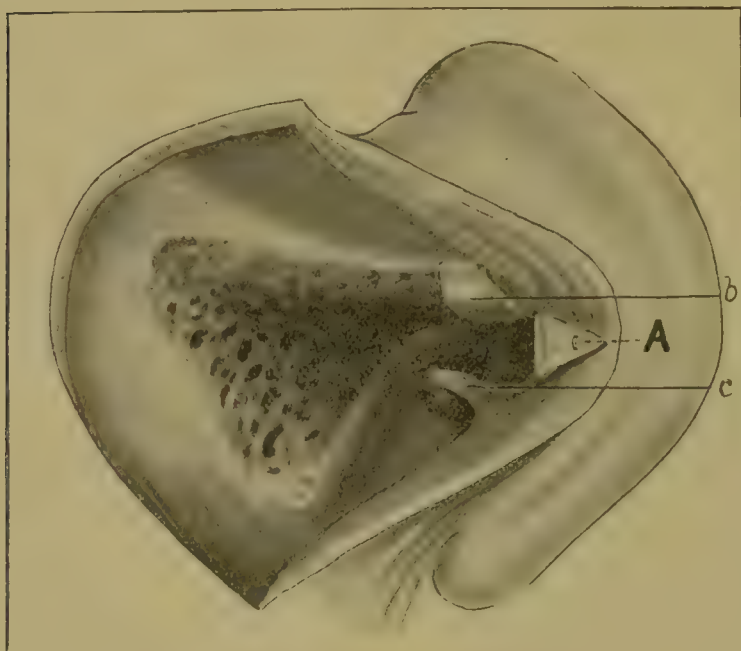

FIG. 159. POST-MEATAL SKIN FLAPS (*Author's method*). Flaps cut: A, Y-shaped flap sutured to the skin; b, Superior flap; c, Inferior flap.

wall, closes the posterior wound by suture, and inserts a rubber tube draining through the meatus into the antro-mastoid cavity. In both the above operations the tympanum and ossicles are not interfered with, excepting that Heath removes by a curette any granulations blocking the aditus. From his own statistics, Heath claims very good results, but they are largely due to the fact that he makes a practice of operating very early

in cases of middle-ear suppuration, in many of which, according to the opinion of the most experienced and well-known otologists, a longer period of conservative treatment first might have been attended with an equally successful result. In the more chronic cases in which there is disease of the bony margin of the tympanum, Heath's operation is not sufficient, the classical complete mastoid operation being the one indicated.

THE FORMATION OF POST-MEATAL SKIN FLAPS

This is done for two reasons: firstly, to prevent stenosis of the acoustic canal; and secondly, to aid the growth of the epithelium over the wound surface, so that the latter will heal as rapidly as possible.

These flaps may be formed in several different ways. The following is the technique I adopt: A long, narrow, curved bistoury is passed down the acoustic meatus so that it projects through the detached end of the fibrous portion, its point being directed backwards. The auricle is held well forward and the fibrous portion of the meatus cut through posteriorly, from within outwards, for a short distance (Fig. 158). The edge of the bistoury is then directed in a slanting direction upwards and outwards, and the incision continued as far as the cartilaginous portion of the meatus, care being taken not to cut into the concha. The bistoury is then withdrawn and reinserted at the point at which it was first made to turn upwards.

It is now directed downwards and outwards and, in a similar manner, the incision is made in a slanting direction towards the inferior margin of the cartilaginous meatus. In carrying out these manipulations care must be taken that the outer portion of the bistoury does not injure the tragus or other portion of the auricle, a mistake which can easily occur. The fibrous portion of the meatus is thus divided by a Y-shaped incision into three small flaps; namely, a posterior or external V-shaped flap, and a superior and an inferior flap (Fig. 159).

The outer flap is fixed to the skin behind the auricle by means of a catgut suture (Fig. 160), and the auricle is then pulled back into its normal position. By inserting the tip of a finger into the meatus, the upper and lower flaps are pressed upwards and downwards against the roof and floor of the mastoid cavity, and can be kept in position afterwards by suturing the flaps to the subcutaneous tissue or by packing the cavity through the meatus with a strip of ribbon gauze.

Amongst other methods the following may be mentioned:

Körner's method (Fig. 161). Two parallel incisions are made in a longitudinal direction through the fibrous portion of the posterior wall of the meatus and are prolonged outwards as far as the concha. On the auricle being restored to its normal position, this posterior flap is

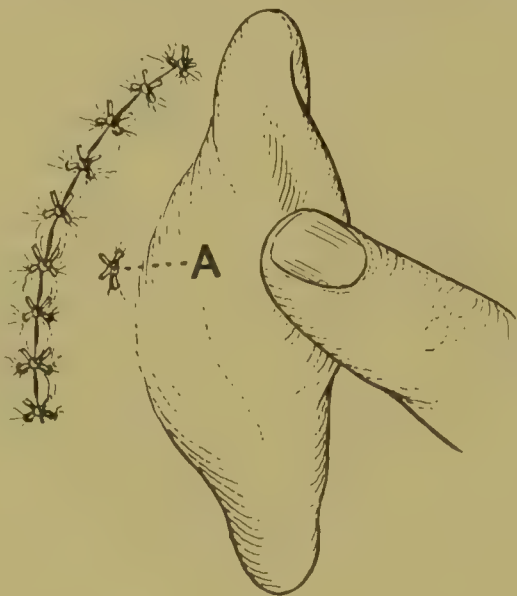

FIG. 160. CLOSURE OF WOUND AFTER 'RADICAL' MASTOID OPERATION. A is the point at which the Y-shaped meatal flap is sutured to the skin.

pressed backwards and so covers a large area of the posterior wound surface. The chief objection to it is that, owing to involvement of the concha, there is considerable enlargement of the meatal opening and therefore subsequent disfigurement.

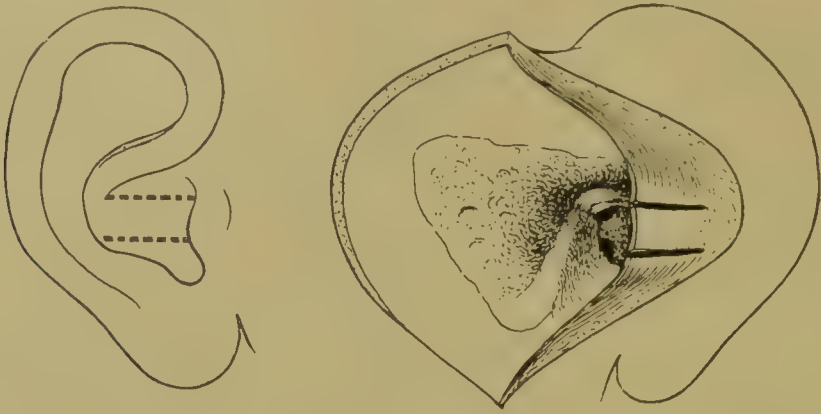

FIG. 161. KÖRNER'S POST-MEATAL FLAP.



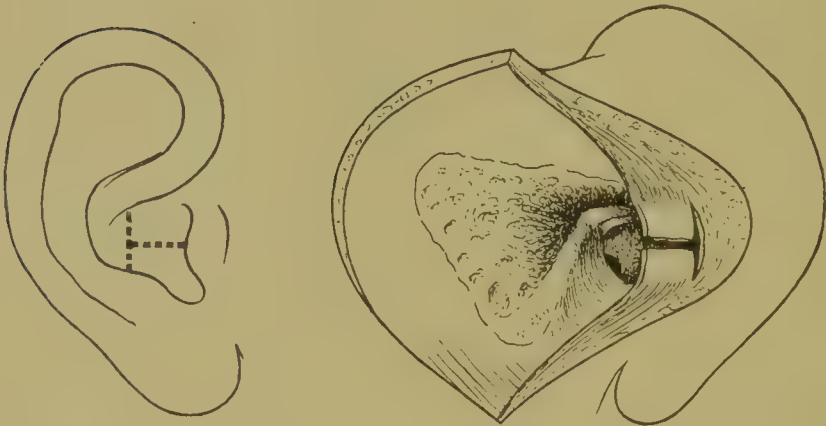

FIG. 162. PANSE'S POST-MEATAL FLAP.

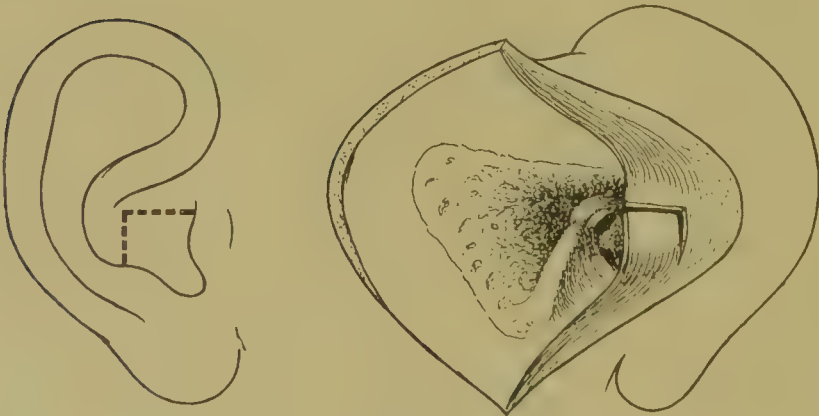

FIG. 163. STACKE'S POST-MEATAL FLAP.

Panse's method (Fig. 162). A transverse incision is carried through the posterior margin of the meatus, at the junction of the concha and acoustic canal posteriorly. With a pair of scissors or knife, the posterior wall of the fibrous portion of the canal is now split by a longitudinal incision. In this way two flaps are formed, a superior and inferior one. They are fixed into position by catgut sutures through the subcutaneous tissues at the upper and lower angles of the wound.

Stacke's method (Fig. 163). This consists of a large inferior flap, formed by making a longitudinal incision along the posterior upper border of the fibrous portion of the acoustic canal and a transverse incision meeting it at right angles, the latter cutting through the fibrous portion of the meatus at its junction with the concha.

In order that these flaps may be thinner and more adaptable, the subcutaneous tissue should be cut away. Of these flaps the Y-shaped one is the most practicable, as it is suitable whether the posterior wound is closed or left open.

Körner's method has the objection that there is subsequent disfigurement owing to the large meatal opening formed by cutting into the concha. It has the advantage, however, that the large posterior flap will cover the posterior surface of the wound cavity to a considerable extent, and also that it will permit a good view of the surface.

Panse's flap is only of service if the posterior wound is left open and if there is not sufficient tissue left to make a posterior flap owing to previous destruction of the posterior wall of the auditory canal.

Stacke's method is good if skin-grafting is afterwards employed.

CLOSURE OF THE WOUND

Excepting under the conditions mentioned below, the posterior wound is closed by bringing together the edges of the skin incision with fine silk-worm-gut sutures (Fig. 160). Before this is done, the wound cavity should be irrigated with a weak solution of biniodide of mercury, dried, and the deeper parts of the wound plugged with a strip of gauze inserted through the external meatus. This will not only arrest the hæmorrhage and keep the inner part of the wound dry, but at the same time will keep the skin flaps in position. After the wound has been closed, firm pressure should be applied in front and behind the ear to press out any blood from the cavity.

As a final step the gauze which has been inserted into the meatus is removed, and the cavity again packed evenly and lightly from the bottom of the wound with a fresh strip. The ear and surrounding parts are

protected with a pad of sterilized gauze covered with cotton-wool and kept in position with a bandage.

The posterior wound should be left open under the following circumstances :

1. If there be an abscess over the mastoid process. Although it may be possible to excise the whole of the lining membrane of the abscess cavity, it is wiser to leave the wound open for the first few days. The innermost portion of the wound cavity is packed through the external meatus, only the superficial part being packed through the posterior wound incision. As healthy granulations appear, the posterior packing is diminished, so that the edges of the incision gradually come together. If necessary, the edges of the wound can also be freshened and brought together by silkworm-gut sutures under cocaine anæsthesia.

2. If there be extensive disease of the bone, especially if the dura mater and transverse sinus are covered with septic granulations.

3. If there be bone disease of the anterior and inferior parts of the tympanum. The after-treatment of packing or the curetting away of granulations can be carried out more easily through the posterior wound than through the external meatus, as it gives a better view of these regions.

4. In young children it is frequently advisable to leave the posterior wound open owing to the difficulty of packing the wound cavity through the small external meatus.

SKIN-GRAFTING AFTER THE MASTOID OPERATION

In order to shorten the duration of healing, a large Thiersch's skin graft may be transplanted into the wound cavity. If this procedure be adopted it may be carried out in several ways. The skin may be transplanted in one large piece or in several small portions, and it may be introduced into the wound cavity either immediately after the completion of the mastoid operation or from seven to ten days later.

There is considerable diversity of opinion as to whether skin-grafting should be employed or not, and also when it should be done.

This may be partially accounted for by the fact that although, theoretically, the application of skin grafts is easy, yet, practically, the technique is difficult. Those who favour skin-grafting point to the fact that healing of the wound may take place within five weeks, whereas, if grafting be not undertaken, cicatrization of the cavity, even under favourable conditions, can hardly be expected to occur before eight to twelve weeks.

The skin-grafting operation as suggested by Charles Ballance is generally performed as a second stage, some ten or more days after the

primary operation. This, from the patient's point of view, is a serious matter ; and the disappointment caused by the grafting not being always successful has induced many to give it up and to be content with what seems to be a more certain, though more prolonged, after-treatment.

More recently, however, it has been shown that in suitable cases skin grafts, if applied at the time of the completion of the primary operation, will take just as well as at a later date. This altogether alters the aspect of the case. If at the end of the primary operation it be certain that all the diseased bone has been removed and the cavity has been rendered aseptic, there can be no objection to the immediate application of skin grafts. If the result be successful, the period of after-treatment is considerably curtailed. If, on the other hand, it be not successful, the patient, beyond having a raw surface on his arm or leg for a few days, is no worse off than if the graft had not been applied.

Skin-grafting, however, cannot be done in every case. Two conditions are necessary for its success : firstly, that all the diseased bone has been removed ; and secondly, that the wound cavity is aseptic.

Immediate skin-grafting, therefore, should not be employed if, in addition to the chronic disease, there be acute inflammation of the mastoid process, or of the subcutaneous tissues covering it ; nor should it be done if it has been necessary to expose the dura mater over a large area, nor if there be any possibility of some subsequent intracranial complication. In such cases it may be justifiable to do skin-grafting after the acute symptoms have subsided. If, however, the case be progressing satisfactorily, the advisability of submitting the patient to a second operation should be a matter of careful consideration.

Disease of the labyrinthine wall of the tympanum, or around the orifice of the auditory tube, is also a contra-indication against grafting, as the graft, if applied, will not take over these areas. My opinion with regard to skin-grafting is that if it can be applied immediately after the completion of the primary operation it is good practice to do so, but if the conditions be such that they will not permit of this it should not be done at all.

Technique. *When the grafting is done at the completion of the mastoid operation.* The first step is to see that the mastoid wound cavity is rendered thoroughly aseptic and dry. All bleeding points in the soft tissues are arrested by means of pressure forceps. The mastoid cavity is then filled with hydrogen peroxide lotion, and afterwards syringed out with a warm saline solution, the cavity being dried with sterilized strips of gauze and finally packed from the bottom with a fresh strip.

The size of the graft, which is usually taken from the thigh, should be about 2 inches in width and 4 inches in length. The skin is cleansed

by washing it with soap and water, then with ether, and finally with normal saline solution, the part being afterwards dried with a sterilized towel. It does not matter what type of razor is used to remove the graft, so long as it is sharp. The chief point to observe, in order to secure success, is to see that the skin is kept uniformly stretched—the tighter the better. The technique of removal of grafts is described

FIG. 164. SKIN-GRAFTING OF MASTOID WOUND CAVITY AFTER OPERATION. Skin graft being transferred from the spatula to the mastoid cavity.

elsewhere (see Vol. I, p. 670). The graft taken from the leg is transferred to a large spatula and smoothed out over its surface. The auricle is now pulled forward, and the gauze strip is removed from the mastoid cavity. The spatula is laid across the surface of the cavity so that it rests on the anterior margin of the wound surface (Fig. 164). With a

sharp probe the edge of the graft, which just overlaps the spatula, is held in position at this point, the spatula being gently retracted so as to leave the graft stretched across the surface of the wound cavity. With

FIG. 165. BALLANCE'S 'STOPPER' FOR PUSHING IN THE GRAFT.

a 'stopper' (Fig. 165), the graft is now pushed inwards towards the tympanum.

A glass pipette (Fig. 166), having a curved beak, is then passed inwards beneath the graft until its point, directed downwards, lies within the tympanum (Fig. 167). Any blood which has accumulated between the bone and the graft is now sucked out, and in doing this, the graft becomes closely applied to the bone surface (Fig. 168). After removing the

pipette, any part of the graft which is not adherent to the bone is smoothed out over its surface. The tympanum and mastoid cavity are then

FIG. 166. PIPETTE FOR SUCKING AIR AND FLUID FROM BENEATH THE GRAFT.

plugged with a strip of sterilized ribbon-gauze, its end being brought out through the external acoustic meatus.

The posterior part of the graft, still projecting beyond the posterior margin of the wound, is now turned forwards so as to form a covering over the gauze filling up the wound cavity (Fig. 169). On the auricle being restored to its normal position, this portion of the graft is brought into contact with the subcutaneous tissues of the skin forming the post-aural flap, which now forms the outer wall of the mastoid cavity. The posterior incision is closed with sutures and a dry dressing and bandage are applied to the ear.

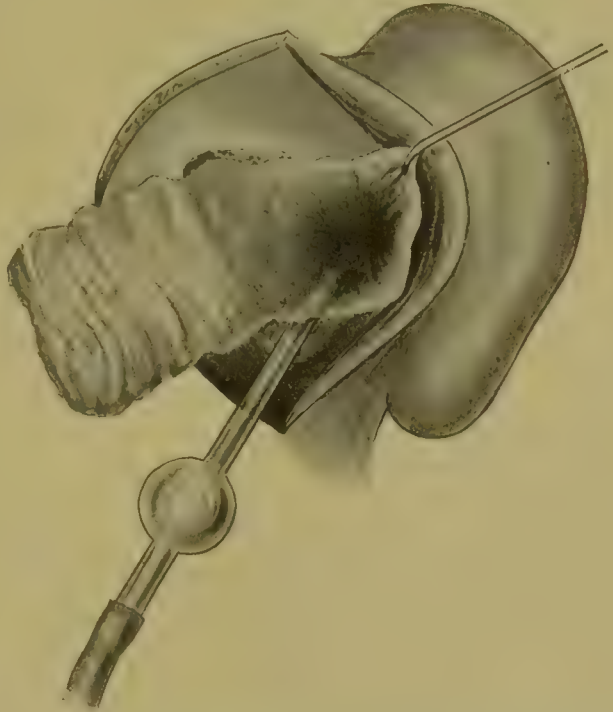

FIG. 167. SKIN-GRAFTING OF MASTOID WOUND CAVITY AFTER OPERATION. Skin graft in the act of being sucked into position by the pipette.

If skin-grafting be performed a week or more after the primary operation.

The post-aural wound, now healed, has to be reopened. In doing so there may be considerable bleeding, which must be arrested. The mastoid cavity is usually found to be covered with a fine layer of granulations. They are curetted away carefully, special attention being paid to the region of the auditory tube

and the floor of the tympanum. After removal of the granulations, the bone should appear uniformly smooth though somewhat vascular. If any points of carious bone be found they should be removed freely with the gouge or burr. Considerable time may have to be spent in arresting the oozing from the surface of the bone cavity. This is best done by washing out the cavity with hydrogen peroxide solution and then plugging it tightly for a few moments with gauze impregnated with adrenalin solution. The gauze is withdrawn in a few moments. If there still be oozing, the pressure will have to be repeated until it ceases. The method of applying the graft is the same as already described.

The outer dressing may be changed every second day, but the wound itself, if possible, should not be interfered with until the eighth day. If

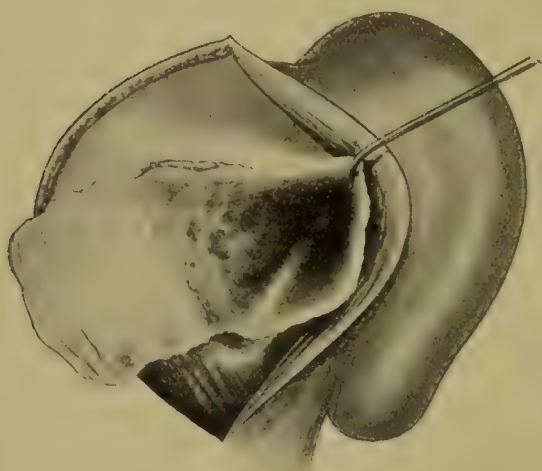

FIG. 168. SKIN-GRAFTING OF MASTOID WOUND CAVITY AFTER OPERATION. Skin graft in position.



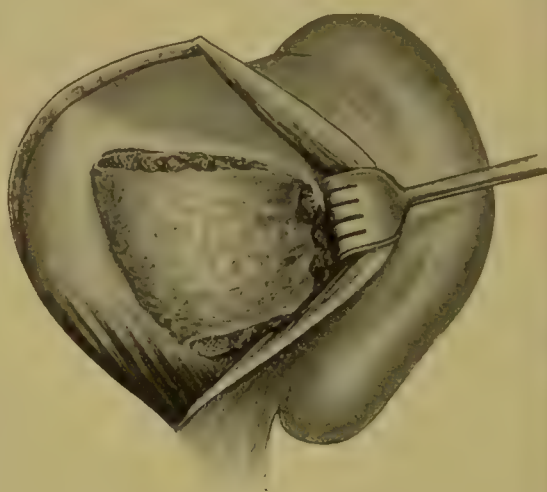

FIG. 169. POSTERIOR PORTION OF SKIN GRAFT COVERING OUTER SURFACE OF WOUND CAVITY.

asepsis has been obtained, the posterior wound has usually completely healed, so that the stitches can be removed at the first dressing. Owing to the secretion from within the cavity there may be a certain amount of odour, and as a rule some purulent discharge from the meatus. Under good illumination the strip of gauze is removed through the meatus by means of forceps. The ear is now syringed out with a weak solution of hydrogen peroxide and afterwards dried by mopping it out with small wicks of cotton-wool.

A speculum is next inserted into the meatus and the cavity thoroughly examined. Any portions of the graft not in absolute contact with the bone or which overlap the skin of the meatus will have died, and can be removed by forceps. Care, however, must be taken not to pull off these portions too forcibly, as in doing so other pieces of the graft may

be torn away. The external meatus is then plugged with a tiny piece of gauze and a dry dressing applied. If the graft has not taken and has died, it will be expelled at the first dressing on syringing.

In most cases the external layers of the graft desquamate and are removed at the first dressing : this does not mean that the graft has not 'taken'.

Further treatment consists in syringing and afterwards drying the cavity daily. From day to day the outer layers of the graft will gradually come away piecemeal. At the end of the second week the patient can usually go home and carry out the treatment for himself, but he should be seen by the surgeon at least once a week until complete healing has taken place. If the graft has not taken uniformly over the surface of the bone, small patches of granulations may be seen covering these areas. Under cocaine anæsthesia these patches should be curetted. If the granulations recur repeatedly, it means that there is some underlying carious bone, and that healing will not take place until the tiny fragment is eventually exfoliated.

Results. Statistics vary. There is no doubt that the results are better according to the experience of the surgeon with regard to grafting. If it be only applied in those cases in which it is certain that all the diseased bone has been eradicated at the primary operation, then the percentage of success with relation to failure is very high. If, however, skin-grafting be adopted as a matter of routine, the ultimate result is probably not so good as in a similar series of cases in which grafting has not been done.

Skin-grafting through the external meatus. This has been advised chiefly in order to avoid a second operation.

The technique of applying this graft is practically the same as that for transplanting a large graft. The same care must be taken to get the interior of the mastoid cavity aseptic and dry. To avoid a general anæsthetic, the small grafts may be removed from the arm or leg under local anæsthesia produced by a subcutaneous injection of Schleich's solution. The graft is transferred from a small spatula to the edge of the meatus and then coaxed into position within the cavity by means of probes. The grafts are kept in position by small pellets of cotton-wool covered with gauze. If successful, the grafting may shorten the duration of the after-treatment. It is not, however, so satisfactory a procedure as applying a large graft directly through the post-aural wound.

Stoddart Barr of Glasgow has introduced an ingenious method of getting grafts into position. The graft is manipulated over the end of a suitably bent glass tube, having attached to the other end a piece of rubber tubing with a glass mouthpiece or small rubber bag. The graft at the end of the tube is passed through a wide speculum to the inner

wall of the tympanum, when, by blowing air through the tube, the graft is spread out over the medial surface, including the tympanic walls, aditus, and tympanic antrum.

AFTER-TREATMENT OF THE RADICAL MASTOID OPERATION

If the posterior wound has been closed. Provided the temperature keeps normal and there be no pain nor head symptoms, the first dressing need not take place until the fourth or fifth day. By this time the edges of the skin incision may have united, so that the stitches can be removed, although occasionally the wound may have to be opened up to permit of drainage on account of septic infection. The withdrawal of the gauze from the acoustic canal may cause considerable pain, which, however, can be prevented by continuous irrigation of the ear before and during its removal.

After the gauze has been removed, the ear is mopped out with pledgets of cotton-wool. To relieve the pain a few drops of a sterilized 1% solution of cocaine may be instilled and left within the ear for a few minutes.

Under good illumination, the largest possible speculum is inserted into the meatal orifice. The cocaine solution is mopped out, and the cavity dried, in order that careful inspection of the deeper parts may be made. The chief point is to see that the flaps are in position. There may be slight oozing from the surface of the wound, but as a rule the bone appears almost white, owing to the fact that granulations have not yet begun to form. The wound is then packed gently and evenly with gauze and the ear protected again with an external dressing and bandage.

Until the first dressing has taken place, the patient should be kept in bed. After this, provided the condition be satisfactory, he may be allowed to get up for a few hours every day, the period being gradually increased; by the tenth day or so he is practically well. In an uncomplicated case there is seldom any shock or discomfort after the operation, so that frequently the patient is anxious to be up and about even before the first dressing has been performed. It is wiser, however, to insist on rest for the first few days.

The subsequent dressings should be done every second or third day, depending on the condition found. If the wound cavity be clean, and if there be no odour, it is sufficient to irrigate it with a simple saline or boric lotion. Granulations begin to cover the bone about the tenth day, when there may be some purulent discharge necessitating daily dressings. To keep the parts sweet, an ear-bath of hydrogen peroxide (10 vols. %) may be given, the ear being subsequently irrigated with a 1 in 5,000 solution of biniodide of mercury.

Provided the patient be doing well there should be no temperature, pain, nor headaches. If any of these symptoms occur, or if the patient feels ill, or has attacks of sickness and becomes drowsy, the surgeon should at once be suspicious of some impending intracranial complication.

If the case be progressing favourably and all the diseased area of bone has been completely removed, granulations do not become exuberant, but form a fine smooth layer over the wound surface, the last portion to become covered being the region of the lateral semicircular duct and the ridge forming the remains of the posterior wall of the bony meatus. Exuberant granulation tissue is significant of underlying bone disease. If patches be observed, a 10 % or stronger solution of cocaine should be applied to the part, which should afterwards be curetted. This process may have to be repeated on several occasions until, perhaps, a small spicule of bone is removed, after which granulations usually cease. As a rule the bone is completely covered with granulations by the fifth or sixth week. Meanwhile, owing to the growth of epithelium from the edges of the flaps, the raw surface within the wound cavity gradually becomes smaller, and with this there is diminished secretion.

The gauze packing can usually be discontinued about this period, or considerably earlier, perhaps even by the third week. In its stead an aqueous solution containing 50 % of rectified spirit, with 10 grains of boric acid to the ounce, may be instilled into the wound cavity after it has been cleansed and dried.

Complete cicatrization of the cavity should take place within two or three months, depending on the size of the cavity.

If the posterior wound has been left open, the first dressing should be done on the second or third day.

The subsequent treatment depends on each individual case. If the wound has been left open on account of its septic condition, or owing to the dura mater having been exposed and found covered with granulations, its edges may be brought together by sutures after a period of ten days or so, when the wound cavity looks clean, and the packing carried out through the meatus.

On the other hand, if the wound has been left open on account of bone disease involving the labyrinthine wall of the tympanum or region of the auditory tube, the packing should be continued through the posterior opening until the patches of carious or necrosed bone heal or are exfoliated. In these cases the granulation tissue tends to become fibrous in character in consequence of the necessary curettings, and eventually to form a thickened pad covering the inner wall.

After complete healing has taken place, the patient, before being dismissed, should be warned to visit the surgeon at least once in three months.

Owing to the large cavity being lined with epithelium, desquamation takes place to a greater or lesser extent, so that the wound cavity may gradually become filled with masses of epithelial débris or cerumen. In consequence the cavity may become septic, and on removal of the epithelial débris underlying ulceration may be found. This can usually be cured by aseptic treatment, but if granulations have already occurred, curetting and the application of trichloracetic and chromic acid may be necessary.

DIFFICULTIES AND DANGERS OF THE OPERATION

Anatomical difficulties. The chief difficulties are due to a middle fossa overlapping the antral cavity, a transverse sinus projecting far forwards and lying superficially, and a sclerosed mastoid having no landmarks to indicate the way into the tympanic antrum. Unfortunately these conditions are frequently associated.

Formerly it was advised that it was wiser not to proceed further if the antral cavity could not be discovered after chiselling to a depth of three-quarters of an inch. This advice, however, is no longer reliable, as by the combination of the Stacke, Wolf, or Küster-Bergmann method any anatomical difficulties should certainly be overcome.

An inexperienced operator may mistake a large mastoid cell for the antrum and in this way may get into difficulties. The opening into the antrum, however, can always be identified by passing a bent malleable silver probe in a medial and forward direction into the aditus. If only a large cell has been opened, the probe will show that it is a limited cavity.

Hæmorrhage. In the majority of cases this is more of an inconvenience than a danger, being chiefly due to a general oozing from the soft tissues. It is, however, very necessary that the surgeon should have a clear view of the deeper parts whilst operating. If he works blindly in a pool of blood he courts disaster.

The hæmorrhage is best prevented by first curetting away any granulation tissue and then packing the cavity firmly with a strip of gauze. If this be not sufficient, it may be again packed with gauze containing adrenalin solution. It will repay the surgeon to have a good assistant to keep the field of operation dry. Troublesome bleeding, coming from a small vessel in the bone, may be arrested by the local application of a small fragment of Horsley's sterilized wax (see Vol. I, p. 437).

Wound of the transverse sinus. This is a serious matter for two reasons: firstly, it may prevent completion of the operation; and secondly, it may lead to infection of the sinus.

If the sinus has already been exposed before the accident occurs, the surgeon promptly arrests the hæmorrhage by placing the forefinger

of his left hand directly over the wound in its wall and exerts sufficient pressure completely to obliterate the sinus at this point. With his finger kept in this position, the wound cavity is carefully dried, and, if there be sufficient room, a piece of sterilized gauze is then packed between the bone and the outer wall of the sinus, both above and below the site of the injury. If there be not enough room to do this, then the surgeon with his right hand, or the assistant, should punch away more bone by means of bone forceps. After the lumen of the sinus has been obliterated above and below the injured area, the finger may be removed. If the packing has been successful, there will be no bleeding; if there be still slight bleeding, it can be controlled by further pressure. If possible, this method should always be carried out, as it practically excludes any chance of after-infection of the sinus.

If the injury takes place before the sinus has been sufficiently exposed to permit of direct pressure with the finger, then the only thing to do is to press in a small strip of gauze and plug the opening. As to what should be done next is a matter of opinion. Some surgeons are content to leave the gauze *in situ*. The author prefers to expose the sinus further, as in the former case, and to make certain that it is obliterated above and below the injured area. No doubt, if the injury be slight, the pressure of the strip of gauze covering the puncture will be sufficient to control the hæmorrhage, and the patency of the sinus may be maintained on healing. At the same time, infection of the sinus has been known to take place, although the symptoms of this may not occur for ten days or two weeks after the operation.

If the sinus projects far forwards, the gauze plugs may so inconvenience the operator as to prevent him completing the operation, which therefore may have to be delayed for at least a week. If, however, the sinus be injured at an early stage of the operation and the symptoms for which it is being performed are urgent, then, in spite of all difficulties, the antrum, at any rate, must be opened to permit of drainage, the operation being completed at a later date.

Injury to the facial nerve. The nerve may be injured in any part of its course within the tympanum, or in its vertical course through the stylo-mastoid foramen. To avoid this injury, curetting of the tympanum should always be performed gently, and care should be taken not to chisel too low down,—the usual fault of the inexperienced.

Twitching of the face means that the nerve has been touched. If the patient be under deep anæsthesia, it is difficult to say whether the nerve has been injured or divided. In a case of doubt, it is wiser to discontinue the anæsthetic until the conjunctival reflex returns, when it can easily be demonstrated whether the facial nerve is affected or not.

If the injury be the result of curetting, it is wiser to do nothing. Recovery almost invariably takes place, owing to the fact that the paralysis has been caused by slight injury of the nerve. If, however, the nerve has been chiselled through, and the injury has occurred in its lower portion, it should be freely exposed over this area. The severed ends of the nerve should then be approximated and left *in situ*. In this case permanent paralysis is possible.

The after-treatment consists in avoidance of pressure in packing, the giving of strychnine internally, and faradism or galvanism to keep up the tone of the facial nerve and the muscles it supplies. Careful testing of the electrical reaction will show whether nerve regeneration is taking place or not. If the paralysis has existed for six months, and if in addition there be a definite reaction of degeneration, then the question of anastomosing the peripheral portion of the facial nerve to the accessory nerve, or what is more advisable, to the hypoglossal nerve, may be considered (see Vol. I, p. 452).

Injury to the labyrinth. Of the semicircular ducts the lateral is the more liable to injury. The cochlea may also be injured from violent curetting of the labyrinthine wall of the tympanum, or infected from dislodgement of the stapes; or it may even happen that a careless operator may inadvertently chisel through the labyrinthine wall of the tympanum itself. In consequence of these accidents, vertigo, vomiting, and nystagmus may persist for several days, but as a rule they gradually diminish and disappear.

The treatment is expectant. As a result of pyogenic infection, suppuration of the labyrinth may occur. Even if this does not take place, complete deafness may result.

Injury to the dura mater. The subsequent danger is meningitis, fortunately a rare occurrence. The immediate treatment is to irrigate the part with weak biniodide of mercury solution, and then to remove more bone over the site of the injury. The intracranial pressure will keep the dura mater in close contact with the bone, so that if subsequent infection occurs there will be free drainage. The site of injury should be carefully isolated from the general mastoid wound cavity by covering it with sterilized gauze. If signs of meningeal irritation occur, the wound should be inspected, and if there be any evidence of localised meningitis, it should at once be surgically treated.

RESULTS OF THE OPERATION

With regard to life. If, at the time of the operation, the disease be limited to the mastoid cavity, there should be no immediate danger to life.

With regard to recovery. (i) *The operation is successful.* Roughly

speaking, this occurs in at least 80 per cent. of the cases, complete healing taking place within eight to twelve weeks. If skin-grafting has been successfully performed the duration of healing may be considerably shorter. If the bone disease has been eradicated with complete healing of the cavity, the possibility of intracranial complications in the future can be excluded. On this account the patient may be considered as a healthy individual from an insurance point of view.

(ii) *The after-treatment may be prolonged.* The chief causes of delay in healing and continuance of the suppuration are sepsis and caries of some part of the bony wall, usually the labyrinthine wall or floor of the tympanum, or around the orifice of the auditory tube. In the former case ear-baths of hydrogen peroxide or of rectified spirit, or frequent syringing of the cavity with a weak solution of biniodide of mercury, and afterwards drying it and protecting it with gauze, may be sufficient to effect a cure. In the latter case the local condition must be treated.

Another condition delaying cure is reinfection from the throat through a patent auditory tube. In this case, although the mastoid cavity becomes lined with epithelium, mucous membrane may still cover not only the region around the orifice of the auditory tube, but the main portion of the tympanum. The chief object in these cases is to close the orifice of the auditory tube. Sometimes this can be done by curetting under cocaine; in other cases by actual cauterization. After closure has been obtained, the cavity should be dried and gently packed with gauze impregnated with boric acid or aristol powder.

Again, cholesteatomatous formation may be the immediate cause of relapses. In these cases it is very difficult to remove all the diseased tissue. Even although the patient may apparently be cured, yet, unless kept under close observation, recurrence of cholesteatomatous masses takes place, and frequently causes further caries of the underlying bone.

Finally, delay in healing may be due to careless after-treatment: if the cavity has not been properly packed, granulations spring up in the region of the aditus and gradually form a partition between the tympanic antrum and tympanum. If this takes place, further disease of the bone may occur owing to the retention of the secretion.

(iii) *Symptoms may occur pointing to some intracranial complication, and further operation may become necessary.*

With regard to hearing. The hearing power depends not only on the condition before operation, but also on the result of the after-treatment. The average hearing power after the removal of the malleus and incus is about 12 feet off for ordinary conversation. The same result should be obtained after the complete mastoid operation, provided there be no internal-ear deafness and provided the stapes be not already

ankylosed within the foramen vestibuli. If the patient, before operation, hears conversation at a greater distance than 12 feet he should be told that the hearing power may be reduced to this amount. If, however, there be considerable deafness, due to polypi or granulations blocking up the tympanum and acoustic canal, the hearing power may be improved by the operation. The ultimate hearing depends on the condition of the stapes within the foramen vestibuli: if it remains freely movable, the hearing power may be extremely good. The great object, therefore, of the after-treatment is to prevent the labyrinthine wall of the tympanum becoming covered with granulations which may become organized later into a fibrous pad covering the labyrinthine wall of the tympanum, and thus prevent movement of the stapes and, consequently, marked deafness. The prevalent idea that the hearing power is destroyed irrevocably, as a result of the complete operation, is quite wrong: equally so is the harmful statement that, as a result of this operation, complete restoration of the hearing can be obtained.

CHAPTER VII

OPERATIONS ON THE LABYRINTH

GENERAL CONSIDERATIONS

OWING to our more exact knowledge of suppurative disease of the labyrinth, it is now recognized that its occurrence is of far greater frequency than has hitherto been supposed; according to different authorities it is stated to occur in from 1 to 2 per cent. of all cases operated on for chronic middle-ear suppuration. It is a rare complication of acute middle-ear suppuration, but, as such, makes the prognosis very grave, as there is a greater tendency for the infection to spread to the meninges. On the other hand, it is a matter of experience that in the case of acute middle-ear suppuration, drainage of the middle ear and opening of the mastoid process usually results in subsidence of the symptoms of labyrinthine inflammation, because in many cases these symptoms are really due to hyperæmia of the labyrinth or to peri-labyrinthitis. This is an important point which should be remembered, as otherwise the labyrinth may be explored unnecessarily, with considerable risk to the patient's life. Other causes of labyrinthine suppuration are tuberculous disease of the temporal bone; a traumatic lesion, from fracture of the base of the skull, from unskilled attempts to extract a foreign body from the middle ear, or from injury to the labyrinthine walls during the performance of the mastoid operation.

The most frequent paths of the infection are through the lateral semicircular duct, labyrinthine wall of the tympanum, and the foramen vestibuli; or from direct extension of the inflammatory process through the bone itself, in rare cases the sequel of a deep-seated extradural abscess of the petrous bone.

Before deciding the question of operation every available means should be used to determine: (1) whether the symptoms are merely the result of disturbance of the labyrinthine function in consequence of suppuration still limited to the tympanum and tympanic antrum; (2) whether the labyrinthine lesion is localised or general; or (3) whether the labyrinthine suppuration is associated with some intracranial complication, more especially meningitis or cerebellar abscess.

Symptoms suggestive of labyrinthine suppuration are vertigo, vomiting, spontaneous nystagmus, and disturbances of the equilibrium. In

the more acute cases there may be loud tinnitus, pyrexia, rapid onset of deafness (with inability to hear high tuning forks and loss of bone conduction), facial paralysis, and deep-seated pain.

As the indications for the various operations on the labyrinth depend on the type of labyrinthitis present, and as the differential diagnosis frequently cannot be made without the aid of certain physical tests, it is essential for the surgeon to be acquainted with these tests, for the knowledge of which we are chiefly indebted to Bárány,¹ of Vienna.

The space at my disposal prevents me giving the physiological reasons for these tests, and it is only possible to state them briefly and point out their practical significance.²

I. The Rotation Test. This test depends on the movement of endolymph in the semicircular ducts during the act of rotation, during which only the canals lying in the horizontal plane are affected. The act of rotation produces nystagmus, and, to obtain the maximum effect, the patient should be revolved ten times, at the rate of one revolution in two seconds. The *after-nystagmus*, after the rotation ceases, lasts between 30 and 40 seconds.

To test the lateral semicircular ducts, the patient sits upright, with the head bent forward 30 degrees, this bringing the lateral semicircular ducts into the *horizontal* plane. On rotating the patient to the right, a *horizontal* after-nystagmus will be elicited to the left, which is increased in intensity if the patient turns the eyes towards the left side. On the patient being rotated to the left, nystagmus is produced towards the right side. If both lateral ducts be normal, the duration of the nystagmus on each occasion should be about equal. If one duct is not functioning the nystagmus will be markedly diminished towards that side when the patient is rotated to the opposite (the sound) side; whilst if the patient be rotated to the affected side, the duration of the nystagmus towards the sound side will remain normal.

Similarly, to test the vertical ducts, the patient should be rotated in the same manner, the head now being bent 90 degrees forward and inclined so that the face looks towards the right or left shoulder; in the former case the right superior and left posterior ducts lie in the horizontal plane; in the latter, the left superior and right posterior ducts will now occupy this position. Rotation normally will cause a *rotatory* nystagmus towards the side opposite to the direction of rotation, but if one side be non-functioning the nystagmus will be diminished towards the affected side, on rotating the patient towards the sound side.

In a circumscribed lesion of the lateral semicircular ducts this test

¹ *Physiologie und Pathologie des Bogengang-Apparates beim Menschen.*

² *The Labyrinth*, Braun and Friesner, 1913.

may be a matter of importance. Supposing the right lateral semicircular duct is found to be non-functionating, the test should then be applied to the vertical ducts. If they are found to react normally, the diagnosis of a localised lesion can be safely inferred. On the other hand, if the lateral semicircular duct is found to be normal, it is not necessary to apply the test to the vertical ducts, as there is no evidence at present that circumscribed lesion of these ducts can occur without involvement of the lateral semicircular ducts.

2. The Caloric Test. The ear is gently irrigated with hot or cold water. No pressure must be used. It is best to irrigate by means of a slow continuous stream. Bárány states that the cold water should be 30° centigrade (86° Fah.). A lower temperature may be used to bring about a more rapid reaction, although this may produce great discomfort to the patient by causing nausea and vomiting. For the hot-water test, the temperature should be about 110° Fah., and is chiefly used in cases where spontaneous nystagmus is present. The average time required to produce nystagmus is 30 to 40 seconds, and in a normal case it has duration of about two minutes. To obtain the best results the duct to be tested must be in the *vertical* plane. To test the lateral semicircular duct the head is tilted about 60 degrees backwards and inclined 45 degrees towards the affected side. With cold water, a horizontal nystagmus to the opposite side is obtained; with hot water, to the same side. If no nystagmus is obtained the lateral semicircular duct is non-functionating. To test the vertical ducts the head is thrown forward 90 degrees—that is, 30 degrees forward from the vertical plane. If the vertical ducts are intact, a rotatory nystagmus will be obtained; if they also are non-functionating, nystagmus will not be obtained.

3. The Fistula Test. This test depends on there being a fistula through the labyrinthine bony wall (usually the lateral semicircular duct) whilst the labyrinth itself is still functionating. On inserting the tip of a Politzer bag into the meatus, or placing a Bier's cup over the auricle itself and then compressing the air, nystagmus and movements of the eyes will be produced. The result depends on the position of the fistula; as a rule, the eyes deviate in the opposite direction to the nystagmus, which is of the horizontal rotatory type. Nystagmus produced by suction is weaker than, and is in the direction opposite to, the nystagmus produced by compression. If the labyrinth is non-functionating, the fistula test will be negative. On the other hand, in cases in which the rotation and caloric tests fail, this test may be positive, and then becomes of very great importance as an aid to diagnosis.

Spontaneous nystagmus occurs in recent cases of labyrinthitis if the affected labyrinth is still functionating, or if sufficient time has not yet

elapsed (after the affected labyrinth has become non-functionating) for the sound labyrinth on the opposite side to compensate fully for the loss of function on the affected side.

Spontaneous nystagmus is affected by the rotation and caloric tests. In these cases Bárány uses a 'fixator' which consists in a head band to which is attached a horizontal rod (about 6 inches in length) which can be moved from side to side. At its farthest point is fixed a vertical rod ending in a small knob. The rod is turned towards that point at which the spontaneous nystagmus disappears when the patient fixes his gaze upon it. Immediately after the rotation and caloric tests, the patient once more fixes his gaze upon the vertical rod, and the amount of nystagmus elicited by the test is then estimated.

In the majority of cases the nystagmus is directed to the sound side and is of the combined rotatory and horizontal type. In the earliest stages of the disease, especially in a circumscribed lesion of the lateral semicircular duct, nystagmus may be directed to the affected side. When the affected side becomes non-functionating, the nystagmus is directed to the sound side and becomes more marked if the eyes be turned to that side: conversely, on directing the eyes away from the sound towards the affected side, it is diminished or even arrested. It is characteristic of vestibular nystagmus that it tends to diminish in intensity, whereas nystagmus produced by a cerebellar lesion tends to increase in intensity during the progress of the disease.

Associated with vestibular nystagmus are vertigo and ataxia, which bear a definite relationship one to the other. Thus, a patient suffering from acute labyrinthitis on the right side will have a nystagmus directed to the left side (the sound side), the surrounding objects appearing to rotate towards the left (the sound side), and the patient himself to turn or fall gradually towards the right (the affected side). A patient with vestibular nystagmus tends to fall in the direction opposite to the nystagmus. Thus, if the nystagmus is to the left, he will fall to the right; if the head is turned towards the left shoulder, he will tend to fall forwards; and if the head is turned towards the right shoulder, he will tend to fall backwards. In cerebellar abscess, the nystagmus is usually directed to the side of the lesion and the patient also tends to fall to this, the affected, side.

Hearing tests. These are of importance. Unless the patient is completely deaf—that is, unless he fails to hear any of the tuning forks either by air or bone conduction—a general suppurative labyrinthitis should not be diagnosed. In a circumscribed lesion of the lateral semicircular duct, the hearing may not be affected, and if so, only to a certain degree. In diffuse serous labyrinthitis, which closely

simulates suppurative labyrinthitis, some remnant of hearing nearly always remains.

Indications for operation. 1. **In non-suppurative labyrinthitis.** (a) *To relieve vertigo.* This operation was first introduced into this country by Richard Lake,¹ who removed the roof of the lateral semicircular duct, and then enlarged the opening along the duct into the vestibule, the roof of which he also thoroughly removed. The stapes was then extracted to make a counter-opening. If the patient is already completely deaf, this operation may be justifiable to relieve the vertigo. If, however, there be considerable hearing power in the affected ear, an operation should not be undertaken unless the patient clearly understands that as the result of this operation he will become completely deaf. Before any such operation is suggested, it is essential to make certain that the attacks of vertigo originate from some lesion within the semicircular ducts.

(b) *To relieve tinnitus.* Extirpation of the cochlea has been suggested by Lake and Milligan for this affection, but it cannot be recommended except as an extreme measure, as this surgical procedure, although successful as an operation, has been very disappointing with regard to curing or even relieving the tinnitus. Apparently it is impossible to state in which cases it will do so.

If tinnitus and vertigo co-exist, then a complete labyrinthectomy may be of some value. It is necessary, however, to wait for further reports from the various clinics before a definite opinion can be formed as to whether such operations are justifiable or not.

2. **In suppurative labyrinthitis.** Under this general term is included (i) a circumscribed lesion (a) of the semicircular ducts and (b) of the cochlea; (ii) diffuse suppurative labyrinthitis.

Although much attention has recently been directed to these operations, opinions still differ with regard to their indications and to their technique.

It can, however, be stated definitely that the labyrinth should not be opened unless the signs and symptoms of a suppurative lesion are clearly present: to open a normal labyrinth in the course of a middle-ear sup-puration often leads to a fatal issue. In *acute* inflammation of the labyrinth, operation should only be undertaken as an extreme measure, as there is no doubt that the risk to the patient's life is much greater during the acute stage than in the chronic stage: in the latter case, the inflammatory adhesions have already shut off the infective labyrinth from its communications with the intracranial cavity.

The indications, therefore, of these operations are best discussed by considering each type of labyrinthine lesion.

¹ *Lancet*, January 6, 1906.

(i) **A circumscribed lesion of the semicircular ducts.** It is now universally accepted that an operation should only be undertaken if the labyrinth is non-functionating. If the labyrinth be functioning, it is sufficient to perform the complete mastoid operation, the erosion of the semicircular duct being left severely alone. In the majority of cases the symptoms will then subside, but if, subsequently, a general labyrinthitis occurs, further operation must be undertaken.

(ii) **Diffuse suppurative labyrinthitis.** The patient may come under observation in the *acute* or *latent* stage, during the course of an acute or chronic suppuration of the middle ear, or as a sequel to some operative procedure on the middle ear.

(1) *In the acute stage.* (a) If occurring in the course of acute middle-ear suppuration, the mastoid cells should be opened and the tympanic membrane freely incised. Provided there are no signs of meningeal irritation, nothing further should be done, in the hope that the symptoms of labyrinthine inflammation may subside. Continuance or increase of the symptoms may require further operation in order to prevent meningeal infection.

(b) If the acute symptoms arise during the course of a chronic middle-ear suppuration, the complete mastoid operation should be performed and the labyrinthine wall of the tympanum and region of the semicircular ducts carefully inspected to see if there be a fistula, granulations, or exudation of pus. If there is no actual disease of the labyrinthine wall, it is wiser to wait in order to see if the symptoms subside rather than to operate at once; their continuance means operation, especially if the labyrinth is proved to be non-functionating.

(c) If symptoms of acute labyrinthine suppuration occur immediately after the mastoid operation (usually the result of dislocation of the stapes or injury to the promontory and semicircular ducts), or in consequence of an unskilled attempt to extract a foreign body, opinions differ as to whether the labyrinth should be opened or not. Alexander, of Vienna, considers this should be done. Personally, I think it wiser to wait, to see if the symptoms subside, and only to operate on the labyrinth when it is certain that acute labyrinthitis or symptoms of meningeal irritation are present. I have recently published a case of this type,¹ in which the superior semicircular duct was deliberately cut through in order to obtain room to search for and to drain an extradural abscess situated at the apex of the petrous bone. As a result of this procedure there was diffuse serous labyrinthitis, but the patient made a good recovery.

(2) *In the latent stage.* (a) Operation is indicated if, in the course

¹ *Lancet*, April 19, 1913.

of *chronic* middle-ear suppuration, there is a definite history of labyrinthine inflammation and the tests show that the labyrinth is non-functionating. (b) If, on performing the complete mastoid operation, obvious inflammation of the labyrinth be discovered, such as a fistula, granulations, or pus exuding from the labyrinthine wall of the tympanum, foramen cochleæ, or foramen vestibuli, or from the semicircular ducts (unless the lesion in this case be definitely localised). (c) If there are definite symptoms of cerebellar abscess and the labyrinth be non-functionating.

Surgical anatomy. The facial canal, it will be remembered, extends horizontally backwards above the labyrinthine wall of the tympanum, and passes downwards superficially to the inferior portion of the vestibule, lying between the foramen vestibuli below and the ampullary ends of the lateral and superior semicircular ducts above. The nerve then extends directly downwards towards the stylo-mastoid foramen, being situated deeply within the posterior meatal wall.

Of the semicircular ducts, the lateral is the most prominent and the only one visible during the performance of the ordinary mastoid operation, its lateral border forming the medial and inferior boundary of the aditus, and usually recognized as a white eminence. The superior semicircular duct can only be seen on careful removal of the overlying bone; its ampullary end is found lying just above that of the lateral duct. It forms the highest point of the labyrinth, becoming fused with the innermost portion of the tegmen tympani, and is in such close relationship with the superior surface of the petrous bone as to cause a smooth elevation on its surface. It is at this point in the operation for removal of the semicircular ducts that the greatest risk is encountered of breaking through the petrous bone and of injuring the dura mater, which at this situation is very adherent to the bone and tears readily.

The posterior semicircular duct lies at right angles to the lateral duct, and is best exposed by careful removal of bone just posterior to the latter.

The lateral half of the first whorl of the cochlea is formed by the labyrinthine wall of the tympanum. Anteriorly it is in close relationship with the carotid canal, whilst below lies the dome of the jugular fossa. Medially the modiolus is only separated from the internal auditory meatus by a very fine rim of brittle bone, which can easily be broken; a mishap which may permit of escape of the cerebro-spinal fluid, and also of possible infection of the meninges through the internal meatus.

Methods of operation. Opinions still differ with regard to the method of operation, but it is now universally accepted that a free opening into the vestibule is essential after operating on the semicircular

ducts. If this is not done, sufficient drainage will not be obtained, and such an operation, instead of removing the danger of infection to the meninges, may indeed increase it. On the other hand, it is seldom necessary to remove the semicircular ducts in their entirety.

It is also an undecided question whether the cochlea should always be opened after opening the vestibule. Since free opening of the vestibule will in itself cause complete deafness, if not already present, the only reason for not opening the cochlea is to avoid further risk of infection through it to the meninges. The risk of opening the cochlea, if properly performed, is less than the risk of leaving it unopened, after an operation in the vestibule and semicircular duct. If, after such an operation, no counter-opening has been made through the promontory, and septic infection of the cochlea occurs as the result of the vestibular operation, the danger of meningitis ensuing is a very real one.

Technique of operation. Whatever operation be adopted, the first step is to perform the complete mastoid operation. The chief difficulty is to expose the field of operation so as to obtain sufficient room for the necessary manipulations. To do this the following steps should be carried out. The tip of the mastoid process and the remains of the posterior wall of the acoustic canal are removed to their extreme limit without injury to the underlying facial nerve. The floor of the acoustic canal is also chiselled away until the lower level of the tympanum is brought freely into view, the amount of bone removed depending on the anatomical condition found. To expose the anterior portion of the tympanum the skin incision is extended slightly forwards, but not far enough to wound the temporal artery, the soft tissues being then separated from the bone and the auricle pulled still further forwards and downwards.

Skin meatal flaps are now fashioned—either the Y-shaped flap or Stacke's flap (see p. 234)—and are afterwards kept in position by means of sutures. Good illumination is necessary, and for this reason a head-light should be used. One assistant is employed to retract the soft tissues from the wound, another to keep it as dry as possible.

Curetting away of a localised lesion of the labyrinthine wall. It has been already stated that, provided the labyrinth is still functioning, it is not justifiable to explore it on the mere discovery of an erosion of the semicircular duct. At the same time, if a definite fistula from which granulations protrude is present, a small fragment of bone may be chipped away, the granulations being afterwards removed by the curette. Unless pus is found to exude, it is not necessary to do anything further at the moment, but if, at a later period, symptoms of labyrinthine infection occur, then it will be necessary to explore the semicircular

duct and vestibule further, the extent of the operation depending on what is discovered at the time of the operation.

Sometimes it is impossible to make an examination of the labyrinthine wall of the tympanum before operation, owing to the acoustic canal being filled with polypi or granulations, and consequently an unsuspected fistula of the promontory may only be discovered on performing the complete mastoid operation. Not infrequently these cases are tuberculous in origin and are accompanied by facial paralysis. Provided there be no labyrinthine symptoms, it is sufficient to curette out the granulations, but only gently. Violent curetting may break through the barrier between the infected area and the internal meatus and so lead to meningitis. It is wiser to curette too little than too much, but if the fistula in the labyrinthine wall of the tympanum be small, the opening must be enlarged.

A further condition which may be met with is necrosis of a portion of the labyrinthine wall of the tympanum, of the walls of the vestibule, or of the semicircular ducts. If the sequestrum is not loose at the time of operation, it should

be left *in situ*, provided there be no intracranial symptoms. After the operation, the wound cavity should be kept open, so that the sequestrum can be removed after it has separated from the living bone.

Opening of the vestibule with partial or complete removal of the semicircular ducts. This can be done either above or below the facial nerve, called by West and Scott¹ 'superior' and 'inferior' vestibulotomy.

Superior vestibulotomy. The exposed portion of the lateral semicircular duct is first identified, and its eminence is then removed. This is best performed by means of a small gouge and mallet, the direction of

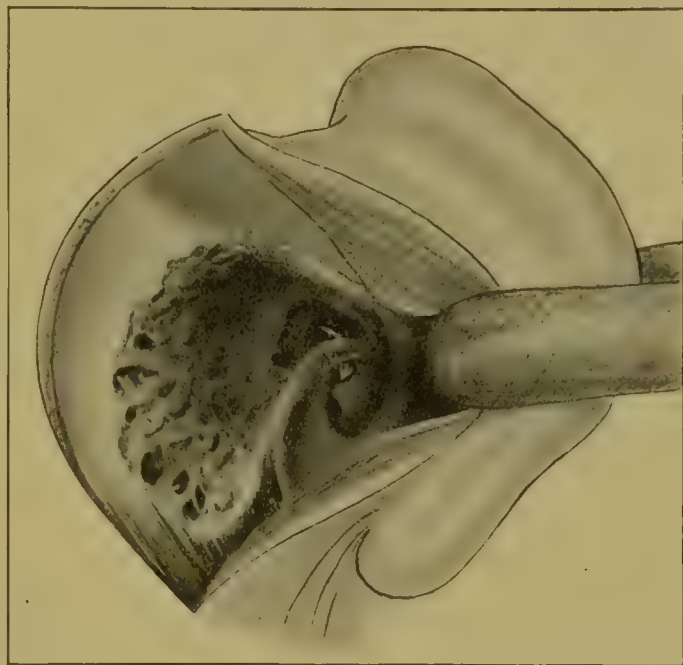

FIG. 170. OPERATION UPON THE LABYRINTH. To show the opening into the vestibule above the facial nerve with partial or complete removal of the semicircular ducts. The arrow passes behind the facial canal between the vestibule and the foramen vestibuli.

¹ *Proceedings of the Royal Society of Medicine, Otological Section, April 1908.*

the instrument being parallel to the plane of the canal. The bone is removed in small layers as, owing to its brittleness, it is very apt to splinter and involve the facial canal. Once a sufficient opening has been made so as to expose the interior of the canal, it is followed forwards and upwards until its ampulla is opened. After this has been done, a fine probe, bent at right angles, is passed into the opening, and the limits of the vestibule are made out as far as possible. The bone is then removed in an upward direction until the ampulla of the superior

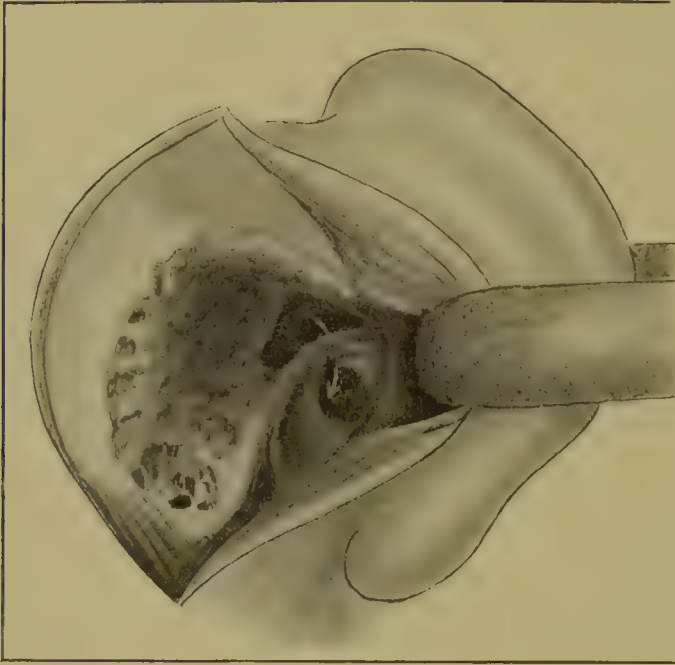

FIG. 171. EXTIRPATION OF THE LABYRINTH. The vestibule is freely opened and the greater portion of the semicircular ducts and cochlea is removed.

semicircular duct is reached. The opening may then be extended backwards so as to remove the lateral wall and roof of the vestibule—that is, the portion of bone which lies between the ampullæ of the superior and lateral semicircular ducts. The opening must be sufficiently free so as to expose to view the inner portion of the vestibule. During each step of the operation a clear view must be obtained. The lateral margin of the lateral semicircular duct should be left intact to avoid injuring the facial canal.

This is practically Jansen's original intratympanic operation. He also advocates another method of reaching the vestibule posteriorly by tracing the lateral semicircular duct backwards and following it round to its posterior inner opening into the vestibule, which is then opened by removal of the bone parallel to and above this semicircular duct.

Inferior vestibulotomy consists in removal of the stapes, if this ossicle be present, and in cutting away the bone between the foramen vestibuli and the foramen cochleæ rotunda. No bone should be removed above the foramen vestibuli. The advantage of this method of opening the vestibule is that the first half-whorl of the cochlea can also be opened by removing the anterior portion of the labyrinthine wall of the tympanum.

Hinsberg also recommends this method as the first stage of opening the labyrinth. After removal of the labyrinthine wall of the tympanum, he inserts a small probe, bent at right angles, into the opening. This is passed behind the facial canal and 'bridge' of bone, and serves to indicate the position of the roof of the vestibule.

Double vestibulotomy consists in the combination of both superior and inferior vestibulotomy.

Extirpation of the labyrinth. This consists in *complete* removal of the semicircular ducts, cochlea, and vestibule, leaving only the facial canal intact. Richards,¹ of America, is the chief exponent of this method.

Removal of the semicircular ducts is an extremely difficult and tedious procedure. When possible, the outlines of the ducts are first

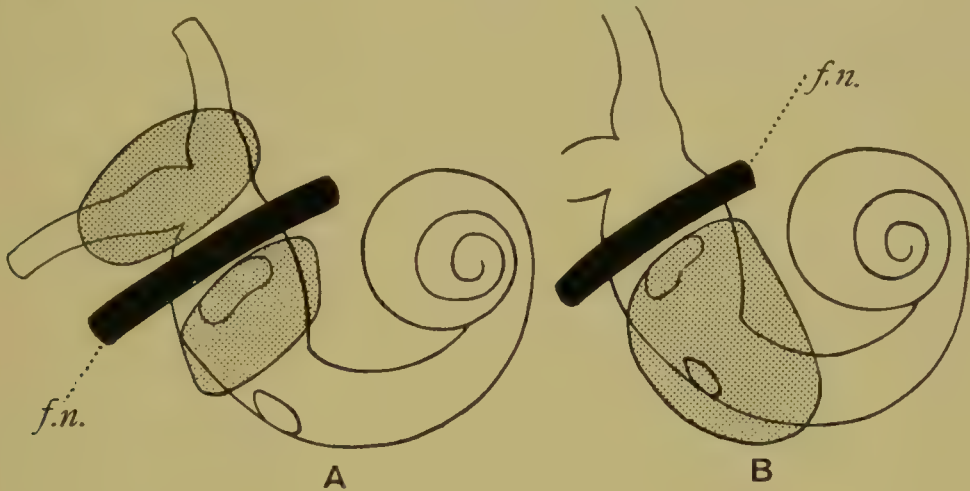

FIG. 172. DIAGRAMS TO ILLUSTRATE THE AREAS CONCERNED IN A, DOUBLE VESTIBULOTOMY; AND B, INFERIOR VESTIBULOTOMY WITH PARTIAL REMOVAL OF THE COCHLEA. *f.n.*, facial nerve. (After West and Scott.)

defined. Unfortunately, the bone is sclerosed in the majority of cases, rendering an anatomical exposure of the ducts an impossibility. The lateral duct is followed backwards, its lateral upper wall being removed to expose its interior. Similarly, the superior duct is explored upwards and inwards, special care being taken not to tear the dura mater, which at this point is very adherent to the superior arcuate eminence—that is, the roof of the superior semicircular duct.

The opening and removal of the posterior semicircular duct is best effected just behind the semicircular duct, by following it upwards and forwards until it reaches the superior duct. The solid bone which lies between the planes of these three ducts Richards describes as the 'solid angle'. If the bone be here removed in a forward and downward direction, the vestibule will be entered.

¹ *Trans. of the American Laryng., Rhin., and Otol. Society*, 1907.

Before extirpating the cochlea, it is essential, according to Richards, to define the exact position of the carotid artery by exposure of its canal; to do which the removal of the floor of the acoustic canal and the convexity of the innermost portion of its anterior wall together with the lip of bone overhanging the mouth of the auditory tube and evulsion of the tensor tympani muscle are necessary. These extreme measures, however, are not generally adopted, although frequently the floor and part of the anterior wall of the innermost portion of the acoustic canal must be removed.

In removing the first whorl of the cochlea, a small sharp gouge is used, the labyrinthine wall of the tympanum being removed in a forward direction until the carotid eminence is reached. The remainder of the cochlea is situated further forward and is much more deeply placed. To expose it, the bone is chipped away in a downward and forward direction, as its apex forms the most prominent part of the anterior inner surface of the tympanum, being situated internally to the orifice of the auditory tube and just above and behind the knee of the internal carotid canal.

West and Scott also advise that the cochlea should be opened at its lateral and posterior surface, but that the lower and lateral part of the cochlear capsule should not be interfered with. Great care must be observed not to fracture the modiolus, as, if this be done, infection of the meninges may occur.

If it be necessary to remove the ridge of bone carrying the facial nerve, Richardson shaves down the roof of the Fallopian canal by means of a curette with a cutting edge, in the direction from above downwards parallel to the course of the nerve. When the nerve is exposed, it is gently raised from its bed and the portion of the bridge lying between the vestibule and fenestra vestibuli is then removed.

Neumann's operation. Neumann's operation deserves special mention, as it is specially designed as an operation of emergency in order to expose the posterior surface of the petrous bone as far forward as the internal acoustic meatus, especially in those cases in which a localised meningitis of the posterior fossa or a cerebellar abscess has been diagnosed.

The complete mastoid operation is performed. The transverse sinus is exposed, the triangular area of bone situated between it and the tegmen tympani and roof of the middle fossa being removed so as to expose the dura mater of the posterior fossa between the transverse sinus behind and the semicircular ducts in front. The posterior surface of the petrous bone is then gradually cut away by means of a chisel or gouge in a forward direction until the posterior semicircular duct is exposed. The duct may first be recognised as a short vertical tunnel.

As the bone is cut through, two small circular openings will be seen, representing cross-sections of its upper and lower limits. The posterior segment of the lateral semicircular duct is then exposed and its lumen opened. The bone is still further removed in a forward direction parallel to the anterior wall of the posterior fossa, until the vestibule is reached. The dura is carefully separated from the petrous bone by means of a periosteal elevator. In doing so it is very easy to tear the dura mater, which at this point is very adherent to the bone. A guide to the vestibule can be obtained by passing a fine probe through the posterior limb of the lateral semicircular duct, which, during the operation, is seen midway between the two openings of the posterior duct. The vestibule can also be opened, as described in superior vestibulotomy, namely, at the junction of the lateral and superior semicircular ducts. Neumann removes the petrous bone until he has reached the posterior wall of the internal acoustic meatus and has actually exposed the facial and acoustic nerves. Most operators are not so bold. The operation is completed by performing inferior vestibulotomy to act as a counter drainage.

The chief advantage of this method, as already stated, is the exposure of the dura mater and posterior fossa. In this way an extradural abscess may be discovered ; if there be symptoms of localised meningitis, the dura mater can be incised ; or if a cerebellar abscess has been diagnosed, the result of the internal-ear suppuration, the brain may be explored at this point (see p. 313).

Whatever operation has been performed, the medial wall of the vestibule and cochlea should always be carefully examined in order to see if any pus is exuding through a fistula from the intracranial cavity. If so, it means that in addition to the labyrinthine suppuration there is an extradural abscess of the posterior intracranial fossa, drainage of which is essential in order to obtain a complete recovery.

After the operation has been completed, the cavity should be filled with hydrogen peroxide and then gently syringed out with weak biniodide solution, finally dried, and lightly packed with sterilized gauze.

After-treatment. If the suppuration has been limited to the internal ear, a successful result may be expected if the symptoms subside rapidly as a result of the operation. If there has been complete destruction of the labyrinth before operation, its performance should give rise to no symptoms of shock nor further disturbance of equilibrium.

In the majority of cases, however, owing to the nerve-terminals being still in a state of activity, the irritation set up as a result of the operation may cause increased attacks of nystagmus, vertigo, and vomiting. The vomiting is the first symptom to disappear, and then the nystagmus ; but complete recovery of equilibrium may not occur for a considerable period,

during which time the patient, though otherwise well, may still have a slightly staggering gait.

If the operation has been limited to the lateral semicircular duct, and the hearing power still exists, the after-treatment should be carried out as already described in the complete mastoid operation. If, on the other hand, the cochlea has been interfered with, or if it be certain that there is no longer any hearing power, then there is no object in trying to preserve the patency of the tympanum, which in this case may be allowed to granulate up from its depth like an ordinary surgical wound.

The immediate anxiety of the surgeon after the operation is the possible onset of meningitis or the presence of a cerebellar abscess, which will necessitate further operation unless otherwise contra-indicated.

Comparison of the operations. The operation of *double vestibulotomy* as described by West and Scott can be accepted as the standard operation for internal-ear suppuration.

Jansen's operation, limited to the labyrinthine vestibule, is no longer generally practised, as it is considered that there is greater risk to the patient's life if the inferior portion of the vestibule and cochlea is not also drained.

Richards's operation is the most complete but the most difficult to perform. It is only indicated in the chronic mild forms of suppuration and in non-suppurative cases where an attempt is being made to cure tinnitus and vertigo by complete extirpation of the labyrinth.

Neumann's operation is most suitable for urgent cases, especially if an extra- or intra-dural lesion of the posterior fossa be suspected, but if no such lesion exists, an increased risk of causing meningitis is thereby incurred.

Intracranial complications. If, in addition to the labyrinthine suppuration, intracranial suppuration be suspected, the labyrinth should first be explored; but when possible the operation should be arrested at this point to see if the symptoms subside. If they continue, the exploration of the intracranial cavity can then take place through the internal ear, after a delay of twenty-four hours or more.

Of the intracranial complications, meningitis is most frequent, and next in order cerebellar abscess. In addition, thrombosis of the bulb of the jugular vein may take place from infection through one of the smaller tributary veins; or a localised extradural abscess may be found situated along the posterior portion of the petrous bone in consequence of direct extension of the infection through the internal acoustic meatus, or as a result of empyema of the endolymphatic sac. This latter condition is almost impossible to diagnose, but may be discovered accidentally if the

vestibule is opened by the posterior route according to Neumann's method.

Difficulties. The chief difficulties are anatomical, and the inability to obtain a clear view owing to general oozing of blood.

The first is generally due to insufficient removal of bone ; the second can usually be controlled by means of good assistants and the frequent employment of hydrogen peroxide or of adrenalin solution.

Dangers. *Injury to the facial nerve.* This, as might be expected, is not infrequent. If a burr be used, the nerve may be completely torn across and permanent paralysis may result. If, however, the gouge and mallet be employed, complete recovery usually takes place, as the injury seldom consists in complete destruction of the nerve.

Opening up of the internal meatus. This may be accompanied by a gush of cerebro-spinal fluid. There is nothing to be done except to try and keep the part as clean as possible and see that there is free drainage. Undoubtedly, as a result of this mishap, death has afterwards occurred in consequence of septic meningitis.

Injury to the internal carotid or bulb of the jugular vein. These are possibilities which, however, should not occur if ordinary care is taken.

Prognosis. The prognosis of labyrinthine suppuration is always grave, owing to the frequency of intracranial complications.

The most favourable cases are those in which the disease is localised and is of chronic duration. The most unfavourable are those in which acute suppurative labyrinthitis is accompanied by extensive bone disease.

The mortality, in cases not operated upon, is very high ; but as a result of operation, and owing to increased knowledge and improved technique, the mortality has been reduced to less than 10 per cent. In the majority of cases the ultimate fatal result cannot be put down to the operation itself, as the patient is frequently seen too late—that is, after intracranial complications have already occurred. There is no doubt that the death-rate will diminish proportionately according as the necessity of operating early becomes more and more recognized.

With regard to hearing, extensive operations upon the labyrinth lead to complete deafness ; nor, indeed, can recovery of hearing be expected except in those cases in which the disease and operations have been limited to a localised lesion of the semicircular ducts, and even then recovery of hearing is exceptional, if the membranous canal is affected.

INTRACRANIAL DIVISION OF THE ACOUSTIC NERVE

Wallace and Marriage¹ first reported such a case, operated on to relieve tinnitus and vertigo, but the patient died three weeks later.

Lake² quotes eight cases, by various surgeons, in which there were two successful results, three failures, and three deaths.

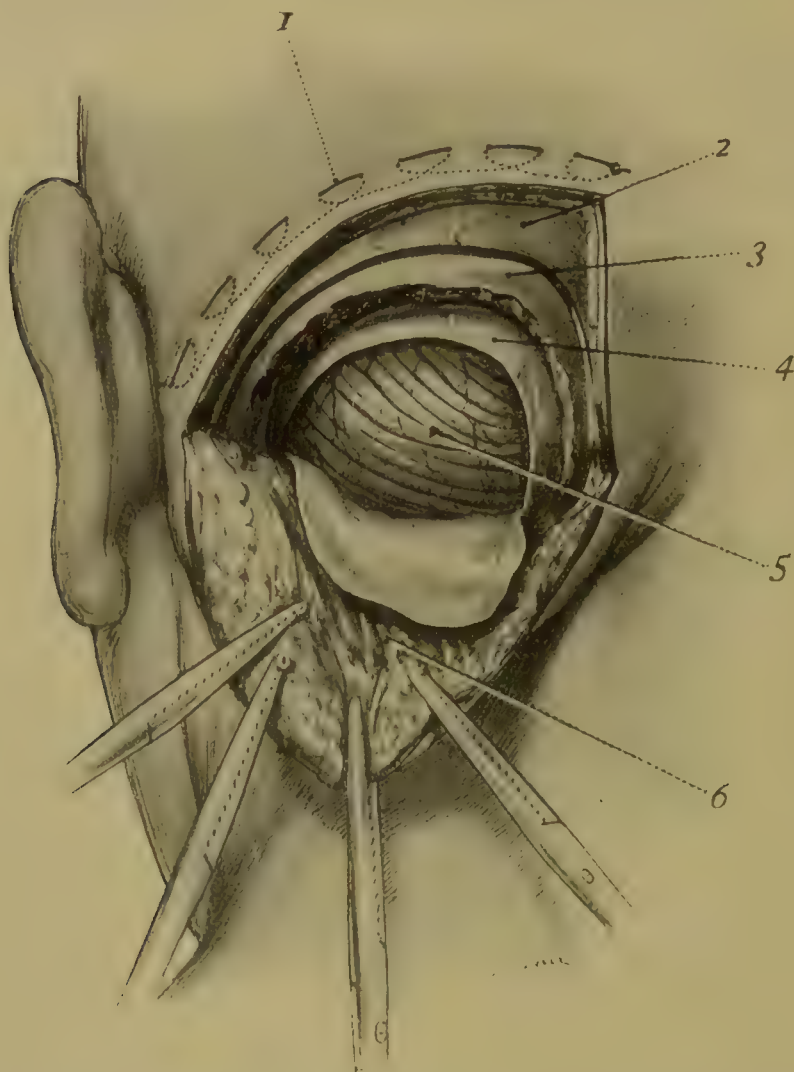

FIG. 173. INTRACRANIAL DIVISION OF THE ACOUSTIC NERVE. *First stage of operation.* Showing exposure of left lobe of cerebellum. 1, Continuous overlapping silk suture; 2, Pericranium; 3, Bone; 4, Dura mater; 5, Cerebellum; 6, Musculo-cutaneous flap. (After Chas. H. Frazier.)

Recently Frazier,³ of America, has again suggested this procedure as a means of relieving aural vertigo. The operation, however, is so severe, and the risk of facial paralysis or meningitis is so great, that it is doubtful

¹ *Lancet*, i. 1907.

² *B. M. J.*, October 16, 1909.

³ *Surgery, Gynecology, and Obstetrics*, November 1912.

whether it will ever be accepted as being justifiable. Personally, I have never performed this operation, but the procedure according to Frazier is as follows :

The patient lies in the prone position with the head flexed, the body and shoulders elevated to an angle of 45° . The incision is that for a unilateral occipital craniectomy. If there is much hæmorrhage from the scalp, this can be controlled by a continuous overlapping skin suture introduced half an inch above the line of incision. The bone is removed so as to expose the cerebellar hemisphere on the affected side. After

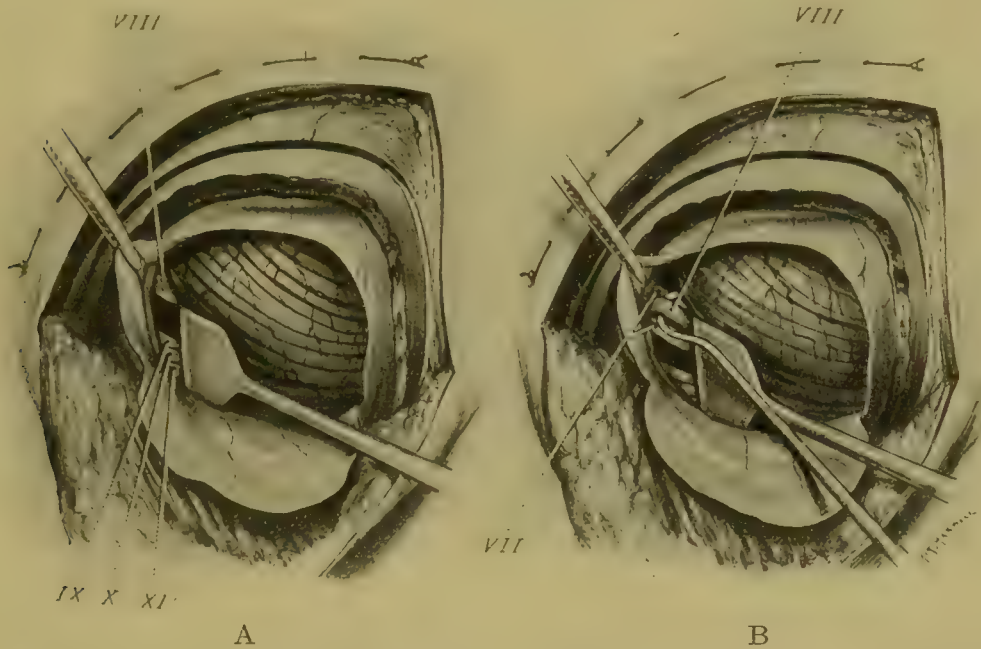

FIG. 174. INTRACRANIAL DIVISION OF THE ACOUSTIC NERVE. A. *Second stage of operation.* The cerebellum is retracted, exposing the acoustic nerve at the entrance of the internal acoustic meatus, the IXth, Xth, and XIth nerves lying somewhat posteriorly. B. *Third stage of operation.* The acoustic nerve (VIII) has been separated from the facial nerve (VII) by means of a blunt hook. (After Chas. H. Frazier.)

hæmorrhage has been arrested, the dural flap is turned down (Fig. 173). The cerebellar lobe is gently retracted, caution being taken to prevent pressure on the medulla or pons, until the internal acoustic meatus is reached and the acoustic nerve exposed. The difficulties of the operation are to retract the cerebellum sufficiently, and to identify the acoustic nerve from the facial nerve which it surrounds. Frazier teases away the acoustic nerve until the facial comes into view, which is then identified by applying the galvanic current (Fig. 174). After the facial nerve has been identified, the acoustic nerve is divided. The dura-mater flap is then closed by means of sutures, as well as the skin incision, a small drain being inserted through an opening in the flap.

CHAPTER VIII

OPERATIONS FOR EXTRADURAL ABSCESS AND MENINGITIS OF OTITIC ORIGIN

ON INTRACRANIAL COMPLICATIONS IN GENERAL

As the intracranial complications of otitic origin are due to direct extension of the pyogenic infection through the temporal bone to the cranial cavity, it follows that they will depend on the extent of the disease within the temporal bone, the direction in which it has spread, and the virulence of the infection. For this reason, also, the site of the intracranial lesion is always in close relationship with the area of the diseased bone. Thus, if the infection spreads upwards through the attic and tegmen tympani, it may lead to extradural abscess or to meningitis of the middle fossa, or to a temporo-sphenoidal abscess. Similarly, disease of the mastoid cells posteriorly may give rise to an abscess round the transverse sinus, to meningitis of the outer surface of the posterior fossa, to transverse sinus thrombosis, or to a cerebellar abscess situated superficially and involving the outer portion of its lateral lobe just behind the transverse sinus ; or caries of the floor of the tympanum may give rise to thrombosis of the jugular bulb ; or internal-ear suppuration to an extradural abscess occupying the posterior surface of the petrous bone, to meningitis of the posterior fossa, or to an abscess of the cerebellum deeply placed in its anterior inferior angle.

Operation is always imperative unless the patient is seen too late and it is obvious that the condition is hopeless.

Before operation is decided on the following points must be carefully considered : (1) Is it possible that the symptoms simulating the intracranial lesion are due to suppuration still limited to the temporal bone ? (2) What is the character of the lesion ? and (3) What is its situation ?

As a rule, so long as the suppurative process is limited to the middle ear and to the mastoid region, the symptoms are those of a local septic infection. At the same time it must be remembered that in infants and in young children it is not uncommon for retention of pus within the middle ear to produce a clinical picture closely simulating an intracranial suppurative lesion. The ear, therefore, should always be inspected in every case. Sometimes a bulging membrane is discovered, or the existing

perforation is found to be insufficient for drainage. In such cases the symptoms may subside on free drainage being obtained by the simple act of paracentesis of the tympanic membrane.

If, however, free drainage already exists, the mastoid operation should be performed at once.

If the intracranial symptoms be still somewhat indefinite, and there is no apparent urgency, the intracranial cavity should not be explored immediately, unless this is found to be imperative at the time of operation. This can be done later, if the symptoms do not subside.

Although exploration of the intracranial cavity is always urgent when it is certain that an intracranial suppurative lesion is present, it is a grave misfortune to explore with a negative result, owing to the possibility of infecting the cranial cavity.

Although the surgeon may be certain that an intracranial lesion is present, it may be very difficult to determine its character or whether several lesions coexist, and he must therefore be prepared to act according to what he finds at the time of operation.

Thus, if exploration of the temporo-sphenoidal lobe be negative, and the cardinal symptoms point to an intracranial abscess, the cerebellum must also be explored. Again, if the diagnosis of intracranial abscess be doubtful before operation, and if, during the operation, lateral sinus thrombosis be discovered, it is wiser to limit the operation to tying of the jugular vein and removal of the septic thrombus. The bone, however, should be removed above and behind the sinus so as to expose the dura mater covering the temporo-sphenoidal lobe and the cerebellum.

In such cases, if the symptoms of intracranial suppuration still continue, it is an easy matter to explore the temporo-sphenoidal lobe or cerebellum at a subsequent operation.

Although under exceptional circumstances (see p. 307) it may be justifiable to open an intracranial abscess by trephining the skull over it, free opening of the mastoid process should be the first step in the operation, as the primary focus of the disease exists within the temporal bone. In addition, much information may thus be gained in a doubtful case with regard to the situation of the intracranial lesion.

OPERATIONS FOR EXTRADURAL ABSCESS

This is far more common as a sequel of acute than of chronic disease of the mastoid process.

Indications. Operative interference is indicated in order to permit of drainage. An extradural abscess is frequently discovered accidentally, especially if the surgeon follows out the golden rule to trace any patch

of carious bone to its limit. In doing so he may suddenly meet with a gush of purulent discharge coming through an opening in the bone in the region of the tegmen tympani or sigmoid sulcus.

Although an extradural abscess may give rise to no special symptoms, the following are suggestive :

1. If, in spite of opening up the mastoid cells and tympanic antrum, pyrexia and headache persist, especially if the headache be localised to the affected side and accompanied by tenderness on pressure above the ear or behind the mastoid process.

2. If, before operation, there be a very profuse discharge from the ear, apparently too copious to come from the tympanic cavity or mastoid antrum.

3. In children an extradural abscess may give rise to symptoms of cerebral irritation or compression if it extends upwards from the tegmen tympani along the parietal region ; or, if situated in the posterior fossa, to retraction and stiffness of the neck.

Although such symptoms may also be associated with an intracranial abscess or meningitis, yet, if on exploration of the intracranial cavity a large extradural abscess be discovered, further operation may be postponed (unless its extension is obviously necessary) until time is given to see whether the symptoms will subside or not.

Operation. If the mastoid process has not been opened already, the simple or the complete operation is performed, according to whether the suppuration is recent and acute, or is of long standing.

If, however, this has been done, the wound is reopened, all granulations being curetted away, and the cavity cleansed and dried.

The tympanic antrum and mastoid cavity are then thoroughly examined. If a fistula in the bone already communicates with the abscess, pus may be seen to ooze through it. If not, careful search is made for any carious tract of bone, which is now followed up until the dura mater is reached.

After the pus has drained away, more bone is removed so as to expose the dura mater fully over the infected area, which is usually vascular or covered with granulations. The latter, however, should be left severely alone. If the abscess be situated in the middle fossa above the tegmen tympani, the bone is best removed by chiselling upwards until the lower margin of the squamous portion of the temporal bone is reached. Then, with a pair of bone forceps, more bone can be punched away until a sufficient opening is obtained (Fig. 175).

Exploring with the probe and curetting away of granulations should be avoided as far as possible for fear of injuring the sinus. If its wall be already inflamed, it may be torn through, and the resulting hæmorrhage

may render the further steps of the operation a matter of extreme difficulty.

Before completion of the operation, a blunt-pointed seeker should be passed round the edge of the opening in the bone to see that its margin is smooth and even, and all sharp edges of bone bordering on the dura mater should be removed. If this precaution be neglected, a splinter may get pressed inwards and injure the dura mater, and thus set up meningitis.

If possible the bone should be removed until the healthy dura mater is reached. If the extent of the abscess prohibits this, its limits, however, should be ascertained. This can be done by pressing the dura mater inwards with a spatula so as to separate it from the overlying bone.

The final step is to irrigate the cavity with warm boric or saline solution and to insert drains of gauze or of fine india-rubber tubing between the dura mater and bone. The wound cavity is then lightly packed with gauze and a simple dry dressing applied.

After-treatment. Provided there be no other intracranial symptoms, recovery should be as rapid as in the case of simple inflammation of the mastoid process. In the after-dressings, however, special care should be taken not to press in the gauze roughly or tightly against the still inflamed dura mater, in case of injuring its surface and causing further extension of the pyogenic infection to the meninges or lateral sinus. The dressings should be changed daily. It is sufficient to irrigate the wound with some mild aseptic lotion and afterwards to repack it lightly. If Schwartze's operation has been performed, the after-treatment is similar to that already described (see p. 244). In the case of the complete operation, after the purulent discharge has ceased and the surface of the wound appears healthy, the packing of the cavity may be carried out through the meatus, instead of through the posterior wound, the latter being then allowed to close.

Intracranial complications. Infection of the transverse sinus is the most frequent complication, but meningitis, ulceration of the surface of the brain, or intracranial abscess may also occur.

One or more of these complications may already exist at the time of operation, but may not be sufficiently marked to warrant further exploration of the intracranial cavity. It is wiser, therefore, to give a guarded prognosis during the first few days after the operation, not only with regard to recovery, but also to the possibility of further operative procedures becoming necessary.

MENINGITIS OF OTITIC ORIGIN

Formerly the onset of symptoms of meningitis was a distinct contra-indication to operation, but recently this view has become modified, as it has been shown definitely that recovery is possible if operation be undertaken sufficiently early, before the inflammation of the meninges has become diffuse.

Although pachymeningitis externa (inflammation of the extradural surface of the dura mater) is sometimes included under the term meningitis, it is better considered as an early stage of an extradural abscess, the term meningitis being then confined to intradural inflammation of the meninges.

Different types of meningitis, or, more correctly speaking, leptomeningitis, may occur, but with regard to otitic meningitis only two varieties need be mentioned: (1) *serous meningitis* and (2) *purulent meningitis*, which may be circumscribed or diffuse. In addition, the term pseudo-meningitis may be applied to those cases which simulate meningitis but in which the symptoms are really due to irritation of the meninges, the result of suppuration still confined within the temporal bone, especially seen in infants. Clinically, it is often difficult to determine before operation which variety is the cause of the symptoms. Serous meningitis can usually only be diagnosed by the complete recovery of the patient, although it may be inferred by the symptoms being less severe than those in diffuse purulent meningitis.

OPERATIONS FOR MENINGITIS OF OTITIC ORIGIN

Indications. Operation is indicated as soon as the onset of meningitis is diagnosed, and should be performed without delay; expectant treatment, until all the cardinal symptoms have occurred, will never save life. The only possibility of recovery is to operate whilst the inflammatory process is still localised. Every effort, therefore, should be made to diagnose these cases as early as possible and to take advantage of all known clinical and bacteriological tests which recent research has shown to be of considerable value.

Lumbar puncture. This should always be performed. If the cerebro-spinal fluid be clear and sterile, diffuse meningitis can usually be excluded, although at the same time it must be remembered that it does not negative a localised meningitis without increase of intracranial pressure. An increased flow of cerebro-spinal fluid indicates increase of intracranial pressure, perhaps the result of serous meningitis. Slight turbidity suggests early purulent meningitis, which is confirmed if bacteria are present,

but does not necessarily mean that the case is hopeless. If the fluid be definitely purulent, the condition is practically always hopeless, although cases have been recorded in which recovery has taken place.

Lumbar puncture, also, is a sound therapeutic measure in order to relieve increased intracranial pressure.

With regard to cytological examination of the fluid, as a rule, increase of the polynuclear cells is in proportion to the severity of the acute inflammation, whereas a decreased number of the polynuclear cells may be taken as a sign of diminution of the meningeal irritation; with this, an increase of the lymphocytes may be looked upon as a hopeful sign of eventual recovery.

Another test is the amount of albumen present; normally the cerebro-spinal fluid contains only a trace, but with the onset of meningitis the quantity is greatly increased.

Kopetzky's Test. The normal cerebro-spinal fluid is slightly alkaline and contains a carbohydrate, a glucose, which has the power of reducing the copper in Fehling's solution. Kopetzky,¹ who has done very valuable work in examination of cerebro-spinal fluid at all stages of meningitis, has shown that the power to reduce Fehling's solution is diminished as inflammation of the meninges takes place and increases. In the examination of thirteen cases he found that the absence of copper reduction was always obtained long before the bacterial cultures or smear preparations gave information of value, and so concludes that the evidence seems to justify the belief that there is always present in the cerebro-spinal fluid a carbohydrate, which at the onset of bacterial infection is utilized by the microbes as a food, and that it disappears from the spinal fluid early in the disease to reappear later simultaneously with a falling off in the numbers or with the disappearance of the micro-organisms. In this test, therefore, we have one of the earliest and most reliable signs of meningitis and later a reliable test to afford information as to the progression and retrogression of the meninges.

Alkalinity test. Araki and Ziellenen² have proved experimentally that lactic acid and other acids are reproduced in the tissues themselves, in conditions associated with lack of oxygen. Kopetzky³ quotes thirty-six cases in which the cerebro-spinal fluid was alkaline or amphoteric if obtained from cases which were normal as regards the meninges, whereas in cases of meningitis and other diseases giving bulbar symptoms similar to pressure symptoms, the cerebro-spinal fluid gave an acid reaction of varying degree.

¹ *Trans. American Laryng., Rhin., and Otol. Soc.*, p. 153, 1912.

² *Zeit. für Phys. Chem.*, No. 15, 1891.

³ *Trans. American Laryng., Rhin., and Otol. Soc.*, p. 138, 1912.

Blood-pressure test. Harvey Cushing proved experimentally that as the intracranial pressure increased, the blood-pressure was similarly raised, and, as a further result of intracranial pressure, cerebral anæmia eventually paralysed the various nerve centres. A rising arterial blood-pressure, being indicative of increased intracranial pressure caused by the increased secretion of the cerebro-spinal fluid, may therefore (in conjunction with other symptoms and tests) afford one of the first indications of meningeal infection.

Operation. Although no set operation can be described, the principles of the operation are to remove the primary focus, to establish free drainage of the meninges, and to relieve intracranial pressure by means of a decompression operation. The extent of the operation will therefore depend largely on what is found during the course of the operation itself.

1. In an infant or young child, if the symptoms develop in the course of an acute otitis media, the tympanic membrane should first be inspected to see if there is sufficient drainage. If not, it should be freely incised, and opening of the antrum and mastoid may be delayed for at least twelve hours.

2. In an adult, immediate exploration of the mastoid and tympanic antrum is indicated on the onset of meningeal symptoms, even although they occur during the course of an *acute* middle-ear suppuration.

If the symptoms of meningitis are as yet indefinite, and if pus is found under tension within the mastoid cavity, or if an extradural abscess exists, the dura mater should not be incised at once, but a delay of twenty-four hours should be advised; in many cases complete recovery will take place. If, however, the symptoms continue, intracranial exploration is indicated.

3. In chronic middle-ear suppuration, meningitis is usually secondary to, or accompanies, other intracranial complications or internal-ear suppuration, the symptoms of which it may mask.

After performing the mastoid operation any tract of carious bone is followed out to its limits.

According as to what he finds, the surgeon may first expose the dura mater covering the lower portion of the middle fossa (Fig. 175), or the posterior fossa behind and in front of the transverse sinus; these are the usual sites of infection. The removal of bone must be free, in order to get well beyond the limits of the infected area, if this be possible. The dura mater is incised to the limits of its exposure either crucially or by cutting it through in the form of a large flap.

The dura mater is usually congested, but if an extradural abscess or

lateral sinus thrombosis is present, it may be thickened and of a leathery appearance ; or in the latter case almost gangrenous.

The further steps depend on the conditions met with on incision of the dura mater.

1. *In serous meningitis* a certain amount of clear fluid may escape and the brain surface may be only slightly congested. After removal of the bone and of the dura mater over the infected area, the surface of the brain should be scarified in various directions to make certain that the pia-arachnoid has been incised, and fine drainage tubes should be

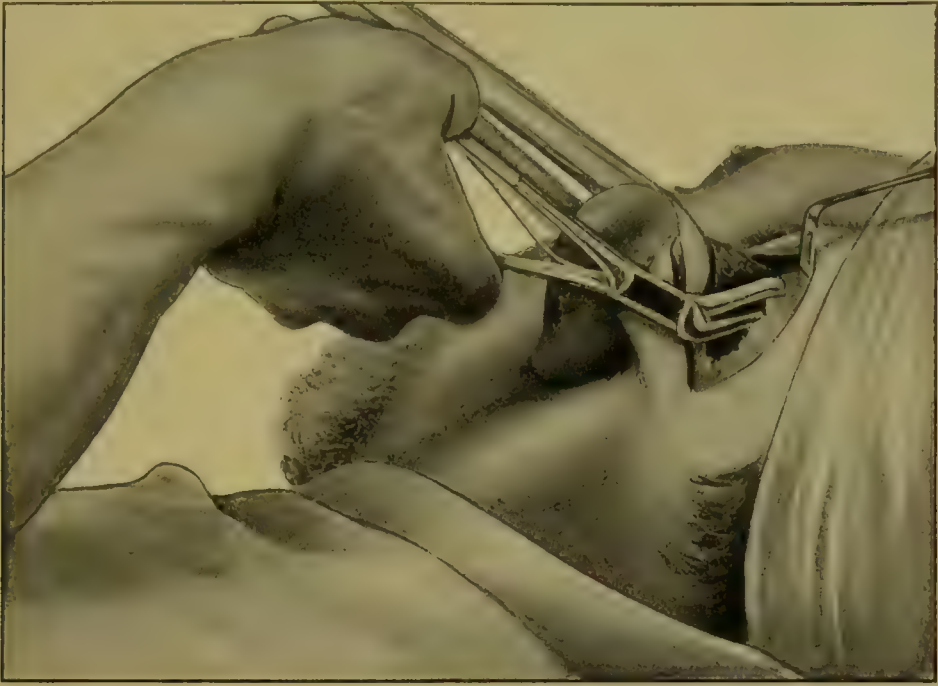

FIG. 175. METHOD OF REMOVAL OF BONE BY THE FORCEPS. In this instance the bone is being removed above the tegmen tympani in order to expose the lower portion of the middle fossa.

inserted between the latter and the dura mater. In these cases a hernia seldom occurs, although the brain surface may bulge slightly into the wound.

2. *In purulent meningitis* the surface of the brain is usually covered with turbid fluid or purulent lymph, which may be localised to the site of the diseased bone, or may have spread from this point to a varying extent over its surface.

If the limit of the infection cannot be reached in spite of removal of a considerable extent of bone and dura mater, all that can be done is to irrigate the exposed area with warm saline solution and to insert fine drainage tubes between the brain and dura mater, at the same time

(as in the case of serous meningitis) incising the meninges in various directions.

3. *Purulent meningo-encephalitis*. If localised by adhesions an accumulation of pus may occur, forming an abscess on the surface of the brain, which also may be superficially ulcerated or necrosed. If there be intracranial pressure from encephalitis, the brain tissue usually protrudes as a dark, hæmorrhagic friable mass, in which shreds of necrotic brain tissue will be seen. In other cases, if there be no increased intracranial pressure and if the condition be quite localised, no hernia may occur, but the surface of the brain may be rough or eroded.

Any purulent secretion should be removed by irrigation, care being taken not to disturb the brain more than is necessary, so as to diminish the risk of breaking down the surrounding adhesions. A hernia may or may not form immediately. If no hernia takes place, it is wiser to do nothing further; that is, provided sufficient bone and dura mater have been removed to reach the limits of the infected area. Some authorities, however, consider that the necrosed portion of the brain should be curetted out. Although in other parts of the body the removal of necrosed tissue is a proper procedure, yet in the case of the brain there is considerable risk of setting up further œdema or septic cerebritis, the progress of which may have become arrested at the time of the operation.

If the inflamed brain tissue protrudes to an excessive degree during the operation itself, the opening in the skull should be enlarged, if it be not already of considerable magnitude, and the dura mater incised to the full limits of the opening. The protruding mass may then be cleanly excised by means of a scalpel. If, however, the brain tissue continues to prolapse, the wound cavity should be simply cleansed and protected by a dressing of sterilized gauze. If the encephalitis subsides, the hernia will not increase in size, and if the wound cavity be kept aseptic, it will gradually shrink.

After-treatment. This consists in covering the wound surface lightly with gauze so as to permit of free drainage, and changing the dressing as often as may be necessary.

In serous meningitis a large quantity of cerebro-spinal fluid may escape, in which case the dressings must be changed frequently. If recovery be going to take place, the temperature will gradually become normal and the symptoms of meningitis disappear. In involvement of the posterior fossa, the head retraction gradually diminishes and after a few days free movement is noticed. Adhesions form rapidly, binding together the surface of the brain, meninges, and the overlying bone. For this reason the drainage tubes, already inserted between the dura mater and

brain, can be removed within a day or two. The exposed dura mater usually becomes covered with granulations from which a certain amount of purulent discharge may be secreted. The duration of the after-treatment depends on the extent of the operation and the size of the wound. Eventually the skin flaps grow together and cover the brain, which afterwards may be felt pulsating through the scar. In these cases it is usually necessary to provide the patient with some protection, such as an aluminium plate.

If, however, a hernia forms and gradually increases in size, the brain should be explored again to see if another abscess can be discovered; or the lateral ventricle itself may be tapped in case of it being distended with fluid. Both these operations, however, must be looked upon as extreme measures.

If the patient otherwise recovers and a hernia still persists, the question arises what to do. Conservative treatment should first be employed, aseptic dressings being maintained, and slight pressure applied with compresses soaked in rectified spirit. If these measures fail, then the projecting portion of the hernia may be excised (see Vol. III).

Although too much reliance cannot be placed on the treatment by vaccines, yet if a micro-organism is found in the cerebro-spinal fluid, an autogenous vaccine should be prepared and given. I have also given intravenous injections of urotropine—30 to 40 grains in 10 ounces of normal saline solution. It also can be given, as originally proposed by Harvey Cushing, as an intraspinal injection. A lumbar puncture is first performed and 40 c.c. of cerebro-spinal fluid allowed to escape. The syringe containing the urotropine solution is then attached to the hollow needle and slowly injected into the vertebral canal. This may be repeated once or twice daily. I have not personally performed this intraspinal injection, but in more than one case of encephalitis following a localised leptomeningitis secondary to intracranial operations, especially in association with transverse sinus thrombosis, I have certainly seen good results follow intravenous injection; but whether *post hoc* or *propter hoc* it is always difficult to say.

Other methods of surgical treatment. In the attempt to diminish the terrible fatality of meningitis, many operations have been attempted, and although few recoveries have been made in proportion to the failures, they demonstrate the possibility that something can be done and that considerable advance has been made in recent years in this direction.

(i) **Repeated Lumbar puncture.** As a therapeutic measure it can only be of value to diminish intracranial tension, and then only if free

communication still exists between the spinal theca and the subarachnoid space.

In diffuse purulent meningitis it is impossible by this means to bring about a cure. In addition it must be remembered that a certain amount of danger is attached to repeated punctures owing to a too great withdrawal of the fluid, and fatal results have already occurred as a result of this procedure.

(ii) **Continuous drainage through the vertebral canal.** This has been suggested by Friedrich, of Kiel, by means of a laminectomy in order to permit of drainage of the entire dural sac. It cannot, however, be recommended.

(iii) **Puncture of the lateral ventricle.** The temporo-sphenoidal lobe is pierced with a trocar, just above the zygomatic ridge, until the ventricle is reached; this has been performed frequently in order to relieve intracranial pressure. I know of only one recorded instance in which recovery has taken place in spite of there being pyogenic infection of the lateral ventricle—a fact which was proved by tapping the ventricle and removing from it a drachm and a half of purulent fluid.¹

(iv) **Drainage of the internal ear.** West and Scott have suggested this method. In a case of meningitis which occurred after the labyrinthine wall of the tympanum had been curetted, they opened up the labyrinth and inserted a wire drain through the internal acoustic meatus, at the same time making a counter opening in the lumbar region through which they drained the vertebral canal. The patient, a child, ultimately recovered. The risks, however, of this operation are so great as to make it doubtful of being accepted as a practical procedure. The risk of further infecting the cerebro-spinal fluid is too great.

(v) **Drainage of the cisterna magna by the suboccipital route.** This operation is undertaken in order to diminish the intracranial pressure. Charles Ballance was the first to attempt it in 1891. He trephined the occipital bone on both sides just above the foramen magnum. Since then drainage of the subarachnoid cavity has been carried out by various surgeons, recovery taking place in a few instances.

Recently Haynes² has described a method by which to reach the cisterna magna by an easier and more direct route. The chief feature of his operation is removal of the bone in the median plane down to the foramen magnum itself. This is to obviate the risk of a cerebellar hernia or of blocking of the foramen magnum by downward displacement of the brain after removal of the fluid through an opening in the bone situated laterally.

¹ *Archives of Otology*, vol. xxxv, p. 535.

² *Trans. American Laryng., Rhin., and Otol. Soc.*, 1912.

Technique of Haynes's operation. The patient is placed in the prone position with the head leaning well over the table. After shaving the scalp, the incision is made in the mid-line from above downward from the occipital protuberance, to the spinal process of the axis. The periosteum is stripped from the bone, taking with it the origin of the attached muscles, the occipital bone being exposed for about $1\frac{1}{2}$ to 2 inches vertically and 1 inch transversely right down to the foramen magnum. After retracting the soft tissues, a $\frac{3}{8}$ trephine is applied in the mid-line, an inch above the margin of the foramen magnum. On removal of the disk of bone, dural separators are inserted so as to separate the dura mater from the bone between the trephine opening and the foramen magnum. A wedge-shaped piece of bone occupying the

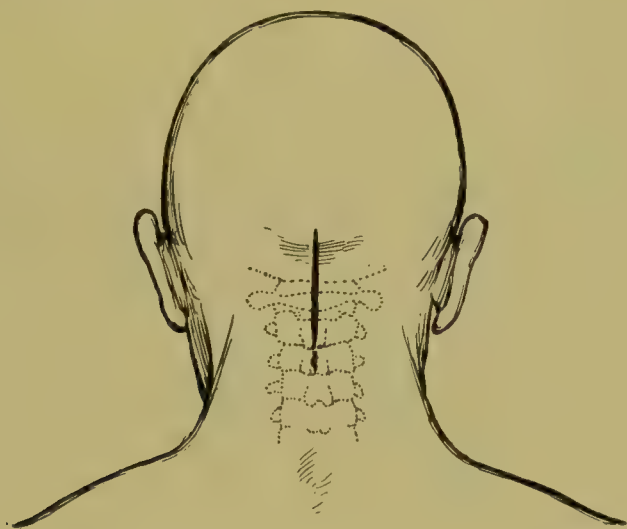

FIG. 176. HAYNES'S OPERATION. *The Position of the Skin Incision.*

position between the outer margins of the trephine opening and the foramen magnum is now removed by cutting through the bone with a De Vilbiss' bone-cutter, along two linear incisions beginning at the outer margin of the trephine opening and extending down into the foramen magnum (Fig. 177). The occipital sinus, either single or double, can now be seen through the dura mater. If double, the dura mater is incised between them; if single, it should be tied just above its point of bifurcation. Only a very small incision should first be made in the dura mater, because if the arachnoid is adherent it will be cut through at the same time and the cerebro-spinal fluid will escape. By making a very small opening this can be controlled (a necessary precaution) (Fig. 178). If, however, the arachnoid can be separated from the dura mater without puncturing it, the dura is then slit up along the length of the wound from above downwards. A small incision is now made in the arachnoid

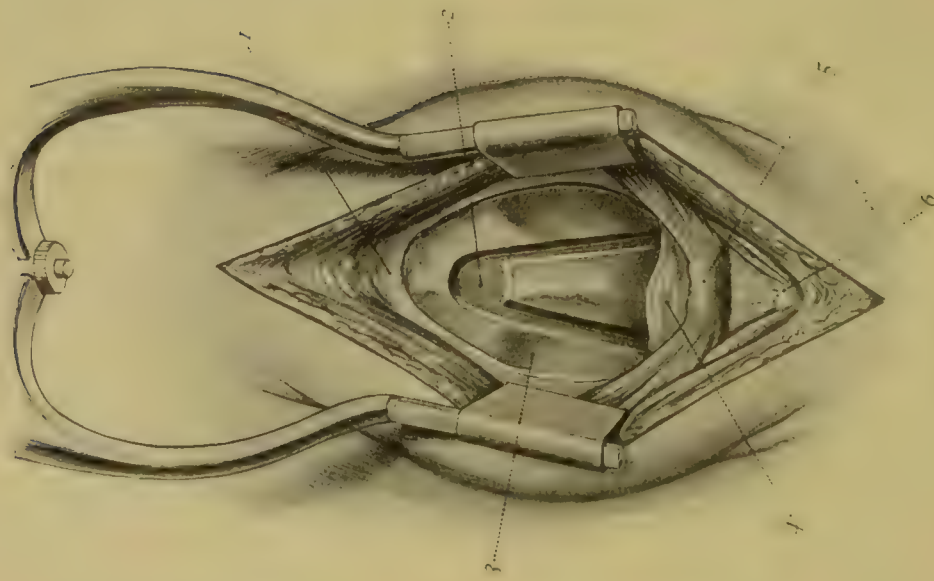

FIG. 177. HAYNES'S OPERATION. *The Trephine Opening, and the Grooves cut into the Foramen Magnum.* 1, Pericranium; 2, Dura mater; 3, Occipital bone; 4, Atlanto-occipital ligament; 5, Atlas; 6, Axis. (After Haynes.)

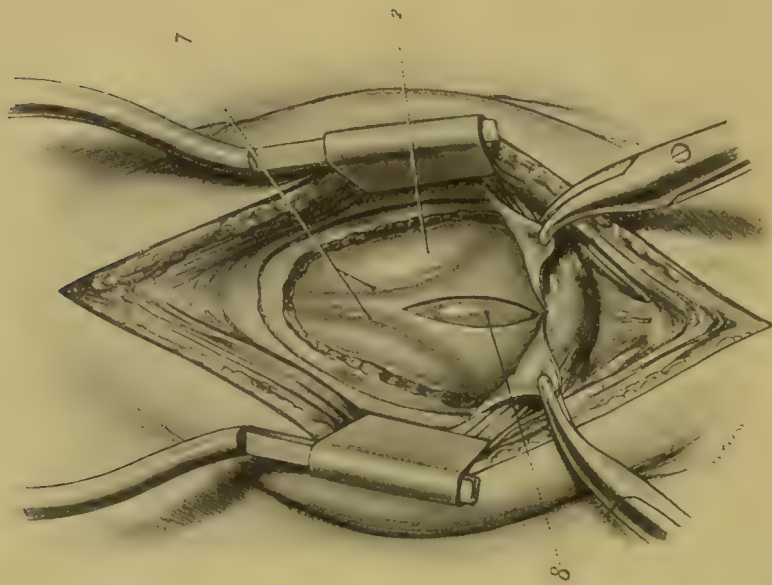

FIG. 178. HAYNES'S OPERATION. *The Incision through the Dura Mater, with exposure of the Arachnoid.* 2, Dura mater; 7, Occipital sinus; 8, Arachnoid. (After Haynes.)

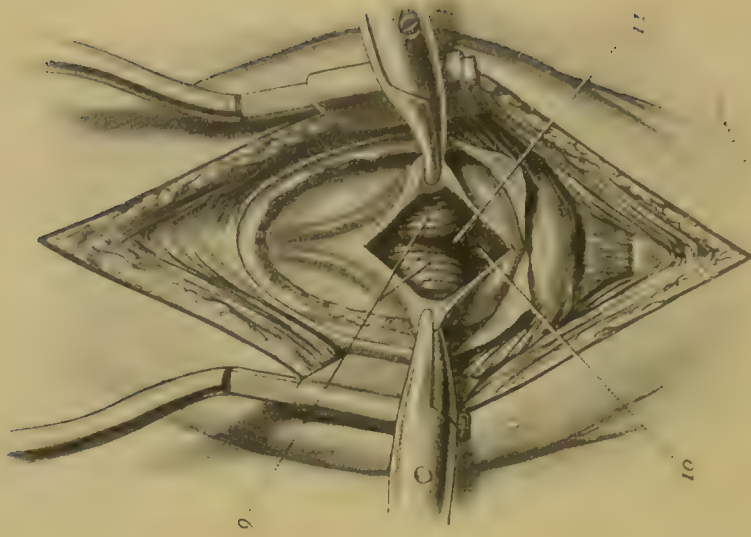

FIG. 179. HAYNES'S OPERATION. *Completion of the Operation; the Arachnoid has been divided, and the Cisterna Magna opened.* 9, Lobes of cerebellum; 10, Medulla; 11, Cisterna magna. (After Haynes.)

which bulges into the wound. The escape of the cerebro-spinal fluid is controlled by means of the finger. After the excess of fluid has escaped, the arachnoid is opened throughout the length of the wound. If necessary, the lobes of the cerebellum should be raised in order to inspect the foramen of Magendie, the opening through the occipital bone being enlarged if required (Fig. 179). A small drain of rubber tissue is now placed within the margins of the dura and arachnoid and allowed to protrude from the wound. The muscles are lightly sutured together and the skin incision closed at the upper and lower margins of the wound. Extensive dressings are applied, as much cerebro-spinal fluid may escape.

After the operation, care must be taken to keep the patient in a recumbent position; all movement should be avoided.

The advantages of the operation are that the cisterna magna is opened at its most favourable spot and that the foramen Magendie can be inspected; also protrusion of the cerebellum into the opening and blocking of the flow of cerebro-spinal fluid is prevented, which is one of the chief disadvantages in the other methods of reaching the subarachnoid space. Further, owing to the incision being made in the mid-line, the hæmorrhage is comparatively slight. Lastly, the operation can be performed rapidly.

Haynes quotes four cases. The operation was only performed as a last resort, three of them being in the last stages of septic meningitis. Although they all died, the result of the operation was to remove the intracranial pressure and to relieve the most distressing symptoms. If such a procedure were adopted in suitable cases at an earlier stage, Haynes considers there is no reason why a successful result should not be obtained.

Prognosis and after-results. Unless saved by operation, meningitis is almost uniformly fatal. Even if the patient recovers, whether as the result of operation or not, deaf-mutism or mental deficiency frequently occurs. In a few cases, however, complete recovery has taken place.

CHAPTER IX

OPERATIONS FOR TRANSVERSE SINUS THROMBOSIS OF OTITIC ORIGIN

GENERAL CONSIDERATIONS

THE sigmoid portion of the transverse sinus is the part usually infected. Thrombosis, however, may occur primarily in the region of the jugular bulb from direct extension of the pyogenic infection through the floor of the tympanum ; this, though less frequent than involvement of the sigmoid sinus, is not so rare as has hitherto been supposed.

Operative treatment is imperative as soon as septic thrombosis of the sinus has been diagnosed, but this is not always an easy matter. Sometimes, indeed, there are no clinical symptoms, the condition only being discovered whilst performing the complete mastoid operation as a prophylactic measure. In such cases the sinus is generally exposed accidentally whilst following out a tract of carious bone, and pus or granulations may be seen to exude or protrude from an opening in its outer wall. On further exposure of the sinus on each side of the thrombus, the dura mater may appear to be of a dark colour for a short distance, but beyond this to be of normal appearance.

Seeing that there are no symptoms, the presumption is that the sinus is occluded on each side of the septic thrombus by a non-infective clot. It is, therefore, sufficient in such cases simply to excise the sinus wall over the septic area. If the case be so treated, it is essential that the sinus should only be curetted gently over the exposed opening, but otherwise left undisturbed. Also this limited operation should only be performed if the surgeon is satisfied that the septic focus is surrounded on each side by an organized normal clot—the condition, in fact, being treated as a simple abscess.

To secure free drainage, only the depth of the mastoid wound should be packed with gauze, the surface being protected by a simple dry dressing. The after-treatment is the same as that already described for the complete mastoid operation in which the posterior wound has been left open.

In other cases, if there be an acute inflammation of the mastoid process and if only one rigor has occurred, it may not necessarily mean that

thrombosis of the sinus has taken place, as the rigor may simply be due to septic absorption. In such cases it is justifiable to delay opening the sinus if it is found exposed within the wound cavity and to be covered with granulations.

The bone, however, should be freely removed until the normal dura mater is reached, and the cavity afterwards rendered as aseptic as possible by syringing it out with hydrogen peroxide lotion. In a large proportion of cases a favourable result occurs, the pyrexia and head symptoms disappearing and an uneventful recovery taking place. On the other hand, gradually increasing pyrexia or a sudden rigor may occur, perhaps not until *ten days* or so after the primary operation, showing that the sinus has become infected after all. This possibility is not sufficiently recognized. It is, however, of importance, because if during the performance of the mastoid operation the transverse sinus has been exposed, the occurrence of increasing pyrexia, even without a rigor, is almost certain evidence of the transverse sinus becoming infected. In my own experience of over sixty cases of transverse sinus thrombosis, in six cases infection occurred as the result of the mastoid operation; in two of which I had myself performed the mastoid operation; in the other four, my colleagues. In the first of these cases, owing to not realizing this fact, operation on the transverse sinus was delayed until the occurrence of rigors, and when performed the thrombosis was so extensive that the patient eventually died. In the other cases, owing to the jugular vein being at once ligated, the transverse sinus opened, and the septic clot removed, complete recovery took place.

In a typical case there is a history of repeated rigors, and in addition there may be attacks of vomiting, headache localised to the affected side, pain and tenderness on pressure behind the mastoid process, and optic neuritis. These symptoms, however, do not always exist; in many cases there are no external signs of mastoid disease at all: in others, slight tenderness over the mastoid process which can easily be overlooked. In these cases, typhoid fever may be suspected and treated accordingly, especially if the physician has no special knowledge of ear work. A definite abscess over the mastoid process is an exception rather than the rule.

Optic neuritis is an inconstant sign; out of thirty-three cases examined I found it in nineteen—that is, over 50%. Sir Victor Horsley has recently drawn attention to the fact that unilateral optic neuritis points to an intracranial lesion on the same side; with this I agree. If there be chronic middle-ear suppuration on both sides with no external signs of mastoid inflammation, this clinical sign, if present, may be of value. Of these nineteen cases in which optic neuritis was present, it occurred nine times on the affected side alone, twice in an uncomplicated

case of transverse sinus thrombosis, five times in meningitis, once with cavernous sinus thrombosis, and once with general pyæmia. In four cases it was more intense on the affected side; twice with no complications, once with transverse sinus thrombosis, and once with meningitis associated with a temporo-sphenoidal abscess. In no case was the optic neuritis on the sound side more intense than on the affected side.

In the more severe cases there may also be evidence of thrombosis of the jugular vein or cavernous sinus. On the other hand, there may be no definite symptoms, especially in children in whom an intermittent pyrexia may take the place of rigors.

As a further aid to diagnosis, examination of the blood for micro-organisms should be undertaken. The presence of bacteria in the blood definitely points to a septic infection of the blood-stream, and if there be a suppurative lesion of the middle ear, it may be assumed (unless some other cause can be definitely found) that the cause of the infection is due to disintegration of the clot in some part of the transverse sinus or jugular bulb, or of the sinus in connexion with the petrous bone.

Duel and Wright¹ state that after examination of the blood in fifty-seven cases of middle-ear suppuration, with and without complications, bacteria were found in nine cases of uncomplicated mastoid disease, all of which recovered after performing the complete mastoid operation.

My experience is to the contrary, as in all cases of uncomplicated mastoid suppuration in which the blood has been examined, it was found to be sterile.

The value of blood cultures as an aid to diagnosis fails in that so much time is wasted in obtaining the cultures. In every case of suspected transverse sinus thrombosis I always operate at once, and then act according to what I find on exposing the sinus.

In certain cases, however, when the symptoms are very definite—for instance, if a pyrexia occurs within a few days after performing the complete mastoid operation (in spite of the progress of the case being otherwise satisfactory)—the presence of bacteria in the blood will justify opening of the transverse sinus with ligation of the jugular vein.

The principles of surgical treatment are to expose the sinus and remove the infective clot completely.

In connexion with this operation two points cannot be impressed too forcibly on the reader :

1. The operation must be performed at once. The greater the experience of the surgeon the more he realizes that expectant treatment is nearly always fatal, and that a successful result depends largely on early and complete operative measures.

¹ *New York Medical Journal*, October 30, 1909.

2. Before the sinus is interfered with in any way it is essential to obliterate its lumen below the thrombus in order to prevent any portion of it being swept into the circulation during its removal.

EXPOSURE OF THE TRANSVERSE SINUS

Indications. (i) In doubtful cases to decide whether thrombosis exists or not.

(ii) As a preliminary to opening the sinus with or without ligature of the jugular vein.

Operation. The first step is to perform the complete mastoid operation, except in the case of acute inflammation of the mastoid process, when Schwartz's operation will be sufficient.

To expose the field of operation more freely, an incision of an inch or more in length is made horizontally backwards, beginning at the mid-point of the posterior margin of the primary incision (Fig. 146), the soft parts being reflected upwards and downwards from the bone, and the flaps so formed being then retracted. Above, the bone should be exposed beyond the level of Reid's base-line, which roughly corresponds to the line of the transverse sinus; below, the tip of the mastoid should be cleared until the mastoid vein is reached. If it be thrombosed it may be assumed that the lower part of the transverse sinus is also thrombosed. Bleeding from the bone at this point may be arrested by temporarily plugging the foramen with a fragment of sterilized wax.

The condition found on opening the mastoid process varies considerably. If the result of acute inflammation of the mastoid process, the mastoid cells surrounding the sigmoid sinus usually contain pus or granulations, on removal of which a fistula may be seen to communicate with the outer wall of the sinus; or the bone around the sigmoid groove may already be destroyed, with free exposure of the sinus within the wound. With this there is frequently an extradural abscess. In other cases, if the infective process has been very virulent, evil-smelling pus, sometimes intermixed with bubbles of gas, may escape on chiselling through the mastoid cortex. This is a sure sign of extensive disease, the sinus wall often being gangrenous and the bone surrounding it necrosed and discoloured.

If occurring in the course of a chronic middle-ear suppuration, very little disease of the mastoid process may be found except along the path by which the infection has spread.

After the sinus wall has been reached, sufficient bone should be removed to expose its outer surface for at least half an inch above and below the supposed infected area.

The decision as to whether thrombosis exists or not may have to be made during the operation itself, and is based partly on the appearance of the sinus wall and partly on the symptoms, the relative value of each varying in each individual case.

Normally the sinus pulsates and is of a bluish-grey colour. If thrombosed, the wall of the sinus may be of a yellow or dark colour and may not pulsate, but neither discoloration nor the absence of pulsation is an absolutely reliable sign of thrombosis. Again, if the sinus be covered with granulations or purulent lymph, it is sometimes impossible to say whether it is thrombosed or not, especially if the clot is limited and parietal. Further, the thrombus may be situated low down towards the jugular bulb, so that if it has not extended very far upwards the exposed portion of the transverse sinus may still be normal in appearance. Palpation of the sinus with the finger or aspiration with a hollow needle is sometimes advised as an aid to diagnosis. These procedures, however, are extremely unwise, owing to the risk of dislodging a small fragment of the infected clot, which may easily occur if the latter does not obliterate the sinus completely. As a means of diagnosis the withdrawal of blood by the aspirating needle is of no value, as it does not negative the presence of a parietal thrombus, owing to the possibility of the needle passing through it into the free lumen of the sinus.

OPENING OF THE TRANSVERSE SINUS

Indications. The sinus should always be opened as soon as it is certain that septic thrombosis has occurred.

Contra-indications. The only contra-indication for opening the sinus and removing the thrombus is the certainty that either the patient's general condition will not permit of the operation being performed, or that the septic thrombosis has spread beyond the region from which it is possible to remove it.

For this reason, operation is unjustifiable if the patient is already suffering from septic pneumonia, pericarditis, or acute septicæmia; or, on the other hand, if there are symptoms of cavernous sinus thrombosis on both sides, or general meningitis. If, however, the patient's general condition be good, operation may be attempted as a last resource even although a pulmonary empyema or a one-sided cavernous sinus thrombosis already exists.

Operation. After exposure of the transverse sinus, the next point to determine is the site and extent of the infected area (Fig. 180). On this will depend whether it will be necessary or not to tie the jugular vein in the neck.

The sinus is first exposed towards the jugular fossa until its surface appears normal for at least half an inch. It is wiser, however, always to expose the sinus as low down as possible. A strip of sterilized gauze is then pressed in between the bone and the lateral wall of the sinus so as to obliterate its lumen at this spot. Instead of removing the bone from above downwards, the sinus may first be exposed at its lowest limit by chiselling directly through the tip of the mastoid process. In this way it can be obliterated by a strip of gauze before attacking the area of infection. The overlying bone is afterwards removed from below upwards until the thrombosed area is reached.

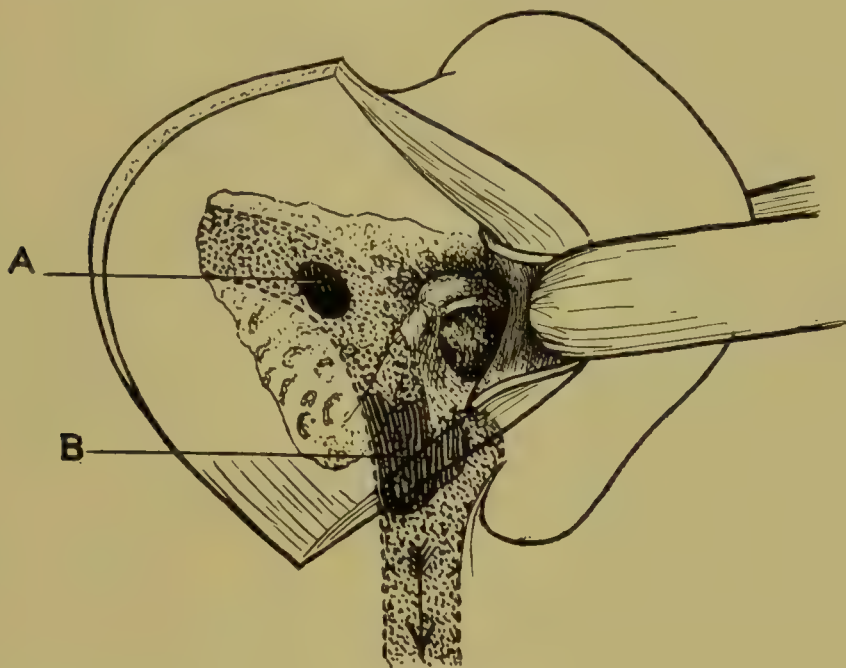

FIG. 180. DIAGRAM TO SHOW THE USUAL POINTS AT WHICH THE TRANSVERSE SINUS IS PRIMARILY INFECTED. A, High up ; from the posterior mastoid cells. In this case it may not be necessary to tie the jugular vein. B, Low down ; involving the jugular bulb. This necessitates ligation of the vein.

In removal of the bone from above downwards there is a certain risk of small particles of clot being dislodged into the circulation, or, if the sinus wall is injured, of hæmorrhage taking place if the thrombus at this particular point does not completely occlude the sinus. If, however, the sinus be first exposed and obliterated at its lowest limit, these risks are greatly minimized. There is no special technique in removing the bone beyond that already given in the description of the complete mastoid operation.

The next step is to expose the transverse sinus behind the infected area and follow it backwards until the dura mater appears normal for at

least three-quarters of an inch. If necessary, the skin incision must be prolonged still farther backwards, in order to permit of removal of the bone overlying the transverse sinus, which may, perhaps, have to be exposed even to the *confluens sinuum*.

In removing the bone overlying the infected thrombus, the gouge and chisel should be used rather than the bone forceps or burr. With the latter there is greater risk of dislodging particles of clot into the circulation, owing to pressure of the instrument on the sinus wall.

After the sinus has been exposed well beyond the region of the thrombus, the bone forceps may safely be used, especially in exposure of the transverse sinus; and this is a much more rapid method than removing the bone by means of the gouge and mallet. To prevent the inner blade of the forceps from nipping the sinus wall between it and the bone, the dura mater forming the outer wall of the sinus should be separated from the overlying bone by means of a dura-mater separator. In the region of the infected area the sinus wall may be adherent to the bony wall as a result of the inflammatory adhesions, and, in addition, may be extremely friable and so easily torn through.

In exposure of the sinus two points should be remembered: firstly, that it is sometimes difficult to differentiate it from the dura mater covering the temporo-sphenoidal lobe above and the cerebellum below; and secondly, that the transverse sinus is a very much broader vessel than is imagined, being even half an inch in width. Not much force is required to obliterate its lumen, but care must be taken to pack the gauze evenly across its whole width.

After the sinus has been occluded above and below the area of infection, it should be incised with a small knife along its whole length between the obstructing plugs of gauze (Fig. 181). If there be bleeding, it may be due to the sinus being obliterated incompletely, or it may come from the superior petrosal sinus. To find out where the bleeding comes from, the finger should be pressed upon the sinus at its upper and lower limits, close to the obstructing plugs of gauze. If the bleeding stops, it shows that the sinus has not been obliterated completely; this can now be done by further plugging with gauze. If, in spite of this, bleeding still continues, it presumably comes from the petrosal sinus.

All clot and granulations are now rapidly curetted out and the transverse sinus plugged with gauze. After a moment the gauze is withdrawn and another small piece is pressed into the transverse sinus at the point of entrance of the petrosal sinus. After the bleeding has been arrested, the outer wall of the transverse sinus is excised by cutting it away with blunt-pointed scissors. The interior of the sinus is then inspected, special

attention being given to the lower portion to see if its lining is normal. If this be not the case, even if there be no signs of thrombosis, it means that the surgeon has failed to get well below the infected area, and therefore the internal jugular vein must be ligatured. If, however, it be normal, the gauze plug already placed between the sinus wall and the overlying bone is left undisturbed.

If there be no bleeding from the sinus (excepting a slight amount from the blood contained within the isolated portion), the thrombus is curetted out and the inner surface of the sinus inspected. After

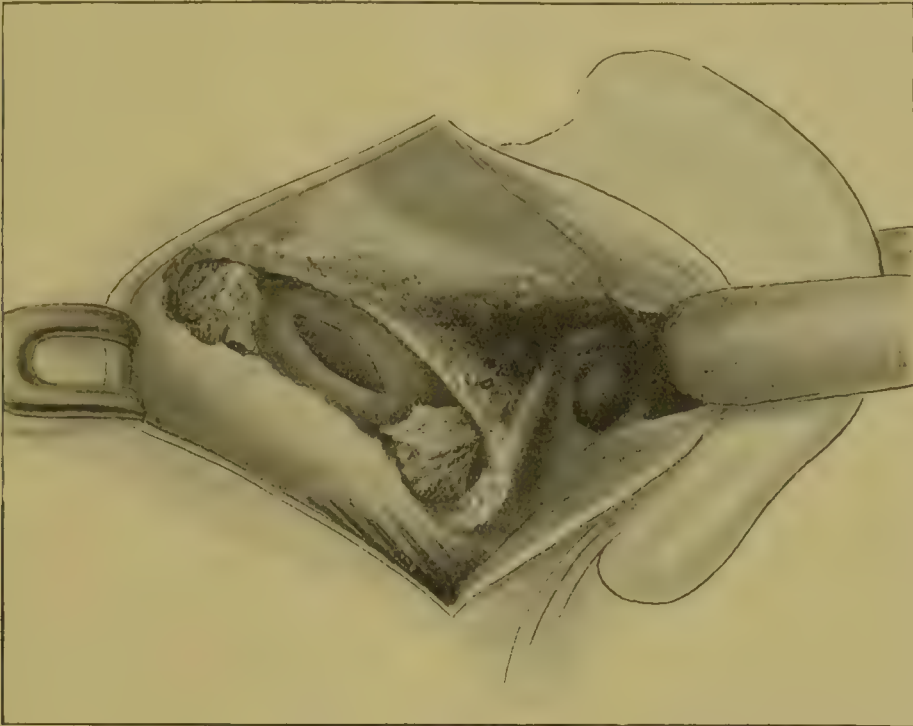

FIG. 181. THE TRANSVERSE SINUS EXPOSED AND OPENED. The lumen of the sinus is obliterated above and below the region of the infected thrombus by plugs of ribbon gauze pressed in between the sinus wall and the overlying bone. In this case it is not necessary to tie the jugular vein.

excising the outer wall, search is made for the superior petrosal sinus, which presumably is thrombosed, although perhaps only by normal clot. To expose this tributary, which enters the transverse sinus at the point at which it turns downwards to form the sigmoid sinus, bone must be removed in front of the transverse sinus along the angle forming the roof and inner wall of the mastoid and antrum; that is, along the superior margin of the petrosal bone. If the inner surface of the transverse sinus in its neighbourhood be normal, nothing need be done. If, however, the sinus wall be infected, the petrosal sinus should be followed

out, if possible, its outer wall being incised and the clot removed, bleeding being afterwards arrested by pressure.

As a final step, the gauze plugging which still obliterates the lumen of the sinus in its upper part is removed. If the sinus be normal at this point, free hæmorrhage will occur; this is arrested at once by again introducing a strip of gauze between the sinus and the bone. Although during the earlier stages of the operation the inner lining of the posterior portion of the sinus may have seemed to be normal, yet it occasionally happens that hæmorrhage does not at once occur on removing the plug of gauze; but after a moment or two a long smooth clot, gradually tapering at its end, may be shot out from the opening within the sinus, being followed by a gush of blood. The terminal portion of this clot is non-infective and of recent formation. Its appearance is always a matter of satisfaction, as it means that the sinus has been freely exposed and opened behind the infected area.

If on exposure of the sinus it be found that the clot extends so low down that it will be impossible to obliterate the sinus well below the infected area, the jugular vein should be ligatured at once before interfering further with the sinus from the mastoid wound.

Attempts to remove the clot from the jugular bulb by curetting out the sinus from above are only referred to to be condemned. The surgeon who believes in this method hopes that all the infected portion of the clot will be swept out by the flow of blood. It is not, however, always possible to introduce a curette into the jugular fossa, and if the clot extends beyond this region it cannot be curetted away completely. The result of the operation does not depend so much on the skill of the surgeon as on whether the terminal portion of the clot be infected or not. Recovery is most likely to take place if a non-infected clot already extends beyond the region of the curette and so obliterates by natural means the lumen of the vein below the point reached by the surgeon. If, on the other hand, free hæmorrhage occurs as a result of the curetting, it means that the lumen of the vein has been restored, but there is no guarantee that all the clot has been completely removed. If any infective portion remains, a fatal result will almost certainly occur as the result of pyæmia.

LIGATURE OF THE JUGULAR VEIN

Indications. Unfortunately, opinion is not unanimous with regard to this matter. The chief arguments raised against ligature of the jugular vein are: (1) That it favours extension of the thrombus along the veins communicating with it, especially along the inferior petrosal and

condyloid veins, which enter the jugular bulb. (2) That it in no way prevents the spread of infection along other paths, owing to the freedom with which its tributaries communicate with one another. (3) As a result of obstruction in the circulation, acute inflammation of the cerebellum may take place.

Since the jugular vein should only be ligatured if the symptoms point to the onset of a general infection of the circulation and if at the same time it be found impossible to obliterate the sinus below the infected thrombus, and since this vein is the chief route by which this infection takes place, it seems a matter of common sense that it should be ligatured. At the same time, as many as possible of its tributaries above the point of ligature should also be ligatured well beyond the point at which they may be thrombosed.

Although extension of the infection may take place along other veins after ligature of the jugular vein, it is impossible to say whether the result is *post* or *propter hoc*. Against ligature, statistics have been quoted to show that in a series of cases in which the jugular vein has not been tied the percentage of recoveries is just as high as in those in which it had been ligatured. This argument is not quite sound, because there is no doubt that in those cases in which ligature of the jugular vein is justified, the chances of recovery, owing to the extension of the thrombus downwards, must be less than in the less serious cases in which it is admittedly unnecessary to tie the vein. It is also impossible to say how many cases would otherwise have ended fatally if ligature had not been performed.

In the majority of cases the vein is ligatured after exploration of the transverse sinus. In a few cases, however, the symptoms warrant it being performed as a primary step of the operation, even before the mastoid process has been opened.

After exposure of the transverse sinus. (i) If the clot extends so low down that it is impossible to obliterate the lumen of the sinus below its lower limit.

(ii) If there be thrombosis of the bulb of the jugular vein. This condition is sometimes difficult to diagnose. There may be no symptoms, excepting, perhaps, rigors, occurring during the course of chronic middle-ear suppuration, as even the lower portion of the sinus may be quite normal in appearance owing to the clot being limited entirely to the jugular bulb. The probability of the diagnosis being correct is strengthened by the presence of granulations or carious bone on the floor of the tympanum. It is better to risk tying a normal vein than to fail to tie one already infected.

(iii) If the sinus was obliterated above the jugular bulb at the primary

operation and rigors occur subsequently, showing that the sinus is infected still lower down.

Before exposure of the transverse sinus. (i) If there be thrombosis of the jugular vein. In addition to the ordinary signs of transverse sinus thrombosis, there may also be infiltration of the tissues, or tenderness along the anterior border of the sterno-mastoid muscle. The prevalent idea that a thrombosed jugular vein can be felt on palpation as a hard cord extending down the neck is erroneous. If anything be felt it is probably some enlarged cervical glands lying along the line of the vein. In any case it is bad practice to palpate the jugular vein, as by doing so there is considerable risk of dislodging particles of the septic clot.

(ii) If, as a result of septic infection, the general condition of the patient be so serious that a prolonged operation seems unjustifiable. In such cases, the transverse sinus is rapidly exposed and incised after tying the internal jugular, its contents being curetted out and the wound cavity lightly plugged; the completion of the operation, consisting of the opening up of the mastoid cells and tympanic antrum, and possibly also exploration of the intracranial cavity, may be performed next day or later.

(iii) If it be doubtful whether septic thrombosis of the sinus has already occurred, it is justifiable in certain cases merely to expose the sinus freely and not to open it (see p. 285). If rigors subsequently occur in these cases and it becomes evident that the sinus has become infected after all, then it is wiser to tie the jugular vein as a primary step of the operation before opening up the sinus itself.

The writer's reason for doing so is that at the second operation he has always found the clot to be extensive, or, at any rate, to be situated so low down as to prevent the sinus being obliterated below the infected area.

Operation. Formerly it was considered sufficient to divide the vein between two ligatures and to leave it *in situ*. Now, however, the upper portion of the vein is brought out through the wound in the neck after this has been done.

The patient lies in the recumbent position with the affected side close to the edge of the table. The head and shoulders should rest on a hard pillow in such a fashion that the neck is slightly extended, the chin being drawn upwards and the head turned a little to the opposite side so that the anterior border of the sterno-mastoid muscle can be clearly defined throughout its whole length. The surgeon stands at the side to be operated on. The neck is carefully cleansed, but in doing so care should be taken not to rub the neck too violently, nor should any attempt be made to palpate the line of the jugular vein in the

hope of feeling it. There is no object in doing so, and if it is thrombosed a portion of the clot may be dislodged.

An incision, at least three inches in length, is made along the anterior border of the sterno-mastoid muscle, the mid-point of the incision corresponding to about the level of the cricoid cartilage. On cutting through the skin and platysma some small veins may be met with: they should be clamped with forceps and divided. If, however, the anterior jugular vein be exposed, it should be drawn to one side, if possible, and not divided. The anterior border

of the sterno-mastoid muscle is clearly defined, until the upper border of the omo-hyoid muscle is reached (Fig. 182).

Its edge is then drawn slightly outwards by means of a retractor and separated from the underlying deep fascia. Beneath this fascia is the carotid sheath, which encloses not only the carotid artery but the internal jugular vein and the vagus nerve. The vein is lateral and somewhat superficial to the artery, and the vagus nerve lies behind. A vein of varying size will be seen crossing obliquely downwards and outwards to pierce the deep fascia at a level corresponding



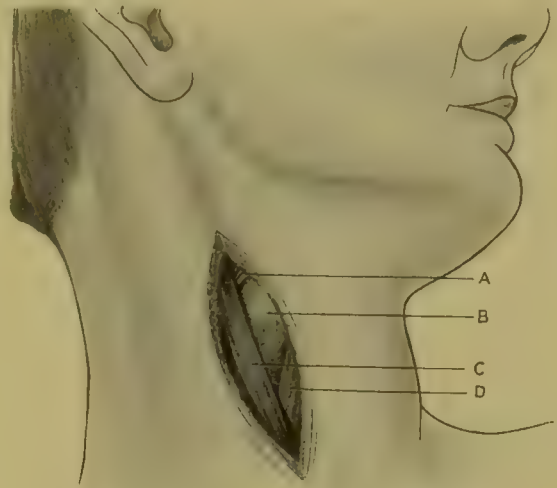

to the cornua of the hyoid bone; this is the common facial vein about to enter the internal jugular (Fig. 183). If the surgeon has not had much experience and has difficulty in finding the jugular vein, a certain method of doing so is to find the facial vein and then follow it down until it enters the jugular. The carotid sheath should be opened about this point, and the position of the vein ascertained by feeling the pulsations of the carotid artery. The sheath of fascia covering the jugular vein is picked up with a pair of fine forceps and cut through with a sharp scalpel, which should be inclined obliquely outwards so that the flat of the knife is held towards the vessel. Any enlarged lymph glands lying over the vein must be removed.

When the vein has been identified, a blunt dissector is passed between its outer wall and the sheath, so as to separate the two. The sheath is

FIG. 182. INCISION FOR EXPOSURE OF THE JUGULAR VEIN. The illustration shows the superficial structures. A, Common facial vein; B, Fascia covering the hyoid bone; C, Anterior border of the sterno-mastoid muscle; D, Omo-hyoid muscle.

When the vein has been identified, a blunt dissector is passed between its outer wall and the sheath, so as to separate the two. The sheath is

incised upwards and downwards until the vein is freely exposed. If the vein be patent, it will be of a bluish colour, expanding and diminishing in volume with each act of respiration. If it be thrombosed, there is usually accompanying periphlebitis which may make the separation of the sheath from the vein and the surrounding tissues difficult. If there be no periphlebitis, the thrombosed portion may be purplish, or, if the clot be of

long standing and breaking down, more of a yellowish colour; the vein stands out as a cord and does not pulsate. If the thrombus be limited to the portion above the entrance of the common facial vein, the upper portion of the jugular may be small and collapsed, only becoming full and pulsating below the point at which the facial joins it.

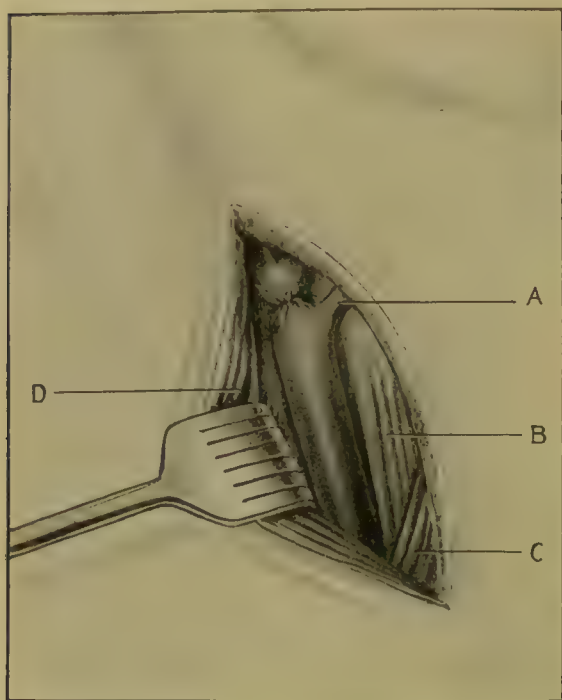

FIG. 183. EXPOSURE OF THE JUGULAR VEIN HIGH UP. A, Common facial vein; B, Sterno-hyoid muscle; C, Omo-hyoid muscle; D, Anterior border of the sternomastoid muscle retracted outwards. A ligature is placed around the jugular vein just above the common facial vein. When the jugular is ligatured at this spot it is not necessary to tie the facial vein. In actual practice the vein, of course, would be tied and cut between two ligatures, the upper portion of the vein being brought out into the neck.

The next step in the operation is to get well below the point at which the jugular is thrombosed. If the thrombus be practically limited to the jugular fossa the vein may be ligatured above the common facial; if not, as low down the neck as possible. In ligaturing the vein low down in the neck, the skin incision must be extended downwards, and as the lower portion of the neck is reached, the omo-hyoid will have to be pulled aside. The probe should be passed all round the vein so as to make certain that it is freed from its sheath, and especially that it

is separated from the vagus nerve which lies behind it.

An aneurysm needle threaded with silk is now passed around the vein from within outwards. The loop of silk is cut so as to form two ligatures, and the aneurysm needle then withdrawn; the lower ligature is first tied, its ends being cut short. The upper ligature is then tied a short distance above it, but in this case the ends are left long. The

vein is raised from its bed by slight traction on this ligature and is cut across between the two, the lower portion being allowed to sink back into the wound. The upper portion is then carefully separated for some distance upwards. Lying behind the vein may be seen the vagus nerve (Fig. 184). Any tributaries are clamped between two forceps, cut across, and ligatured, the upper end of the vein being brought out into the upper angle of the wound. Care must be taken that enough of the vein is dissected out to allow of this being done, especially if the ligature is applied above the level of the common facial; in this case the facial need not be tied.

If there be no periphlebitis, inflammation of the soft tissues, or thrombosis of the vein itself in the neck, the wound may be closed by means of silkworm-gut sutures, excepting at its upper and lower angles, the jugular vein being tied to the margin of the upper wound, and a tube inserted at the upper and lower points of the incision. If, however, the vein be thrombosed, and especially if there be periphlebitis, the wound should be left open, except perhaps at its lower angle, and should be lightly packed with gauze, as in these cases cellulitis of the neck may afterwards occur.

After completion of the opera-

tion in the neck the surgeon turns to the mastoid process. If the ligature of the vein has been the primary step, the mastoid operation is now performed and the transverse sinus is freely exposed for a considerable distance behind the thrombus. If, however, the mastoid operation has been the first stage, and the jugular has been tied as soon as exposure of the sinus showed it to be thrombosed, the operation on the mastoid is now completed and the sinus opened as already described (see p. 286). The next step is to incise the sinus freely from

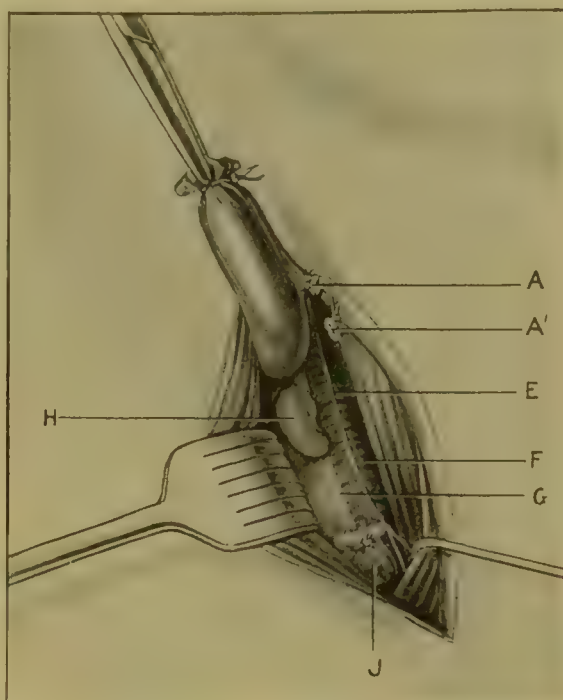

FIG. 184. LIGATURE OF THE JUGULAR VEIN LOW DOWN IN THE NECK. The upper portion of the vein is dissected out and brought into the neck. A, A', Cut ends of the ligatured facial vein; E, Descendens hypoglossi nerve; F, Carotid sheath and internal carotid artery; G, Vagus nerve; H, Lymph gland; J, Lower end of the internal jugular vein. The hook pulls aside the omo-hyoid muscle.

above downwards towards the jugular fossa and curette out the thrombus.

If there be considerable hæmorrhage, it means that the thrombus is probably parietal and situated within the jugular bulb, the bleeding presumably coming from the inferior petrosal sinus or other tributaries which enter the bulb or upper portion of the jugular vein. If the bleeding be excessive, the sinus is plugged after a moment or two, by inserting a piece of gauze into its lumen towards the jugular bulb.

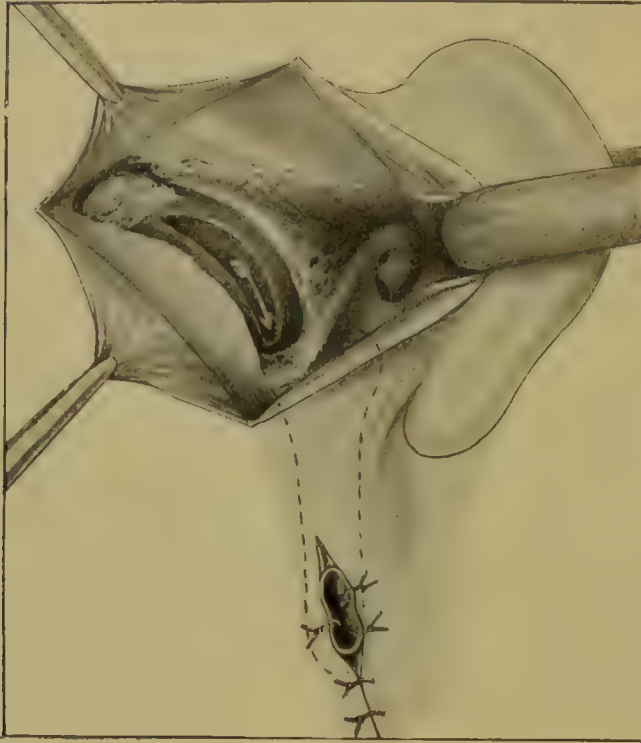

FIG. 185. FREE EXPOSURE OF THE TRANSVERSE SINUS, WHICH HAS BEEN INCISED, WITH LIGATURE OF THE JUGULAR VEIN. The transverse sinus is obliterated posteriorly by a plug of gauze pressed in between its outer wall and the underlying bone. The sinus is freely exposed almost down to the jugular fossa. The vein has been ligatured and its upper portion sutured to the skin wound in the neck. The arrow shows the direction along which the sinus and vein are syringed.

In this case the portion of the vein brought into the neck is usually also filled with blood. After isolating it from the deeper tissues by packing strips of gauze round it, the vein is deliberately opened just above the ligature. The bleeding usually stops after a moment or two, but if it cannot be controlled, the lumen of the vein must again be closed by a ligature, the end of the vein being allowed to project on to the neck.

If there be no bleeding from the lower portion of the transverse sinus and jugular bulb, it means that the vessel is completely thrombosed at this point.

The clot should now be removed by curetting through the sinus from above downwards towards the jugular bulb, and also from below upwards through the open end of the jugular vein.

The venous channel is afterwards syringed through from above downwards. To do this, a piece of rubber tubing is inserted into the opening in the transverse sinus and some warm saline solution is injected through it with a syringe. If the clot be not firmly adherent it can usually be

washed out through the opening in the vein. No force should be used. If gentle syringing be not sufficient to expel the clot, the attempt must be given up. The chief objection against syringing is the possibility of particles of the septic thrombus being forced into the veins communicating with the jugular bulb. A small drainage tube is inserted within the sinus.

In order to keep the lumen of the vein in the neck open, it should be stitched to the edge of the wound surface by several catgut sutures. If the bleeding necessitated plugging of the lower end of the sinus and retention of a ligature on the vein in the first instance, syringing should be postponed until the first dressing; the portion of the vein left protruding through the skin wound in the neck is then cut across, and the edge of the vein sutured to the margin of the wound under cocaine.

The mastoid cavity is lightly plugged with gauze and a dry dressing applied. The wound in the neck is similarly treated.

After-treatment and progress of the case. There is frequently considerable shock after the operation, especially if exposure of the jugular bulb has been undertaken, partly owing to the duration of the operation and to hæmorrhage. If the patient be very collapsed, a continuous saline injection, to which some brandy may be added, may be given per rectum according to Moynihan's method. After the primary shock has passed off, the immediate result is usually satisfactory.

If the jugular vein has not been ligatured, the first dressing should be performed within forty-eight hours, the gauze packing being removed, the wound syringed out, and afterwards repacked. The plugs of gauze, which were pressed in between the outer wall of the sinus and the overlying bone in order to obliterate the lumen of the latter, should not be interfered with for at least six days. If the case progresses favourably, the temperature becomes normal within a day or two, the patient feels well, and the wound assumes a healthy appearance. If, on removal of the gauze plugging, hæmorrhage takes place, then the plugging must be renewed and not touched again for three or four days. After it is possible to remove these plugs, the wound is treated as has already been described in Schwartze's operation or in the complete operation in which the posterior wound was left open.

If the jugular vein has been ligatured, the sinus and vein should be syringed through daily, and this should only be stopped after all secretion has ceased, usually a matter of a week or ten days.

When the sinus, jugular bulb, and vein have been exposed throughout their length the wound is treated as an ordinary surgical one, being packed until it granulates up from the bottom (*vide infra*).

Apart from intracranial and pyæmic complications, the progress of

the case may be delayed owing to the enfeebled and septic condition of the patient, and also from the occurrence of abscesses in the neck, or region of the mastoid itself. These abscesses are the result of septic thrombosis occurring in some tiny vessel. The first sign of their occurrence is an attack of pyrexia, shortly followed by a painful swelling at the affected spot. Any collection of pus should be drained at once. Although it is quite good practice to close the incision in the neck in a clean case, yet there must be no hesitation to open it up on the slightest sign of it becoming septic.

The case may appear to progress favourably for the first week or ten days, and then an intermittent and increasing pyrexia may occur for no obvious reason. This is usually due to extension of the infection along the petrosal sinuses, or perhaps along the transverse sinus.

Symptoms of involvement of the cavernous sinus may arise, perhaps even with formation of a peri-orbital abscess; or, on the other hand, the patient may gradually sink in consequence of septic toxæmia; or the end may come more suddenly with the onset of basal meningitis. Unfortunately, these cases are almost hopeless from the first, as very little can be done from a surgical point of view owing to the fact that they are not seen soon enough.

In thrombosis of the cavernous sinus the only hope of recovery lies in its exposure and incision of its wall. The sinus may be approached by tracking forwards the superior petrosal sinus—a matter of considerable difficulty, and seldom justifiable. Recently Charles Ballance has suggested the adoption of the Hartley-Krause route for extirpation of the semilunar ganglion, and says he has found the operation easy and effectual. If pus be evacuated from the sinus he considers it advisable to adopt the recommendation of Voss, who cuts away the zygoma and removes more bone from the basal aspect of the skull so as to get direct drainage.¹

EXPOSURE OF THE JUGULAR BULB

This may be performed either by following the sinus downwards or through the floor of the acoustic canal and tympanum. The former method was first described by Grunert; ² the latter by Piff.³

Indications. The object of the operation is to remove the septic clot situated within the jugular bulb in the hope of preventing extension of the infection along the veins leading into it, more especially the inferior petrosal sinus. This indeed has been known to occur even after

¹ Allbutt and Rolleston's *System of Medicine*, 1908, vol. iv, part ii, p. 495.

² *Archiv für Ohrenheilkunde*, 1902, vol. liii, p. 287.

³ *Ib.*, 1903, vol. lviii, p. 76.

the transverse sinus has been curetted out, the jugular vein ligatured, and the venous channel syringed through.

Grunert's operation. After free opening of the mastoid process and exposure of the outer wall of the transverse sinus, the skin incision is extended downwards beyond the tip of the mastoid. The soft tissues are then separated from the bone forwards and backwards so as to expose completely not only the mastoid process, but also the digastric fossa and base of the skull immediately behind it, up to the outer bony margin of the jugular foramen. Unless care is taken, the forcible traction forwards of the soft tissues necessary to expose the field of operation may injure or tear the facial nerve as it emerges from the stylo-mastoid foramen.

The tip of the mastoid process is removed first. The transverse sinus is then freely exposed to its lowest possible limit by removing the overlying bone. In doing this it must be remembered that the sinus becomes horizontal just before it ends in the jugular fossa, so that at this point the skull forms its floor instead of its outer wall.

After having exposed the sinus as freely as possible, the 'bridge' of bone separating it from the outer wall of the jugular foramen is removed in small pieces by nipping it away with narrow biting forceps until the jugular bulb is exposed from its outer surface. The facial nerve should not be injured, as it lies in front and lateral to the portion of the bone to be removed.

In performing the later stages of the operation, the patient's head should be turned well over to the opposite side in order to get a good view of the parts lying behind and beneath the mastoid process; and in tracking the sinus downwards, the probe should be used carefully in order to try to define the exact position of the jugular fossa.

Piff's operation. Owing to the anatomical difficulty of reaching the jugular bulb by following the sigmoid sinus downwards, especially in those cases in which the sinus lies far forwards and in which, at the same time, there is a very well-developed jugular fossa, Piff recommends exposure of the jugular bulb from above through the acoustic canal. The object of this method is to prevent injury to the facial nerve, which he states is almost certain to occur in Grunert's operation, if carried out in cases such as those just mentioned.

After the complete mastoid operation has been performed, the skin incision is extended downwards and forwards in order that the soft tissues may be freed from the floor and anterior surface of the bony portion of the acoustic canal as far forward as the petro-tympanic fissure. The soft tissues are pulled forward with a blunt hook to give sufficient room. The lower portion of the tip of the mastoid is removed by means of the gouge, as far as can be done without injuring the facial nerve, which in this

operation is pulled backwards with the soft tissues at the posterior inferior margin of the wound. The lower bony margin of the acoustic canal, now freely exposed, is removed by means of a pair of fine biting forceps until the jugular surface of the tympanum is reached. If there be not sufficient room, the bone may be clipped away as far as the styloid process, which also may be removed by bone-forceps after the muscles attached to it have been dissected off.

In freeing the styloid process, its posterior surface must be approached with caution for fear of injuring the facial nerve, which here lies in close connexion with it. In the front of the wound the capsule of the mandibular joint may be exposed, but must not be interfered with.

After removal of the styloid process, the uppermost portion of the jugular vein should be seen emerging from the jugular fossa. This is followed upwards by careful removal of the bone between it and the floor of the acoustic canal and tympanum, until the jugular bulb is brought into view. This part of the operation must be proceeded with very cautiously, the bone being nibbled away in small fragments with gouge forceps which are of sufficient strength to nip through the bone without having to wrench it away. The amount of bone to be removed and the difficulty of the operation depend largely on the anatomical condition found.

Whether Grunert's or Piffi's operation has been employed, the operation may be completed either by incising the outer wall of the sinus and jugular bulb, then curetting out the thrombus, and finally washing through the lower portion of the vein from above downwards, or by the more radical method of also exposing the upper portion of the jugular vein throughout its whole length. To do this the post-aural incision is continued downwards until it joins the one previously made in the neck. To obtain room, the neck must be somewhat extended and the jaw pulled well forward and the sterno-mastoid muscle backwards. The jugular vein is then dissected upwards towards the bulb.

The nearer the jugular fossa is approached the deeper and more difficult becomes the exposure of the vein. Passing in front of it may be found the stylo-pharyngeal, stylo-hyoid, and digastric muscles. In Grunert's operation they need not be cut through as the vein will lie posterior to them. In Piffi's operation these muscles probably have been already reflected forwards, after removal of the styloid process.

Particular care must be taken not to injure the nerve trunks, which are in such close relationship with the vein. Lying immediately behind the vein is the vagus nerve; the accessory nerve passes downwards and outwards behind it, and the glosso-pharyngeal and hypoglossal nerves forwards between the vein and the internal carotid artery.

After the vein, the jugular bulb, and the sigmoid sinus have been exposed throughout their course, their outer wall is cut through with a pair of blunt-pointed scissors along its whole length, so as to convert the venous canal into an open gutter. The thrombus is then curetted out and the dissected portion of the jugular vein cut off as high up as possible. Any bleeding from the inferior petrosal sinus or condyloid veins, which may not be thrombosed, should be arrested by direct pressure of a strip of gauze over the bleeding points. The wound cavity is then washed out with a weak solution of biniodide of mercury and dried.

The lower portion of the incision in the neck may be closed with sutures and a small drainage tube inserted at its lower angle. The upper portion of the wound, now directly continuous with that of the mastoid cavity, is left open and packed lightly with gauze, which is inserted into the remains of the venous channel.

Comparisons of operations for transverse sinus thrombosis. Except when the thrombus is limited to the upper part of the sigmoid sinus, it is undoubtedly wiser to tie the jugular vein than to be content with curetting out the clot after obstructing the sinus above and below by means of gauze plugs. With increasing experience I am more in favour of ligation of the jugular vein. I have to regret at least two fatal results for not having done this. I cannot point to any instance in which early ligation of the jugular vein has prevented recovery, although, on the other hand, I feel sure that in many cases recovery would not have taken place without this procedure. Exposure of the jugular bulb is so difficult an operation and requires so much time, especially if the whole length of the upper portion of the jugular vein is also dissected out, that it is seldom advisable to perform it; nor will it often be justifiable owing to the condition of the patient, who is seldom strong enough to undergo such a prolonged operation. The records of this particular operation are so few that it is impossible as yet to determine its value.

If the sinus be exposed as low down as possible, and the jugular vein dissected out and brought out into the neck, and the venous channel afterwards syringed through, the chances of recovery should be almost as good as in the case of free exposure of the jugular bulb.

If the inferior petrosal sinus be already infected before the operation, it does not matter whether the operation performed is that of syringing through the jugular bulb or freely exposing it, as in either case the inferior petrosal sinus cannot be followed out.

Curetting of the lower portion of the sinus without previous ligation of the jugular vein should never be done.

Difficulties and dangers of the operation. The chief difficulty in these operations is anatomical; the chief danger is hæmorrhage.

If the hæmorrhage be due to accidental tearing of the wall of the sinus in the earlier part of the operation, and if it be impossible to obliterate the sinus below this point by pressing in gauze between its wall and the underlying bone, then the jugular vein should be tied before anything else is done.

Extreme vascularity of the bone is not unusual after ligature of the jugular vein. In these cases the surgeon must rely on the cleverness of the assistants in keeping the field of operation clear by careful swabbing.

In exposure of the jugular vein there may be difficulty in finding the vessel, especially if the cervical glands are enlarged, or if there be matting together of the tissues in consequence of periphlebitis or cellulitis. In these cases the best plan is to identify the common facial vein and then trace it down to its entrance into the jugular vein.

With regard to the sinus, the chief danger is injury of its inner wall whilst curetting out its contents: this may afterwards give rise to meningitis or a cerebellar abscess. Accidental pricking of a non-thrombosed jugular vein may allow of entry of air into the vein and so cause death: this is a catastrophe I have not yet met with. Also, if the operator be careless or inexperienced, he may injure the carotid artery or vagus nerve; in the former case the only thing to do is to ligature the artery above and below the wound.

Complications. The chief intracranial complications are meningitis and cerebellar abscess; the former usually from extension of the septic thrombosis along the petrosal sinuses. If, at the time of operation, it be doubtful whether intracranial suppuration already exists or not, the surgeon should content himself with removing the septic thrombus from the sinus and await further symptoms. At the time of the operation, however, sufficient bone should be removed to expose the dura mater over the cerebellum. If, in addition to the clinical symptoms, the appearance of the dura mater, the increased intracranial tension, and the absence of palpation suggest the presence of an abscess, the cerebellum should then be exposed and explored (see p. 313). Before doing this, the wound should be made as aseptic as possible and a fresh set of sterilized instruments used.

The complications resulting from general septic infection are pyæmia and septicæmia.

Prognosis. The prognosis depends entirely on whether the septic focus can be completely removed or not. Failure to do this is frequently due to the operation not having been sufficiently extensive. It is a matter of experience that if a second operation has to be performed recovery seldom takes place. For this reason the first operation must be thorough.

If such cases could be operated on in the earliest stage whilst the infective thrombus was still limited, without doubt a higher percentage of recoveries would be obtained. Unfortunately, the surgeon may not be summoned until too late, owing to the seriousness of the condition not having been realized.

In any individual case it is impossible to tell for the first few days after the operation what the ultimate result will be. Without operation a fatal termination is practically certain.

The following are the results of sixty cases on which I have operated ;

RECOVERIES	
<i>Thrombosis of the transverse sinus and jugular vein</i>	8
<i>Thrombosis of the sinus :</i>	
(a) Extensive	9
(b) Localised	10
(c) With intracranial complications	3
DEATHS	
<i>Meningitis :</i>	
(a) With extensive thrombosis, including jugular vein	9
(b) With internal-ear suppuration	5
<i>Pyæmia :</i>	
(a) With empyema	4
(b) With pyopneumothorax	5
<i>Cavernous sinus thrombosis</i>	3
<i>Cerebellar abscess</i>	2
<i>Cerebral abscess</i>	1
<i>Collapse after operation</i>	1

In the majority of cases which died, there were already other intracranial complications before operation took place.

Infection of the intracranial cavity by direct extension of the disease may indeed be unavoidable. Death from general pyæmia would, in my opinion, be much less frequent if the case could be operated on early enough. In the cases which recovered, although in a fair proportion the infection of the sinus and even of the jugular vein was extensive, serious intracranial complications or general pyæmia had not occurred. The jugular was not tied in five of these cases; in three, the sinus was found infected at the operation with no other symptoms, the condition being that of a localised abscess; in the other two there was an early parietal thrombus, the diagnosis having been already established by the occurrence of repeated rigors. Of the cases which died, in a very few was there any hope of recovery even before operation was attempted. In two cases a fatal result, in my opinion, was owing to the jugular vein not being ligated. In the one there was a localised clot at the knee of the sigmoid sinus, and after its removal the sinus was simply obliterated above and below. Within forty-eight hours septic pneumonia with

empyema of the lung occurred. Autopsy showed the sinus, jugular bulb and vein to be absolutely free. Infection of the lungs no doubt took place during the operation from a small fragment of the clot becoming disintegrated, which I feel sure from my experience of other cases would have been avoided if the jugular vein had been ligated in the first instance.

The other case was a child suffering from acute mastoid disease in which the sinus was covered with granulations. As there were no rigors or evidence of septic infection, the sinus was not opened, nor the vein ligated. Within a few days, owing to pyrexia, the sinus was opened. As the clot was quite localised, the walls of the sinus were obliterated above and below. In this instance again, owing to downward spread of the septic thrombus, death eventually occurred from pyæmia.

CHAPTER X

OPERATIONS FOR INTRACRANIAL ABSCESS OF OTITIC ORIGIN

AN intracranial abscess, the result of disease of the temporal bone, is usually situated close to the surface of the brain, and is in close relationship with the diseased area of bone through which the infection has taken place. The actual track of the infection can frequently be traced through the bone to the dura mater and brain substance itself; sometimes, indeed, a fistula is found to pass through the bone and to communicate with the intracranial abscess. On the other hand, though rarely, the surface of the bone to all appearances is normal and there are no adhesions between it and the dura mater and underlying brain substance, and the abscess may be situated deeply within the brain.

With regard to the comparative frequency of temporo-sphenoidal and cerebellar abscess, in 100 cases collected from the records of the London Hospital the writer found that in children under ten years of age temporo-sphenoidal abscess occurred in 87% and cerebellar only in 13%, whereas in adults cerebral abscess occurred in 65% and cerebellar in 35%; and that a cerebral and cerebellar abscess occurred together only in 5% of the cases.

These statistics are practically the same as Körner's.¹ Ballance, on the other hand, considers cerebellar abscess a more frequent occurrence than temporo-sphenoidal.

Multiple abscess may be met with, usually the result of pyæmia.

Indications. An intracranial abscess must always be opened and drained.

Indications pointing to such a condition are persistent headache, purposeless vomiting, a slow pulse, a subnormal temperature, and optic neuritis. With this there is usually some change in the mental condition, especially in the case of a temporo-sphenoidal abscess. In the early stages there may be attacks of simple forgetfulness or mental aberration, or, on the other hand, that of extreme mental excitement. Owing to the intracranial pressure caused by the increase in size of the abscess, the mental state becomes impaired and the condition known as slow cerebration or the 'dream state' may be observed.

¹ *Die otitischen Erkrankungen des Hirns, der Hirnhäute und der Blutleiter.*

It must, however, not be forgotten that the same clinical picture may be produced by other conditions, such as an intracranial tumour : in the case of a middle-ear suppuration, however, an intracranial abscess may be diagnosed unless this can otherwise be excluded.

Before operation is decided on, the site of the lesion must be determined. This can only be done if certain localising symptoms are present.

In a temporo-sphenoidal abscess, if the cortical region be affected, there may be paralysis or paresis of the opposite side, beginning with the face and then spreading to the arm and leg ; or in the opposite order if the internal capsule be involved.

If the left temporo-sphenoidal lobe be the site of the lesion, aphasia may be met with, and if the abscess extends backwards, word-blindness may occur. If the centre of hearing be affected there may be complete deafness of the opposite side owing to its destruction ; or tinnitus or hyperacusis if the centre be only irritated by the proximity of the abscess ; or if the anterior extremity be involved, anosmia or parosmia may be noticed. Another important sign, occurring in conjunction with the above symptoms, is a fixed pupil on the affected side.

In a cerebellar abscess the symptoms are less marked, or may even be absent, so that the abscess may remain undiagnosed during life and only be discovered at the autopsy, which may perhaps have been performed on account of the sudden and unexpected death of the patient from rupture of the abscess itself. In walking, in addition to a peculiar staggering gait, there is a tendency for the patient to direct his course gradually towards the affected side. Lateral nystagmus, if present, is usually directed towards the affected side and has to be differentiated from that due to internal-ear disease. In contra-distinction to vestibular nystagmus it varies in being usually directed to the side towards which the eyes are deviated. The slowness of the pulse-rate (bradycardia) becomes increasingly marked as the abscess increases in size, sometimes being reduced to less than fifty beats a minute ; this sign may be of considerable diagnostic importance in differentiating a cerebellar abscess from internal-ear suppuration. Unilateral co-ordination of movement may be demonstrated by lack of precision to touch a point with the finger ; for example, to touch the tip of the nose with the eyes shut. This movement will be defective on the affected side. Babinsky has drawn attention to another test which he terms dysdiadokokinesis. If the patient performs a simultaneous movement such as rotation of both hands, it will be found that on the affected side the movement is carried out much more slowly and imperfectly. Optic neuritis and vomiting usually are more severe than in temporo-sphenoidal abscess. Headache, if present, may be referred to the occipital region, and there may also be slight

retraction of the neck or pain behind the mastoid region as a result of localised and early meningitis of the posterior fossa. If the abscess be very large, there may be paresis or paralysis of the facial nerve and perhaps also of the upper extremity. The deep reflexes may also be altered, the knee-jerk being frequently absent on the affected side. The patient in the late stage usually lies curled up in bed on the side opposite to the lesion, with the knees flexed.

Methods of operation. Two methods may be employed :

1. Trephining directly over the area of the abscess (rarely necessary).
2. First performing the mastoid operation and then following out the route of infection (usual method).

In the case of middle-ear suppuration, trephining has practically been abandoned, and rightly so, since it has become recognized that the intracranial abscess is due to direct extension of the pyogenic infection from the middle-ear and mastoid cavities.

The only circumstances in which trephining may be advised are—(1) If the diagnosis be certain and the operator has no experience of aural surgery. In a case of emergency he is wiser, perhaps, to trephine and drain the abscess, leaving the mastoid to be dealt with afterwards by someone competent to do so. (2) If, after performing the mastoid operation, the situation of the abscess be doubtful. In order to diminish the risk of infection of the brain by an exploratory puncture which may prove negative, the bone may be trephined a little beyond the mastoid wound, either above or behind, according as a temporo-sphenoidal or cerebellar abscess is suspected. If, however, it be considered advisable to make a fresh opening in the bone beyond the septic wound cavity, the aural surgeon will probably prefer to do so by means of the gouge and bone-forceps, to which he is more accustomed.

Trephining has also been advised if the patient is so ill that a prolonged operation is impossible ; or if there is cessation of respiration during the operation itself, which may occur in a cerebellar abscess as a result of pressure on the medullary respiratory centres. To those accustomed to perform the mastoid operation, the opening of this cavity and the necessary removal of bone can be done more rapidly by the gouge or bone-forceps than by the trephine.

For whatever reason trephining is done, it is afterwards essential to perform the mastoid operation and to remove the primary focus of the disease, otherwise one of the fundamental principles of surgery will be neglected.

Operation. The preliminary preparation of the patient is the same as for the mastoid operation, only the head should be shaved over a wider area. The exposure of the field of operation is the same whether

the brain is explored through a trephine opening or from an extension of the mastoid operation.

In the case of the temporo-sphenoidal lobe, it is necessary to extend the incision behind the auricle vertically upwards for an inch or more (Fig. 187); whereas if the cerebellum has to be explored, an incision is carried backwards at right angles to the post-aural incision, just below its mid-point (Fig. 188). In the former case, on reflecting the soft tissues from the underlying bone, the squamous portion of the temporal bone, immediately above the zygomatic ridge, will be exposed;

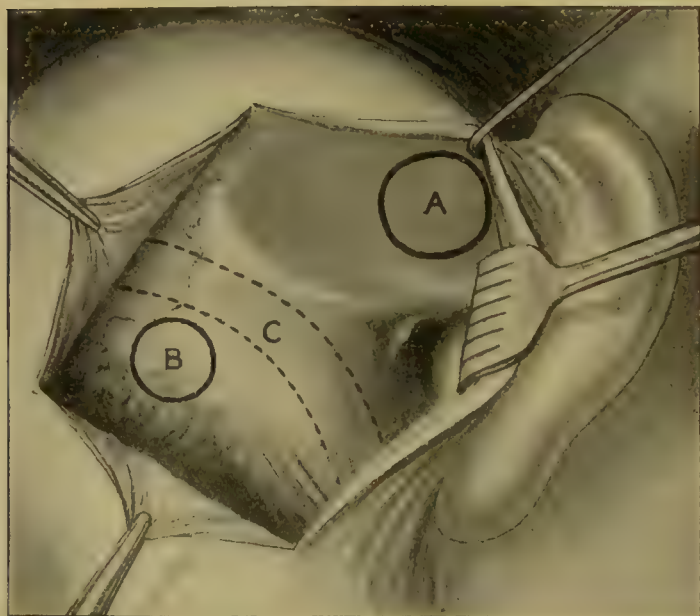

FIG. 186. TOPOGRAPHY OF THE AUDITORY REGION OF THE SKULL. A, Point of trephining for a temporo-sphenoidal abscess; B, For a cerebellar abscess; C, Dotted line marking a portion of the transverse sinus.

in the latter, the base of the skull behind and below the mastoid process and lateral sinus will be laid bare.

1. Trephining.

The trephine used should be three-quarters of an inch to one inch in diameter according as the patient is a child or an adult. Either the hand trephine or Macewen's improved pattern mounted with a guard may be used. If available, the trephine may be worked by a motor, but in this case it should be remembered

that the bone will be pierced more quickly than by the hand instrument.

Trephining for a temporo-sphenoidal abscess. The object of the operation is to expose the lowest portion of the middle fossa just above the roof of the tympanic antrum and tympanum. The trephine, therefore, should be placed so that it is situated just above the supra-meatal spine, its lowest margin being slightly above the zygomatic ridge (Fig. 186). After the disk of bone has been removed the exploration of the abscess is then carried out.

Trephining for a cerebellar abscess. The point at which the bone is trephined must be behind and below the curve formed by the transverse and sigmoid portion of the transverse sinus; that is, behind the mastoid process and below Reid's base-line.

If the mastoid operation has not been performed, the centre pin of the trephine should be placed at a point $1\frac{1}{2}$ to $1\frac{1}{4}$ inches behind the centre of the external acoustic meatus, and an inch below Reid's base-line (Fig. 186). If, however, the mastoid has already been opened and the transverse sinus exposed, the trephine should be placed so that its anterior border is just behind the sinus and its upper border well below Reid's base-line.

2. **After performing the mastoid operation.** If this has been done already, the wound is reopened, and cleansed by filling it with hydrogen peroxide. After gently curetting away any granulations the wound cavity is irrigated and then packed in order to dry it. Under good illumination, careful inspection is made to see if a fistula or a tract of diseased bone extends in any direction. Whether the middle or posterior fossa should first be explored depends not only on the clinical symptoms but also on the condition found on opening the mastoid cavity.

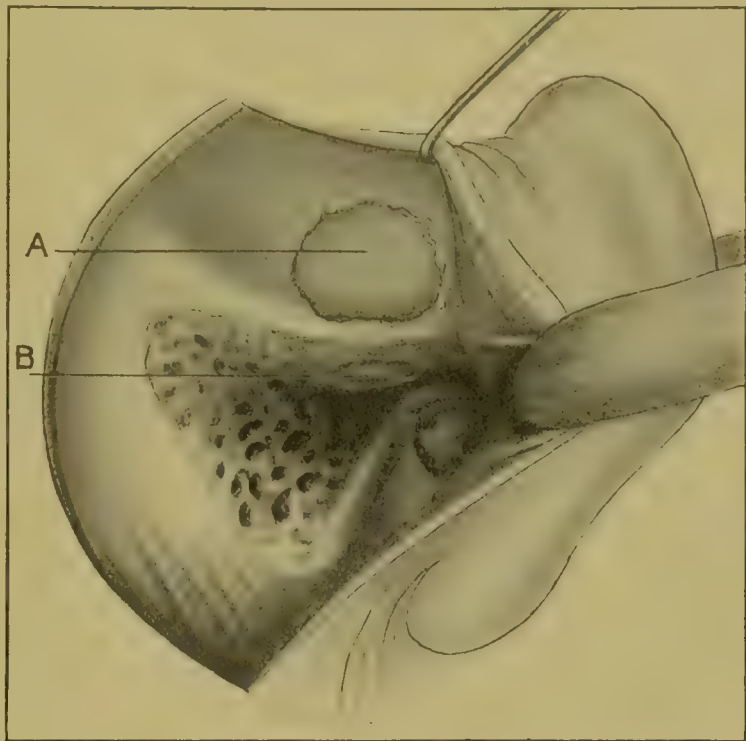

FIG. 187. EXPLORATION FOR A TEMPORO-SPHENOIDAL ABSCESS. A, Above the tegmen tympani; B, Through the tegmen tympani. Occasionally these methods are combined; the bone between the openings being also removed.

Opening of a temporo-sphenoidal abscess. A temporo-sphenoidal abscess may be explored either through its lowest point, that is, through the roof of the antrum and floor of the middle fossa, or through its outer wall just above the zygomatic ridge. To obtain a view of the roof of the antrum and mastoid cavities, the head of the patient should lie almost flat on the operating table and be turned well over to the opposite side. The bony roof of the tympanic antrum and mastoid is removed by means of the gouge and mallet, and so exposes the dura mater covering the floor of the middle fossa (Fig. 187). If a fistula communicates with the cavity of the antrum and the middle fossa, the bone surrounding it is first

attacked. In removing the bone, it must be remembered that the tegmen tympani is exceedingly thin, and unless care is taken, pieces of bone may be pressed inwards on to the overlying dura mater. Sufficient bone should be removed to determine whether the dura mater is normal or not. To do this it may be necessary to chisel away the tegmen tympani outwards until the squamous portion of the temporal bone is reached, after which a pair of bone-forceps may be used until a sufficient opening is obtained.

The condition found on examination of the dura mater varies. In many cases it is congested or covered with granulations at the site of the infection, and usually it is adherent to the underlying bone. At other times it seems normal.

Increase of the intracranial pressure, as shown by the bulging outwards of the dura mater, and absence of pulsation are suggestive of an abscess. These signs, however, are not conclusive, as on the one hand increased intracranial pressure may be due to other causes and on the other it is quite possible to have pulsation if the abscess be small and deeply placed.

If an extradural abscess be present, the intracranial cavity should not be explored at once unless this is absolutely necessary, but this step of the operation should be delayed for at least twenty-four hours. If, however, immediate operation be necessary, special precautions must be taken to render the part as aseptic as possible, and a fine layer of gauze should be packed between the margin of the bone and the dura mater in order to prevent further infection of the brain or meninges. In an uncomplicated case only sufficient bone should be removed to permit of the insertion of a large drainage tube ; that is, the dura mater should not be exposed over a larger area than the size of a shilling.

If there be disease of the tegmen tympani and the symptoms point to a temporo-sphenoidal abscess, the brain should be explored through this opening in the bone (Fig. 187), as the abscess is thus not only drained through its most dependent part, but also through its stalk.

If, however, the diagnosis be doubtful, the temporo-sphenoidal lobe may be explored through a fresh opening, just above the tegmen tympani. This will diminish the risk of septic infection from the mastoid cavity. After the dura mater has been exposed sufficiently a small incision is made in it, taking care to avoid wounding any of the vessels. With a pair of forceps the cut edge of the dura mater is drawn outwards and the incision is prolonged in each direction with a pair of blunt-pointed scissors. Similarly, the dura mater is cut through at right angles to the primary incision, so that four small flaps are made and turned back so as to expose the outer surface of the brain.

As a rule the dura mater, arachnoid, and pia mater are fused together by inflammatory adhesions, so that from a practical point of view they need hardly be considered as separate structures. Similarly, at the site of infection, the point of the so-called stalk of the abscess, the cerebral membranes are adherent to the underlying brain, especially if there has been any localised meningitis. For this reason it is sometimes necessary to peel away the dura mater from the brain, in order to expose the latter.

As a rule, very little fluid escapes : if present in considerable quantity, and if it escapes from between the dura mater and brain, it is an unfavourable sign, as it generally signifies early meningitis.

If meningitis be present, purulent lymph or secretion may be seen on the surface of the brain, either localised or spreading from the site of the infection.

If the intracranial pressure be great, the brain will bulge through the opening in the dura mater. If the abscess be very large and situated superficially, the thin layer of brain substance forming its outer wall may rupture as soon as an opening has been made in the dura mater. Sometimes, indeed, the pus may be seen to ooze through an opening in the dura mater, which may be found to communicate with the abscess cavity.

The next step is to open the abscess. Formerly a trocar and canula were used. This method is no longer in favour for the following reasons. If the wall of the abscess cavity be very thick, it may not be pierced ; secondly, the trocar may pass through the abscess cavity and enter the brain substance beyond, without draining it ; and thirdly, even if the trocar enters the abscess cavity the pus may be so thick as to plug its lumen. For these reasons a fine pair of Lister's sinus forceps or a narrow-bladed bistoury is recommended. In the ordinary case Lister's forceps can be used.

The direction in which the brain is explored depends upon the point at which this is done. Thus, if the procedure be carried out through the tegmen tympani, the brain is explored in an upward direction. The forceps are made to pierce the brain for about an inch ; the blades are then slightly dilated and the forceps partly withdrawn. If a large abscess exists, the cavity is usually opened at once and pus flows out along the track of the forceps. If the abscess be small and deeply placed, its cavity may not be entered on the first thrust of the forceps. In this case they are closed and withdrawn. The brain is then explored by thrusting the forceps first upwards and forwards, then upwards and backwards, and finally upwards and inwards ; in the latter case it is unwise to pierce the brain for more than an inch and a quarter for fear of entering the lateral ventricle.

If the brain be explored through the outer wall of the temporo-sphenoidal lobe, the first direction in which this is carried out is directly inwards. If this be not successful, the brain is further explored in a direction forwards, upwards, or backwards, the exploratory instrument at the same time pointing slightly inwards.

If exploration proves negative, it may also be necessary to explore the cerebellum. If, however, the surgeon be still convinced that a temporo-sphenoidal abscess exists, he may next pierce the brain with the bistoury, in case the forceps has failed to enter the abscess cavity, perhaps owing to its walls being very thick. If all efforts fail to find the abscess, the little finger may be inserted into the brain itself to see if the resistant wall of an abscess can be felt. This procedure, however, should be avoided if possible, as by doing so it causes destruction of a certain amount of brain tissue.

On opening the abscess cavity a varying quantity of pus escapes, usually evil-smelling. In the more chronic cases it is thick and greenish; in the acute cases it may contain shreds of necrosed brain tissue or be intermixed with bubbles of gas. Sometimes there is also an escape of turbid cerebro-spinal fluid, which if excessive is suggestive either that the lateral ventricle has been opened inadvertently or that the abscess has already burst into it. In these cases the patient is usually comatose or in the state of muttering delirium at the time of the operation.

After the abscess has been opened, the forceps or bistoury should be retained in position until the pus has drained away. A large tube is then pushed into the abscess cavity along the line of the forceps or bistoury. It is only permissible to withdraw the instrument with which the abscess has been opened after the end of the tube is well within the cavity. The outer end of the tube should be flush with the surface of the wound. To prevent it slipping too far into the brain, it may be anchored to the edge of the dura mater by a silkworm-gut suture. If the abscess be drained through the tegmen tympani, it will be difficult to bring the tube out into the wound without kinking it. For this reason I prefer to incise the brain substance slightly outwards after the abscess cavity has been reached, so that a tube can be inserted obliquely upwards and inwards at a point corresponding to the angle between the tegmen tympani and the squamous portion of the temporal bone. If the exploratory puncture has been made above the tegmen tympani and an abscess discovered, the question arises whether another drainage tube should not also be inserted into the brain through an opening in the roof of the antrum so as to drain the abscess from below. This, however, I do not think necessary.

In addition to the rubber tube, many varieties of drainage tubes

have been suggested, such as decalcified chicken bone, as originally used by Macewen, and glass or silver tubes ; the object of the latter being to resist the pressure of the brain, which may compress a rubber tube. The rubber tube is the simplest form of drainage, and if sufficiently thick it should be employed. To make more certain of free drainage, some surgeons use two tubes placed side by side. I think, however, one large tube (half an inch in diameter) is better than two small ones.

Irrigation of the abscess cavity is still a matter of opinion. If the abscess be small and circumscribed, the best method is to open it with as little disturbance as possible to the surrounding parts, insert a large drainage tube, and to do nothing further.

If, however, the abscess be large and irregular in shape, so that the drainage is not free, and especially if it be very septic and contains necrosed brain tissue, irrigation is justifiable if gently carried out. The best method is to insert a fine tube along the lumen of the large one and allow some warm saline solution to flow slowly along it into the abscess cavity, the fluid returning along the larger tube. If two tubes have already been inserted into the abscess cavity, the fluid injected through one will escape by the other. Whatever method is employed, care must be taken that there is free exit for the fluid, as otherwise the abscess cavity may become over-distended, and in consequence rupture of a portion of its wall may take place, especially the inner, which perhaps only consists of a thin layer of brain tissue separating the abscess from the lateral ventricle. During the act of irrigation there is a risk of some of the fluid, now loaded with septic particles, escaping between the surface of the brain and the dura mater and thus setting up a secondary meningitis.

Opening of a cerebellar abscess. The cerebellum may be explored from two different points, either in front or behind the transverse sinus. The posterior route is adopted if the abscess is superficial in the outer portion of the lateral lobe, usually the result of transverse sinus thrombosis or disease of the posterior mastoid cells. The anterior route is indicated if it is thought that the abscess is deeply placed in the anterior inferior portion of the cerebellum, that is, in those cases in which it is apparently a complication of labyrinthine suppuration, or the result of disease of the inner wall of the antrum and mastoid cavities (Fig. 188).

(a) *Behind the transverse sinus.* After exposure of the transverse sinus the bone is removed either by means of the gouge and mallet or by bone-forceps, until a considerable area of the dura mater is exposed behind and below the curve of the sinus (Fig. 188). The dura mater is then incised as already described.

The cerebellum is explored by thrusting the instrument inwards for about an inch. As a rule the abscess is found at once. If it be not

discovered at the first attempt, the instrument should be directed forwards, upwards, and inwards towards the posterior surface of the petrous bone. Care, however, must be taken that it is not pushed in too far, otherwise it may pierce the anterior upper margin of the cerebellum, and if an abscess be present, the meninges may thus become infected. If the surgeon has exposed the dura mater by trephining, it is necessary to push the exploratory instrument at least two inches inwards and forwards in order to reach an abscess situated in the anterior inferior portion of the cerebellum. In such cases it is by no means difficult to miss a small abscess, and further, drainage is frequently

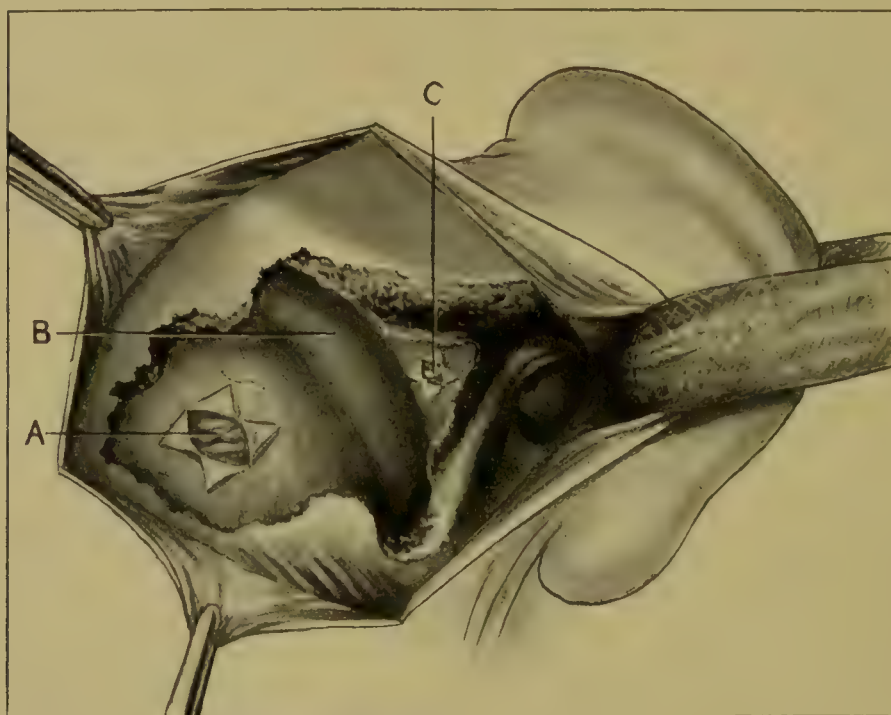

FIG. 188. EXPLORATION FOR A CEREBELLAR ABSCESS. A behind, and C in front of the transverse sinus; B, transverse sinus.

incomplete when an abscess is discovered. For this reason, if the cerebellum be first explored behind the transverse sinus and no abscess is discovered, it should further be explored by the anterior route in front of the transverse sinus. If the cerebellar abscess is secondary to transverse sinus thrombosis, and if there is no doubt as to the diagnosis, the inner wall of the sinus should be made as aseptic as possible, and the dura mater forming it incised freely; the cerebellum being thus explored through the site of infection.

(b) *In front of the transverse sinus.* The transverse sinus is first exposed (Fig. 188). The triangular area of bone situated in front of it, between it

and the semicircular ducts and forming the inner boundary of the antrum and mastoid cells, is now removed with the gouge and mallet or with a suitable pair of forceps. If it be certain that internal-ear suppuration exists, or if the operation be secondary to opening of the labyrinth, the posterior wall of the petrous bone may be removed until the internal acoustic meatus is almost reached. If, however, the labyrinth be intact, care must be taken not to chisel away too much bone for fear of encroaching on the posterior semicircular duct. On exposure of the dura mater an extradural abscess may be met with, usually the result of internal-ear suppuration. Even if no pus be seen, it is always a wise precaution, if internal-ear suppuration co-exists, to separate the dura mater from the posterior wall of the petrous bone by means of an elevator in order to prevent any deeply situated extradural abscess being missed. After the dura mater has been exposed sufficiently it is opened by a crucial incision. In this region absence of increased tension within the brain and lack of bulging outwards of the cerebellar tissue do not necessarily imply the absence of an abscess; the cerebellum to all appearances may appear normal and flaccid, although a small abscess may be present.

The cerebellum is explored in various directions to a distance of not more than one inch. After the pus has been evacuated a tube is inserted as described above. In the majority of cases this method is far superior to opening the cerebellum behind the transverse sinus, especially as it is now recognized that the chief cause of cerebellar abscess is internal-ear suppuration.

After-treatment. This is similar to that of any ordinary abscess, but care must be taken that free drainage is maintained. The main part of the mastoid wound is lightly plugged with gauze, the tube inserted into the brain abscess being brought flush with the surface of the skin. The gauze filling the wound cavity should be arranged around the tube so that it rests comfortably within the wound and is not kinked. If the drainage tube be in its proper position, pus should be seen to ooze out of it.

Although the mastoid cavity itself need not be dressed daily, if necessary the outer dressings may be removed twice a day, in order to see that drainage of the abscess is continuous. After the first two or three days, the tube is gradually shortened. If the abscess be a recent one and not encapsuled, it becomes rapidly obliterated by pressure of the surrounding brain tissue, so that the tube may be forcibly ejected within a few days. On the other hand, if the abscess has existed for a considerable period and is bounded by a thick wall, which may be extremely resistant, the purulent discharge may continue for many days and necessitate the continuance of drainage. Generally speaking, the

tube may be shortened every second or third day, and can usually be dispensed with by the end of the second week, if not before. It is, however, very necessary that the tube should not be withdrawn until it is certain that the abscess cavity has been obliterated completely.

The general treatment of the case in no way differs from that already described for the mastoid operation in which the wound has been left open posteriorly.

Complications. (i) On turning back the flaps of the dura mater, a hernia, consisting of friable congested brain tissue, may occur at once. This is extremely rare as a result of a simple abscess of the brain, but is significant of encephalitis frequently associated with meningitis (see p. 276). If an abscess be suspected, the brain should be explored as already described. If, however, no abscess be discovered, the treatment consists in removal of more bone and further incision of the dura mater, in order to permit of free drainage and to relieve tension.

(ii) Opening into the lateral ventricle. This may be due to rupture of its wall owing to the sudden diminution of pressure from too rapid drainage of the abscess cavity, or it may occur accidentally from thrusting in the exploratory instrument or drainage tube too deeply. Its occurrence is evidenced by the sudden gush of cerebro-spinal fluid. The ultimate danger is subsequent infection of the cavity, which, unfortunately, frequently occurs.

(iii) Cessation of breathing. This is more likely to occur in a cerebellar abscess in consequence of direct pressure on the medullary respiratory centres. The immediate treatment is to do artificial respiration and to open the cerebellar abscess by the quickest method possible. If this be successful, respiration probably will be restored.

Prognosis and subsequent progress. In an uncomplicated case a favourable prognosis may be expected, provided the abscess is successfully opened and drained without much disturbance of the surrounding parts. Many factors, however, may lead to a fatal result. With regard to recovery: in 100 cases taken from the records of the London Hospital during a period of ten years, recovery took place in 20% operated on for cerebral and 10% for cerebellar abscess. Other statistics give a much higher percentage of recovery, but it must be remembered that in hospital patients a large number of the cases are only seen by the surgeon at a very late stage, when the brain abscess is complicated by other intracranial or suppurative lesions, and the patient is in an almost moribund condition; so that the operation may only have been undertaken as a forlorn hope.

If the operation is going to be successful, the head symptoms quickly disappear. Even if the patient was comatose before operation, the

recovery may be so rapid that his mental condition may be almost normal within twenty-four hours. In many cases, if the abscess be a large one, convalescence will be tedious or prolonged; sometimes, indeed, complete restoration of the mental faculties, in spite of a most successful operation, will not be obtained. The chief relief to the patient is the cessation of the terrible headaches from which he has been suffering.

Unfavourable symptoms are the sudden onset of pyrexia accompanied by delirium usually the result of diffuse meningitis, or of infection of the lateral ventricles. In the latter case there is a rapid termination in drowsiness, coma, and death.

Although the brain abscess may be draining freely, the patient for some days may lie in a semi-comatose condition as a result of œdema or inflammation of the surrounding brain tissue; in such cases prognosis is difficult, but hope of recovery may be entertained if the pulse and temperature keep practically normal.

Recurrence of symptoms. This may take place within the first few days after the operation as a result of infective cerebritis, the presence of another abscess, or faulty drainage; or at a much later period, owing to the formation of another abscess or to a cyst within the brain at the site of the former abscess.

1. If the recurrence of the symptoms appears immediately after the operation, the wound should be inspected carefully, if necessary under an anæsthetic. If drainage be not free, the tube should be removed and a pair of forceps inserted along the track leading into the abscess, their blades being then slightly opened and withdrawn. On doing this an accumulation of pus may escape. The cavity may then be irrigated gently with saline solution and a larger tube inserted.

If, however, this procedure does not give a satisfactory result, the finger may be inserted into the brain to feel if the abscess is loculated. By this means any existing septa may be broken through; or if a feeling of resistance suggests the presence of another abscess, this part of the brain can also be explored. It must also be remembered that although a temporo-sphenoidal abscess has been opened successfully and is draining well, the continuance of the symptoms may be due to a co-existing abscess of the cerebellum, or *vice versa*; in other cases, in spite of all care, the patient gradually sinks, partly from exhaustion and partly from general toxæmia, the result of infective cerebritis.

2. Recurrence of symptoms at a later period. The occurrence of a fresh abscess is usually owing to the fact that the primary focus of the disease has not been completely removed at the first operation; for instance, if the surgeon only trephined and drained the abscess without performing the mastoid operation.

A cyst is usually the result of the abscess having been encapsulated and its wall not having been removed at the first operation. If a cyst be discovered on exploring the brain in consequence of these symptoms, its wall should be removed if possible.

Apart from symptoms of intracranial pressure, the patient may suffer from attacks of Jacksonian epilepsy from time to time, presumably due to the post-operative adhesions. If they continue in spite of conservative treatment, it may become necessary to operate in order to remove this source of irritation (see Vol. III).

SECTION III

OPERATIONS UPON THE LARYNX AND
TRACHEA

BY

W. DOUGLAS HARMER, M.C. (Cantab.), F.R.C.S. (Eng.)

Surgeon to the Throat and Nose Department, St. Bartholomew's Hospital

CHAPTER I

ENDOLARYNGEAL OPERATIONS

Indications. (i) *Tumours.* Tumours of the larynx are more often innocent than malignant. Sir F. Semon¹ collected 12,297 cases seen between 1862 and 1888 by 107 laryngologists, and of these 10,747 (or 88%) were benign and 1,550 (or 12%) were malignant. Of the innocent forms, papilloma, either simple or multiple, occurred in 39% ; fibroma, sessile or pedunculated, was next in frequency ; cystic tumours were not nearly so common ; and other forms, including myxoma, angioma, adenoma, lipoma, and enchondroma, were rare. The period during which these tumours are most common is between the ages of 20 and 40 years, but they are also frequent during childhood.

Malignant growths occur at a later age, mostly between the ages of 40 and 60, and attack males more than females. Carcinoma is far more common than sarcoma, and is generally of the squamous-celled variety. Endothelioma has not often been discovered.

The importance of distinguishing innocent from malignant tumours is greater now than in former years, since it is agreed that endolaryngeal operations are preferable for the eradication of the former, while the latter are better treated by extra-laryngeal methods. Moreover, the differential diagnosis has steadily improved, owing to the more general use of the laryngoscope and the introduction of recent methods of examination. Thus, by direct laryngoscopy it is possible to investigate children as easily as adults. Microscopical examination of fragments removed with laryngeal forceps is of great value in confirming the clinical diagnosis ; the sections can be made by freezing, or in paraffin, the latter method requiring, with recent improvements, not more than twenty-four hours. Semon, who has done more than any other man to improve the early diagnosis of malignant disease of the larynx, is strongly in favour of such examinations. It must be remembered, however, that the result is sometimes inconclusive, for it is difficult to be certain that the actual growth has been removed. In cases that are thought to be malignant, it is better to open the thyroid cartilage than to rely upon endolaryngeal operation, as there is a danger of stimulating the growth to greater

¹ *Internat. Centralblatt für Laryngol.*, Jahrgang v u. vi, 1888-9, 'Die Frage des Ueberganges gutartiger Kehlkopfgeschwülste in bösartige, speciell nach intra-laryngealen Operationen.'

activity, especially by repeated interference. When the thyreoid cartilage has been opened, the whole disease can be explored thoroughly and a fragment selected from which to make a frozen section. In the majority of cases a definite diagnosis can thus be arrived at, and even when it is necessary to examine several fragments the amount of time lost is small.

As regards the value of skiagraphy, Walsham and myself have found that photographs can be made of tumours of the larynx which in some instances determine accurately the position and extent of the disease. Fig. 189 is a photograph showing a cancer of the upper opening of the

FIG. 189. SKIAGRAM SHOWING A TUMOUR OF THE LARYNX. A, Tumour; B, Body of hyoid; C, Greater cornu of hyoid; D, Epiglottis; E, Posterior plate of cricoid; F, Vocal fold; G, Trachea; H, Œsophagus.

larynx, lying above the vocal folds, the position of which was proved to be accurate by later operation upon the patient. It is, however, doubtful whether the method will eventually assist in the differential diagnosis between innocent and malignant growths.

(ii) *Tuberculosis*. Endolaryngeal operations are successfully performed for chronic conditions such as ulceration or tumour, and, rarely, in acute forms such as abscess, necrosis, and the like. Removal of a portion of the epiglottis occasionally gives great relief to a patient who is suffering from dysphagia.

(iii) *Strictures* resulting from trauma, from the ulcerations of syphilis, diphtheria, and other inflammatory diseases, or caused by congenital webs.

(iv) *Foreign bodies* impacted in the larynx.

(v) *Œdema* of the mucous membrane due to trauma or inflammation, local abscess, necrosis, and other allied conditions, in which obstruction is likely to supervene.

The operation may be performed either by indirect or by direct laryngoscopy.

OPERATION BY INDIRECT LARYNGOSCOPY

It being essential that the patient should be tolerant, this method is chiefly applicable in the case of adults. The operation may require a course of instruction, but this presents no difficulty if given with discretion. The employment of cocaine, novocaine, and adrenalin is of the greatest importance to both surgeon and patient. Cocaine, which is generally to be preferred, may be used in strong solutions—10 or even 20 %—if applied to the mucosa by a small swab of wool; but, if used as a spray, weaker solutions are employed (4 %). With neurotic patients cocaine must be applied cautiously, as a sense of suffocation is sometimes produced. It is necessary first to treat the soft palate, the uvula, base of the tongue, pharynx, and epiglottis; secondly, with the help of a laryngeal mirror, the interior of the larynx must be cocainized; this can be accomplished by expelling a few drops of the solution from a laryngeal syringe or by means of a swab attached to a suitable wool-carrier. Fifteen to twenty minutes must be allowed to gain the full effect of anæsthesia. The patient must be instructed on no account to swallow the saliva. The secret of successful intralaryngeal operations lies in the thorough application of these principles, and in not attempting the operation until the patient is able to tolerate the presence of an instrument within the larynx. The surgeon must be experienced in the use of laryngeal instruments, and must be provided with a complete equipment, including forceps (Mackenzie's, Whistler's, Grant's, &c.), which must be of different lengths to suit the patient, snares, galvano-cautery, curettes, probes, and other instruments for the application of drugs. Proper illumination is also very important.

When removing an intralaryngeal growth, the surgeon sits facing the patient. The mouth is opened to the fullest extent, and the tongue drawn well forward and held by the patient's right hand. The mirror is introduced in such a way that the tumour is distinctly seen. If the epiglottis overhangs, it can be drawn forward with the forceps; or, in rare instances, a special instrument (Fig. 190) can be used for transfixing

its upper margin with a thread, the latter being grasped by a pair of pressure forceps, which, being allowed to hang, will automatically raise the obstruction.

The forceps, having been warmed, are taken in the right hand when the tumour is on the right side of the larynx and in the left hand when the tumour is on the left, thus allowing a clearer view than when the same hand is employed irrespective of the position of the disease. It is introduced as follows: firstly, the handle is directed towards the patient's left ear until the point of the forceps has passed beyond the back of the tongue and lies behind the epiglottis; secondly, the instrument is quickly rotated so that the handle lies below the chin; thirdly, the hand is raised so that the point is directed forwards; fourthly, the whole instrument is quietly lowered and the beak of the forceps directed towards the

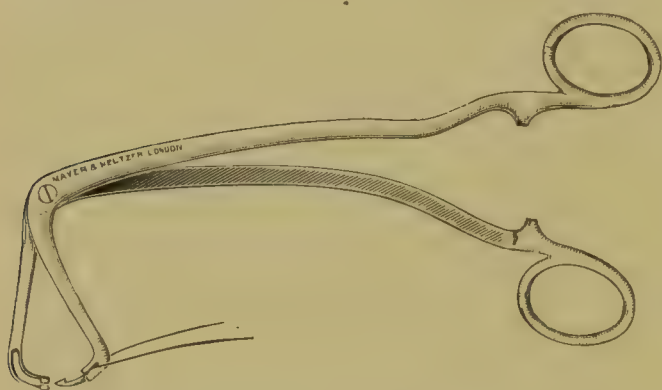

FIG. 190. HORSFORD'S INSTRUMENT FOR TRANSFIXING THE EPIGLOTTIS.

growth. This manipulation is made more difficult by the laryngeal image being reversed in an antero-posterior direction.

When the point is seen to rest upon the growth, the instrument is opened, and the tumour grasped and avulsed: with careful manipulation there is little danger of wounding the normal mucosa, and

hæmorrhage is insignificant. When dealing with multiple growths the patient must understand that it may be necessary to repeat the operation, either immediately or after an interval. Given suitable instruments, sufficient experience, and a tolerant patient, it is possible to remove, with the help of cocaine, the majority of simple tumours. Operations upon cysts, the scarification of mucous membrane with a guarded knife, the curettage of tuberculous ulcers, and cauterization of the larynx, are all conducted upon similar lines. Foreign bodies can sometimes be removed with forceps; thus, F. A. Rose¹ reported a case in which part of the breast-bone of a chicken, measuring 1 inch in length and over $\frac{3}{4}$ of an inch in width, was removed after having been impacted in the larynx for nearly forty-eight hours. In most instances such an operation is not advised; e.g. with a foreign body firmly impacted, multiple papillomata, or an intolerant patient, general anæsthesia is preferred, so that removal may be effected through a tube-spatula or by external incision.

¹ *Proc. Roy. Soc. Med.*, London, vol. i, No. 2, Laryn. Sect., p. 5.

After-treatment. Intralaryngeal wounds generally heal well, but every effort should be made to prevent infection of the parts, to allay any inflammation that may arise, and to avoid catarrh and swelling of the mucosa. It is advisable to order complete vocal rest until the redness has subsided, and the patient should refrain from coughing; the sucking of ice, or the inhalation of benzoin or other medicated steam, has a sedative action upon the parts. If the larynx becomes septic or filled with irritating discharge, the use of sprays or powders is indicated; in such a case the patient may be given a parolein spray, with menthol, eucalyptus, or other antiseptic, for constant use; or a powder such as orthoform, the latter being sucked into the larynx through a warmed glass tube (Leduc's insufflator), or applied by the surgeon. In the later stages the patient may be treated by the local application of caustic fluids, or by galvanocautery, as occasion requires. The success of such operations depends largely upon the skill of the surgeon; if attention be given to the after-treatment the results are very good, and the voice is generally recovered. As Semon has shown conclusively, there is no practical danger of the occurrence of malignant degeneration through the influence of instrumentation.

OPERATION BY DIRECT LARYNGOSCOPY¹

Indications. (i) *Multiple papillomata.* These tumours occur most commonly during the early years of life, and operations for their removal present great difficulties, first, in their removal, and, secondly, owing to their inveterate tendency to recurrence whatever operation is performed; moreover, in some instances operation seems to stimulate the growths to greater activity. The case reported by Stoker is a well-known instance. He was consulted by a man thirty years of age who had suffered from papilloma for twenty-three years, during which period one surgeon had performed 100, and a second 120 operations.

(ii) *Benign tumours* other than papillomata, which are not amenable to operation by indirect laryngoscopy.

(iii) *Foreign bodies.* Direct laryngoscopy is advised for patients who are intolerant (e.g. young children), or when the object is firmly impacted, or when other methods of treatment have failed. Thus in one of my cases a man presented himself with a long pin impacted transversely above the vocal folds; it was found impossible to remove it by indirect laryngoscopy without serious injury to the parts. An anæsthetic was therefore given and a large tube-spatula passed into the larynx: with strong forceps the pin was bent upwards and removed with ease.

¹ Bruenings, W., *Direct Laryngoscopy, Bronchoscopy, and Œsophagoscopy*, English edition, translated by W. G. Howarth, 1912.

(iv) *Granulations, ulcers, necrosis, and other inflammatory conditions* such as are caused by diphtheria, tubercle, syphilis, and many other diseases.

(v) *For diagnostic purposes.* Direct laryngoscopy is of the greatest value in determining the nature of doubtful laryngeal conditions. If the upper parts of the larynx be swollen, if there be any stenosis such as follows ulceration, or if the patient be intolerant, the air-passages cannot

be thoroughly examined with the laryngoscope alone. With the newer method many of these difficulties have disappeared, and it is now possible for the surgeon to diagnose with certainty many conditions which would otherwise have remained doubtful.

The apparatus required consists of:

(a) *The tube-spatulæ.* The tube originally suggested by Killian was made of straight metal and circular in section, the distal end being cut obliquely with the projecting portion fashioned like a spatula. A strong handle, at right angles to the tube, was used for manipulation. Different sizes were required for children and adults. Various modifications of these tubes are now in use, notably those of Bruenings, Jackson, Mosher, and Hill: the instrument recommended by the former is easier to manipulate and gives a better view than the earlier forms described.

(b) *The lamp* for illumination. Different forms of head-lamp (Killian's, Kirstein's) and hand-lamp

(Caspar's) have been devised for illumination from the outside, and Chevalier Jackson has invented a lamp which is sufficiently small to pass to the distal end of the tube, where it lies in a compartment of its own lest it should be broken and fall into the trachea. Recently these electroscopes have been improved upon by Bruenings and Kahler. In these instruments the lamps are more powerful and are attached to the handles in such a manner that they can be easily swung into position when



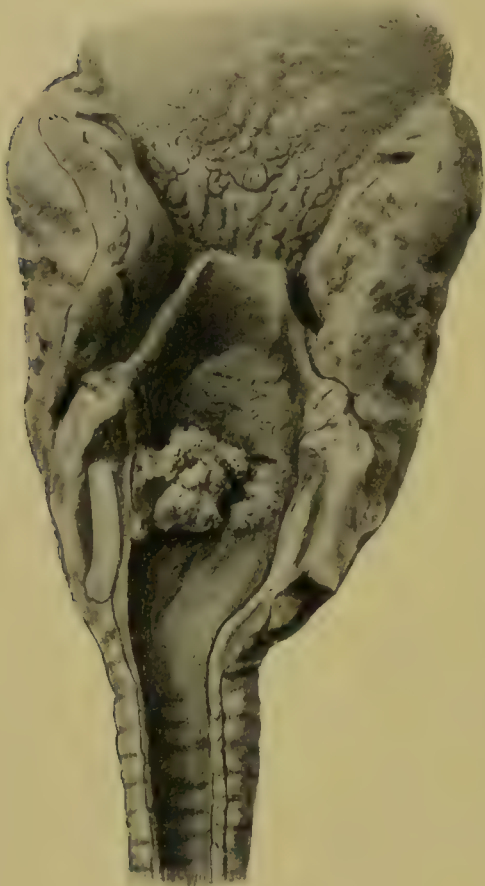

FIG. 191. MULTIPLE PAPILOMATA OF THE LARYNX. (*From Specimen No. 1647 in the Museum of St. Bartholomew's Hospital.*)

required. A condensing lens has also been added and the light can be focused to any desired distance. If preferred, an ordinary forehead-

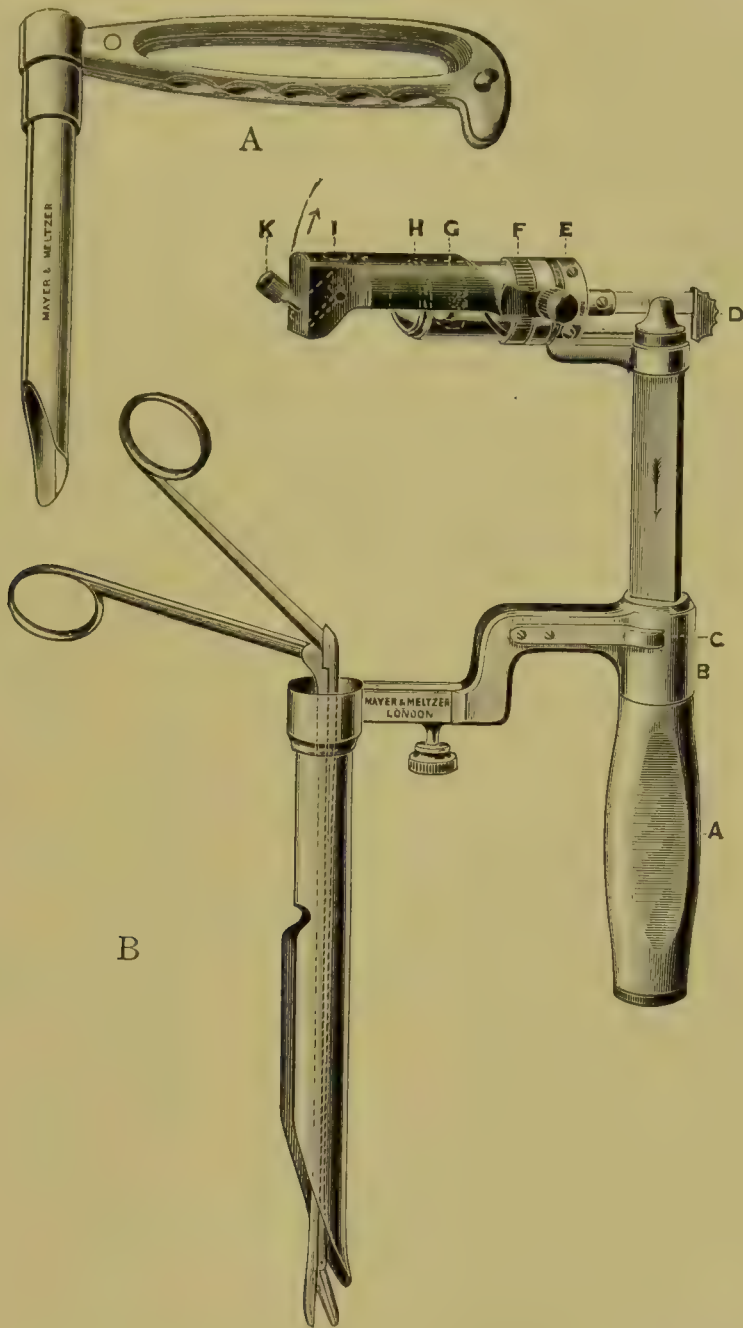

FIG. 192. TUBE-SPATULÆ USED FOR LARYNGOSCOPY. A, Killian's. B, Bruenings'. A, Handle; B, Collar to allow rotation; C, Fixation spring; D, Switch; E, Socket for lamp; F, Focus; G, Lamp; H, Lens; I, Aperture for eye; K, Reflector.

mirror reflecting the light from a powerful Nernst lamp (100 c.p.) can be employed.

(c) The *instruments* for operation. Various forms of forceps for removal of tumours have been devised by Killian, von Eicken, Bruenings, Patterson, and many others. In any form that is employed it is necessary, in order to allow of clear vision, that the handle should be set at an angle with the shaft. For foreign bodies, hooks of different shapes are also useful. Other requirements include a gag for opening the mouth, a tongue depressor, tongue forceps, suitable cotton-wool carriers, the requisites for tracheotomy, and a darkened room.

Operation. The operation can be performed with local or general anæsthesia. With patients who are intolerant chloroform is more reliable, and is preferable to other drugs, which tend to excite secretion. Chloroform should always be employed for children. It should be given slowly and in the smallest possible quantity, the head of the patient being kept lower than the body to allow blood and mucus to drain away from the trachea. To make the parts more tolerant, cocaine can also be applied to the vocal folds, or a dose of morphine and atropine (codeine is advised in children) can be given half an hour before the operation. The importance of a skilled anæsthetist cannot be too strongly emphasized (see p. 410). With chloroform, the patient should lie upon the back or right side, with the head projecting beyond the end of the table, so that the neck can be extended as required. With cocaine the upright position is often preferred, and the patient should sit on a low stool facing the surgeon. When the patient is recumbent, the surgeon should sit or kneel behind the head. He should observe the strictest aseptic precautions, and should introduce no instrument which has not been properly sterilized; further, the tubes should be previously warmed to prevent 'fogging', and oiled with sterilized liquid paraffin before introduction. There should be two assistants, one (the chloroformist) to support the head and watch the respiration and pulse, the other to help with instruments.

In order to examine the larynx, the mouth is opened by a gag, and the tube-spatula is passed to the upper border of the epiglottis; when this has been inspected the spatula is pushed behind it, and the upper portion of the cricoid plate is examined; the tongue is then pressed forward by the tube so that the larynx can be seen. The examination should be methodical, and should include the vocal folds, ventricular folds, and openings of the ventricles. The whole manipulation can be performed with great delicacy, and is entirely guided by the eye, so that there is little fear of injury even in young children.

In this and the further technique the chief difficulties are caused by: (a) *The prominence of the upper teeth.* This may seriously interfere with the easy passage of a straight tube, even when the neck is fully

extended. The difficulty can be overcome by turning the head laterally, so that the tube passes through the opposite angle of the mouth, or by use of counter-pressure on the front of the larynx which renders autoscopy easier for the operator and patient (Fig. 193).

(b) *The mucus*, which collects in the tube and obstructs the vision.

This must be overcome by using a secretion aspirator, by frequent sponging, or, as suggested by Ingals, by giving a previous dose of atropin.

(c) *Intolerance of the parts*, which can be counteracted by the judicious use of cocaine (10 %).

It may be noted that this combination of chloroform and cocaine is not dangerous, even in young children, so long as the cocaine is prevented from running into the pharynx.

The condition of the larynx having been thoroughly examined, the operation can proceed. The method of removing multiple papillomata will first be described. In some cases it will be found that better exposure of the tumours is obtained if the end of the tube is placed above the epiglottis rather than in the larynx

itself. The position of the growths having been determined, a suitable forceps is selected and introduced through the tube. The papillomata are seized and avulsed separately, without injury to the normal tissues. To arrest the bleeding it may be necessary to apply cocaine and adrenalin

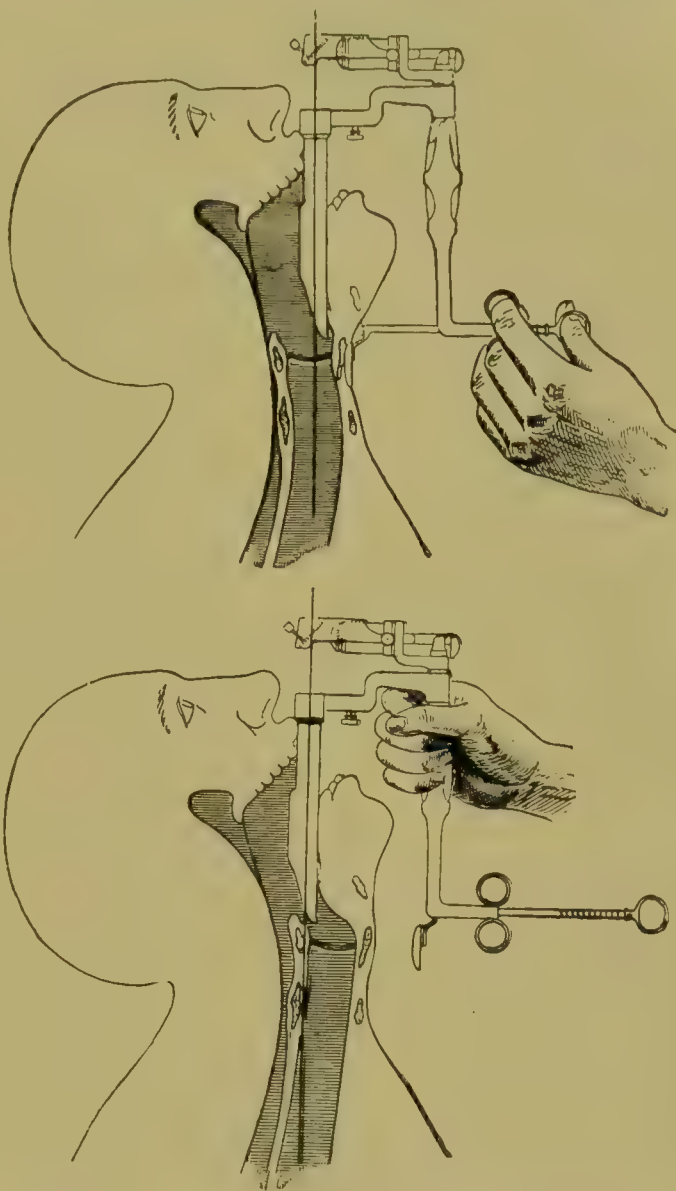

FIG. 193. DIRECT EXAMINATION OF THE LARYNX BY BRUENINGS' COUNTER-PRESSURE METHOD (from *Direct Laryngoscopy, Bronchoscopy and Œsophagoscopy* by Bruenings, translated by W. G. Howarth, 1912).

mixture, and to raise the foot of the table so that the blood drains away from the field of operation. As far as possible, all the growths should be removed; it may be difficult to attack those which are situated in the anterior commissure or subglottic region, but this difficulty may be overcome by the use of specially devised instruments; thus, von Eicken has invented a tube which is long enough to pass through the larynx and into the trachea, the portion lying in the larynx being provided with a lateral window which can be turned in any direction, so that a growth can be made to project into the tube, where it can be easily removed.

At any moment during this operation the surgeon may be called upon to push the endoscope between the vocal folds into the trachea or to perform tracheotomy.

After-treatment. This must be carried out upon the same lines as those already suggested; everything must be done to relieve congestion and irritation. Killian advises internal administration of arsenic for a period of several months, and, if this fails, potassium iodide in large doses. It should be remembered that in some instances syphilis seems to play an important part in the causation of these conditions. Ingersole suggests that X-rays prevent recurrence, and may even cause shrinkage of existing growths.

Recurrence occurs in most cases in some degree, and requires further operation; this may be carried out after an interval of a week or longer, according to the case. At these secondary operations it may not be necessary to use the forceps; local applications such as absolute alcohol, salicylic acid in absolute alcohol (2-10 %), solutions of silver nitrate or chromic acid, and many other drugs, have been advised by different surgeons. Wylie is strongly in favour of the galvano-cautery, and is of opinion that the technique is more reliable and the liability to local infectivity diminished. If the latter method be employed, very little should be done at one sitting, otherwise great inflammatory reaction may be set up, entailing tracheotomy. A tracheotomy tube may be required for a short time while such treatment is being carried out; some surgeons, with whom the author does not agree, always perform preliminary tracheotomy, and claim that the papillomata are less likely to recur if complete rest is thus given to the larynx.

Results. In discussing the value of the above method it is necessary to refer to the results obtained by other operations, such as—

(i) *Tracheotomy* (see p. 369). This operation has been advocated as a method of curing papillomata. It has been noted that by giving rest to the larynx the congestion is relieved, the papillomata decrease in size, and in some cases completely disappear. Mackenzie¹ published

Brit. Med. Journ., 1901, vol. ii, p. 883.

seven cases which he had had under observation for a minimum of two years, with four recoveries, the canula having been worn for periods varying from six to fifteen months. He also mentioned thirteen other cases in which good results had been obtained by other surgeons, and was of opinion that the method was most successful with 'virgin' cases. There are, however, many objections to this form of treatment. For instance, it is often necessary to retain the tube for a prolonged period, two years or longer, and even then the result is doubtful; moreover, the prolonged use of a canula is disastrous to the larynx, not only in retarding development, but also in the production of stenosis; there is also a danger of bronchitis, of broncho-pneumonia, and possibly of tuberculosis. In regard to the last, G. A. Wright,¹ in reporting a case in which tubercle supervened, argues that 'presumably there is more risk of this happening to the wearer of a tracheotomy tube than when breathing in a normal way through the mouth or nose'. Further, the line of treatment is difficult to enforce on account of the aversion shared by most parents to the performance of tracheotomy.

(ii) *Laryngo-fissure* (see p. 333). Under this head are included thyrotomy, or complete division of the thyroid cartilage; partial thyrotomy, where a small portion of the upper or lower part of the thyroid cartilage is left intact (an operation which does not give a good exposure of the larynx); infra-thyroid laryngotomy, which is only applicable to adults; cricotomy, with division of the cricoid cartilage and crico-thyroid membrane; and sub-hyoid pharyngotomy. Of the above, thyrotomy is the most satisfactory operation, because it gives the best exposure of the parts and facilitates removal of the growths; recurrence, however, is frequent, permanent injury to the voice is common, and stenosis may result.

The results of these operations, especially during childhood, are by no means satisfactory. In the statistics carried up to 1896, collected by Rosenberg and von Bruns,² laryngotomy was performed 143 times on 109 children; 11 were operated upon twice, 3 children three times, and 1 child seventeen times. 52 of the children were under 4 years of age; 20 died, principally from suffocation with recurrent papillomata; 43 showed recurrences after repeated operation; 40 were cured (i. e. 6 %), and of these 10 showed disturbance of voice.

It must be admitted that operations for the treatment of papillomata do not meet with any great measure of success. It seems probable, however, that the results obtained by endolaryngeal removal are better than those obtained by either tracheotomy or laryngo-fissure. To quote

¹ Ashby and Wright, *Dis. of Child.*, 4th ed., p. 350.

² Bergmann, E. von, *Sys. Pract. Surg.*, vol. ii, p. 231.

Killian¹: 'Formerly, and especially from the standpoint of the surgeon, laryngotomy for laryngeal papillomata was very frequently done in little children in whom removal was impossible by endolaryngeal methods. In my judgement, direct laryngoscopy renders such a surgical procedure unnecessary. We can in all cases, with the aid of a tube-spatula under narcosis, remove papillomata, and the operation can be repeated as often as seems necessary.' These remarks express the general feeling of the present day, and the most important factor in determining the success of operative treatment is early diagnosis. Such diagnosis divides the cases into two classes: those in which the growths are localised, and those in which they are diffuse. The first class is easy to treat by endolaryngeal methods, and, given careful after-treatment, the prognosis is satisfactory. The second class is serious, and far more difficult to treat; when Killian's method fails the prognosis is very bad. Finally, it must be borne in mind that, as recurrence may not occur for several months, a guarded prognosis must be given in every case.

(iii) *Radium*. The treatment of papillomata by radium is of more recent origin, but the first results seem promising, and it is possible that the method will supersede all others and that operations will be unnecessary in the majority of cases. T. J. Harris, of New York, has collected thirteen cases treated by laryngologists in different countries. In the earlier cases 15 to 20 mg. of radium was used and recurrences were common. Six cases treated more recently in New York with 100 mg. of the salt with stronger radio-activity appear to have been cured. It was noted that there was no immediate change in the size of the tumours and some patients required many applications, one case having fifteen sittings of nine hours. Even after prolonged treatment there was no reaction or sloughing of the parts.

The removal of other benign tumours and of foreign bodies, and the treatment of granulations, are conducted upon similar lines, and are attended with excellent results.

¹ *Trans. Amer. Laryng. Assoc.*, 1907, p. 127. Discussion of paper by C. G. Coakley on 'Removal of papillomata of the larynx by direct instrumentation with the aid of Killian's tubes.'

CHAPTER II

EXTRA-LARYNGEAL OPERATIONS

THYROTOMY

Indications. This operation is performed for two purposes :

(i) To obtain access to the cavity of the larynx when the diagnosis is uncertain, or as a preliminary to other operations.

(ii) As a method of eradicating certain diseases, of which the following are important :—

1. *Malignant tumours*, both carcinoma and sarcoma, in which an early diagnosis has been made, and so long as they remain intrinsic.

It is advisable to follow Krishaber in the separation of all forms of laryngeal cancer into two classes, the *Intrinsic* and the *Extrinsic*. The term 'intrinsic' implies a growth springing from the vocal folds, the ventricular folds, the sinuses of the larynx, or the subglottic space, and the growth must lie entirely within the laryngeal cavity. 'Extrinsic' is the term used for a growth affecting the arytaenoids, the posterior part of the cricoid cartilage, the arytaeno-epiglottic fold, or the epiglottis. Such a growth is not entirely limited to the larynx, but also involves some part of the pharynx.

2. *Extrinsic localised malignant tumours* which are attached to the epiglottis, or to the arytaeno-epiglottic fold.

3. *Innocent tumours* which are too extensive for endolaryngeal operation or are of a doubtful character. In either of these cases it is justifiable to perform an external operation, which may be thyrotomy, or occasionally, an atypical operation: thus Semon¹ removed a large fibromatous tumour of the larynx by submucous resection, without opening the cavity of the larynx.

4. *Stenosis* following syphilis, trauma, acute exanthemata, scleroma, and other rare diseases. C. Jackson has reported twenty-four cases falling under this head, nineteen of which lived for more than a year after the operation with useful voices. If the surgeon is satisfied that the disease is quiescent, he should point out to the patient that it may be possible to cure the obstruction by thyrotomy. It must, however, be remembered that tertiary syphilitic lesions may again become active as

¹ *Brit. Med. Journ.*, 1905, vol. i, p. 6.

the result of operative interference. It is probable that slight cases of stenosis can be treated better by intubation than by thyrotomy. Thyrotomy has also been suggested to relieve stenosis caused by double abductor paralysis of the vocal folds, but such cases are better treated by tracheotomy or intubation.

5. *Foreign bodies.* Thyrotomy is rarely necessary, and should be reserved for irregular or sharp-pointed bodies, such as tooth-plates or



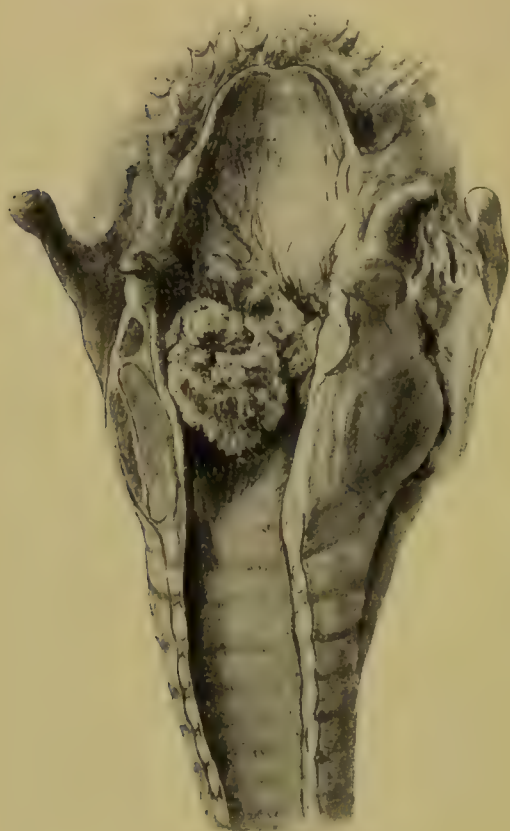

FIG. 194. INTRINSIC TUMOUR OF THE LARYNX. (From Specimen No. 1649 in the Museum of St. Bartholomew's Hospital.)



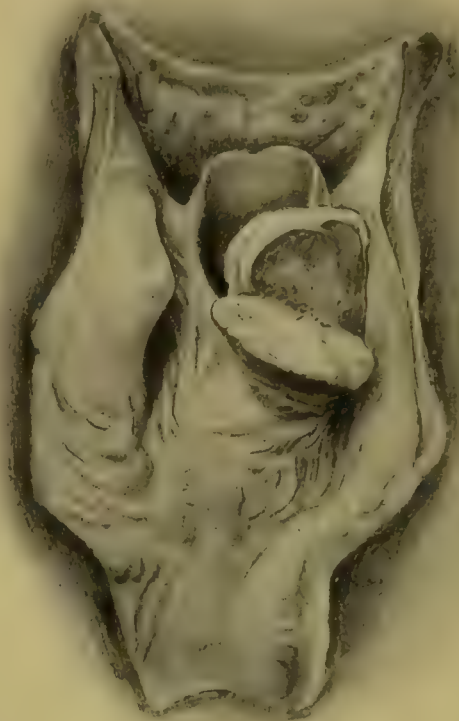

FIG. 195. EXTRINSIC TUMOUR OF THE LARYNX. (From Specimen No. 1653 in the Museum of St. Bartholomew's Hospital.)

bones, which are so firmly jammed that removal by other methods is impracticable. If there has been much laceration of the soft parts, a tracheotomy tube should be retained for a few days until the swelling has subsided.

6. *Tubercle.* Thyrotomy has been successfully performed in such cases, mostly under the impression that the disease was malignant. The differential diagnosis between tuberculous and malignant growths is sometimes very difficult until the tumour has been explored. In cases

that are known to be tuberculous, the feeling prevails that thyrotomy is not to be recommended. It should be remembered that the external wound is liable to become tuberculous.

Instruments. Scalpel, curved scissors, dissecting forceps, pressure forceps, aneurysm needles, double hook retractors, bone shears (Waggett's) or bone scissors, tenaculum forceps, needles on handles, catgut in various sizes, a Hahn's tube, and tracheotomy equipment. A head-light is required for illumination of the deeper parts during removal of tumours.

Operation. In England, owing to the fact that the administration has been in skilled hands, chloroform is not considered dangerous, and the operation is well tolerated even for three or four hours (e. g. in laryngectomy). On the Continent, however, Kocher, von Bruns, and others advocate local anæsthesia with cocaine or novocaine. Jackson suggested rectal etherization as an alternative, but this has many dangers. In my opinion a general anæsthetic should be given, as it enables the operation to be performed more thoroughly and is followed by less shock. It must nevertheless be borne in mind that, if the growth is intrinsic and of large size, it is difficult to administer chloroform, and the patient is liable to suffer from urgent dyspnœa. In such a case it is advisable to perform preliminary tracheotomy with novocaine alone (see p. 392).

As regards the operation, the important question arises whether tracheotomy ought to be performed several days prior to the main operation, in order to accustom the patient to the tube and the new method of breathing. The following reasons are advanced in favour of this: the main operation is shortened, and relief is given to the larynx and lungs, so that congestion subsides and broncho-pneumonia is less likely to supervene. The objections are also important, namely, that there are two operations instead of one, and perhaps two anæsthetics (though this can be avoided if local anæsthesia is used for the tracheotomy); that the tracheotomy wound becomes septic, and infection of the trachea and bronchi is apt to occur, with consequent bronchitis; that the air which passes into the lungs is devoid of moisture and heat; that the trachea becomes surrounded by adhesions; and that it is altogether unnecessary. The objections in my opinion outweigh the advantages claimed; it is better to perform tracheotomy as a first stage in the operation of removal except in cases where there is great laryngeal obstruction, where dyspnœa is present, or where bronchitis fails to yield to other forms of treatment. In such cases tracheotomy should be performed first, and the second operation should be carried out a week or ten days later when all the conditions are favourable.

When operating upon the larynx the surgeon must use every precaution to prevent blood from running into the lower air-passages, and this may

be accomplished by a tampon in the trachea or by keeping the head of the patient lower than the body. Some surgeons prefer to use a Hahn's canula, although the sponge requires from ten to fifteen minutes to swell. This canula is more reliable than Trendelenburg's, whose inflated bag is apt to slip or collapse suddenly. As soon as the thyroid cartilage has been opened, a second sponge should be inserted above the canula, and by this means the air-passages are completely blocked.

If an ordinary tracheotomy tube be used, the operation must be performed either with the head lower than the body (Rose's position), or with the whole body inclined (Trendelenburg's position), or with a combination of the two; and in any case a sponge should be placed in the upper part of the trachea after the thyroid has been opened. Under no conditions must blood be allowed to pass below the tube. Whatever form of canula is used, it should be fitted with a Hahn's tube and funnel (Fig. 202), so that the anæsthetist can give the chloroform without interfering with the surgeon. The patient should lie upon the back on a flat table, the head extended slightly over a small cushion in the position for tracheotomy.

First stage. A vertical incision is made in the middle line from the hyoid almost to the sternum, so as to expose the thyroid cartilage and the pretracheal muscles; these are retracted, so that the anterior aspect of the trachea is exposed; the isthmus of the thyroid gland is completely divided, and search made for bleeding points until the wound is quite dry. A large opening is made accurately in the middle line of the trachea; this will be at least two rings below the cricoid cartilage in order that the tube may be well away from the region of the growth. In adults, if a Hahn's tube be employed, the section should include at least three rings of the trachea.

Second stage. The anterior aspect of the thyroid cartilage, and the crico-thyroid membrane, are freely exposed, the infrahyoid muscles being separated by at least one inch, and, if necessary, retracted. Ten minutes after the tube has been inserted, the crico-thyroid membrane is punctured, exactly in the middle line, in order to admit the inner blade of the bone forceps; the latter is pushed upwards, slowly and without force, between the posterior portions of the vocal folds, until the whole length of the thyroid cartilage is included between the blades; the forceps are then forcibly closed, great care being taken that the outer blade is cutting exactly in the middle line. By quickly opening the cartilage in this manner there is practically no danger of destroying the anterior attachments of the vocal folds or cutting through the substance of one of them. The two halves of the larynx are forcibly separated and retained in this position by hooked retractors, so that the interior of the larynx is exposed. In

order to give a free exposure, it is necessary, as a rule, to divide with a knife the crico-thyreoid membrane; but the thyreo-hyoid membrane should not be touched, nor should the attachments of the epiglottis be disturbed. The separation must be performed carefully in order to avoid a fracture of the cartilages. The pharynx is plugged with gauze, so that no saliva can enter the wound, and after all secretion has been removed from the larynx a small sponge or plug is inserted into the upper end of the trachea. Cocaine, 20 %, is freely applied with a swab of wool to every part of the larynx in order to constrict the vessels; persistent hæmorrhage can be controlled by plugging the cavity with wool soaked in cocaine; 'this fully suffices . . . and the employment of adrenalin, as I have personally experienced in one case, increases the risk of secondary parenchymatous hæmorrhage' (Semon). Further, and this is of importance, by the use of cocaine the irritability of the larynx and the laryngeal reflex are destroyed. The tumour can now be inspected; it must be thoroughly exposed by cutting through the soft or hard structures (cricoid if necessary) so that its limits can be determined, thus enabling the surgeon to decide whether it is possible to obtain a satisfactory result by local removal.

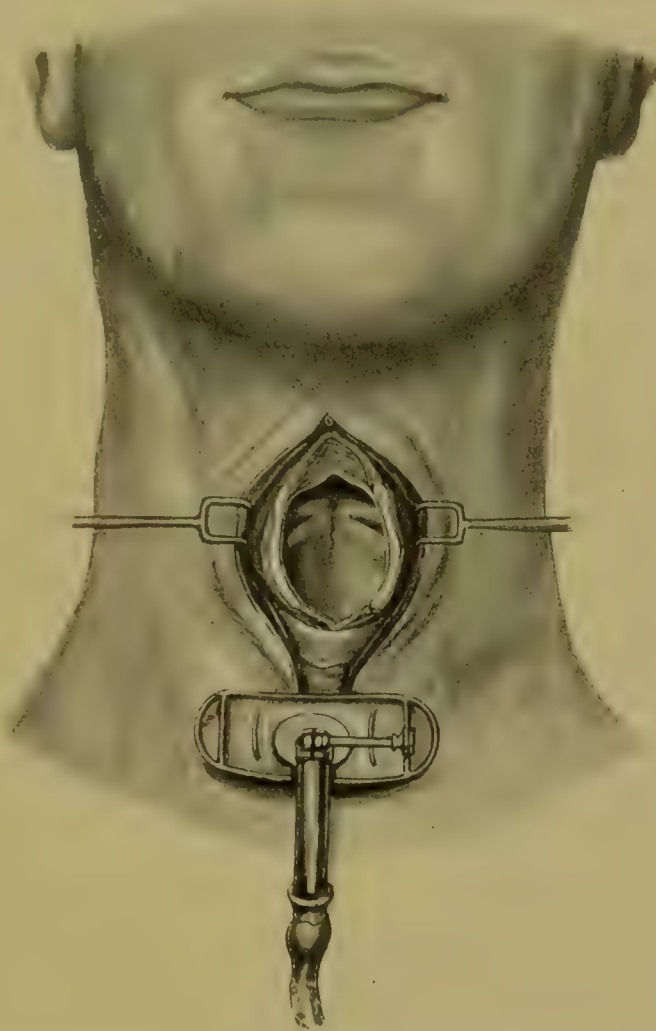

FIG. 196. THYROTOMY. Showing exposure of the larynx, and tube for the anæsthetic.

Third stage. In the words of the late Sir Henry Butlin¹: 'An in-

Op. Surg. Malig. Dis., 2nd ed., p. 191.

cision is carried around it (the tumour) with knife or scissors, including more than half an inch of the surrounding apparently healthy tissues, without respect to the after use of the voice or any other consideration except the complete removal of the disease. The included area is cut out right down to the cartilage, which is laid bare and finally scraped absolutely bare with Volkmann's sharp spoon.' The cavity is then plugged for a few moments until the bleeding has been controlled. The hæmorrhage is never serious, and can be controlled by catgut ligature if necessary. The wound must be completely dry. It is then dusted with a powder such as orthoform ; the retractors are removed, and the alæ of the thyroid cartilage allowed to fall together. In relation to the removal of the tumour, Butlin has shown that there is ' little liability of malignant disease infiltrating the cartilage of the larynx ', so that, as a general rule, the latter can be left if all the soft tissues, including the perichondrium, are removed from its surface ; this is comparatively easy to accomplish in the case of the thyroid, but more difficult with the arytenoids and cricoid cartilage. C. Jackson has criticized the use of a sharp spoon as likely to cause infection of the cartilage.

Fourth stage. In some instances it is possible partially to unite the divided mucous membrane, and so to lessen the granulating area : when this is done it is of the utmost importance that the lumen of the larynx should not be constricted, as any constriction will increase the danger of stenosis. In many instances it is not advisable to attempt to repair the wound that has been produced.

In suturing the external wound the alæ of the thyroid are brought accurately into the position which they occupied before division, in order that the anterior attachments (if left) of the vocal folds should heal at their proper level. In some instances the cartilages fall naturally into the desired position, especially if one or two catgut sutures are inserted into the hyo-thyroid membrane ; in other cases it may be advisable to insert one or two similar sutures through the cartilage itself and thus obtain correct apposition. These sutures should lie on the outer aspect of the mucosa, so as not to traverse the cavity of the larynx itself. In cases where only the anterior portion of a vocal fold has been removed, Semon recommends that the divided end be sutured to the ventricular fold ; it is reasonable to suppose that, by attention to this detail, a better voice will be afterwards obtained. The infrahyoid muscles are approximated with one or two catgut sutures in the upper part of the wound ; the skin is united with a continuous silk suture, as far downwards as the lower part of the thyroid cartilage. The lower part of the wound is left open, to procure free drainage through the crico-thyroid and tracheal openings. The whole of this lower wound is packed very loosely with gauze, so that

discharges are not retained. It is necessary to emphasize the importance of not plugging the cavity of the larynx. The Hahn's tube is removed as soon as the operation is completed, and replaced by a tracheotomy canula; the whole wound is covered by a loose pad of antiseptic gauze, which is kept in position by tapes or loosely applied bandages. No dissection for removal of lymph glands is required.

The above may be called the typical operation for malignant disease in which the growth is intrinsic; it gives a better exposure of the parts than other operations such as transverse laryngotomy (division of the thyroid cartilage at the level of the sinuses of the larynx), subhyoid pharyngotomy, partial thyrotomy, cricotomy, and crico-tracheotomy; the removal of tumours is therefore easier, and better after-results are obtained. If the growth be found more extensive, it may be necessary to modify the procedure. For example:

(a) When the epiglottis is involved, an extensive dissection of the hyo-thyroid membrane can be made in order to expose and remove the growth thoroughly together with any soft parts or cartilage which appear to be involved. Branches of the superior thyroid arteries, or the hyoid branch of the lingual artery, will be ligatured. The superior laryngeal nerves should always be preserved whenever possible, as loss of sensation increases the liability of food passing into the larynx.

(b) When the aryteno-epiglottic fold is involved, a transverse incision can be made through the hyo-thyroid membrane, immediately above the thyroid cartilage on the same side, and the wound enlarged until the tumour is exposed. In this manner I was able to remove the large carcinoma shown in Fig. 189, including the soft parts of the right half of the larynx, the right half of the epiglottis, the right arytenoid, and the wall of the pharynx in relation to the right piriform recess: the lymph glands were not removed. One year later the patient continued to enjoy good health with no signs of any recurrence. In this connexion it is important to emphasize that when the disease is very extensive, and particularly when the posterior portion of the cricoid and arytenoids is involved, such an operation is useless, and the surgeon must decide whether partial or complete laryngectomy should be performed. In rare instances the operation should be abandoned in favour of tracheotomy (palliative).

(c) When the tumour extends downwards into the subglottic region, it is necessary to split the cricoid anteriorly and divide the upper rings of the trachea, after which the tumour can be removed with as much of the structures as may be desirable.

(d) When the growth extends across the median plane in the anterior commissure, or when a second growth is situated directly opposite on

the other side of the larynx, the whole disease must be removed regardless of damage to the tissues which are not affected.

(e) When the operation is performed for stenosis, it is necessary to remove freely all the fibrous tissue without attempting to preserve any part that is diseased. The hæmorrhage is generally severe and necessitates preliminary plugging of the trachea with a Hahn's canula.

After-treatment. This must be conducted so as to prevent the chance of broncho-pneumonia and sustain the strength of the patient. With Butlin's method the patient is placed on his side, or face downwards, with the head low and with only a small pillow, so that all secretions pass out of the air-passages through the external wound. This undoubtedly gives better drainage to the wound, and is less exhausting than the upright position during the early stages of convalescence. The dressings on the wound must be changed, especially in the early days, as often as they become soaked; it is also an advantage to insufflate an orthoform powder, or an antiseptic parolein preparation, with the object of cleansing the larynx. The tracheotomy tube should be retained, usually from ten to twenty days, until the patient can swallow well and as long as there is a flow of pus from the wound.

'During the day of the operation nothing is swallowed, although fragments of ice may be kept in the mouth for the comfort of the patient. If there is fear of collapse and the patient is feeble and very old, brandy and beef-tea may be administered by the rectum. On the following morning the first attempt is made to swallow. The patient leans far forwards with the head down, and the dressing is taken off the wound, beneath which a basin is placed. Cold water is drunk out of a glass. If the experiment is successful, all the water passes down into the stomach; if it is only partially successful, some escapes into the larynx; but the posture of the patient ensures that the liquid runs out through the wound and does not pass into the air-passages. As soon as water can be readily swallowed, milk, beef-tea, and other liquids may be drunk, for the fear of "Schluck-pneumonie" is practically at an end. The wound is generally closed within ten or twelve days of the operation, and the patient is rarely confined to the house for more than ten days.' (Butlin.) It is probable that the healing by this, which is called the 'open' method, is as rapid as with Moure's, in which the whole length of the incision is closed; the open method would also appear to be safer and less often attended by complications.

Complications. (1) *Broncho-pneumonia* is most to be dreaded. Death from shock or collapse, from hæmorrhage, from septic conditions of the wound, or from iodoform poisoning, is now rarely met with and can more easily be prevented. Even pneumonia is uncommon, owing

to more scientific methods of treatment. It is still to be feared in very old patients; in those who already suffer from bronchial catarrh at the time of the operation; in alcoholics; and in cases with old-standing renal, pulmonary, or heart affections. The improvement in this direction is due to greater antiseptic precautions, and to the prevention of aspiration of blood and septic secretion during and after the operation by free drainage of the wound.

(2) *Stenosis*. It sometimes happens that a considerable mass of granulation tissue appears in the anterior commissure, or upon the surface of the cartilage that has been bared by the operation; if this be left untreated it may gradually enlarge in size until a prominent cushion is produced, which reaches to the opposite side and thus causes stenosis with definite laryngeal obstruction. Such a swelling may be mistaken for recurrence, but is nearly always of inflammatory character. It is by no means certain what is the causation of this condition, which appears to occur more with some surgeons than with others; it has been suggested that the presence of sutures in the region of the anterior commissure may cause an irritation, especially if silk is used. It appears to me, having in mind similar conditions in other surgical wounds, that the cause is to be found in some form of sepsis, and that it can be prevented to a great extent by precautions at the operation and by proper after-treatment. If there be any obstruction to breathing, the larynx is inspected and the projecting granulations are removed by intra-laryngeal forceps. The remainder of the mass generally shrinks and disappears. If the stenosis be troublesome (chiefly in syphilitic cases), the prolonged use of a laryngo-tracheal canula (p. 210), or of an intubation tube, or dilatation with bougies, may be necessary. In rare instances a permanent tracheotomy tube is required, with a valve to encourage expiration through the mouth.

HEMI-LARYNGECTOMY

This operation is suitable for certain cases of malignant disease which is strictly limited to one half of the larynx. The requirements and *first and second* stages of the operation are similar to those for thyrotomy (see pp. 335, 336).

Third stage. A transverse incision is made on the side affected along the upper border of the thyroid cartilage, through the skin and fasciæ; and, if necessary, a second transverse incision is made at the level of the lower border of the cricoid so that a skin flap can be turned back. The affected half of the larynx must now be considered as a tumour to be removed. The infra-hyoid muscles are dissected away from the

'tumour' and retracted; the upper part of the lateral lobe of the thyroid gland (the isthmus having been previously divided) is displaced outwards by blunt dissection, and the soft tissues above the thyroid are similarly treated: the larynx should be pulled well over to the opposite side while this is being effected, great care being necessary to avoid wounding the carotid artery in the deeper part of the dissection. The branches of the superior thyroid artery, the crico-thyroid artery, and the veins of this region are ligatured with catgut. In some instances, when the growth has not perforated the cartilage, the separation can be performed subperiosteally. Superiorly, the hyo-thyroid membrane is completely divided on the same side, and the mucosa is cut through above the upper limit of the growth. If the growth extends upwards, the epiglottis may be removed either totally or partially. Inferiorly—a transverse incision must be made through the crico-thyroid or crico-tracheal membrane, or lower in the trachea. The inferior constrictor of the pharynx is divided as close to the attachment to the thyroid as possible, and the cavity of the pharynx is opened behind the growth. The cricoid plate is split with bone scissors in the interarytænoid interval, and the final attachments are rapidly divided with a few touches of the knife.

In this operation, as with other operations for cancer, the main thought of the surgeon must be to remove the tumour thoroughly, including the soft tissues of the neck when these are diseased, the lateral wall of the pharynx, and the cervical glands upon the same side, whether they are known to be affected or not. In this respect the operation differs materially from thyrotomy; and I agree with Semon that, if hemi-laryngectomy is necessary, the lymph glands of the same side should in all cases be removed. The two dissections may be accomplished at the same time, or one may be performed later at a second operation; in the latter event an incision along the anterior border of the sternomastoid muscle is preferred. The operation must be very complete in order to be successful, and requires a knowledge of the anatomy of the lymph vessels and glands.

THE ANATOMY OF THE LARYNGEAL LYMPH VESSELS

The following description is Cuneo's¹ and has been confirmed by de Santi.²

The lymph vessels which drain the mucous membrane of the larynx are divided into two distinct regions, namely, the supraglottic and the infraglottic zones. These regions are separated by the vocal folds,

¹ Poirier and Cuneo, *Lymphatics*, Eng. ed., 1903, p. 286.

² De Santi, *Malignant Disease of the Larynx*, 1904, p. 10.

and injection of the folds themselves generally passes into the upper zone. The upper region is most densely supplied, and covers the epiglottis, the arytaeno-epiglottic folds, the ventricular folds, and the laryngeal sinuses.

The lymph vessels communicate freely in the posterior wall of the larynx (not in the anterior commissure), but though an injection into one half of the larynx easily passes into the mucous membrane of the other side, it is exceptional for it to pass as far as the corresponding glands of that side. The lymph vessels of the larynx anastomose to a large extent with the networks of the adjacent organs (tongue, pharynx, trachea).

The supraglottic lymph vessels perforate the hyo-thyreoid membrane where the superior laryngeal arteries enter, and end in (1) a substernomastoid gland under the posterior belly of the digastric; (2) glands on the internal jugular vein opposite the bifurcation of the carotid artery; and (3) glands on the same vein opposite the middle of the lateral lobes of the thyreoid gland. The glands in the front of the hyo-thyreoid membrane receive lymph vessels from the pharynx, but none from the larynx.

The subglottic lymph vessels perforate the crico-thyreoid membrane in two places (*a*) anteriorly, near the middle line, ending in (1) a prelaryngeal gland which lies in the V-shaped space between the crico-thyreoid muscles or under one of the same (a gland above the isthmus of the thyreoid gland is rarely present), and (2) a pretracheal gland (or glands) below the isthmus; (*b*) laterally, to end in (1) the glands which lie parallel to the recurrent nerve, from which trunks run to (2) the sub-sternomastoid group and (3) the supraclavicular glands.

It is important also to consider the question from the clinical aspect. With 'intrinsic' growths, involvement of lymph glands is very uncommon unless the posterior (cricoid) zone is affected; it seems to be equally rare with tumours of both supra- and infra-glottic zones; extension to the lymph vessel of the opposite side is likewise improbable. With 'extrinsic' growths, the lymph glands are rapidly involved; tumours that were originally intrinsic follow this rule as soon as they begin to affect the cartilages and extrinsic lymph vessels of the larynx. These facts must be remembered because palpation of the neck may be quite misleading in early stages of the disease. On the other hand, in many advanced cases, such as those requiring palliative tracheotomy, the lymph glands become massive and form definite tumours. The sub-sternomastoid chain is, clinically, the situation that is specially affected; and any of its glands, from the digastric muscle above to the supraclavicular region below, may be involved. The prelaryngeal gland is rare, as are likewise the pretracheal and recurrent forms; nevertheless, the recurrent glands become attacked by advanced disease, affecting the upper part of the trachea.

TOTAL LARYNGECTOMY

Indications. This operation is performed for malignant tumours which have affected (*a*) the whole of the interior of the larynx, including the cartilages, or (*b*) the posterior portion of the larynx, including the arytaenoid cartilages and pharyngeal aspect of the cricoid plate. In other words, it is employed in cases of extrinsic cancer in which the growth is not too advanced to render the prospect of its eradication hopeless. The operation should not be performed for tuberculosis.

It is essential that the patient should be in good health; one who is emaciated or who has organic disease, especially incurable bronchitis, is quite unsuitable for laryngectomy. On no account ought the operation to be undertaken unless the diagnosis of malignant disease has been confirmed, and unless the growth is known to be too extensive for thyrotomy. In many instances, therefore, thyrotomy is the first stage in the operation of total laryngectomy.

Operation. The instruments, anæsthetic, and position require the same consideration as with thyrotomy (see p. 335).

First stage. A vertical incision is made, in the middle line, from the hyoid to a point one inch above the sternum, and the anterior aspects of the thyroid cartilage and trachea are exposed, with complete division of the isthmus of the thyroid gland. The infrahyoid muscles are dissected from the larynx and widely retracted. By blunt dissection the upper part of the lateral lobes of the thyroid gland is separated and bleeding arrested. The trachea, having been isolated in this manner, is divided obliquely from the front, upwards and backwards, as close to the cricoid cartilage as the disease allows without injury to the œsophagus; the lower end is carefully freed from the œsophagus, and two strong catgut sutures are passed through it with which the divided stump can be drawn forwards. If possible, a small transverse incision is made through the skin immediately above the suprasternal notch and made to communicate with the upper incision; the trachea is brought beneath the bridge of skin into the button-hole thus formed, and firmly attached by means of sutures. In some cases the trachea is sewn into the lower part of the original incision. A tracheotomy tube is inserted, through which the anæsthetic is continued. By this means the lower air-passages are completely cut off from the region of the tumour, and no blood or septic matter can pass into the lungs.

Second stage. The lateral aspect of the larynx is freely separated so that the attachment of the inferior constrictors is defined. The superior laryngeal artery is ligatured on each side, and divided, together

with the internal laryngeal nerves. The hyo-thyreoid membrane is transversely divided, and the pharynx is opened so as to expose the upper limit of the growth; this may necessitate a transverse incision through the skin, or a vertical division of the hyoid bone in the middle line with retraction of its two halves. The larynx having been isolated above, below, and laterally, its removal can be completed according to the situation of the growth, in most cases from below. The lower end of the larynx is hooked forward, and dissected away from the

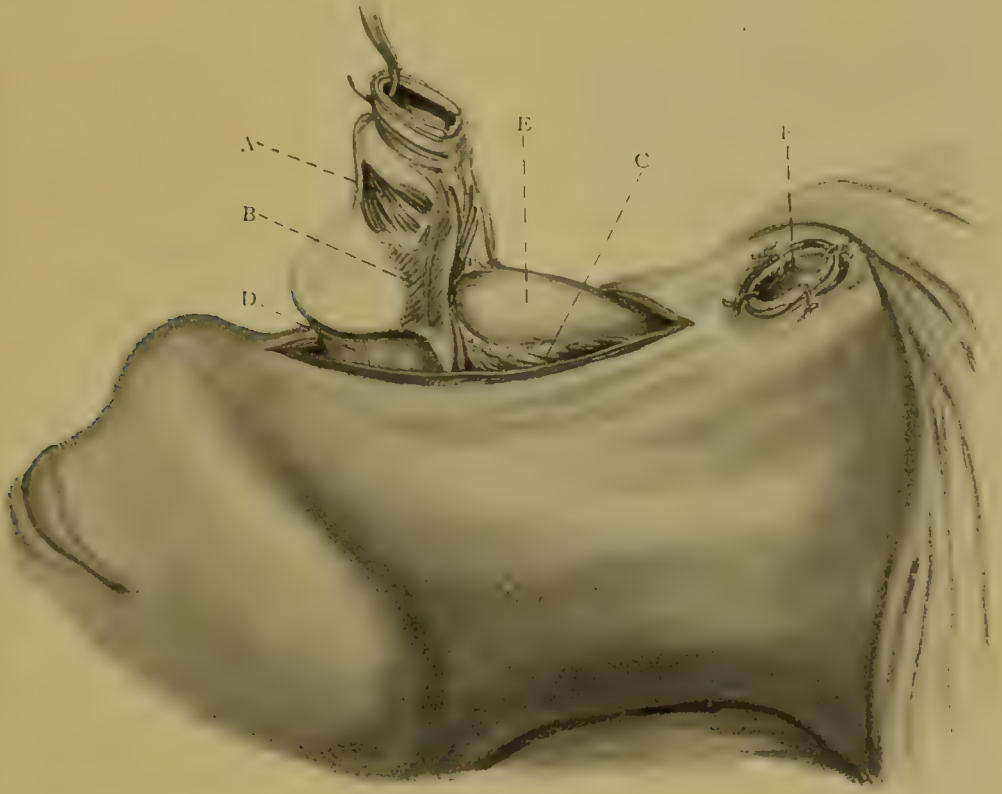

FIG. 197. TOTAL LARYNGECTOMY. A, Crico-thyroid muscle; B, Attachment of inferior constrictor of pharynx to thyroid cartilage; C, Cut edge of inferior constrictor; D, Hyo-thyreoid membrane; E, Œsophagus; F, Trachea.

œsophagus by means of scissors or a sharp scalpel (Fig. 197). While this is being effected, the extent of the growth must be constantly examined by inspection and palpation, so that the whole mass is removed, including, if necessary, the pharynx and upper part of the œsophagus. It is important not to drag upon the œsophagus; C. Jackson has shown experimentally that this causes severe shock by affecting the depressor fibres of the vagus, which may result in death. It follows, therefore, that this part of the operation, though easy in the dead body, requires the utmost care and detailed technique. The division of the constrictors

should be as close to their attachment as possible, and the final division of the pharyngeal mucosa should be half an inch beyond the limit of the growth. The epiglottis should generally be removed.

Third stage. The toilet of the pharynx and œsophagus remains to be decided. In order to restore the cavity of the pharynx, the upper end of the œsophagus is brought upwards whenever possible and accurately united to the pharynx in the region of the hyoid bone, this being accomplished by a double layer of catgut sutures uniting the mucous membranes. The infrahyoid muscles are then brought together by a vertical row of stitches, so as to cover and support the line of union. The wound having been thoroughly packed with gauze, the skin is sutured, excepting the lower end, which remains open for drainage. In cases where the pharynx is thus completely closed, a tube must be passed previously through the nose into the œsophagus, and retained for purposes of feeding. This is preferable to sewing the tube into the wound itself, and is rarely troublesome if the tube is sufficiently stiff to prevent its displacement by retching. At the conclusion of the operation the tracheotomy tube is replaced by an ordinary silver canula, and the wounds are lightly dressed.

After-treatment. This is conducted upon similar lines to those adopted in the after-treatment of thyrotomy. During the first ten days, until the pharyngeal wound is firm, the patient must be fed through the tube and by rectal administration. Sterilized water may be sucked uphill, and, as swallowing improves, food may be administered by the mouth. In most cases a pharyngeal fistula results, which may require a later plastic operation. A second operation is necessary for the removal of lymph glands, probably on both sides of the neck.

The complications are similar to those following thyrotomy (see p. 340).

Modifications. The above operation, which in the main has been planned by surgeons in America (S. Cohen, Keen, &c.), is preferable to the numerous modifications, of which the following may be mentioned as examples :—

Gluck's operation. In this there is no preliminary tracheotomy. A large rectangular flap is turned to one side to expose the front of the larynx and trachea, the latter being isolated laterally and the thyroid isthmus divided. A transverse incision is made through the hyothyroid membrane in order to expose the upper aperture of the larynx thoroughly. By plugging the pharynx and adopting a low position for the head, saliva and blood are prevented from running into the air-passages. The interior of the larynx having been cocainized, a tracheotomy tube is inserted between the vocal folds. This is sutured in position in such a manner that the cavity of the larynx is completely

shut off from the pharynx. If a general anæsthetic be employed, it can be continued through the canula by a Hahn's adjustment (Fig. 202). The larynx, and any part of the pharynx or œsophagus which is diseased, are separated from above downwards, the trachea being severed transversely as a final stage and sewn into a button-hole immediately above the sternum. A soft rubber tube having been introduced through the nose into the œsophagus, the walls of the latter are united over the tube by a double row of catgut sutures, completely isolating the gullet.



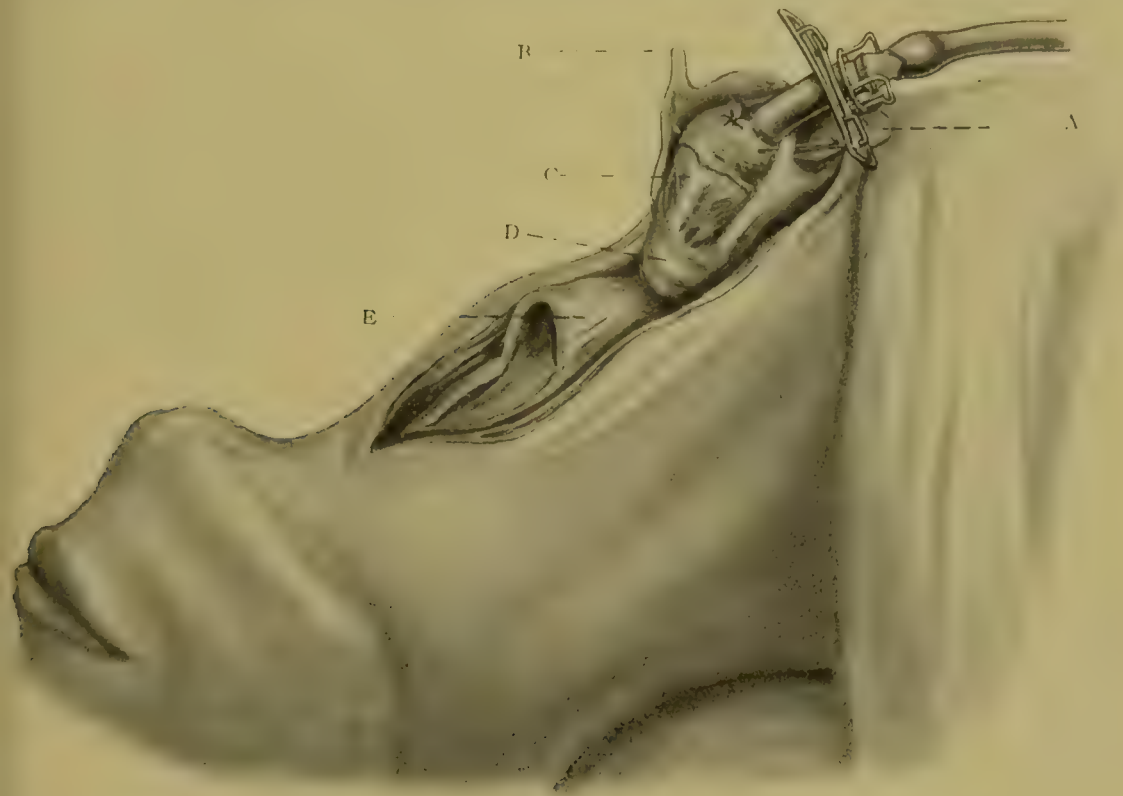

FIG. 198. TOTAL LARYNGECTOMY. GLUCK'S METHOD. Tracheotomy canula with rubber tube for Hahn's adjustment tied into the upper opening of the larynx. A, Epiglottis; B, Superior cornu of thyroid cartilage; C, Posterior surface of cricoid with crico-arytænoid muscles; D, Trachea; E, Œsophagus.

The cavity is covered with gauze, and the skin flap is partially sutured into its original position. An ordinary canula is placed in the trachea and the wounds are dressed.

In cases where the pharynx has been extensively removed a fistula remains, but Gluck has devised a plastic operation by means of which this can afterwards be closed. In some cases this fistula may be obliterated by the natural falling in of the parts, without further operation, and in the meantime the patient is provided with a funnelled tube for

feeding, placed in the œsophagus with the upper end below the base of the tongue.

The advantages claimed by Gluck for this operation are the avoidance of preliminary tracheotomy, the prevention of blood from passing into the trachea, the complete separation of the trachea from the gullet, and the early feeding through the mouth: These, however, are chiefly met by the former operation.

Chiari and le Bec perform the operation in two stages. In the first, the trachea is isolated and divided transversely, the lower end being sutured above the sternum. The second operation, undertaken one or two weeks later, consists of a complete removal of the disease.

Föderl suggests the possibility of uniting the lower end of the trachea (after laryngectomy is completed) to the tissues beyond the hyoid bone, and thus restoring the air-passages; but the method is not free from danger, and the trachea is apt to slough.

S. Handley¹ performed a complete transverse resection of the pharynx, with laryngectomy, for malignant growth in the following manner: Preliminary gastrostomy was performed; a week later, when the patient had recovered, a low tracheotomy was effected, the trachea being plugged with gauze above the tube. The whole of the larynx and a complete section of the pharynx were then removed as described in Gluck's method; and, the trachea having been brought into the lower part of the wound, the pharynx and œsophagus were closed by sutures. The patient recovered with a pharyngeal fistula through which the saliva passed, the latter being led to the stomach through the gastrostomy opening. In a second similar case the result was fatal. 'The patient died on the table, apparently from irritation of the vagus, after the operation was practically complete.' Handley believed that the failure was due to a defect in his technique, and that, if he had frozen the two vagi below the point at which he was working, death would not have occurred.

COMPARATIVE RESULTS OF THE DIFFERENT EXTRA-LARYNGEAL OPERATIONS

In order to obtain a trustworthy idea of the value of the various operations for malignant disease, it is necessary to refer to the history of the operation.² Czerny, in 1870, was the first to demonstrate by experiments on dogs the possibility of removing the entire larynx, and various attempts were afterwards made by different surgeons, notably

¹ *Proc. Roy. Soc. Med.*, London, vol. i, No. 4, 1908, Clin. Sect., p. 66.

² An account of the history of these operations will be found in a paper by Sir F. Semon, *Brit. Med. Journ.*, 1903, vol. ii, p. 1113.

by Billroth, to accomplish the same in man. In 1881 Foulis was able to collect twenty-five cases of total laryngectomy, and found that not one of them was alive twelve months after the operation. Partly in consequence of this, thyrotomy was given a trial, and in 1887 P. Bruns collected nineteen cases, with two deaths and sixteen local recurrences. He therefore concluded that 'attempts to extirpate the disease by means of thyrotomy have shown themselves to be altogether insufficient and useless'; and so it came about that all external operations, at this date, were considered by most authorities to be unsatisfactory. Much attention was, however, drawn to the subject by the illness of the German Emperor, and Semon particularly emphasized the great importance of early diagnosis. The result of this was marvellous. The importance of Krishaber's division of carcinoma of the larynx into two forms, intrinsic and extrinsic, was recognized by the late Sir Henry Butlin, to whom the greatest credit is due for having first shown that thyrotomy ought to be reinstated. Butlin and Semon have since perfected this operation, which has rightly been described as the English operation. It is now recognized throughout this country as the operation which gives perfectly ideal results, so long as it is restricted to early stages of intrinsic malignant disease (in which an early diagnosis is indispensable) and is thoroughly carried out. As Semon concludes, 'if these demands be complied with, the position of thyrotomy, as being the operation in the early stages of malignant disease of the larynx, will remain impregnable, so long as we have to fight malignant disease by operation.' That this is true will be seen by the results mentioned later.

It is also necessary to refer to the other side of the question, namely, the position of laryngectomy. Many well-known surgeons in Europe and the United States have been convinced that laryngectomy, partial or complete, is the only possible treatment for cancer in this region. Gluck says :

'As showing the progress that has been made during the last fifteen years in this subject, I may mention that in my first series of ten cases only two were successful, and in nine cases of another series I had four deaths. Since then I have performed many operations with ever improving results. Thus in one series of thirty-five hemi-laryngectomies I had three deaths : one twenty-four days after the operation, of heart failure, when the wound was already healed ; another independently of the operation, of phlegmon of the right gluteal muscle ; the third of pneumonia five days after operation.

'My most recent results show a series of twenty-two complete laryngectomies with one death, that of a man of seventy, who died on the eleventh day of iodoform poisoning. Of the partial extirpations of the larynx and pharynx, generally combined with removal of infected lymph glands, I can point to a series of twenty-seven cases with only one death.

This was a case in which the carotid had been tied, and death occurred from hemiplegia five days after the operation.

'At present I could show you thirty-eight living patients who have been cured by these operations; the oldest case was operated on thirteen years ago. Of those already dead, a number have lived 11, 8, $6\frac{1}{2}$, $5\frac{1}{2}$, $4\frac{1}{2}$, and $3\frac{1}{2}$ years after the operation in good health, and some have died of other illnesses, not of recurrence. One man, nine years after hemi-laryngectomy, had recurrence in the other half of the larynx and in the lymph glands; after the second operation he lived over two years, and died at seventy-six. The operations lengthened his life for eleven years.

'A man of seventy-six had the larynx and pharynx extirpated, and lived $11\frac{1}{2}$ years after the operation. Twice I have performed complete laryngectomy for tubercle; one case died in spite of that of consumption; the other was done four years ago and the patient is perfectly well.

'In all I have performed 125 of these operations since the year 1888, and the record is one of great progress, both in technique and also in the elaboration of plastic operations and mechanical appliances for the improvement of the post-operative condition.'

Many large operations of this description have undoubtedly been performed because of the statement that it is impossible to obtain a lasting cure by performance of thyrotomy. Even at the present day this opinion holds its ground, and so long as there is a general grouping of the cases, progress cannot be made.

Thyrotomy. I shall attempt to show that thyrotomy is the best operation for early malignant disease, whether carcinoma or sarcoma, so long as it remains intrinsic. No attempt will be made to separate the different forms of these diseases. The points to be considered are the following:—

The *mortality* of the operation itself has been greatly reduced. Von Bruns¹ states that 'between 1890 and 1898 there was an immediate fatality of 15%' in sixty cases collected by Schmiegelow and himself. In comparison with these figures, the recent results of English surgeons have been very favourable. Thus Butlin and Semon have performed forty-eight thyrotomies for malignant disease since 1890 with only two deaths. In Butlin's case the patient was over seventy years of age, very obstinate, very intractable, and persisted in sitting up from the time of the operation. He died, in the course of three or four days, of septic pneumonia. The results of other surgeons have been excellent, but are not included for three reasons: There is still considerable confusion in the selection of cases suitable to this operation; the operation is often performed by those who are not conversant with the difficulties and dangers that may arise; and it has sometimes to be undertaken for a patient who is also suffering from bronchitis or constitutional disease. Moreover, the above

¹ Bergmann, E. von, *Sys. Prac. Surg.*, vol. ii, p. 245.

figures are sufficient to show that the immediate mortality from this operation under favourable circumstances is not large.

Recurrence, in Semon's cases, occurred in 13.6 %, which is not a large proportion. It usually occurs early or not at all. Semon and Jackson noted that none of their patients suffered from recurrence after the lapse of the first year. This is a point of great importance ; and in this connexion Semon points out, as an additional advantage of thyrotomy, ' that even in the cases in which either the operation has not been complete, or in which unfortunately genuine recurrence has taken place, the operation does not bring us to the end of our resources ; but that, on the contrary, by a repetition of the operation, or by hemilaryngectomy, or by total extirpation of the larynx, a lasting cure may still be obtained, where the minor operation has failed.'

Cures. I hope it will soon become generally recognized that the radical operation of thyrotomy for removal of early intrinsic malignant disease is attended by a remarkable number of complete cures, and compares favourably with almost any other operation for similar conditions in other parts of the body. Butlin (see Table, p. 353), Semon, C. Jackson, and Thomson have all obtained, in recent years, from 60 to 80 % of lasting cures. In Semon's twenty-five cases,¹ one died of the operation, three cases recurred within a year, and one was too recent to be included ; the remaining twenty were cured for varying periods, namely :

- 1 case over 15 years.
- 4 cases between 10 and 15 years.
- 4 cases between 5 and 10 years.
- 2 cases over 4 years.
- 3 cases over 3 years.
- 2 cases over 2 years.
- 1 case just 2 years.
- 1 case 1 year and 10 months.
- 1 case died 5 years after operation from pulmonary embolism.
- 1 case died 4 years after operation from pneumonia.

In both the last cases recurrence was excluded.

StClair Thomson has also reported ten cases,² with lasting cures in 80 % and no death as a result of the operation. Of the two cases who died of the disease one had local recurrence and the other a separate development of cancer in another part of the body.

The *condition* of the patient after thyrotomy. The voice results are often surprisingly good even when a free excision of soft parts, including one or both vocal folds, has been required. In from 40 to 60 % of cases that are cured, the speaking voice is practically normal, though rough and

¹ *Trans. Med. Soc. London*, 1907, vol. xxx, p. 130.

² *Brit. Med. Journ.*, February 17, 1912.

reduced in volume and range. Of the remainder, the majority recover sufficiently to produce a considerable whisper, and only a few suffer complete loss of voice. The causes of a complete loss of voice, when it occurs, are chronic inflammation, cicatricial contractions, or improper union of the cartilage. Further, a loss of voice is probable in the event of a recurrence of the growth.

The breathing is not affected unless the operation is followed by stenosis. The power of swallowing is soon regained, and the general condition of those who are cured is one of complete happiness and general excellence of health.

These results may now be briefly compared with those obtained by laryngectomy, whether partial or complete.

Hemi-laryngectomy. The immediate *mortality* of this operation also has been greatly reduced. Sendziak collected 108 cases, up to 1894, showing a mortality of 26·3 %; von Bruns 106 cases, between 1890 and 1898, with a mortality of 17 %; Gluck has performed thirty-five such operations with only three deaths—8·1 %. The number of cases reported in England is too small to be of value, chiefly because thyrotomy or total extirpation has been considered better. Taking, therefore, the best published results, it appears that the mortality is at least twice as great as with thyrotomy.

The danger of *recurrence* is also greater, partly because the glands are affected. Statistics show that recurrence occurs in at least one-fourth of the cases, possibly more, and is generally fatal. It is impossible to give a prognosis as to cure in the early stages after operation, but there are instances of life being prolonged for many years; a case of Gluck's lived for eleven years.

The *after-condition* is not unsatisfactory. The permanent wearing of a tracheotomy tube is rarely necessary. Swallowing is soon recovered, and the voice is often good.

Total laryngectomy. Although the mortality of this operation has been greatly reduced by many improvements in recent years, it still remains higher than that of thyrotomy. As far as can be judged from the small number of cases that have been reported by English surgeons, there seems to be a direct mortality of at least 20 % from these operations. C. Jackson¹ has, however, performed eight consecutive total laryngectomies without a death in the first thirty days. He writes: 'Of eight total laryngectomies done by me, three were hemi-laryngectomies followed by recurrence and the total operation. Of the eight laryngectomies, one lived seven years. I felt justified in claiming a cure, but upon inquiry a few weeks ago I was informed by

¹ *Brit. Med. Journ.*, 1906, vol. ii, p. 1480.

relatives that he died of cancer of the stomach. One case lived three years without recurrence, dying of cerebral hæmorrhage, and one eight months, dying of alcoholism. Of the remaining five, three recurred within a year, one apparent cure was lost to observation after a year, and one is too recent to record : one of the three prompt recurrences had metastases in the lungs, liver, and pancreas. Thus, of eight laryngectomies, no absolute ultimate cures can be claimed, though three were apparent cures at the end of one year.'

Butlin has performed total laryngectomy upon seven patients, only one of whom died from the operation. He says : 'I first removed a large mass of glands on both sides, and later took out the larynx, which was so diseased, that the surrounding parts were infiltrated for a considerable distance. He lived six weeks after the second operation, and then died of double pneumonia, which was attributed to an attack of influenza when he was up and about his room. I do not know whether the pneumonia was due to that cause or to sepsis of the lungs, for we had on several occasions some difficulty in feeding him, and in getting a tube properly down his œsophagus.'

The following is a table showing Butlin's operations since the year 1890, from a paper which was read at the Second Congress of the International Surgical Society at Brussels in 1908 :

<i>Operations :</i>	
23 Thyrotomy ¹	21 patients
1 Hemi-laryngectomy	1 patient
7 Laryngectomy ²	6 patients
<hr/>	
31 operations on	28 patients
<hr/>	
Died of the operation (1 thyrotomy, 1 laryngectomy)	2
Died of recurrence	4
Died of intrathoracic disease, probably cancerous glands, within 2 years	1
Died of cancer of tongue ³	1
Lost sight of after operation	1
Alive after operation for recurrence	2
Well within 3 years	3
Died of other disease after 3 years	1
Well after 3 years ⁴	13
	<hr/>
	28
	<hr/>

¹ In two patients the operation was repeated.

² In one patient thyrotomy was followed by laryngectomy, but the patient was included amongst the thyrotomies only.

³ This was regarded as a second attack of cancer, for the disease of the tongue was some distance from the larynx, and there was no sign of cancer of the intervening parts. Also more than a year elapsed before he began to suffer from cancer of the tongue.

⁴ Periods during which patients remained well lasted from 3 to 15 years.

Recurrence after laryngectomy is, therefore, more frequent than after thyrotomy, and it is difficult to estimate the proportion of cases that are cured by this operation. Butlin writes: 'Of the six patients who survived the operation, one died of probable cancerous glands in the mediastinum, one had inoperable recurrence in the cervical glands, three were alive within three years, and one was well three years after the operation.' He says: 'I began to perform laryngectomy three years ago on account of Gluck's success, and of the excellent modification due to Solis Cohen. I wish I had begun to perform it earlier. I am sure that several of the cases on which I performed thyrotomy were much better fitted for laryngectomy, and I cannot help thinking I might have saved one or two patients in whom recurrence took place if I had then removed the larynx. I think the glands ought to be removed in every case in which there is extensive carcinoma of the larynx, even if it be intrinsic, unless the disease is limited to the middle zone of the interior of the larynx. Even in these cases it would probably be a wise precaution to remove the glands. I have never removed the glands and the larynx at one sitting.' Von Bruns,¹ from statistics of all total operations since 1890, gives the following proportions:

Cure, over 3 years	. . . . .	8.6 per cent.
Cure, 1 to 3 years	. . . . .	17.4 „
Cure, under 1 year	. . . . .	32.0 „
Recurrence	. . . . .	23.4 „
Death due to operation	. . . . .	18.5 „

The voice after laryngectomy. Many efforts have been made to replace the lost voice. The artificial larynx, as first devised by Gussenbauer, consisted of three distinct parts: a tube for the trachea through which the patient inspired; a tube communicating with the pharynx so as to allow of expiration through the mouth; and a phonation canula which fitted into the former. This canula was supplied with a valve which closed during expiration so as to allow of breathing through the mouth, and a phonation apparatus for production of the voice. A large number of modifications of this larynx have been made at different times but have rarely been successful. The irritation and pain caused by the pharyngeal portion, the difficulty in swallowing and in keeping the tubes clean, and the exhaustion caused by prolonged use, have combined to make the apparatus unsatisfactory.

As the result of recent improvements in laryngectomy, most surgeons isolate the trachea as already described, and thus entirely shut off all communication with the mouth. The patient then has a choice of two methods—(1) the bucco-pharyngeal voice, or (2) a phonetic apparatus

¹ Bergmann, E. von, *Sys. Pract. Surg.*, vol. ii, p. 245.

such as that described by Gluck, consisting of (a) an external tracheotomy canula for breathing, (b) an internal canula, possessing a valve which closes during expiration and causes the air to pass upwards to another compartment containing a small rubber band or tongue, the vibration of which forms the voice, and (c) a third tube of rubber, which is easily fitted to the upper part of the inner canula and is of sufficient length to reach the mouth. When the patient wishes to speak, the upper end of the last-mentioned tube is either placed in the angle of the mouth or passed through the nose to the back of the pharynx, and the air which has been made to vibrate in the inner tube is thus carried to the mouth.

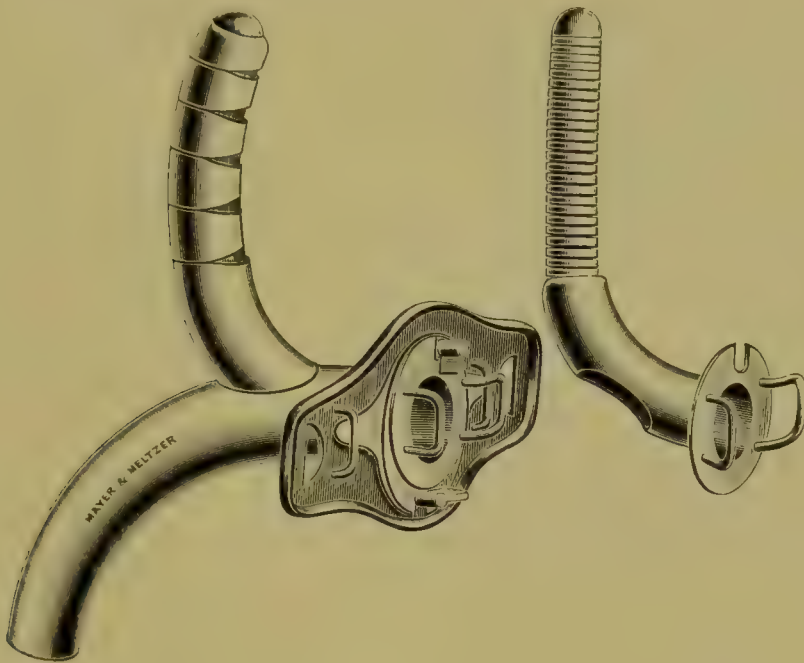

FIG. 199. MODIFIED VON BRUNS'S PHONATION TUBE.

This instrument is easy to adjust and clean, and produces remarkable phonetic effects. A modification of von Bruns's apparatus (Fig. 199) for cases where an opening into the pharynx is maintained is also worthy of mention. In some cases, however, a patient can make himself understood without an instrument of any kind. 'A whispered voice remains even after the pharynx has been completely shut off from the air-passages and, as shown by experience, may be developed by practice until it is quite sufficient for the demands of the patient. Hans Schmidt's case has become more or less celebrated, in which, under conditions of this sort, a loud though rough and monotonous voice was developed. One of Mikulicz's patients was even able to sing. Gottstein explains the development of a pseudo-voice by the formation of an air-chamber in the

pharynx and œsophagus, which is voluntarily inflated and emptied by the patient' (von Bruns).

Swallowing after laryngectomy is satisfactory, and the general health in many cases improves. The mental condition of the patient is often disappointing. 'Even in favourable cases, when the tumour does not recur after laryngectomy, the patient finds himself in such a condition of inferiority to his fellows, that he may, with some reason, ask himself (at least in certain cases) whether death would not have been preferable to such an existence as is left to him' (Moure¹). With recurrence of the disease the patient's life is terribly sad.

It must therefore be admitted that laryngectomy is at present an operation of necessity, suitable for certain cases only, capable of prolonging life, and, rarely, of curing the patient. It is difficult to foreshadow the future of this operation; but, in the words of Gluck, 'our first object must be to save life; our next, to leave the patient in such a physical condition that the life so saved is worth living.'

The above statistics are sufficient to show that the results of laryngectomy for extrinsic disease compare unfavourably with the results obtained by thyrotomy in intrinsic forms of cancer. In this country there have not been sufficient cases to estimate accurately the percentage of recoveries. The disease may recur at any period after the operation, and the prospect of a cure is always doubtful.

It is, however, to be hoped that, with improved methods of examination, earlier diagnosis, and a careful selection of the cases, better results will in future be obtained. Authorities such as Butlin and Semon support this view, and agree that further attempts must be made to make this operation successful.

INFRATHYREOID LARYNGOTOMY

In order to avoid confusion with other operations included under laryngotomy, this term is used to denote the operation in which the larynx is opened through the crico-thyreoid membrane. The operation is an easy one in adults, but in children the crico-thyreoid space is so small that it is almost impossible to introduce a tube without division of the cricoid cartilage (see Crico-tracheotomy, p. 376).

A tube introduced through the crico-thyreoid membrane lies in the subglottic space well below the vocal folds, and the latter should not be injured when the operation is performed with care. If inflammation supervenes, there may be a swelling of the subglottic region, making the tube difficult to manipulate; and for this reason the operation is

¹ *Brit. Med. Journ.*, 1903, vol. ii, p. 1148.

particularly suited to cases which require a tube for a short period only, such as—

Indications. (i) Sudden laryngeal obstruction due to impaction of food or other foreign body. This is more common in adults : in children dyspnoea is rarely so urgent as to necessitate an operation.

(ii) Sudden oedema of the larynx caused by trauma, fracture, or acute inflammation, when the equipment for tracheotomy is not obtainable ; or,

(iii) As a preliminary to major operations upon the upper air-passages, in order to prevent blood from passing down into the trachea.

This last method of treatment marks a distinct advance in the surgery of the throat. Attention was first directed to it by Bond,¹ who has used the method for the past sixteen years with intent to make such operations less dangerous to life, and to increase, therefore, the number of cases that could be operated upon. His objects were to prevent respiration through the pharynx, thus obviating the coughing and struggling due to imperfect anæsthesia and making the anæsthetic easier and safer to administer ; to shorten the operation and make it easier for the surgeon ; and to get rid of preliminary tracheotomy whenever possible.

The value of this practice is well recognized by many surgeons. Butlin wrote : ‘ I do not know how many times I have employed this preliminary laryngotomy, but certainly more than a hundred times, so that I am now in a position to urge the importance of it on the profession.’ It has now been adopted at many of the hospitals in England before removal of tumours in the naso-pharynx, the upper and lower jaw, the tongue, palate, floor of mouth, and tonsil, in those cases where bleeding is likely to be severe.

In order to ascertain the feeling of my colleagues on this subject I have collected a large number of the major operations performed



FIG. 200. INFRATHYREOID LARYNGOTOMY.
Position of the incision.

¹ *Brit. Med. Journ.*, 1907, vol. i, p. 7.

upon the upper air-passages during the last eleven years at St. Bartholomew's Hospital. These are tabulated below.

TABLE SHOWING OPERATIONS UPON THE UPPER AIR-PASSAGES DURING THE YEARS 1902-12 INCLUSIVE AT ST. BARTHOLOMEW'S HOSPITAL.

	With Laryngotomy.		Without Laryngotomy.	
	Cases.	Deaths.	Cases.	Deaths.
Excision of Tongue	26	4	18	3
" " half Tongue	37	2	92	1
" " Floor of Mouth	19		20	1
" " Tongue and Floor of Mouth	12	1	3	1
" " Palate	11		3	
" " Upper Jaw	20		16	
" " Lower Jaw	3		15	1
" " Tumour of Gums	1			
" " Tonsil	6		6	1
" " Naso-pharyngeal Tumour	3			
Total	138	7	173	8

From this table it will be seen that in operations for excision of half the tongue laryngotomy was only performed in 28·3 % of the cases. In

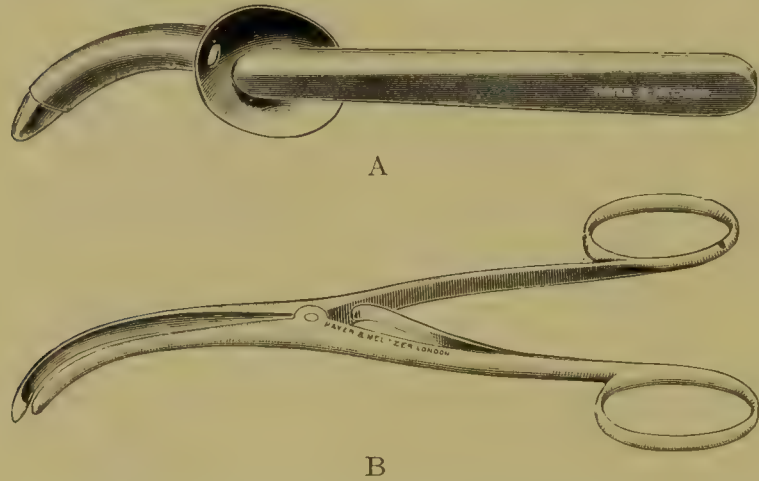

FIG. 201. INSTRUMENTS FOR LARYNGOTOMY. A, Tube and introducer (Butlin's); B, Sharp-pointed dilator (Bailey's).

other operations, however, it was performed in 55·5 %. There is also evidence to show that laryngotomy has to some extent taken the place of preliminary ligature of one or both linguals. The former operation is simple, rapid, and meets all requirements.

Operation. In cases of extreme

emergency the operation can be performed with almost any kind of knife, but the following instruments are preferred: a sharp-pointed bistoury or tenotome, a sharp-pointed dilator (Fig. 201, B), a tube and introducer. The tube should be small, short, with a fixed collar, and made of silver; an introducer such as Butlin's is a great advantage (Fig. 201, A). As bleeding may occur, it is necessary to prepare dissecting forceps, retractors, pressure forceps, and catgut.

A general anæsthetic is usually employed when infrathyroid laryngotomy forms the first stage of the main operation, but it should be remembered that the amount of chloroform required is less when given through a tube.

The preparation of the skin and the position of the body are the same as for tracheotomy. A transverse incision one inch in length is recommended, and this should lie directly over the crico-thyroid interval, which is easy to determine in the adult. The incision can be made quickly by pinching up a vertical fold of skin, transfixing immediately above the cricoid, and cutting outwards : with this method the anterior



FIG. 202. LARYNGOTOMY CANULA FITTED WITH INNER TUBE.
Funnel for administration of anæsthetic.

jugular veins are rarely wounded, but if any vessel has been pricked it should be seized and tied at once.

The sharp dilator, placed exactly in the median plane immediately above the cricoid, is pushed backwards between the infrahyoid muscles until the resistance caused by the crico-thyroid membrane is reached. It is then firmly stabbed into the larynx and widely dilated so as to tear open the membrane : the dilator having been withdrawn, the tube, with tapes attached and mounted upon the introducer, is rapidly inserted, a proceeding which is made easier by first smearing the instrument with a small amount of glycerine. The whole operation can be performed in less than a minute, and is rarely attended by serious hæmorrhage ; moreover, when the original puncture is immediately above the cricoid there is less danger of wounding the crico-thyroid artery. The operation

is attended by few difficulties, and is superior to one in which dissection or cutting is employed.

At this stage a prolonged period of apnœa is usually encountered, and this symptom is more marked than with tracheotomy; when seen for the first time it may be alarming, and it is therefore of practical importance. In a few moments, however, the patient settles down to the altered conditions of respiration; coughing may be excited but soon disappears. When the breathing becomes regular, the tapes are tied round the neck and a rubber tube is attached (Fig. 202) similar to that used with Hahn's apparatus, and through the tube the chloroform is continued. This method has the following advantages: it gives far more room to surgeon and anæsthetist, and enables the latter to manipulate the laryngotomy tube and to prevent it from tilting in such a way that the lower end impinges against the front of the trachea with consequent obstruction; further, the opening into the larynx is completely blocked, blood and lotion being unable to enter from outside.

As soon as true anæsthesia with regular automatic breathing has been obtained, the lower part of the pharynx should be plugged with a soft marine sponge to which a piece of tape or silk is attached, this being pushed down behind the tongue and firmly wedged in position; it is advisable to use a large sponge, as this blocks the pharynx and pushes forward the tongue, an advantage to the surgeon when operating upon that structure. If the mouth be obstructed by a tumour, the same result can be obtained by two or more smaller sponges passed in succession; or, as suggested by Bond, a small sponge may be pulled down into the larynx. As soon as the pharynx has been completely shut off, the main operation can proceed, and those who have once used this method can appreciate how much more quickly it can be performed and how much more comfortably for all concerned.

At the conclusion of the operation, when all bleeding has been controlled, the laryngotomy tube should be removed. The wound should not be sutured or plugged, and only a light dressing should be applied: the latter can be kept in place by a bandage, which, however, must on no account be tight, owing to the danger of emphysema.

Complications may arise—(a) *During the operation.* There may be troublesome bleeding owing to pricking of a vein, superficial or deep, or of the crico-thyroid artery; this occurred in eight of the cases mentioned above, and in four was severe. In one of the latter the bleeding continued for thirty minutes before the vessel was finally secured. The condition is simple to treat: the wound must be enlarged, and the infrahyoid muscles separated so that the crico-thyroid membrane is thoroughly exposed; the bleeding vessel can then be seized and tied, after which

the tube is inserted. This is preferable to attempting to stop the bleeding by the introduction of the tube.

Difficulty in introducing the tube may occasionally occur. It may be due to imperfect division of the membrane; thus in one case the tube was passed down between the coats of the larynx and not within its cavity; and another case is recorded where the mucous membrane was similarly pushed backwards owing to the dilator having split the cricoid cartilage. Care must be taken, therefore, that the membrane is properly punctured, and that the opening is thoroughly dilated before any attempt is made to introduce the tube. Replacement of the tube was necessary in only one case, on the second day, owing to recurrence of bleeding from the wound in the mouth.

(b) *After the operation.* Emphysema occurred in six of the 138 cases; in two it was slight; in three it was extensive and involved the chest, neck, and face; and in one, where death supervened twelve hours after the operation, there was emphysema of the mediastinum. In two of these cases the laryngotomy wound had been sutured; in two others the operation was attended with severe hæmorrhage, and the mouth was plugged with gauze to control it. It is probable that emphysema is more likely to occur if there is any obstruction to breathing through the mouth after the operation, such as may be caused by the falling back of the remaining part of the tongue. The following precautions should be observed to prevent it: The laryngotomy wound must always be left open, and covered by a loose piece of gauze which does not press upon the neck; the patient must be nursed on his side, not upon the back; suturing the remaining part of the tongue is not sufficient; if plugging is left in the mouth, the tube must be temporarily retained, and removed after a few hours when breathing is not obstructed; early removal, however, is preferred.

Bronchitis is mentioned in three of the cases already quoted, pneumonia in one case, pneumonia and empyema in one, and purulent mediastinitis in one, with three deaths in all. Of these six cases, four had operations upon the tongue. On the other hand, without laryngotomy, bronchitis was more common (eight cases, one death) and broncho-pneumonia occurred in four, all of which died. In order to throw more light upon the subject, we have examined the charts of all the cases after the operation, and have found that in most of them there was a rise of temperature to 99° F., or slightly higher, which lasted for periods varying from one to seven days; the pulse and respiration were little affected. In laryngotomy cases there were only eighteen instances of temperatures of over 100° F., as against twenty-five where no laryngotomy had been performed. Here again the pulse and respiration were

only slightly affected, so that the condition was probably due to local inflammation and not to involvement of the lung. The results are by no means conclusive, but justify the general feeling that laryngotomy does not increase, but probably diminishes, the danger of infection of the lungs.

Healing of the wound may take place in normal conditions in about five days, but the period is frequently longer—from ten to twenty days; suppuration is uncommon, and was only mentioned in two instances where the wound had been sutured. The scar left after laryngotomy is often depressed for several months, but eventually becomes loosened and is then scarcely noticeable.

Death occurred in seven cases, but there was no evidence to show that there was any connexion with the laryngotomy; on the contrary, the operations were more severe, and infrathyreoid laryngotomy was per-

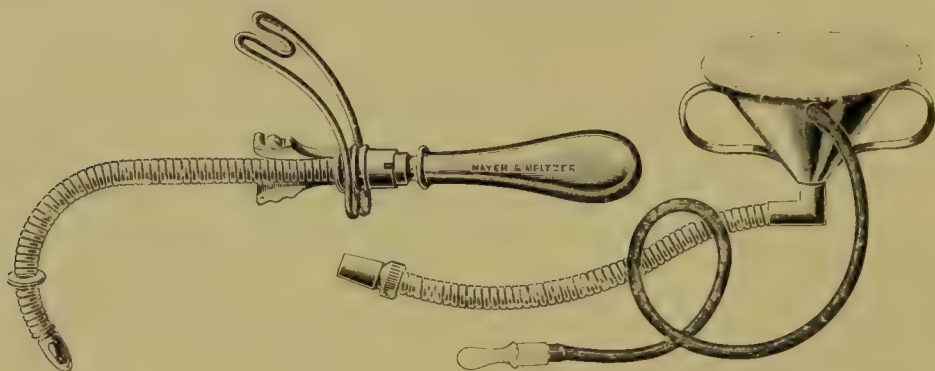

FIG. 203. KUHN'S PERORAL INTUBATION APPARATUS.

formed partly for the very reason that the condition of the patients was less favourable.

From my experience, the advantages which were originally claimed by Bond, Butlin, and others have been completely upheld; the larger operations upon the upper air-passages are easier to perform and can be more thoroughly completed; and it is very possible that the after-results may be improved by the greater facility which is thus afforded. I would strongly urge laryngotomy in all large operations of this region; the tube should be removed early, and the wound should not be sutured.

In this connexion it is necessary to refer to *Kuhn's peroral intubation method*, and the *Intratracheal ether apparatus* devised by Gask and Boyle¹ which are also of great value in these cases and do away with the necessity for laryngotomy.

W. G. Howarth, who has had considerable experience of Kuhn's method, informs me that he has used it successfully for major operations on the base of the tongue, the tonsil, pharynx, nasal part of the pharynx, and thyroid gland. In no instance was there the slightest anxiety

¹ *Lancet*, November 30, 1912, p. 1520.

that blood or secretion was entering into the air-passages. Even when the tube remained in position for two hours there were no ill-effects beyond slight hoarseness and irritability of the larynx.

Kuhn's apparatus consists of a flexible metal tube with a blunt conical end (Fig. 203). There are three lateral holes and a small collar close to the tip of the tube. The upper end is of solid construction and has two metal plates upon which the teeth may be closed. A funnel and tube can be attached for administration of the anæsthetic as with laryngotomy (Fig. 202). An auscultation tube connected with the funnel enables the anæsthetist to listen to the breathing. For youths a tube $11\frac{1}{2}$ cm. in length and 9 mm. in diameter is useful and for adults one of

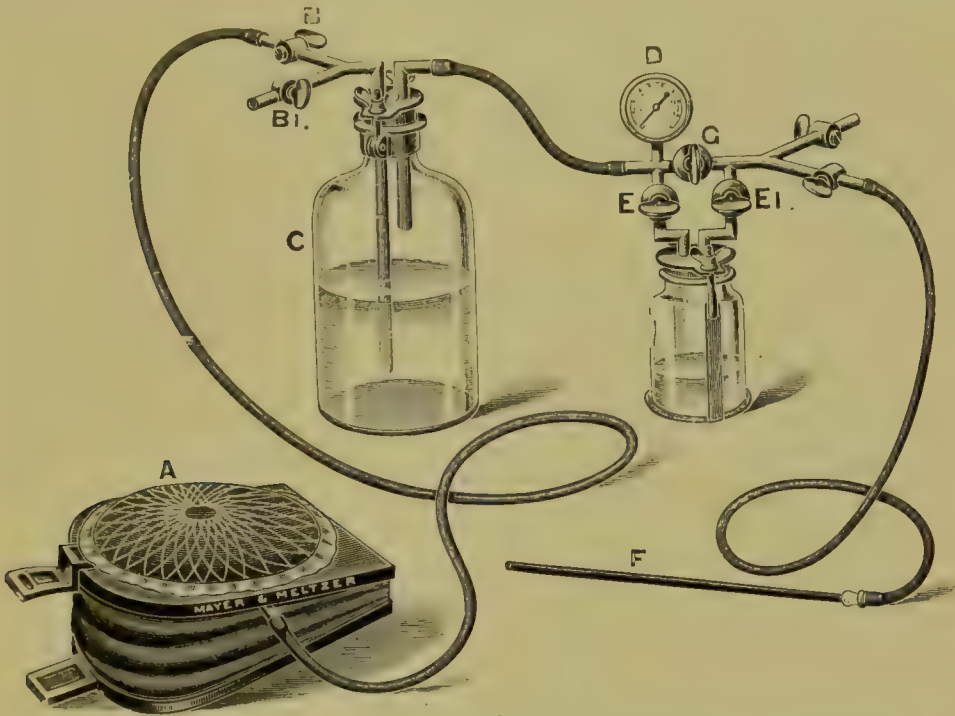

FIG. 204. INTRATRACHEAL ETHER APPARATUS OF BOYLE AND GASK.

13 cm. by 10 mm. A solid mandarin fits inside the tube and can be bent to the requisite curve. The method of introduction is similar to that of intubation, and to facilitate the operation cocaine may be applied to the upper opening of the larynx. The mandarin is withdrawn as soon as the end of the tube has entered the subglottic space. After intubation, gauze plugs should be inserted into the pharynx as with laryngotomy.

The apparatus of Gask and Boyle (Fig. 204) is mainly intended for intrathoracic operations, but is also of service in some operations on the upper air-passages. With this instrument air laden with ether can be pumped into the trachea, and it is claimed that when once the catheter is inserted there is a perfect form of artificial respiration, for the lungs can be aerated at will.

CHAPTER III

OPERATIONS UPON THE TRACHEA

TRACHEOTOMY

THERE is evidence to show that this operation was known to the ancients, and that it has been practised during at least two thousand years, chiefly for the treatment of foreign bodies in the air-passages. From the sixteenth century to the present time it has been frequently performed, and the discovery of diphtheria in 1881 by Bretonneau opened up a new field for the operation.

It is uncertain when tubes were introduced in the after-treatment of tracheotomy, but Dr. George Martin, in 1730, was the first to describe a double tube which allowed of the removal of the inner part for purposes of cleaning. The movable collar was invented by Luer, and the angular tube now generally used is associated with the name of R. W. Parker, to whose research we owe many of the recent improvements in connexion with this operation.

Indications. Obstruction to respiration is the most important, and must be distinguished carefully from the dyspnœa which is due to pulmonary affections, disease of the heart, or organic lesions in other parts of the body. Laryngeal obstruction may be due to—

(i) *Diphtheria*. The extent to which diphtheritic obstruction has to be taken into account is shown by the following table :

TABLE SHOWING THE NUMBER OF CASES ADMITTED TO THE FEVER HOSPITALS OF LONDON (M.A.B.) DURING THE YEARS 1902-12, INCLUSIVE ¹

Year.	<i>All forms of Diphtheria.</i>			<i>Laryngeal Cases.</i>			<i>Tracheotomy Cases.</i>		
	<i>Cases.</i>	<i>Deaths.</i>	<i>Mortality per cent.</i>	<i>Cases.</i>	<i>Deaths.</i>	<i>Mortality per cent.</i>	<i>Cases.</i>	<i>Deaths.</i>	<i>Mortality per cent.</i>
1902	6,839	741	10·8	639	134	20·9	264	86	32·5
1903	5,422	504	9·3	560	102	18·2	223	67	30·0
1904	4,639	464	10·0	659	116	17·6	247	79	32·0
1905	4,224	346	8·2	706	116	16·4	255	72	28·2
1906	4,937	444	9·0	702	127	18·1	275	101	36·7
1907	5,674	544	9·6	981	169	17·2	432	129	29·9
1908	5,247	507	9·6	861	149	17·3	359	101	28·1
1909	4,668	429	9·2	910	154	16·9	368	121	32·9
1910	3,567	281	7·9	668	86	12·9	242	55	22·7
1911	4,730	429	9·0	862	135	15·6	317	95	29·9
1912	4,905	331	6·7				261	64	24·5
Total	54,852	5,020	9·1	7,548	1,288	17·1	3,243	970	29·9

¹ *Metropolitan Asylums Board's Ann. Rep., Med. Supplement, 1902-12.* I am

An examination of the above figures shows that in recent epidemics 14% of the cases developed symptoms of laryngeal affection; that about 43% of these laryngeal cases were treated by tracheotomy (in some cases preceded by intubation); and that the mortality in all the cases of tracheotomy was 29.9%. Tracheotomy in diphtheria, therefore, must still be regarded as a serious operation.



FIG. 205. SKIAGRAM SHOWING AN ANGULAR TRACHEOTOMY TUBE IN THE TRACHEA. H, Body of hyoid; PH, Pharynx; CR, Posterior place of cricoid; L, Larynx; OE, Esophagus; T, Trachea.

The operation is required chiefly during the early years of life, namely, from one to six (see table on p. 390). Although the larynx cannot be inspected in children, it is easy to determine whether mechanical obstruction is present; for inspiration is noisy and accompanied by stridor, the voice is lost or reduced to a whisper, and attempts to cough are frequent. The *alæ nasi* are dilated, the extra muscles of respiration are called into action, indebted to Dr. F. M. Turner for assisting me in the preparation of the tables given on pages 364, 390, 397, and 398.

and laryngeal excursion is seen. On examining the chest, recession is evident; and during inspiration the supraclavicular fossæ, the intercostal spaces, and the epigastrium are all indrawn. The amount of recession depends more upon the muscles of the chest than upon dyspnœa, and is marked in weakly children. When dyspnœa becomes urgent the restlessness increases, and this is an important indication that an operation is required. In very serious cases the face is drawn, livid, or extremely pale; respiration is deficient, and the chest expansion feeble. An examination of the lungs shows the air-entry to be imperfect; the bases are dull to percussion, and all sounds absent. The action of the heart is feeble, rapid, or intermittent; no nourishment can be swallowed. It is always difficult to determine how much of this collapse is due to toxin; but by relieving the obstruction the most distressing feature of the disease is removed, better aeration of the blood is obtained, and the heart is relieved from strain. The operation also drains the trachea, and the amount of poison absorbed is thus diminished. There is abundant evidence to show that the best results are obtained by early operation, especially in young children, in whom the larynx is comparatively small. It should be remembered that dyspnœa is often worse at night, and that at any moment there may be spasm.

(ii) *Infectious diseases*, such as (a) secondary diphtheria, by no means uncommon in the fever hospitals of London: in the five years 1902 to 1906, thirty cases are recorded, with sixteen deaths (53%), a very high mortality; (b) scarlet fever or measles, which provided 118 cases in which tracheotomy was performed, with eighty-seven deaths (74·3% mortality); (c) erysipelas, small-pox, typhoid fever, influenza, and whooping-cough, which occasionally cause dyspnœa, calling for tracheotomy.

(iii) *Acute laryngitis* (other forms) in which œdema supervenes as the result of septic infection, or of the inhalation of steam, boiling water, or irritating chemicals, or as the result of trauma with or without fracture of the cartilages, or in the course of renal or heart disease. Brandy in excess, and certain drugs such as iodide of potassium, may also cause œdema of the larynx, and two cases are recorded by Fournier where death occurred before tracheotomy could be performed, as the result of taking iodides.

For conditions such as these tracheotomy is better than intubation, and, as the swelling may extend into the trachea, the high operation is not advised. Although the operation should not be undertaken until other treatment has been tried, it is well to remember that collapse of the lung, broncho-pneumonia, and complications, are likely to arise when the obstruction is allowed to persist.

(iv) *Syphilis*. In the tertiary stages of either acquired or congenital

syphilis (rare) the larynx may be affected, and in long-standing cases of over ten years, when the mucosa is much thickened, there is a danger of obstruction. Even when energetic antisiphilitic treatment has been advised the disease may become acute. Tracheotomy may be necessary for the relief of (a) œdema, likely to occur suddenly with necrosis, perichondritis, or the breaking down of gummata; (b) fibrous stenosis, which may cause a gradual increase of dyspnœa or become suddenly acute from spasm or œdema (iodides?); (c) adhesions, whether simple bands or webs; or (d) fixation of the vocal folds in the median line, resulting from inflammation of the laryngeal joints or from paralysis of the abductor muscles.

(v) *Tubercle*. This rarely causes true laryngeal obstruction, excepting in those acute cases where subglottic œdema, abscess, or sequestrum is present. Tracheotomy was at one time used in certain cases in order to give complete rest to the larynx, but this has been abandoned as unsatisfactory; it should not be performed unless there is urgent laryngeal obstruction, since 'it has many and grave disadvantages. It materially diminishes the efficiency of the cough, the secretion from the lungs is apt to accumulate in the bronchi and alveoli, and set up miliary tuberculosis. Again, the patient can often ill withstand even this slight operation; his power of speaking is diminished or lost and his mental anxiety is increased. Not rarely, also, the tracheotomy wound becomes infected with tubercle. For these reasons tracheotomy should never be performed in phthisis except for severe dyspnœa' (Lack¹).

(vi) *Certain nervous diseases*, such as abductor paralysis. Urgent dyspnœa may occur in (a) advanced bilateral abductor paralysis, or (b) unilateral abductor paralysis associated with pressure upon the trachea by tumours. In the bilateral form it is difficult to determine when to operate; but the danger of suffocation, increased during the night, makes it necessary to overrule the objections of the patient. Tracheotomy (or intubation) may be performed merely as a temporary relief where the paralysis results from diphtheria, syphilis, toxic neuritis, &c.; in more serious cases the tube must be worn permanently, unless total recurrent paralysis supervenes (as it may do, though rarely in tabes) accompanied by cadaveric position of the cords and the restoration of free breathing. This latter condition can be induced by total division of both recurrent nerves, but the operation, which has been performed on one or two occasions, has not been attended with satisfactory results. In cases of long duration the tube may be plugged during the day, or a valve may be added to the canula, so that the patient can speak by expiration through the larynx.

¹ Cheyne and Burghard, *Manual of Surg. Treat.*, 1901, Pt. v, p. 449.

(vii) *Tracheal compression* by tumours of the neck or mediastinum, of the thyreoid or thymus, or by aneurysm, or by tuberculous bronchial glands. In these conditions inspiration and expiration are equally affected, and, if the obstruction is low down, a long canula (such as König's, Kocher's, or Salzer's) will be required in order to relieve the dyspnœa. The pressure of such tubes may cause ulceration of the wall of the trachea, and hæmorrhage may occur. This danger is especially to be feared when an aortic aneurysm presses upon the trachea (see p. 389).

Tracheotomy should, therefore, be reserved for extreme cases, where it is impossible to remove the cause of the obstruction: on the other hand, dyspnœa caused by tumours of the neck which are removable (e.g. thyreoid tumours) should be relieved by radical operation without tracheotomy.

(viii) *Congenital laryngeal stridor*, glottic spasm, laryngismus stridulus, epilepsy, congenital webs and diseases of the crico-arytænoid joint such as ankylosis (true or false) or luxation. In these cases tracheotomy is rarely necessary, but when the operation is advisably undertaken the dyspnœa may require a permanent tracheotomy tube or prolonged intubation unless a radical removal of the disease can be effected.

(ix) *Cut-throat*. Tracheotomy is advised as a preliminary to further plastic operations in all cases where any part of the air-passages has been opened, in order to avoid the danger of suffocation and to prevent hæmorrhage into the trachea.

(x) *Fracture* of either the hyoid, thyreoid, or cricoid cartilage, that of the thyreoid being the most common, and of the cricoid the most serious. These fractures are always associated with hæmorrhage and œdema of the mucous membrane, sometimes with emphysema; and the swelling thus caused within the larynx may be so great that tracheotomy or laryngotomy becomes urgently necessary for the relief of dyspnœa. Theoretically it is advisable to expose the fracture, so that it may be sutured or wired in its proper position, but, even in those instances where this is attempted, it is advisable to retain the tracheotomy tube for a few days until all swelling has subsided.

(xi) *Sudden dyspnœa during surgical operation*, due to—

(a) Mechanical obstruction to respiration, such as is caused by impaction of foreign bodies within the larynx (tooth-plates, teeth, blood, pus, vomited food, &c.), by faulty position of the head or falling backwards of the tongue, by a swollen condition of the larynx, by tumours or abscesses (retropharyngeal) which obstruct the air-way, by cicatricial contraction of the pharynx or larynx, by paralysis of the vocal cords, or by spasm of the muscles of the jaws so often associated with a similar

condition of the glottis and auxiliary muscles of respiration. In a case reported by Boyle, a well-nourished muscular man was anæsthetized for the operation of internal urethrotomy; considerable difficulty was encountered with his breathing, and only towards the end of the operation was it discovered that he had well-marked stenosis of the upper opening of the larynx.

The entrance into the larynx of vomited food or blood is certainly dangerous, and may occur during the simplest operations even when properly performed, as, for instance, during removal of tonsils or adenoids. It is more likely to occur if the patient has not been prepared for an anæsthetic, or if the latter be badly administered, if the laryngeal reflex be lost, if the patient be in a bad position or suddenly moves, or if the surgeon allows too much blood to collect in the pharynx.

(b) Failure of respiration from an overdose of chloroform or other anæsthetic. To remedy such conditions it is essential that the air should be expelled from the chest as rapidly as possible. Artificial respiration can only be successful when the air passes freely both into and out of the lungs: in rare instances there may be so much difficulty in maintaining a free passage that tracheotomy should be performed.

(xii) *Multiple papillomata of the larynx.* Here tracheotomy is required for the relief of dyspnœa and as a preliminary to other operations. It has also been suggested as a method of curing the papillomata by giving rest to the larynx. After the performance of tracheotomy the congestion is relieved and the growths decrease in size; in some cases they completely disappear, but the treatment is uncertain and not to be recommended (see p. 330).

(xiii) *Malignant disease of the pharynx or larynx which is too advanced for other forms of treatment.* Palliative tracheotomy may be employed in order to relieve dyspnœa or as a means of giving rest to the larynx. It is most commonly used for cases of extrinsic carcinoma of the larynx: thus C. Jackson reported twenty-nine such cases, in twenty-one of which he advised palliative tracheotomy and in only eight laryngectomy. Of the former, tracheotomy was actually performed in nine, but none of the patients lived for more than thirteen months. It seems doubtful whether tracheotomy has any marked effect in retarding the course of malignant disease, though it sometimes gives relief.

(xiv) *Foreign bodies in the air-passages.* It makes no difference what views are held as to the advisability of tracheotomy in the treatment of these cases. The fact remains that the first essential is the safety of the patient, and, if the dyspnœa is urgent, relief must be afforded. When a foreign substance has been inhaled the surgeon must always be prepared for tracheotomy, and it is not advisable for him

to leave the patient, even for a short interval, without proper supervision. In addition, the operation has been advocated as the proper treatment for all cases of foreign bodies in the lower air-passages: nevertheless, removal by Killian's method gives far better results (see p. 414).

(xv) *As a preliminary to operations upon the upper air-passages* tracheotomy is rarely necessary, its place having been taken by infra-thyroid laryngotomy and intubation methods: it is, however, often performed before undertaking the larger operations upon the larynx (see p. 335).

Anatomy. The length of the trachea of an adult is about $4\frac{1}{2}$ inches, of which $2\frac{1}{2}$ inches lie above the level of the sternum; the cervical portion, which consists of eight or more rings, extends from the cricoid cartilage above to the suprasternal notch below. In order to determine the upper limit of the trachea it is advisable to palpate the following structures, which lie in the middle line, from above downwards: namely, the hyoid bone with its greater cornua, the thyroid cartilage which forms the greatest prominence on the front of the neck, and the cricoid cartilage; in this manner it is possible to detect whether there is any deflexion of the trachea from the median line as the result of a tumour lying in one side of the neck.

The anterior border of the sterno-mastoid muscle on each side is also an important landmark; the two muscles approach each other as they descend to their attachments to the sterno-clavicular joints, thus forming an angle the position of which corresponds to the notch in the manubrium sterni. By drawing a line transversely across the cricoid cartilage to the anterior borders of the sterno-mastoid muscles, a triangular space is marked off which may be described as the *tracheotomy triangle* (Fig. 200).

Beneath the skin and superficial fascia lie the two anterior jugular veins; these run from above downwards, to communicate with a branch which crosses the median line of the neck, commonly in the lower part of the tracheotomy triangle, and there is an interval between them which is, in most cases, sufficiently large to prevent their being injured by a central incision. The pretracheal muscles, namely, the sterno-hyoids and sterno-thyroids, are closer together; but the interval can be recognized by the greater thickness of the deep fascia which passes between them. When the latter is incised, these muscles can be separated, and the trachea is exposed, together with the structures that lie on its anterior aspect. These are the following:—

(a) *The isthmus of the thyroid gland*, which varies greatly in size. It may be either a thin band with few vessels of importance, covering

the second, third, and fourth tracheal rings ; or hypertrophied and vascular, extending higher in the neck even to the front of the cricoid or thyroid cartilage. This condition also results when a pyramidal lobe is present.



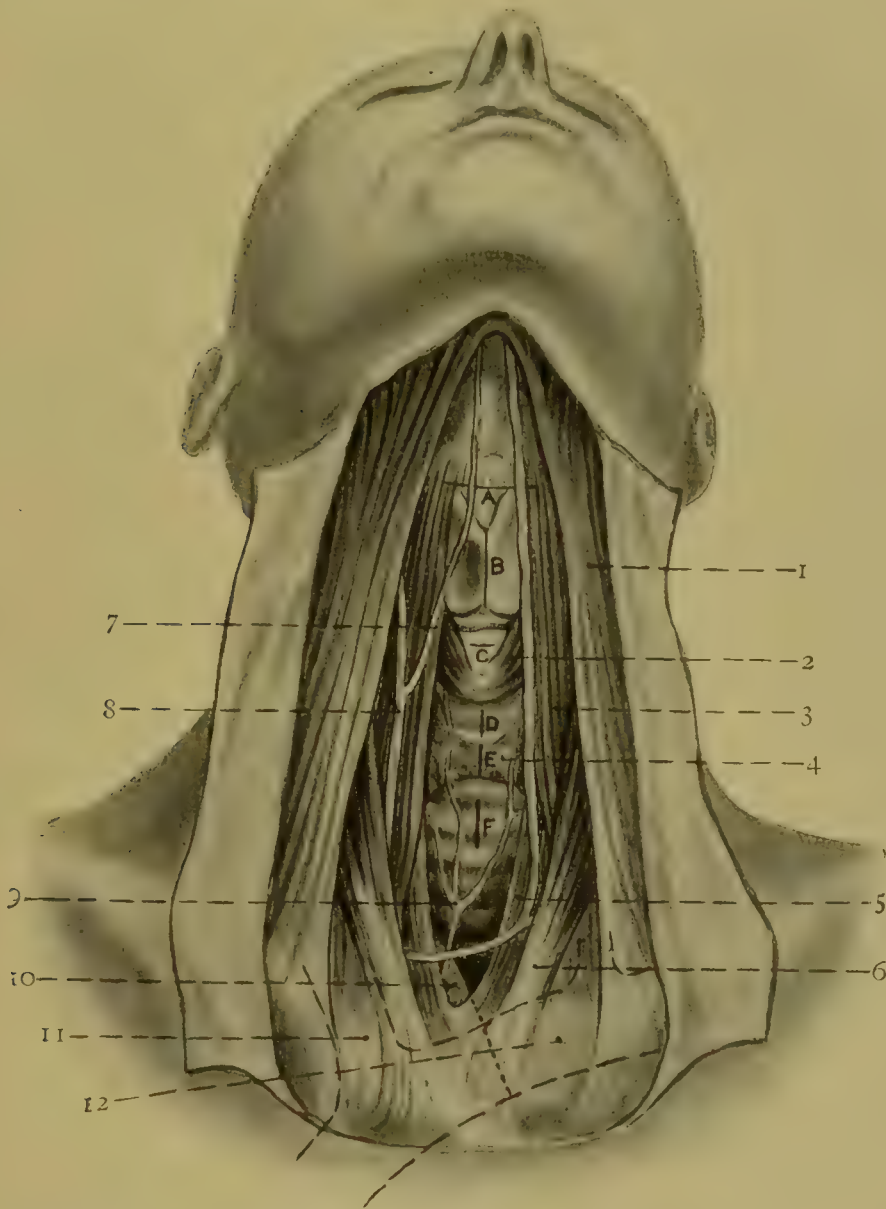

FIG. 206. ANATOMY OF THE LARYNX AND TRACHEA AND THE POSITION OF INCISIONS FOR THE OPERATIONS IN THIS REGION. A, Subhyoid pharyngotomy ; B, Thyrotomy ; C, Infrathyroid laryngotomy ; D, 'High' tracheotomy ; E, 'Median' tracheotomy ; F, 'Low' tracheotomy ; 1, Platysma ; 2, Crico-thyroid muscle ; 3, Sterno-hyoid muscle ; 4, Isthmus of thyroid gland ; 5, Sterno-thyroid muscle ; 6, Sterno-mastoid muscle ; 7, Crico-thyroid artery ; 8, Anterior jugular vein ; 9, Inferior thyroid vein ; 10, Innominate artery ; 11, Right innominate vein ; 12, Left innominate vein.

(b) *The pretracheal fascia*, which encloses the isthmus of the thyroid gland and, when traced upwards, finds attachment to the anterior aspect of the cricoid cartilage, thus forming the suspensory ligament of the isthmus. Passing downwards it covers the anterior surface of the trachea, and, though somewhat indefinite, can easily be traced behind the sternum as far as the pericardium, with which it blends. This is a point of great practical importance in determining the extension of inflammation into the mediastinum.

(c) *Veins*. Small transverse branches of the superior thyroid veins run upon the upper border of the isthmus between the layers of the fascia which surround this structure. The inferior thyroid veins, larger in size, run from the lower border of the isthmus vertically downwards in front of the trachea to communicate with the left innominate; in their upper part they may consist of several small veins which join together to form two main branches, of which the left may lie directly in the middle line; small communicating branches of these veins run transversely across the lower border of the isthmus. The left innominate vein crosses the front of the trachea somewhat obliquely, and may lie at least half an inch above the jugular (suprasternal) notch.

(d) *Arteries*. The crico-thyroid artery runs transversely across the crico-thyroid space, being placed in front of the suspensory ligament, and gives off numerous branches, which enter and supply the interior of the larynx, as well as small descending branches which run to the isthmus of the thyroid gland. A small branch of the inferior thyroid artery is also constantly found behind the isthmus, and in rare instances a thyroidea ima branch of the innominate, varying greatly in size, may pass upwards in front of the trachea.

In young children the same relations are found, but with certain differences. Owing to the larynx being relatively high in the early years of life, the length of the cervical portion of the trachea is almost 2 inches when the head is extended, and the bifurcation is considerably higher than in the adult; further, the trachea is more movable and is smaller in diameter. The laryngeal cartilages are difficult to distinguish, but a mass composed of the thyroid and cricoid cartilages can always be felt, and its position determined by careful inspection. It is very important to remember that, even when the head is extended, the cricoid cartilage lies rather less than 2 inches above the upper margin of the sternum. In very young children it is common to find two transverse creases in the skin, of which the upper usually lies over the upper border of the thyroid and the lower over the cricoid cartilage. The lower crease thus assists in determining the upper limit of the trachea.

The anterior jugular veins in young children are comparatively large; the infrahyoid muscles are less defined and more difficult to recognize; and the isthmus of the thyroid gland is very broad, appears to be part of the lateral lobes, and occupies a higher position in the neck, often passing in front of the crico-tracheal membrane as well as the first and second tracheal rings. The inferior thyroid veins are larger, more numerous, and more difficult to separate; the left innominate vein is somewhat higher in the neck; the thymus gland, which gradually decreases in size with the increase of age, may extend into the neck, in front of the trachea, and may even reach as high as the isthmus of the thyroid; the fasciæ are softer and less definite, and the fascia which covers the trachea is easily stripped from its surface.

TRACHEOTOMY IN DIPHTHERIA

Operation. As local anæsthetics are of little practical value in the case of children, the surgeon must decide whether a general anæsthetic shall be used; for any nervousness on his part increases the danger of death upon the table. A general anæsthetic is not necessary, but undoubtedly has certain advantages: the operation is easier and can be performed more rapidly; the patient is more likely to fall asleep; and any vomiting that occurs is beneficial rather than harmful. On the other hand, children suffering from diphtheria are apt to die suddenly under chloroform; and it should never be administered when there is any sign of heart failure, when obstruction is very marked, when cyanosis is present, or when the patient is prostrate. The danger has probably been exaggerated, and depends more upon the experience of the anæsthetist than upon the actual disease; in my opinion it is, as a rule, safer to employ a small quantity of chloroform, which should be given on the operating table after everything has been prepared. The child should be allowed to choose its own position, generally curled up on one side, and the administration must be slow. By observing these precautions it usually happens that the child becomes quiet, and that with the loss of consciousness the breathing improves; the child can then be placed in the proper position, and the more difficult part of the operation can be completed before restlessness returns.

The instruments required are: a small scalpel, scissors, two dissecting forceps, three or more fine-pointed pressure forceps, two double hook retractors, one blunt hook, an aneurysm needle, and a suitable dilator for the wound; some form of aspiration apparatus may also, in rare instances, be necessary (Fig. 217). Three or four tracheotomy tubes such as described by Parker, and a small tube containing sterilized catgut, which is eminently suitable for the tying of vessels, and for that

purpose preferable to silk, should also be in readiness. All the instruments should be kept together in a metal case, as well for private as for hospital practice, so as to be ready in case of emergency. They should be boiled for at least twenty minutes both before and after each operation, and should be laid out separately upon a dry sterilized towel in the position selected by the surgeon.

Tracheotomy tubes may be made of silver, rubber, vulcanite, celluloid, or a gum-elastic material, but most surgeons prefer a silver tube in the early stages of treatment. An angular form should be used, for 'with the ordinary quarter-circle tube, the lower extremity tends to impinge

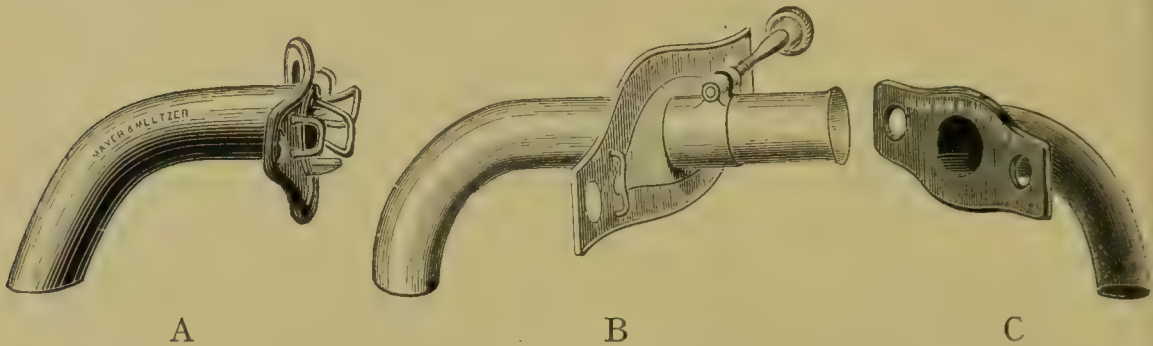

FIG. 207. TUBES FOR TRACHEOTOMY. A, Parker's; B, Durham's; C, Baker's rubber tube.

on the anterior wall of the trachea, and this is attended with many inconveniences and even with grave risks' (Parker¹). A movable shield is equally important, and this should be flush with the neck in order to avoid the possibility of its being removed by the patient. Further, the tube should consist of two parts—an outer tube to which the shield is attached, and an inner tube which projects slightly beyond the outer and can be removed for purposes of cleaning. To encourage breathing through the larynx, a window may be added in the upper part of the tubes. Parker's tube, which meets all the above requirements, is the one most commonly used in England. When longer tubes are necessary, either Durham's or Stewart's is recommended: in these, the position of the shield can be altered, and the length of the tube arranged, to suit the patient. In cases of long duration the use of rubber tubes such as Marrant Baker's is indicated. An introducer is rarely necessary except for rubber or long tubes. As taper and bivalve tubes are liable to injure the trachea, their use is not advised. The tube chosen should fit loosely, and should project far enough into the trachea to be secure from slipping out during coughing or struggling. Short tubes are preferable, and

¹ *Tracheotomy in Laryngeal Diphtheria*, 2nd ed., p. 42.

the wider the tube the easier the breathing and the better the drainage. The approximate diameter of the trachea varies at different ages, and the size of tube suitable in each case varies chiefly according to the trachea, but partly also according to the fatness of the neck. The accompanying table indicates the appropriate dimensions.

TABLE SHOWING SIZE OF TRACHEA AND OF TUBE REQUIRED AT DIFFERENT AGES.

Age.	Approximate diameter of trachea.	Approximate diameter of tube.	Number of tube.	
			Parker's.	Durham's.
6 months	4 mm.	4 mm.	16	—
1½–2 years	6–8 mm.	7 mm.	20	1
2–4 years	8–10 mm.	8 mm.	24	2
4–10 years	10–12 mm.	9 mm.	28	3
10–20 years	12–19 mm.	10 mm.	30	4

Tracheotomy, even under favourable circumstances, is attended by *many difficulties*; the urgency of the case, the restlessness of the patient, the movements of the larynx, the frequent absence of a proper operating table and equipment, the importance of a good light, of sensible assistants, of a trained nurse, and, above all, of a calm disposition, make this one of the most anxious and difficult operations in surgery, yet there is no medical man who may not be called upon to perform it.

It is important to make the best possible preparations. A table of suitable height can usually be improvised and placed in a good light. If the operation be at night, gas lamps or candles can be used, and the illuminant should be placed in a definite position rather than held by the parents. The child should be wrapped in a large towel in order to control the movements of the arms, body, and legs, and should then be placed upon the table; it is advisable to leave him in ignorance of the operation, whatever his age, until the last moment. The skin of the neck should be rapidly washed or sponged with ether, and the head extended over a small pillow or rolled towel. The operation must never be commenced until the proper position is obtained; on the other hand, extension of the head should not be too great for fear of increasing the dyspnoea. Three assistants are preferred—one to hold the head firmly in the middle line so that the point of the chin is exactly in line with the jugular notch (this is probably the anæsthetist), a second to hold the body at the opposite end of the table, and a third to assist the surgeon with sponges or retractors. It should be the duty of the last named to prevent any membrane or pus from being coughed over the principals after the trachea has been opened.

There are four varieties of the operation, viz. :

1. *Crico-tracheotomy* (with division of the cricoid cartilage).
2. *High tracheotomy* (involving section of the trachea above the isthmus of the thyroid gland).
3. *Low tracheotomy* (section of trachea below the isthmus of the thyroid gland).
4. *Median tracheotomy* (section of trachea through the isthmus of the thyroid gland).

Crico-tracheotomy is an easy operation owing to the superficial position of this portion of the air-passage, but is inadvisable for the following reasons :—

(1) The larynx being narrower than the trachea, a smaller tube is required ; (2) the swelling of the mucosa often extends downwards and causes constriction of this region ; (3) the tube is not well tolerated ; (4) pressure ulcers, necrosis of the cricoid, and granulations are frequent complications ; and (5) retained tube is more common than with other operations, this really being the most important consideration. The comparative value of the remaining operations is largely a matter of opinion.

It is not uncommonly stated that tracheotomy is better done by touch than by sight : the object to be achieved is to find the trachea, and there are two methods of doing this. The first is the *deliberate method*, suitable for patients in good condition when there is no urgent dyspnoea ; it can be performed entirely by sight, and the greater the experience of the surgeon the fewer his difficulties. In such cases skilful technique is of far greater value than haste. The high operation is preferred, because the trachea is more superficial, less movable, and easier to find ; it has less complicated relations, the blood-vessels are less numerous, the fasciæ are not so loose, the tube is easier to fit and unlikely to slip out, healing of the wound is more rapid, and complications seldom occur. In cases where the isthmus is very broad or highly placed, so that the upper parts of the trachea and cricoid are covered, a median operation is recommended. Low tracheotomy is rarely necessary.

The second is the *rapid method*, to be applied in cases of emergency. Turner, of the South Eastern Hospital, strongly advocates such an operation without an anæsthetic. The incision made is from $\frac{1}{2}$ — $\frac{5}{8}$ of an inch in length, this being repeated without attention to the bleeding until the trachea is reached. The latter is opened in the usual manner. The tip of the finger is placed in the wound in order to control the hæmorrhage, and as a guide to the dilators. When these have been introduced, the child is at once drawn beyond the end of the table so that the head hangs downwards. The bleeding usually ceases in a few moments, though in

some cases the tube is inserted to control it. The advantages claimed for this method are that the operation is quicker, and that no distinction between 'high' and 'low' is required. The wound is smaller, there is less danger of sepsis, and the eventual scar is hardly visible; no hooks or retractors are used, so that the trachea cannot be displaced. If the wound be in the middle line it is impossible to miss the trachea. This operation is performed entirely by touch, and the bleeding is not considered. Its adoption may be necessary to save the patient's life, but in the hands of an inexperienced surgeon the operation is attended with great difficulties.

High tracheotomy. The incision must be exactly in the middle line; this can be accomplished easily if the surgeon keeps in mind two important landmarks, namely, the point of the chin, and the jugular notch. To determine the upper end of the incision, a point is chosen midway between the anterior borders of the sterno-mastoid muscles at the level of the cricoid cartilage. The thyroid cartilages being steadied between the fingers and thumb of the left hand, a bold incision is made from the upper point, $1\frac{1}{2}$ inches in length, extending in a young child almost to the jugular notch. A long incision is generally preferable, and, when the neck is fat, should commence over the middle of the thyroid cartilage. The skin and superficial fascia are divided between the two anterior jugular veins and any bleeding is controlled. The incision is repeated so as to divide the deep fascia lying between the sterno-hyoid muscles close to one another in the upper part of the incision, and these are separated with the knife. It is now advisable to pause and to seize the bleeding-points, allowing the pressure forceps to fall on both sides of the wound to act as retractors. The infrahyoid muscles are separated by at least an inch, and, if retractors are necessary, care must be taken that the muscles alone are included and that the retraction is equal on the two sides. If there has been no 'tailing' of the wound the following structures are then exposed from above downwards: the lower border of the thyroid cartilage, and the front of the cricoid, both easily seen or felt; and a vascular mass, namely, the isthmus of the thyroid gland, covered by fascia and completely concealing the trachea. The landmark that is required at this stage is the cricoid arch; this should be found, and a small transverse incision should be made along its lower border to divide the suspensory ligament; the handle of the scalpel or a blunt hook is introduced beneath the pretracheal fascia, and the isthmus dragged downwards into the lower portion of the wound, an operation which can be accomplished easily if done without hesitation. The upper rings of the trachea are now exposed; and, unless the superficial veins have been divided, there should be no bleeding. The trachea

should not be opened until it has been exposed completely and all bleeding has been arrested. It is unnecessary to ligature the vessels at this stage unless the forceps have been so placed as to interfere with the part of the trachea chosen for section, or an artery of considerable size is encountered ; in the latter instance there is a danger of subsequent hæmorrhage if the ligature is applied close to the tube. While the trachea is being opened, it is necessary to overcome the movements of the larynx by grasping the cricoid with the finger and thumb of the left hand. The scalpel should be gently stabbed into the middle of the trachea to ensure puncturing the mucous membrane as well as the outer wall, and the opening should be quickly enlarged in an upward direction until three rings have been divided, preferably the first, second, and third. It is imperative that this incision should be in the median line, should not be too small, and should only pass through the anterior tracheal wall ; if force be used there is danger of puncturing the œsophagus, or even of striking the bodies of the vertebræ.

At the moment when the trachea is opened there is a sudden rush of air out of the lungs. This is reassuring to the surgeon, and at this point the dilator should be introduced and the anæsthetic abandoned. Temporary cessation of breathing is common after the first inspiration, but the great improvement in colour shows that there is no cause for alarm ; with the return of consciousness the child begins to cough, and this has two results, partly clearing the tubes of mucus, pus, or membrane, and partly promoting deeper inspiration and better expansion of the lungs. Cyanosis is thus speedily removed, unless membrane is abundant ; and even where this is the case it is advisable to encourage coughing in order to dislodge the membrane, which can be grasped with forceps or caught with a sponge as it appears in the wound. The use of a feather or a soft rubber catheter for irritation of the trachea to promote coughing should be abandoned, as such instruments often displace the membrane downwards. As soon as breathing is regular and the cough allayed, the vessels can be ligatured.

A tube of suitable size having next been selected, the opening in the trachea is widely dilated and the point of the canula quickly inserted into position, the outer tube alone being used, with tapes for tying attached. Unless the tube ‘sits’ well without tilting, different sizes should be tried until the breathing becomes easy, a sure sign that the lower opening of the canula is pointing in the right direction. The tapes are tied firmly on the right side of the neck, after which the inner tube is introduced and fixed in position.

The wound remains to be treated. Various methods have been recommended to guard against infection : the use of antiseptic watery

solutions, such as perchloride of mercury, chloride of zinc, carbolic acid, and perchloride of iron, is dangerous; insufflation of powders, on the other hand, such as orthoform, aristol, and the like, is certainly effective in keeping the wound clean, and is better than the employment of an oil emulsion; suturing the wound is unnecessary and is not recommended. A dry antiseptic gauze is applied to the wound and kept in position by the pressure of the shield. Lastly, a thin covering of gauze is placed over the front of the neck, and the patient returned to bed.

Low tracheotomy. The incision should be rather longer than in the 'high' operation and should reach almost to the jugular notch. The fasciæ, anterior jugular veins, and infrahyoid muscles are treated as before, and there must be no 'tailing' of the wound. The landmark required is the isthmus of the thyroid gland, and its lower border must be determined and dragged upwards by a blunt hook. It is important to remember that the lower part of the trachea lies deeper in the neck and is more difficult to expose owing to the blood-vessels that lie anterior to it; the thymus gland, also, may extend upwards and require to be retracted. Whereas in high tracheotomy practically the whole operation is best done by clean cutting, in the lower operation this is more dangerous, and the deep dissection must be performed partly with forceps or blunt director; if an artery be divided or venous bleeding occurs, it should be controlled immediately. No attempt should be made to perform this operation rapidly owing to the relations of the parts; nor should the trachea be opened before its rings are exposed thoroughly, as complications may arise after imperfect division of the pretracheal fascia. In the opening of the trachea and the further stages, the operation is similar to high tracheotomy.

Median tracheotomy. The child being placed in the required position as before, an incision is made, from the lower border of the thyroid cartilage almost to the sternum, through the skin and superficial fascia. With a series of cuts, exactly in the line of the original incision, the fascia lying between the pretracheal muscles is divided; the bleeding-points are seized with pressure forceps, and retractors are introduced to expose the isthmus. The isthmus itself is treated in one of two ways: in urgent cases it is boldly divided by one or two cuts of the knife; but if time can be spared, a threaded aneurysm needle may be passed under it, first on one side and then on the other, after which the needle is withdrawn, and the two ligatures can be tied so as to leave between them a space of one-third of an inch in which a cut can be made without hæmorrhage. The tracheal rings are thus exposed and can be divided as before.

Accidents. The accidents that occur are less numerous than might be expected when it is considered how often this operation is

performed by those who are quite unpractised in surgery ; many of them are the direct result of inexperience or arise because the operator becomes confused. If the patient be in a bad position, or if a wrong incision be made, the trachea is difficult to find, and it is better to expose the thyroid cartilage and prolong the incision downwards until the windpipe has been discovered.

Hæmorrhage, however, is the chief difficulty, and is sometimes unavoidable ; it may be arterial or venous. The arteries of this region are generally small, being branches of the superior or inferior thyroids, and this accounts for the fact that severe arterial bleeding is rare. Nevertheless, the smaller vessels may at times be very troublesome : for instance, the crico-thyroid artery or one of its branches may be divided, in which case the cut ends will retract and will be difficult to seize ; and if the trachea has been opened, blood may continue to enter in sufficient quantity to cause troublesome coughing. Abnormal arteries, such as the thyroidea ima, are not of great practical importance.

Venous hæmorrhage is far more common, and, taking into account the anatomical relations of the veins, and their great size (increased by cyanosis) in children, it seems remarkable that bleeding is so seldom fatal ; in desperate cases a very small amount of blood is sufficient to cause suffocation. Venous bleeding will stop only when respiration becomes free, and this is not possible so long as blood is being sucked into the air-passages. Every effort should be made, therefore, to prevent blood from passing into the trachea, either by hanging the head over the end of the table as soon as the dilators have been introduced, or by introducing a canula against which the walls of the trachea can be compressed.

Failure to breathe, after an opening has been made, is due to either obstruction or collapse, and requires rapid treatment. The trachea must be widely dilated, and forceps used to remove any membrane which presents itself in the wound ; the assistant must then slowly compress the ribs two or three times to empty the chest and encourage respiration. If consciousness returns, the patient begins to cough and mucus or membrane is expelled from the air-passages. On the other hand, it is useless to continue artificial respiration if the obstruction is not relieved ; aspiration must be employed if special instruments are at hand. The fact that a number of surgeons have lost their lives as the result of sucking through a catheter in the attempt to save the child is sufficient to condemn this practice ; but good results have been obtained by passing a catheter low down into the trachea and blowing through it with a syringe or even with the mouth. As soon as the trachea has been emptied by one of these methods, artificial respiration

should be continued, and collapse treated by injections of strychnine, brandy, or ether. No attempt should be made to introduce a canula until the breathing is restored. As Turner remarks: 'Heart failure during operation generally recovers with artificial respiration, and twelve hours later the condition is indistinguishable from that of a case who has not so closely approached death. The real remedy against such an accident is never to postpone operation until the heart is exhausted.'

After-treatment. Although this is a subject which has produced a great deal of discussion, there is a widespread impression among the younger members of the profession that it is of little importance. Much has been said about the dangers of interference, and any suggestion put forward has been criticized by those who have had large experience, with the result that confusion is prevalent. As a matter of fact, the subject is one of the greatest importance, for there is no operation in surgery in which the after-treatment can be neglected. Care should be exercised in choosing a nurse who has special knowledge of children and of the after-treatment of tracheotomy. Great discretion is required in the management of such cases, and there is little doubt that harm may result where too much attention is shown. At many of the hospitals a special nurse is appointed for attendance on the more desperate cases only. The main duty of the nurse is to watch the child, for any difficulty in breathing requires immediate attention. It is necessary that she should understand the proper management of the tube; she must see that the inner tube never becomes clogged, and if the tube slips out of the trachea it must be reintroduced or a dilator inserted; she must also be responsible for the feeding of the child. The difficulties that arise during the first few days after operation call for much tact and experience.

It is unnecessary to enter here into the discussion about food, stimulants, or general treatment, except to point out that swallowing may be very difficult. The food must be nourishing, fluid being in most cases preferred; occasional sips of water should be administered to find out whether coughing is produced, in which case nasal feeding can be advised without hesitation. A short rubber catheter should be passed through the nose at regular intervals according to the nature of the case. As a general rule a small quantity of nourishment should be given every two hours, studying, as far as possible, the likes and dislikes of the patient. By the observance of these principles the child soon becomes tolerant, and proper nourishment can be administered, thus removing one of the great difficulties of after-treatment.

The atmosphere of the room. The value of steam for producing warmth and moisture is undoubted; the amount required depends on the case. The main object to be kept in view is to encourage secretion

from the mucous membranes, and so to prevent the formation of crusts. When secretion is scanty a large amount of moisture is required, and vice versa; also, when much pus is present, extra moisture is of value to prevent it from becoming dried and to allow it to be expectorated. The value of disinfectants is doubtful, but on general principles it may be said that the more septic the secretion, the greater the indication for their use: tincture of benzoin, oil of eucalyptus, and thymol act as sedatives; carbolic acid, creosote, and numerous other drugs are useful disinfectants; soda and potash, recommended by R. W. Parker, tend to liquefy the exudations. Steam, however, is more important than all these, and should be advised as being likely to encourage the quicker healing of the wound: even in catarrhal conditions improvement is more rapid when this practice is adhered to.

The most important point in the after-treatment, however, as far as the surgeon is concerned, is to prevent recurrence of the obstruction. Obstruction is most often due to the blocking of the inner tube by secretions, a condition easy to recognize from the symptoms which are produced. The inner tube should be removed, thoroughly cleaned, and reintroduced. This usually suffices to allow the child a period of quiet breathing, and sleep may be obtained. To keep the tube free it is very necessary to repeat the removal at regular intervals. In those cases where the secretion is tenacious, the tube constantly becomes blocked, but it is better to remove it again than to allow a feather to be passed. Nothing is gained by attempting to hurry the separation of crusts, and the passage of a feather tends to force downward far more than can be extracted, and so to increase the danger of broncho-pneumonia. If dyspnoea continues after removal of the inner tube, a spray should be used, or a small amount of fluid should be dropped into the trachea to moisten the secretions.

Changing the outer tube rarely presents any difficulty because the tissues of the neck soon become matted together, a funnel being thus produced along which the canula is introduced with ease. A new tube should be prepared before removal of the old, and dilators should be at hand for use if the child is frightened, struggles, or coughs; the canula should be introduced quickly and without hesitation, sufficient force being employed to overcome any obstruction. Unless the original opening in the trachea was too small, it should be possible to introduce a tube equal in size to that which was removed. Frequent changing of the outer tube should be avoided.

The time for removing the outer tube. In every case of diphtheria there is a certain amount of catarrh, with swelling of the mucosa, increased secretion, and some difficulty of breathing. In addition, the

habit of breathing through a canula is difficult to alter ; the child shows an aversion to breathing through the natural air-passages, and is often frightened or bad-tempered. As soon as the secretion becomes small in amount and serous rather than purulent in consistence, an attempt should be made to discard the tube : the canula should not be retained a day longer than is necessary, the usual period varying from five to fifteen days. Various methods may be adopted :

1. If the outer tube be provided with a window, the tip of the finger can be placed on the opening to compel the child to breathe through the larynx ; breathing may be difficult, but by this means an indication can be obtained as to whether it is advisable to persist.

2. If the above method be successful, the tube may be removed. A small pad of gauze is placed over the wound and the child further encouraged to breathe through the larynx. Expiration is generally easier than inspiration, and older children should be encouraged to blow out a candle or to sound a whistle, this process being continued so long as the child can endure it, but not to the stage of exhaustion. It is often possible to remove the tube at the first attempt.

3. The canula may be plugged with a cork which the nurse removes when necessary : it is often possible to replace the plug while the child is asleep without his becoming conscious of the fact, thus showing that the dyspnœa is largely mental.

4. In some children breathing is easy so long as the tube is simply plugged and is not removed ; in such cases the canula can be replaced by a shield and a plug which does not pass into the trachea. This may completely deceive the child.

5. The silver tube can be changed for one of rubber, and this can be shortened daily until nothing remains but the shield.

If these various methods have been tried with no success it is probable that the case is abnormal, but before this can be conceded it is necessary to repeat that, in the large majority of cases, the difficulty of removing the tube is due not so much to definite stenosis of the larynx as to the bad habit acquired by the patient.

Complications arising after tracheotomy and preventing removal of the tube :

1. *Wound infection.* This rarely occurs at the present time, and diphtheritic wounds are seldom seen. Some inflammation of the wound is natural under the conditions, and may be associated with œdema of the surrounding tissues ; this generally yields to antiseptic treatment in a few days. In very weakly children suffering from a virulent form of disease the healing of the wound may be slow, and septic conditions are apt to arise ending in cellulitis of the neck or even typical erysipelas.

Owing to the disposition of the fasciæ there is a tendency for the infection to spread in a downward direction, and for mediastinal inflammation or suppuration to occur: this appears to be more common after low tracheotomy. The prognosis in such cases is not good, and every endeavour should be made to prevent the possibility of their occurrence by absolute cleanliness at the operation and by suitable after-treatment of the wounds.



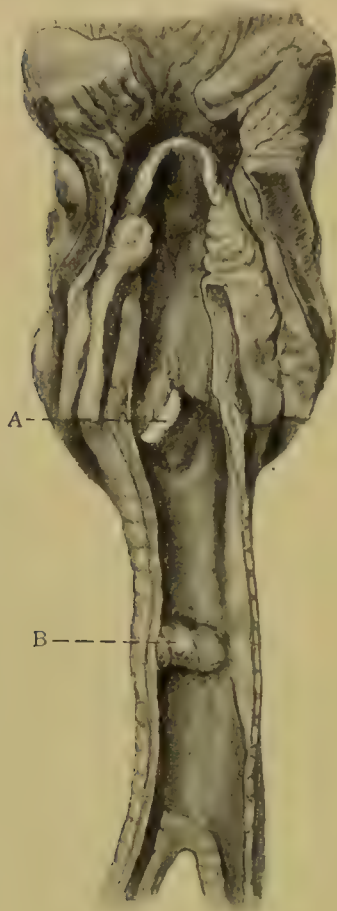

FIG. 208. TRACHEA SHOWING ULCERATION CAUSED BY A BADLY-FITTING TUBE. A, Tracheotomy opening; B, Ulcer caused by the end of the tube. (From *Specimen No. 1659a in the Museum of St. Bartholomew's Hospital.*)

healing of such ulcers is very slow, and granulations are apt to form resulting in obstruction and preventing removal of the tube. In later stages contraction of fibrous tissue causes stenosis; this is more common in the neighbourhood of the cricoid, especially when the latter has been divided at the time of the operation.

2. *Septic conditions* of the trachea are less common since the introduction of antitoxin, but occur in cases where false membrane is abundant. There may be swelling of the mucosa, or copious discharge which persists for long periods.

3. *Ulceration* may be due to sepsis or to pressure from a badly-fitting tube, especially when the latter has been worn for a protracted period (Fig. 208). It may cause perforation and localised abscess either in front of the trachea or in the neighbourhood of the œsophagus, and may result in a communication with the latter. In the region of the cricoid, ulcers are liable to cause necrosis. The signs of such ulceration are: continuance of purulent discharge, discoloration of the tube, bleeding from the wound, and, above all, difficulty in removing the tube.

At the first indication of ulceration the cause of irritation should be removed. It is advisable to discard a metal in favour of a rubber tube, or, if possible, to remove the tube altogether. Strenuous efforts must then be made to disinfect the trachea by the insufflation of antiseptics, either as powders or in solution. The

4. *Granulations.* The possible presence of granulations must always

be borne in mind. I believe this condition is far less common than is generally supposed, and that in many cases the granulations are entirely limited to the neighbourhood of the wound, where they can be seen. It is doubtful whether they are responsible for the dyspnœa which occurs. Great ingenuity and patience are required for the treatment of this condition. The wound must be kept scrupulously clean and all source of irritation removed. A rubber canula should be substituted in place of a metal one; if it were possible it would be advisable to discard the tube altogether, but as yet no form of dilator has been devised which will take the place of the canula. If the granulations be large they should be removed either with a sharp spoon or with suitable forceps, the area having been anæsthetized previously by a small quantity of the novocaine and adrenalin mixture. When small, the use of silver nitrate is preferable. It may be necessary to repeat this after a few days, and as soon as seems advisable a further attempt should be made to dispense with the tube. At this stage time must be allowed for the various tissues to regain their normal condition. Should this treatment prove unsuccessful, a thorough investigation must be made under chloroform. The wound is enlarged as far upwards as the cricoid, bleeding being arrested with the mixture just described. By throwing a strong light into the wound, the condition of the mucous membrane can be inspected and granulations removed. If there be no granulations in the trachea, a tube speculum can be passed through the mouth to ascertain the condition of the larynx (see p. 408). Such a method of procedure is preferable to the passage of probes, forceps, sponges, and other articles through the larynx, in the hope that any obstruction may be removed. If ulceration or necrosis of cartilage be discovered, it is impossible to relieve the condition by surgical means without prolonged treatment with tubes and the constant use of antiseptics. Under these conditions it is advisable to consider the removal of the tracheotomy tube in favour of intubation. In the hands of many foreign authorities the use of intubation tubes covered with gelatine, in which antiseptic is introduced, has been attended with such conspicuous success that further attempts should be made in this country; there is little doubt that, as our knowledge of the treatment of such wounds improves, better results are daily attained. Whatever treatment is considered, it is important first of all that the actual cause should be distinguished. This is now possible owing to the great advances made in methods of examining the larynx.

5. *Stenosis* of the larynx or trachea occurs in old-standing cases, as the result of ulceration, after some cases of crico-tracheotomy, and especially where a tube has been worn for a very protracted period.

Breathing through a tube, if continued for a long time, interferes with the natural growth of the air-passage above it. The child grows, but the larynx remains stationary. This condition is aggravated by the fact that some inflammation is constantly present, especially in the neighbourhood of the wound, so that the tissue becomes fibrous and hard. The fibrous tissue contracts and stenosis is caused. According to von Bruns, Kohl,¹ and others, constrictions of the trachea may in rare instances result from some kinking of its wall. Such conditions as



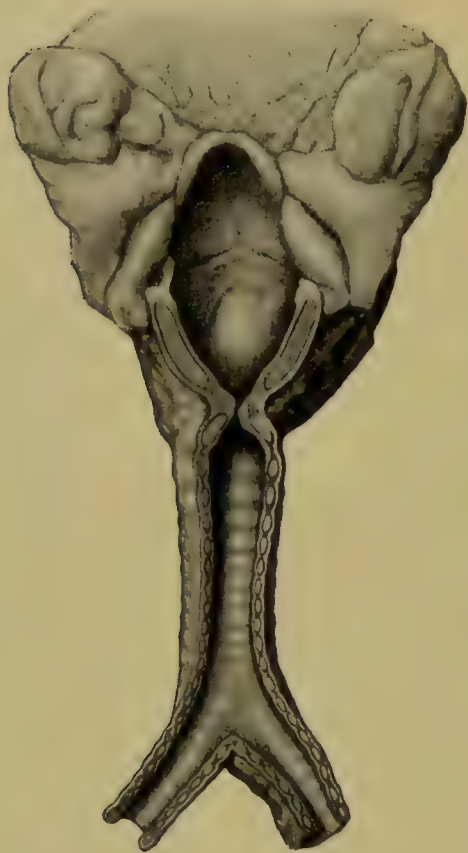

FIG. 209. STENOSIS FOLLOWING TRACHEOTOMY. (From Specimen No. 1659 d in the Museum of St. Bartholomew's Hospital.)

a bulging of the posterior wall due to the approximation of the posterior ends of the cartilage secondary to the spreading of the anterior portions, inversion of the tracheal margins from too small an incision, overlapping of the tracheal wound, and cicatricial union between the thyroid and cricoid, must be exceedingly rare. Here, again, a definite diagnosis can always be made by proper investigation, but treatment is more difficult. Dilatation must be attempted by either continuous or intermittent methods. If preferred, a short piece of rubber tubing can be passed upwards from the tracheotomy wound into the larynx and kept in place for several hours by two silk sutures, one passing out of the tracheal wound, the other out of the mouth; or a stenosis canula can be inserted with some form of hollow plug which passes upwards into the larynx (Fig. 210). The question whether the tracheotomy wound should be kept patent is difficult to answer. When stenosis is extreme

there is no alternative, and the open wound allows of the constant passage of graduated bougies, which is more easily accomplished from below than from above. If treatment be persistent the prospect of a good result is not unfavourable, and there is every reason to believe that in the future the number of cases which require a permanent tracheotomy tube will be reduced to a minimum.

¹ Bergmann, E. von, *Sys. Pract. Surg.*, vol. ii, p. 270.

6. *Paralysis*. In the larynx there may be paralysis of the sensory or of the motor nerves. In the former case food may enter into the trachea and cause troublesome coughing and possibly 'Schluck-pneumonie'. When the motor nerves are affected, the paralysis is commonly abductor and may be unilateral or bilateral, the latter associated with inspiratory dyspnoea. 'Complete paralysis of the recurrent nerve may also occur, but is nearly always confined to one side' (C. A. Parker¹). Such paralyses may last from a few days to several months, and are very troublesome when associated with the passage of food into the trachea; when severe, nourishment should consist of fluids which can be administered by a nasal tube.

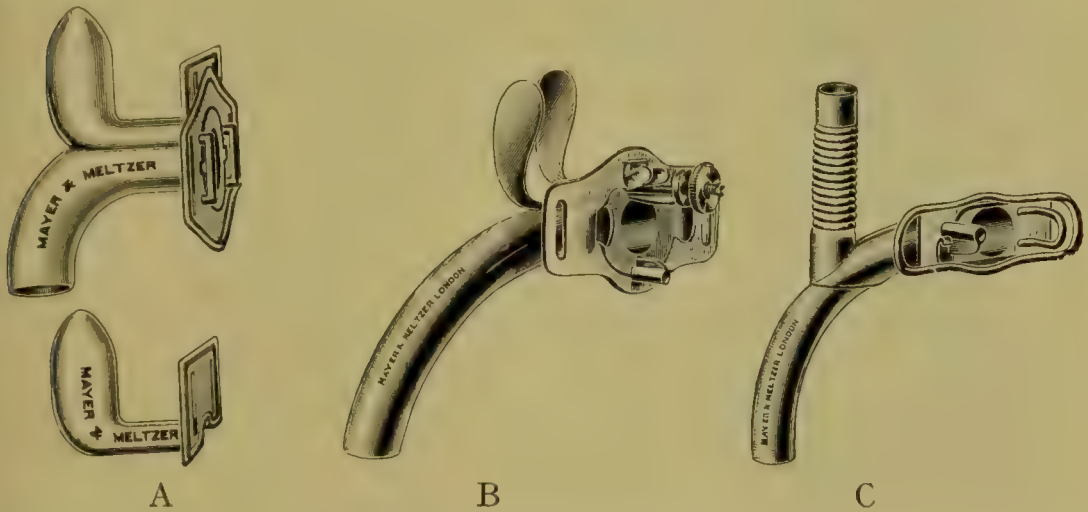

FIG. 210. TUBES USED IN THE TREATMENT OF STENOSIS OF THE LARYNX.
A, Lack's; B, Störk's; C, Schimmelbusch's.

Further complications arising during the after-treatment of tracheotomy:

7. *Broncho-pneumonia*. This occurs in the worst forms, and is accompanied by high temperature with definite signs in the lungs. The absence of septic discharge, the restlessness of the patient, and the rapidity of the breathing (in many instances accompanied by 'recession' not caused by obstruction in the tube) make the condition easy to recognize. There is no satisfactory treatment for septic broncho-pneumonia which has already developed, but it may be prevented. Within recent years it has become less common. This is due to better technique in the operation, and to careful attention during the after-treatment. The habit of passing feathers into the trachea has been abandoned with advantage to the patient. When possible the child should be removed from septic influences which are liable to infect the throat, for the

¹ *Nose and Throat*, 1906, p. 94.

occurrence of tonsilitis as a sequel to tracheotomy is always to be feared in wards containing septic cases.

8. *Emphysema* may occur in the neighbourhood of the wound, or in rare cases may be extensive and involve the whole of the face, neck, and chest. Champneys¹ was the first writer to call attention to this complication of tracheotomy. After a large number of observations

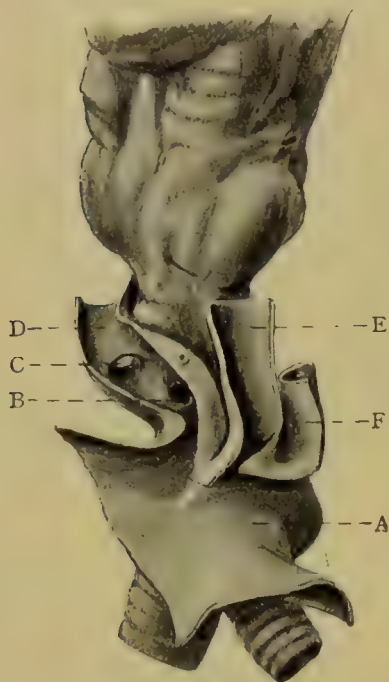

FIG. 211. TRACHEA SHOWING ULCERATION INTO THE INNOMINATE ARTERY AFTER TRACHEOTOMY. (From Specimen No. 1622a in the Museum of St. Bartholomew's Hospital.) A, Aorta; B, Ulcer; C, Right subclavian; D, Right common carotid; E, Left common carotid; F, Left subclavian.

and experiments, he was of opinion that emphysema of the anterior mediastinum occurs in a certain proportion of tracheotomies and is of frequent occurrence in cases that are fatal; that it may be associated with pneumothorax; and that the conditions which favour its production are a low division of the deep cervical fasciæ in the neighbourhood of the sternum, combined with obstruction of the air-passages and strong inspiratory efforts; artificial respiration, especially if improperly performed; and want of skill on the part of the operator; further, that the dangerous period of the operation is between the division of the deep cervical fascia and the efficient introduction of the tube. To this may be added those cases in which the tube slips out of the trachea into the cellular tissue above the sternum and thus causes more or less obstruction to breathing. It seems probable that the air is sucked into the cellular tissues beneath the pretracheal fascia, rather from the outside than from the trachea, and that with forced expansion of the chest it finds its way beneath the fascia into the mediastinum.

9. *Hæmorrhage* may occur as the result of slipping of a ligature during an attack of vomiting or struggling after the operation; it is usually venous and requires nothing but passing notice. Secondary hæmorrhage may result from ulceration into one of the larger arteries or veins. Kocher² states that 'the number of cases recorded is now about eighty-seven, of which fifty-six are associated with the innominate artery. Unfortunately it is not known how often in these cases inferior

¹ *Trans. Med. Chirurg. Soc.*, vol. lxxv, p. 85; vol. lxxvii, p. 102.

² *Chirurg. Operat.*, 1907, p. 631.

tracheotomy had been performed. Low tracheotomy was performed in my case because an excision of the larynx for cancer had been undertaken. Doubtless the danger of these fatal complications is much greater with inferior tracheotomy owing to the pressure of the canula.' Von Bruns¹ also agrees that 'the vast majority of fatal hæmorrhages were in cases of inferior tracheotomy. Of thirty-six cases in which the source of hæmorrhage was given, twenty-eight were traced to the innominate vein, two to the right carotid, and one each to the superior thyroid, the left innominate, the right jugular and the left jugular.' Bleeding is also recorded in cases of aneurysm of the aorta, in which tracheotomy has been performed, as the result of erosion of the tracheal wall and the bursting of the sac. Further, troublesome oozing may take place from the mucous membrane of the trachea when this is inflamed, or when granulations are present, or when there is much sloughing of tissues, and especially after a metal tube has been worn for a considerable period. Hæmorrhage from an enlarged thyroid isthmus is also described. When due consideration is given to the septic condition of the wounds and the close relation of large vessels, it is surprising to find that hæmorrhage proves so seldom fatal.

10. *Cardiac paralysis* may also complicate tracheotomy. When supervening in the acute stages of the disease, the patient becomes prostrate and vomiting is persistent, while the heart gradually fails. In other cases death occurs suddenly and unexpectedly, in mild as well as in severe disease; this may happen at any period, during the first days or later, during convalescence. Heart failure is more common in diphtheria than in any other infectious disease which is met with in this country.

Prognosis. It may be said that all cases of laryngitis caused

¹ Bergmann, E. von, *Sys. Pract. Surg.*, vol. ii, p. 265.

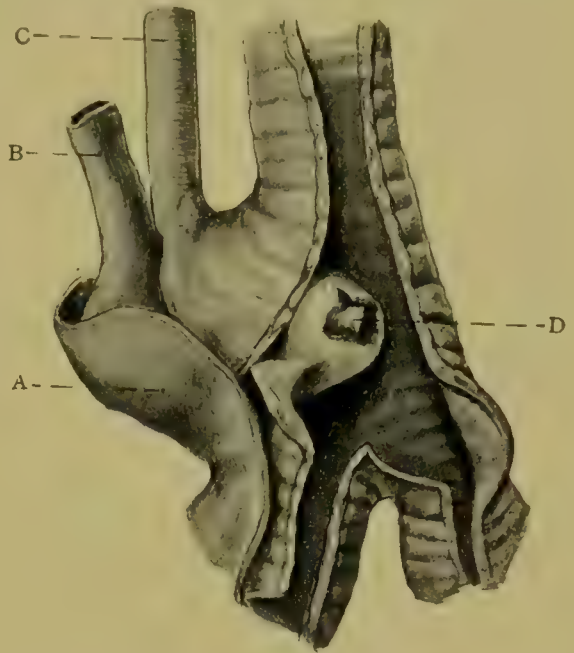

FIG. 212. ANEURYSM OF THE AORTA PERFORATING THE TRACHEA. (From Specimen No. 1500 in the Museum of St. Bartholomew's Hospital.) A, Aorta; B, Left subclavian; C, Left common carotid; D, Ulcer in sac of the aneurysm.

by diphtheria are of a serious nature, and especially those which require tracheotomy (see Table, p. 364). The mortality amongst tracheotomized patients during eleven years was 29·9 %, and the variations in each separate year were slight. Such results are far from satisfactory, but it must be remembered that in pre-antitoxin days less than 30 % recovered after tracheotomy (Goodall¹). The use of antitoxin, first suggested by Behring, is undoubtedly responsible for this remarkable decrease in the mortality. The sooner the serum is injected the better the prognosis with tracheotomy. A large dose should be given, 8,000 to 20,000 units, irrespective of age, and the dose may be repeated on the second day if required. Improvement generally commences between twelve and twenty-four hours after injection; the swelling of the mucosa subsides, and secretion is diminished; false membrane is not so copious, and rarely extends to the trachea and bronchi; crusts become less adherent, and are expelled by the patient. In this manner the whole area of the disease becomes clean, and there is less absorption of toxins. It is now generally agreed that serum should be used in all suspicious cases, and some authorities inject at once not only the patient, but also other children living in the same house. It is hoped by early injection to avoid the necessity for tracheotomy.

The age of the patient is very important, as the following table shows :

TABLE SHOWING TOTAL DIPHTHERIA TRACHEOTOMIES PERFORMED AT THE FEVER HOSPITALS IN LONDON DURING 1902-12, INCLUDING THOSE IN WHICH INTUBATION WAS PREVIOUSLY PERFORMED AND THOSE IN WHICH NO ANTITOXIN WAS USED.

<i>Age.</i>	<i>Times.</i>	<i>Deaths.</i>	<i>Percentage of Deaths.</i>
Under 1	154	100	64·8
1-2	648	282	43·5
2-3	680	208	30·6
3-4	603	136	22·5
4-5	504	107	21·2
5-6	330	51	15·4
6-7	185	46	24·8
7-8	58	13	22·4
8-9	23	6	26·1
9-10	21	5	23·8
Over 10	35	14	40·0
Total	3,241	968	29·8

From these figures it is apparent—(1) that children less than one year of age rarely recover after tracheotomy; this is especially true of

¹ *Brit. Med. Journ.*, 1899, vol. i, p. 199, 'On the Value of the Treatment of Diphtheria by Antitoxin.'

diphtheria, although in other forms of laryngeal obstruction cases of recovery have been reported in children of six months ; (2) that in the early years of life tracheotomy is most commonly needed, especially between the ages of one and five years ; (3) that the death-rate gradually decreases between the ages of one and six years, after which there is a rise.

In explanation of these facts it appears probable that after five years of age the larynx and trachea are increased in size, so that obstruction is only met with where there is a large amount of membrane, namely, in the worst cases ; in patients over ten, the age which marks the change to the adult type of larynx, the air-passages become so large that obstruction seldom occurs even when much membrane is present ; dyspnœa, in these cases, points to extension of the disease to the smaller tubes, and tracheotomy is unable to give the same relief.

In considering the prognosis, not only must the symptoms peculiar to the case be taken into account (as, for instance, the pulse, temperature, respiration, and general condition), but also any complications that arise. It must be borne in mind that tracheotomy does not cure, although it can relieve, the patient ; that nearly one-third of the cases die ; that the disease, and not the operation, is responsible for most of the deaths. Moreover, the amount of toxæmia depends upon the virulence of the infection, which is variable in different epidemics ; upon the area of mucous membrane infected ; and upon the constitution of the patient. In so-called hæmorrhagic diphtheria the result is always fatal.

The effect on after-life. It was stated by Landouzy at the Berlin Tuberculosis Congress in 1899 that, judging by the rarity of the scar, few tracheotomized children reach adult life, but inquiries in Germany showed that this was incorrect. H. W. L. Barlow, in reviewing the literature of the subject, concludes that ' in the large majority of cases the cure is permanent and complete '. In cases where a tracheotomy tube has been retained for a long period, however, complications are liable to arise ; these include stenosis of the larynx or trachea, bronchitis, pneumonia, and possibly tuberculosis (see p. 331).

TRACHEOTOMY IN CONDITIONS OTHER THAN DIPHTHERIA

The indications for tracheotomy in conditions other than diphtheria have already been described. Although local anæsthetics are of little practical value in children, their use is much preferred where adults are concerned. The three drugs most commonly used at the present time are eucaine, cocaine, and novocaine, and of these novocaine is unquestionably to be preferred for subcutaneous injection as being less toxic, less irritant to the tissues, and at least as efficient in producing anæsthesia.

Whichever drug is chosen, a small quantity of chloride of sodium should be added in order to make the solution isotonic with the blood serum, and thus to render it practically non-irritant. Many surgeons add adrenalin to contract the vessels in the injected area and so to prevent the drug from being absorbed into the general circulation : owing to the large size of the vessels and their proximity to the heart this is important, but it must also be remembered that with strong solutions there is great contraction of vessels, and that when the effects have disappeared there is a slight danger of recurrent hæmorrhage. Semon has drawn attention to this danger in connexion with operations upon the larynx, and after minor operations in other regions of the body it is not uncommon to find a small hæmatoma which necessitates reopening the wound.

In order to ensure the full effects of local anæsthesia with the least possible disadvantage, the drug should be used in weak solution, and the injection should be made at least a quarter of an hour before the operation is commenced. It is only necessary to prick the skin at one point, namely, at the upper end of the proposed incision ; a small quantity of the fluid should be expelled, after which the needle may be withdrawn. After a short interval it is possible to reinsert the needle (or a larger one if preferred) and to push it deeper, until the whole length of the incision has been injected, without distress to the patient.

The following solution will be found effective :—

Novocaine, 4% solution	℥ x — 1.3%
Sodium chloride, 4% solution	℥ vj — 0.8%
Adrenalin, 1-1,000	℥ j — 0.003%
Distilled water to	℥ xxx

' These local anæsthetics are all, more or less, rapidly decomposed and rendered inactive in the presence of even traces of an alkali or alkaline carbonate. If boiling is resorted to in order to sterilize the syringe, great care must be taken that no soda is present.'—LANG.

Moreover, the finished solution cannot be boiled without decomposing the adrenalin, and it is customary therefore to add thymol or ol. Gaultherii (0.1 %), which keeps the solution antiseptic without being irritant.

The operation, which is often required in adults, must be carried out upon the lines already described. The enlargement of the thyreoid and cricoid cartilages, the small amount of fat, the small size of the thyreoid isthmus and of the pretracheal vessels after puberty, make the trachea easy to find. Difficulties, however, arise and are determined by the urgency of the case and the nature of the disease. Thus, with inflammation, the neck may be so swollen that the trachea is many inches from the surface ; with tumours the trachea may be displaced, or the obstruction

may be in the thorax. Under such conditions it is important to note the probable position of the trachea before the operation is commenced, and to be prepared for serious hæmorrhage.

The after-treatment also corresponds to that which is adopted in diphtheria. It is important to keep the tube clean and to prevent it from irritating the trachea. The time for removal of the canula varies according to the condition. Thus, when tracheotomy is performed for a foreign body, the tube may be removed as soon as the object has been extracted; on the other hand, when treating stenosis of the larynx it may be necessary to advise permanent wearing of the canula.

Complications are less common than with tracheotomy for diphtheria. Under favourable conditions there is little danger of pneumonia unless the wound becomes infected, as may happen when the operation is undertaken for the relief of septic inflammations.

Although tracheotomy is in itself a slight operation, it should be reserved for cases that demand it. The mortality of the operation under favourable conditions is probably very small; on the other hand, in acute septic conditions and in patients suffering from bronchitis there are grave dangers of complications.

TRACHEO-FISSURE AND RESECTION OF THE TRACHEA

Although these operations are very rarely performed, advance has been made in their technique during recent years.

Indications. (i) *Tumours of the trachea.* These are uncommon. Thiesen¹ in 1906 collected from the literature 135 cases, of which 89 were innocent and 46 malignant. The majority of the former were papilloma (25), fibroma (24), enchondroma (17), and intratracheal struma (10). Of the latter, carcinoma (28) was more common than sarcoma (18). More than half of these tumours were situated high up in the trachea. These cases were collected from a period covering seventy-five years, which proves that they are extremely rare as compared with tumours of the larynx.

(ii) *Stenosis due to previous inflammation.* Stenosis may be caused by diphtheria or other fevers, syphilis, the presence of a foreign body, or the inhalation of corrosive acids or chemical fumes. Such cases are generally treated by endotracheal methods (see p. 406).

(iii) *Cut-throat, or injury.* An operation may be necessary after crushing or bullet wounds, or, in later stages, owing to the development of stenosis.

¹ *Trans. Amer. Laryng. Assoc.*, 1906, p. 264, 'Tumours of the Trachea.'

The diagnosis of these conditions is now comparatively easy, and with the help of direct laryngoscopy and X-ray photography the exact condition can, in many cases, be determined. In some instances the tumour may be removed by endotracheal operation, especially if the growth is innocent.

Tracheo-fissure is more reliable, and should always be performed when there is any suspicion of malignancy. The preliminary stages are similar to those of tracheotomy. A section of the trachea is first made in the region of the tumour, and the opening is enlarged so that the growth can be thoroughly explored; this can be better accomplished



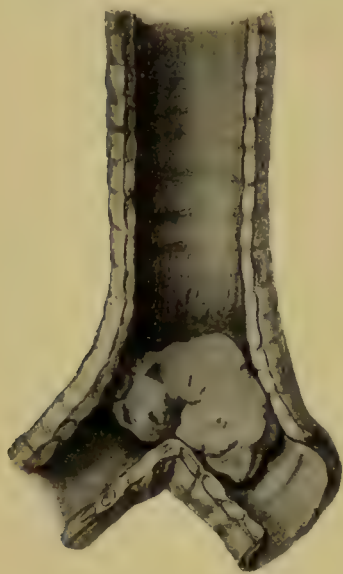

FIG. 213. SARCOMA OF THE TRACHEA. (From Specimen No. 1658a in the Museum of St. Bartholomew's Hospital.)

when the trachea is illuminated by a good electric lamp, in some instances a Killian's tube being required. When possible, a tampon canula is inserted into the lower part of the trachea. When the growth is low down, the patient is placed in the Trendelenburg position in order to prevent the inspiration of blood. Should the diagnosis be uncertain, a portion of the tumour can be excised and a frozen section made. If proved to be innocent, the growth can then be freely excised with scissors or galvano-cautery. The bleeding is arrested, and the tracheotomy tube is retained for several days. The after-treatment must be conducted on lines similar to those laid down for laryngectomy, the patient being turned on the face in order to prevent pneumonia. 'Up to the present time about two dozen operations of this sort have been reported. The author has removed in this manner four intra-

tracheal thyreoids with permanent result' (von Bruns).¹

Resection. If the tumour be malignant, the surgeon must first decide whether its removal is practicable or whether palliative tracheotomy is preferable. In the former case the trachea is isolated laterally and divided transversely well below the growth. Whenever possible the lower end is then brought outwards and temporarily attached to the lower part of the incision above the sternum. The resection of the trachea is then carried out, so that the growth is freely removed, care being taken to preserve the recurrent nerves. 'Where the section of the trachea to be removed is limited to 4 centimetres or less, the two ends can generally be approximated and united, restoring the calibre of the tube

¹ Bergmann, E. von, *Sys. Pract. Surg.*, vol. ii, p. 249.

and normal mouth respiration' (Brewer).¹ This is accomplished by numerous catgut sutures, some of which include the entire thickness of the tube. The muscles can be approximated so as to cover the incision, and the wound can be drained freely. On the other hand, the lower end of the trachea may be permanently fixed in the wound as described under laryngectomy (see p. 344). Von Bruns has removed a cancer on the posterior wall of the trachea with six tracheal rings, thus giving the patient six years of life. He remarks: 'Operative treatment in tumours of the trachea shows brilliant results. Untreated the condition leads to death from suffocation. In seven cases operated upon by me, the results were all favourable.'

¹ *Keen's Surgery*, 1908, p. 510.

CHAPTER IV

INTUBATION OF THE LARYNX

INTUBATION, or 'tubage', was first recommended by Loiseau and Bouchut in France; in 1880 attention was drawn to the subject by Sir W. Macewen in England, and soon afterwards O'Dwyer¹ of New York published articles which resulted in its being extensively tried in America; since that time it has continued to be popular in that country for the treatment of laryngeal diphtheria. 'The good results which American physicians have secured by intubation may be explained, perhaps, by the circumstance that according to their reports diphtheria takes a milder form in America' (Tillmanns).² Intubation has been extensively used in Europe, especially in Germany, but never to the same extent as tracheotomy, and in England it has been practised at only a small number of hospitals; thus, of the nine M.A.B. fever hospitals in London only four used it regularly during 1906-11, and none of them so often as tracheotomy.

Intubation versus Tracheotomy in Diphtheria. Since the introduction of the newer method of treatment in 1880 the subject has been widely discussed in America, on the continent of Europe, and in England. There is no evidence to show that treatment with antitoxin has been beneficial to one operation more than to the other.

The *advantages* claimed for intubation are—

1. No anæsthetic is required.
2. Consent of friends is easily obtained.
3. No cutting: great rapidity.
4. No wound to heal.
5. Tube worn more easily than the tracheotomy tube.
6. Breathing through natural passages, so that warmth and moisture are added to the air.
7. Its earlier performance.
8. Its better results in children under five.
9. Recovery is quicker.

¹ *New York Med. Journ.*, 1885, vol. xlii, p. 145.

² *Text-Book of Surgery*, 1900, vol. ii, p. 625.

The practical *disadvantages* are :

1. Quite unsuitable except at special hospitals, as great dexterity and constant practice are necessary.
2. Respiration is interfered with during introduction, so that celerity is indispensable, accidents are frequent, and failure is common.
3. Tube may be coughed up (28 %, Goodall¹), blocked (12 %, Goodall), and does not provide good drainage for secretions.
4. Swallowing difficult.
5. Complications common : Broncho-pneumonia, ulceration, cicatrization.
6. After-treatment difficult and constant watching required.
7. Necessity for secondary tracheotomy (29.6%), which has a greater mortality (death in 45%, see table below).
8. Retained tube.

In considering the above it is the obvious duty of the surgeon to advise what he considers the better operation for the case, and this must depend largely upon the amount of his experience ; the argument that the operation is superior because it can be previously practised on the cadaver is a bad one, and implies a failure to realize the many difficulties which will be encountered in the selection of cases, the operation itself, and its after-management.

I am strongly of opinion that the operation ought not to be tried indiscriminately by those who have no knowledge of these difficulties. In the hands of an expert it is a justifiable method of treatment which is suitable for selected cases, and it is one which can be used early ; tracheotomy, on the other hand, is naturally delayed, or used for serious cases and those which have not derived relief from intubation.

Although intubation has received extensive trial, the published results show great variations and do not prove that intubation is superior to tracheotomy, but rather the reverse.

TABLE SHOWING DETAILS OF CASES DURING 1906-1911 AT THE
M.A.B. HOSPITALS WHERE INTUBATION IS FAVOURED.

	<i>Intubation only.</i>			<i>Both operations.</i>			<i>Tracheotomy only.</i>			<i>Total operations.</i>		
	<i>Cases.</i>	<i>Deaths.</i>	<i>%.</i>	<i>Cases.</i>	<i>Deaths.</i>	<i>%.</i>	<i>Cases.</i>	<i>Deaths.</i>	<i>%.</i>	<i>Cases.</i>	<i>Deaths.</i>	<i>%.</i>
tern, 1906-11	158	8	5.1	85	37	43.5	102	43	42.1	345	88	25.5
stern, 1906-7	25	7	28.0	10	4	40.0	126	41	32.6	161	52	32.3
k, 1906-10	78	22	28.2	28	13	46.5	19	12	63.2	125	47	37.6
ok, 1907-11	54	9	16.7	10	6	60.0	59	25	42.4	123	40	32.5
al	315	46	14.6	133	60	45.0	306	121	39.5	754	227	30.1

¹ *Edin. Med. Journ.*, 1902, p. 235, 'Observations on Intubation of the Larynx'.

Certain points in the table deserve attention :

1. In cases treated by intubation only, the results are excellent, namely, death in 14.6%, Dr. Goodall of the Eastern Hospital having a mortality of only 5.1% in one hundred and fifty-eight operations.

2. In cases where tracheotomy was afterwards performed the mortality is high, i.e. 45%.

3. Where tracheotomy was the sole operation the mortality is also high, i.e. 39.5%.

4. The total operations at these hospitals taken together show a higher mortality than appears in the table below.

As regards the first three points, the facts are the same as in any published statistics dealing with the relative advantages of the two operations. I wish to emphasize that the results obtained by intubation depend very largely upon the selection of the cases ; and I agree with Turner and Cuff that, in order to arrive at any conclusion in the matter, it is necessary to compare the total results of those hospitals where intubation is favoured with those of the hospitals where tracheotomy is chiefly employed.

TABLE SHOWING COMPARATIVE RESULTS AT ' INTUBATION ' AND
' TRACHEOTOMY ' HOSPITALS

	Four ' Intubation ' Hospitals.			Seven ' Tracheotomy ' Hospitals.			Total Cases.		
	Cases.	Deaths.	Mortality per cent.	Cases.	Deaths.	Mortality per cent.	Cases.	Deaths.	Mortality per cent.
1902	76	23	30.2	222	71	32.0	298	94	31.5
¹ 1903									
1904	156	47	30.1	173	47	27.1	329	94	28.5
1905	157	46	29.3	184	40	21.7	341	86	25.2
1906	166	58	34.9	188	51	27.1	354	109	30.8
1907	252	71	28.2	242	66	27.3	494	137	27.7
1908	78	22	28.2	318	87	27.3	396	109	27.5
1909	81	21	25.9	329	102	31.0	410	123	30.0
1910	69	15	21.7	218	46	21.1	287	61	21.2
1911	108	29	26.8	265	70	26.4	373	99	26.5
Total	1,143 ²	332	29.0	2,139 ³	580	27.1	3,282	912	27.8

From these figures it will be seen that the total result for five years is a mortality of 27.1% as against 29%, in favour of tracheotomy. This serves, in my opinion, to strengthen the position of those hospitals which rely upon tracheotomy. Upon a comparison of this sort it would certainly appear that the results of intubation, at any rate in England,

¹ No return.

² Of these more than 877 were intubations.

³ Of these 25 or more were intubations.

are not so good as has been stated. I am aware that this opinion is not shared by many authorities and that Stack¹ writes, 'taking everything into consideration, my impression is that under the most favourable conditions of operating, nursing, &c., the mortality is almost halved by doing intubation as a routine instead of tracheotomy.'

It has been claimed that intubation gives better results in children under five. This question has been worked out by H. W. L. Barlow,² who concludes that 'the younger the child, the longer will it require the tube, and the more frequently, therefore, has the latter to be inserted', and 'from the mortality alone, there is no indication that one operation is better suited for certain age periods than another, but since secondary tracheotomy appears to be rarest at three years old and the intubation fatality is least between four and six years, it follows that children from three to six are best adapted for intubation'.

Conclusions. Intubation is justifiable for diphtheria of a mild type if sufficient experience can be obtained and if the after-treatment can be personally carried out. The success of the operation depends largely upon a proper selection of the cases; in other words, it is not suitable for the worst types of this disease. It should never be performed upon a patient in whose case the question of tracheotomy does not arise.

In my opinion it is not a good operation for those general hospitals where there is constant change among the resident officers; it seems probable that it will remain the treatment of a small number of physicians who have frequent opportunities of practising their art.

Indications. (i) *In diphtheria*, intubation is justifiable when the disease is of a mild type without great toxæmia, where early diagnosis has been made, and antitoxin has been administered. It is not recommended when there is great pharyngeal inflammation, or in cases with bronchitis or pneumonia, or when the patient is prostrate, nor for severe obstruction caused by excessive swelling or false membrane in the larynx or trachea. In the last-mentioned condition intubation is difficult to perform, and the patient may be choked by false membrane which has been pushed down: intubation should be abandoned in favour of tracheotomy when immediate relief is not obtained.

(ii) *In other forms of septic laryngitis* there is evidence to show that with intubation the mortality is higher than with tracheotomy; in cedematous laryngitis, such as follows the inhalation of steam, every effort should be made to prevent laryngeal obstruction by other forms of treatment, for intubation is difficult to perform owing to the swollen condition of the tissues; moreover, injuries are common, and there

¹ Allbutt and Rolleston, *Sys. of Med.*, 1905, vol. i, p. 1025.

² *Metropol. Asylums Board's Ann. Rep., Med. Supplem.*, 1904, p. 319.

is a danger that the upper opening of the tube will become obstructed. Again, the tube may be expelled by coughing, and the child suffocated without relief.

(iii) *In chronic stenosis*, intubation is now extensively employed. Fibrous contraction such as follows some cases of thyrotomy, or syphilis and other inflammatory diseases, can be treated successfully by this

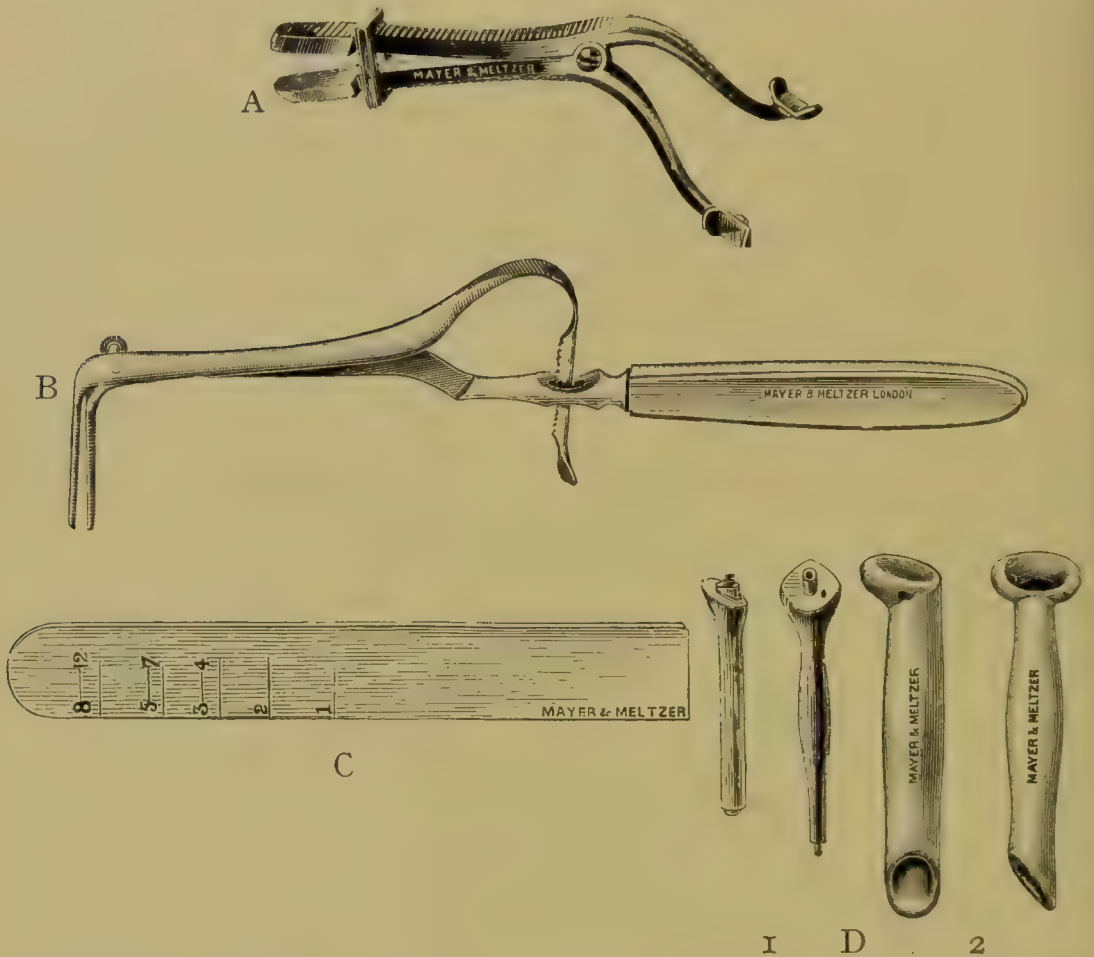

FIG. 214. INSTRUMENTS FOR INTUBATION OF THE LARYNX. A, Gag (O'Dwyer's); B, Forceps for intubation and extubation (Thorner's); C, Gauge; D, Tubes: 1, O'Dwyer's; 2, Thorner's.

method. Short light tubes, of vulcanite or similar material, are inserted and retained in position for long periods, three months or longer; with the pressure so exerted the amount of fibrous tissue appears to be diminished, and the lumen of the larynx is dilated.

Operation (in diphtheria). The apparatus required consists of a gag for opening the mouth, a set of tubes with a gauge showing the size for each age, an instrument for intubation and extubation, and equipment for tracheotomy.

The tubes recommended by O'Dwyer are of gilded bronze, but other materials such as vulcanite or hard rubber are sometimes used. The tubes have undergone frequent modifications and those designed by Bayeux are shorter, lighter, and a great improvement (Goodall). In Thorner's type (Fig. 214) the lower end has been cut off at an angle, so that it may pass more easily between the vocal folds; the intubator and extubator have been replaced by a single pair of beaked forceps with a ratchet attached to the handles, so that, when the beaks are separated, the tube is gripped firmly and cannot be disengaged until the trigger of the ratchet has been pulled; with these forceps the tube is not obstructed while it is being taken in and out of the larynx, and there is less need for hurry; further, the top of the tube has a funnel-shaped opening 'which greatly facilitates the introduction of the beaks when the tube is in the larynx, inasmuch as it allows the beak to glide from any point of the rim almost automatically into the opening, and what this means can be appreciated by those who have had experience with the old extractor' (Kyle).¹

No preparation of the patient is required, but a blanket must be wrapped round the arms, body, and legs to control the struggling. Two assistants are required, one to hold the patient, the other to steady his head and manipulate a gag. The upright position is preferred by many surgeons because the patient is less frightened, and the breathing is easier; but the child may be laid upon a table, with the head slightly extended and exactly in the middle line of the body, or the head may be allowed to hang over the end of the table and the tube passed from behind, in a manner similar to that used for direct laryngoscopy. No anæsthetic is necessary. The first assistant or nurse should sit on a low chair with the child on his knees, holding him so that he directly faces the surgeon; a second assistant stands behind with a gag in his hand. A tube of suitable size, with a thread attached, and mounted on the introducer, is taken in the right hand; the assistant introduces the gag, opens the mouth to the fullest extent, and steadies the head with his two hands; the surgeon now passes the left index-finger over the back of the tongue, so that the tip of it passes behind and below the epiglottis until the cricoid is felt; this is the most important landmark, and as soon as it is located the finger is drawn upwards and forwards in order to hook up the epiglottis, and the introducer and tube are rapidly passed over it; the method of introduction being that used for all laryngeal instruments. As soon as the end of the tube is level with the end of the finger, the handle of the introducer is raised so as to throw the point as far forward as possible; the instrument is then bodily lowered, so as to

¹ *Diseases of the Nose and Throat*, 1907, p. 726.

drive the tube downwards through the larynx until it rests firmly and securely against the ventricular folds, which prevent further passage of the collar; the tube is now held in place with the left index-finger until the introducer is removed. The whole operation in experienced hands should take from three to five seconds only, and must be performed without force.

If the tube has been properly introduced, it is usual for the child to begin coughing, and this may continue for a short time, accompanied by noisy and rattling inspiration; the cough gradually disappears and breathing becomes easy. The tube causes temporary aphonia, which may persist for a few days after its removal, but is otherwise well tolerated; the patient is not conscious of the presence of the canula unless it becomes blocked.

The operation is simple in the hands of those who are accustomed to the use of laryngeal instruments; in a normal larynx there is no difficulty in introducing a tube, but in diphtheria the parts are inflamed and obstruction is present. Children are often intolerant or frightened; they are liable to retch or choke during introduction, but the latter can sometimes be accomplished by waiting for an inspiratory effort; if the struggling is very troublesome a small quantity of chloroform (cocaine in adults) may be given with safety.

Difficulties of the operation. The difficulty of passing the tube over the base of the tongue can be avoided by pulling the tongue downwards and forwards and passing the introducer through the mouth with the hand to the left of the patient's face and rotating downwards when the point is in the pharynx. Failure to find the opening of the larynx is often due to not keeping the instrument exactly in the middle line. The tube may be too large (even when it corresponds to the age of the child) owing to swelling either in the larynx or in the subglottic region; in such a case a smaller tube must be tried, and it is essential that no force should be used to drive the tube into place, or dangerous complications may arise. Even a smaller tube may not be passed on the first occasion, and the surgeon has to decide whether he will try the same tube again or one that is smaller; the latter may not be suitable for the age. The tube may be too small, and this may be recognized by the ease with which it passes; as a result, the first strong cough expels it out of the larynx, and another must be introduced. A tube of correct size may be in the larynx without relieving the dyspnoea; this may be due to one of the following causes: (*a*) some membrane may have been pushed in front of the tube, an event which is evidenced by the noisy and difficult respiration, and which requires that the tube shall be withdrawn with the thread and again introduced, after an

interval; (b) the tube itself may become blocked with membrane, with the result that it is at once coughed out; or (c) the child may be asphyxiated so that tracheotomy becomes a necessity. This last is a point that must always be remembered: intubation should never be performed unless everything has been prepared for opening the trachea. The tube may pass into the œsophagus in spite of all care, and this may increase the dyspnœa by pressing upon the posterior part of the larynx, in which case it must be withdrawn by the thread and a further attempt made. It has frequently happened that the tube with its thread has passed down the œsophagus into the stomach, an accident which ought to be avoided. No serious consequences are likely to occur, as the tube will be passed per rectum, or in rare instances vomited.

The question arises as to how many attempts should be made before intubation is abandoned. This varies in each case and depends upon the amount of distress caused by the previous attempts. With each further trial the child becomes more and more restless, and if the third attempt fails, it is better to desist, or to allow at least an interval of half an hour. When the dyspnœa becomes urgent there must be no hesitation, and either the tube must be reintroduced or tracheotomy performed; both operations are difficult under these circumstances, and the surgeon should choose the method of which he has the greater experience.

It is very important to remember that tracheotomy is required in nearly a third of the cases at one stage or another; at the M.A.B. fever hospitals of London during 1902-6 there were 429 cases of intubation for diphtheria, and of these 117 required tracheotomy later, i.e. 27·2%. As Goodall says: 'Every case that was intubated four or more times came to tracheotomy. I therefore lay down the rule that if three insertions, each of several hours' duration, fail to cure the laryngeal obstruction, tracheotomy should be performed. Frequent expulsion of the tube by coughing a few minutes after its insertion is also an indication for tracheotomy.'

After-treatment. A case of intubation requires more personal attention than one of tracheotomy. It is essential that the doctor should remain within easy call, as the tube may be blocked or coughed out at any moment. This danger is not so great as it appears; when the tube is coughed out there is no immediate asphyxia, and a fatal result is uncommon; an interval of at least twenty minutes usually occurs before the dyspnœa becomes urgent, in which time the doctor can be called; it may even happen that the tube is not required again, and that the obstruction has disappeared. When the tube becomes blocked, the state is more serious; in most cases it will be coughed

out of the larynx, but if the child is very weak or the tube very firmly fixed, the obstruction must be at once relieved. It is for this reason that some surgeons prefer to leave a thread attached so that the nurse can extract the tube, but the latter has a disadvantage, namely, that the child may pull the tube out. This can be prevented by tying up the hands of the child while the tube is being worn, but even then the child may bite the string; the general practice, therefore, is to remove the thread, and the tube is then expressed by lateral pressure on the sides of the trachea, or by passing the finger below and behind the larynx and so pushing out the tube. The method is termed 'enucleation',¹ and where it fails the extubator must be used. A nurse must be chosen who has had previous experience of intubation; she must understand the symptoms which necessitate interference with the tube, and the feeding of the child. Swallowing is often difficult, and liquids tend to pass through the canula into the trachea; the patient chokes and may cough up the tube. The danger of pneumonia is also increased. To overcome the dysphagia the patient should be made to suck uphill through a tube, or semi-solids may be tried: in other cases nasal or rectal feeding can be ordered: temporary removal of the tube has also been recommended for purposes of feeding, but vomiting often occurs with reintroduction immediately after a meal. In very troublesome cases there is distinct danger in repeated intubation; tracheotomy should be performed if the child is becoming exhausted from want of nourishment.

Changing the tube. O'Dwyer recommends that the tube should be retained for forty-eight hours without change, after which it should be removed once a day: it must, however, be remembered that while the tube is retained coughing is greatly impeded, so that septic material collects in the trachea and is liable to cause pneumonia.

Extubation by the thread and by enucleation has already been mentioned, but these methods are not applicable in every case. Extubation is difficult to perform, especially if respiration is obstructed and the patient struggling; whenever necessary, chloroform should be given. The preparation required is similar to that for intubation; a table and tracheotomy instruments are made ready; the upright position is preferred, and two assistants are required to hold the child and the gag; expanding forceps are introduced as if intubation were being done, and the tube is grasped securely and rapidly extracted, the whole operation being carried out as quickly as possible and without any suggestion of force. In experienced hands no danger is to be feared, but if two or three attempts are unsuccessful, tracheotomy should be performed. The

¹ For a description of this method see *Metropol. Asylums Board's Ann. Rep., Med. Supplem.*, 1898, p. 187.

time for removal of the tube varies from a few hours to four or five days in favourable cases. The main object is to dispense with the tube as soon as possible, and to err on the side of too early removal even in spite of the fact that reintroduction may be necessary.

Complications may occur, but there is no evidence that they are more numerous than with tracheotomy. Injury to the larynx is liable to result, especially from inexperience of the method, and this may be followed by hæmorrhage, emphysema, or abscess. In rare instances a false passage has been made, generally through the sinus of the larynx: pressure ulcers may form, there may be necrosis of the cartilage, peritracheal abscess, or cicatricial contraction; or, as with tracheotomy, subglottic swelling may persist and granulations may be formed. When urgent dyspnœa follows the removal of the tube, one of these conditions must be suspected. O'Dwyer maintains that the cause of persistent stenosis following intubation in laryngeal diphtheria can be summed up in a single word—'traumatism,' but 'paralysis of the vocal folds may possibly furnish an occasional exception to this rule' (Jacobson).¹

'*Retained tube*,' which is the term applied to cases of more than five days' duration, is certainly more common after injury, but does not occur more frequently than with tracheotomy; many cases have been reported where intubation tubes were used for long periods with ultimate recovery, but the method is uncertain unless the exact condition of the larynx can be determined (see p. 326).

Pneumonia. It has been shown that large numbers of bacilli are present in the lungs, where they may cause inflammation quite apart from any operation; in laryngeal cases the danger is increased owing to the obstruction which causes deficient aeration of, and improper expectoration from, the lung. Where tracheotomy is performed the dyspnœa is relieved and the expectoration easy; with intubation, on the other hand, there is no stage of apnœa after introduction, which seems to indicate that the air does not pass so easily through the smaller tube; coughing is more difficult and the amount of expectoration less; mucus, pus, or membrane in small pieces, can all be expelled through the tube, but not so freely as through the larger canula, and are more likely to be swallowed. For these reasons it would appear that pneumonia is less to be feared after tracheotomy; there is, however, considerable difference of opinion on this point, and statistics have not proved of great value.

¹ *Operations of Surgery*, 5th ed., vol. i, p. 640.

CHAPTER V

TRACHEOSCOPY AND BRONCHOSCOPY

Indications. (i) *Foreign bodies.* Accidental inhalation of foreign bodies is more common in children than in adults. Gottstein collected 111 cases treated by bronchoscopy which showed the following age distribution :—

Age (Years)	0-1	1-2	2-6	6-12	12-18	18-63
Foreign bodies	6	11	35	17	6	36

The character of the foreign body should be considered before treatment is advised, and for this purpose the inhaled bodies may be divided into three classes :

- (a) Pointed ; such as bones, needles, teeth, nails, &c.
- (b) Rounded ; i. Hard, such as coins, stones, or buttons.
ii. Soft (in some cases capable of swelling), such as meat, beans, peas.
- (c) Fluid ; such as blood, pus, or vomited food.

To these may be added pieces of necrosed cartilage from the larynx, trachea, or bronchi ; and calcareous concretions from bronchial glands, which occasionally perforate the walls of the air-passages.

Any of the above may become impacted in the trachea or fall into one of the bronchi : the right bronchus is affected oftener than the left owing to its larger size, its direction (which is more nearly that of the trachea), and the inclination of the septum to the left of the median line. Gottstein states that in men the foreign body enters the right bronchus in four cases out of five and in women in two out of three.

(ii) *Tumours of the trachea* (see p. 393).

(iii) *Stricture of the trachea* resulting from previous inflammation or trauma. Tracheoscopy is useful both for accurate diagnosis and for treatment of such conditions. The following case may be quoted as an illustration : A boy of 17 was admitted to my hospital on account of dyspnœa, caused by obstruction in the lower air-passages. The chest was examined and a skiagram taken, the latter showing a definite shadow in the position of the bifurcation of the trachea. This was possibly an enlarged gland which pressed upon the trachea. I decided to give the boy an anæsthetic and perform tracheoscopy. On passing the tube a stricture was found in the trachea at the level of the jugular notch, which was so small that a large probe completely blocked its lumen,

Linea scutiformis
Puncti scutiformes

sin. Morgagni

Capula pleurica

Incision sterni

Edge of Lung

Diaphragm

RHB

ROB

AMB

RUB

LUB

LHB

LOB





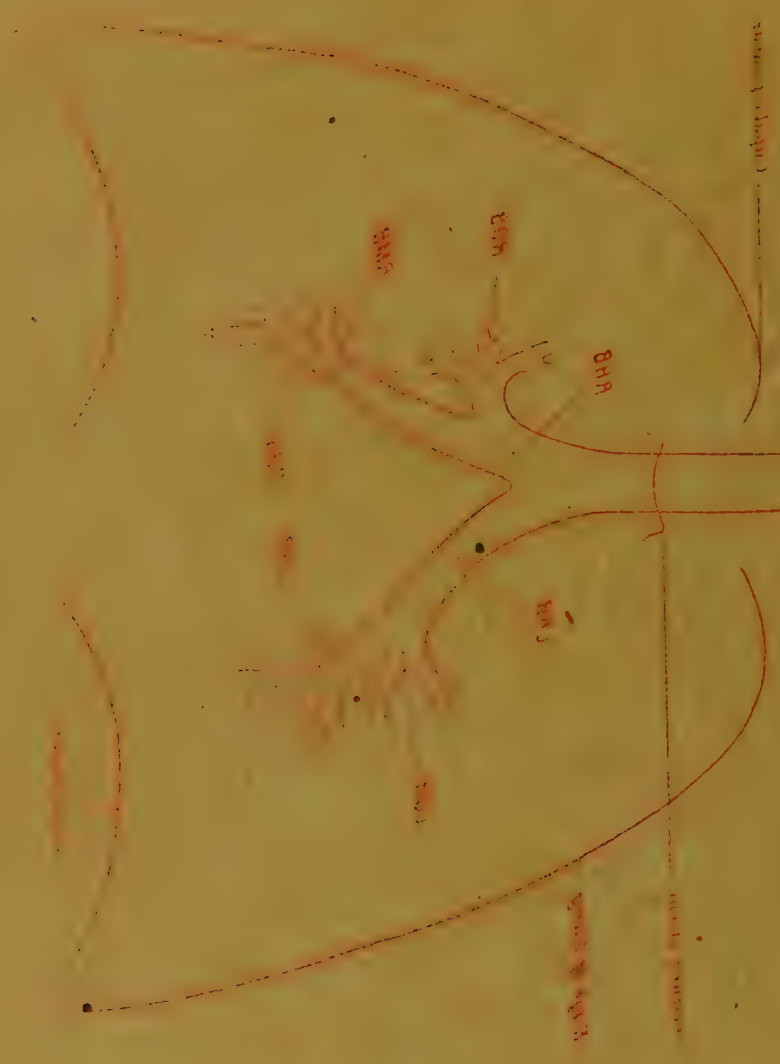

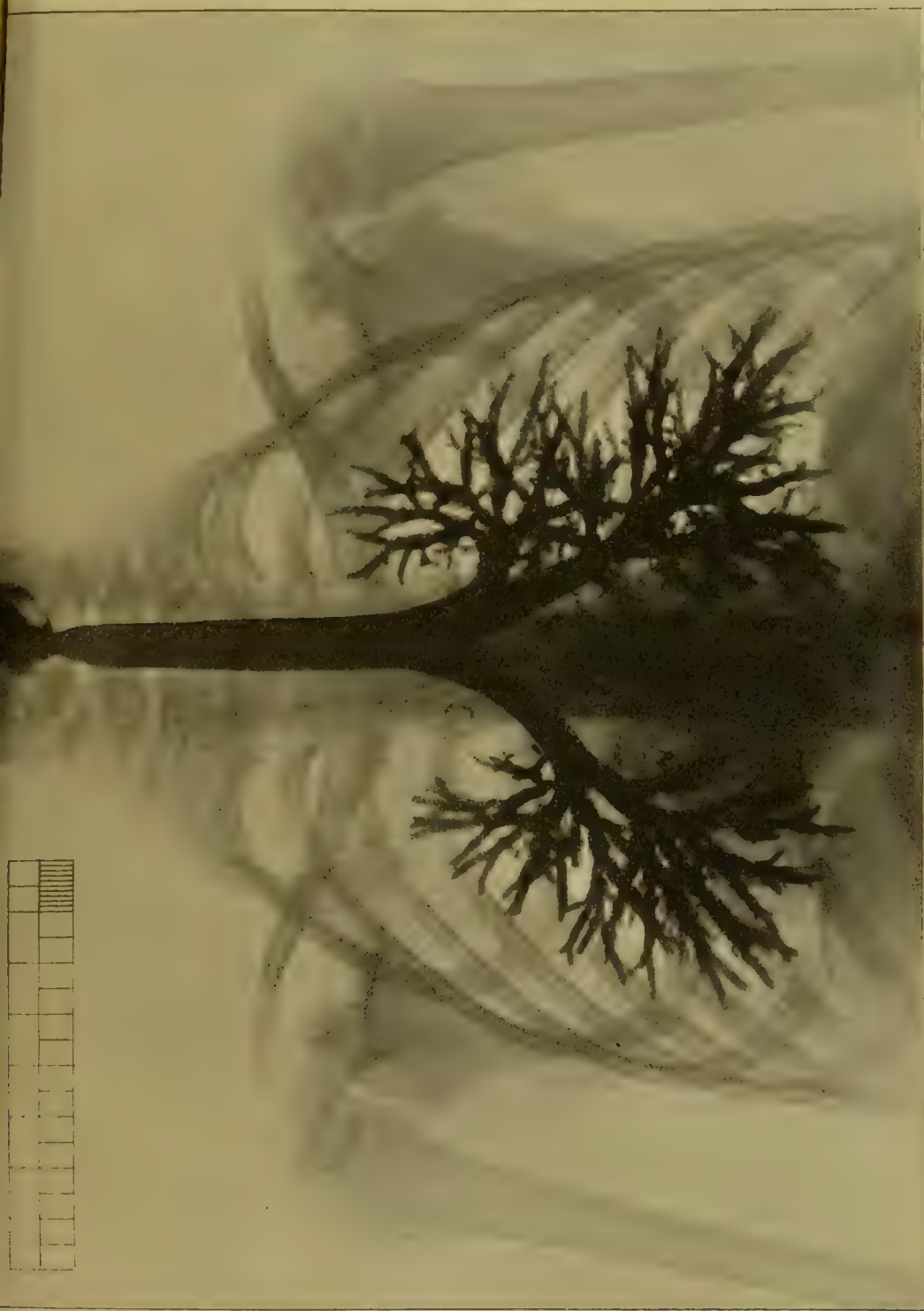

FIG. 215. SKIAGRAM OF NORMAL BRONCHIAL TREE (from Bruenings' *Atlas of Bronchoscopy, Oesophagoscopy, and Tracheoscopy*, by W. G. Howarth, 1912).

thus causing cessation of breathing. Under the condition it was impossible to dilate the stricture by endotracheal methods. The trachea was therefore exposed, but appeared to be normal. An opening was made into it above the stricture, and it was then seen that the latter was caused by a thickening of the anterior and lateral walls, involving two rings of the trachea and apparently of inflammatory nature. As no history of inflammation had been obtained the tissue was examined microscopically, and this confirmed the diagnosis. Division of the stricture completely relieved the dyspnœa, and after a few days the wound was allowed to heal. Three months later there was some return of the dyspnœa, and tracheoscopy was again performed. The stricture had to some extent returned, but was easily dilated through the tube, and two months later there had been no further dyspnœa. By the passage of bougies through a bronchoscope a stricture of the bronchus has been relieved in a similar manner.

(iv) *For diagnostic purposes* alone, to determine the cause of pressure upon the air-passages ; as in tumours of the mediastinum, aneurysm, and the like.

The instruments required correspond in the main to those used for direct laryngoscopy (see p. 326). The special instruments include (a) bronchoscopes, which are long circular tubes of dimensions suitable to the patient :

LENGTH AND SIZE OF TUBE REQUIRED IN UPPER BRONCHOSCOPY (Killian)

	<i>Adults.</i>	<i>Children.</i>
Length	30-40 cm.	20-30 cm.
Diameter	9-14 mm.	5-7 mm.

These should be marked externally in centimetres, measured from the distal end of the tube, and should be provided with a lateral window to allow of free breathing through the opposite bronchus when the tube is introduced into the one which is obstructed ; of the various forms in use, the sliding tube of Bruenings appears to me superior ; (b) instruments for extraction, including forceps and hooks according to the nature of the body to be removed ; (c) aspirator for removal of mucus, and sponge-holders, the length of the bronchoscope.

Operations (see also p. 328). As regards the anæsthetic, chloroform is preferable in children, but in adults cocaine may suffice. The operations are best performed in a room which can be made dark.

Tracheoscopy. The preliminary stages are similar to those of direct laryngoscopy. If the larynx be found normal, a smaller tube can be passed through the tube-spatula between the vocal folds, and the spatula can then be divided and removed in separate halves. In Bruenings' instrument the inner tubes are so constructed that they can be pushed through

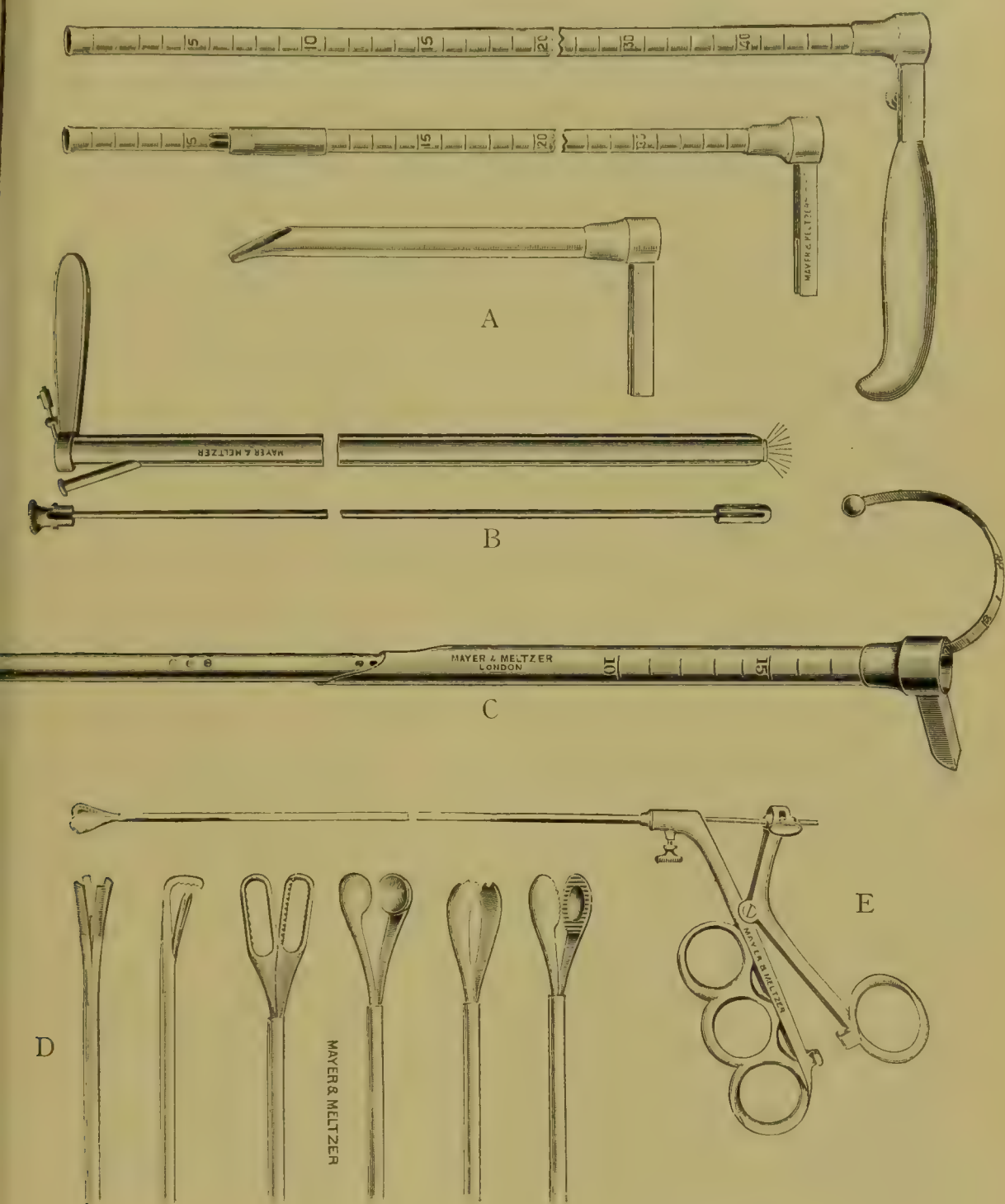

FIG. 216. INSTRUMENTS FOR BRONCHOSCOPY. Bronchoscopes: A, Killian's; B, Jackson's; C, Bruenings'. D, Instruments for extraction. E, Handle (Watson Williams's).

the outer tube and made to project like a telescope to any desired distance. In this way the subglottic region and trachea can be explored.

Upper bronchoscopy. From the statistics of Kahler it appears that upper bronchoscopy has become more popular since 1909 than lower bronchoscopy. In the former operation the tubes are passed through the mouth, and the inner one is projected until the bifurcation of the trachea is visible. In order to avoid injury to the tissues, the operation should be performed entirely by sight and with great care, for cases have been recorded where tracheotomy was needed for the relief of dyspnoea caused by oedema of the larynx which had followed traumatism.

The tube having been passed, cocaine (10 %) is applied to the bifurcation of the trachea, and mucus is removed by sponging or by an aspirator. If the secretion be excessive, the foot of the table should be raised so that the mucus drains away from the part to be explored.

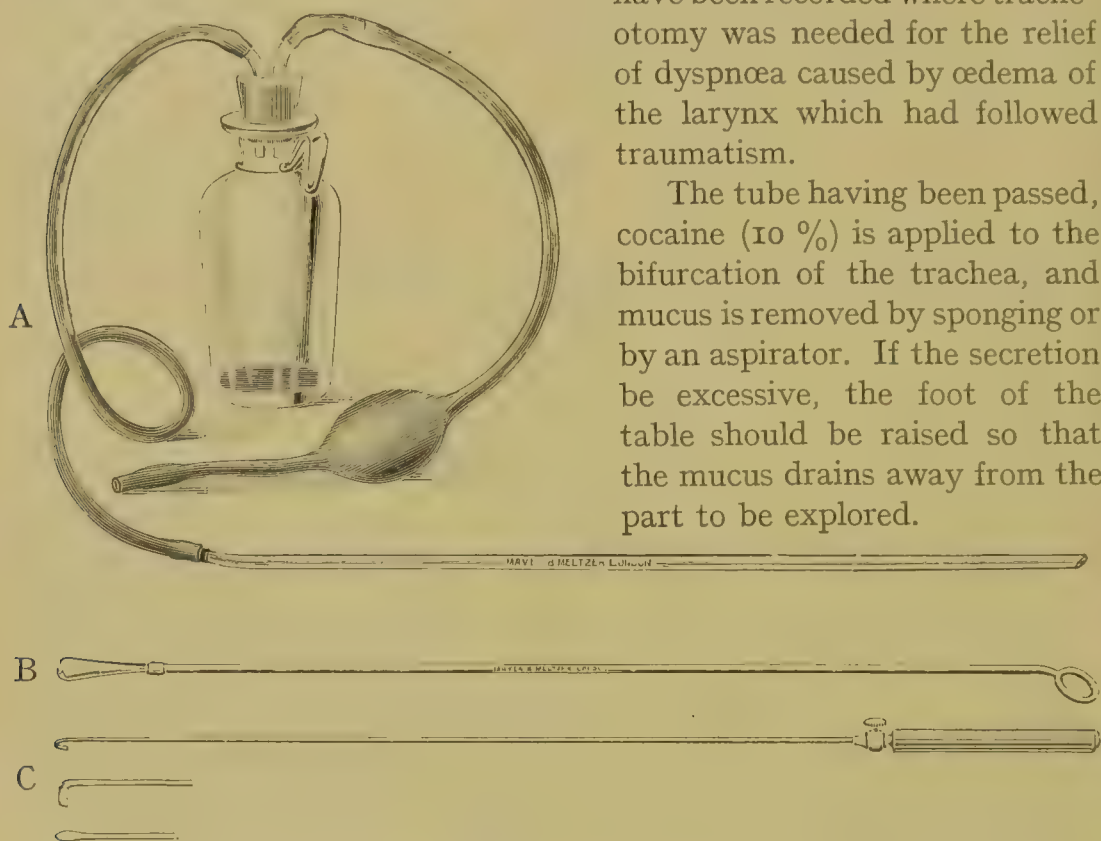

FIG. 217. INSTRUMENTS FOR BRONCHOSCOPY.

A, Aspirator for mucus; B, Sponge-holder; C, Hooks.

It is the duty of the anæsthetist or some competent assistant to note that normal respiration is maintained, and the necessity for tracheotomy or artificial respiration must always be borne in mind. Bruenings advises inhalations of oxygen during the operation and claims that this renders tracheotomy unnecessary in many instances, allows examinations in patients suffering from dyspnoea without tracheotomy, and avoids the danger of hurried tracheotomy.

If the operator be experienced, upper bronchoscopy can be performed without endangering the patient's life even in the case of a young child. A baby of eight months has been successfully treated by this method.

Lower bronchoscopy. Preliminary tracheotomy (median or low) having been performed, a wide tube is introduced into the bronchus through the wound in the trachea. This method has the following advantages: It is easier to perform, and the surgeon requires less experience of technique; the tube, being wider, is more readily illuminated; there is little danger of asphyxia; in passing the tube no organisms are introduced from the mouth, and there is less danger of pneumonia. If these advantages are weighed, it becomes apparent that the lower operation is preferable for surgeons without experience. It is also advisable in children under five for removal of foreign bodies which are difficult or dangerous to extract. In all cases with urgent dyspnoea preliminary tracheotomy is practically essential.

By a combination of the above methods the diagnosis of foreign bodies can be positively determined in the majority of cases. As Killian said as early as 1902: 'We have now reached a position in which, in many cases at least, one can not only obtain a positive result but with confidence can assert that the foreign body is not present.' More recently Bruenings has collected more than 600 cases in which successful extractions have been reported. As Kahler¹ rightly says, 'the publication of simple uncomplicated cases of foreign body has already gradually lost all interest.'

As soon as the foreign body is clearly seen, a pair of forceps is selected and introduced through the tube. The object is grasped and drawn through the tube, if this be possible, or the tube and forceps may be withdrawn together from the trachea. If the foreign substance be broken the operation can be repeated until all of it has been removed. If the patient becomes collapsed it may be necessary to postpone the continuation of the treatment until the following day. A second attempt is often successful when the first has proved a failure.

Bronchoscopy is comparatively easy to perform—(a) when the foreign body lies in the trachea or main bronchus; (b) when the foreign body has been accurately located; or (c) when the operation can be performed early, before inflammation has supervened. In the rare instances where the body lies in one of the secondary or tertiary bronchi, or has penetrated the substance of the lung, the difficulties are much increased, and in such conditions the question of the advisability of lower bronchoscopy should be considered.

Complications seldom occur after removal of foreign bodies by these methods if the surgeon is careful to avoid injury when passing the tubes. There may be temporary hoarseness owing to congestion of the mucous membrane. Ingals has reported two cases in which death occurred soon

¹ *Report of Third Internat. Laryngo-rhinological Congress, Berlin, 1911.*



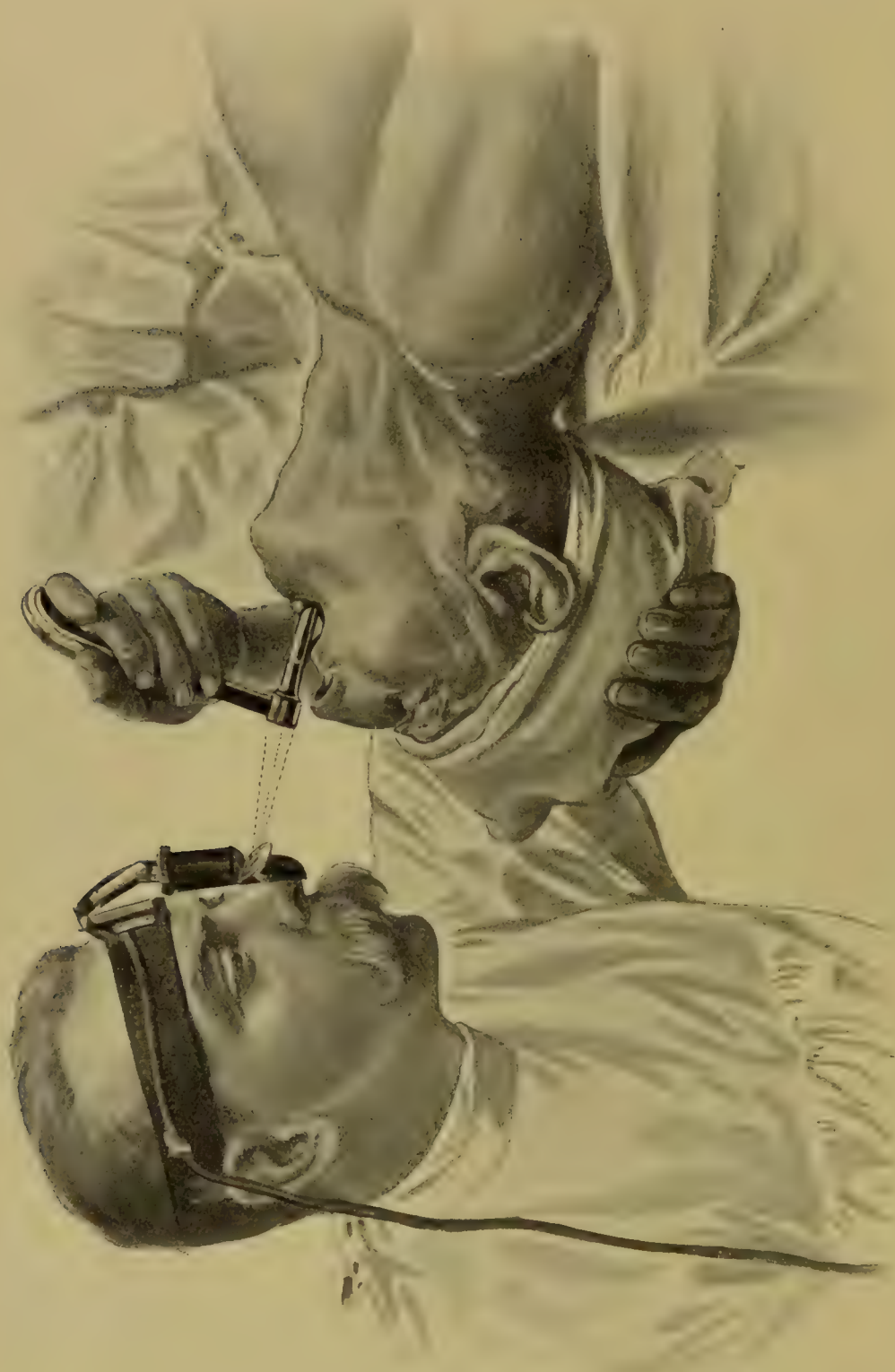

FIG. 218. UPPER BRONCHOSCOPY WITH THE PATIENT IN THE DORSAL POSITION.



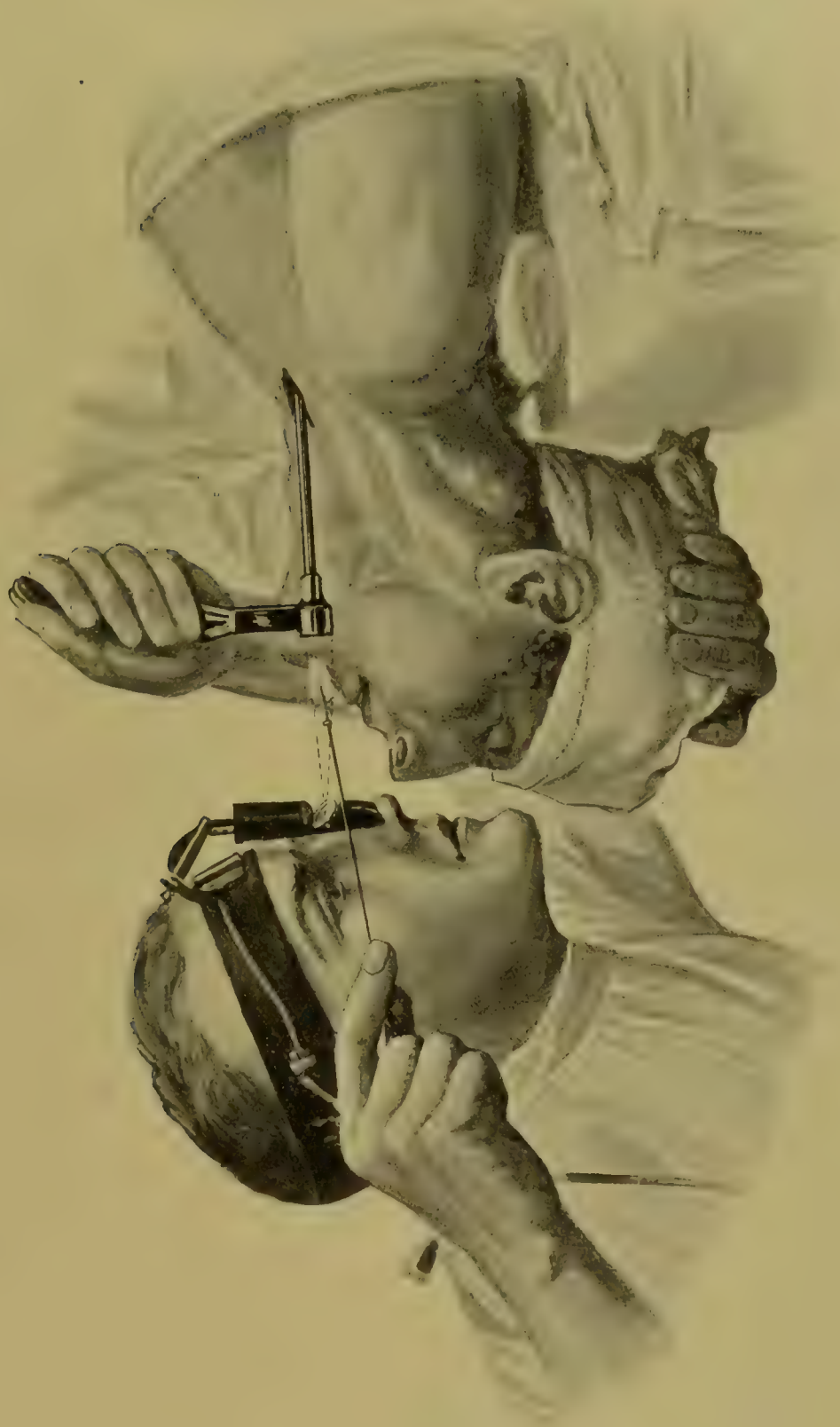

FIG. 219. LOWER BRONCHOSCOPY WITH THE PATIENT IN THE DORSAL POSITION.

after the operation, with symptoms like those of delayed poisoning from an anæsthetic, and has raised the question whether it is advisable to use cocaine or atropin in these operations. Delavan, on the other hand, suggests that injury to the pneumogastriacs may account for such collapse. As stated above, the combination of chloroform and cocaine does not appear to be dangerous if used with discretion.

Results. Removal of foreign bodies by bronchoscopy gives far better results than the older methods of treatment such as tracheotomy, bronchotomy, and thyrotomy. With the last-named operations more than one-third of the cases have been fatal: while, on the other hand, taking the 164 cases¹ collected by Killian in 1907, it is found that in 159 (leaving out 5 with unknown result) only 21 (or 13 %) died, viz. 2 from cocaine; 2 because it was impossible to remove the object on account of bronchial stenosis; 1 from suffocation in spite of upper and lower bronchoscopy; and the remaining 16 of pulmonary complications—5 with the foreign body in the lung, and the others in spite of its removal. Upper bronchoscopy was fully successful in 54 cases, and lower bronchoscopy in 63. The result of the remaining 21 operations is not stated.

Speaking of his own cases, Killian writes: 'My own statistics give perhaps a better judgement for the future of cases of foreign bodies in the deeper air-passages than the general, since I have gradually acquired a larger experience and more practice. Nevertheless, I have the impression that in many cases my technic has not reached the highest mark, and I hope to obtain better results in the future.' This impression has already been realized, for Kahler has recently collected a series of 291 cases during 1909 and 1910 with a mortality of only 9·6%, and in no single case could death be attributed to bronchoscopy.

To Killian, of Berlin, is due the chief credit for having introduced a safe method of treatment, the value of which is generally recognized in England.

¹ *Trans. Amer. Laryng. and Otol. Soc.*, 1907, p. 80, 'The Treatment of Foreign Bodies in the Respiratory Tract and Esophagus.'

SECTION IV
OPERATIONS UPON THE NOSE AND
ITS ACCESSORY CAVITIES

BY

SIR STCLAIR THOMSON, M.D., F.R.C.P. (Lond.),
F.R.C.S. (Eng.)

Professor of Laryngology and Physician for Diseases of the Throat,
King's College Hospital, London

CHAPTER I

GENERAL CONSIDERATIONS IN REGARD TO OPERATIONS ON THE NOSE AND NASO-PHARYNX

AN intimate knowledge of the surgical anatomy of the nose is an important factor in successful treatment. It is sufficient to recall the close relations of the nasal chambers and their accessory sinuses with the cavities of the orbit and the cranium, and to remember that the shape and size of these air-spaces may vary considerably within physiological limits.

The arrangements of the vascular, lymph, and nervous supplies, and their connexion with neighbouring parts and the body generally, have also to be kept in mind.

In planning and carrying out operative procedures it is also well to keep in mind the important physiological functions of the nose.

Disease in the nose involves both medical and surgical treatment. The general progress of surgery, improved technique, local anæsthesia, and the control of hæmorrhage we now possess, have all tended to replace local medication by surgical measures. But in many affections of the nose—such as syphilis, or diphtheria—surgical relief is quite secondary to medical treatment. In any case the surgeon cannot dispense with a knowledge of suitable topical applications and the principles on which they are founded.

SOURCES OF ILLUMINATION

A good source of illumination is the first necessity for satisfactory operations on the upper air-passages. The natural sources at our disposal are sunlight and diffuse daylight. They have the great advantage of not altering the natural colours of the parts examined. Reflected sunlight forms a perfect illuminant, if we are careful not to bring the rays to an exact focus on the mucous membrane, as this might produce a burn.

Diffuse daylight is too feeble for the examination of the cavities of the nose and larynx, but it can be used for inspecting the mouth, pharynx, and ear. Direct daylight is particularly serviceable for examining suspicious rashes or patches in the mouth and pharynx, and eruptions on the skin.

Some form of artificial light is indispensable. That furnished by an

ordinary paraffin lamp or a gas flame is sufficient for examination. The flame should have its flat side towards the observer, and be enclosed in a glass chimney, without a globe or shade. If neither of these lights be available, an ordinary candle, or, better still, three candles tied together, will suffice.

For use in the study a paraffin reading-lamp or a gas standard is equally suitable. The latter is rendered more effective by the adoption of an Argand burner or a Welsbach mantle. The oxy-hydrogen limelight is the most perfect of artificial illuminants, but it is bulky and expensive.

FIG. 220. LARYNGOSCOPE LAMP.

The most convenient light is that given by a 32 or 50 candle-power electric light in a frosted globe, and with the filament waved. The Nernst electric burner gives increased brilliancy.

The electric light has the further advantage that it is unnecessary to maintain it constantly vertical. When enclosed in a bull's-eye, the lamp can be rotated so as to direct the pencil of light-rays either upwards or downwards, as well as from side to side.

Whichever light is employed the rays can be concentrated and rendered more powerful by enclosing it in a dark chimney with a bull's-eye condenser. The light must also be provided with some arrangement by which it can be raised and lowered (Fig. 220). For operating Clar's electric light is useful (Fig. 221).

In all these methods the light is reflected, but the direct rays of the electric light can be used in a small lamp fixed on the forehead, and fed from an accumulator or direct from the street current through a suitable resistance. It is better than reflected light in operations on the nose and

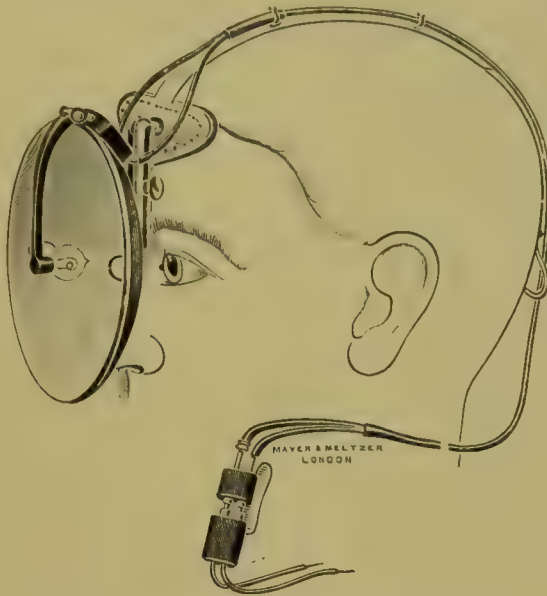

FIG. 221. CLAR'S ELECTRIC LIGHT.

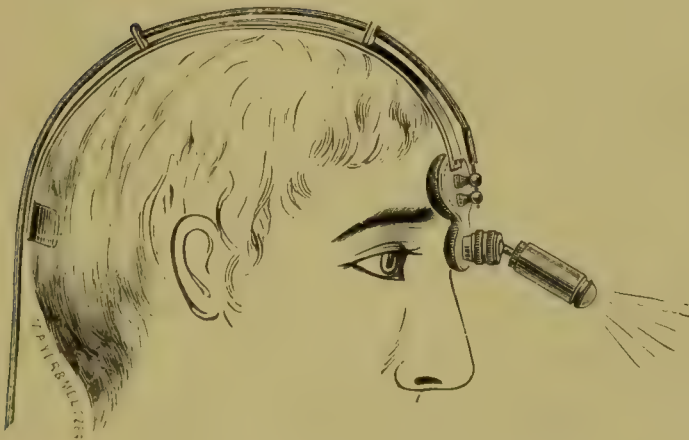

FIG. 222. FRONTAL SEARCH-LIGHT.

throat, and the portable accumulator and frontal photophore (Fig. 222) are convenient for use in the patient's own home.

The lamp should be placed on a stand or table so that the light is on a level with the patient's ear, and 3 or 4 inches distant from it. In Continental schools it is customary to place the light on the patient's right hand. In this country the lamp is usually placed close to the patient's left ear, i. e. on the observer's right hand. As practitioners will often be

called to see patients who are confined to a bed which can only be approached from one side, it is desirable that they should accustom themselves to work equally well with the light on either side, and the frontal mirror over either eye.

LOCAL ANÆSTHESIA

Cocaine. It is often desirable to secure a slight degree of local anæsthesia to facilitate complete exploration of the nose. Many operations can be carried out by rendering the nasal mucosa absolutely insensitive with cocaine.

Applied in the nose cocaine is (a) an anæsthetic, (b) a powerful vaso-constrictor, and, consequently, it (c) produces local anæmia. Hence cocaine is of great value in nasal surgery, not only because it renders the mucous membrane insensitive, but also because it retracts the tissues and reduces the hæmorrhage.

Methods of use. A small area can be anæsthetized by placing a few crystals of hydrochlorate of cocaine on the required spot, where the mucus will dissolve it *in situ*. A 2 to 5% solution may be sprayed into narrow nostrils, to facilitate examination. It is a better plan to moisten pledgets of cotton-wool or ribbon gauze with a 10% solution, and place them in direct contact with the part to be operated on. The addition of a little suprarenal extract will not only facilitate examination and treatment by its hæmostatic action, but, for the same reason, will tend to prevent the cocaine being absorbed and producing its toxic effects.

For the more complete anæsthesia required for operation the following plan is advised. Equal parts of a 20% solution of cocaine and the standard 1-1,000 extract of suprarenal gland are mixed together. Short strips of 1-inch wide ribbon gauze are moistened with this solution and laid flat in close contact with the nasal area to be operated on. They are left in place for at least half an hour, and even at the end of one hour local anæsthesia will only be more marked. While the final preparations are being made for operation a fresh layer of moistened gauze may be applied. Finally, if there should still remain the slightest degree of sensation over the spot to be treated, a few cocaine crystals will render it quite numb.

Submucous injection of cocaine. Great caution is necessary in making intracellular injections of cocaine, as the drug is intensely toxic in this form, but, fortunately, only a small dose is required. It is a good plan never to exceed 1 centigramme ($\frac{1}{6}$ grain) of the salt. As the hæmostatic effect of suprarenal gland extract is required at the same time, the two are combined; $\frac{1}{6}$ grain of cocaine, 2 drops of adrenalin, $\frac{1}{6}$ grain of sodium chloride, and $\frac{1}{50}$ grain of morphine are dissolved in 60 minims or more

of sterilized water, and slowly injected below the mucosa. At least 20 minutes must elapse to secure full effects.

This submucous injection of cocaine and adrenalin should not be employed with a general anæsthetic. Owing to disregard of this warning several deaths have been recorded. Within two or three seconds of the injection the anæsthetized patient becomes pallid, respirations are rapid and shallow, the pulse is hurried, small, and irregular, and death may occur within a few minutes. Such a catastrophe is best averted by artificial respiration and the usual remedies against cocaine poisoning and cardiac failure. But it is still wiser to avoid such an unnecessary risk altogether. For many years I have employed the method above described for the surface application of adrenalin and cocaine in combination with a general anæsthetic. It has always been completely satisfactory and has never once caused any anxiety.

Substitutes for cocaine. For submucous injection it is better to substitute eucaïne or novocaine. Eucaïne can be kept in a ready and portable form in small glass ampoules in the dose of $\frac{1}{6}$ grain with $\frac{1}{2000}$ grain of adrenalin, and tablets are sold containing 1 centigramme ($\frac{1}{6}$ grain) of either of these drugs in combination with adrenalin and chloride of sodium. One of these tablets is dissolved in 60 minims or more of water and boiled. It is reported that as much as 1 grain of novocaine may be injected at one sitting, but I prefer to keep to the limit of $\frac{1}{6}$ grain, and have always been able to obtain complete local anæsthesia with it.

Eucaïne is much less toxic than cocaine, and novocaine is said to be still safer. They act just as well for submucous injection, but, applied to the mucous surface, the anæsthesia is not so complete, and the vasoconstrictor effect is less. Still, for susceptible subjects, either is to be preferred to the more toxic cocaine.

LOCAL ISCHÆMIA

Adrenalin. The delicate manipulations of intranasal surgery have been greatly facilitated by the employment of the extract of the suprarenal gland under various names—adrenalin, adrenine, adrin, perinephrin, adnephrin, epinephrin, suprarenalin, suprarenin, epirenin, paranephrin, renaglandin, hemesine, hæmostasine, vasoconstrictine, renostypticin, &c. These liquids are generally of the strength of 1 in 1,000, and can be used undiluted on mucous surfaces. But they can be diluted with normal saline solution, solutions of cocaine, or other drugs. If kept in well-stoppered, tinted glass bottles the solution can be preserved for many weeks. The solid extract is useful for those who only employ it occasionally, and in this form it is conveniently made up with cocaine,

eucaine, or novocaine, so that solutions of the desired strength are prepared as required.

Applied to a mucous surface adrenalin produces a local ischæmia by contracting the blood-vessels, so that the surface becomes pale and shrunken. At least 20 minutes are required to secure this effect and it is only more marked at the end of an hour. An extensive operation, such as submucous resection of the septum, can then be performed without the loss of more than a trifling amount of blood in most cases. The vaso-constrictor action is followed by a stage of dilatation, disposing to secondary hæmorrhage, which, according to some authorities, may be 'violent and sometimes serious'.¹ I have been fortunate in not meeting with this occurrence. Its possibility can generally be guarded against, and need never prevent the employment of the drug when indicated.

Adrenalin has no anæsthetic power, but its constricting action lessens the tendency of cocaine to be deeply absorbed, increases the latter's local effect, and allows of a weaker solution being employed.

Another secondary result is the very irritating rhinitis which is sometimes induced. It passes off in 24 to 48 hours.

Uses. The addition of a small quantity of adrenalin to a cocaine solution mitigates the toxic action of the latter, and its use appears to check tendency to collapse, either from shock or chloroform, during serious operations on the nasal cavities. Its chief use is to check hæmorrhage and allow us to perform practically bloodless operations in the nose.

Methods. Adrenalin is employed as described for cocaine. Disappointment in the result obtained is nearly always due to neglect in recognizing that its full effect cannot be obtained in less than 20 to 60 minutes.

BLEEDING AND ITS CONTROL

Bleeding in the nose cannot be controlled as easily and directly as in the operations of general surgery, and there is always the risk of blood passing into the lower air-passages.

Causation. Hæmorrhage is apt to be not only more free, but also more serious, in young children and in patients over 60. The tendency is increased with menstruation or pregnancy, and hæmophilia is to be particularly looked for. In the nose the vascular conchæ (turbinals) bleed freely; a small varicose vessel on the septum is the commonest source of epistaxis—often very copious. Many vascular growths are met with, and malignant ones are apt to bleed profusely.

Secondary hæmorrhage may occur between the third and eighth day, when clots or crusts become detached.

¹ C. A. Parker, *Diseases of the Nose and Throat*, London, 1906.

The prevention of local hæmorrhage. The patient should be prepared more carefully than usual for an operation. Hæmophilia should be inquired after, and if there is any suspicion of it lactate of calcium is administered for three days beforehand, in doses of 15 to 30 grains twice a day. If the patient be an undoubted hæmophiliac, an operation should be avoided if possible. It is well to suspend the use of alcohol and tobacco for at least three days beforehand. Many risks are avoided if the operation can be carried out in the home or hospital where the patient has slept, and if he can remain there afterwards.

The arrest of local hæmorrhage. The preliminary use of adrenalin will diminish bleeding in many cases (see p. 421). When it does occur, unless the hæmorrhage is serious, it is well not to be too precipitate in efforts to arrest it. Such attempts, by stimulating the patient, detaching blood-clots, or exciting reflexes, may even maintain it. The clothing should be loose, the operating room should be well aired and cool, and iced water should always be at hand. If freely sluiced over the face, behind the ears, and round the neck, cold water has such a remarkable reflex vaso-constrictor action that it alone is sufficient to arrest hæmorrhage in the majority of operations on the nose and throat. Its stimulating effect on the respiration and circulation is always agreeable to the patient, and may be very valuable when he is under a general anæsthetic.

If operated upon under a local anæsthetic, the patient's head should be inclined forwards, so that the blood can drip from the nose. The first formed clots may be expelled, but then he should avoid sniffing, sneezing, or coughing, and sit with the head forward and the nostrils completely closed with his thumb and forefinger. Five to ten minutes in this position will arrest the bleeding in most cases of epistaxis. A slight oozing of blood may be allowed to go on for a few hours in certain cases. If the bleeding persists, ice should be applied externally and held in the mouth, the nose may be syringed with very cold or with very warm salt and water (5i to the pint), and the horizontal position assumed.

If this fails, a pledget of cotton-wool is dipped in peroxide of hydrogen solution (10 vols. %) and introduced into the bleeding nostril, the orifice of which is then closed by the surgeon's thumb. This may be repeated more than once, the patient lying on his side, face downwards, and pinching both nostrils. If a galvano-cautery be available, and the bleeding comes from a limited and visible point, it can be sealed with a touch of the cautery point.

If these methods fail, plugging must be resorted to. With the nasal speculum and good illumination, the bleeding area is cleansed with cocaine and adrenalin and a strip of 1-inch ribbon gauze is carefully packed on to the spot, the end being left just within the vestibule, so

that the patient can remove it for himself at the end of 12 or 24 hours. It is better to use a single strip of gauze, instead of cotton-wool, as portions of the latter might be detached and left behind. If there be fear of the gauze strip becoming adherent, it can be well smeared with plain sterilized vaseline. Dry ribbon gauze, impregnated with adrenalin, can also be employed.

If the bleeding comes from far back in the nose, or from the post-nasal space, it may become necessary to plug the latter cavity. A sterilized sponge, about the size of a Tangerine orange, is squeezed very dry and tied round its centre with a piece of tape or a stout silk ligature, leaving two free ends of about 12 inches in length. A soft rubber catheter is passed along the floor of the nose till it appears below the soft palate, when the end is seized with forceps and drawn through the mouth. To this end one of the tapes is made fast, so that when the catheter is withdrawn from the nose, the sponge is pulled up into the post-nasal space; the other end hangs out of the mouth. The two tapes are tied together over the upper lip. The anterior part of the nostril can then be packed with gauze, if necessary. If the patient be under chloroform, one tape can be dispensed with; the soft palate is simply held forward with the forefinger of one hand, while the other passes the compressed sponge up into the naso-pharyngeal space.

Plugs in the nose should be avoided. They are painful, interfere with repair, prevent drainage, and may be followed by septic troubles in the nose, accessory sinuses, middle ear, or cranial cavity. Bleeding often recurs on their removal. In any case they should not be left unchanged for more than 24 or, at the most, 48 hours. Removal is facilitated by soaking them well with peroxide of hydrogen, and detaching them slowly and gently. Ligature of the external carotid (see Vol. I, p. 384) may be necessary in extreme cases.¹

THE PROTECTION OF THE LOWER AIR-PASSAGES FROM THE DESCENT OF BLOOD

When operated upon under local anæsthesia the patient is able to prevent blood descending from the nose or throat into the larynx or trachea. In this he is assisted by throwing the head forwards.

When the patient is under a general anæsthetic other measures must be taken to guard against the descent of blood into the windpipe and lungs. The most important is to see that the anæsthesia is never so deep as to abolish the swallowing or coughing reflexes. Fortunately these are amongst the last to go, yet in many cases it is well to let the patient come partly round, so as to expel blood and mucus by coughing. If the

¹ Chevalier Jackson, *Transactions American Laryngological Association*, 1907.

frontal sinus is being operated upon, the nose is carefully packed beforehand. When the ethmoidal labyrinth is being cleared, or the sphenoidal sinus opened, a sponge may be placed in the post-nasal space as described above until the operation is completed. During the operation upon the maxillary sinus through the canine fossa, a sponge placed between the last molar teeth and the cheek on the same side, and frequently renewed, will keep any blood from entering the pharynx. In operations upon the naso-pharynx, it is a wise precaution, when much bleeding is anticipated, to perform a preliminary temporary laryngotomy and plug the pharynx with a sponge (see p. 358). The trachea and lungs can also be protected from blood invasion during operation by employing Kuhn's intubation tampon (Fig. 203). This is on the principle of O'Dwyer's intubation tube. A hollow intubation tube is firmly fitted in the larynx; from its upper end a flexible tube is led outside the mouth: through this the patient breathes and the general anæsthetic is administered, while no blood can descend through it, nor through the larynx, to the lower air-passages.

In many proceedings security is attained by rolling the patient well over to one side, so that the blood runs out of the corner of the mouth, or collects in the cheek, from which it can be sponged. A good deal of blood is also swallowed. This may be vomited as consciousness returns; if not, an aperient should be given within 24 hours to prevent gastro-intestinal sepsis.

The descent of blood into the trachea and lungs, if sudden and copious, may cause immediate asphyxia; or, if less abundant, it may cause septic pneumonia. When it occurs, the anæsthesia should be stopped, and the patient rolled well over on to his face or inverted, until the breathing is quite unobstructed. After all nose and throat operations it is a wise precaution for the patient to be kept on his side, the head on a low pillow, and face downwards, while the body is arranged in the gynæcological position.

SHOCK

Shock, particularly in operations on the nose, is apt to be marked in young children and in elderly persons. It is for this reason that we try to avoid the removal of adenoids in patients under 3 years of age, or of polypi in those over 60; and that in all cases we endeavour to operate as rapidly as possible.

This possibility of shock is guarded against and treated in the usual way. The local application of cocaine and adrenalin—even in patients under a general anæsthetic—helps to avoid it,¹ and anæsthesia should

¹ G. W. Crile, *Journal Amer. Med. Assoc.*, June 17, 1905.

never be too deep or prolonged. When operating under local anæsthesia it is sometimes wiser not to attempt too much at one sitting, e. g. to treat only one side of the nose at a time. In certain conditions, and when a general anæsthetic is employed, it may be safer to try and complete treatment at one operation.

SEPSIS AND OTHER COMPLICATIONS

Deaths have been recorded after the simple use of the galvano-cautery, or the removal of nasal polypi, and of course are more to be feared after major operations, such as the radical cure of sinus suppurations.

Septic infection from nasal operations may spread to the accessory sinuses, meninges, ear, eye, tonsils, glands, gastro-intestinal tract, bronchi, and lungs. From the nasal part of the pharynx, the ears and the lower food and air tracts are chiefly threatened. The orbit may be invaded in operations on the ethmoid; the external muscles of the eye may be injured in the frontal sinus operation; and optic atrophy may be due to plugging of the ophthalmic vein.

While these accidents may sometimes be directly due to operation, it is well to remember that in treating such septic conditions as are entailed by nasal suppuration, the complications may only be precipitated by traumatism and may also be purely coincident. It is not to be forgotten that latent infection—of influenza, erysipelas, measles, scarlatina, diphtheria, or other disease—may develop immediately after an operation upon the nose or throat, and until its true character is recognized the operation is often unjustly blamed. Septic infection, in these necessarily exposed wounds of the air-passages, may be traced to insanitary surroundings.

ASEPSIS

The field of operation in rhinology can never be rendered completely sterile, and in many cases is particularly septic. Wounds through the mucous membrane cannot be protected with dressings in the usual way; so that the local methods of repair require particular study.

In the nose, when there is no suppuration, it is safer to make no attempt to purify the cavity, beyond cleansing the vibrissæ and vestibules. The Schneiderian membrane will not tolerate any antiseptic lotion of such a strength as to be effective, and weaker solutions only interfere with the action of the cilia, the protective power of the mucus, and other defensive arrangements of the nose. If pus, scabs, or foreign bodies exist in the nose, it should be well washed with a simple tepid alkaline solution.

But every care should be taken to purify the surgeon's hands, sterilize all instruments, and see that no contamination takes place during the operation. This is assisted by having the patient's head surrounded by a carbolized towel, and his face, moustache, and beard well washed, for the surgeon's hands and instruments come in frequent contact with these parts.

AFTER-TREATMENT

After all intranasal operations everything should be avoided which interferes with the drainage, ventilation, and natural repair of the region. Protective dressings cannot be employed, and we have in most cases to aim at healing under a blood-clot. Tags of semi-detached tissue and loose clots of blood are removed, but otherwise the parts are disturbed as little as possible. For the first two or three days the nose may be left alone, and if there be no bleeding the patient is encouraged to breathe through it. When there is much formation of thick mucus, or blood-clots or sloughs are loosening, a tepid alkaline lotion can be used. The pain of stiffness or dryness in the nose is relieved by an ointment or an oily spray.

Adhesions are apt to form between the septum and the lateral wall when opposing surfaces are injured by the galvano-cautery. They may occur in narrow cavities after cutting operations. If an adhesion be seen to be threatening in the first few days, it should be broken down with a probe, and strips of gauze or plates of white celluloid introduced daily until healing takes place. If it forms later, it is wiser to wait until the fleshy bridge becomes less vascular and contracts, when it may be divided with a knife or the galvano-cautery at a white heat, and the opposing surfaces are then kept apart as described.

All post-operative conditions in the nose and throat will heal more rapidly and pleasantly if the patient be freely exposed, day and night, to abundance of fresh air; and while fatigue is generally to be avoided, the sooner the patient is out of bed and in the fresh air, the better for him. Our inability to operate under aseptic conditions should make us more careful to raise the resistance of the individual by general care, and to protect him from external dangers.

CLEANSING THE NOSE

The simplest and safest method of cleansing the nose is by blowing it,—one nostril at a time. Sometimes it is required to hawk any discharge backwards and expel it through the mouth.

Watery lotions are frequently required to assist in cleansing the nose. Strong antiseptics and astringents must be avoided. All nose

lotions should be alkaline, and isotonic with the blood plasma. These requirements are met by prescribing one or more alkalis (bicarbonate of soda, borax, salt, &c.), in the strength of about 5 grains to the ounce. They may be rendered more pleasant by the addition of white sugar or glycerine. The addition of a small amount of some mild antiseptic—menthol, thymol, oil of eucalyptus, carbolic, sanitas, listerine, &c.—may give a pleasant flavour. But all antiseptics have a slight irritant action which is disagreeable if there be an intact mucosa, although they may be more helpful in certain cases of ulceration or intranasal sepsis. When the Schneiderian membrane is more or less damaged, when there are foreign bodies, sloughs, necrosis, &c., in the nasal chambers, these or similar antiseptics can be employed, though always with an alkaline basis.

All nose lotions should be employed tepid. They may be sniffed, irrigated, sprayed, or syringed into the nostrils. Crusts, scabs, and sloughs may have to be removed from the nose with forceps, after its sensitiveness has been deadened with cocaine; peroxide of hydrogen will help to detach them.

AFTER-RESULTS

Incomplete operation may be unsatisfactory in many ways. Thus, nasal obstruction may be unrelieved: foci of suppuration may be left in the accessory sinuses: portions of adenoid growth or tonsils left behind may continue to give trouble: malignant growths may not be extirpated freely enough. On the other hand, operations may fail to relieve, or even produce a worse state of affairs, if too much tissue be sacrificed. This is important as regards the nose, owing to the important respiratory and defensive function of its mucous membrane. It is a good rule to injure the inferior turbinal as little as possible, otherwise a condition of crusting rhinitis may be set up, with secondary atrophy in the pharynx and larynx.¹

Much judgement is required in adapting the suitable operation to each case. While in some instances one or more small interventions are all that is required, in another a well-planned and more extensive operation may be indicated. In any case, the advice of Semon should be kept in mind, viz. that the magnitude of an operation should not exceed the gravity of the symptoms calling for relief.

¹ W. H. Stewart, *Proc. Laryngol. Soc. Lond.*, March 5, 1898, p. 57.

CHAPTER II

OPERATIONS FOR INJURIES, DEFORMITIES, FOREIGN BODIES, AND RHINOLITHS: OPERATIONS UPON THE CONCHÆ (TURBINALS): OPERATIONS IN SYPHILIS AND LUPUS

OPERATIONS FOR INJURIES TO THE NOSE

THE external injuries of the nose belong to general surgery. It might be well to recollect that the fleshy end of the nose may be completely detached, and yet, if carefully and promptly replaced, perfect union will occur.¹

FRACTURES OF THE NASAL BONES AND SEPTUM

Setting a recent fracture. One or both nasal bones may be displaced, causing a flat bridge with a sharp ridge on either side.

In the septum fracture generally takes place in the quadrilateral cartilage, or displacement occurs at its junction with the vomer or maxilla. It may be accompanied by a hæmatoma (see p. 461), and the occurrence of epistaxis shows that it is really a compound fracture. Care should therefore be taken not to infect the wound in the nose, and the patient should be warned on the subject.

The application of cocaine and adrenalin may allow of careful inspection of the septum. But, as the exact condition of things is masked by swelling, it is nearly always advisable to administer a general anæsthetic. Crepitus can rarely be made out. A hæmatoma is dealt with as directed (see p. 461). If there be any displacement of the septum—and it generally takes place towards the side on which there is already some convexity or depression of the nasal bones—the parts should be raised into place by manipulation with the little finger in the nostril. A flat-bladed forceps, like those of Adams, may be used. One blade in each nostril will straighten the septum and, at the same time, raise the whole nose into place. Small pencils of sterilized cotton-wool, smeared with vaseline (see p. 458), are then carefully packed up into the roof of the nose and kept there by Meyer's vulcanite tube (Fig. 223). They are changed every 24 or 48 hours for a week or so. The vomer is rarely fractured, although much callus is often thrown out in the displacements which occur between it and the cartilage.

¹ J. M. Renton, *Brit. Med. Journ.*, December 16, 1905.

Recent cases require no splints. In fact, if the displacement be promptly reduced—under general anæsthesia—the restored parts will generally maintain their position.



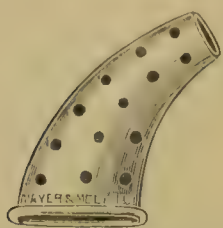

FIG. 223. MEYER'S
HOLLOW VULCANITE
NASAL SPLINT.

Elevating an old fracture. In neglected cases it may be necessary to re-fracture the nasal bones, and when these are replaced an external splint may be necessary. This can be made of plaster of Paris ; or the outside of the nose may be covered with a piece of heavy adhesive plaster, and outside that a shield of tin, copper, or, preferably, aluminium.¹

Fracture of the ethmoid is, fortunately, rare. When it occurs it is apt to run into the cribriform plate, and be associated with the escape of cerebro-spinal fluid and other indications of fracture of the anterior fossa of the skull.

OPERATIONS FOR CONGENITAL OCCLUSION OF THE NOSTRILS

Operation for congenital occlusion of the anterior opening. *If the web obstructing the nostril be thin and membranous, and of low vitality, a simple and effective method is to destroy it with the galvano-cautery. It is best to spread the treatment over several sittings, so as to diminish the local reaction. The application of cocaine may not be sufficient to numb the pain, as the tissue of the obstructing web is more allied to skin than to mucous membrane. It should therefore be punctured quickly in two or three places, with a sharp cautery point raised nearly to a white heat. If the patient be nervous it may be well to administer nitrous oxide gas.*

After the operation the nasal orifice is kept distended until healing has taken place by wearing Meyer's vulcanite tube in it or short lengths of full-sized rubber drainage-tube, well smeared with boric, aristol, zinc, or similar ointment. These simple nasal dilators are changed once or twice daily, and the nostril is well cleansed on each occasion.

If the web obstructing the anterior naris be more fleshy in character (and it is more apt to be of this nature when it is incomplete), it may be necessary to remove it with a knife. So as to leave as much epithelial tissue as possible, and avoid retraction, the operation is done as follows, under local or general anæsthesia : A narrow, sharp-pointed instrument, such as a Graefe's or other ophthalmic knife, is used to puncture the web

¹ T. A. de Blois, *Trans. Amer. Laryn. Association*, 1900, p. 12.

from before backwards, and it is then made to sweep round the obstructing diaphragm, while gradually cutting its way towards the central lumen. The tongue of skin thus formed can be used as a graft to cover most of the raw surface. The restored anterior naris is kept patent, as already described, till healing takes place.

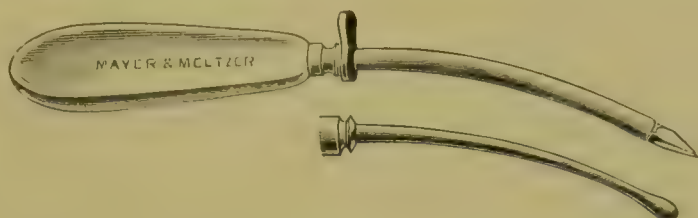

FIG. 224. KRAUSE'S TROCAR AND CANULA. For puncturing the maxillary sinus from the nose.

In some cases the following operation has been shown to be easy and effective: An incision is made at the junction of the web with the septum, keeping close to the latter and passing straight down to the floor of the nose. On the outer side a similar incision is made, but sloping

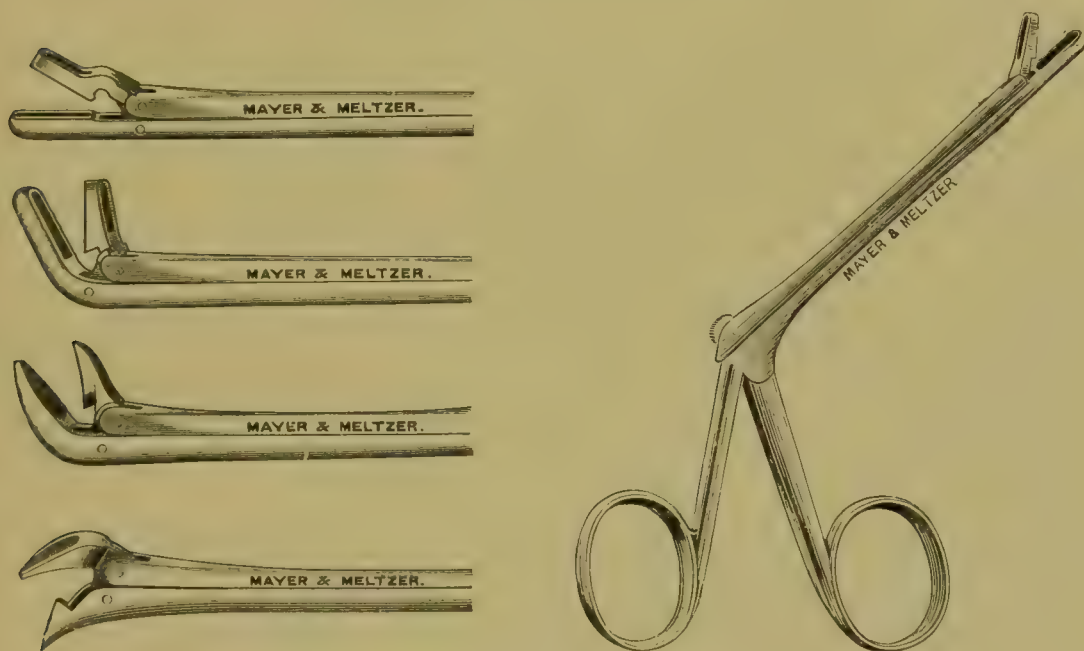

FIG. 225. NASAL PUNCH-FORCEPS.

somewhat outwards. The flap formed between these two incisions is not cut off, but is bent backwards and fastened to the floor of the nose by a single horsehair stitch.¹

Operation for congenital occlusion of the choanæ. If the obstruction be not freely and completely removed it tends to

¹ G. K. Grimmer, *Proc. Royal Soc. of Med. (Laryngol. Section)*, April, 1908.

re-form. A general anæsthetic is required. Unless the operator is ambidextrous he will find it most convenient to stand on the patient's left hand, and to introduce his own left forefinger into the post-nasal space. This enables him to guide any straight, sharp instrument, such as an antrum drill (Fig. 262), Krause's trocar (Fig. 224), or a surgical bradawl, from the front of the nose until it presses against and breaks through the obstructing diaphragm in two or more points. If preferred, an electric trephine can be used, and often pressure with the tip of a pair of nasal punch-forceps will be sufficient. The latter, either straight or tip-tilted (Fig. 225), are then inserted through the nostril, and, still guided by the left forefinger in the post-nasal space, are employed to clip away all the obstruction. To prevent any possibility of this re-forming it is recommended by some surgeons that a small piece should



FIG. 226. POST-NASAL FORCEPS.

be nipped out of the posterior margin of the bony septum. This can be done with the beaked punch-forceps of Grünwald (Fig. 225), passed through the nose, or with a pair of Loewenberg's post-nasal forceps (Fig. 226) introduced through the mouth. In either case their action is controlled and directed by the operator's left forefinger in the post-nasal space.

No special after-treatment is required. The patient should be ordered a tepid alkaline nose lotion, and should be encouraged to make use of the nasal air-way and acquire the habit of blowing the nose.

REMOVAL OF FOREIGN BODIES FROM THE NOSE

It might be helpful to remember that foreign bodies not only enter the nasal cavities (1) through the anterior nares, but also (2) through the choanæ, or (3) by penetration through the walls. They may also arise (4) *in situ*, as in the case of sequestra and rhinoliths. The last group will be considered separately.

A foreign body, if small, may form the centre of a rhinolith.

Operation. Great care and gentleness are required in the removal of foreign bodies from the nose. The extraction should never be attempted blindly, or forcibly, or hurriedly. A little delay to make necessary

arrangements does no harm. If a child will not submit to examination it is much better to employ a general anæsthetic so as to complete examination and, if found necessary, extraction at the one sitting. If the nose be not well illuminated and opened with a nasal speculum, groping about in the dark will only do further damage and result in disappointment.

In adults removal can generally be carried on under cocaine. The nostril is cleaned with cotton-wool, and if the extremity of the probe used for detecting the presence of a foreign body be curved to a right angle, it will also serve for gently levering or displacing it forwards. With a small pair of nasal dressing forceps (Fig. 227) it can generally be firmly seized and gently extracted, care being taken not to include any

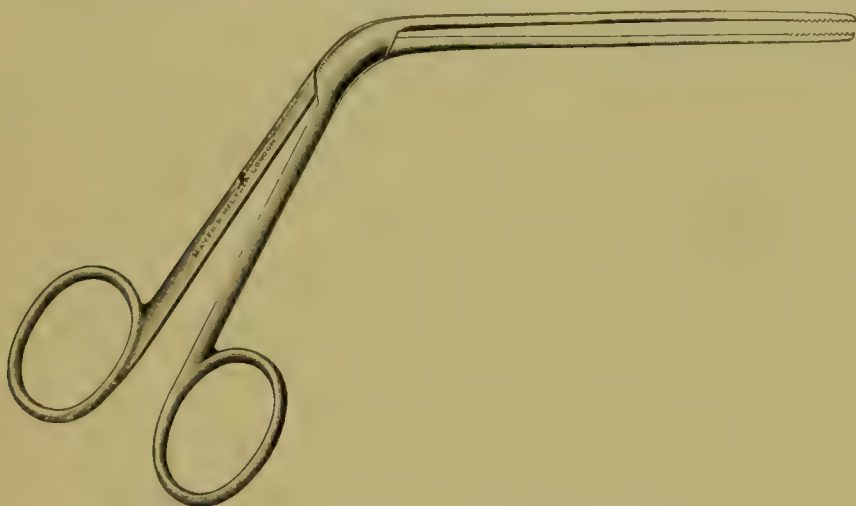

FIG. 227. NASAL DRESSING FORCEPS.

of the mucosa, nor to drag the foreign body out regardless of the sinuities of the cavity. Lister's ear hook is a most useful instrument. Sometimes a nasal snare will help to extract the substance or to tilt or drag it into a better position.

Unless coated with solid accretions there is never any need to break up a foreign body; anything small enough to slip into the nose is small enough to be extracted entire. If it should be found impossible to remove the body through the anterior nares, it may be pushed backwards into the post-nasal space, where the forefinger of the left hand is in readiness to prevent its falling into the gullet or larynx.

The usual warm alkaline lotion may be used to clear the nose, but liquid should never be forcibly injected into the nostril with the idea of thus expelling the foreign body. If the lotion be sent up the nasal chamber on the same side it will only drive the intruding substance farther in; if injected on the opposite side there is risk of otitis media.

In the case of small children it is sometimes recommended that a piece of muslin should be placed over the mouth, and that the practitioner should then apply his lips to those of the patient and by blowing forcibly through the mouth drive out the foreign body by the blast of air from the post-nasal space. Or the same principle may be applied by insufflating the air from a Politzer's bag through the opposite nostril. Both plans are alarming and seldom effective.

The *after-treatment* consists of some simple cleansing lotion and soothing ointment.

REMOVAL OF RHINOLITHS (NASAL CALCULI, OR CONCRETIONS IN THE NOSE)

These concretions are almost unknown in children, in whom foreign bodies are met with most frequently. A general anæsthetic is, therefore, not so often required, otherwise the remarks on the removal of foreign bodies will be found to apply to the extraction of calculi. With the help of cocaine and good illumination they can easily be removed with a strabismus hook, Lister's ear hook, or a pair of fine probe-pointed nasal forceps with serrated extremities. In some cases where the calculus has sent prolongations into the recesses of the meatus, it might first be necessary to crush it. In that event a general anæsthetic may be required.

The *after-treatment* consists in simple cleansing measures. Subsequent syringing of the nose should be done from the opposite side.

OPERATIONS UPON THE CONCHÆ (TURBINALS)

Indications. In many cases of hypertrophic rhinitis it is necessary to remove portions of redundant conchal tissue. It is never desirable—and it can only rarely be necessary—to remove the whole of the inferior concha. 'Turbinotomy,' or amputation of the whole inferior concha, was recognized as an operation some years ago. But it was never generally accepted, as it was always realized that the highly important physiological functions of the lower concha could not be spared. Improved technique, particularly in being able to correct deformities of the septum without the sacrifice of any mucous membrane (see p. 451), now enables us to rectify nasal stenosis with the sacrifice of much less turbinal tissue.

The middle concha is not of so much importance in the physiology of the nose, and the whole of this body is not infrequently removed. This may be done not only because it is diseased, but even a healthy middle concha may require amputation in order to approach the accessory sinuses or diseases in the deeper regions of the nose. Part of the

healthy inferior concha may also require removal—as in the radical operation on the maxillary sinus.

As these operations will be referred to frequently later on, and as their performance enters into different groups of operation, they will be described first.

OPERATIONS UPON THE INFERIOR CONCHA

Amputation of the anterior end. **Indications.** The amputation may be required :

(i) On account of polypoid degeneration of the anterior extremity of the concha.

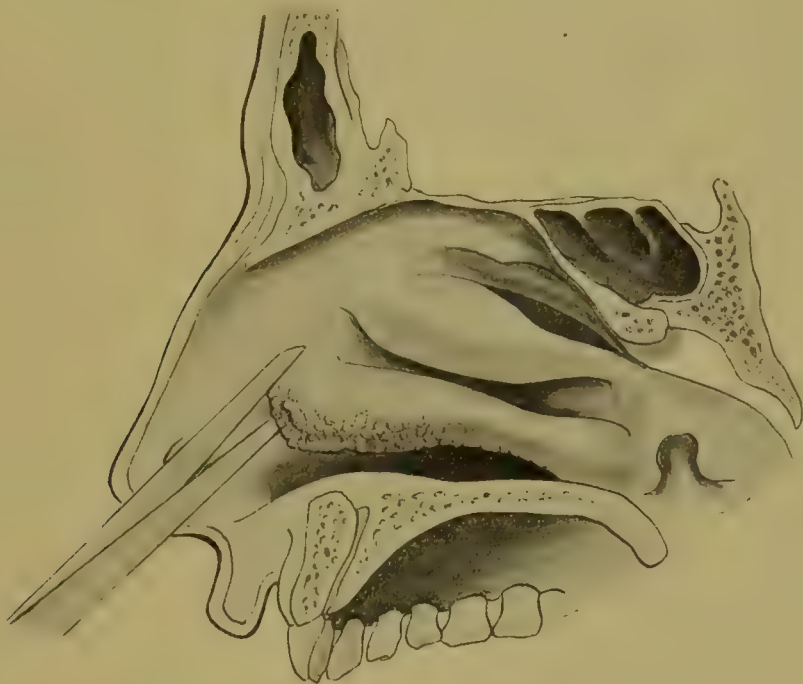

FIG. 228. FIRST STEP IN REMOVING THE ANTERIOR END OF THE INFERIOR CONCHA, WHICH IS SEEN TO HAVE UNDERGONE POLYPOID DEGENERATION.

(ii) To allow of access to the antro-nasal wall (see p. 481).

(iii) To avoid operation on the septum by relieving nasal stenosis.

Operation. The local application of cocaine and adrenalin (see p. 421) is sufficient.

Anæsthesia. With the patient sitting upright in a chair, and the nostril well illuminated, a pair of nasal scissors (such as Heymann's, Walsham's, or Beckmann's) are made to grasp as much of the anterior extremity as it is desired to remove, generally the anterior third (Fig. 228). The scissors are pressed very firmly against the lateral nasal wall, so as to divide the base of the concha as close as possible to its attachment.

If the scissors slip off the bone it should be divided with Grünwald's punch-forceps. The semi-detached extremity is then surrounded with a nasal snare, carrying a No. 5 piano wire, and cut through (Fig. 230).

It is well not to seize and twist off the anterior extremity, as this might lead to the ripping out of a larger portion than was intended. Besides, it might cause fracture of the base of the remaining piece of the inferior concha, and this might become displaced inwards so as to block the air-way more than ever.

After-treatment. It is well to check the hæmorrhage without the use of plugging. Some antiseptic powder—euophen, xeroform, formidine, aristol, &c.—if lightly insufflated over the wounded area, will assist in the

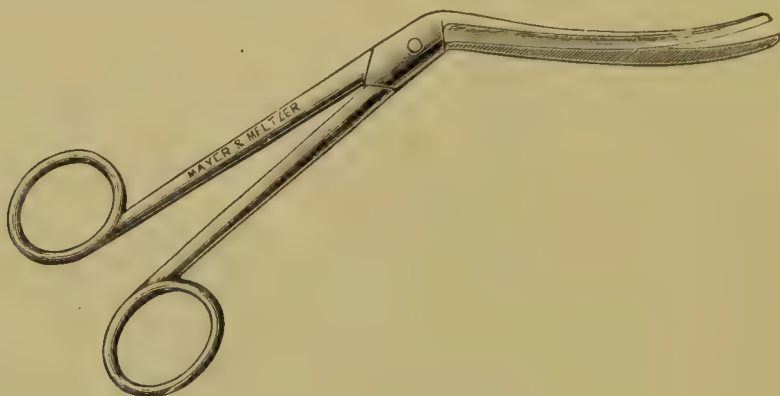

FIG. 229. NASAL SCISSORS.

formation of a protective scab. This should not be disturbed for some days, during which the nose is made comfortable by some menthol and boric ointment, or a paroleine spray. When the scab begins to break down its removal is assisted by warm alkaline lotions (see p. 427). The stump may require a few applications of nitrate of silver or other silver salt. There is no danger in this operation. Healing, as in other intra-nasal operations, takes from three to six weeks.

Amputation of the lower margin. Indications. This is not infrequently necessary when there is a general hypertrophy—as in the compensatory hypertrophy of septal scoliosis (Fig. 249)—or when the whole lower and lateral margin is occupied by papillary hypertrophies (Fig. 228).

Operation. The operation can be carried out under the local application of cocaine and adrenalin, but is frequently performed as part of some other operation under a general anæsthesia.

The steps have to be varied according to the degree and extent of the hypertrophic tissue requiring removal. When this is principally along the lower border of the concha it can be removed with one cut of a stout pair of nasal scissors (Fig. 229). Under good illumination

a blade is insinuated along the concavity, while the other passes between the convexity and the septum. Care should be taken that the direction of the scissors is parallel to the axis of the concha, and that the cut embraces only that portion of the lower area to be removed. The severed portion should be quickly seized with a pair of punch-forceps and lifted out, or the patient, if only under local anæsthesia, may be requested to blow it forward into a tray. Otherwise it is apt to become obscured in the outpouring of blood, and, if the patient is unconscious, to be sucked backwards out of sight. If, as not infrequently happens, the lower margin remains attached at its posterior extremity, a wire snare is threaded along over it so as to cut this through. When the papillary hypertrophy is more diffuse it is apt to be concealed in the concavity of the concha. From this hiding-place it can be partially dislodged with a probe and then cut off with a snare.

The after-treatment is similar to that for removal of the anterior end.

Removal of the posterior end. Indications. The posterior extremity of the inferior concha is very subject to a moriform hypertrophy, and some delicacy and skill are required in removing it.

Operation. The interior of the nose on the affected side should be treated with a weak solution of cocaine and adrenalin. The most disagreeable part of the operation is the introduction of the operator's finger into the post-nasal space. Hence the fauces should be freely sprayed with a 5 % solution of cocaine. This will deaden painful sensation, but it will not prevent the discomfort nor the nausea often induced.

It is well to avoid as much as possible the direct application of cocaine or adrenalin to the moriform hypertrophy itself, for it is an extremely vascular growth, and if much contracted it is more difficult to ensnare.

The operation may also be carried out under a general anæsthetic, when one is given for other surgical measures in the nose. In that case it is best to defer the removal of the moriform hypertrophy until the end—practically until the patient is commencing to recover consciousness—on account of the sharp hæmorrhage which is apt to accompany it.

The chief difficulty of the operation lies in the fact that the part to be operated on cannot be kept in view, either directly or indirectly, and that therefore success depends a good deal on delicacy of touch.

A nasal snare—such as that of Blake, Krause, or Badgerow—is threaded with No. 5 piano wire, and a loop left out a little larger than sufficient to grasp the growth. This loop is then bent over smartly towards the side to be operated on, and a slight kink is given to it. The loop is then slightly withdrawn within the barrel, and this again

brings it into a straight line. If now the snare be passed along the floor of the nose until the end of it is opposite the posterior extremity of the concha, and if the looped wire be slightly projected from the barrel, the loop will tend to curve outwards to the side on which it was kinked. In this way it will be felt to surround the moriform growth, which can then be cut off.

It must be confessed that this is not always successful, that there is no means of making sure that the snare is applied to the root of the growth, and that once the bleeding is started posterior rhinoscopy fails

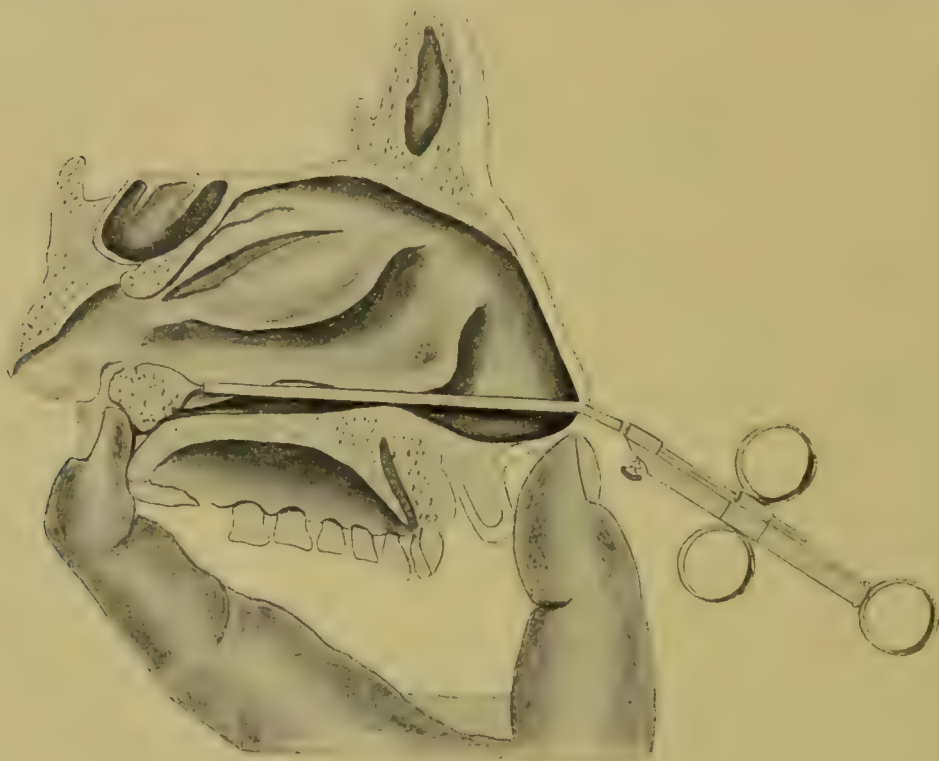

FIG. 230. AMPUTATION OF THE POSTERIOR END OF THE INFERIOR CONCHA.

to reveal if any of it still remains. It is better, therefore, to introduce the purified forefinger of the left hand into the post-nasal space, so as to define the growth and guide the loop of the snare over it. The nail of the same finger then keeps the wire close to the base of the hypertrophy, while the loop is drawn home (Fig. 230). The patient may then be relieved of the discomfort of the operator's finger in his throat, and may be given time to clear away the collected mucus. A little delay is advantageous, as it allows coagulation to take place in the large veins of the moriform growth. Some surgeons recommend that once the growth is strangled the snare should be left *in situ* for 10 or more minutes. This is irksome and unnecessary, and bleeding is seldom excessive if

the snare be not employed for cutting off the hypertrophy, but is used as follows: Once the loop is drawn firmly home so as to embrace the growth tightly, a few minutes' rest is given. Then, steadying the patient's head with the now disengaged left hand, the snare is plucked from the nose with a quick movement. This brings away the mulberry hypertrophy in its grasp, and frequently a strip of mucosa from the lower margin of the concha. No bone is removed in this operation. The bleeding may be very sharp at first, but generally ceases under the usual measures (see p. 422). Occasionally it is extremely troublesome, and as the bleeding surface overhangs the post-nasal space the only local pressure which is available is that of a post-nasal plug.

After-treatment. As secondary hæmorrhage is apt to be met with, the patient should be advised to leave his nose alone, neither blowing nor clearing it, nor using any cleansing measures for 48 hours. After that time he can employ the usual warm alkaline nose lotion. He should be warned against the habit of hawking backwards, as this would tend to a recurrence of the hypertrophy.

Prognosis. Great relief can generally be promised within a few days. There is no danger in the operation. The hæmorrhage may be troublesome, especially in men. The precautions described in the previous chapter are well worth observing (see p. 422).

Complete turbinotomy. Indications. As already remarked, it must be extremely rare for this operation to be required. Papillary hypertrophy chiefly attacks the lower and posterior parts of the concha, and these can be removed as described above, so that if the entrance of the nostril is made free by anterior turbinectomy, there will still be left a sufficient area of functionally active mucosa. If, however, almost the entire inferior concha be degenerated, or if it be replaced by malignant growth, it can be removed in the following way:—

Operation. Anæsthesia may be local or general. If no other operative procedure be required at the same time, the anæsthesia of nitrous oxide gas or chloride of ethyl will be long enough. Owing to the vascularity of the part, adrenalin should be applied for at least 30 minutes beforehand.

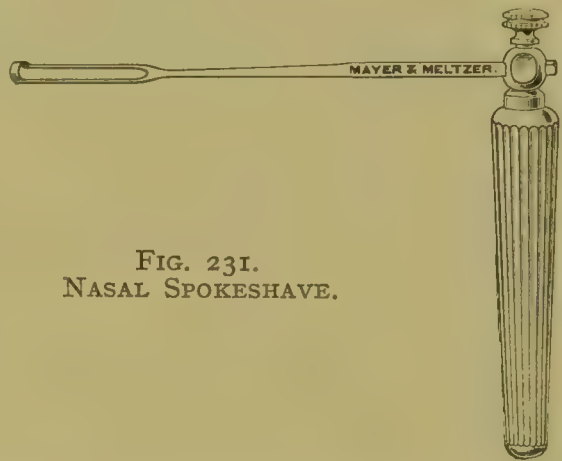

FIG. 231.
NASAL SPOKESHAVE.

Removal of the concha is easily and quickly carried out with Carmalt Jones's or Moure's spokeshave (Fig. 231). This is introduced, passed as far as the posterior extremity of the concha, and the edge is guided in place with the operator's left forefinger in the post-nasal space. With a sharp pull the spokeshave is then drawn forwards and the detached body can be lifted out with a pair of punch-forceps. Owing to the slope of the attached border it is seldom that the whole of the turbinal is removed. Those who are skilled in the use of this instrument can manipulate it so as to leave a good part of the attached margin of the concha, and the spokeshave can be used instead of the scissors for removal of the inferior margin. But its action is apt to be uncertain, and as it may unexpectedly rip out more than was intended, it is seldom employed nowadays.

After-treatment. After the removal of such a large portion of secreting surface the nasal secretion may dry into adhering crusts and scabs for some weeks—possibly for six or even eight. The scabs should be softened by the use of ointment or oily sprays, and removed by the free use of warm alkaline lotions. The even healing of the granulating surface requires watching; its progress should be inspected from time to time, as the surface may require touching with a weak nitrate of silver solution.

OPERATIONS UPON THE MIDDLE CONCHA

Indications. Amputation of the anterior end may be required for (1) simple hypertrophy, (2) cyst or empyema in the anterior extremity, (3) to gain access to the ostia of the various accessory sinuses, (4) as a first step to uncover the ethmoidal cells, and (5) as a first step in removal of ethmoidal polypi.

Operation. Local anæsthesia with cocaine and adrenalin is sufficient, and the operation can be carried out with the patient sitting in the examination chair. It frequently forms part of some other intranasal operation which is performed under a general anæsthetic, but the preliminary application of cocaine and adrenalin should still be carried out (see p. 420). If the pieces of gauze soaked in the cocaine-adrenalin mixture be carefully tucked up on each side of the head of the concha, the part to be removed is generally well exposed. With a pair of Grünwald's punch-forceps (Fig. 225) or Panzer's scissors (Fig. 229), the anterior attachment to the lateral wall is cut through (Fig. 232) so as to free the end, around which a cold wire snare can be passed and the extremity removed (Fig. 233). In cases where it is difficult to introduce the punch-forceps under the attachment of the middle concha the blades may be applied to the lower margin, about half an inch from the anterior extremity



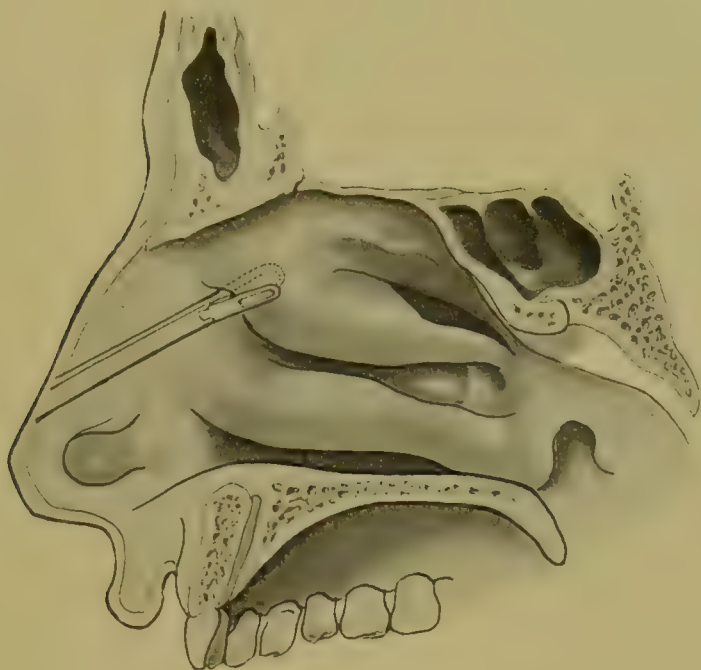

FIG. 232. FIRST STEP IN THE REMOVAL OF THE ANTERIOR END OF THE MIDDLE CONCHA.

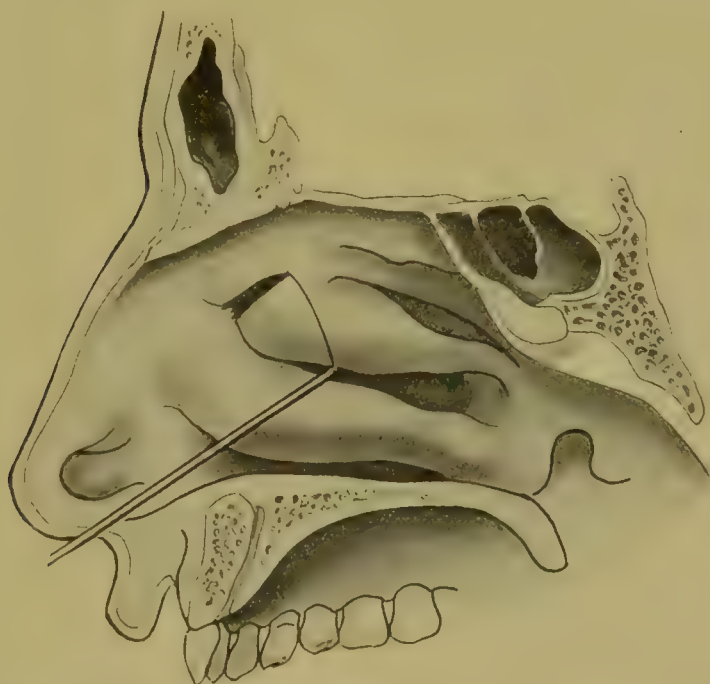

FIG. 233. SECOND STEP IN THE REMOVAL OF THE ANTERIOR END OF THE MIDDLE CONCHA.

so as to bite out a wedge. Into this the loop of the wire snare is inserted and the head of the concha can easily be snared off.

The snare is generally recommended as being safer than the punch-forceps. There is certainly a risk attending any slip in manipulating the latter in this region, more so, indeed, than in the deeper ethmoidal regions, for in the anterior part of the nasal roof the cerebral floor dips down lower than it does posteriorly, and the nasal fossa in the anterior part of the middle meatus is very narrow, so that if the forceps slipped they might impinge on the cribriform plate.

But when the middle concha is softened and broken down by disease it is as safe, and it is certainly more convenient, to take out a wedge from its centre, as directed above, and then with a pair of Grünwald's or Luc's forceps to twist out not only the anterior extremity, but also the posterior half. The latter part can also be removed with a spokeshave, as directed for the inferior concha (see p. 439).

After-treatment. There is not the same tendency to crusting as occurs after operation on the inferior concha. Hæmorrhage is also less troublesome. Plugging is therefore the less likely to be required, and should always be avoided if possible, since it would interfere with drainage from the various accessory sinuses, and this operation is frequently required when their contents are particularly septic. The best plan is to leave the nose severely alone for 48 hours, and then to clear it gradually with the help of warm alkaline lotions.

OPERATIONS FOR THE RESULTS OF SYPHILIS

Sequestrotomy. The discovery of a syphilitic sequestrum always calls for active treatment.

Operation. If the sequestrum be not loose we must wait until it is movable. Its detachment will be expedited by mercurial inunctions or injections, and suitable local cleansing and disinfecting measures. As soon as any movement can be detected in the dead mass we can proceed, under cocaine, to detach it. Various forms of polypus forceps and bone-pliers may be required, and the necrosed bone has to be raised from its bed by a variety of lever and to-and-fro movements. Several sittings may be necessary, but this is inevitable, as any violent measures are soon arrested by hæmorrhage. When the necrosed bone has been mobilized it may be too large for extraction through the nares; such a mass as the greater part of the body of the sphenoid has sometimes necrosed *en bloc*. In such cases the dead bone must be broken up *in situ* and then removed piecemeal through either the anterior or posterior orifices. Very rarely Rouge's operation may be required (see p. 470).

Operations for post-syphilitic adhesions of the velum.

So long as there is an adequate passage for nasal respiration it is best to leave any slight degree of stenosis alone. When there is complete atresia, and when mouth-breathing, deafness, or other consequences develop, some effort at relief should be made.

Operation. Under chloroform, and with the hanging head, W. G. Spencer¹ separates the soft palate from its adhesion to the posterior pharyngeal wall, draws it forwards, and fixes it by two silk sutures to the muco-periosteum of the hard palate. Tilley carries out the same principle by threading the soft palate on both sides with strong silver wire and anchoring it to the incisor teeth. The wires cut out in 10 to 14 days, but by this time considerable healing will have taken place over the raw surfaces from which the adhesions had been separated.²

After freeing the soft palate, H. B. Robinson prevents it from again uniting by the following method: 'A piece of lead plate is cut the full breadth of the nasal part of the pharynx and bent so that one arm rests on the dorsal surface of the soft palate, and the lower one on the buccal surface, the cut margin being received between the plates and apposed to the bend, and so kept away from the pharyngeal wall.' The piece of lead is kept in place by silk threads attached to the four corners, two passing forward through the nostrils and two through the mouth. The lead plate is not removed for a fortnight.³

Whatever method is employed to enlarge the stricture, dilatation must be kept up for some time by the frequent passage of the forefinger, a palate hook, or a dilatable bag.

Results. Stenosis of the passage from the nasal part of the pharynx to the oral part of the pharynx, caused by syphilitic adhesions between the soft palate and the posterior pharyngeal wall, is one of the most difficult affections in this neighbourhood to operate on with satisfactory results. The cause of disappointment lies in the low vitality of specific scars and their well-known tendency to contract.

Surgical measures are sometimes required for the damage left by syphilis during the healing process.

The saddle-back deformity of the external nose is best corrected by subcutaneous injection of paraffin (see Vol. I, p. 681).

Perforations in the hard or soft palate may require operation to close them (see Vol. I, p. 717).

¹ *Proc. Laryngol. Soc., London*, vol. v, November, 1897, p. 4.

² *Ibid.*, vol. x, March 6, 1903, p. 81.

³ *Ibid.*, vol. xiv, June, 1907, p. 106.

OPERATIONS FOR TUBERCULOSIS

Tuberculosis only occurs in the nose in the mitigated form of lupus. Surgical interference is frequently called for, generally in the form of curettage or the application of caustics.

The most satisfactory caustic is the galvano-cautery point, applied under cocaine, and at repeated sittings.

Curettage is required in more advanced cases. Chloroform is always required. Not only should all soft and diseased tissue be scraped away with a Volkmann's spoon, but the curettage should be carried on vigorously until a healthy and resistant area has been reached. It is rare for too much tissue to be removed, whereas recurrences are only too frequent.

CHAPTER III

OPERATIONS UPON THE NASAL SEPTUM

OPERATIONS FOR DEFORMITIES

REMOVAL OF SPURS

Indications. A spur or ledge, uncomplicated with deviation of the septum, occasionally requires removal. It will generally be found in the lower meatus, at the junction of the quadrilateral cartilage and ethmoid with the superior maxillary crest and vomer.

Operation. The operation can be carried out painlessly and bloodlessly under cocaine and adrenalin. The galvano-cautery, trephine, and



FIG. 234. CRESSWELL BABER'S NASAL SAW.

spokeshave should be avoided. An incision is made from behind forwards along the summit of the projection, and the muco-perichondrium is turned upwards and downwards. (For particulars as to reflecting these flaps see p. 453.) A straight, fairly stout nasal saw (Fig. 234) is inserted below the projection, and, while the patient's head is steadied with the left hand, the saw is carried inwards and upwards with short, swift movements. During the first of these the cutting edge should be directed obliquely towards the opposite nostril so that the saw gets a good bite into the base of the spur. Otherwise, if simply directed vertically the resistance it meets with is likely to send it obliquely outwards, and the obstruction will be imperfectly removed. This defect will be the more apparent later on, when some heaping up of scar tissue is sure to take place over any trace of projection. In other words, in order to remove a spur flush with its base it is necessary to cut deeper than the base. At the same time it is important to avoid button-holing the septum by cutting into the opposite nostril.

When the spur lies close along the floor of the nose it may be necessary to direct the saw from above downwards. The result is not so satisfactory, and the removal may have to be completed by seizing and twisting off the

semi-detached spur with a pair of polypus forceps, or stripping it forwards with a spokeshave.

After-treatment. The reflected flaps of muco-perichondrium are replaced and maintained in position for 48 hours with plugs of cotton-wool. Subsequently a warm alkaline nasal lotion and a little ointment may be required.

Perforating the septum. It will be seen that if a spur is associated with a convexity of the septum to the same side it will be very difficult to remove the projecting obstruction adequately without cutting into the concave side of the septum, and so producing a perforation. Some surgeons even recommend that this should be done intentionally, and maintain that the resulting perforation seldom gives any trouble. This may be true in some cases, and the result is sometimes fairly good. But we have more completely satisfactory methods at our disposal; the perforation method does not relieve the majority of cases, and it interferes with the subsequent performance of more perfect operation. It can therefore only be approved of when the surgeon has not acquired the technique of the submucous resection operation (see p. 451).

Operation. When it has been decided to produce a perforation it is carried out with the nasal saw, as described for the removal of spurs (see p. 445). The saw is introduced so as to embrace as much as possible of the projection.

After-treatment. The drying and scabbing of discharge along the margin of the perforation is apt to give trouble for some weeks. This inconvenience is the more marked the nearer the perforation approaches to the anterior nares. It must be met by careful and repeated cleansing and lubrication of the nasal chambers. Any scabs should be carefully softened with hydrogen peroxide, lifted off the edge of the perforation, and any underlying ulceration treated with applications of nitrate of silver, argyrol, &c.

OPERATIONS FOR SIMPLE DEVIATION

It is very rare to find a deviation of the nasal septum without some accompanying spur or ledge. It is still more rare to meet with a deviation which is entirely limited to the cartilaginous septum; there is nearly always some bony formation in the deformity, contributed by the nasal spine of the maxilla, the vomer, or the perpendicular plate of the ethmoid, or by all three. Hence the limited field of application for the various operations which have been designed for 'straightening the cartilaginous septum'. In the few cases where the deformity is almost entirely cartilaginous these operations are only partially successful in overcoming its resiliency. They will therefore be only briefly considered.

Gleason-Watson operation. For a thorough performance this operation requires a general anæsthetic. The scheme of the operation is to make a **U-shaped** incision around the convexity, leaving it attached above. The flap of cartilage is then pushed through the **U-shaped** opening into the concave side. As its bevelled edge is larger than the button-hole in the septum it will be to some extent prevented from slipping backwards (Fig. 235). This tendency may also be combated by an attempt to snap through the base of the flap of cartilage, and by careful packing of the formerly obstructed nostril. The operation is performed with a nasal saw, carried from below upwards, and maintained carefully in the antero-posterior axis of the septum.



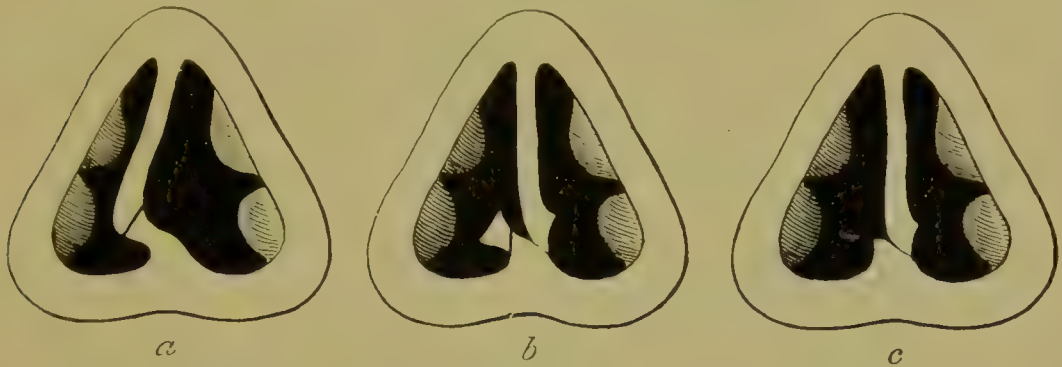

FIG. 235. THE GLEASON-WATSON OPERATION FOR DEFORMITY OF THE SEPTUM. *a* shows the incision made from the stenosed nostril, and below the convexity; *b* represents the septum as pushed into the free nostril; and *c* shows the result after subsequent removal of the spur

Asch's operation. The resiliency of a deviated cartilaginous septum is more completely overcome by this method of operating. It requires a general anæsthetic.

By means of appropriate cutting scissors (Fig. 236) a cruciform incision is made over the summit of the convexity of the deviation, so that we have four triangular flaps meeting at the point of greatest stenosis. By means of the finger introduced into the obstructed nostril, or suitable septal forceps, these four flaps are snapped across at their bases so as to overcome their tendency to spring back.

Into the formerly obstructed nostril is introduced a Meyer's vulcanite hollow splint (Fig. 223), a Lake's rubber splint (Fig. 237), or a gauze packing. This should be retained for 48 hours. Afterwards it will require daily changing and cleansing, possibly for several weeks. In the opposite nostril a lighter support will serve to keep the ends of the fragments *in situ*.

Moure's operation. According to its author this operation can be

carried out under local anæsthesia, but it is generally advisable to employ some such general anæsthetic as nitrous oxide or chloride of ethyl. By means of suitable scissors one incision is made through the septum

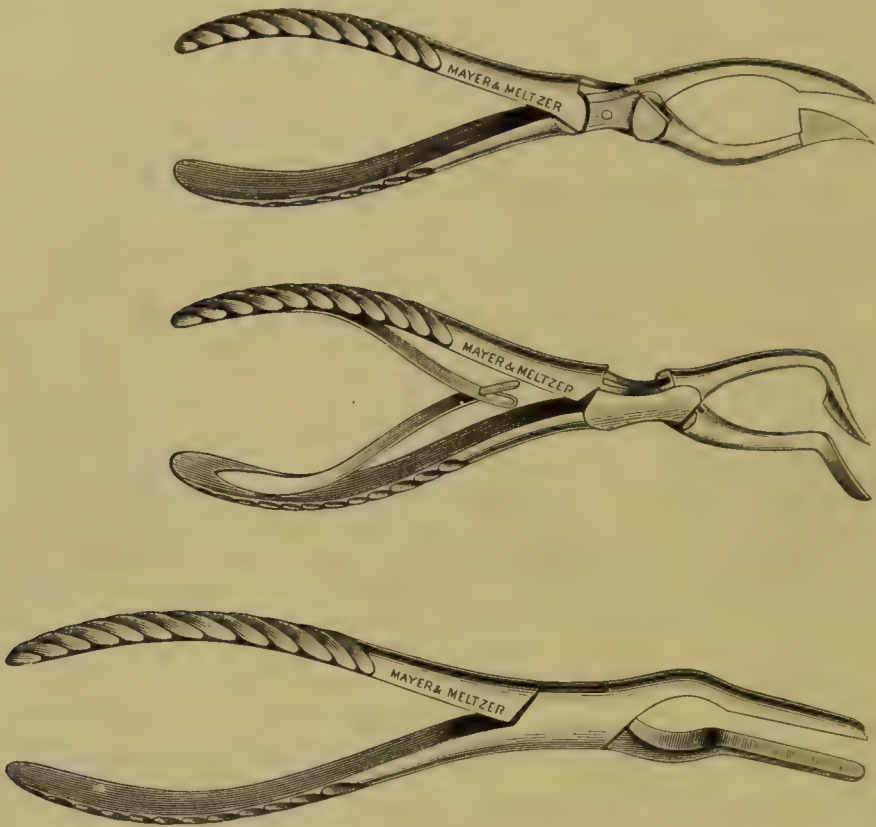

FIG. 236. ASCH'S CUTTING SCISSORS. Employed in the operation upon the septum.

parallel to the bridge of the nose and above the prominence of the deviation, and by another parallel to the floor of the nose the septum is divided below the deviation. This is now only fixed at its anterior and posterior extremities, but has been rendered more movable from side to

side. By means of a specially designed dilator and splint the septum can be moulded into a good position, and maintained there until healing takes place.



FIG. 237. LAKE'S RUBBER SPLINT.

The conditions in which any of these operations can prove

suitable are rarely met with. In the worst forms of stenosis from septal deformity they are useless. At the best they can never completely remove it. In one of them a perforation is made on purpose, and in the others it not infrequently is produced unintentionally. The objections to a

perforation have been described (see p. 446). Hæmorrhage, shock, and prolonged and painful after-treatment are important drawbacks. A dry scabby condition of the septum may be produced, and the patient may complain more of this than of his previous nasal stenosis ; indeed, he may find that the stenosis is unrelieved and that a constant source of irritation has been added to it.

The perforation operation should only be employed when the patient is in circumstances where a complete submucous resection cannot be carried out. The Gleason-Watson operation is unsuitable where the deviation reaches high up. It should be avoided if it is seen that the perforation will have to be brought close forward to the anterior nares.

Another objection is that any of these operations, particularly the production of a perforation, will greatly increase the difficulties and diminish the benefits of the subsequent complementary operations which are only too often required.

Asch's operation is easily carried out, and may be practised by those who have not mastered the technique of submucous resection (see p. 451). Moure's operation is easily and quickly performed, and where a well-marked deviation of the anterior part of the cartilaginous septum is met with, it will give considerable relief.

OPERATION FOR COMBINED BONY AND CARTILAGINOUS DEFORMITY

Submucous Resection (Window operation)

This is the most perfect operation we at present possess for the cure of deformities of the nasal septum. It has largely supplanted those already outlined ; it is suitable for the most extreme degree of deformity ; and it will secure complete relief to the symptoms produced, whether they consist of stenosis of the air-way, obstruction to discharge, or reflex effects.

The design of the operation is to excise all obstructing cartilage and bone, with any projecting spurs or ledges, while preserving intact the mucous membrane on each side. It has been brought to its present degree of perfection chiefly by the work of Killian and Freer.¹

Indications. The special indications of this operation would appear to be :—

1. Cases where it is desirable to establish normal nasal respiration and remove mouth-breathing, with its numerous consequences.

2. Correction of the disfigurement caused by the lower end of the quadrilateral cartilage projecting into one nostril.

¹ For bibliography and more detailed description, see StClair Thomson, *Med.-Chir. Trans.*, vol. lxxxix, 1906 ; *Lancet*, July, 1906 ; and *Brit. Med. Journ.*, vol. ii, 1906.

3. Cure of headaches or reflex neuroses of nasal origin.
4. The relief and treatment of Eustachian catarrh.
5. Facility for treating nasal polypi and affections of the accessory sinuses.

Objections to the operation. (a) That the excision of a large part of the septum may lead to flattening or deformity of the nose. This objection is groundless. A strip of septal cartilage is always left above, beneath the crest of the nose. Falling in of the bridge of the nose could only be consequent on entire removal of this 'bowsprit' of cartilage, or from its destruction through the wound becoming septic. No deformity has occurred in my hands in over 200 operations. On the contrary, the appearance of the nose is generally much improved.

(b) That the operation entails greater risks from any subsequent blows on the nose. This objection has been met by the experience of Otto Freer in four cases where severe blows, causing epistaxis and occurring even within a week of operation, did not result in any damage to the fleshy septum, nor to the external appearance of the nose.¹

(c) That the operation is long and tedious. The duration of the operation depends on the nature of the case, the skill of the surgeon, and the difficulties met with—chiefly in the way of hæmorrhage. A simple deviation of the cartilaginous septum can be removed by this method in 10 to 20 minutes. Many beginners are apt to be content with such a partial removal. More time is required in completely removing bony deformities. Many cases take 30 minutes, and none need exceed an hour when once the necessary dexterity has been acquired. More time is taken up if fresh applications of cocaine or adrenalin have to be made, if bleeding be troublesome, and if one of the flaps should be punctured.

(d) That the operation requires special skill. This is a real objection to the popularization of the operation. It does not seem probable that it can ever pass out of the hands of those who are kept in daily practice in rhinological technique.²

(e) That the operation is unsuitable for children. Owing to the small size of the nasal chambers the operation presents greater technical difficulties before the age of sixteen. My own practice formerly was to await this age, and Killian used to advise that children under twelve were not fit subjects. But Freer held that the operation is proper for children at all ages, although with them the deformity tends to recur unless every vestige of it has been removed. Killian has now adopted this view, and

¹ *Annals of Otology, Rhinology, and Laryngology*, June, 1905.

² 'As all operators who know it will confess, the Fensterresektion of the septum belongs to the most extremely difficult intranasal operations.' Zarniko, *Die Krankheiten der Nase*, 1905, p. 300.

agrees that the operation may be performed on children even as young as four years of age.¹

Advantages of the operation. These may be summarized as follows :—

1. A general anæsthetic is not inevitable.
2. Hæmorrhage gives no trouble.
3. Absence of pain and shock.
4. No reaction. The post-operative temperature seldom rises above 99° F.
5. Absence of sepsis, with its possible extension to ears, sinuses, or cranial cavity.
6. No splints are required, and no plugs after the first 48 hours.
7. Rapid healing, without crust formation.
8. No risk of troublesome adhesions.
9. Short after-treatment.
10. Speedy establishment of nasal respiration.
11. Suitability for every variety of deformity of cartilage or bone in the septum which may require treatment.
12. No ciliated epithelium is sacrificed.
13. Accuracy of result can be depended on ; the prognosis is, therefore, the more definite.
14. If the external appearance of the nose be altered at all, it is in the way of improvement.

It will be seen that the above advantages cancel most of the drawbacks which were formerly so annoying in nasal surgery.

Contra-indications. 1. Elderly people are so accustomed to their nasal obstruction, and its secondary consequences are generally so fully established, that the benefits would be much less marked than earlier in life.

2. Serious or progressive organic disease. This does not apply to quiescent or arrested tuberculosis.

3. Active syphilis.

4. Lupus.

5. The operation should be postponed if the patient shows any symptoms of influenza, or of acute or infectious catarrh.

Operation. Submucous resection can be completely carried out under local anæsthesia, as described on p. 420. Killian and others secure local anæsthesia by submucous injection of cocaine and adrenalin (see p. 420), but I have found this method alarming to the patient, apt to produce disagreeable palpitation, and not superior to the method of superficial application already described, particularly if sufficient time is allowed for the mixture to act, and if a few cocaine crystals are allowed to dissolve over the site of incision some minutes before starting it.

¹ *Beiträge zur Anatomie, &c. des Ohres, der Nase, und des Halses*, Hefte 1-4, 1908.

In nervous subjects it is better to administer chloroform, not so much because of any pain they suffer, but because of the mental strain they are apt to feel in watching the various manipulations.

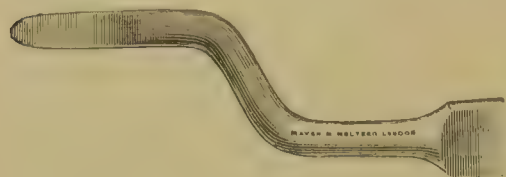

FIG. 238. BAYONET KNIFE.

mirror (see p. 419), although he can also operate successfully with an ordinary forehead reflector.

The incision. This can be made with a narrow scalpel, but a much



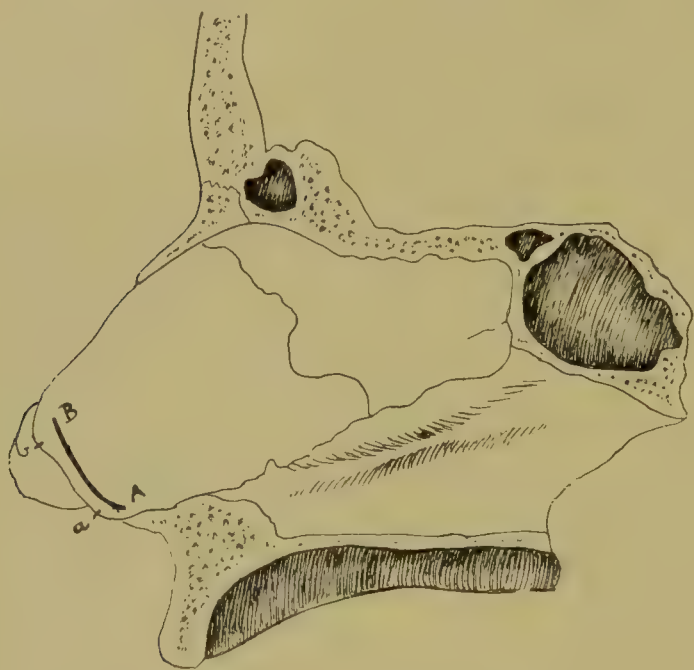

FIG. 239. INCISION FOR SUBMUCOUS RESECTION OF THE SEPTUM. The incision is made, on the convex side, from B to A. If the free end of the quadrilateral cartilage is displaced from behind the cutaneous part of the septum, and presents in one nostril, then the incision is made from b to a.

Position. The operation is best done with the patient horizontal on an operating table, with the head and shoulders well raised. His nose is then almost on a level with the eye of the surgeon, who is armed

with a frontal search-light or Clar's mirror (see p. 419), although he can also operate successfully with an ordinary forehead reflector. The incision is made from the side of the convexity, just anterior to it, and generally about half a centimetre behind the junction of the skin and mucous membrane (Fig. 239). It is started high up in the attic of the nose, and carried downwards to the floor. Sometimes it curves a little backwards below, but it is quite unnecessary to convert it into an L-incision by a second cut backwards. The incision, in its whole extent,

divides the mucous membrane and cartilage at one cut, but without puncturing or wounding the mucosa of the opposite (concave) side. In doing this the operator's forefinger in the opposite nostril serves as a useful guide (Fig. 240). In those cases where the lower free end of the quadrilateral cartilage is displaced from behind the cutaneous part of the septum into one nostril—commonly but erroneously described as 'dislocation of

the septum'—the incision is made directly over the exposed extremity (Fig. 239).

Raising the convex flap. With a small sharp elevator the muco-perichondrium is raised along the posterior edge of the incision. Great care must be taken not to pass the raspatory between the mucous membrane and the closely adhering perichondrium. The dead white, slightly roughened surface of the bare cartilage should be distinctly visible, and should not be coated with any soft, smooth, or pinkish perichondrium. Once the flap is well started a dull-edged detacher (Fig. 241) will readily undermine it by sweeping movements gradually advancing upwards and backwards. If possible the limits of the convexity should be passed, but it is well not to attempt to go round sharp projections, as it is there that perforations are apt to take place. It is easier at a later stage to strip the flap off crests or spurs.

Incision through the cartilage. If the cartilage has not already been completely cut through at the first incision it is now divided in the same extent as the cut in the muco-perichondrium, great care being taken not to button-hole the mucosa of the concavity.



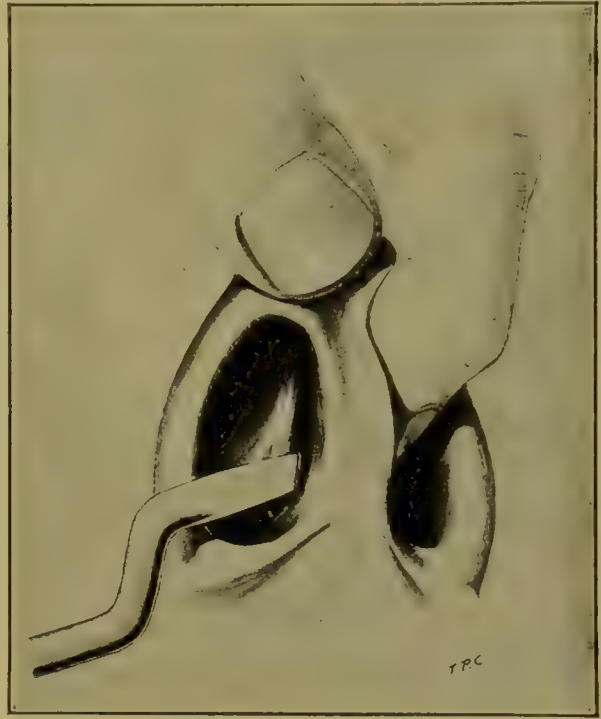

FIG. 240. MAKING THE INCISION FROM THE CONVEX SIDE IN SUBMUCOUS RESECTION OF THE SEPTUM. The forefinger of the left hand acts as a guard in the opposite nostril.

FIG. 241. DULL-EDGED DETACHER.

Raising the concave flap. The sharp elevator, followed by the dull-edged detacher, is introduced from the incision on the convex side. The muco-perichondrium of the concavity is now raised in the same way and with the same precautions already used on the convexity, the sharp elevator and then the dull-edged detacher being introduced through the

incision in the obstructed orifice, and manœuvred between the cartilage and the concave flap without puncturing the latter (Fig. 242).

Excision of the deviated cartilage. A long Killian's nasal speculum (Fig. 285), or the long Thudichum's speculum I have had made, is now introduced through the obstructed nostril, one blade being inserted on each side of the now denuded septum (Fig. 243). It is easy to see if the mucous

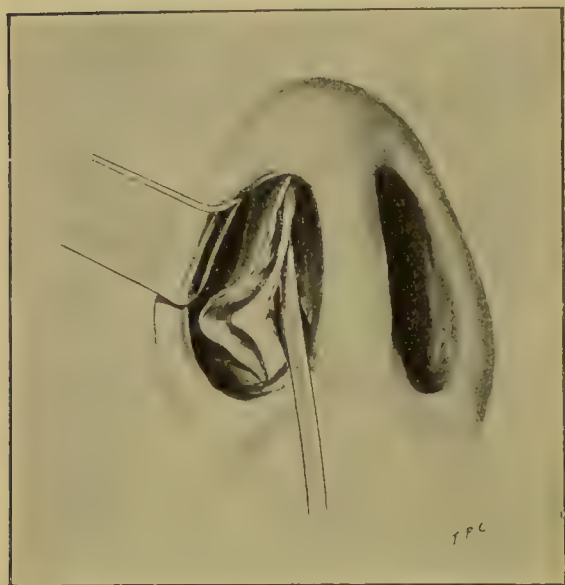

FIG. 242. DENUDATION OF THE SEPTUM IN SUBMUCOUS RESECTION. The muco-perichondrium has been raised from the convex side of the septum, and the cartilage has been cut through (from A to B in Fig. 239). The dull-edged detacher is shown separating the mucous membrane from the concavity of the deflexion.

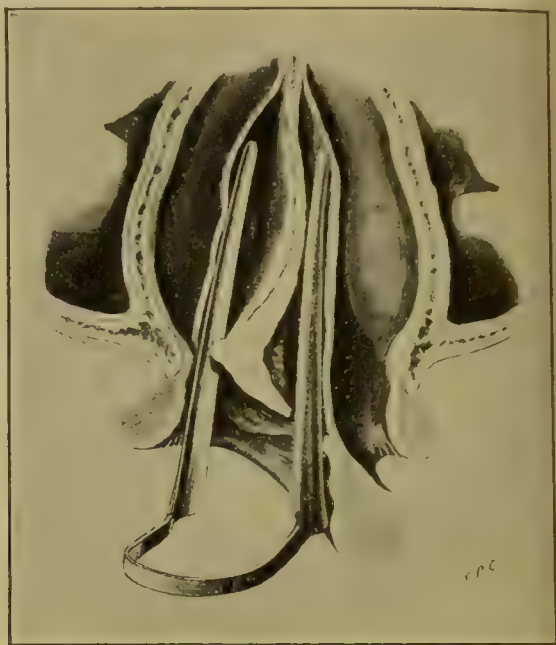

FIG. 243. COMPLETE DENUDATION OF THE DEVIATED SEPTUM. Semi-diagrammatic drawing of a transverse section of the nose, viewed from above. The deviated septum has been divided in front, and its muco-perichondrium has been stripped up on each side. The nasal speculum is introduced through the convex nostril, and a blade is inserted on each side of the septum, between it and its mucous covering.

membrane has been sufficiently stripped off. If not, it can be carried further with a few sweeps of the raspatory. Ballenger's swivel septum knife¹ (Fig. 244) is then placed astride the anterior cut surface of the cartilage, pushed upwards and backwards below the roof of the nose until it comes in contact with the ethmoid, then downwards and backwards to the angle between the ethmoid and the vomer, and, finally, pulled forwards along the upper margin of the vomer (Fig. 245). The excised

¹ *The Laryngoscope*, vol. xv, June, 1905, No. 5, p. 417.

cartilage is thus removed *en bloc*, and may measure an inch by one and a half inches.

The empty pocket between the two separated and flaccid mucous membranes is wiped out and the two fleshy curtains are allowed to fall



FIG. 244. BALLENGER'S SWIVEL SEPTUM KNIFE.

together. With a nasal speculum each nasal chamber is next carefully inspected to see that the thoroughfare is completely restored. As a rule deeper obstructions, formerly invisible, will come into view, and the mucosæ are again separated with a long nasal speculum and more of the septum is shaved off with Ballenger's knife or clipped away with Grünwald's punch-forceps, which also serve to remove portions of the vomer and of the perpendicular plate of the ethmoid.

Excision of bony spurs and ledges. It has been pointed out that it is extremely rare to find a deviation limited entirely to the cartilaginous septum. I have never yet met a case in which it was not desirable to remove some of the bony septum.

When the deformity of the septum is principally composed of bone, the operation is started as already described. It is then easier to lay bare any thickening or deviation of the nasal process of the superior maxilla, or of the chondro-vomerine suture—the usual sites of bony obstructions. When the main mass of deviated cartilage has been cut out with Ballenger's knife free access is obtained from above to these deformities, and the fleshy muco-perichondrium can be peeled off on each side with much less risk of a tear or puncture. Still, much care is required in working round

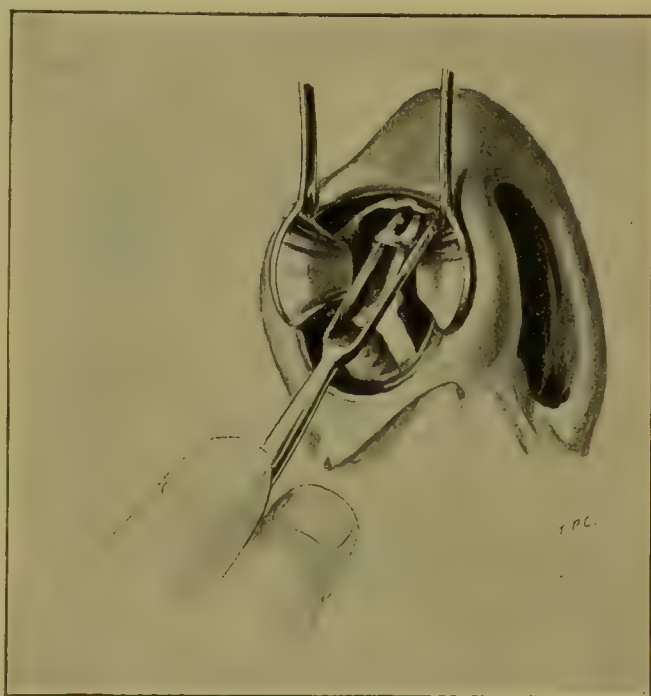

FIG. 245. THE METHOD OF EMPLOYING BALLENGER'S SWIVEL SEPTUM KNIFE. The knife is shown cutting out the cartilaginous deviation.

sharp corners, and, when the spurs lie low, the flaps frequently require to be reflected right down to the floor of the nose. Once well exposed, the maxillary spine is attacked with strong punch-forceps or chisel and hammer, and as pieces of it are prised up they are twisted off with forceps. Once the obstructing maxillary spine is cleared away it is easier to deal with any vomerine deformity.

A great deal of the success of an operation depends on the complete removal of these spurs and ledges, and as they may have to be followed back nearly to the choanæ, this part of the operation may be the most difficult, as it is the most necessary (Figs. 246-8).



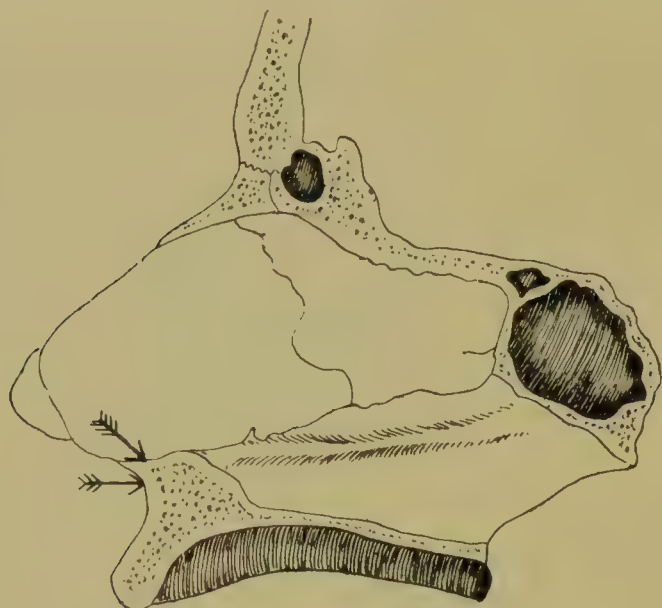

FIG. 246. SUBMUCOUS RESECTION OF THE SEPTUM. The arrows indicate the points where the chisel may be applied when exostosis of the nasal maxillary spine requires removal.

The pocket between the two flaps is again carefully wiped free of blood-clot and chips of bone and cartilage, and when the two mucous membranes are allowed to fall together they should hang perfectly plumb in the middle line and allow of an uninterrupted view through each nasal chamber, right back to the post-nasal space.

For the last two years I have not tried to remove the chips of bone and cartilage. On the contrary, I have not only studiously left them between the two flaps, but I have carefully

preserved larger pieces of cartilage in this wise. During the resection, instead of lifting out each portion as it was broken off or detached, I have pushed it upwards or backwards between the flaps until I was satisfied that the obstructing septum had been sufficiently removed. These detached portions were then drawn forwards, divided into smaller portions if necessary, and then, like a piece of mosaic work, were roughly fitted together to form a vertical chondro-osseous plate between the two fleshy flaps. I think it safer to let them lie, till required, between the warm flap and bathed by blood and serum, than to take them outside the body and keep them in warm saline solution. The result is that no trouble has ever arisen; not a single piece of cartilage in any case has sloughed away; healing has been as rapid, and has always resulted in



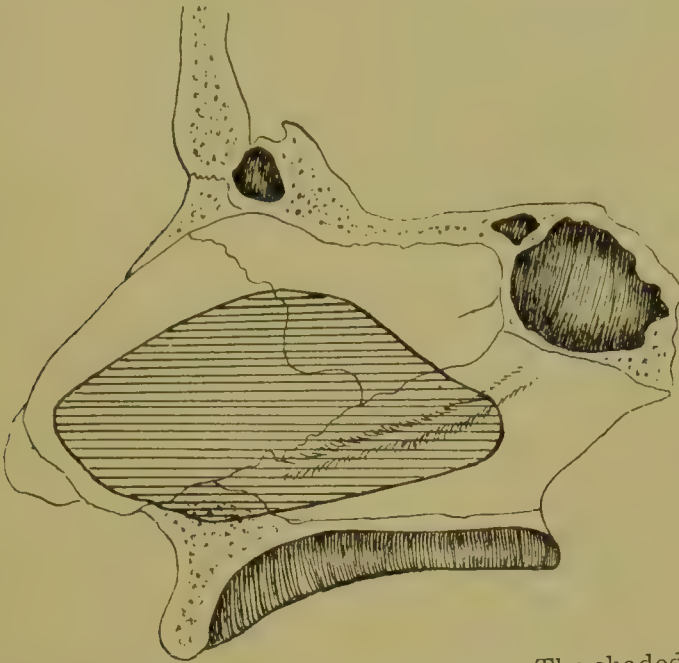

FIG. 247. SUBMUCOUS RESECTION OF THE SEPTUM. The shaded area indicates the extent of the bony and cartilaginous septum usually requiring removal.



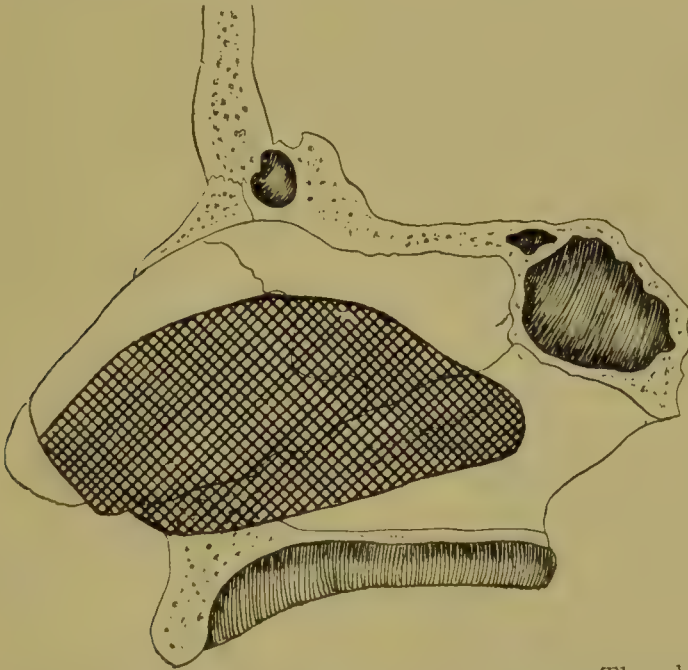

FIG. 248. SUBMUCOUS RESECTION OF THE SEPTUM. The shaded portion indicates the extent of cartilage and bone removed in marked deformity, when the free end of the quadrilateral cartilage projects into one nostril.

an absolutely firm and rigid septum. It is a great gain to be rid of the 'flapping septum' which one has seen too often in the past.

Stitches. With a small Trélat's needle the incision is closed with one or two catgut stitches.

Dressing. Formerly I plugged the nose with plain sterilized cotton-wool, tightly rolled into pencils and well smeared with sterilized vaseline. Others employ iodoform or bismuth gauze. For some time past I have been well satisfied with rubber sponge—the same material as that used for making rubber toilet sponges. This is cut into pieces about as thick as a pencil, some 3 inches in length, and boiled. These are carefully packed into each nostril. The nose should not be tightly plugged, the object being to keep the two mucous membranes in apposition, but at the same time entirely to occlude nasal respiration.

After-treatment. The patient remains quiet for the rest of the day. Ice may be given to suck and an iced cloth laid across the bridge of the nose. At the end of 48 hours the plugs are removed and will be found to come away very easily. The patient should be warned against blowing his nose, but may suck blood-stained mucus backwards and hawk it out through the mouth. Any discomfort may be soothed by spraying the nostrils with liquid vaseline, or introducing a piece of menthol and boric ointment into each nostril morning and evening.

The relief to the former state of nasal obstruction may at once be appreciable. If there be any local reaction it may take 3 or 4 days for the obstruction to subside. In 7 to 10 days the patient begins to enjoy the benefit of the operation, but it is only after 3 weeks that the full advantage of it is established.

Complementary operations. As a rule the formerly patent nostril is found after this operation to be the more obstructed of the two. The reason of this is readily explained by a reference to Fig. 249. The now redundant hypertrophy in the formerly good nasal chamber is removed—according to its degree and extent—by one of the methods described on p. 435.

From long disuse marked alar collapse may interfere with the good results of the operation.

Difficulties. *Insufficient illumination* is a difficulty that can easily be provided against by using a frontal photophore or Clar's mirror (see p. 419).

Hæmorrhage presents no difficulty if patients are prepared as directed (see p. 422), unless one happens unexpectedly on a patient with a hæmophilic tendency. In one such case I had no trouble at the time of operation, but bleeding gave great annoyance for a fortnight afterwards.

The incision I have described has always proved sufficient. In some cases this straight incision is unintentionally converted into an L-shaped one, when the flap is torn over a sharp low-lying spur. Beginners may find it easier to start with an L-shaped incision, but it is unnecessary and does not leave so small and clean a wound.

The perichondrium should be raised with great care, for it is more easy than one would think to leave it adhering to the septum, while separating only the mucous membrane.

Previous operations always increase the difficulties of the proceeding. The old-fashioned 'shaving off' of spurs often removed the entire thickness of the cartilage at one part, without perforating the concave mucosa. The submucous resection (window operation) is not infrequently not



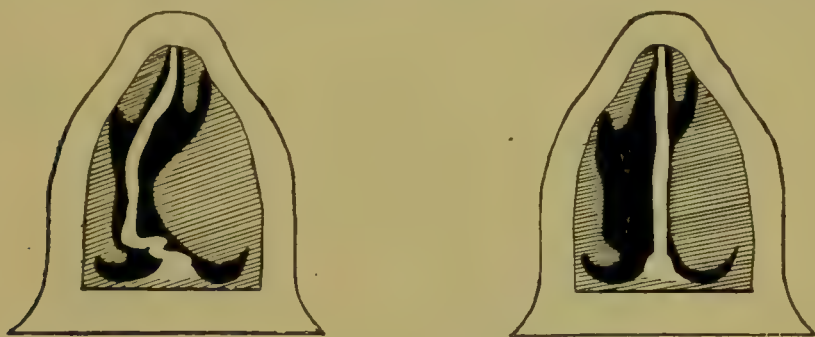

FIG. 249. SEMI-DIAGRAMMATIC TRANSVERSE SECTION OF THE NOSE. Shows the compensatory hypertrophy of the inferior concha in the unobstructed nostril. Part of this frequently requires removal after the septum has been straightened.

carried far enough. In either of these circumstances we are confronted with the great difficulty of trying to separate the two muco-perichondria—now closely united to one another.

OPERATION FOR PERFORATION OF THE NASAL SEPTUM

When a perforation of the nasal septum is situated at some distance within the nasal orifice it seldom gives any trouble. A perforation may also be situated close to the anterior openings without even making its presence known. But in some cases—no matter what the original cause of the perforation—constant annoyance is given to the patient by the crusting and bleeding which take place along its margin. When these crusts have been carefully removed inspection will show that the cause of the trouble is the projecting free edge of the cartilage which prevents the edges of mucous membrane from each nostril from closing over it. When this circular edge is healed over smoothly, secretions cease to adhere to it, and the patient is not troubled by the annoying crust formation.

This desirable condition can be brought about in crusting perforations by means of the following operation designed by Goldstein.¹ After preparation with cocaine and adrenalin (see p. 421), the muco-perichondrium is reflected on each side along the whole circumference of the perforation for a distance of about a quarter of an inch from the free margin. Over the greater part of the circumference this can be done with Freer's sharp elevator, or with the small sharp elevator em-

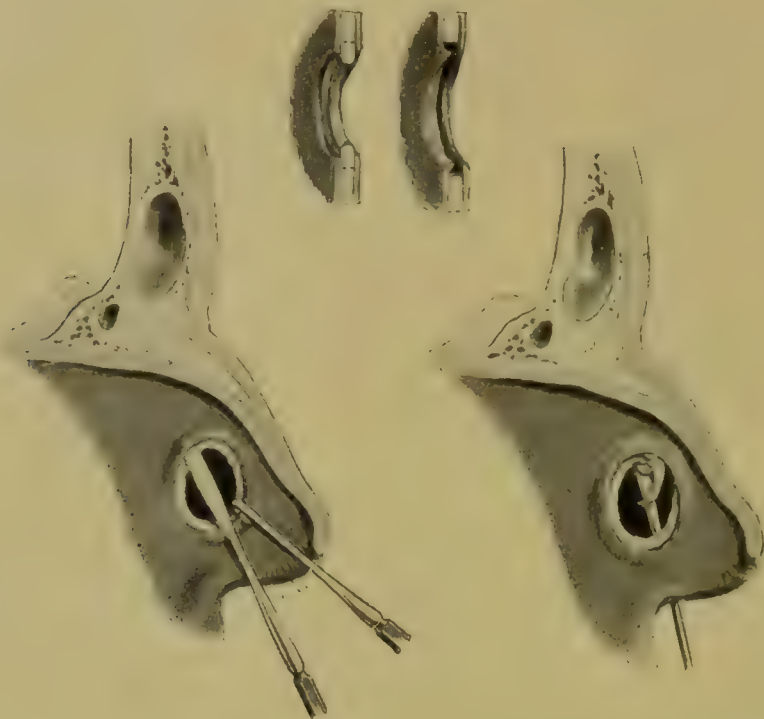

FIG. 250. OPERATION FOR PERFORATION OF THE SEPTUM. The muco-perichondrium is reflected for some distance round the opening so as to allow of the projecting rim of cartilage being removed. The exposed edge is then covered over by the mucous surfaces falling together.

ployed in submucous resection of the septum. In dissecting the anterior part of the circumference the same kind of elevator can be used, but with the operating edge bent forward at an acute angle (Fig. 250). A slit in the elevated mucous membrane, posterior to the perforation, will relieve tension. With a Ballenger's single-tine swivel septum knife a rim of cartilage is then cut away around the perforation, so that the two mucous surfaces from opposite nostrils can come in contact and overlap the circular edge of cartilage. This smooth surface will prevent any further sticking and crusting of discharge. It is kept *in situ* for 48 hours by vaselined cotton-wool plugs, similar to those used in the submucous resection of the septum (p. 456).

¹ *The Laryngoscope*, 1906, xvi, p. 879.

OPERATION FOR ABSCESS

A free incision is made into it, under cocaine or nitrous oxide anæsthesia. A horizontal cut should extend right across the swelling, and as low in it as possible, to prevent the pocketing of pus. It is sufficient to make it on one side, as the pus from the other side can be pressed across through the defect in the cartilage. Any loose fragments of cartilage should be probed for and removed. The lips of the incision are kept apart by loosely tucking in a small piece of ribbon gauze. This promotes drainage of the lower part, and is changed daily. Afterwards healing takes place under simple cleansing measures.

OPERATION FOR HÆMATOMA

If the hæmatoma be small and not in a suppurating nose, evaporating lotions are applied externally and the swelling is left alone, being carefully inspected daily for early symptoms of suppuration. If the swelling be large and tense, it is safer to incise it freely as described above for abscess of the septum.

CHAPTER IV

OPERATIONS FOR REMOVAL OF NASAL GROWTHS THROUGH THE NOSTRILS: OPERATIONS FOR OBTAINING DIRECT ACCESS TO THE NASAL CAVITIES AND NASO-PHARYNX

OPERATIONS FOR REMOVAL OF NASAL GROWTHS THROUGH THE NOSTRILS

REMOVAL BY SNARE

Indications. Operation with the snare is indicated in cases of simple mucous polypi, if only a few polypi are present, and no sinus suppuration is suspected. It is a suitable method for the removal of papilloma, fibroma, and bleeding polypus of the septum. The snare

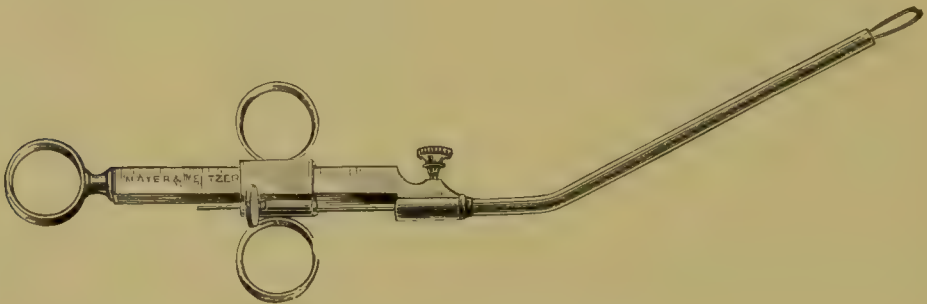

FIG. 251. NASAL SNARE.

is also serviceable in the removal of enchondroma, osteoma, and growths, if of limited size, after they have been detached from their bases or broken up with a chisel or bone-forceps.

Instruments. The surgeon will employ the pattern of snare to which he is accustomed. The simpler models, such as those of Krause, or some modification of Blake's instrument, such as that of Badgerow, when threaded with No. 5 piano-wire will be found sufficient in most cases (Fig. 251). For tougher growths, or those with a thicker pedicle, the snare of Lack can be recommended. It is threaded with heavier wire, and by a screw arranged in the handle the loop can be slowly and steadily contracted.

Operation. The nose is carefully prepared with cocaine and

adrenalin (see p. 421), remembering that any growth or polypus is itself insensitive. The anterior part of the nasal cavity, and particularly the septum, should be thoroughly anæsthetized.

Under good illumination the snare is introduced with the loop vertical, and passed alongside the growth,—between it and the septum or to the outer side, as space permits. It is then swept round a half-circle, so as to bring any tumour within the loop, and by a to-and-fro movement the snare is worked upwards towards its base. The attachment of the ordinary mucous polypus is generally in the region of the middle meatus. The wire loop is thus threaded on to the growth or polypus. The loop is now steadily tightened until it is felt that the pedicle is grasped,—it is seldom visible. By a quick movement of avulsion the tumour is then torn from its attachment. This will bring away some of the œdematous tissue on the distal side of the loop, and there will be less tendency to recurrence than if the root were simply cut across. With the removal of a first polypus others come into view and they must be treated in the same manner. The number which can be removed at one sitting will depend on how well the patient is able to bear the manipulations and how much bleeding there is. If both nostrils be affected it is well to treat them on alternate weeks.

When the growth slips, or is pushed backwards, it can be brought forward into the field of operation by asking the patient to blow down the nose, with the opposite nostril closed. Or the presenting part of a polypus may be seized with a pair of toothed catch-forceps and the wire loop slipped over this.

If the growth be hanging backwards, and presents in the post-nasal space, as it often does when it originates from the mucosa of the maxillary antrum, it may be necessary for the surgeon to introduce his left forefinger behind the palate,—as described on p. 438 (compare Fig. 230),—so as to steady the growth and at the same time slip the wire loop around it. If there be no space for the latter manipulation, the left forefinger is used to steady the mass while a pair of polypus forceps is guided along the floor of the nose until the growth can be seized between the blades so as to tear it from its attachment and pull it out through the anterior nares.

After-treatment. The bleeding will generally cease spontaneously, assisted by cold ablutions to the face, or pinching the end of the nose until a clot forms (see p. 423). If bleeding persists, a piece of gauze, moistened with peroxide of hydrogen, should be packed in lightly and removed as soon as the patient can lie down quietly. It is best to avoid the use of any plug. It was to plugging that Luc attributed

the loss of a patient from meningitis consequent on the removal of a polypus.¹

If the entrance to the nose be tender, it may be smeared with a little menthol and boric ointment; ice-cold cloths may be kept across the bridge of the nose; and pain or sensitiveness can be relieved by a few doses of phenacetin or some similar anti-neuralgic.

Insufflations of antiseptic powder are useless, and the nasal cavity should be left alone for 24 or 48 hours. A nose lotion should then be used two or three times a day, until the local condition is again inspected at the end of a week.

Any attempt to destroy the roots of polypi by the galvano-cautery is useless and dangerous.

REMOVAL BY FORCEPS AND CURETTES

Indications. This operation is indicated in all cases of recurring polypi and extensive caries of the ethmoid, but the plan of operation is also suitable for the removal of some cases of papilloma, fibroma, enchondroma, or osteoma.

It can also be employed in certain cases of malignant disease in the nose. When the growth appears to be limited to the nasal fossæ, and particularly in cases of sarcoma, the above operation may be indicated. Even when glands are present this may still be the preferable operation, as glands can be removed at a separate sitting.

Possibly a better method of deciding the case of malignant intranasal disease suitable for this operation will be founded on the discovery of the original attachment of the growth. If located towards the front of the nose in the anterior part of the middle meatus, removal can be carried out on the lines described.

Contra-indications. If there be any cerebral symptoms suggesting that intracranial inflammation has taken place already, the patient should be carefully examined before operation is embarked on. It is unsuitable for debilitated and elderly subjects. In patients over 60 with recurrent polypi it is wiser to secure relief by a series of small operations under cocaine.

Many neoplasms and inflammatory hypertrophies, such as mucous polypi, can be removed satisfactorily *per vias naturales* by the method to be described. Naturally the details will vary with the situation and extent of the disease to be removed. The following description applies particularly to growths or hypertrophies springing from the ethmoidal region:—

Operation under cocaine. The nose is carefully prepared

¹ *Revue hebdomadaire de Laryngologie*, 1903, xxiv, Nr. 46, November 14, p. 597.

with adrenalin and cocaine, the strips of moistened ribbon gauze being carefully tucked in between the septum and the ethmoidal region, as well as between this latter and the outer wall. The inferior concha and the front of the nasal cavity should be similarly prepared, so as to diminish vascularity, retract the healthy tissue, and thus increase the space for operating in, while lessening the risk of wounding the septum and so causing adhesions. At least one hour should be given for the solution to act. The operation is done with the patient sitting upright in the ordinary examination chair, with the body craned forward somewhat, and the head supported and held in focus by an assistant. Ready to the surgeon's hand should be some lengths—about a yard—of 1-inch to 2-inch ribbon gauze, and a vessel of warm sterilized water into



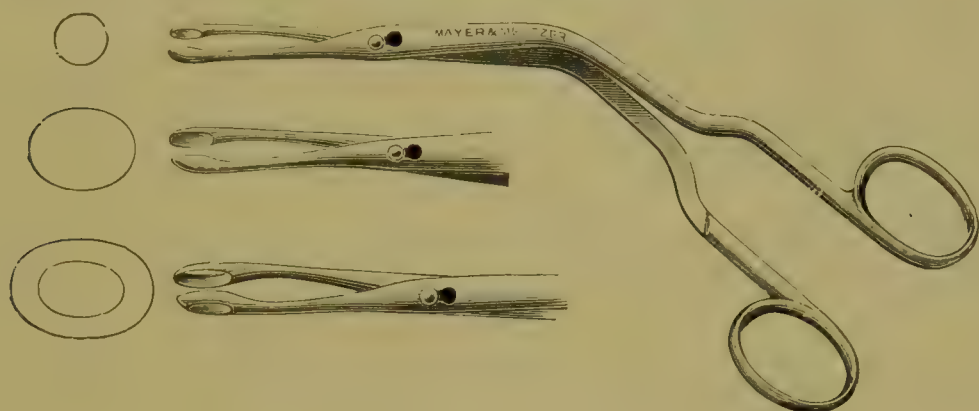

FIG. 252. LUC'S NASAL FORCEPS.

which it is easy to shake off the growths as they are removed with the forceps.

If the middle concha has not already been removed it may have to be amputated, as described on p. 440. In many cases of ethmoidal caries it is easily removed with nasal forceps.

The instrument I recommend is Luc's forceps¹ (Fig. 252), supplemented by Grünwald's punch-forceps (Fig. 225). The former are introduced vertically, so that one blade passes between the ethmoid and the septum and the other passes under cover of the middle concha. By insinuating them carefully, and gradually working them upwards and outwards, a large mass of tissue or carious ethmoid can be grasped, twisted off, and shaken from the forceps into the vessel of water. Before any marked flow of blood has taken place it will be possible to make a second or third introduction of the forceps, and seize the successive masses of growth which come into view. When the bleeding obscures the field of operation one of the strips of gauze can be picked up quickly in the forceps

¹ *La Tribune Médicale*, 1905.

and used for plugging that side of the nose, while a similar operation is carried out in the opposite nasal chamber, if it is affected.

Hæmorrhage may require the plug being left *in situ* for a few minutes, so as to get a clear view of the depths of the nose. This is better secured if the end of the gauze strips are first soaked in either adrenalin or a 10% solution of hydrogen peroxide. In this way the main mass of the ethmoid can be completely cleared away, the posterior ethmoidal cells opened up, and the front wall of the sphenoidal sinus broken down. Not infrequently the surgeon finds afterwards that this latter cavity has been quite inadvertently, though successfully, opened.

Operation under general anæsthesia. Under a general anæsthetic this operation can be even more satisfactorily carried out, but the surgeon has to keep well in view the anatomical relations of the parts, and the altered relationship to the horizontal position compared with what he is more accustomed to with the patient sitting in the examination chair. When chloroform is employed the interior of the nose is prepared in the same way beforehand with adrenalin and cocaine; the patient

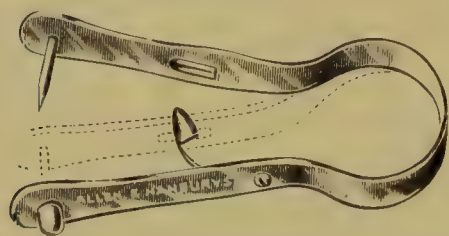

FIG. 253. TONGUE CLIP. Keeps the tongue drawn forwards to allow of general anæsthesia, when the post-nasal space is plugged.

is placed horizontal on an operating table with his head and shoulders slightly raised; the post-nasal space is plugged with a sponge (see p. 423); and the tongue is drawn forward with a clip (Fig. 253) so that the administration of the anæsthetic through the mouth is quite uninterrupted. This method allows the surgeon to operate deliberately, generally with the hæmorrhage under easy control, the field of operation well illuminated, and no anxiety in regard to the anæsthetic.

The removal of polypoid ethmoid can thus be completely carried out. With this method I have removed at one sitting a mass of diseased ethmoid which weighed four ounces.¹ It also permits the introduction of the operator's little finger to some distance, so as to detect polypoid or carious surfaces.

With a ring-knife any irregular spicules or projections can be smoothed down. The ring-knife—or a Volkmann's spoon—is carefully introduced behind a mass of growth, and then pulled briskly out through the nose while hugging its outer wall. The nasal roof should be diligently respected.

When the operation has been completed the post-nasal plug is removed, and it is well to pass the forefinger of the left hand well up into the

¹ *Proc. Laryn. Soc. Lond.*, 1907, xiv, p. 106.

posterior choanæ to detect and push forwards any masses of growth which may have been driven backwards.

Hæmorrhage generally ceases with the usual remedies (see p. 424). It is better to avoid all plugs.

Dangers and complications. This operation in careless or inexperienced hands is not free from risks. The chief danger is from injury to the cribriform plate, as any damage in this area, occurring in the septic conditions which generally call for operation, is generally followed by fatal meningitis.

In addition to the usual precautions, particular attention should be paid while manœuvring in the anterior part of the space between the septum and the outer nasal wall. Here the punch-forceps are not directed backwards against the main mass of the sphenoid, but, as the head has to be extended in order to approach the anterior area, they follow an obliquely upward direction which brings them into dangerous proximity with the floor of the cranial fossa—which dips down lower in front than it does posteriorly. Great care, therefore, is taken to avoid any thrusting or boring movements with the forceps. They are first made to press outwards as much as possible the opposing walls of this narrow region, so that polypoid masses can fall between the blades under good inspection.

Occasionally the lamina papyracea (os planum) is perforated, resulting in emphysema of the eyelids or an ecchymosis like a 'black eye'. An orbital abscess may follow (Lack).

METHODS OF OBTAINING DIRECT ACCESS TO THE NASAL CAVITIES AND THE NASAL PART OF THE PHARYNX

LATERAL RHINOTOMY, OR MOURE'S OPERATION

Direct inspection and treatment of the deeper regions of the nose, the naso-pharynx, the ethmoidal labyrinth, and the neighbouring area of the maxillary sinus, is well secured by the following operation, which has been fully described by Moure of Bordeaux.¹

Indications. This operation is particularly suitable for malignant growths originating in the upper or inner walls of the maxillary sinus, the ethmoidal labyrinth, the deeper regions of the nose, the nasal part of the pharynx, or the sphenoid. It might be required for very vascular naso-pharyngeal fibromata with extensive prolongations. It is very suitable for necrosis—generally syphilitic—of the sphenoid when threatening the base of the brain.

¹ Moure, *Revue hebdomadaire de Laryngologie*, October 4, 1902; Duverger, *ibid.*, September 2, 1905.

For malignant growths in the regions mentioned, this route is particularly suitable, if, of course, the limitation of the growth and the absence of secondary infection justify intervention. The large space formed by throwing the nose and maxillary sinus into one cavity gives a freer field than removal of the maxilla, without the disfigurement and tendency to recurrence so apt to be associated with this latter operation, since it seldom includes removal of the ethmoid, which is the usual seat of origin of the disease. In Moure's operation the functions of the eye, and of the nerves and muscles of the face, are not interfered with,

nor are there those difficulties with phonation and deglutition which are left by removal of the maxilla.

The interior of the nose is prepared with adrenalin and cocaine (see p. 420), chloroform is administered, and a sponge is packed into the naso-pharynx (see p. 423).

Operation. An incision is made from the medial extremity of the eyebrow, along the side of the nose, until it enters the lower margin of the nasal orifice. A second incision, starting from the same spot above, is next carried round the lower margin of the orbit and outwards as far as the zygomatic eminence (Fig. 254).



FIG. 254. INCISIONS FOR LATERAL RHINOTOMY (MOURE'S OPERATION).

The lobule of the nose is then detached, so that the fleshy parts of the nose can be thrown over to the opposite side, while a triangular flap is turned downwards and outwards. With a raspatory the nasal process of the frontal bone, the nasal bone, the frontal process of the maxilla, and the canine fossa are next exposed. The lacrimal sac is carefully defined and retracted. A chisel is first driven through the maxilla, close to its junction with the zygomatic (malar) bone, but avoiding the infra-orbital nerve, and the section is carried downwards across the canine fossa until it reaches the alveolar border (Fig. 255). From the lower extremity of this incision—which of course enters the maxillary sinus—the bone which separates it from the piriform fossa is broken through

with stout forceps. In this way the nasal wall of the maxillary sinus is detached close to the floor of the nose, and can be removed together with the inferior concha. The nasal bone itself is next removed, together with part of the lacrimal bone and the nasal process of the frontal. Finally the middle concha and lateral mass of the ethmoid are removed with punch-forceps (Grünwald's or Luc's), Volkmann's sharp spoons, or a ring-knife.

A gouge, or Killian's eye protector (Fig. 281), is then slipped inwards and downwards at the upper part of this opening until it comes in

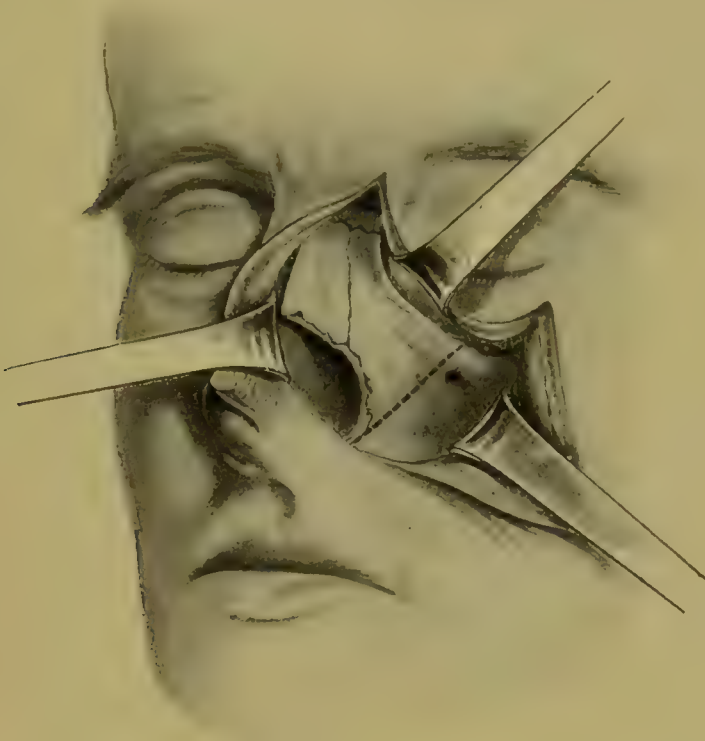

FIG. 255. THE AREA OF BONE REMOVED IN LATERAL RHINOTOMY. The flaps have been retracted, and the dotted lines show where the bones are chiselled through.

contact with the body of the sphenoid. An assistant holds it closely parallel to the cribriform plate, where it acts as a protector. With a large sharp spoon, acting from above downwards and forwards, the ethmoidal labyrinth can be cleared away with any tumour which may have infiltrated it. The lamina papyracea, if not already destroyed, can be removed, so as to obtain access to the orbit. Direct approach is given to the sphenoidal sinus. The septum can be readily resected, but an endeavour should always be made to preserve a strip of cartilage under the bridge of the nose to prevent any external deformity (see p. 457). It is needless to say that great care must be taken while working close to the cribriform plate.

A malignant tumour can then be removed with forceps, sharp spoons, and the fingers, any prolongations being followed into the nasal part of the pharynx, the maxillary sinus, the sphenoidal sinus, the lateral mass of the ethmoid, or even into the pterygo-maxillary fossa. Success largely depends on the care with which this curettage is carried out. It may be followed by the application of caustics or Paquelin's cautery.

Bleeding is generally abundant at first. It can be controlled with tampons and the use of hydrogen peroxide. When the whole of the

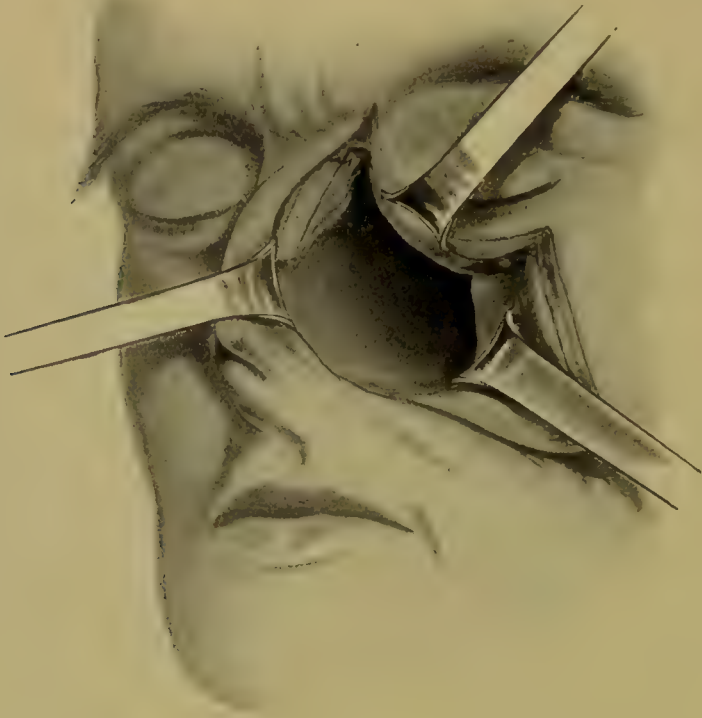

FIG. 256. LATERAL RHINOTOMY. The side of the nose has been removed, and direct access obtained to the upper and deeper nasal regions.

malignant growth has been removed, hæmorrhage generally stops spontaneously. Firm packing of the wound is therefore unnecessary and is best avoided. The large cavity is filled with one long strip of 1-inch ribbon gauze, which is left projecting from the nostril, and the skin incisions are carefully brought together with silkworm-gut sutures. Healing takes place by first intention. There may be a little flattening of the side of the nose, but there is no disfigurement, and a few months afterwards it is difficult to detect any trace of the operation. The strip of gauze is removed in 24 to 48 hours, and simple intranasal cleansing measures are then instituted (see p. 427).

ROUGE'S OPERATION (SUBLABIAL RHINOTOMY)

No special instruments are required for this operation. Full illumination—with a Clar's mirror or frontal search-light (see p. 419)—is particularly necessary.

In addition to the usual preparations, the mouth, teeth, and gums should be purified as much as possible beforehand.

General anæsthesia, preferably with chloroform, is required.

Indications. With the progress of rhinology the occasions for invading the nasal chambers otherwise than by the natural orifices have steadily diminished. Rouge's operation was formerly employed in dealing with deformities of the septum, in the treatment of ozæna, in lupus of the nose, for the removal of simple mucous polypi, in operations on naso-pharyngeal fibromata, or as a simple method of exploration. In all these circumstances it is now uncalled for, as we are possessed of simpler, safer, and more effective methods.

In more modern times it has been advocated as a route of approach to the accessory cavities of the nose by some authors, but this proposition has not met with general support.

The chief indications for Rouge's operation are as follows :—

1. Very large sequestra. The majority of syphilitic sequestra can be removed through the natural orifice. In some cases they can be broken up after being mobilized and then removed through the nostrils. If still impossible of extraction Rouge's operation is indicated.

2. Osteomata are sometimes too large to be extracted through the natural orifice, and as they are much too hard to break up *in situ*, this operation is clearly indicated.

3. Malignant growths.

Operation. Standing behind the head of the patient, an assistant seizes the extremities of the upper lip between the forefinger and thumb of each hand, so as to turn it up against the nostrils and present its mucous surface. A small packet of loose gauze is placed at each corner of the mouth, to be handy for stanching any bleeding. An incision is then made across the gum, a little below the gingivo-labial fold, from the first upper molar on one side to the other (Fig. 257). This is carried right down to the bone.

With a raspatory the soft parts can be easily and rapidly separated up, so as to bring the orifice of each nasal chamber into view. With a pair of scissors curved on the flat the cartilage of the septum is next detached from the nasal maxillary spine, or the latter can be detached with a chisel and hammer (Fig. 258). The assistant is now able to pull the everted lip with the fleshy parts of the nose further up on to the

face, fully exposing the piriform orifice of the nasal chambers, with part of the anterior wall of the maxilla exposed on each side.

The conditions met with are then dealt with as required. Hæmorrhage gives little trouble, and can generally be checked by pressure with strips of gauze, possibly supplemented by the use of peroxide of hydrogen. When the operation has been completed the everted lip



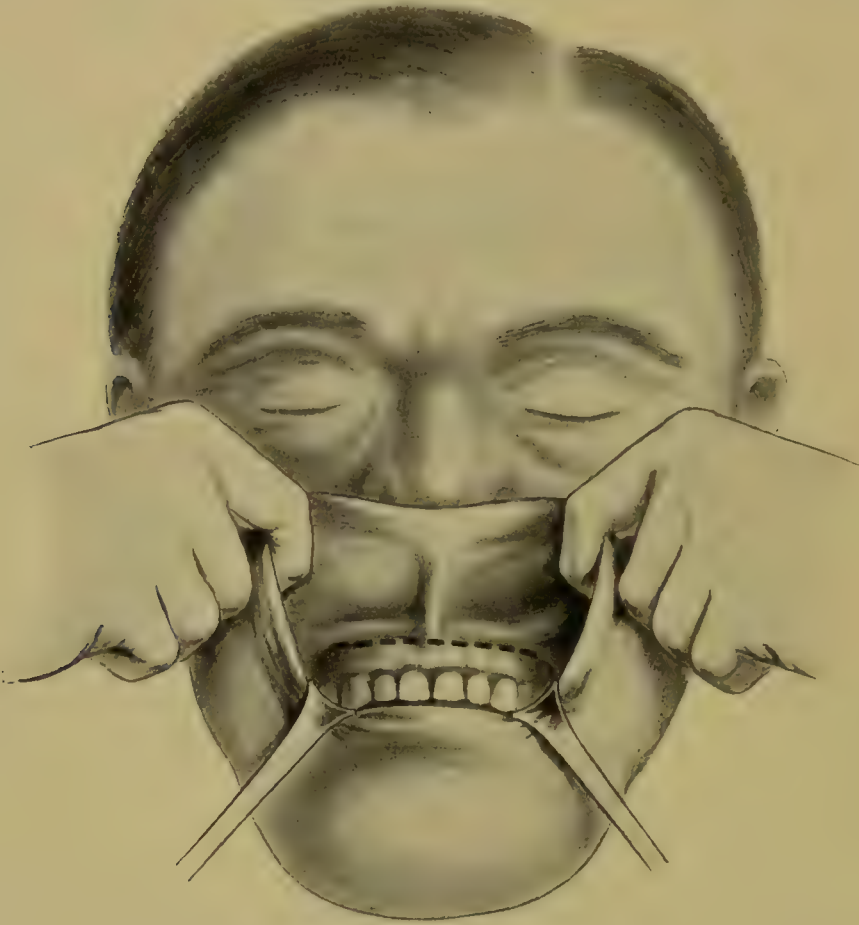

FIG. 257. ROUGE'S OPERATION. *First stage.* The upper lip is everted and retracted by an assistant standing behind the patient's head. The dotted line indicates the line of incision.

is turned down, and falls into place, where it can be secured by a few catgut sutures.

After-treatment. Two pads of cotton-wool over the upper lip, to right and left of the nasal openings, will give relief and secure healing of the wound by first intention. The mouth should be kept as clean as possible, and cleansing measures to the nasal chambers will be required in proportion to the amount of destruction of its self-cleansing mucous membrane.

Advantages. This operation has several advantages :—

(a) It is not difficult of execution, and can be carried out with a scalpel and a raspatory.

(b) It gives a free access to the floor of the nose and the anterior part of the nasal fossæ. The vestibule, the natural orifice of the nose, only measures 20 millimetres by 7 to 8 millimetres. Rouge's operation exposes

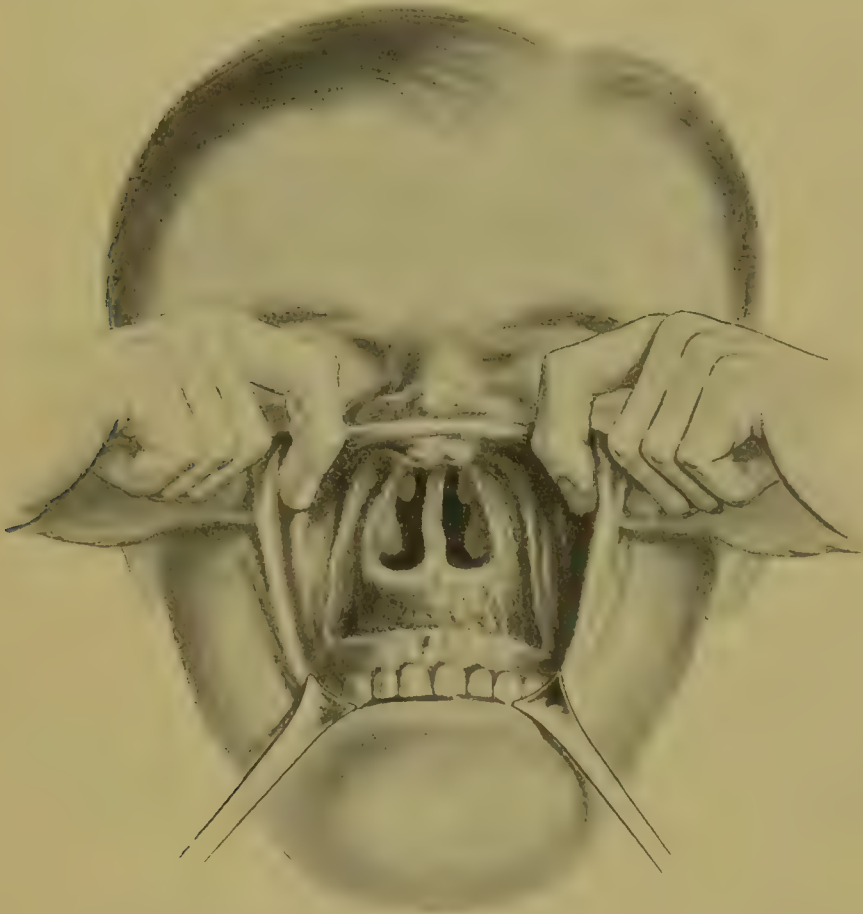

FIG. 258. ROUGE'S OPERATION. *Second stage.* The soft parts are retracted.

an orifice measuring $3\frac{1}{2}$ centimetres by 2 centimetres. The posterior margin of the septum, instead of being 8 centimetres distant from the outside, is now brought within a reach of 5 centimetres. The floor of the nose lies on a lower level than that of the vestibular entrance, and is wider some distance in than it is at the orifice. By means of this operation the whole floor comes into clear view, and the exit from the nasal chambers becomes the widest part of the nose.

(c) The bones of the face are not interfered with, and the amount of traumatism is slight.

(d) Bleeding, which is so apt to be troublesome in operations through the skin of the face, is less and is easily controlled.

(e) The patient can be assured that there will not only be no disfigurement, but not even the slightest scar on the face.

(f) The operation can be repeated without any disfiguring scars. In operations upon the nose through the face the cicatrix becomes more marked with each intervention.

COMBINATION OF MOURE'S AND ROUGE'S OPERATIONS

The two methods above described can be combined if necessary. This would be called for particularly in growths so large that they could not be attacked through the narrow vestibule of the nose, and for those in which the attachment is evidently in the ethmoidal region. This combination might be called for in any large innocent or malignant growth.

EXTENSION OF ROUGE'S OPERATION TO ALLOW OF ACCESS TO THE MAXILLARY ANTRUM

When the growth involves both the nasal cavity and the maxillary sinus Rouge's operation can be extended so as to form part of the Caldwell-Luc operation (see p. 480).

The latter operation is modified as suggested by Denker (Fig. 271), i.e. the opening through the canine fossa is extended forwards until the nasal cavity is opened through the piriform opening. This will give free access to the large cavity formed by throwing the maxillary sinus and the nasal chamber on the same side into one easily inspected space (Fig. 271). Hæmorrhage gives no cause for anxiety, there is no disfigurement, the original root of the implantation can be eradicated, and, if necessary, the operation can be repeated, without difficulty. If the growth extends upwards and inwards to the ethmoidal region this infra-labial opening can be combined with Moure's operation.

Indications. This operation is suitable for any form of growth invading both the maxillary sinus and nasal cavities, and is therefore generally called for in malignant growths.

OTHER METHODS

The other methods for obtaining access to the nasal cavity through the face—described as the methods of Hippocrates, Syme, Dupuytren, Langenbeck, Lawrence, Ollier, &c.—are now only of historical interest. They all leave a scar on the face; bleeding is troublesome; they do not give a greatly enlarged field; and most of them do not bring the seat of disease any closer. With the advances made by rhinology the necessity for intervention through the face has become more infrequent.

CHAPTER V

OPERATIONS UPON THE ACCESSORY NASAL SINUSES

OPERATIONS UPON THE MAXILLARY SINUS

CATHETERIZING THE MAXILLARY SINUS

It is rarely possible to enter the maxillary sinus through its natural ostium. The attempt may be made after the local use of cocaine and adrenalin (Fig. 259).

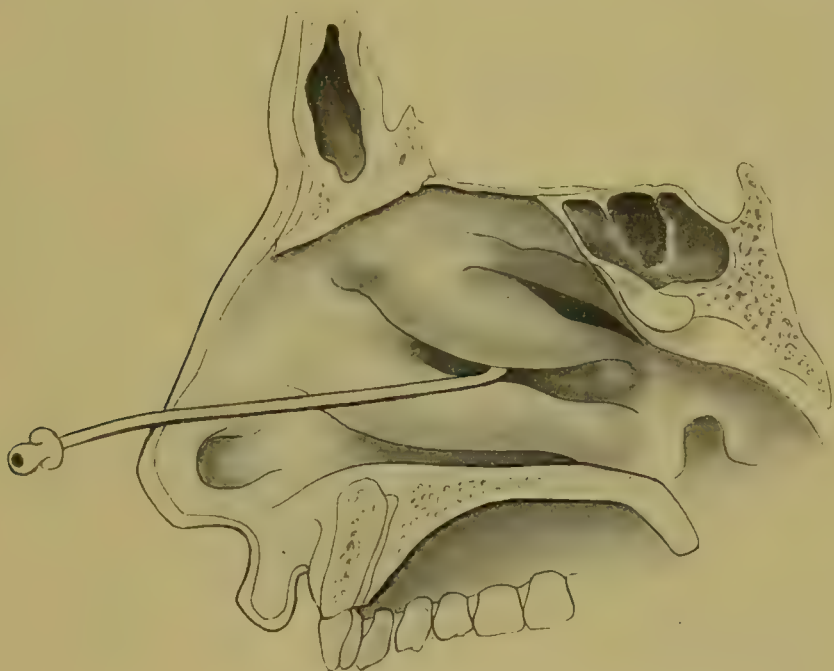

FIG. 259. CATHETERIZING THE MAXILLARY SINUS.

PUNCTURING THE MAXILLARY SINUS FROM THE NOSE

Indications. It is chiefly employed as a diagnostic test. As a curative measure it is seldom successful except in comparatively recent infection. If the case be uncomplicated by suppuration in other cavities, if the teeth in the upper jaw on the same side be intact, and if the patient be anxious to avoid more severe measures and be willing to undergo the discomfort of a daily puncture, lavage has been reported as successful when repeated 27 times, even in a case with a history of 17 years' duration.

¹ Koenig, *Soc. paris. de Laryn.*, 1905, 30 juin.

But under the circumstances just mentioned it is wiser to recommend the establishment of a communication through the nose with the maxillary sinus (see p. 485).

Operation. This is done under local anæsthesia from the inferior meatus. One pledget of cotton-wool, soaked in cocaine and adrenalin, is carefully tucked under the inferior concha on the affected side, and another is applied to the septum. At the end of 20 minutes a straight

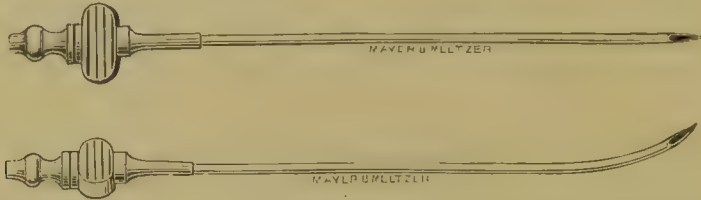

FIG. 260. LICHTWITZ'S AND MORITZ SCHMIDT'S MAXILLARY SINUS NEEDLES.



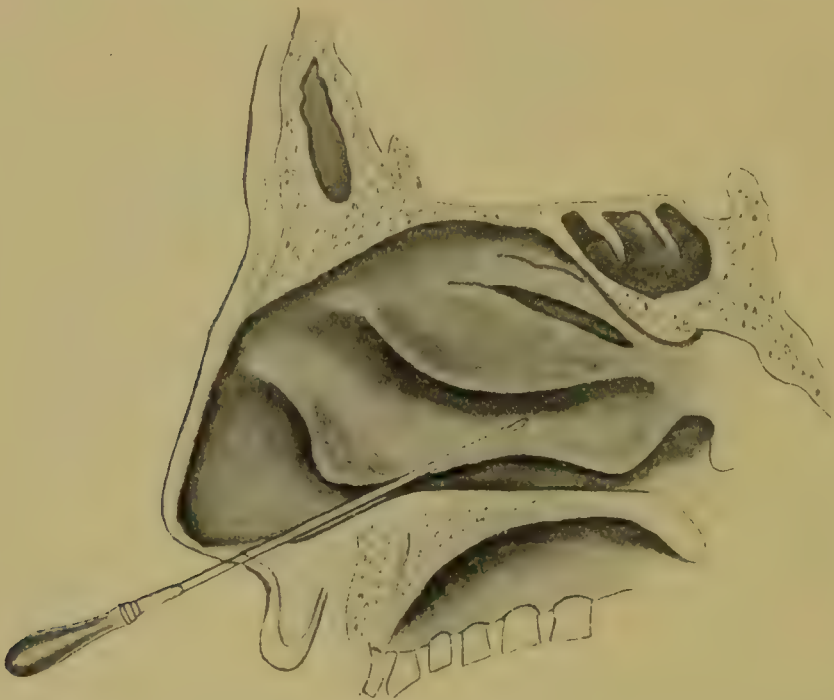

FIG. 261. PUNCTURING THE MAXILLARY SINUS. The dotted part represents the portion of the exploring needle which passes under cover of the inferior concha.

Lichtwitz's or curved Moritz Schmidt's (Fig. 260) hollow needle is passed under the inferior concha and introduced upwards and laterally as near as possible to the centre of its attachment. The handle of the needle is tilted against the cartilaginous septum, while the point is directed towards the zygomatic eminence. When it is felt to encounter the thin, membranous part of the nasal wall of the maxillary sinus it is easily thrust through (Fig. 261).

While the nasal cavity is kept under inspection, air is blown through the needle from a Politzer bag, and any secretion can be observed escaping from under the centre of the middle concha. This douche of air is then followed by an irrigation of warm normal saline solution. In an acute case this lavage can be repeated daily until the symptoms of tension are relieved, or until the secretion begins to escape spontaneously.¹

Puncturing the maxillary sinus from the middle meatus incurs a greater risk of striking the orbit and is not so likely to reveal a small amount of thick secretion on the floor of the cavity.

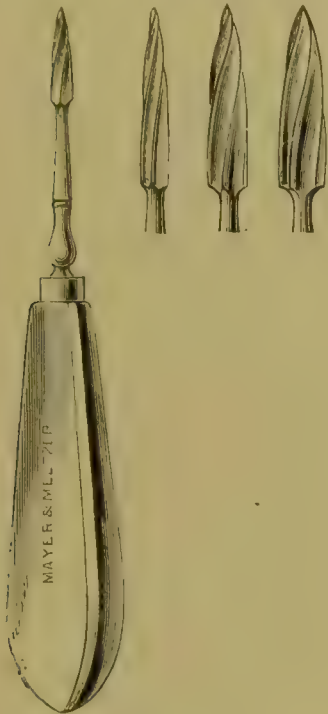

FIG. 262. MAXILLARY SINUS DRILLS.

FIG. 263. SOLID RUBBER OBTURATORS. Used in alveolar drainage of the maxillary sinus.

FIG. 264. MAXILLARY SINUS NOZZLE.

PUNCTURING THE MAXILLARY SINUS FROM THE ALVEOLAR MARGIN

This is one of the oldest methods of drainage. It is less frequently employed nowadays, partly because carious teeth and empty sockets are not so commonly met with, and partly because the results have not proved very satisfactory.

Indications. The operation is useful as a diagnostic or palliative measure. In cases of unilateral multi-sinusitis, if a suitable tooth socket be available, the alveolar operation serves both to determine the condition of the maxillary sinus and to establish drainage, while the other cavities are being investigated or treated. In patients who are too old or feeble to

¹ Logan Turner, *Edinburgh Medical Journal*, August, 1906, p. 152.

endure more radical measures, or who decline them, the obturator may be left in indefinitely. In that case, if the neighbouring teeth be intact, a solid gold plug should be fitted to the denture bearing the false first molar. During the night this is exchanged for the soft rubber plug. If several teeth be missing it is more comfortable to have the obturator and denture separate—the latter being made with a setting to receive the flange.

An anæsthetic should always be given. Nitrous oxide gas or chloride of ethyl is generally recommended for this short operation, but in cases that present any difficulty it is better to follow the nitrous oxide with ether, or the chloride of ethyl with chloroform.

Operation. The most suitable tooth socket is that of the first molar,

but if this be not available, that of the second bicuspid or second molar may be employed. If a tooth in one of those situations be carious, or be suspected as the cause of the sinusitis, its extraction and the drilling of the alveolus may be carried out under the same anæsthetic. The patient can be recumbent on an operating table, or lying back in a dentist's chair. A small maxillary sinus drill (Fig. 262) is grasped in the hand as a bradawl is held, with the forefinger lying along it to within 1 to 1½ inches from the end, where it acts as a stop to prevent the instrument from plunging too



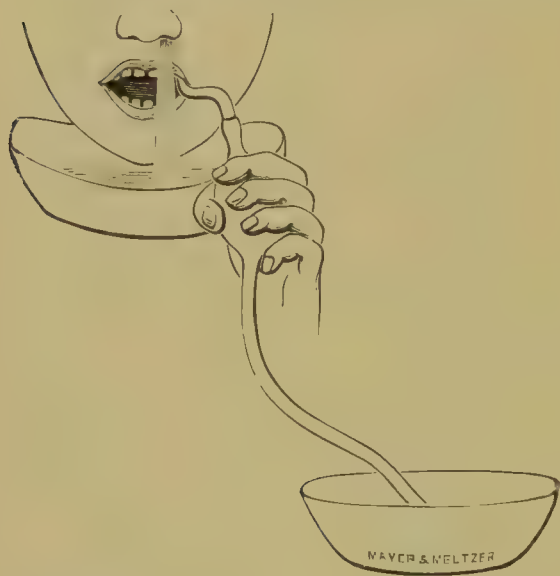

FIG. 265. WASHING OUT THE MAXILLARY SINUS FROM AN ALVEOLAR OPENING.

deeply into the sinus. The drill is held vertically against the alveolar border, and with a few quick, rotatory thrusts is pushed into the cavity. The inner of the tooth sockets is selected. If required, the hole can be enlarged by a similar instrument of a larger bore. A plug, which fits firmly into the opening, is introduced, and nothing further is required for that day. A solid vulcanite obturator is recommended. It should be left *in situ* for two or three days, when it is removed to allow of the cavity being syringed through, and is then replaced by a solid, soft rubber plug, of a somewhat smaller diameter (Fig. 263). The vulcanite obturator is better for establishing the canal; if removed too soon it may be difficult to replace it, and manipulation may set up severe neuralgia. A small size—No. 6 or 7—is quite sufficient.

At the end of two or three days lavage of the cavity is gradually instituted. A pint of warm sterile normal saline solution is sent through the cavity by a Higginson's syringe, fitted with a suitable nozzle (Fig. 264). As the stream issues from the nose it is received in a black vulcanite tray, which readily demonstrates the colour, quality, and quantity of secretion in the sinus (Fig. 265). When the pint of liquid is finished, air is blown through, so as to leave the sinus as dry as possible. The patient should be advised to replace the rubber obturator, properly cleaned and purified, as soon as possible. If this be neglected—for even as short a time as five minutes—the soft tissues may obstruct the channel so as to render the reintroduction painful and perhaps impossible. Another useful warning is not to wear a plug so long as to allow of the flanges being worn away, and so risk the penetration of the rubber tube into the cavity.

The syringing should at first be daily, even twice a day if necessary, and then gradually diminished in frequency, until after the lapse of a week it is found that the maxillary sinus is quite free of any pus or flocculent mucus. By changing the obturator daily the patient can readily tell whether a washing out is required. When three to six months have passed without any trace of secretion, the empyema may be considered cured. This is the more likely if a formerly obscure sinus becomes translucent, and if the patient passes through a 'cold' without suppuration beginning in it again. A trifling amount of discharge is sometimes kept up by the mere presence of the obturator.

If the saline solution fails to arrest the discharge permanently, I have rarely found that any other lotion is more effective. Strong antiseptic solutions are too irritating; milder ones, like boric lotion, permanganate of potash, weak mercurial lotions, &c., are without effect. If the discharge remain thick and offensive, peroxide of hydrogen may be added to the salt solution in the proportion of 2 vols. %. As an astringent, sulphate or chloride of zinc may be tried, in the proportion of 1 grain to the ounce; or the cavity may occasionally be washed out with a 2% solution of argyrol or nitrate of silver, or a solution of 1 drachm of tincture of iodine in a pint of sterilized water.

In cases where a cure has been obtained, the obturator is first discontinued during the night and is then exchanged for one of smaller size. The opening in nearly all cases will close spontaneously. Occasionally the track may be stimulated with nitrate of silver, pure carbolic acid, or a small curette.

Results. This method of treatment is only curative in uncomplicated cases limited strictly to the maxillary sinus. If all suppuration has not disappeared before the end of three months, a complete cure is not to be expected by persevering longer.

OPERATION THROUGH THE CANINE FOSSA ONLY

Desault's operation. Previously to the introduction of the Caldwell-Luc operation it was customary to make an opening into the maxillary sinus from the canine fossa, and to curette, drain, pack, and carry out all subsequent treatment through the buccal orifice. The reinfection of the

cavity from the mouth was, of course, inevitable: the treatment was prolonged and unpleasant: and the results were so unsatisfactory that the method has now been abandoned in favour of one or other of the operations to be described.

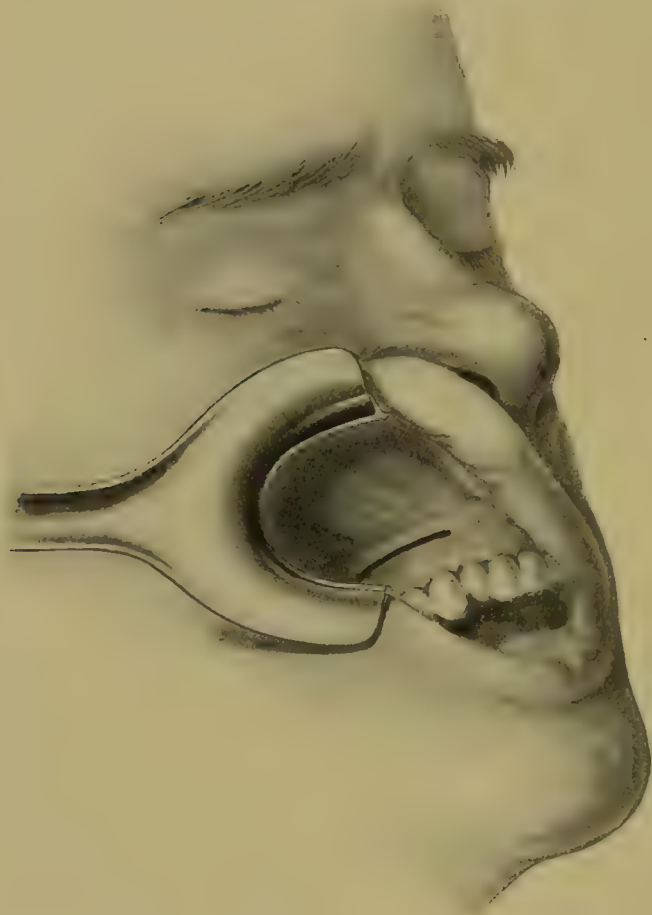

THE CALDWELL-LUC
RADICAL OPERATION

Indications. This is the favourite operation in well-marked chronic empyema of the maxillary sinus.

The mouth, teeth, and gums are purified as thoroughly as possible. The face, with any moustache or beard, should also be well cleansed. The nose on the affected side is pre-

FIG. 266. THE INCISION IN THE CALDWELL-LUC OPERATION UPON THE MAXILLARY SINUS.

pared with cocaine and adrenalin (see p. 420).

On the Continent this operation is sometimes carried out under local anæsthesia, but chloroform is generally employed. When the patient is unconscious, a sponge is packed in the post-nasal space (see p. 424), the tongue is drawn forward with a tongue clip (Fig. 253), and the chloroform administered from a Junker's apparatus.

Operation. The surgeon, armed as usual with a forehead electric search-light or Clar's mirror (Figs. 221, 222), stands on the affected side.

In addition to the post-nasal sponge, another is inserted far back between the molars on the side to be operated. This cheek sponge prevents any blood from running down into the pharynx and requires changing frequently.

The cheek being well retracted by an assistant, an incision is made half a centimetre below the gingivo-labial fold, extending from the first molar to the canine tooth (Fig. 266). It is carried down to the bone, so that the muco-periosteum can quickly be separated upwards, exposing the canine fossa. With hammer and chisel a circular piece of the wall is then cut through, measuring about half an inch across, and the opening is enlarged with bone-forceps or burr sufficiently to admit the surgeon's little finger.

The first opening of the sinus is frequently accompanied by free bleeding. This soon ceases, particularly if the cavity is packed for a little while with a strip of 2-inch ribbon gauze. During the operation, pieces of this gauze, 1 to 1½ yards long, prove very

useful in checking any oozing and allowing a clear inspection of the walls of the sinus. They may be dipped in adrenalin, or, if the bleeding is sharp, in a 10% solution of peroxide of hydrogen, and left in place for a few minutes, while iced water is freely applied to the face and neck. As soon as the bony wall has been removed, the diseased mucous

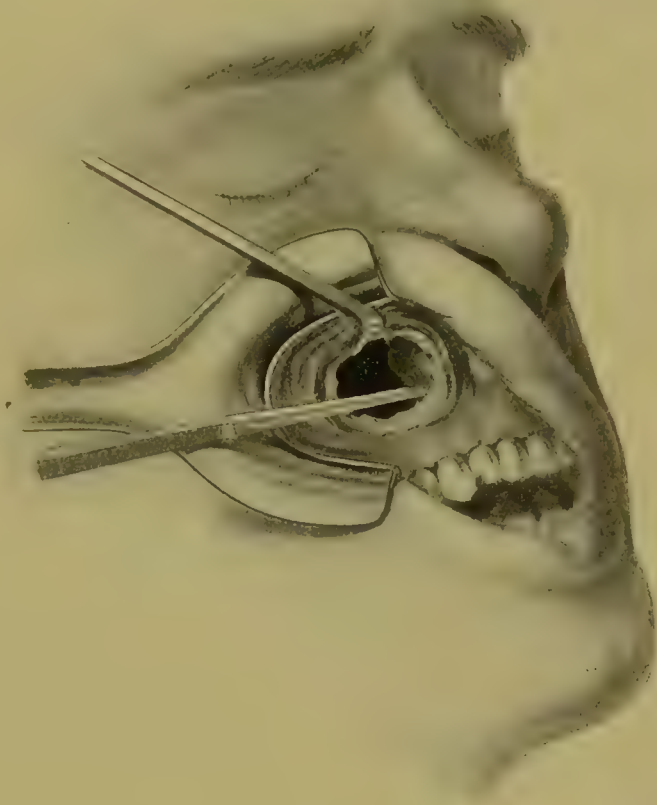

FIG. 267. THE CALDWELL-LUC OPERATION UPON THE MAXILLARY SINUS. Breaking through the nasal wall of the maxillary sinus below the level of attachment of the inferior turbinal. The opening has been purposely represented coming too far forward in order to include the view of the nasal wall of the maxillary sinus.

membrane presents in the opening in irregular, polypoid, bluish-greyish masses, bathed in pus which may be highly foetid. The diseased mucous membrane should be carefully plucked out of the cavity with a pair of Grünwald's forceps, supplemented by the use of a small ring curette, and guided by the eye and the touch of the operator's little finger. Some surgeons recommend that the whole mucous lining of the sinus be carefully and completely removed, and the walls scraped down until they are white and bare. Unless the whole mucosa is diseased, this hardly seems necessary, particularly if a free opening be made into the nose. Polypoid masses and degenerate mucous membrane are chiefly met with on the

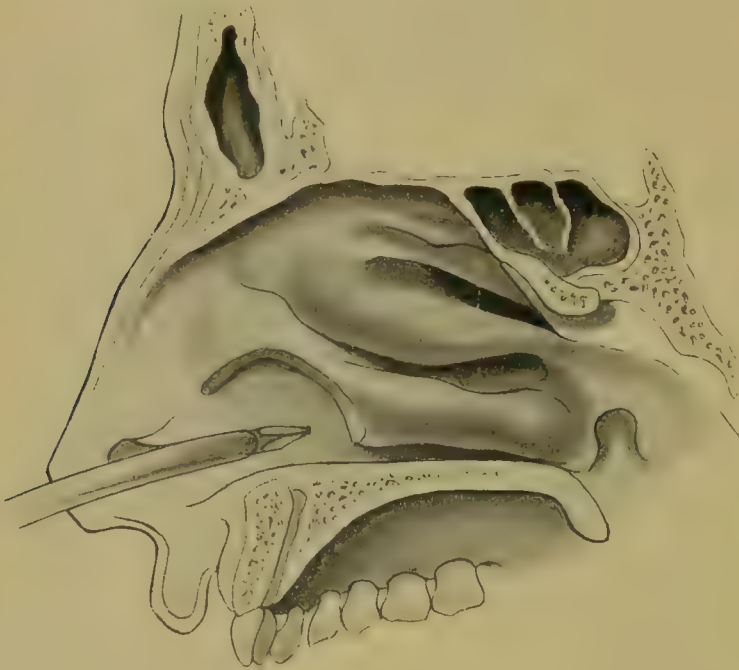

FIG. 268. OPENING THE MAXILLARY SINUS FROM THE NOSE. This is done with a Krause's trocar and canula, after removal of the anterior end of the inferior concha.

floor of the antrum (in the crevices between the cusps of the teeth), on the medial wall in the neighbourhood of the ethmoid, and in the recess in the zygomatic region, and it is to these areas that attention should be directed.

The next step is the making of a free communication with the nose. If the inferior concha is hypertrophied on the affected side, or comes so low as to obstruct any access to the nasal wall of

the maxillary sinus, its anterior extremity should first be removed (see p. 435 and Fig. 228). It is better to have done this a few weeks previously under cocaine. The nasal wall of the maxillary sinus lying below the attachment of the inferior concha is next attacked with a chisel, hammer, and punch-forceps (Fig. 269). This can be done from the side of the maxillary sinus, but I have always found it useful to break it through first from the nose with Krause's curved trocar and canula. When the end of this makes its appearance in the sinus, it forms a useful landmark (Fig. 268).

This nasal opening of the maxillary sinus should be made as large

as possible, particular care being taken to bring it well forward and to smooth down the remains of the ridge separating the nose from the sinus. The opening should allow of the surgeon's little finger passing freely from the maxillary sinus into the floor of the nose, and vice versa (Fig. 267).

Whenever the ethmoid is diseased, as it often is in maxillary sinusitis, that part of it which bounds the medial antral walls should be punched away. The middle concha, in that case, will probably have been already removed.

Some surgeons recommend that the infected corners of the maxillary sinus be now wiped out with a solution of chloride of zinc (40 grains to $\bar{3}$ j), and the cavity packed with a strip of gauze which is led out through the nostril, whence it is removed at the end of 24 to 48 hours. The use

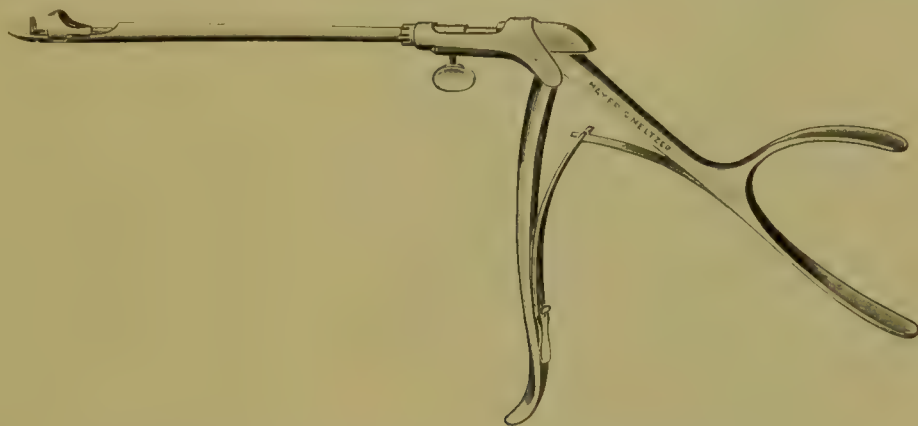

FIG. 269. OSTRONE'S PUNCH-FORCEPS. Used in breaking down the lower nasal wall of the maxillary sinus in a forward direction.

of this irritant seems inadvisable. The sinus may be syringed out with warm saline solution, and temporarily packed with a long strip of iodoform gauze, while the operation is being completed. The wound in the cheek can be closed with a couple of catgut sutures; but if there has been no destruction of the bony alveolus, this is unnecessary: the soft parts will fall into natural and complete apposition. The post-nasal sponge is removed, the iodoform ribbon gauze is withdrawn through the nostril, and the patient is put back to bed with the affected side uppermost.

After-treatment. A large pad of cotton-wool, bound firmly to the cheek over the region of the canine fossa, will relieve pain and help to keep the edges of the wound together. Nourishment should be fluid for the first three days, and taken from a feeding-cup from the opposite corner of the mouth. As a rule, there is no reaction, and the temperature seldom rises above 100° F. A little puffiness below the orbit will soon subside,

and pain is relieved by a few doses of phenacetin, aspirin, pyramidon, or some similar anti-neuralgic. The patient is frequently up and out in a few days.

As a rule, the less the local after-treatment the better. The nose may require to be cleansed with the usual alkaline lotion (see p. 427). If secretion hangs about the nasal opening of the maxillary sinus, or collects in the cavity, the latter should be washed out once or twice daily until it ceases. A short length ($4\frac{1}{2}$ in.), but large bore, silver Eustachian catheter is passed from the nose into the maxillary sinus, and a pint of

warm saline solution is sent through it with a Higginson's syringe. The patient soon learns to do this for himself, and it may have to be continued for a few weeks. If the discharge persists, the cavity may be painted over with a solution of nitrate of silver, or a strip of ribbon gauze can be moistened with argyrol solution (25%) and passed through the antro-nasal opening into the sinus, where it is left for a few hours.

Results. In cases of chronic empyema of the maxillary sinus this operation is very successful. Failure may



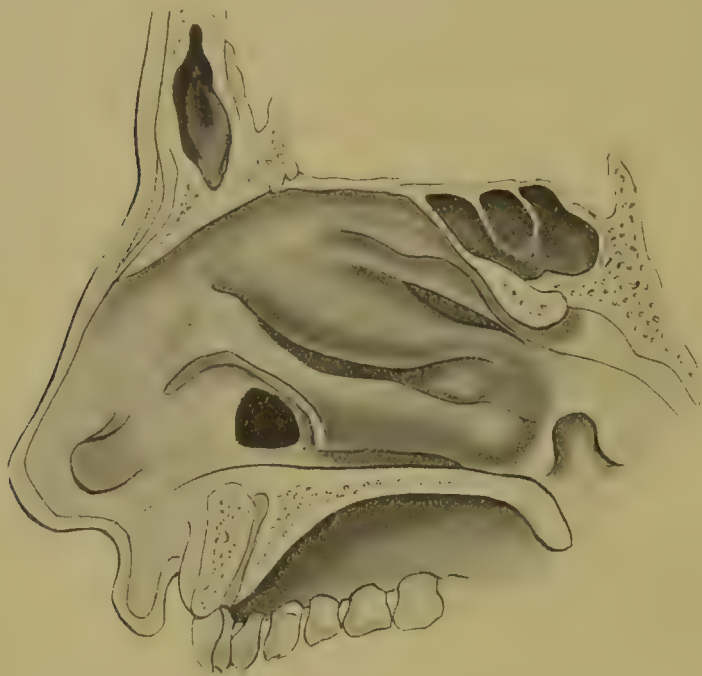

FIG. 270. THE OPENING INTO THE MAXILLARY SINUS FROM THE INFERIOR MEATUS OF THE NOSE. The anterior extremity of the inferior concha has been amputated. The opening can be extended backwards, level with the floor of the nose, and under cover of the inferior concha.

be due to overlooking stumps of teeth within the cavity, and from leaving detached pieces of the carious wall within it. If the pyogenic polypoid mucous membrane be not carefully removed, suppuration may persist. The corner which is difficult to reach is the acute anterior one. At the same time, an unnecessary denudation of the cavity will delay healing, and the scar tissue which more or less occupies the sinus will then tend to be irregular and dry, instead of being smooth and moist. Removal of too much of the inferior concha is apt to induce a scabby condition.

But persistence of nasal suppuration after this operation is generally found to be due to overlooked disease in some other sinus. The ethmoid is so frequently affected that it should always be carefully explored, and treated either before or at the time of the operation upon the maxillary sinus. Any suspicious-looking cells can be cleared away under cocaine during convalescence. Suppuration in the frontal sinus will have generally been excluded beforehand. It is perhaps more common for reinfection from the sphenoidal sinus to be overlooked.

Dangers. Operation upon this sinus is generally regarded as quite free from the risk of cerebral infection. This undeniably is so, when the empyema of the maxillary sinus is uncomplicated by suppuration in other cavities, but the operation is not free from risk if they are also infected. An operation upon one maxillary sinus has been known, even in the most skilful hands, to cause

death by meningitis or diffuse septic osteomyelitis of the cranium. Post-mortem examinations show that this disaster was due to infection spreading upwards from an infected ethmoid, frontal, or sphenoidal sinus, when local resistance had been diminished, or the virulence of the organisms has been increased by the surgical traumatism of the maxillary sinus.

Such risks are best avoided by determining the condition of all the sinuses before commencing treatment of nasal suppuration. If a tooth socket be available, the maxillary sinus should first be drained through it,



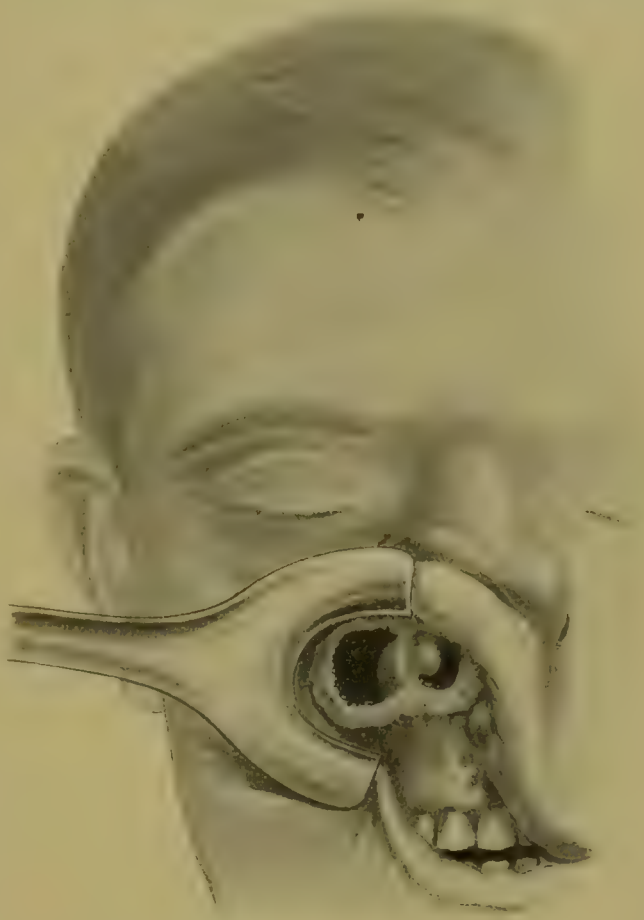

FIG. 271. DENKER'S OPERATION. This is an operation for gaining access to the maxillary sinus and the lower part of the nasal cavity on the same side. The incision through the mucous membrane, and the steps of the operation, are a combination of the operations of Rouge and Caldwell-Luc.

so as to diminish the septic intensity of the affection ; or, if there are no defective teeth, the nasal wall of the maxillary sinus should be punctured and a course of lavage carried out (p. 475). The ethmoid region, if diseased, is next treated (see p. 464). The sphenoidal orifice should be enlarged if that cavity be diseased, and the frontal sinus, if suppurating, should be operated on before the maxillary. If no tooth socket be available, both frontal and maxillary sinuses can be operated upon at the same sitting. Plugs are best avoided ; communication should be made as free as possible ; stitches need not be employed ; and everything should be done to avoid retention and secure free drainage.

Modification. In the above operation the region which generally requires to be denuded of mucous membrane is the rough floor—the irregular surface lying over the cusps of the teeth. The ridge of the nasal opening of the maxillary sinus is a situation in which secretion is apt to lodge and dry into scabs. To overcome this drawback it has been suggested by Bönninghaus that the muco-perichondrium of the outer part of the nasal floor and the interior surface of the nasal wall of the maxillary sinus should be carefully preserved in the form of a flap which is then laid down over this bare area, and fixed there by a stitch and packing.

Another drawback of the Caldwell-Luc operation is that, although inspection and treatment of the greater part of the maxillary sinus is secured, still there are two corners which are not well exposed. They are both on the floor of the sinus, the round posterior corner and the narrow acute corner in front. The nasal wall of the maxillary sinus corresponding to these two situations is not removed, and hence the corners are apt to escape inspection at the time of the operation and free drainage afterwards.

To avoid this Denker has proposed that the opening in the canine fossa should be carried forward into the nose, and the opening in the nasal wall of the maxillary sinus extended forwards to meet it. This allows of much more complete inspection and treatment of the sinus cavity, and abolishes the anterior angle. The flap of muco-perichondrium proposed by Bönninghaus can also be much more easily manipulated. It is said that there is no fear of disfigurement from the cheek falling in (Fig. 271).

DRAINAGE THROUGH THE NASAL WALL ONLY

It was long ago proposed by John Hunter, and later by Mikulicz and Krause, that an opening should be made into the maxillary sinus from the nose. This operation has latterly been developed by Claoué and Réthi, and now has many supporters.

Operation. On the Continent it is frequently carried out under

local anæsthesia, but chloroform is generally required. If the inferior concha comes down close to the floor of the nose, the anterior third or half should be removed (see p. 435 and Fig. 228). The nasal wall of the maxillary sinus lying below the attachment of the inferior concha is then broken through with chisel and hammer, or a Krause's trocar (Fig. 224), and the opening enlarged with punch-forceps (Fig. 225). For the anterior margin of the opening—the one most difficult to remove—special forceps which cut forwards have been designed (Fig. 269).

The opening is large enough to allow the introduction of curettes and of the application of treatment from the nose. The patient soon learns to wash out the sinus for himself, with a silver Eustachian catheter and Higginson's syringe, as after the Caldwell-Luc operation.

Results. The advantages claimed for this operation are that it is simple, quicker, and as effective as the one with the opening from the canine fossa. But, of course, it does not allow any inspection, and only a partial removal, of the diseased contents of the sinus.

Still the results obtained are so satisfactory,¹ that it seems advisable to try it in the majority of cases as a necessary first step, even if the Caldwell-Luc operation has to be completed later. But where the case has a long history; marked obscurity on transillumination; a foreign body in the sinus; or where the *Streptococcus pyogenes* is the virulent organism, or where the streptococcus is associated with the presence of squamous epithelium and lymphocytes,² it adds little to the gravity or complexity of the procedure if the canine fossa be opened at the same time, the diseased cavity inspected, and everything completed under the one anæsthesia.

OPERATIONS UPON THE FRONTAL SINUS

CATHETERIZING AND WASHING OUT THE FRONTAL SINUS

Indications. This method is indicated—

- (i) As a first step in diagnosis and treatment.
- (ii) To diminish the risk of retention and decrease virulence in those patients where an external operation is not indicated or is declined.
- (iii) It is rarely required for acute frontal sinusitis, although it might be used in acute exacerbation of a chronic suppuration.

Operation. It is very seldom that it is possible to sound a frontal sinus, unless the anterior ethmoidal cells have been broken down by

¹ C. A. Parker, *Brit. Med. Journ.*, October 10, 1908, p. 1099.

² Logan Turner, *ibid.*, p. 1096.

disease. When this has occurred—or when the anterior extremity of the middle concha has been removed, as described on p. 440—the anterior region of the middle meatus is well anæsthetized. Under good illumination a thin silver canula is then introduced until it reaches the middle meatus with its beak lying below and in front of the bulla ethmoidalis. By depressing the hand the point of the instrument is then directed upwards, forwards, and slightly outwards, until it slips into the frontal cavity (Fig. 272). No force should be employed. The end of the catheter is bent

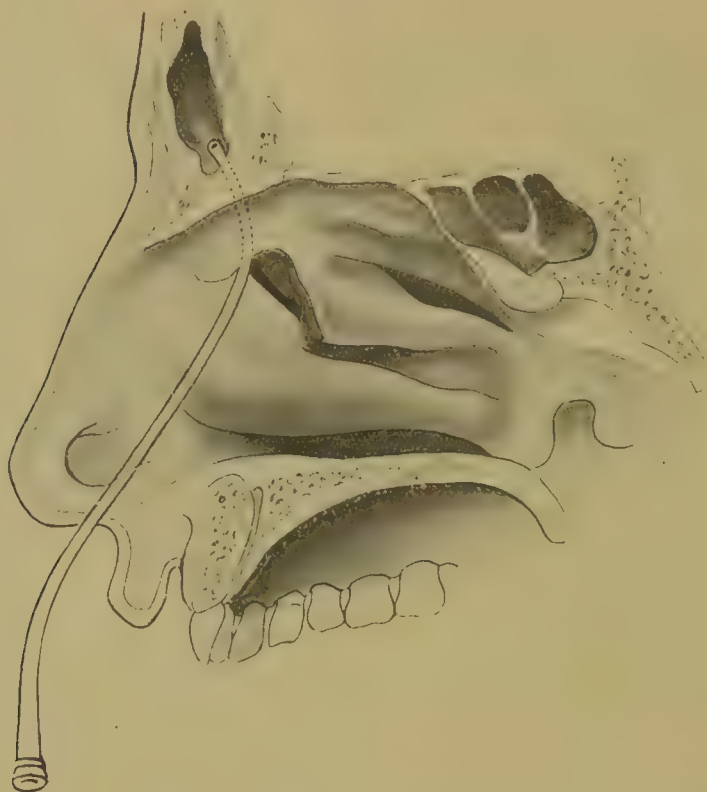

FIG. 272. CATHETERIZING THE FRONTAL SINUS.
The anterior end of the middle concha has been removed.

to suit the conditions met with. A bead of pus exuding from the hiatus semilunaris will often serve as a useful guide. If there be any uncertainty as to the catheter having entered the frontal sinus, its exact situation can be determined by the Röntgen rays (Figs. 273, 274).

A Politzer's inflation bag is now connected with the end of the frontal canula, and air is blown through it. This will be heard gurgling through the

sinus, and if the anterior region of the middle meatus is at the same time kept under observation, thick mucus or pus will be seen to be driven out by it. The Politzer's bag is then replaced by a syringe, and a pint of warm sterile normal saline solution (5j to Oj) is sent into the sinus, and as it returns is received in a black vulcanite tray. The latter readily shows up the presence of any flakes of mucus or pellets of pus. If successful, the above proceeding can be repeated twice daily.

When the cavity can be catheterized from the nose it should be washed out daily with liquids similar to those indicated for suppuration in the maxillary sinus (see p. 479).



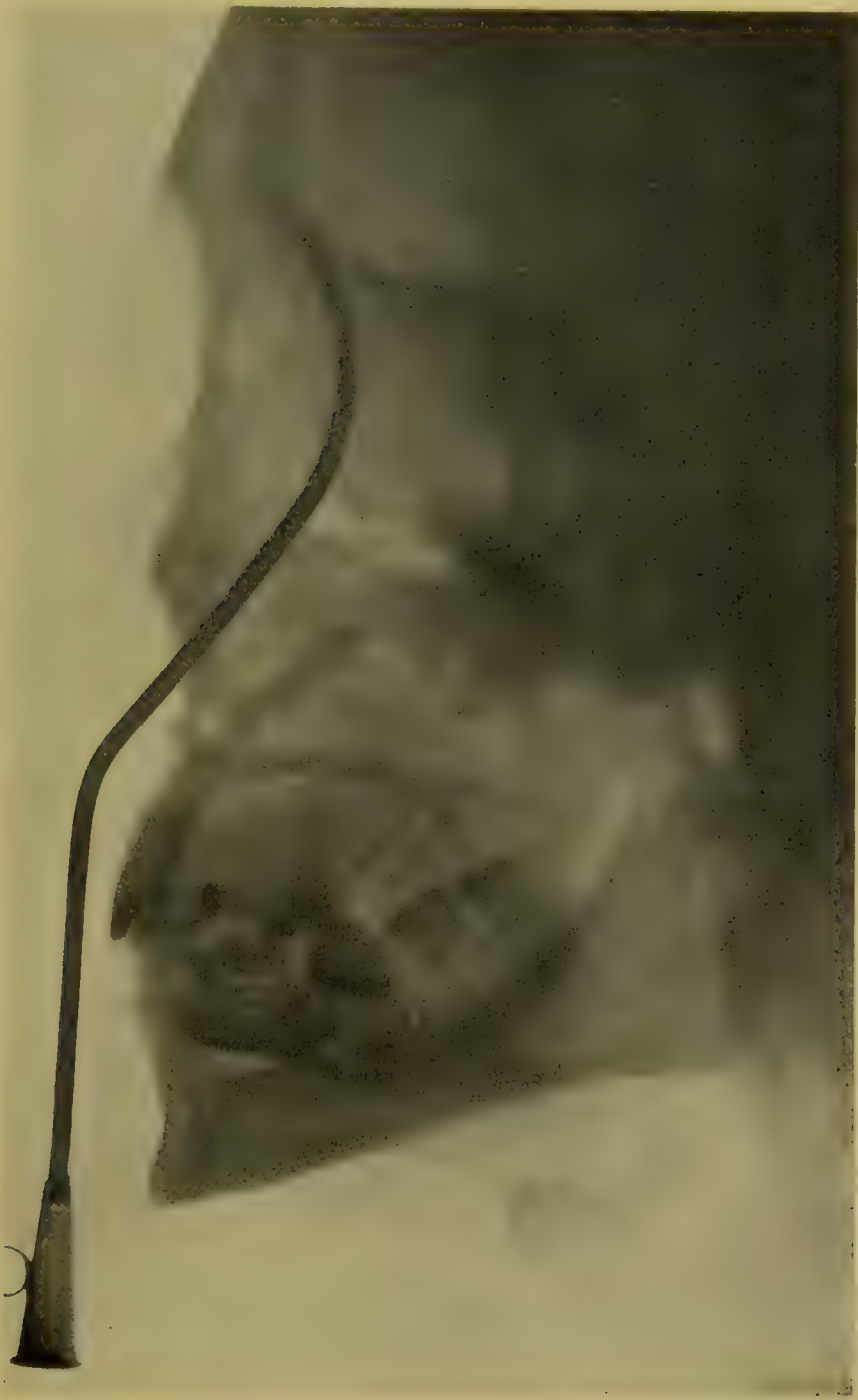

FIG. 273. RADIOGRAPH TO SHOW THE VALUE OF THE RÖNTGEN RAYS. The canula might be thought to have entered the frontal sinus, whereas the X-rays show that its point has only penetrated an ethmoidal cell. Compare with the following figure.

Results. I am very doubtful if a permanent cure is ever effected by this treatment in a case of established chronic suppuration. In a case in which I was certain that the suppuration was not of more than four



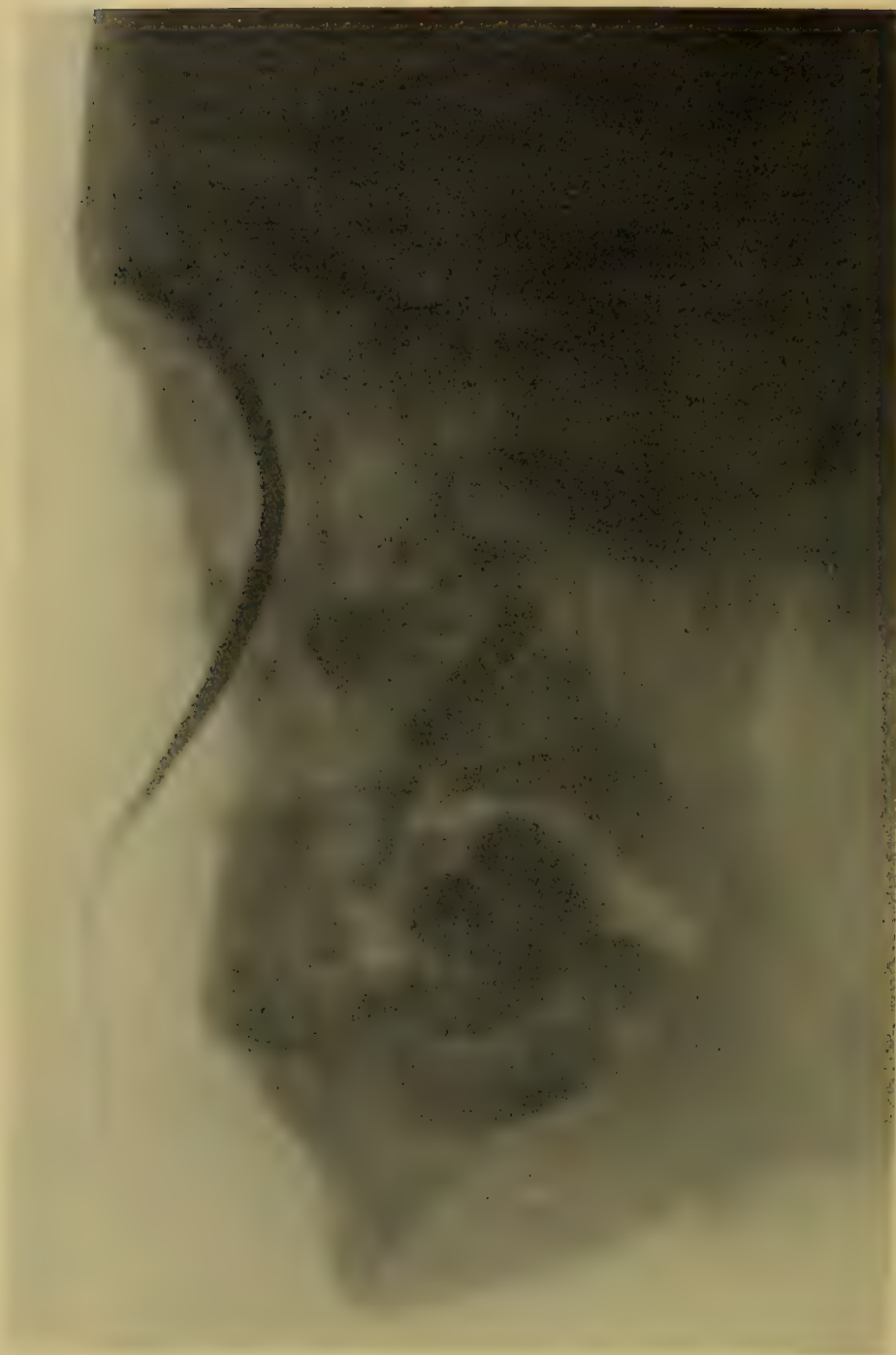

FIG. 274. RADIOGRAPH SHOWING CANULA IN THE FRONTAL SINUS.

months' duration intranasal treatment was a failure, although carried out most carefully on 44 successive days.¹

¹ *Proc. Royal Soc. Med.*, 1907, December.

The cause is very apparent whenever these sinuses come to be opened ; the cavity itself is generally stuffed with fungating mucosa, and the fronto-ethmoidal cells—where the lavage never penetrates—are affected in the same way.

OPENING THE FRONTAL SINUS IN ACUTE SUPPURATION

It is rare for this to be necessary. The contents of the cavity generally make their way through the natural ostium, before any of the bony walls give way. Still, the posterior (cerebral) wall may yield, giving rise to meningitis or cerebral abscess. The treatment of this complication is given on p. 498. The orbital wall may be penetrated, with the formation of an orbital abscess which should be evacuated. It is most uncommon of all for the anterior wall to give way. When this does occur the abscess should be opened through an incision designed on the principle given later on for chronic empyema (see p. 501).

KILLIAN'S OPERATION

At the present time the Killian operation is the one most generally employed.

Indications. The indications for this operation are thus given by Killian himself :—

1. Failure of other operations.
2. Presence of fistula or abscess, or indications of necrosis.
3. Symptoms of intracranial complications.
4. When in a case of chronic purulent frontal sinusitis there is pain and fever with a fœtid discharge.
5. Persistent headache, particularly when associated with discomfort in the region of the eye, and not relieved by intranasal treatment.
6. When this discharge from the sinus remains foul, in spite of repeated irrigations.
7. When recurring groups of polypi are produced by the suppuration in the frontal and ethmoidal cells.
8. When a simple purulent discharge is not relieved by careful intranasal treatment, and the patient desires permanent relief by radical operation.

A radiograph is taken and is an extremely useful help to indicate the size and extent of the frontal sinus, and to prepare the surgeon for meeting with troublesome orbito-ethmoidal cells.

As the ethmoid is diseased in nearly all cases it should be cleared away at previous sittings, under cocaine or chloroform (see p. 464). Even when healthy, the anterior extremity of the middle concha should be amputated (see p. 440). If the antrum be also suppurating

and a suitable tooth socket be available, the alveolus will have been drilled at one of these preliminary treatments. If the sphenoidal sinus be suppurating, its orifice will have been enlarged.

One hour before the operation the strips of ribbon gauze, soaked in adrenalin with the addition of 5% cocaine, are carefully laid all over the mucous membrane of the nose on the affected side. The face, moustache, and beard are well purified. When the patient is under chloroform three pencils of tightly rolled cotton-wool are introduced into the nose; one along the middle meatus, a second in front of the



FIG. 275. KILLIAN'S OPERATION UPON THE FRONTAL SINUS. Shows the skin incision, with the transverse scratches made to ensure correct coaptation of the flaps.

inferior concha upwards towards the bridge of the nose, and the third in the inferior meatus. The first two pledgets are useful afterwards for anatomical definition, and the third keeps them in place. A sponge is inserted in the post-nasal space (see p. 424).

Operation. There is no advantage in shaving off the eyebrow. It can be thoroughly purified and helps to locate the skin incision; if removed, it takes some time to grow again, and is apt not to correspond in size with the eyebrow of the opposite side. The skin incision is first defined by scratching through the cutis with the tip of the knife. It starts at the outer end of the eyebrow, passes inwards along the very centre of the eyebrow itself, and then sweeps downwards and outwards over the side of the nose, to end on the cheek (Fig. 275). When the whole

extent has been marked out three or four cross scratches are made. The object of this is to ensure correct coaptation of the flaps, and to avoid any risk of disfigurement. Returning to the lateral extremity of the incision, it is now carried down through all the soft tissues till it meets the periosteum. The flaps are retracted a little upwards and downwards, while the free hæmorrhage is met with pressure forceps. The periosteum incisions are now carefully planned. Starting again from the outer corner the knife is drawn inwards parallel to, and slightly above, the upper margin of the supra-orbital arch; but, instead of

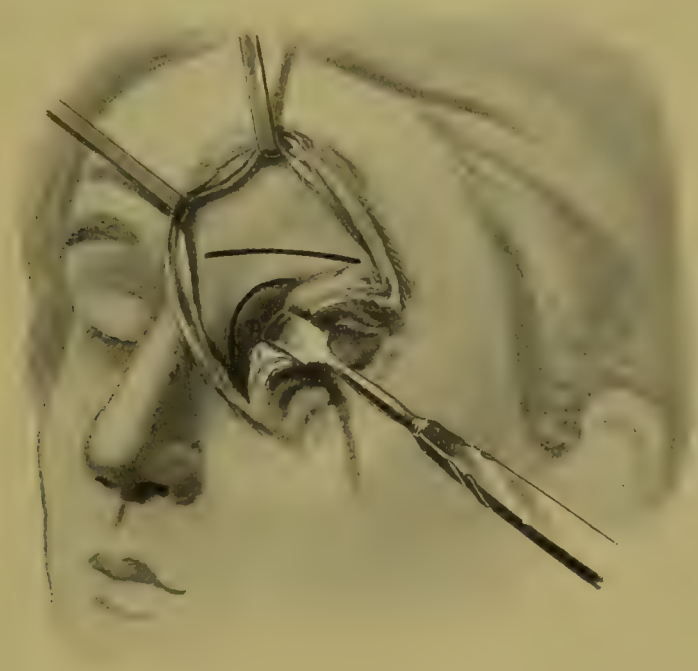

FIG. 276. KILLIAN'S OPERATION UPON THE FRONTAL SINUS. The thick lines indicate the incisions through the periosteum.

curving round the inner end of the orbit, in the track of the skin incision, it is kept straight along under the upper flap to end over the glabella. The periosteum can now be reflected from the front of the sinus, and pushed upwards with the skin on to the forehead. The lower skin flap is detached and retracted downwards, until the medial third of the supra-orbital arch is defined. The periosteal covering is next cut through by carrying the knife along the lower border, but instead of passing inwards parallel to the first periosteal incision this second one sweeps down on to the side of the nose, in the track formed by the skin incision (Fig. 276).

The periosteum is carefully peeled off the nasal process of the maxilla, and turned down from the medial third of the supra-orbital arch,

exposing a triangular area of bone. The periosteum must be carefully preserved over the inner part, to avoid the risk of necrosis of the arch, which is converted into a bridge, the 'Killian bridge', by the opening in bone below and above it.

The upper flap of soft parts, with the periosteum, is well retracted up on to the forehead. The radiograph will have given an idea of the extent to which the front wall of the sinus must be laid bare. With a chisel and hammer the sinus is opened at its medial extremity. A good plan is to employ Killian's triangular curved chisel (Fig. 278) and to

FIG. 277. PERIOSTEAL ELEVATORS.

cut a trench in the bone along the upper margin of the bridge. This trench is gradually deepened at the inner end until the sinus is entered. The entry is generally announced by the bulging upwards of the blue, polypoid, pyogenic membrane into which the thin white delicate mucosa of the cavity has been converted. The anterior wall is now completely removed with hammer, chisel, and forceps. Those of Lombard, Horsley, Hajek (Fig. 280), Jansen, Citelli (Fig. 279), or similar models enable us to



FIG. 278. KILLIAN'S TRIANGULAR CURVED CHISEL.

bevel down the margins of the cavity carefully as it slopes up on to the forehead.

The pyogenic membrane is now carefully plucked away with a pair of Grünwald's forceps. I never find it necessary to curette the cavity, which must always be a risky proceeding. Small pledgets of ribbon-gauze, if gently rubbed along the surface and into the corners, will detach every scrap of diseased mucosa.

The septum separating the two frontal sinuses may be found to be defective. The opening through the eyebrow on one side may open into a cavity which communicates only with the nasal cavity of the opposite side—one sinus being very large and extending far beyond the median line, while the other is quite small. Or only one frontal cavity may be present. An extensive acquaintance with the surgical anatomy of the region is required to prepare the surgeon for encountering these and

other irregularities, and the systematic use of radiography will prevent him from being taken by surprise.

The next step is to make the opening below the bridge. The exposed surface of the nasal process of the maxilla is cut through with the triangular chisel. The opening is enlarged with bone-forceps until free access is obtained to the anterior ethmoidal cells. The pledgets

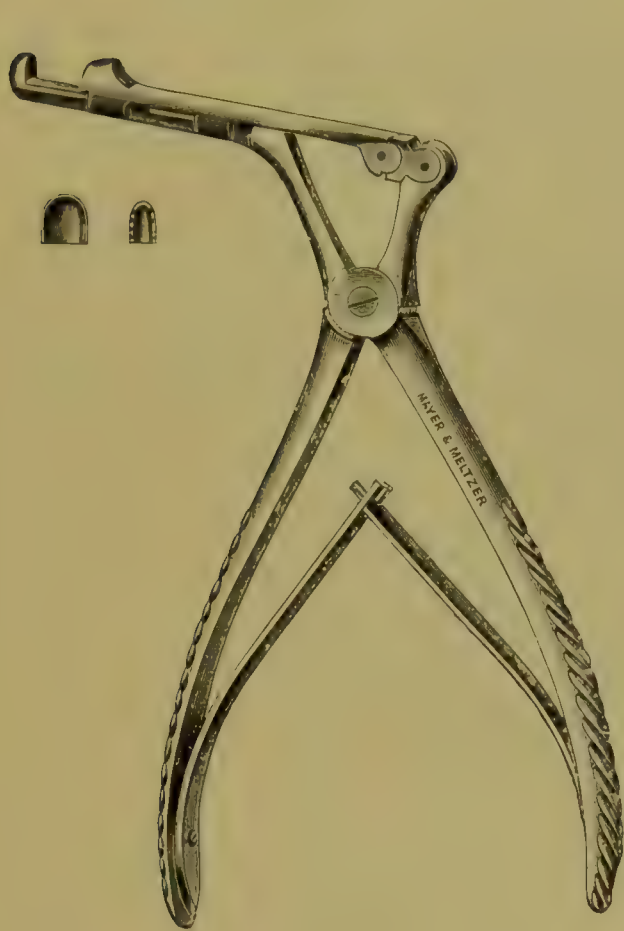

FIG. 279. CITELLI'S BONE-FORCEPS.

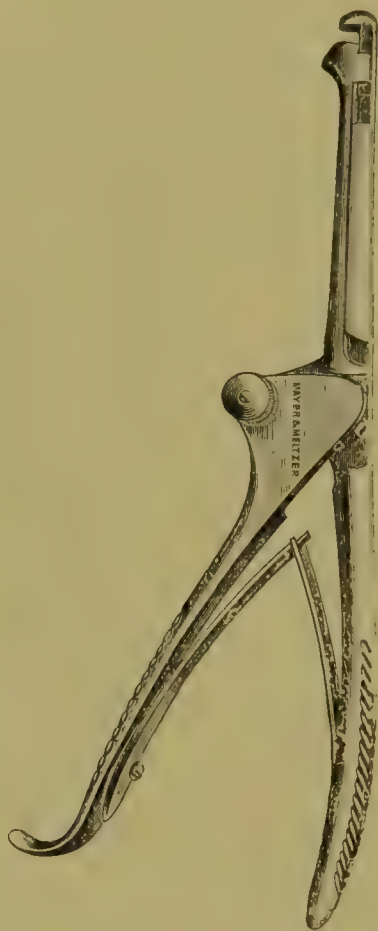

FIG. 280. HAJEK'S BONE-FORCEPS.

of cotton-wool placed in the nose at the beginning of the operation now come in to help as guides. The periosteum is further elevated from the lacrimal bone above its groove, from the orbital plate of the ethmoid as far back as the anterior ethmoidal vessels, and from the orbital plate of the frontal bone below the bridge and extending outwards to the trochlear attachment and the supra-orbital notch. During this proceeding the contents of the orbit are protected from pressure by several folds of gauze, and are carefully retracted outwards by Killian's protector. The area of bone which can now be clipped away comprises parts of the

lacrimal, of the lamina papyracea, and of the floor of the frontal sinus. The whole of the floor of the sinus must be removed, either from above the bridge or from below. If this cannot be done without anxiety as regards the attachment of the pulley of the superior oblique, it is better to risk this than to leave pus-secreting pockets of orbito-ethmoidal cells



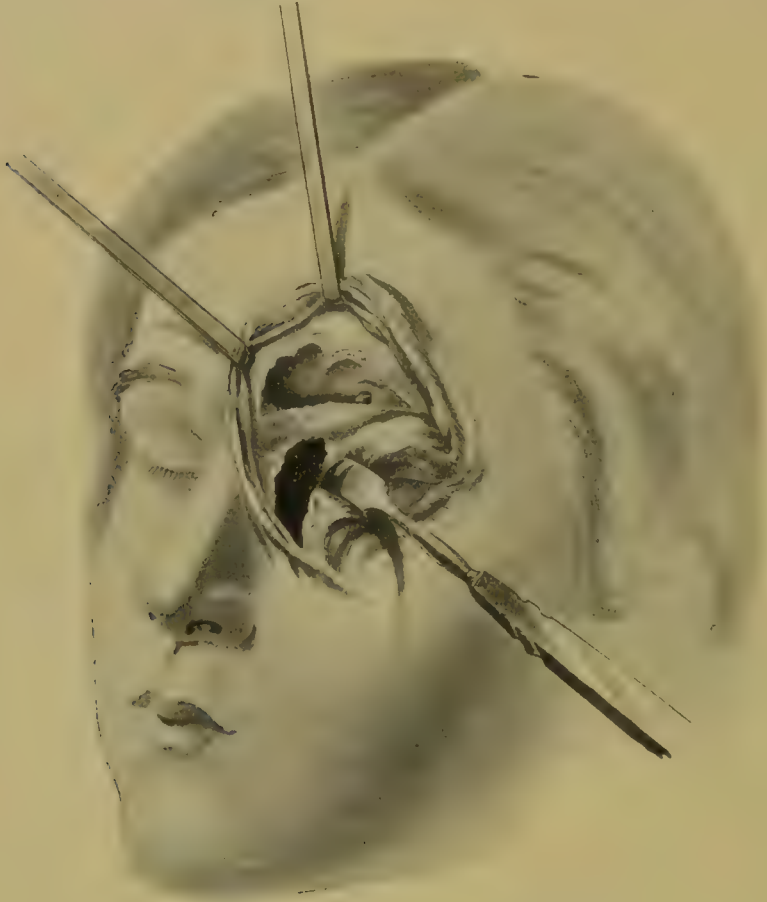

FIG. 281 KILLIAN'S OPERATION UPON THE FRONTAL SINUS. The periosteum has been preserved on the bridge. Above this the frontal sinus is exposed: at its inner (nasal) extremity the frontal bulla is indicated, mounting up into the cavity; at the outer extremity an arrow indicates the orifice of a fronto-orbital cell which should be opened up. The periosteum lying above the bridge has been retracted up with the soft parts on to the forehead. Below the bridge is the opening to the ethmoidal region. The curved retractor is protecting the eyeball.

cut off from drainage in the roof of the orbit. But the pulley of the superior oblique should never be divided from its attachment to the rim of the orbit. It is much safer to reflect the periosteum further laterally and downwards from the lower border of the Killian bridge. In doing this the pulley of the superior oblique is detached with it; any diplopia, most noticeable on looking downwards and outwards, is generally

temporary ; and as a rule it will disappear when the swelling subsides and the periosteum gets back to its anchorage (Fig. 281).

It is this part of the operation which is the most delicate, tedious, and important. It is very common to meet with irregularities. The orbital recess of the frontal sinus itself may run back in the roof of the orbit nearly as far as the foramen opticum. One or two galleries may be met with in the roof of the orbit—prolongations of orbito-ethmoidal cells—passing outwards as far as the temporal end of the eyebrow. Their presence can only be revealed after removal of the floor of the frontal sinus proper, and in this way two or three bony dissepiments may have to be removed before the orbital fat arises, as it should do, to occupy the lower part of the exposed frontal sinus. In this part of the operation much help is obtained by the careful use of a probe, by frequently securing a field free from bleeding by pressure with adrenalin or peroxide, and by the knowledge previously gained by skiagraphy.

If the Röntgen rays have shown that the frontal sinus does not extend above the level of the bridge, or if radiography be not available and there is any uncertainty as to the extent of the cavity, this lower opening should be made first.

In the inner part of the large orifice which has been made below the bridge the deeper ethmoid cells can be treated, and the sphenoidal ostium is much nearer than when viewed from the introitus narium, so that it is easy to enlarge it and deal with the contents.

Now, as throughout the operation, great care must be taken to shield the eyeball with gauze pads and the protector. The hanging pressure forceps are apt to be pushed against the globe.

The whole area of operation is next carefully cleaned with warm normal saline solution. Any projecting corners or loose spicules of bone are removed. If any point of pus should show up it must be carefully followed to its source. The cotton-wool pledgets are removed from the nose. The pressure forceps are twisted off, and any vessels that require it are ligatured. A strip of ribbon-gauze is loosely packed in the lower part of the enlarged fronto-ethmoidal space, and the end is led down to the nasal orifice. The flaps are brought together, and care is taken that the reflected periosteum is pulled back with them. Formerly Killian in the majority of cases used to sew up the whole wound at once. He now agrees that it is safer to leave the lateral angle with a small drainage-tube running inwards and downwards to the area of the fronto-ethmoidal cells. The inner part of the incision in the eyebrow, and all the part lying below the bridge, can be closed. Killian employs aluminium-bronze wire, and a metal suture seems preferable, as the contamination of the wound edges makes stitch abscess not uncommon.

Secondary suture—on the second or third day—is reserved by Killian for cases when (1) the history or appearance of the mucosa indicates a recent exacerbation, (2) there is a history of erysipelas, (3) the pus is very foetid, (4) there is any history of a tendency to wound complications, or (5) there is marked invasion of the diploë in the frontal bone.

Double cyanide gauze, wrung out of boric lotion and covered with a good supporting pad of cotton-wool, is then put on. But when there is any question of intracranial complication, when the pus is foetid or there is any necrosis, and when the surgeon is forced to operate during an acute exacerbation, it is better to apply warm boric fomentations and leave the upper and lateral supra-orbital part of the incision freely open.

After-treatment. The patient is put to bed on the sound side, so as to assist drainage. He is advised not to blow the nose, but to hawk as much of the secretion as possible backwards and then expectorate it. The gauze drain is removed from the nose at the end of twenty-four hours, and is not renewed. The drainage-tube at the temporal end of the incision is changed at the end of forty-eight hours, and afterwards is removed and cleansed daily. The dressing is also changed daily, after the first forty-eight hours, so as to keep a careful watch for any retention. On the fifth day the sutures can be removed, and soon afterwards the dressing can be discontinued and the eye left uncovered. Intranasal treatment should be avoided for a while. But after two or three weeks the granulating surface behind the bridge is painted occasionally with a 2 to 3% solution of nitrate of silver. Any crusts are removed after soaking with peroxide of hydrogen.

Complications and dangers. The operation is not free from danger. Latent cerebral trouble connected with the sinus may be roused into activity by the local traumatism, however skilfully effected. The shock, or the lowered local resistance, may stimulate a latent infection in neighbouring sinuses, and also weaken the lines of defence protecting the cranial cavity.

In 1905 Logan Turner collected the record of twenty-four deaths which had occurred after operation on the frontal sinus.¹ This number has been exceeded by the fatalities since published and the much greater number which have never been recorded.² The chief dangers are (1) a spreading septic osteomyelitis, (2) meningitis, and (3) abscess in the frontal cerebral lobe.

Infection of the bone is indicated chiefly by a puffy, tender swelling on the forehead or temple, adjoining the upper flap. There may be

¹ Logan Turner, *Edinburgh Medical Journal*, 1905, March.

² *Die Komplikationen der Stirnhöhlenentzündungen*, von P. H. Gerber, Berlin : S. Karger, 1908.

little or no rise of temperature, and little complaint on the part of the patient. But no time should be lost in laying the wound freely open, searching for any shut-off focus of pus, and applying hot boric fomentations diligently. Once infection is established in the bone it may be impossible to stay its progress, even by the most thorough removal of diseased tissue ; but the effort should be made.¹

Meningitis is an equally dangerous complication. It may arise without direct injury to the cerebral wall of the sinus. If, during removal, the anterior end of the middle concha be damaged too high up, the lymph channels around the olfactory nerve may be opened so freely that infection spreads along them to the meninges. Or the cerebral wall may sometimes be broken through without a serious result, if the dura mater be left intact behind it. But if there be any damage done to the wall in the neighbourhood of the crista galli or cribriform plate, the dura mater is almost inevitably injured at the same time, and a rapid and fatal meningitis may be expected. The infection is generally streptococcal, and surgery is powerless to stop its progress.

Abscess in the frontal cerebral lobe may arise from operation on the frontal sinus. In my experience it is more apt to occur independently of interference with the sinus, to remain latent, and then to be simply roused into activity by the local traumatism. The symptoms are, unfortunately, very vague. Rise of temperature, headache, irritability, drowsiness, and optic neuritis may be present. On the occurrence of these symptoms the sinus should be freely reopened, and the posterior (cerebral) wall carefully inspected for any necrosing area. In any case it should be removed and the frontal lobe explored in all directions.²

These dangerous complications, in many cases, were no doubt due to a failure to recognize that the complicated group of ethmoidal cells were involved in all cases of chronic frontal suppuration, and that previous to the introduction of the Killian operation our operative methods were very apt to dam up suppuration in dangerous corners. Finally, it was only when rhinologists first began to investigate frontal sinusitis that it was recognized what a dangerous region this is. To be convinced of this it is only necessary to compare the anxiety inspired by our regard for the cerebral wall of the frontal sinus with the calmness with which we regard an opening into the middle fossa, or through the dura mater, in mastoid operations.

¹ H. Tilley, *Lancet*, 1899, August 19, p. 534, and *Edinburgh Medical Journal*, 1905, March, in paper of Logan Turner's. Dan McKenzie, *Journal of Laryngology*, 1913.

² A successful case is reported, *Proc. Roy. Soc. of Med., Lond.*, 1908, June meeting, by L. V. Cargill, William Turner, and the writer.

We are not yet in possession of definite evidence in regard to the proportionate number of deaths which are due directly or indirectly to pus in the frontal sinus. Some observers hold that more deaths have occurred from operation than from neglected cases. Molinié has followed the history of fifteen private patients with frontal sinusitis, and not operated on, for ten years. Only one has died, and that was from another cause.¹ In any case we may still accept Lermoyez's dictum: 'Avoir une sinusite chronique est chose moins grave qu'on ne croit: opérer une sinusite frontale est chose plus sérieuse qu'on ne le dit.'²

Doubtless the dangers have been diminished since the more general adoption of the Killian operation, but accidents may occur in the most skilful hands. This must be kept in mind when drawing up the indications for interference.

Results. In uncomplicated cases, successfully operated on, the results are most satisfactory. The preservation of the Killian bridge quite prevents any really unpleasant disfigurement. The depression which may form above it is proportionate to the size and depth of the cavity. No man need decline the operation on account of the scar left. In women we are able, with the help of a radiograph, to form an idea beforehand as to the degree of depression which may be left. This, if required, can be remedied by the injection of paraffin (see Vol. I), but, fortunately, the frontal sinus in women is not, as a rule, so deep as in men.

As regards cessation of purulent discharge the result will depend on the extent of the sinus, the presence of complicated orbito-ethmoidal cells, and the skill of the operator. If the ethmoidal labyrinth has not been completely dealt with, one or two cells may continue to secrete. It may be wiser to leave them alone. In very deep sinuses a 'dead space' between the back of the Killian bridge and the posterior (cerebral) wall of the sinus remains open, and may continue to secrete if not cicatrized over evenly.

But secretion is no longer pent up in the fronto-ethmoidal group of cells, and the patient is relieved of headache, depression, and other symptoms of septic absorption.

THE OGSTON-LUC OPERATION

This operation was first described by Ogston,³ but was independently conceived by Luc.⁴ Its principle is to make a fairly free opening into the frontal sinus, and then establish a large communication with the

Annales des Maladies de l'Oreille, 1905, juillet, ii. 72.

² Ibid., 1904, XXX. vi. 579.

³ Ogston, *The Medical Chronicle*, 1884, December.

⁴ Luc, *Société Française d'Otologie*, Paris, 1896, mai.

nasal cavity. The inner part of the supra-orbital rim is sometimes destroyed. But the operation does not provide for the treatment of orbito-ethmoidal cells, the anterior ethmoidal region and the sphenoidal wall are not exposed, and if there be a large orbital recess to the frontal sinus it cannot be satisfactorily dealt with.

Indications. But the Ogston-Luc procedure, or some modification of it, is still suitable in (1) exploratory openings of the frontal sinus, (2) when the sinus requires opening for a recent and acute infection,¹ and (3) for mucocoeles and suppurating mucocoeles.²

Operation. A general anæsthetic is required. It is not necessary to shave the eyebrow, but the surrounding skin should be well purified. A curved incision is made through the eyebrow down to the bone along the inner third of the supra-orbital ridge, reaching from the supra-orbital notch to opposite the inner canthus. In the latter direction it can be extended if the ethmoidal region is chiefly affected, and if the ethmoid only requires exposing the incision is placed lower down.

With a raspatory the soft parts are turned upwards and downwards so as to expose the anterior wall of the sinus, which is opened with chisel and hammer. A probe will indicate its depth and direction. The opening is enlarged with bone-forceps sufficiently to allow inspection of the interior of the cavity, and permit of the passage into the nose being enlarged with forceps, curettes, or burrs. The polypoid mucosa occupying the sinus and the fronto-ethmoidal cells along the passage to the nose are carefully plucked away. A drainage-tube or wick of gauze is inserted from the sinus down into the cavity of the nose, so that it can be withdrawn from the opening at the end of twenty-four hours. The drainage-tube is replaced by some surgeons. The frontal wound is sometimes closed at the time of the operation, and sometimes left open.

Results. These are variously given by different observers. Thus one author states that it will effect a cure in 85% of cases,³ while another operated by this method in eleven cases, of which two died and not one was completely cured.⁴

The subject does not require further discussion, as most operators have now given this operation up in favour of the improvements wrought in it by Killian. Luc himself has abandoned it in favour of the Killian operation. The latter is undoubtedly to be preferred in all cases of well-established chronic purulent sinusitis with fungating mucosa and involvement of the ethmoidal cells.

¹ StClair Thomson, *The Practitioner*, 1906, July.

² Logan Turner, *Edinburgh Medical Journal*, 1907, November and December.

³ Lermoyez, *Annales des Maladies de l'Oreille*, 1902, novembre.

⁴ H. L. Lack, *Edinburgh Medical Journal*, 1902, June, p. 542.

KUHNT'S OPERATION

In this operation the entire anterior wall of the frontal sinus is chiselled away, so as to allow of the soft parts covering it being pressed down into the cavity until they are applied to the posterior wall. This, naturally, effects a complete obliteration of the cavity, but in order to secure it the orbital ridge has frequently to be removed to such an extent that a frog-like prominence is given to the eye, and the resulting disfigurement is very marked. Besides, this operation does not deal with the orbital recess of the sinus, or the orbito-ethmoidal cells—the most important part of the operation. In fact, the only advantage of this operation—complete obliteration of the sinus—is secured by Killian's operation, which also allows these regions to be dealt with, permits free drainage into the nose, and avoids disfigurement.

OPERATIONS UPON THE SPHENOIDAL SINUS

Surgical Anatomy. In operating on this sinus there are many anatomical and pathological points which it is desirable to remember. Only a few of them can be recalled.

The cavity is seldom absent, although it may be quite small. Its size and conformation may be irregular. Thus in one instance it may extend far out into the wing of the sphenoid, while in another it may be even smaller than a posterior ethmoidal cell invading the body of the sphenoid bone and lying above it.

While the sphenoidal sinus on one side is very small the opposite one may be so large that it comes in relation with the optic groove of the opposite side.

The anterior wall of the sphenoidal sinus can be opened with safety. The roof comes into close relation with the structures round the sella turcica. The outer wall is close to many large blood-vessels which might cause troublesome hæmorrhage if wounded. The upper outer wall may be as thin as paper.

There may be deficiencies present in the bony walls, so that, for instance, the mucous membrane of the sinus and the dura mater may be in direct contact.

The Röntgen rays give such valuable information as to the size and relations of the cavity, as well as to diseases in its cavity or walls, that a radiograph should be taken in all cases (Figs. 282 and 283).

SOUNDING AND WASHING OUT THE SPHENOIDAL SINUS

Indications. Lavage alone may be sufficient for acute or recent cases, but in chronic forms of suppuration a larger and permanently

patent ostium must be established, both to allow of more effective drainage and of treatment of the interior of the cavity.

When the interior of the nasal chamber is in a normal condition it is only possible to catheterize this cavity in a limited number of cases. The region of the middle concha and olfactory cleft is carefully prepared



FIG. 282. RADIOGRAPH OF THE SPHENOIDAL SINUS. The beak of a punch-forceps is seen in a posterior ethmoidal cell (which has been opened) and pressing against the anterior wall of the sphenoidal cavity.

with cocaine and adrenalin. A pledget soaked in the mixture is inserted between the middle concha and the septum, and pushed backwards until it reaches the anterior wall of the sinus.

A canula is then inserted in a sloping direction inwards and upwards diagonally across the plane of the middle concha until it impinges on the nasal surface of the sphenoid, in the neighbourhood of the ostium (Fig. 284). The latter is found by feeling with the tip of the catheter. The opening is never visible in health. It may lie a little external to

the direction of the olfactory cleft—about 5 millimetres from the middle line.

If this plan be not successful, the ostium sphenoidale can more certainly be discovered in the following way. A more complete and prolonged application of cocaine is carried out, particularly in the neighbourhood



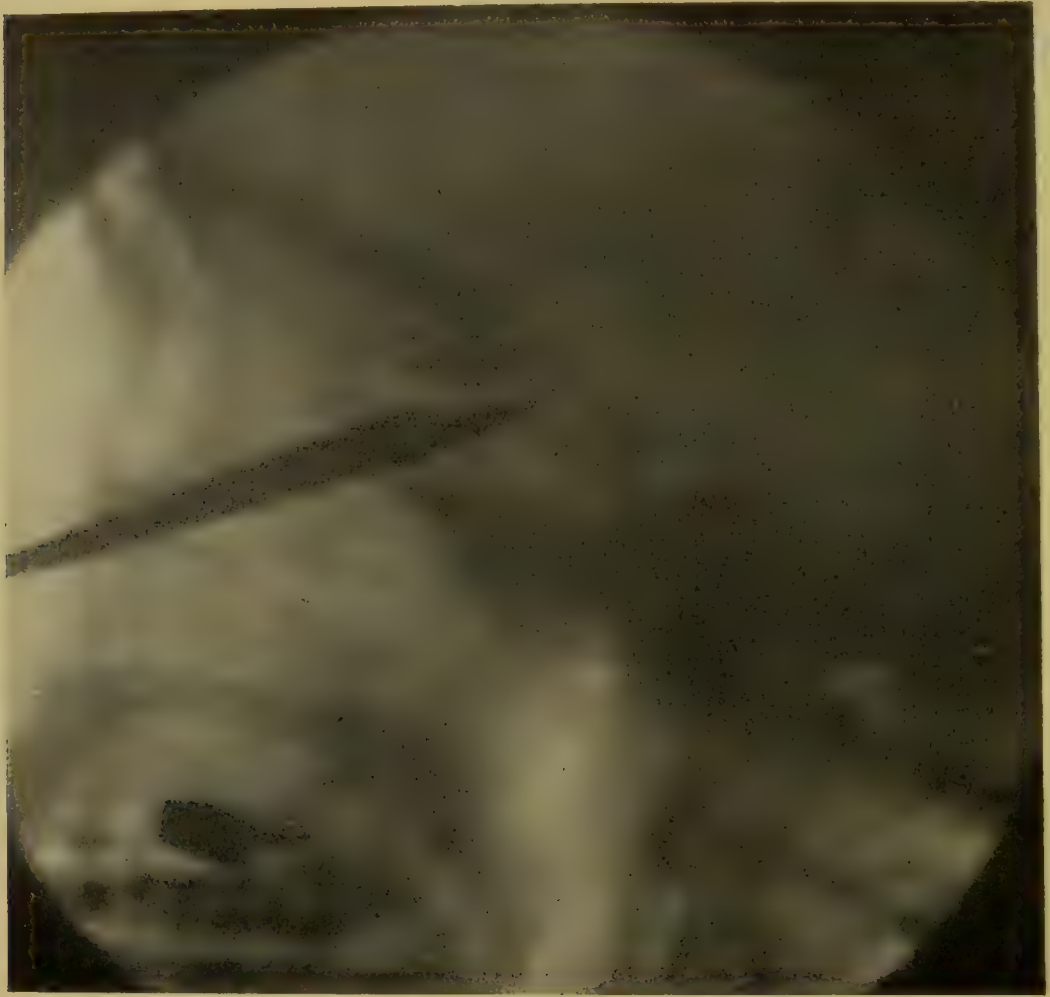

FIG. 283. RADIOGRAPH OF THE SPHENOIDAL SINUS. This is a sequel to the preceding illustration. The front wall of the sinus has been broken through, and the beak of the forceps is now shown inside the sphenoidal cavity.

of the olfactory cleft and the speno-ethmoidal recess. Killian's long nasal speculum (Fig. 285), sterilized and warmed, is inserted between the middle concha and the septum. By separating the blades of the speculum the passage is dilated, so that the instrument can be slipped farther in, and so, by alternating movements of expansion and advance, the front wall of the sinus is brought into view. During this procedure the middle concha is crowded laterally, and no alarm need be caused if a slight cracking sound shows that its attachment has been fractured.

The mouth of the sphenoidal sinus is often indicated by the muco-pus oozing from it or pulsating in harmony with the pulse. If discharge be not escaping the ostium may be only a potential and not an actual orifice—like that of the meatus urinarius—and has then to be more carefully sought for and detected with a probe. If there be difficulty in finding the ostium, the front wall should not be broken through until the presence and size of the sinus has been demonstrated by means of a radiograph (Figs. 282 and 283). The sinus is washed out, as described for the frontal and maxillary cavities.

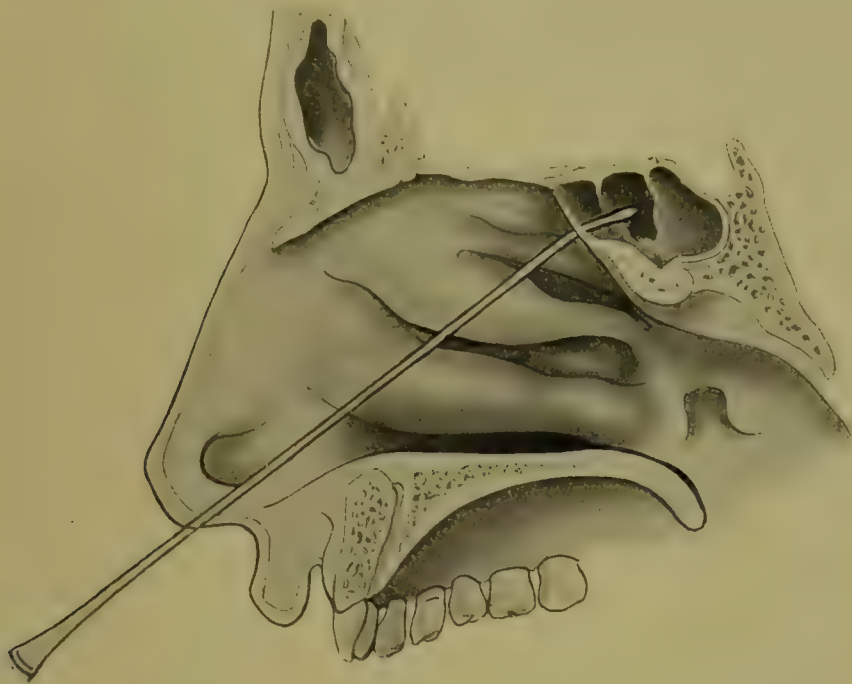

FIG. 284. CATHETERIZING THE SPHENOIDAL SINUS.

OPENING THE SPHENOIDAL SINUS

Indications. Profuse purulent post-nasal catarrh, persistent headache, orbital or ocular or intracranial symptoms, call at once for relief. Not infrequently suppuration in other cavities will not cease, even though operated on, until the sphenoidal sinus has been treated.

Operation. Unless long-standing suppuration or ozæna have produced such atrophy of the middle concha that the front wall of the sphenoidal sinus is easily inspected from the front, it will be necessary to remove the greater portion of the middle concha. If the anterior end has had the typical amputation performed (see p. 440), then the rest can be removed with the punch-forceps of Grünwald, the wire snare, or, under nitrous oxide anæsthesia, the spokeshave.

This will bring the anterior wall of the sinus with its ostium into view. Killian's long nasal speculum (Fig. 285) may still be necessary. With the help of cocaine the ostium can then be enlarged with various instruments. Hajek's hook can be inserted into the orifice and the front wall torn away. I have not found this satisfactory. It is much simpler to insert the beak of a small Grünwald's forceps into it, or a small ring-knife, and by a series of boring and screwing motions to render the ostium patent. It is then easy to introduce a beaked Grünwald's or some such punch-forceps as those of Cordes (Fig. 287) and cut away as much of the front wall as may be required. This can be done freely in an

inward and downward direction, and an opening as large as the tip of the little finger, and sufficient for drainage and treatment, is thus established.

When describing the removal of posterior ethmoidal cells (see p. 465) it was pointed out that the tip of the forceps not uncommonly breaks through the thin portion of the anterior sphenoidal wall.

If the natural ostium sphenoidale be not visible it would be risky to make an artificial opening without first determining by radiography the presence and size of the sinus. When this has been ascertained, palpation with a pair of sinus-forceps or a Lichtwitz's trocar and canula will generally detect a thin spot where firm pressure is sufficient to penetrate into the cavity. The opening is then enlarged as described.

In all these procedures care must be taken that the instrument does not burst suddenly through the front wall with such force that it impinges on and damages the posterior wall.

The opened sinus must be dealt with according to the conditions met with. Necrosed portions of bone may require to be removed, but they rarely occur, except in syphilitic cases. Polypoid masses of mucous membrane, obscuring the opening, may be carefully lifted out with forceps or curette, so as to facilitate drainage; but it is never necessary to think of curetting the interior generally, and particular regard should be paid to the posterior wall.

After-treatment. Profuse hæmorrhage has sometimes occurred after opening the sinus. In a case of Gleitsmann's the bleeding did not

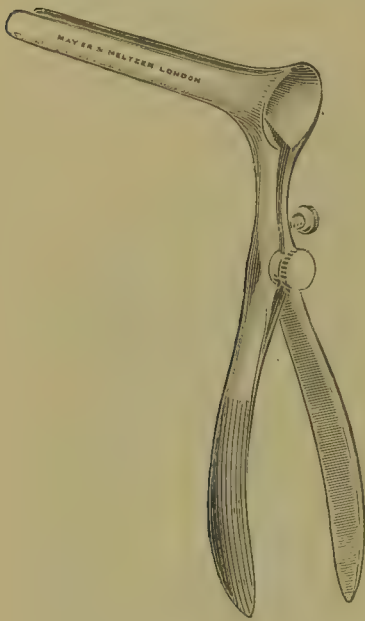

FIG. 285. KILLIAN'S LONG NASAL SPECULUM.

take place until seven days after the operation,¹ and in one of C. R. Myles's cases profuse hæmorrhage occurred on the ninth day and required ligation of the external carotid.² It is possible that the bleeding in such cases may come from a branch of the internal maxillary artery, or even from the cavernous sinus. It can be met by firm plugging with a long strip of 1-inch ribbon-gauze, of which the end is soaked in adrenalin or peroxide of hydrogen. Hæmorrhage is not a complication that I have ever met with, after having opened a large number of



FIG. 286. RADIOGRAPH SHOWING A PROBE IN THE SPHENOIDAL SINUS.
An india-rubber obturator is in the maxillary sinus.

sphenoidal cavities, and I do not think it is to be dreaded if the opening be made as directed.

The sinus is washed out with a warm normal saline solution. The addition of peroxide of hydrogen may be useful. The condition of the mucous membrane may be improved by cleansing the sinus with iodoform emulsion, or plugging it for twelve or twenty-four hours with iodoform ribbon-gauze. Any pigment can be kept in contact with the walls for some time by dipping the end of a piece of ribbon gauze into a solution of argyrol (25%) or nitrate of silver (2%) and packing it into the cavity.

¹ *Transactions of the American Laryngological Association*, 1895, p. 91.

² *Ibid.*, 1903, p. 241.

The other end of the strip is left just within the vestibule of the nose, so that the patient can withdraw it himself.

But if a sufficient opening has been made into the cavity to allow of natural ventilation and drainage, it is well to abstain from too much local medication—particularly if there be neither polypus, necrosis, nor foreign body in the sinus, and if it be not subject to reinfection from the suppuration in the posterior ethmoidal cells. It is remarkable how, under such conditions, suppuration will cease in a sphenoidal sinus if left alone, when, if frequently treated, secretion will continue indefinitely. In my experience the sphenoidal sinus is one of the most satisfactory of the accessory sinuses to treat.¹

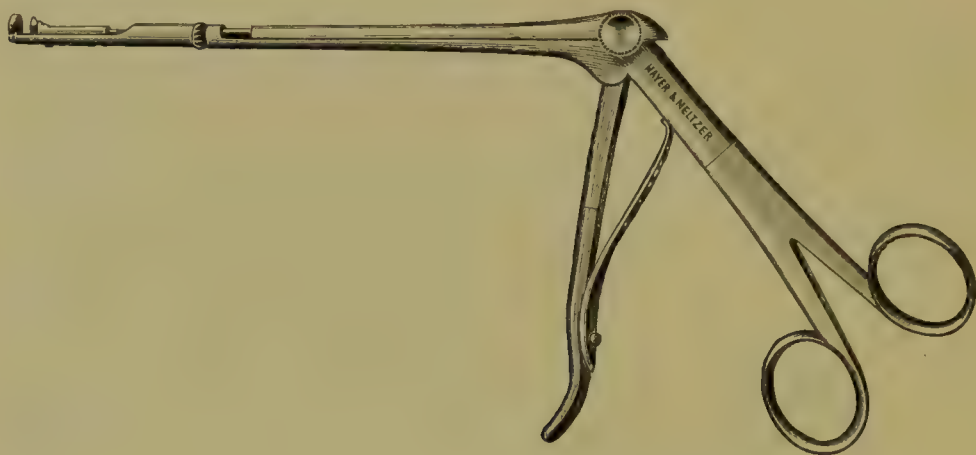

FIG. 287. SPHENOIDAL PUNCH-FORCEPS.

Other methods. The sphenoidal sinus can also be opened and treated during Killian's operation on the frontal sinus (see p. 497).

It has been proposed to approach the sphenoidal sinus by first traversing the maxillary sinus. Such a complicated route, involving extensive destruction of tissue, has no advantage over the direct and simple method described. Attempts to reach the sphenoidal sinus from the nasal part of the pharynx are not practical. This is easily seen by observing the thickness of the floor of the cavity depicted in Fig. 284.

OPERATION IN MULTIPLE SINUS SUPPURATION

Before starting treatment in a case of multi-sinusitis a complete examination should be formulated. The importance of making the differential diagnosis as complete as possible cannot be overestimated.

In initiating treatment, attention should be directed first to the

¹ *Proceed. Section of Laryn., Royal Society of Medicine, Meeting of June, 1908 ;* *ibid.*, June, 1912.

ethmoidal region. The ethmoid should be attended to in all cases of suppuration in the frontal sinus. It is generally necessary, in any case, to clear it away to gain access to the sphenoidal orifice. It is well to remove it before or during operation on the maxillary sinus. The sphenoidal sinus should be catheterized, and, if infected, the orifice will require enlarging and the cavity treating. A frontal sinus should be washed out several times before deciding on a radical operation. It not uncommonly ceases to secrete after the ethmoid has been cleared.

The radical operation on the frontal sinus should not be embarked on until the ethmoid and sphenoid have been attended to. A radical frontal operation should take precedence of the maxillary, unless both cavities are operated on at the same time.

CHAPTER VI

OPERATIONS INVOLVING THE NASAL PART OF THE PHARYNX : OPERATIONS FOR RETROPHARYNGEAL ABSCESS : OPERA- TIONS FOR ADENOIDS

METHODS OF OBTAINING ACCESS TO THE NASAL PART OF THE PHARYNX THROUGH THE NOSE

MANY growths in the naso-pharynx, whether originating in the space or descending into it from the choanæ, can be removed by the following method.

Indications. This operation is indicated for the ordinary mucous polypus of the nose when presenting in the post-nasal space. Polypoid masses of the ethmoid may project through the posterior cavity and are removed in the same way. A naso-pharyngeal polypus (also called choanal polypus, post-nasal polypus, or benign pharyngeal polypus) is easily removed by this procedure. Innocent tumours of the post-nasal space, such as papilloma, adenoma, fibroma, and cysts, can be removed by the same method.

Under cocaine. Cocaine and adrenalin (see p. 420) should be carefully applied to the septum and conchæ, as it is the passage of the instrument from the front which is often the most painful part of the proceeding. The pharynx should be lightly sprayed with a 5% solution of cocaine so as to check reflex action.

While the patient is seated in the ordinary examination chair the surgeon stands at his left hand and introduces a looped snare (Fig. 251, p. 462) through the nostril most suitable for approaching the root of the growth. When the snare has reached the post-nasal space, the surgeon introduces the purified forefinger of the left hand through the mouth and up behind the soft palate, as in Fig. 230. Here it serves to manipulate the loop over the growth, and hold it close to the root of the pedicle while the snare is pulled home.

A few minutes should be allowed to elapse to permit the patient to recover from the unpleasant manipulation, and also to allow of coagulation of the strangulated blood-vessels. The growth should not be cut through, as it is wiser to pluck it from its attachment by a quick movement of avulsion.

The growth may come away with the snare through the nostril, or may fall into the pharynx and be expectorated.

In fairly roomy nostrils a stout polypus forceps can be used instead of the snare.

Under chloroform. In nervous subjects the same method should be carried out under a general anæsthetic, care being taken that the growth does not cause embarrassment by occluding the larynx.

Under chloroform, of course, more extensive operations can be carried out on the post-nasal space. The pedicle can be attacked with a pair of scissors with long handles, short blades, and slightly curved on the flat. These are introduced through that nostril which appears to be in most direct line with the pedicle, to act as a raspatory, and then cut through the base of the growth. In some cases an instrument such as Langenbeck's elevator (Fig. 277) will prove useful if introduced through the nostril. The growth is then removed through the mouth by a twisting movement with a strong volsella.

OPERATIONS FOR OBTAINING ACCESS TO THE NASAL PART OF THE PHARYNX THROUGH THE MOUTH

Many growths in the nasal part of the pharynx can be removed through the mouth, without preliminary operations through the face or through the hard or soft palate.

Indications. The following method of access to the nasal part of the pharynx is chiefly called for in true fibroma of the nasal part of the pharynx, otherwise called naso-pharyngeal polypus, fibroid tumour of the base of the skull, fibroid tumour of the nasal part of the pharynx, retro-maxillary polypus, or juvenile sarcoma of the nasal part of the pharynx.

It is also a plan of procedure which may be called for in any very large, innocent tumours of the nasal part of the pharynx, particularly in cases where nasal stenosis prevents access from the nostrils. It would be a suitable method in any operable cases of malignant disease of the post-nasal space.

Operation. The patient is chloroformed and placed in the position of Rose (hanging head). The mouth being propped open, and the tongue drawn forward, the tumour is explored with the forefinger, to detect and detach any secondary adhesions. A raspatory which works laterally is passed from one side of the nasal part of the pharynx to the other above the growth. A rugine which works in a sagittal plane is then introduced below the tumour and made to pass upwards behind it—the reverse movement of Gottstein's curette in the removal of adenoids (Fig. 289). This movement is facilitated by securely gripping the tumour and

dragging it forwards with a stout pair of alligator or volsella forceps. The tumour can thus be so liberated that, with some twisting movements, it can sometimes be extracted entire—often dragging down with it through the nasal part of the pharynx any prolongations thrown forward into the nose.

It is useless to attack such growths as true fibroma of the nasopharynx with an ordinary wire snare, or such an instrument as a pair of adenoid forceps. For these firm tumours, specially powerful forceps have been designed by Doyen and Escat.

Hæmorrhage is apt to be sudden and copious, but the more rapidly and completely the growth is removed the sooner will bleeding cease—even spontaneously. After complete removal firm pressure with a marine sponge will generally check it. A post-nasal plug should be avoided, and is not usually required. Incomplete operations not only start hæmorrhage but may start septic absorption.

Modifications. (a) *Preliminary laryngotomy.* A preliminary laryngotomy, strongly recommended by J. W. Bond and extensively adopted by Butlin, adds nothing to the dangers of the case. It allows of the laryngeal part of the pharynx being packed, so that there is no anxiety in regard to the descent of blood into the lungs, and it permits the steady administration of the anæsthetic through the laryngotomy canula. The surgeon is thus relieved of two great anxieties, and can devote himself without embarrassment to more deliberate operation.

The laryngotomy tube can be removed as soon as the patient recovers consciousness and all hæmorrhage has ceased.

(b) *Division of the soft palate.* In addition to the operation of laryngotomy, the following procedure will allow of more deliberate removal.

The soft palate and uvula are carefully divided in the median line, and a silk ligature is placed through each lateral half so that they can be held forward out of the way. This gives more direct access to the post-nasal tumour, and if then found to crowd the cavity too closely to allow of manipulation, the posterior part of the hard palate can be chiselled away in the median line. At the conclusion of the operation the divided palate is carefully united in the median line (see Vol. II).

Selection of method. In some cases operation through the mouth may have to be combined with a second operation from the front—such as the method of Moure (see p. 467) or that of Rouge (see p. 471).

Rapidity of operation is important, as, once the pedicle has been cut through, or the body of the tumour removed, the hæmorrhage tends to subside spontaneously, or is quickly controlled by packing.

The hanging-head (Rose) or the Trendelenburg position is generally recommended.

The preliminary laryngotomy seems desirable in many cases. The division of the palate should be avoided if possible. It may not always unite, and is less likely to do so if subsequent operations are required. The soft palate is very elastic, and in some cases it can be tied out of the way by means of a soft rubber catheter passed along the floor of the nose, and out through the mouth.

Ligature of the external carotid, strongly recommended by Chevalier Jackson,¹ is not necessary unless the patient is very anæmic or weak from former hæmorrhages. It should then be only a temporary ligature (see Vol. I, p. 383).

Hæmorrhage, as already remarked, is chiefly guarded against by rapid and complete operation. The preliminary use of adrenalin and cocaine, the administration of lactate of calcium, and the other methods recommended for the prevention of bleeding (see p. 422) should be carefully attended to. But in every case preparation should be made beforehand for ligature of the external carotids and for saline infusion.

OPERATION FOR RETROPHARYNGEAL ABSCESS

Indications. The disease is serious, and when not diagnosed almost inevitably ends in death. Before the abscess bursts death may result from spasm of the glottis, laryngeal œdema, or asphyxia. The affection runs its course in 5 to 10 days, and if the abscess opens spontaneously death almost inevitably results—either from suffocation, or septic pneumonia, or cardiac failure.

Operation. When the diagnosis is settled intervention should be prompt. It is not necessary to wait for distinct fluctuation. The pus focus may be so difficult of manipulation in an infant, and the pharyngeal muscle may be so thick and indurated, that it is practically impossible, even in the later stages of retropharyngeal abscess, to detect the presence of pus by palpation.²

The evacuation of the abscess through the mouth was formerly looked upon as dangerous, owing to the difficulty of drainage, the fear of pus burrowing behind the œsophagus, and the risk of flooding the larynx with pus. The more difficult plan of opening it from the neck was generally recommended. The majority of cases can be opened through the mouth with perfect safety.

No general or local anæsthetic is administered, but everything necessary for an immediate tracheotomy should be ready at hand. No gag should be employed, a tongue depressor or the operator's left forefinger being

¹ *The Laryngoscope*, xiv, 1904, p. 267.

² M. A. Goldstein, *ibid.*, xviii, January, 1908, p. 46.

sufficient both to keep the mouth open and act as a guide. The infant is swaddled in a shawl so as completely to control the movements of the extremities and is then laid on its side on a low pillow, and held by a trustworthy assistant. The sinus-forceps used for opening a peritonsillar abscess are thrust into the most prominent part of the swelling, and the opening enlarged by separating the blades as they are withdrawn. A slender, sharp-pointed bistoury, guarded and guided by the index-finger, may be used instead of the forceps. The pus will pour out through the nose and mouth. The incision of the pharynx should be free, deep, and long, and directed against the posterior wall of the pharynx and as close to the median line as possible, so as to avoid any chance of wounding the internal carotid.

The surgeon may feel more security if, with the same precautions and with the patient in the same position, he first aspirates the pus cavity.

If more accustomed to it, he may also prefer to have the child flat on its back, with the head overhanging the edge of the table.

Suffocation may be so imminent when the patient is first seen that a preliminary tracheotomy is required.

The external operation, which leaves a certain scar, is reserved for some rare cases—as when the abscess is too low to be easily reached through the mouth, when the spasm of the masseters cannot be overcome, when a large pulsating vessel is noticed in front of the abscess, and when the abscess points towards the neck. It is also the suitable one for the chronic and generally tubercular form of abscess more commonly met with in older patients.¹

The external operation is made through an incision along the posterior border of the sterno-mastoid muscle, and the dissection is carried behind the large vessels of the neck and in front of the prevertebral muscles.

After-treatment. The after-care of the patient will require consideration, since the disease is generally met with in the feeble and ill nourished.

If the abscess be opened in good time the patient is at once relieved and begins to recover rapidly.

REMOVAL OF ADENOIDS

Indications. The removal of naso-pharyngeal adenoids is not called for simply because they are accidentally discovered to be present, nor does the need of operation depend solely on the size of the growths or the nasal obstruction they produce. Adenoids require removal when-

¹ George E. Waugh, *The Lancet*, September 29, 1906. See also Vol. II.

ever the symptoms attributable to them call for relief. These symptoms may be arranged in three groups, according as they are those (i) of nasal stenosis, (ii) of secondary septic infection, or (iii) of reflex effects.

(i) Amongst the first are mouth-breathing and all the numerous sequelæ, including facial, buccal, dental, and thoracic deformities. It must not be forgotten that mouth-breathing may never be present, and yet deformities of the chest or septic or reflex results can be produced by a small amount of growth in the post-nasal space.

(ii) Amongst secondary septic infections are catarrhal conditions of the auditory (Eustachian) tube and otitis media, and catarrhal infection of any part of the air-passages. Cervical glands and so-called 'glandular fever' occur in this group, as do septic gastritis and other conditions caused by the conveyance of sepsis to more distant parts.

(iii) Various reflex effects are sometimes attributable to naso-pharyngeal adenoids. Laryngismus stridulus, reflex cough, chorea, convulsions, night-terrors, enuresis nocturna, and aprosexia are some of the ailments which may justify operation on Luschka's tonsil.

As it is chiefly in children that this operation is required it is important to see that they are free from indication of infectious fevers. The operation should be postponed until any acute catarrh has subsided. If there be otorrhœa the ears should receive suitable cleansing treatment for a week or two beforehand. The condition of the teeth requires attention.

The operation is so frequently carried out in private houses that it is well to make inquiries into the health of the members of the household, recent illness, and sanitation. When possible, a large, airy room with a south aspect should be chosen.

Operation. In adults it is possible to carry out the operation under cocaine. On the Continent, particularly in hospital practice, it is often done without any anæsthetic at all. In this country general anæsthesia is almost the universal custom. Opinion is divided as to which is the safest and most suitable anæsthetic to employ.

When the removal of tonsils or other operation is not carried out at the same time, an anæsthesia of less than a minute is sufficient. In adults, and in children over 10 years of age, nitrous oxide does excellently. Younger children are apt to be alarmed by the face-piece and apparatus necessary for nitrous oxide, and this gas does not seem so suitable for them as for adults. In younger children chloride of ethyl is extensively employed on the Continent, but has not met with general favour here.

When the tonsils require removal, or any other operation on the upper air-passages is carried out at the same time, and in young children generally, an anæsthesia allowing of more deliberation is desirable. For

this, some operators employ ether,—preceded or not by nitrous oxide. But the well-known objections to pure ether in the surgery of the air-passages have caused the preference to be given to chloroform, or to one of the mixtures of chloroform and ether.

The patient should lie quite flat on the operating table, with only a low pillow or folded towel under the head. The anæsthetist, who takes charge of the gag and flexes or rotates the head as directed, stands at the end of the table. At the patient's right hand stands the surgeon, and within easy reach are his instruments, sponges, and iced water. Standing on the same side and behind him is the nurse. Her duty is to soothe the patient while passing into unconsciousness, and later on to roll him well over on to his right side as the operation finishes.

The operation can be carried out more correctly, rapidly, safely, and comfortably if the surgeon be armed with an electric forehead search-light (see p. 419). Failing this, the table should be brought close up and parallel to a window, with the patient's right hand next the light.

Surgeons differ as to the degree of anæsthesia desirable. Some like it to be quite light, so that the patient is all the time in the struggling stage and requires his hands to be controlled by the nurse. I think this is quite as dangerous as when the anæsthesia is pushed until the patient is relaxed, with the corneal reflex just abolished, and the swallowing and coughing reflexes still present.

When the anæsthetic is administered steadily, with plenty of air, a degree of unconsciousness is generally secured which will allow of an operation lasting two or three minutes without any further administration. Should the patient show signs of recovering consciousness more chloroform can be given from a Junker's apparatus.

The anæsthetist then opens the mouth with a suitable gag, such as O'Dwyer's, Doyen's, or Mason's, and maintains the patient's head exactly in the middle line of the body. Directing the electric search-light into the pharynx, the surgeon depresses the tongue with a spatula in the left hand, while with the right he holds the adenoid curette—some modification of the original Gottstein model (Fig. 288). This is best seized firmly dagger-wise (Fig. 290). It is then introduced along the tongue and slipped up into the post-nasal space. Once safely behind the soft palate and kept straight in the middle line, no harm can be done. Dropping the tongue depressor, the surgeon depresses the handle of his instrument until the beak of it is felt in contact with the posterior free margin of the septum. Pressing the cutting blade firmly and steadily along this it is swept upwards, backwards, and downwards along the vault of the nasal part of the pharynx, while the curette revolves around an imaginary centre in its shaft (Fig. 289). As the instrument is with-

drawn from the pharynx, its cage will be found to contain the adenoid growth, removed *en bloc* and generally complete (Fig. 290). Should the growth slip from the cage, or remain semi-detached from the posterior pharyngeal wall, it can be seized and lifted from the throat with a pair of post-nasal forceps (Fig. 226).

The rush of blood which now takes place is met by rolling the patient



FIG. 288. ADENOID CURETTE. StClair Thomson's modification.

well over to his right side, with his face over the edge of the table, so that the blood can run into the right cheek and so out through the mouth. With the patient on his side there is no anxiety of asphyxia from descent of blood or fragments of growth into the trachea, and the surgeon can more deliberately explore the post-nasal space and, with a simple adenoid

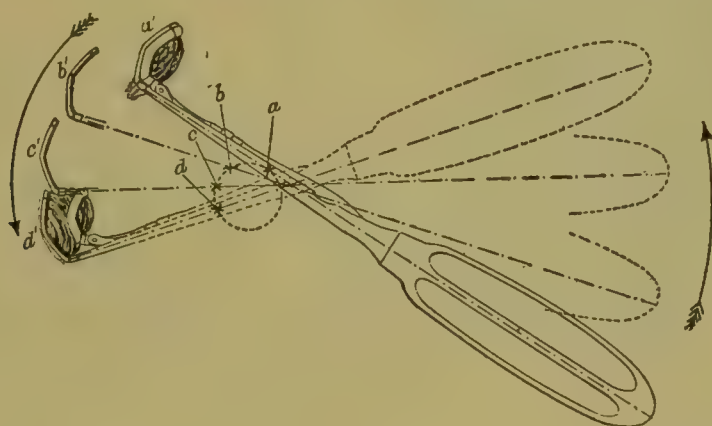

FIG. 289. THE REMOVAL OF NASO-PHARYNGEAL ADENOIDS. Semi-diagrammatic illustration to show how the curette revolves around an axis which moves from *a*, through *b* and *c*, to *d*. The growth is pressed into the fenestra of the instrument in the *a'* position, and when the sweeping movement has brought it to *d'*, it is detached and caught in the cage.

curette, remove any lateral remains of growth which may have escaped the caged curette.

Sponges are merely used to cleanse the mouth and pharynx in order to make sure that no semi-detached fragments are left behind. If present, tonsils can be conveniently removed at this stage.

Bleeding, which may be very free for a minute or two without any

cause for anxiety, is promptly arrested by freely sluicing the patient's face and neck with ice-cold water.

After-treatment. The patient is put back to bed, lying well over to one side. He should not be allowed to lie on his back, or left unattended, until consciousness has returned. Collapse may occur at this time, generally as a precursor of vomiting, or blood may be vomited and then, owing to the patient's semi-conscious condition, may be drawn into the trachea.

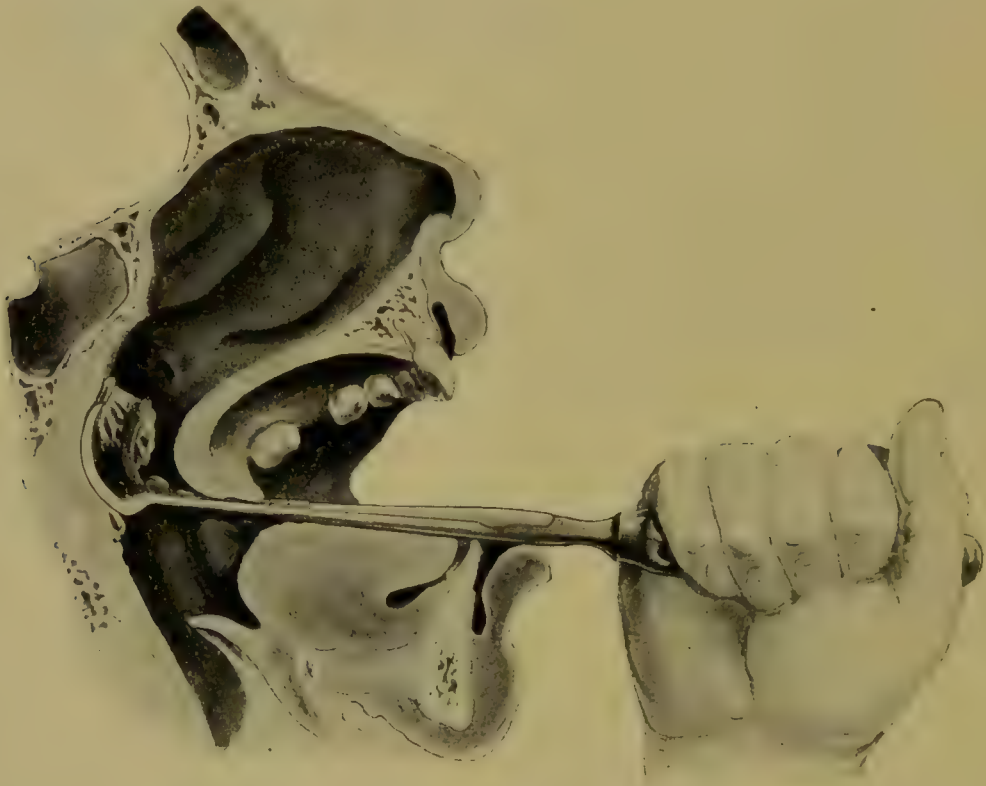

FIG. 290. REMOVAL OF NASO-PHARYNGEAL ADENOIDS. The growth is shown as partially removed from its attachment, and bulging into the cage of the instrument which opens to receive it.

Ice may be sucked. After a few hours, if there be no vomiting, barley-water, lemonade, tea, thin beef-tea, or beef jelly can be given. Milk and milky food should be avoided. An aperient should be given the same evening, as any foul breath or feverish condition is more likely to be due to blood and mucus in the stomach than to local sepsis. The mouth is kept cleansed with the tooth-brush and an alkaline wash.

It is best to avoid local treatment for the nose. At the end of a few hours the patient is encouraged to clean the nose, and

if he be supplied with abundance of fresh air through freely opened windows, the wound in the post-nasal space will heal promptly without any local or general reaction. Occasionally an alkaline nose lotion is required if there has been much secondary rhinitis, or if the child be kept in vitiated air.

One day in bed is generally sufficient, and a child may be allowed out in two or three days, though fatigue should be avoided for a week. Suitable after-treatment in the way of breathing exercises, gymnastics, speech-correction, and tonics is often needed. Relief of nasal stenosis may require completion by attention to the condition of the turbinals and septum.

The operation in adults is performed under nitrous oxide. This can be carried out in exactly the same way as that already described, but some surgeons prefer to have the patient sitting up in a dentist's chair. In that case, after the removal of the mass of growth, the patient's head is thrown forward between his knees.

Difficulties and Dangers. It may be said that the operation itself, carried out with usual care and in a patient who is not a hæmophilic, is free from danger. The chief anxiety is from the anæsthetic, and no inconsiderable number of deaths from this cause have been reported. When possible, it is well to secure the services of an expert anæsthetist who is well used to laryngological work, and accustomed to the operator's particular methods.

Hæmorrhage may be brisk, even profuse, for a few minutes, but as a rule it promptly ceases if the operation be completed, the patient well rolled to one side, the air thoroughfare left clear so as to allow free breathing and avoid congestion, and the gag removed to permit swallowing and diminish pharyngeal reflexes. The more rapidly and completely the operation is executed, the less will be the bleeding. It not infrequently originates from semi-detached fragments of growth. Even when the hæmorrhage is profuse it is better to push on and complete the removal of growth before attempting to check it. The value of free applications of ice-cold water cannot be exaggerated (see p. 422). In many cases bleeding is maintained by the surgeon's anxious efforts to stop it with sponging, pressure, or the application of styptics. The greatest danger arises in the case of hæmophiliacs. If this diathesis be undoubtedly present, the operation should be avoided. If only suspected, more care than usual should be taken in preparing the patient for operation, and lactate of calcium in 15 to 30 grain doses twice a day might be given for two or three days beforehand.

When bleeding persists it is met by keeping the patient very quiet and free from alarm, in a cool and well-ventilated room, and only lightly

covered with clothes. Ice is given to suck and applied on each side of the neck, while iced cloths are applied to the face and forehead. Clots are blown out of the nose so as to permit the access of fresh cold air to the post-nasal space. With a pipette, or a pledget of cotton-wool, a few drops of adrenalin can be trickled into the nostril and allowed to run backward. If these measures fail—as they rarely do—the post-nasal space must be plugged (see p. 423). When hæmorrhage takes place after the removal of adenoids and tonsils, it will generally be found that the source of it is in the tonsillar area.

The uvula may retract strongly at the moment of introducing the curette and then get crushed against the posterior pharyngeal wall; or it may be seized by mistake with the post-nasal forceps and be torn away. The same instrument has sometimes been responsible for fracturing the posterior margin of the septum, injuring the auditory cushion, and tearing off strips of mucosa from the pharynx. These complications are avoided by using a frontal search-light, operating deliberately, and abandoning the forceps in favour of the curette. This latter instrument can be manipulated without these risks if it be first guided safely behind the uvula and then used more like a carpenter's adze than a curette. The stroke with the caged curette should be carried through in one movement and exactly in the median line of the body, but always on the posterior wall. There is no need to attempt removal of adenoid tissue on the lateral walls. This atrophies if the main mass is removed, and the lateral pharyngeal recess can be cleared out with the forefinger.

Local sepsis rarely follows if the precautions described be observed, and local douching is avoided. Any local fœtor—if not arising from the stomach—is generally traceable to some semi-detached fragment which can be removed from the posterior wall with a wire snare (Fig. 251) or a pair of forceps (Fig. 226).

Deafness, earache, and otitis media will sometimes follow the operation, even when the use of a nasal douche has been carefully avoided. They are best met by warm applications, disinfection of the ear with carbolic lotion (5%), and early incision of the drum under nitrous oxide gas.

Other methods of operation. Removal through the nasal chambers—the route originally used by Meyer for his ring-knife—is not to be recommended.

Treatment of the growth with the galvano-cautery, introduced through the mouth, is difficult, risky, and unsatisfactory.

The use of Loewenberg's forceps, or some modification (Fig. 226), is generally abandoned by any one who has become accustomed to the

Gottstein's curette. A small pair of forceps is, however, very serviceable in quite young children in whom the post-nasal space may be so small as to prevent the manœuvring of any form of curette.

The position with the extended head over the end of the table—Rose's position—increases the congestion and hæmorrhage, and by throwing forward the cervical vertebræ makes the approach to the roof of the naso-pharynx more difficult.

INDEX

OPHTHALMIC OPERATIONS

	PAGE		PAGE
ABSCCESS		CANALICULI	
lacrimal, incision of . . .	129	dilatation of	122
orbital	133	incision of	123
ACTIVE (CICATRICIAL) ECTRO-		obliteration of	126
PION		CANTHOPLASTY	97
operations for	115	CANTHORRHAPHY	97
ADRENALIN		CANTHOTOMY	97
in ophthalmic operations . .	5	CAPSULE OF LENS	
ADVANCEMENT		evulsion of	22
of levator palpebræ	104	CAPSULOTOMY	19
ocular muscles	83	CATARACT	
AFTER-TREATMENT OF OPERA-		needling of	16
TIONS IN GENERAL	6	secondary, operations for . .	19
ANÆSTHETICS	4	Smith's operation for extrac-	
ANKYLOBLEPHARON		tion of	32
operations for	96	CAUTERIZATION OF CORNEA	72
ANTERIOR		CHAMBER, ANTERIOR (<i>see</i>	
chamber, evacuation of . . .	21	Anterior chamber)	
paracentesis of	65	CICATRICIAL ECTROPION	
sclerotomy	57	operations for	115
synechiæ, division of . . .	56	COCAINE	
APERTURE, PALPEBRAL		sterilization of	9
operations upon	97	CONGENITAL GLAUCOMA	
ARGYLL ROBERTSON		iridectomy for	48
ectropion operation	114	CONICAL CORNEA	
ARLT		operations for	73
entropion operation	110	CONJUNCTIVA	
ATTACHMENT		expression of	77
of lid to epicranius muscle .	100	operation for pterygium . .	76
BANDAGES		removal of foreign bodies from	76
eye	12	CONJUNCTIVOPLASTY	77
pressure of	12	CONTRACTED SOCKET	
BRUDENELL CARTER		operations for	93
iridectomy	46	CORNEA	
BUROW		cauterization of	72
entropion operation	108	conical, operations for . . .	73
CALCAREOUS FILMS		operations upon	72
scraping	75	removal of foreign bodies from	72
CANAL, LACRIMAL		scraping calcareous films . .	75
operations upon	122	tattooing the	75
		tumours, removal of	75

	PAGE		PAGE
CORNEAL TUMOURS		EXTRACTION	
removal of	75	of cataract in capsule. Smith's	
COUCHING	38	operation	32
CYSTS, TARSAL		foreign bodies from con-	
removal of	78	junctiva	76
DETACHMENT OF RETINA .	65	from cornea	72
DE VINCENTIIS' OPERATION .	119	globe	67
DENONVILLIERS		lens	22
ectropion operation . . .	116	EXTRA-OCULAR MUSCLES	
DIEFFENBACH'S OPERATION	119	operations upon	79
DILATATION OF CANALICULI	122	EYELIDS	
DISCISSION OF THE LENS .	16	œdema of	63
DIVISION		operations upon	95
of anterior synechiæ . .	56	shortening. Fergus's operation	99
tarsal cartilage for entropion	108	EYE-SOCKET	
DUCT, LACRIMAL		contracted, operations upon .	93
probing and syringing . .	124	paraffin injections into . .	92
ECTROPION OPERATIONS .	111	FERGUS	
ELECTRO-CAUTERY OPERA-		ectropion operation . . .	112
TION FOR CONICAL CORNEA	74	plastic operation upon eyelid .	99
ELECTROLYSIS FOR TRICHI-		FILMS	
ASIS	107	calcareous, scraping . . .	75
ELECTRO-MAGNET OPERA-		FIXATION FORCEPS . . .	17
TIONS	69	FLAPS	
ELLIOTT-FERGUS OPERATION		transplantation of, for ectropion	116
trepining the sclera . . .	58	FOREIGN BODIES	
ENTROPION OPERATIONS .	107	in conjunctiva	76
ENUCLEATION		cornea	72
of the globe	87	globe	67
ESTABLISHMENT		FRICKE	
of lymph paths by silk-thread		plastic eyelid operation . .	117
drains	63	FROST'S OPERATION . . .	91
EVACUATION		GIANT ELECTRO-MAGNET	
of the anterior chamber . .	21	OPERATIONS	71
EVISCERATION		GLAND, LACRIMAL	
of the globe	89	excision of	130
orbit	133	GLAUCOMA	
EVULSION		Lagrange's operation for . .	61
of the lens capsule	22	iridectomy for	47
EXCISION		silk drains for	64
of apex of conical cornea . .	73	GLOBE	
lacrimal sac	126	direction of incisions in . .	10
EXPLORATION		enucleation of	87
of the orbit (Krönlein's) . .	131	evisceration of	89
EXPRESSION		Frost's operation upon . . .	91
of the conjunctiva	77	Mules's operation upon . . .	91
		operations for penetrating	
		wounds of	66
		wounds in	9
		GRAFTING SUPERIOR RECTUS	
		INTO LID	105
		HANDS	
		sterilization of	9

	PAGE		PAGE
HARMAN		LID MARGIN	
ptosis operation	101	suture of wounds of	96
HESS		LIDS	
ptosis operation	100	operations upon	95
INCISION		LOCAL PREPARATION OF	
of the canaliculi	123	PATIENT FOR OPERATION	7
into the globe	10	McKEOWN	
INJECTION		removal of lens	31
of paraffin into eye-socket	92	MAGNET, ELECTRO-, OPERA-	
INSERTION OF STYLES	125	TIONS	69
INSTRUMENTS		MAXWELL	
sterilization of	9	contracted socket operation	93
IRIDECTOMY	43	MOTAIS	
for glaucoma	43	ptosis operation	105
growths of iris	54	MULES'S OPERATION	91
optical	43	MUSCLES, EXTRA-OCULAR	
Brudenell Carter's	46	operations upon	79
for prolapse of iris	55	MYOPIA	
IRIDOTOMY	40	discission of lens in	17
Kuhnt's	41	NEEDLING OF THE LENS	8
Ziegler's	42	OBLITERATION	
IRIS		of the canaliculi	126
iridectomy for growths of	54	lacrimal canals	126
operations upon	40	OCULAR MUSCLES	
prolapse of, iridectomy for	55	advancement of	83
transfixion of	55	tenotomy of	80
IRRIGATION		CEDEMA OF EYELIDS	63
delivery of lens by	31	OPERATING	
KRÖNLEIN		tables	6
exploration of orbit	131	theatres	6
KUHNT		OPERATIONS	
ectropion operation	113	general preliminaries	3
iridotomy	41	OPTICAL IRIDECTOMY	43
LACRIMAL		ORBIT	
abscess, opening of	129	abscess of	133
canals, obliteration of	126	evisceration of	133
operations upon	122	exploration of	131
duct, probing	124	operations upon	131
syringing	124	plastic operations upon	92
gland, operations upon	130	ORBITAL	
insertion of styles	125	abscess, opening	133
sac, excision of	126	portion of lacrimal gland,	131
LANG'S SPECULUM	8	removal of	131
LASH-BEARING AREA		PAGENSTECHER'S SPOON	23
transplantation of	110	PALPEBRAL	
LENS		aperture, operations upon	97
capsule, evulsion of	22	portion of lacrimal gland,	131
delivery of, by irrigation	31	removal of	131
discission of	16	PANAS	
extraction of	22	ptosis operation	103
operations upon	14	PARACENTESIS	
surgical anatomy of	14	of anterior chamber	65
LEVATOR PALPEBRÆ			
advancement of	104		

	PAGE		PAGE
PARAFFIN INJECTIONS		SKIN AND MUSCLE ENTROPION	
into eye-socket	92	OPERATION	107
PASSIVE ECTROPION		SMITH'S OPERATION	
operations for	112	for extraction of cataract in	
PENETRATING WOUNDS		capsule	32
of the globe	66	SNELLEN'S SUTURES	112
PLASTIC OPERATIONS		SOCKET, CONTRACTED	
upon the eyelids	120	operation for	93
orbit	92	operations upon after removal	
POSTERIOR SCLEROTOMY . .	62	of eye	92
PREPARATIONS FOR EYE		SPECULUM, LANG'S	8
OPERATIONS	3	SQUINT OPERATIONS	79
PRIMARY GLAUCOMA		STREATFEILD'S OPERATION .	108
iridectomy for	43	STERILIZATION	
PROBING LACRIMAL DUCT .	124	of cocaine	9
PROLAPSE OF IRIS		instruments	9
iridectomy for	55	STYLES	
PTERYGIUM		insertion of	125
operations for	76	SURGICAL ANATOMY	
PTOSIS OPERATIONS	99	of glaucoma	46
PURIFICATION OF EYE . . .	8	eyelids	95
RECTIFICATION		lens	14
of faulty curve of tarsus .	108	SUTURE OF WOUNDS OF LIDS	95
REMOVAL		SUTURES, SNELLEN'S	112
of eye, operations upon socket		SYNECHIÆ, ANTERIOR	
after	92	division of	56
foreign bodies from con-		SYMBLEPHARON OPERATIONS	96
junctiva		SYRINGING	
from cornea	76	lacrimal duct	124
globe	67	TARSAL CARTILAGE	
tarsal cysts	78	division of, for entropion .	108
RETINA		TARSAL CYSTS	
detachment of	65	removal of	78
SAC, LACRIMAL		TARSORRHAPHY	98
excision of	126	TATTOOING THE CORNEA . .	75
SCLERA, TREPHINING		TENOTOMY	
Elliott-Fergus operation .	58	of ocular muscles	80
SCLERECTOMY	58	THEATRES, OPHTHALMIC . .	6
SCLEROTOMY		THIERSCH	
anterior	57	skin-grafting for ectropion .	118
posterior	62	TRANSFIXION	
SCRAPING CALCAREOUS FILMS	75	of the iris	55
SECONDARY		TRANSPLANTATION	
cataract, operations for .	19	of the lash-bearing area . .	110
glaucoma, iridectomy for .	43	TREPHINING THE SCLERA	
SEPSIS		Elliott-Fergus operation . .	58
after intra-ocular operations	7	TRICHIASIS	
SKIN-GRAFTING		operations for	107
for contracted socket . . .	93		
ectropion	118		

	PAGE		PAGE
TUMOURS		WHARTON JONES	
corneal, removal of	75	ectropion operation	116
UNDINE	9	WOUNDS	
VECTIS	23	of eyelids, suture of	95
V-Y OPERATION FOR ECTRO-		globe	9, 66
PION	116	ZIEGLER	
		iridotomy	42

OPERATIONS UPON THE EAR

ABSCCESS		BEZOLD'S MASTOID ABSCESS	
extra-dural, operations for . .	269	operation for	222
Bezold's mastoid, operations for	222	BOUGIE, EUSTACHIAN	
cerebellar, opening of	306	passage of	202
cerebral, opening of	308	BULB	
intracranial, operations for . .	305	jugular, exposure of	298
subperiosteal mastoid, opera-		BURKHARDT-MERIAN'S AURAL	
tion for	222	INSTRUMENT	147
temporo-sphenoidal, opening of	309	CANAL, AUDITORY (<i>see</i> Auditory	
ACOUSTIC NERVE		canal)	
intracranial division of	266	CATHERIZATION	
ADHESIONS, INTRATYMPANIC		of auditory tube	196
division of	174	CAUTERIZATION	
ANÆSTHESIA		of granulations in tympanum .	180
in aural operations	142	CEREBELLAR OTITIC ABSCESS	
ANÆSTHETIC SOLUTIONS		opening of	306
Neumann's	142	CEREBRAL OTITIC ABSCESS	
ANATOMY		opening of	308
of the labyrinth	257	CLAR'S LAMP	137
mastoid area	207	CLEANSING OF EAR	139
ATRESIA		COCHLEA	
of the external auditory canal,		removal of	261
operations for	162	COMPLETE MASTOID OPERA-	
ATTIC		TION	225
removal of lateral wall of . .	189	CURETTING	
syrringing out of the	140	of aural polypi	166
AUDITORY CANAL, EXTERNAL		labyrinth	258
operations upon	146	tympanic granulations	180
for atresia	162	DILATATION	
stenosis	160	of external meatus	160
removal of exostoses from . .	148	DIVISION	
foreign bodies from	154	of anterior tympanic ligament .	173
polypi from	163	intratympanic adhesions .	174
AUDITORY TUBE		posterior tympanic fold . .	173
catheterization of	197	EAR	
direct examination of pharyn-		cleansing of	139
geal orifice of	196	EUSTACHIAN BOUGIE	
lavage of tympanum through	204	passage of	202
operations upon	196	EXAMINATION OF EAR	
AURAL		methods of	137
instrument, Burkhardt-Merian's	147		
mirror	137		
polypus, removal of	163		
specula	138		

	PAGE		PAGE
EXCISION		JUGULAR BULB	
of stricture of external meatus	161	exposure of	298
EXOSTOSES		JUGULAR VEIN	
removal of, from external		ligature of	290
meatus	148	KOPETZKY'S TEST	
EXPOSURE		for meningitis	273
of the jugular bulb . . .	298	KNIFE	
vein	287	paracentesis	170
transverse sinus . . .	285	KÖRNER	
EXTERNAL AUDITORY CANAL		post-meatal flaps	235
(<i>see</i> Auditory canal, external)		KÜSTER-BERGMANN	
EXTERNAL MEATUS		mastoid operation	226
operations for stenosis of .	160	LABYRINTH	
removal of exostoses from .	148	operations upon	251
skin-grafting through . . .	243	caloric test	253
EXTIRPATION OF LABYRINTH	261	curetting	258
EXTRA-DURAL ABSCESS		extirpation of	261
operations for	268	fistula test	253
EXTRACTION OF THE INCUS .	187	hearing tests	254
FOREIGN BODIES		indications for operation on .	255
in ear, removal of	154	rotation test	252
FURUNCULOSIS		surgical anatomy of . . .	257
of ear, operations for . . .	146	vestibulotomy	259
GALVANO-CAUTERY PERFORA-		LABYRINTHITIS	
TION		non-suppurative, operation for	255
of tympanic membrane . . .	172	LAMP, CLAR'S	137
GENERAL ANÆSTHESIA		LATERAL SINUS THROMBOSIS	
in aural operations	142	operations for	282
GRANULATIONS		comparison of operations . .	301
in tympanum, removal of . .	180	complications following . . .	302
GRUNERT		difficulties and dangers in . .	301
operation on the jugular bulb .	299	exposure of jugular bulb . . .	298
HAYNES'S OPERATION		exposure of sinus	285
for meningitis, otitic	279	Grunert's operation for . . .	299
ILLUMINATION		ligature of jugular vein for . .	290
in aural examinations	137	Piff's operation for	299
IMRAY'S SCOOP		opening of sinus	286
for removal of foreign bodies .	157	prognosis in	302
INCISION		LAVAGE OF TYMPANUM	204
of external auditory meatus . .	160	LIGAMENT, ANTERIOR TYM-	
Wilde's mastoid	210	PANIC	
INCUS		division of	173
extraction of	187	LIGATURE	
removal of	183	of aural polypus	163
INTRACRANIAL		jugular vein	290
complications in otitis	268	LOCAL ANÆSTHESIA	142
division of acoustic nerve . . .	266	MALLEUS	
INTRACRANIAL OTITIC ABSCESS		direct massage of	181
operations for	305	and incus, removal of . . .	183
after-treatment of	315	MASSAGE	
after mastoid operation	309	direct, of malleus	181
INTRATYMPANIC OPERATIONS	174	stapes	182
		MASTOID	
		abscess, Bezold's	222
		subperiosteal	222

	PAGE		PAGE
MASTOID (<i>continued</i>)		PANSE	
area, anatomy of	207	post-meatal flaps	237
necrosis of, operation for	223	PARACENTESIS TYMPANI	168
operation, the complete	225	knife for	170
closure of the wound after	237	PIFFL	
history of the	208	operation upon the jugular bulb	299
in an infant	223	POLITZER	
Küster-Bergmann method	226	division of anterior tympanic	
post-meatal flaps, use of	234	ligament	173
preservation of ossicles		POLYPUS, AURAL	
and tympanic membrane		operations for	163
after	232	POST-AURAL OPERATION (<i>see</i>	
for removal of foreign		Mastoid operation)	
bodies from ear	159	POST-MEATAL FLAPS	234
Schwartz's method	211	REMOVAL	
Schwartz-Stacke opera-		of foreign bodies from the ear	154
tion	226	the cochlea	261
skin-grafting after	238	lateral wall of attic	189
Stacke's method	231	malleus and incus	183
for stenosis of external		ossicles	183, 193
auditory canal	160	stapes	193
for subperiosteal abscess	222	SCHWARTZE	
Wilde's incision in	210	mastoid operation	211
Wolf's method	230	SEXTON'S INSTRUMENT	
process, operations upon	207	for removal of foreign bodies	177
osteomyelitis of	223	SINUS TRANSVERSE (<i>see</i> Trans-	
MEATUS, EXTERNAL (<i>see</i>		verse sinus)	
External meatus)		SKIN FLAPS	
MEMBRANE, TYMPANIC (<i>see</i>		post-meatal	234
Tympanic membrane)		SKIN-GRAFTING	
MENINGITIS, OTITIC		after mastoid operation	238
operations for	272	SNARE, WILDE'S	164
after-treatment of	276	SPECULA, AURAL	138
alkalinity test in	273	STACKE	
blood-pressure test in	274	mastoid operation	231
Haynes's operation for	279	post-meatal flaps	237
prognosis and results of	281	STAPEDIUS	
MIRROR, AURAL	137	tenotomy of	179
MOBILIZATION OF THE OSSICLES	181	STAPES	
NECROSIS		massage of	182
of mastoid, operation for	223	STENOSIS OF EXTERNAL	
NEUMANN'S		MEATUS	
anæsthetic solutions	142	operations for	160
method of opening vestibule	262	SUBPERIOSTEAL MASTOID	
syringe	143	ABSCCESS	
OPENING OF LATERAL SINUS	286	operations for	222
OSSICLES		SURFACE ANATOMY	
operations upon the	181	of mastoid process	208
massage of the	181	SURGICAL	
mobilization of the	181	anatomy of labyrinth	257
preservation of the, after mas-		mastoid area	207
toid operation	232	tympanic cavity	167
removal of the	183, 193	toilet of ear	141
OSTEOMYELITIS OF MASTOID			
operation for	223		

	PAGE		PAGE
SYRINGING		TYMPANIC CAVITY	
out of attic	140	lavage of	204
ear	140	operations within	167
for removal of foreign bodies .	154	surgical anatomy of	167
TEMPORO-SPHENOIDAL AB-		TYMPANIC FOLD	
SCCESS		posterior, division of	173
opening	309	TYMPANIC GRANULATIONS	
TENOTOMY		curettng of	180
of tensor tympani	178	TYMPANIC MEMBRANE	
stapedius	179	artificial perforation of	172
TENSOR TYMPANI		division of anterior ligament of	173
tenotomy of	178	post. tympanic fold	173
THROMBOSIS OF LATERAL		paracentesis of	168
SINUS		preservation of, after mastoid	
operations for (<i>see</i> Lateral sinus		operation	232
thrombosis)		surgical anatomy of	167
TOD'S POST-MEATAL FLAPS .	234	TYMPANUM (<i>see</i> Tympanic cavity)	
TRANSVERSE SINUS		VEIN, JUGULAR (<i>see</i> Jugular vein)	
exposure of	285	VESTIBULE	
thrombosis of otitic origin .	282	opening the	259
TREPHINING		WILDE	
for otitic cranial abscess .	308	mastoid incision	210
TUBE, EUSTACHIAN (<i>see</i> Eus-		snare	164
tachian tube)		WOLF	
		complete mastoid operation .	230

OPERATIONS UPON THE THROAT

ANÆSTHESIA		DIRECT LARYNGOSCOPY	
for direct laryngoscopy	328	Killian's method	325
laryngotomy	359	ENDOLARYNGEAL	
thyrotomy	335	operations	321
tracheotomy	373	removal of multiple papillomata	331
ANATOMY		EXTRA-LARYNGEAL OPERA-	
of laryngeal lymphatics	342	TIONS	333
the trachea	370	comparative results	348
BRONCHOSCOPY		HEMI-LARYNGECTOMY	341
lower	411	mortality after	352
upper	410	recurrence after	352
BUTLIN		HIGH TRACHEOTOMY	377
after-treatment in thyrotomy .	340	INDIRECT LARYNGOSCOPY .	323
laryngectomy operations .	353	INFRATHYREOID LARYNGO-	
CRICO-TRACHEOTOMY	376	TOMY	356
CUNEO		INTUBATION	
anatomy of laryngeal lym-		of the larynx	396
phatics	342	v. tracheotomy in diphtheria .	396
CURES AFTER THYROTOMY .	351	KILLIAN	
DIPHThERIA		direct laryngoscopy	325
tracheotomy for	364, 373	LAMP	
		for direct laryngoscopy	326

	PAGE		PAGE
LARYNGEAL LYMPHATICS		RESECTION OF TRACHEA	393
anatomy of	342	STENOSIS	
LARYNGEAL STENOSIS		after tracheotomy	385
after tracheotomy	385	thyrotomy for	333, 341
LARYNGECTOMY, TOTAL	344, 352	SWALLOWING	
Butlin's cases	353	after total laryngectomy	356
mortality after	352	THYROTOMY	332, 350
recurrence after	354	complications in	340
swallowing after	356	cures after	351
voice after	354	for malignant tumours	333
LARYNGO-FISSURE	331	mortality after	350
for removal of multiple papillo-		recurrence after	351
mata	331	for stenosis	333, 341
LARYNGOSCOPY		TOTAL LARYNGECTOMY	344, 352
direct	325	TRACHEA	
indirect	323	anatomy of	370
LARYNGOTOMY		operations upon	364
infrathyroid	356	resection of	393
LARYNX		TRACHEO-FISSURE	393
intubation of	396	TRACHEOSCOPY	
LOW TRACHEOTOMY	379	indications for	406
LOWER BRONCHOSCOPY	411	TRACHEOTOMY	330, 364
LYMPHATICS, LARYNGEAL		accidents during	379
anatomy of	342	after-treatment of	381
MALIGNANT TUMOURS		complications of	383
thyrotomy for	333	for diphtheria	364, 373
MEDIAN TRACHEOTOMY	379	for cases other than diphtheria	391
MORTALITY		high	377
after hemi-laryngectomy	352	intubation <i>v.</i>	396
total laryngectomy	352	local anæsthesia for	373
thyrotomy	350	low	379
PAPILLOMATA, MULTIPLE		median	379
removal of	331	preliminary	370
treatment of, by radium	332	for removal of multiple papillo-	
PRELIMINARY TRACHEO-		mata	331
TOMY	370	stenosis after	385, 387
RADIUM		TUBE SPATULÆ	
treatment of papillomata by	332	for direct laryngoscopy	326
RECURRENCE		TUBE, TRACHEOTOMY	
after hemi-laryngectomy	352	removal of	382
total laryngectomy	352	TUMOURS, ENDOLARYNGEAL	321
thyrotomy	350	UPPER BRONCHOSCOPY	410
REMOVAL OF TUBE AFTER		VOICE AFTER TOTAL LARYNG-	
TRACHEOTOMY	382	ECTOMY	354

OPERATIONS UPON THE NOSE AND NASO-PHARYNX

	PAGE		PAGE
ABSCCESS		CARTILAGINOUS DEFORMITY	
retropharyngeal	513	OF NOSE	
of septum, operation for	461	operation for	449
ADENOIDS		CATHETERIZING	
removal of	514	frontal sinus	487
ADRENALIN		maxillary sinus	475
in nasal operations	421	CHOANA	
AFTER-RESULTS OF OPERA-		congenital occlusion of anterior	430
TIONS	428	posterior	431
AIR-PASSAGES, LOWER		CLAR'S LAMP	419
protection of, during operations	424	CLEANSING THE NOSE	427
ALVEOLAR MARGIN		COCAINE	
puncturing maxillary sinus from	477	submucous injection of	420
AMPUTATION		substitutes for	421
of anterior end of inferior		COMPLETE TURBINOTOMY	439
concha	435	COMPLICATIONS FOLLOWING	
lower margin of inferior		OPERATIONS	426
concha	436	CONCHA	
posterior end of inferior		operations upon	434
concha	437	inferior, amputation of anterior	
ANÆSTHESIA		end	435
for complete turbinotomy	439	of lower margin	436
local	420	posterior end	437
for removal of posterior end of		middle, operations upon	440
inferior concha	437	CONGENITAL OCCLUSION	
ANTRUM, MAXILLARY (<i>see</i>		of choanæ	430
Maxillary sinus)		DEFORMITY, CARTILAGINOUS	
ASCH		operation for	449
operation upon the septum	447	DEFORMITIES OF SEPTUM	
ASEPSIS, NASAL	426	operations for	445
BLEEDING		DENKER	
control of	422	operation upon the maxillary	
BÖNNINGHAUS		sinus	485
operation upon the maxillary		DESAULT	
sinus	486	operation upon the maxillary	
BOND		sinus	480
preliminary laryngotomy in		DEVIATION, SIMPLE, OF NASAL	
naso-pharyngeal operations	512	SEPTUM	
BUTLIN		operations for	446
preliminary laryngotomy in		DIVISION OF THE SOFT PALATE	
naso-pharyngeal operations	512	for removal of naso-pharyngeal	
CALDWELL-LUC		growths	512
operation upon the maxillary		ELEVATING OLD NASAL	
sinus	480	FRACTURES	430
CANINE FOSSA		EUCAINE ANÆSTHESIA	421
operation through	480	EXAMINATION OF NOSE	
		methods of	417

	PAGE		PAGE
FOREIGN BODIES		MIDDLE CONCHA	
removal of, from nose . . .	432	operations upon	440
FOSSA, CANINE (<i>see</i> Canine fossa)		MOURE	
FRACTURES, NASAL		lateral rhinotomy	467
operations for	429	operation upon the septum .	447
FRONTAL SINUS		MULTIPLE SINUS SUPPURA-	
catheterizing and washing out.	487	TION	
Killian's external operation .	491	operation in	508
Kuhnt's external operation .	502	NARES, ANTERIOR	
Ogston-Luc external operation	500	congenital occlusion of . .	430
operation for suppuration in .	491	NASAL BONES	
GLEASON-WATSON		operations for fracture of .	429
operation upon the septum .	447	NASAL GROWTHS	
GROWTHS, NASAL		removal of	462
removal of	462	NASAL SEPTUM	
HÆMATOMA OF SEPTUM		abscess of	461
operation for	461	deformities of	445
HÆMORRHAGE		hæmatoma of, operation for .	461
control of, in nasal operations .	422	operations upon	445
ILLUMINATION		Asch's operation	447
for nasal operations	417	Gleason-Watson's opera-	
INFERIOR CONCHA		tion	447
operations upon	435	Moure's operation	447
INJURIES, NASAL		perforating the	446
operations for	429	perforation of, operation for .	459
ISCHÆMIA, LOCAL	421	removal of spurs from . . .	445
KILLIAN		simple deviation, operations for	446
frontal sinus operation . . .	491	submucous resection of . .	449
KUHNT		NASAL SYPHILIS	
frontal sinus operation . . .	502	operations for, the results of .	442
LAMP, CLAR'S	419	NASO-PHARYNX	
LARYNGOTOMY, PRELIMINARY		adenoids, removal of	514
in naso-pharyngeal operations	512	examination of	417
LATERAL RHINOTOMY (<i>see</i>		operations for direct access	
Rhinotomy, lateral)		to	467, 510
LOCAL		post-syphilitic affections of .	443
anæsthesia	420	sequestrotomy in	442
ischæmia	421	NOSE	
MAXILLARY ANTRUM (<i>see</i>		methods of examining . . .	417
Maxillary sinus)		NOSTRILS	
MAXILLARY SINUS		congenital occlusion of . . .	430
operations upon	475	NOVOCAINE ANÆSTHESIA .	421
Bönningshaus's operation upon	486	OCCLUSION OF NOSTRILS	
Caldwell-Luc operation upon .	480	congenital	430
canine fossa, operation through	480	OGSTON-LUC	
catheterizing	475	frontal sinus operation . . .	500
Denker's operation upon . . .	485	OPENING SPHENOIDAL SINUS	505
Desault's operation upon . . .	480	PALATE, SOFT (<i>see</i> Soft palate)	
operation through nasal wall .	486	PERFORATING THE SEPTUM .	446
puncturing	475, 477	PERFORATION OF THE SEP-	
radical operation upon	480	TUM	
Rouge's extended operation		operation for	459
allowing access to	474		

	PAGE		PAGE
POST-SYPHILITIC AFFEC-		SHOCK DURING OPERATIONS	425
TIONS OF NOSE AND NASO-		SINUS, FRONTAL (<i>see</i> Frontal	
PHARYNX	443	sinus)	
PROTECTION OF AIR-PAS-		SINUS, SPHENOIDAL (<i>see</i> Sphe-	
SAGES DURING OPERA-		noidal sinus)	
TIONS	424	SOFT PALATE	
PUNCTURING		division of, for removal of naso-	
the maxillary sinus	475	pharyngeal growths	512
RADICAL OPERATION UPON		SOUNDING SPHENOIDAL SINUS	502
THE MAXILLARY SINUS	480	SPENCER	
REMOVAL		operation for post-syphilitic	
of adenoids	514	affections of nose	443
foreign bodies from nose	432	SPHENOIDAL SINUS	
nasal growths	462	opening	505
rhinoliths	434	operations upon	502
spurs from the nasal septum	445	sounding and washing out	502
RESECTION OF THE SEPTUM		SPURS OF SEPTUM	
submucous	449	operations for	445
RETROPHARYNGEAL ABSCESS	513	SUBLABIAL RHINOTOMY	
RHINOLITHS		Rouge's	471
removal of	434	SUBMUCOUS	
RHINOTOMY		injection of cocaine	420
combined lateral and sublabial	474	resection of the septum	449
lateral, Moure's	467	SUPPURATION IN FRONTAL	
sublabial, Rouge's	471	SINUS	
ROBINSON :		operation for	491
operation for post-syphilitic		SUPPURATION, MULTIPLE	
affections of nose	443	SINUS	508
SEPSIS AFTER NASAL OPERA-		SYPHILIS, NASAL	
TIONS	426	operations for results of	442
SEPTUM (<i>see</i> Nasal septum)		TUBERCULOSIS OF THE NOSE	444
SEQUESTROTOMY IN NOSE		TURBINALS (<i>see</i> Concha)	
AND NASO-PHARYNX	442	TURBINOTOMY, COMPLETE	439

